# 消化管 mapping

## 胃

豊原 圭一郎

通常觀察 3枚

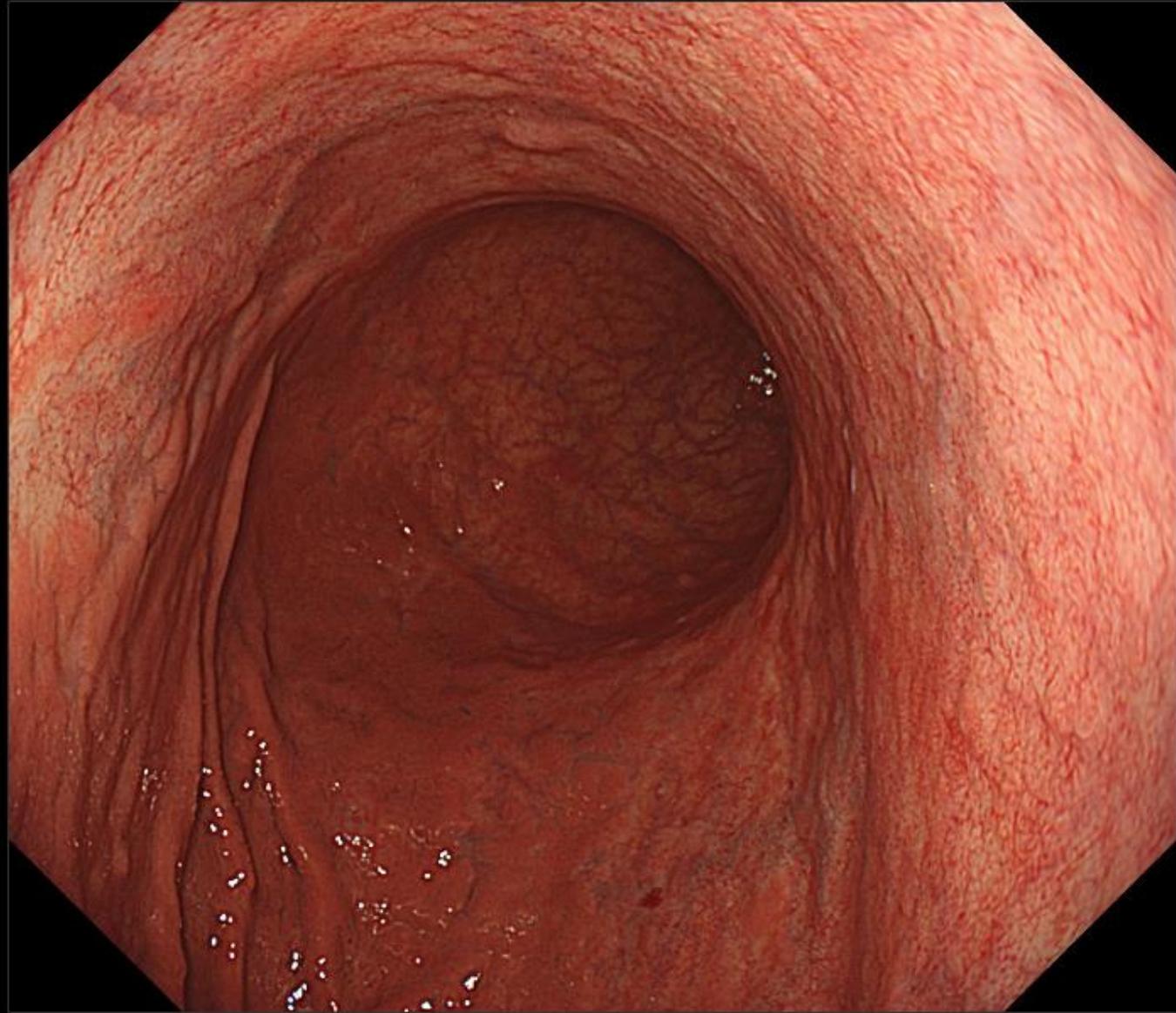

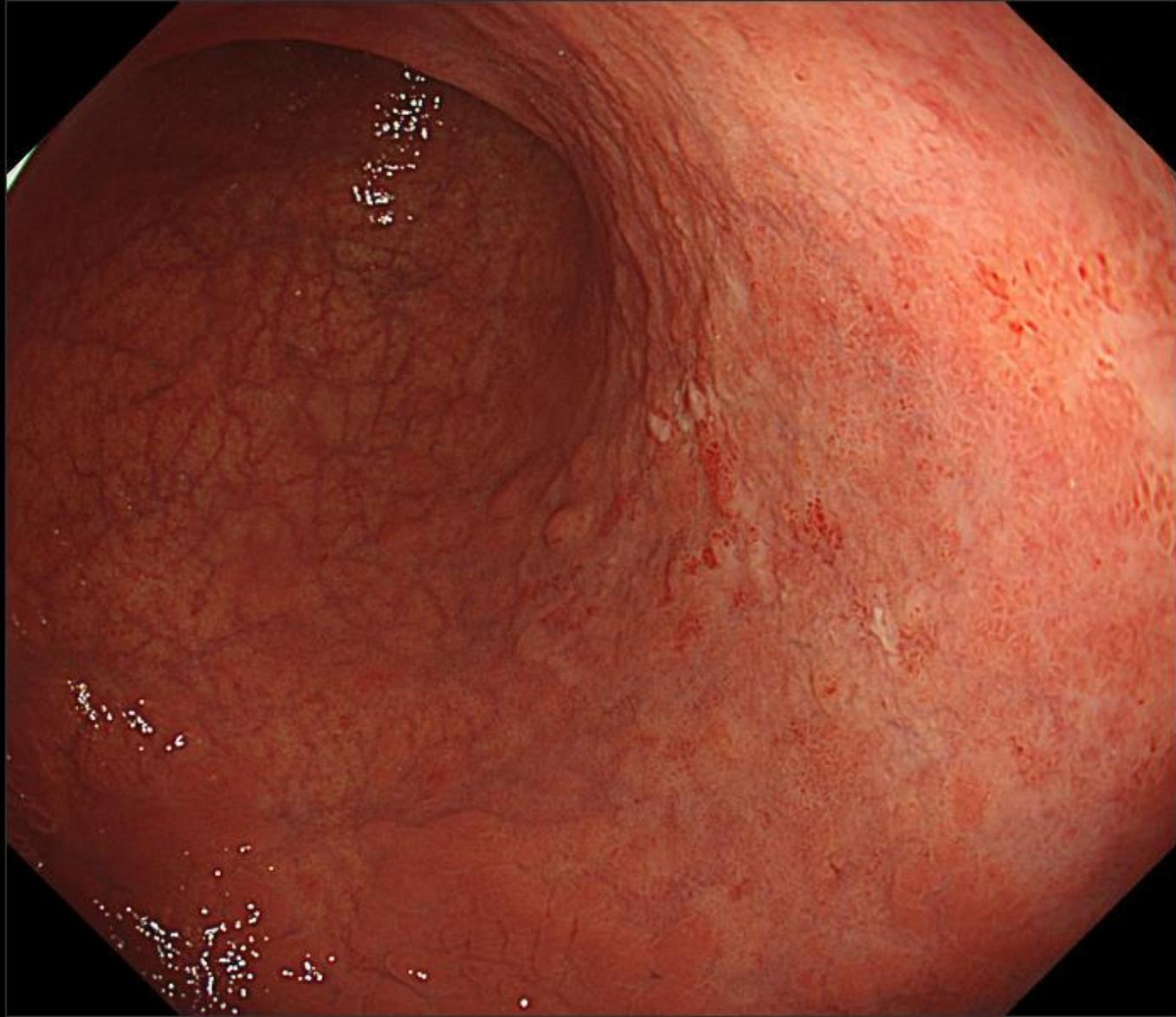

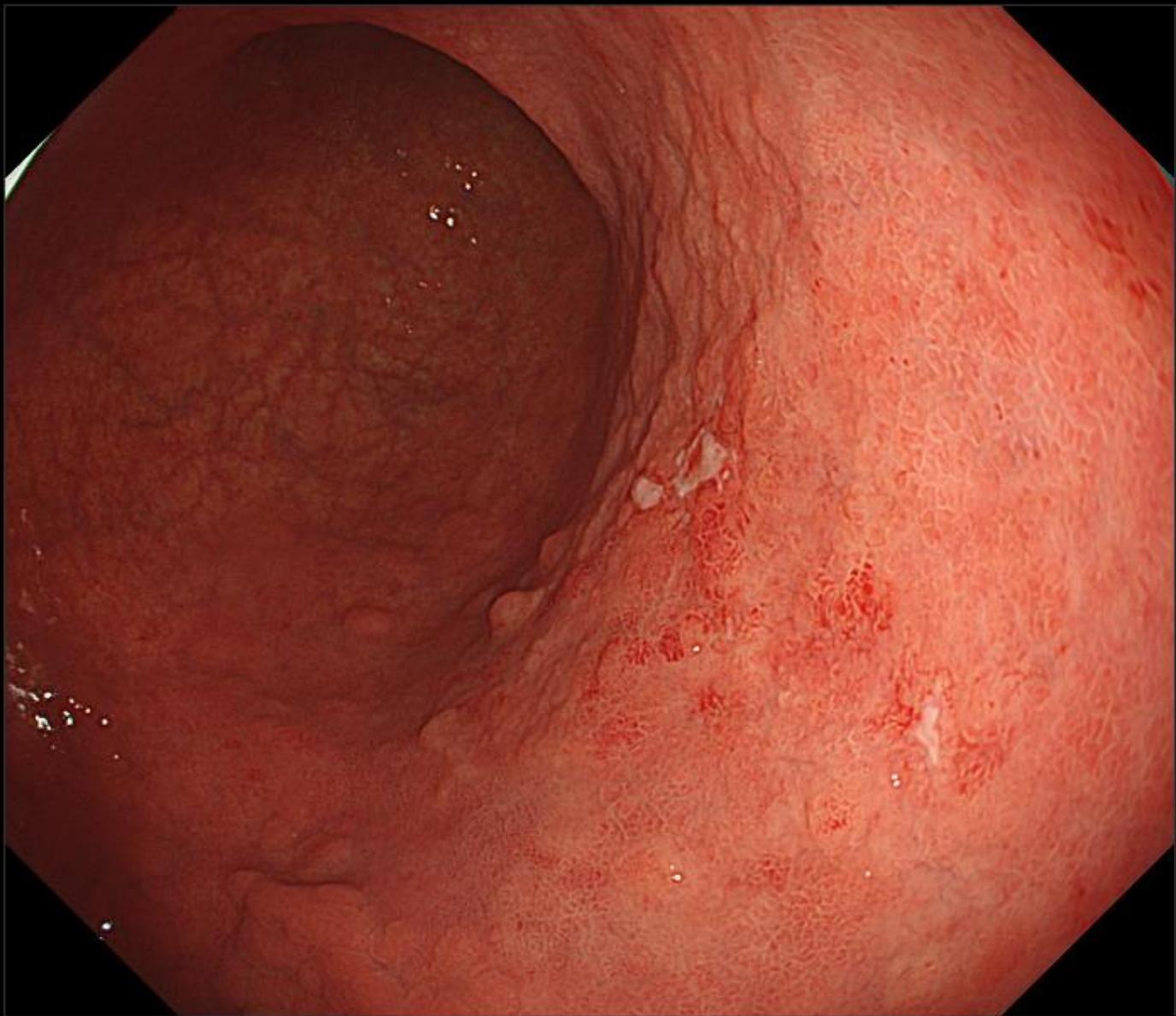

インジゴカルミン散布  
(2枚)

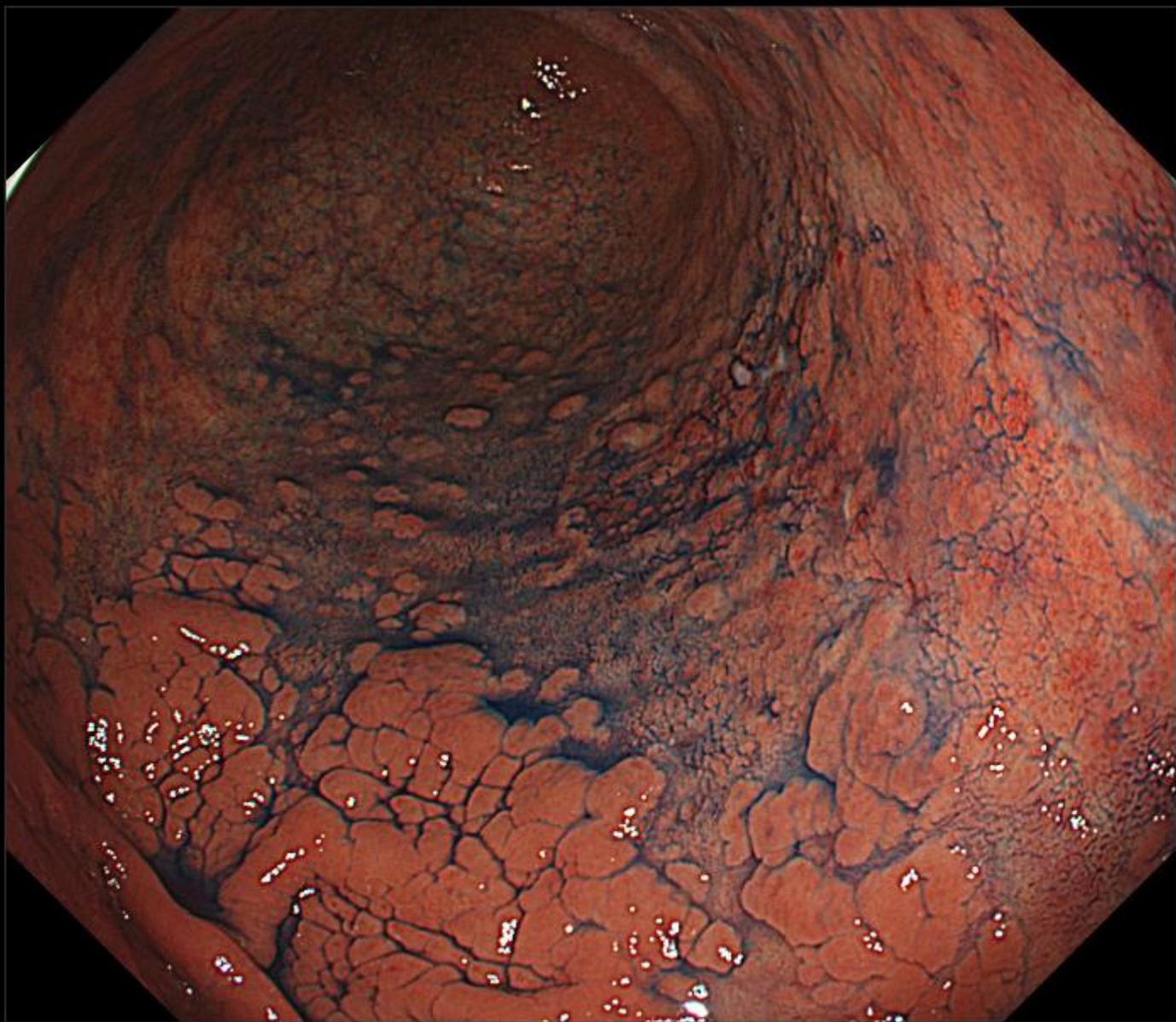

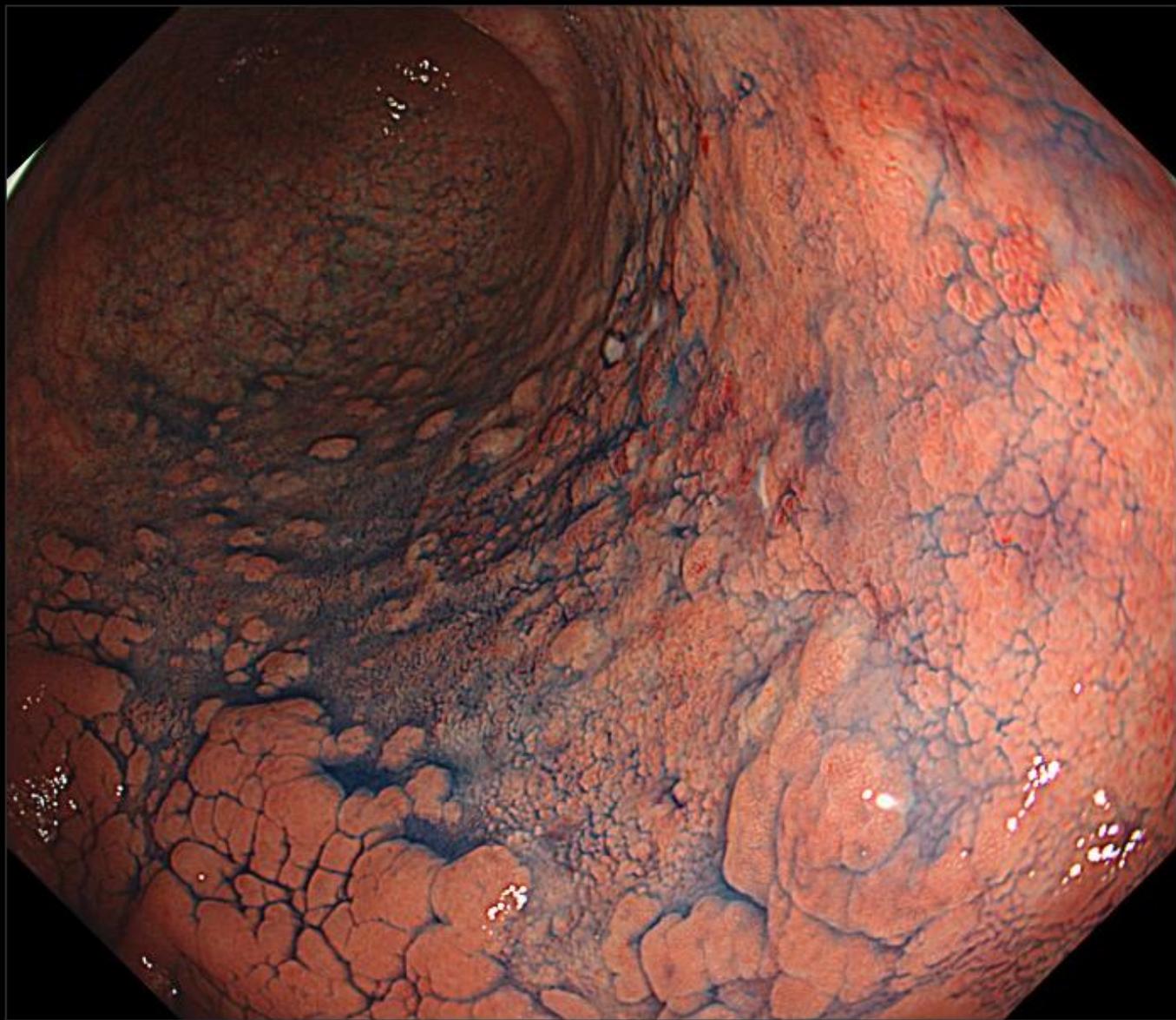

NBI  
(3枚)

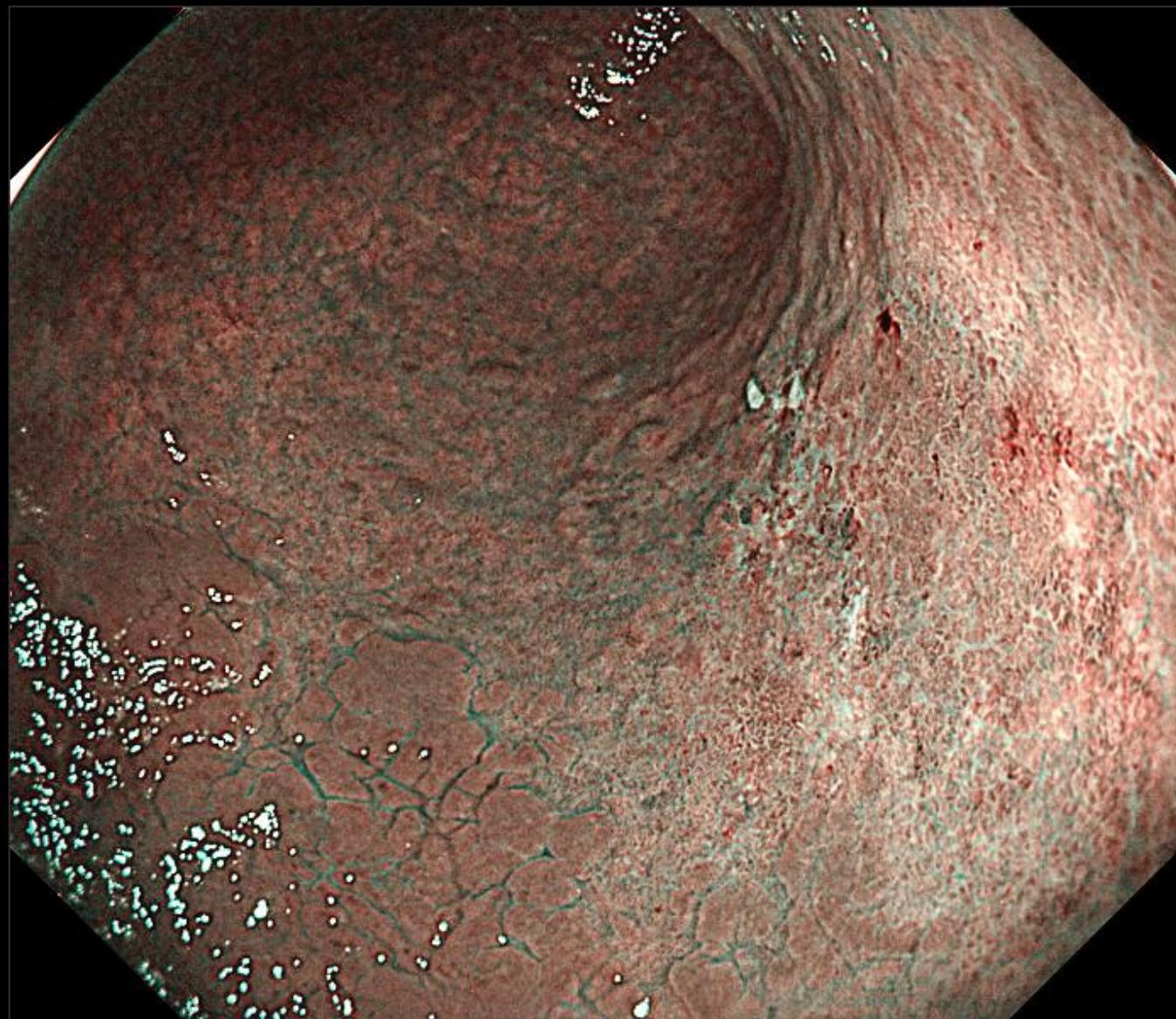

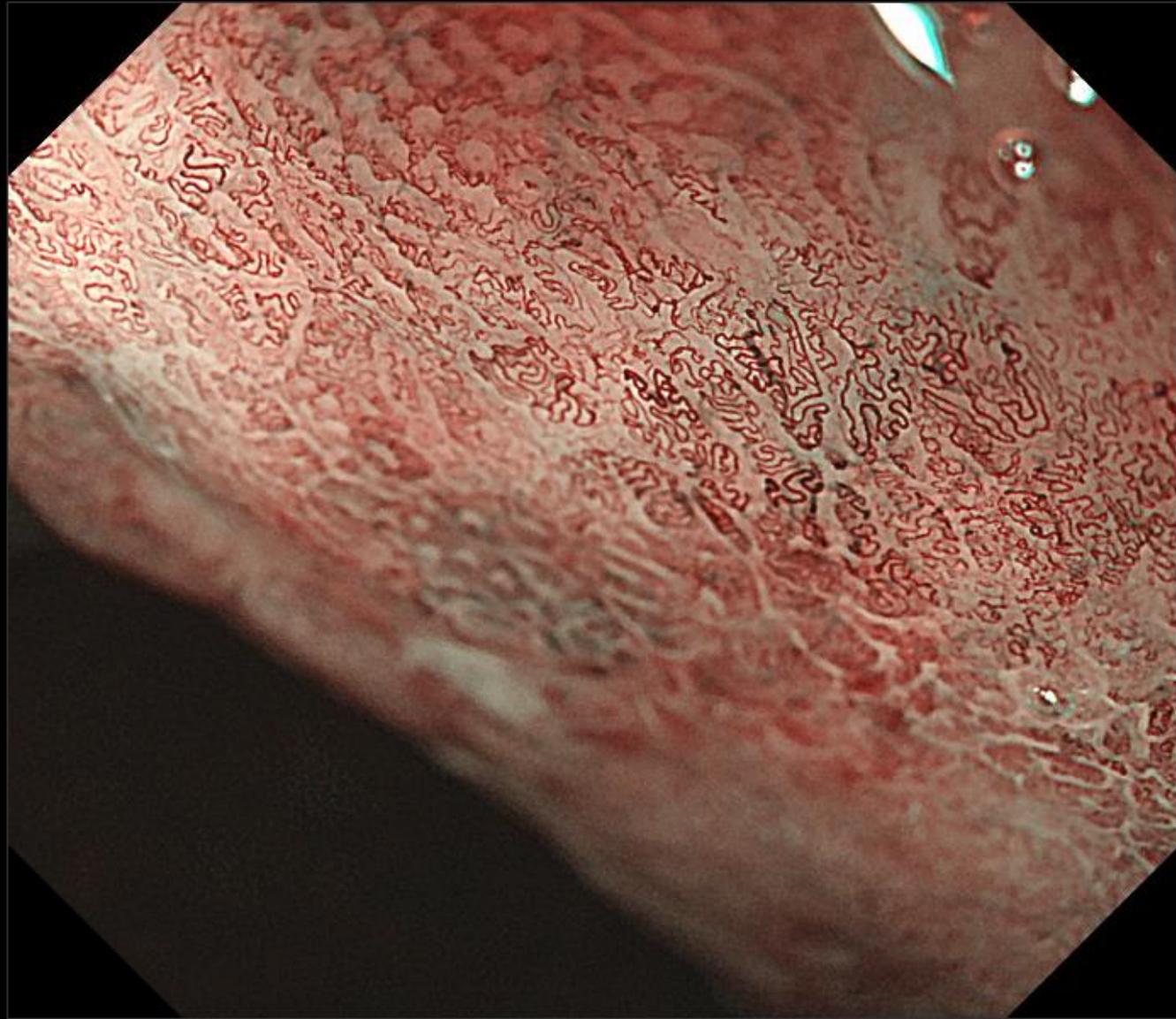

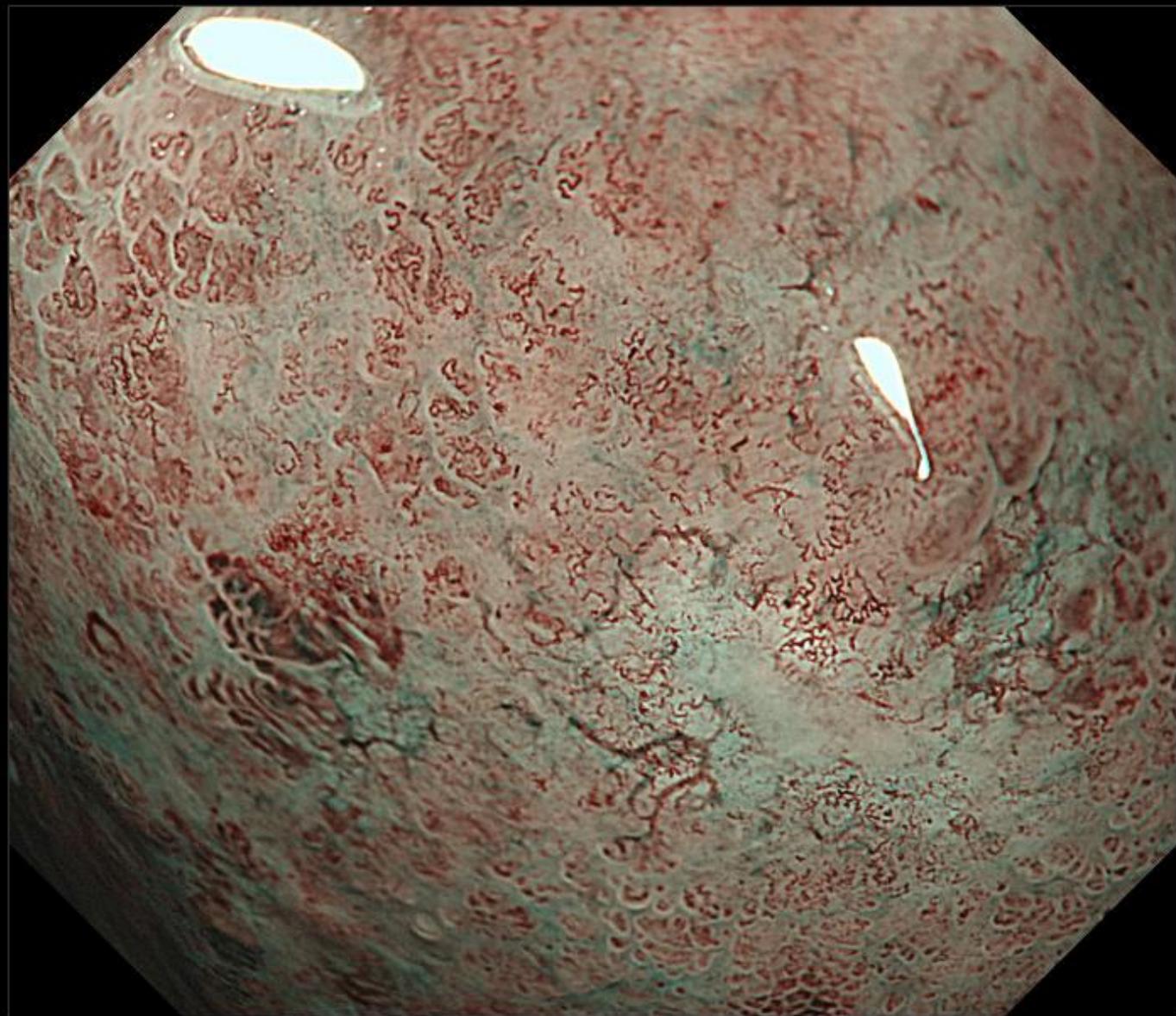

酢酸散布  
(4枚)









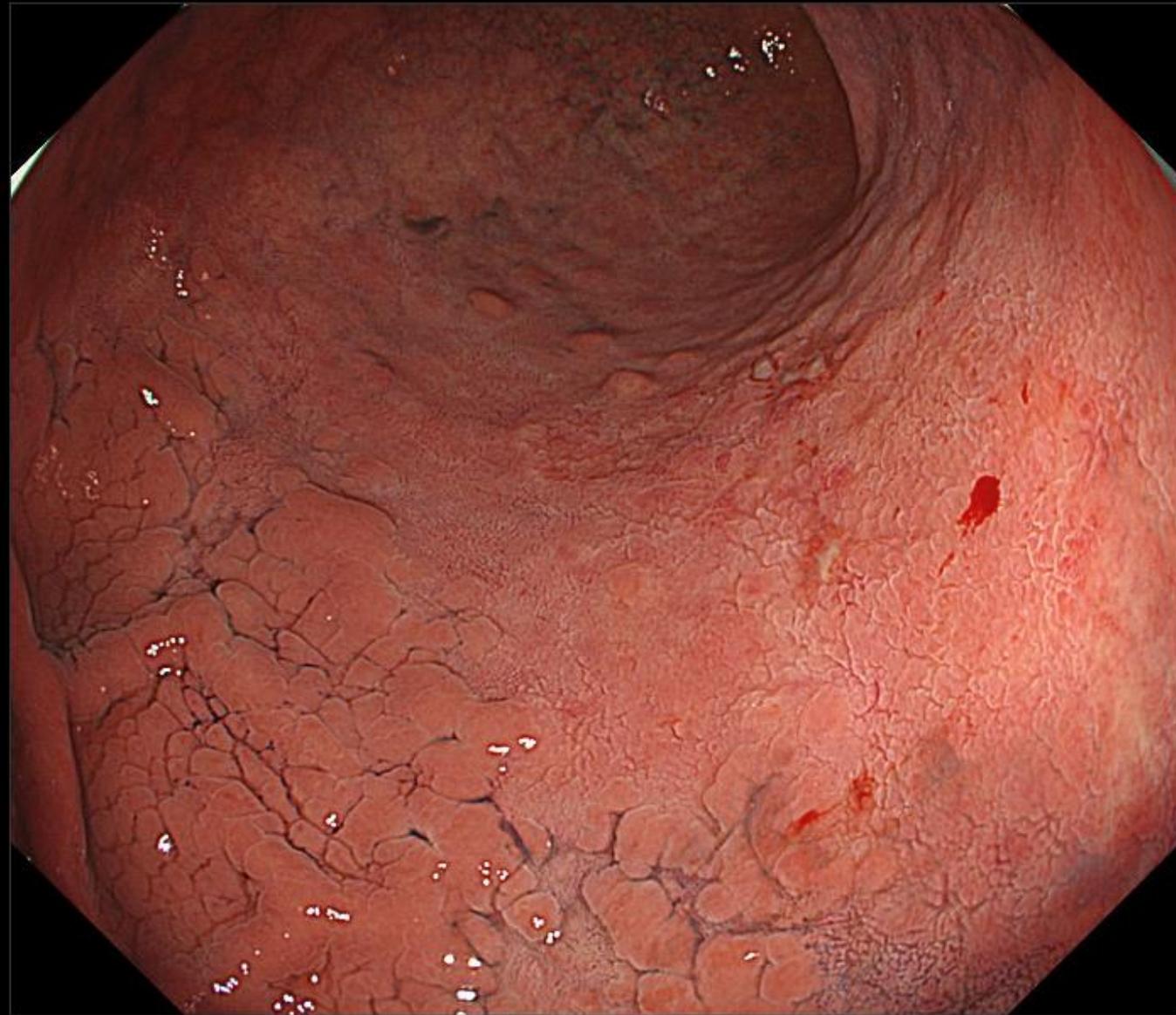

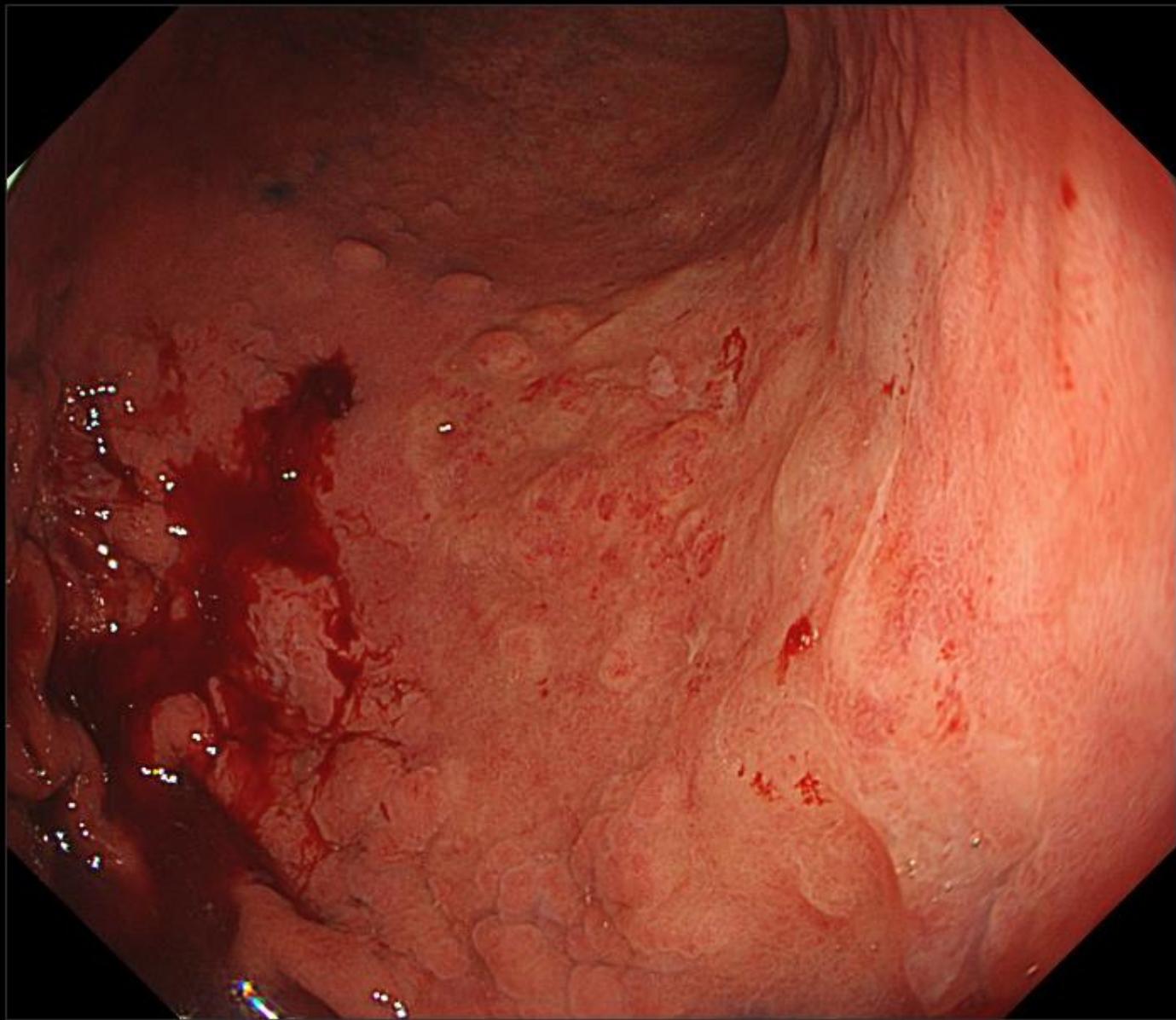

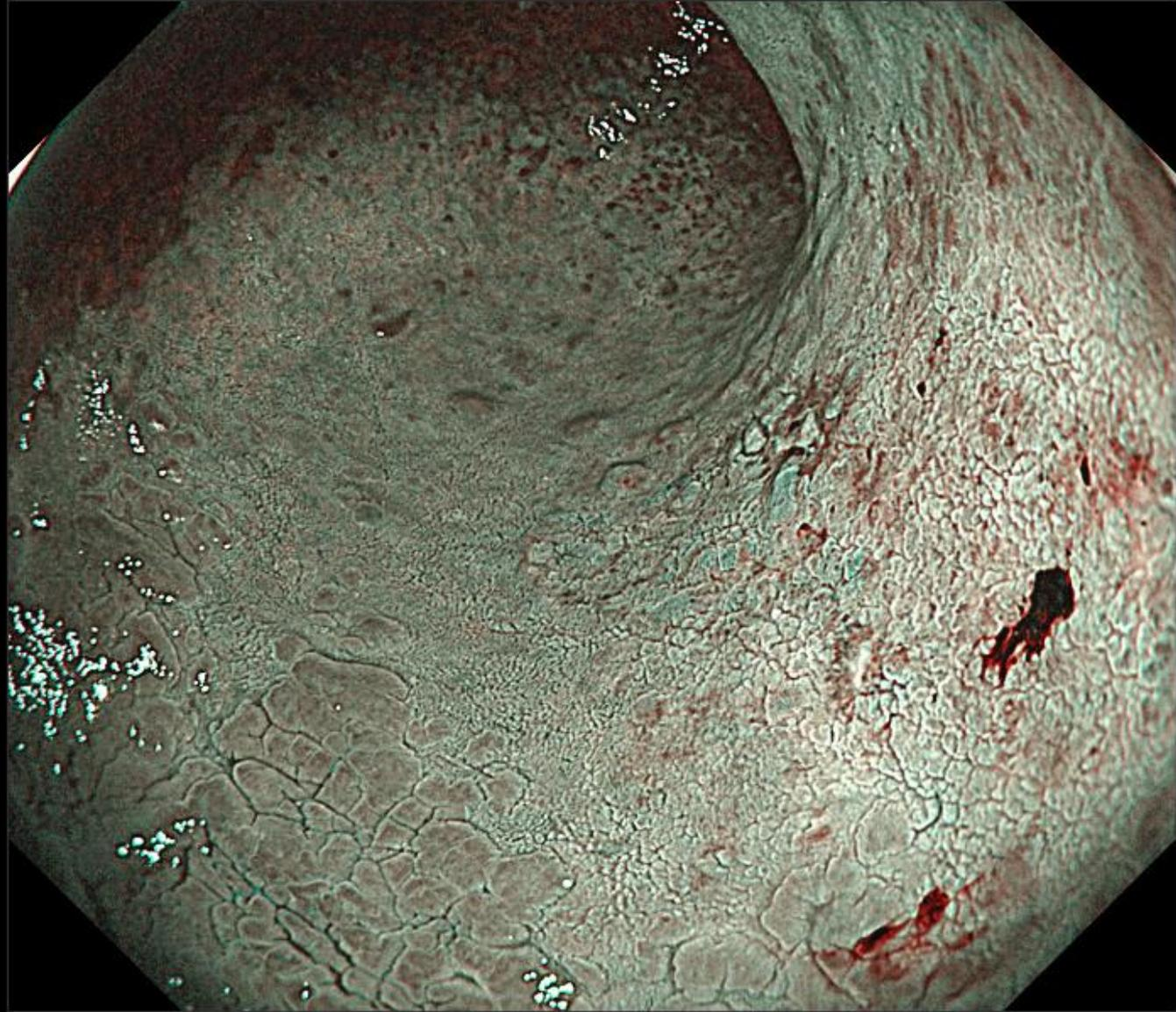

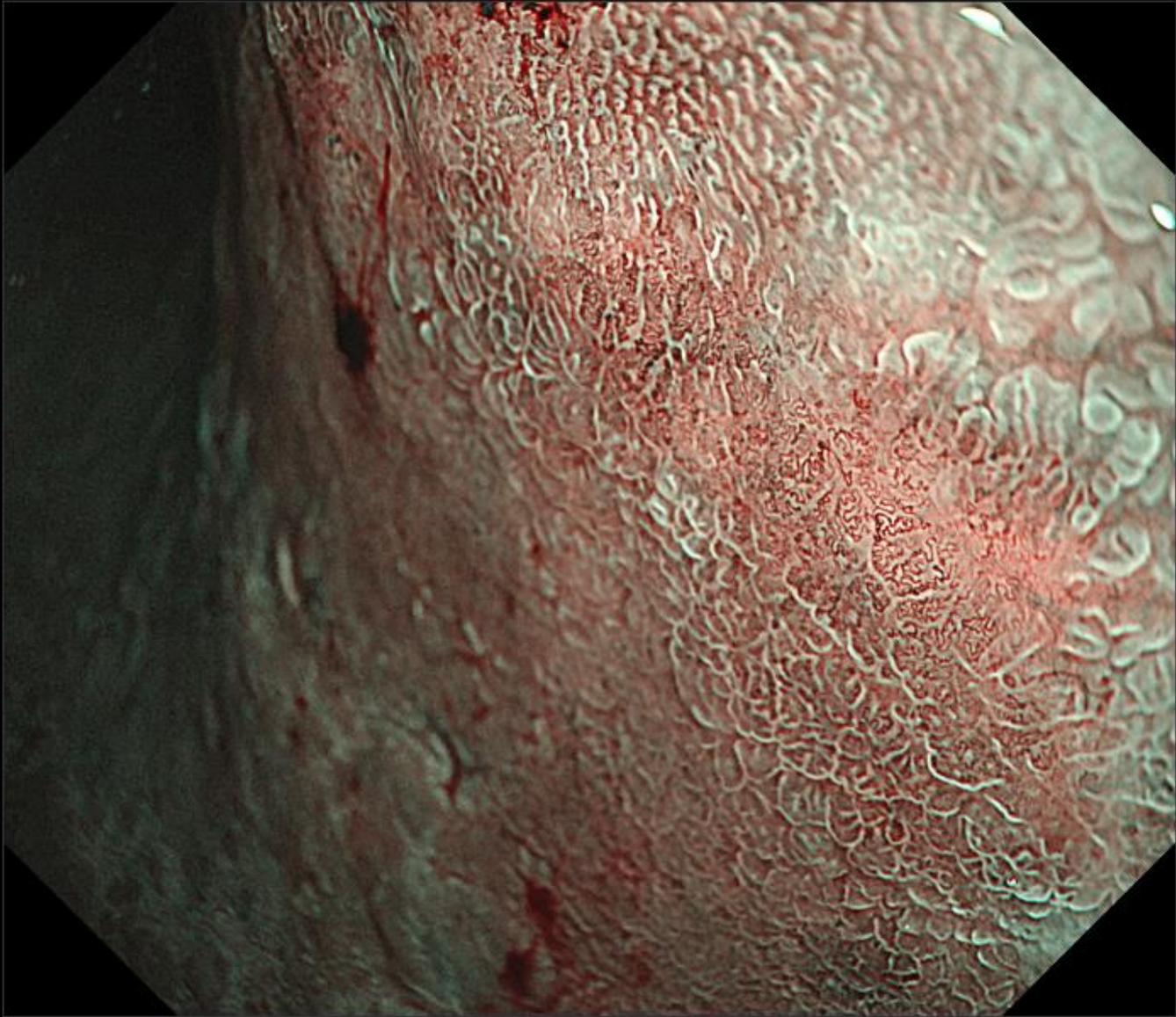

# 内視鏡診断

大きさ：40mm 肉眼型：0-II c, 未分化型

深達度：SM, UL1,

NBI観察：DL+,

微小血管構造：irregular, corkscrew pattern

表面微細構造：absent

→生検でpor/sigが検出

標準治療は外科的切除だが、

本人希望強くESDを実施する方針

ESD

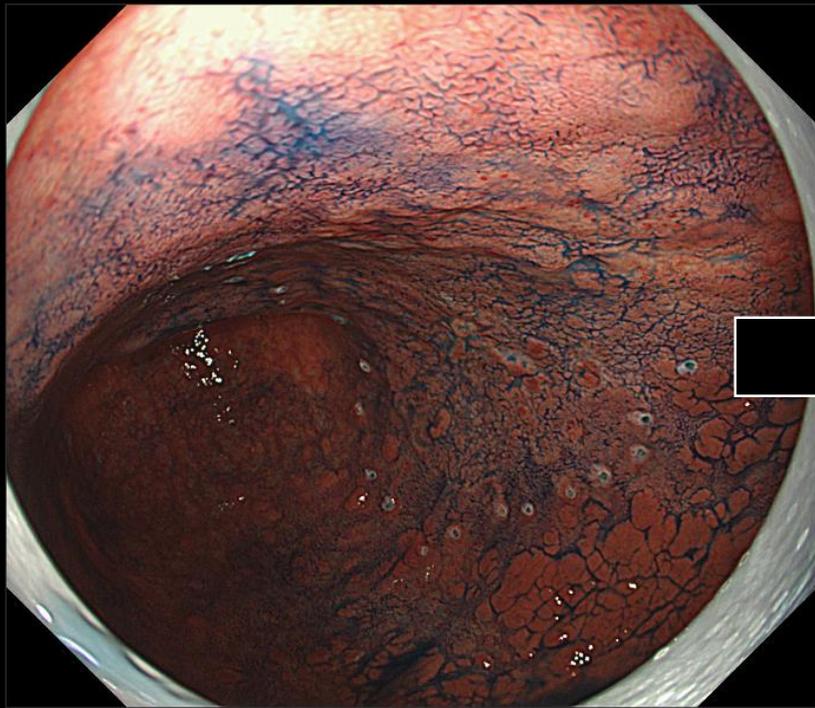

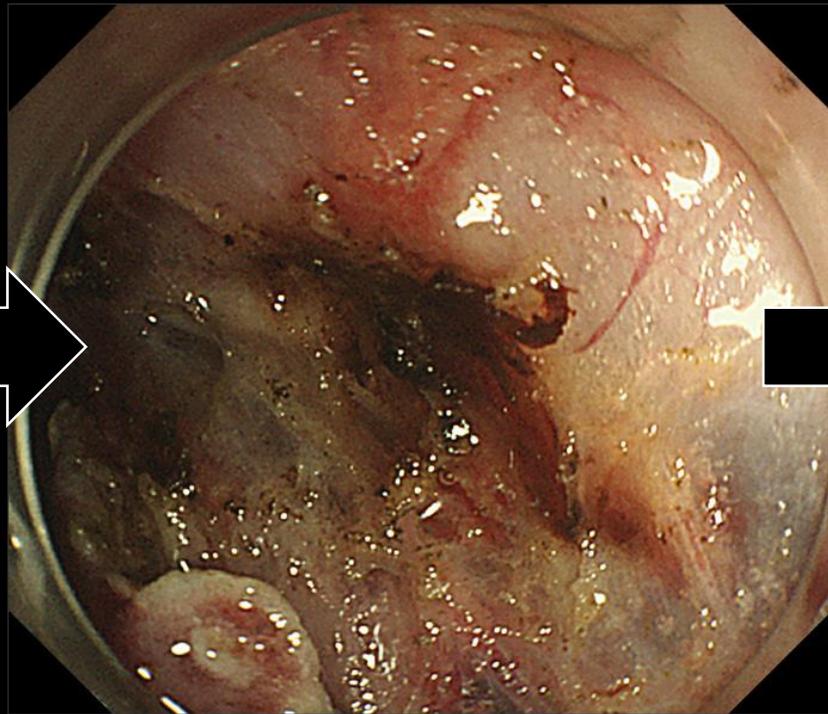

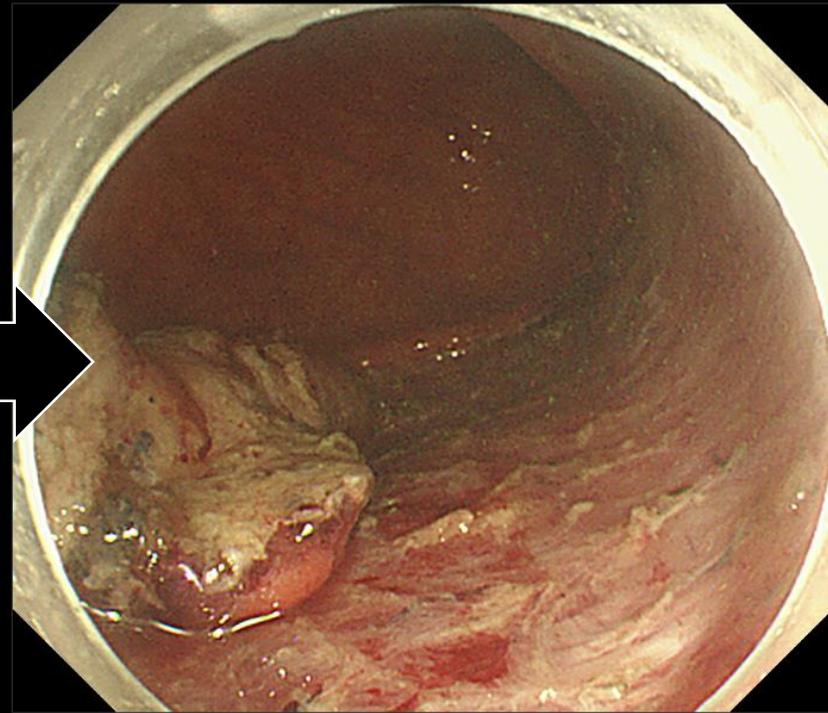

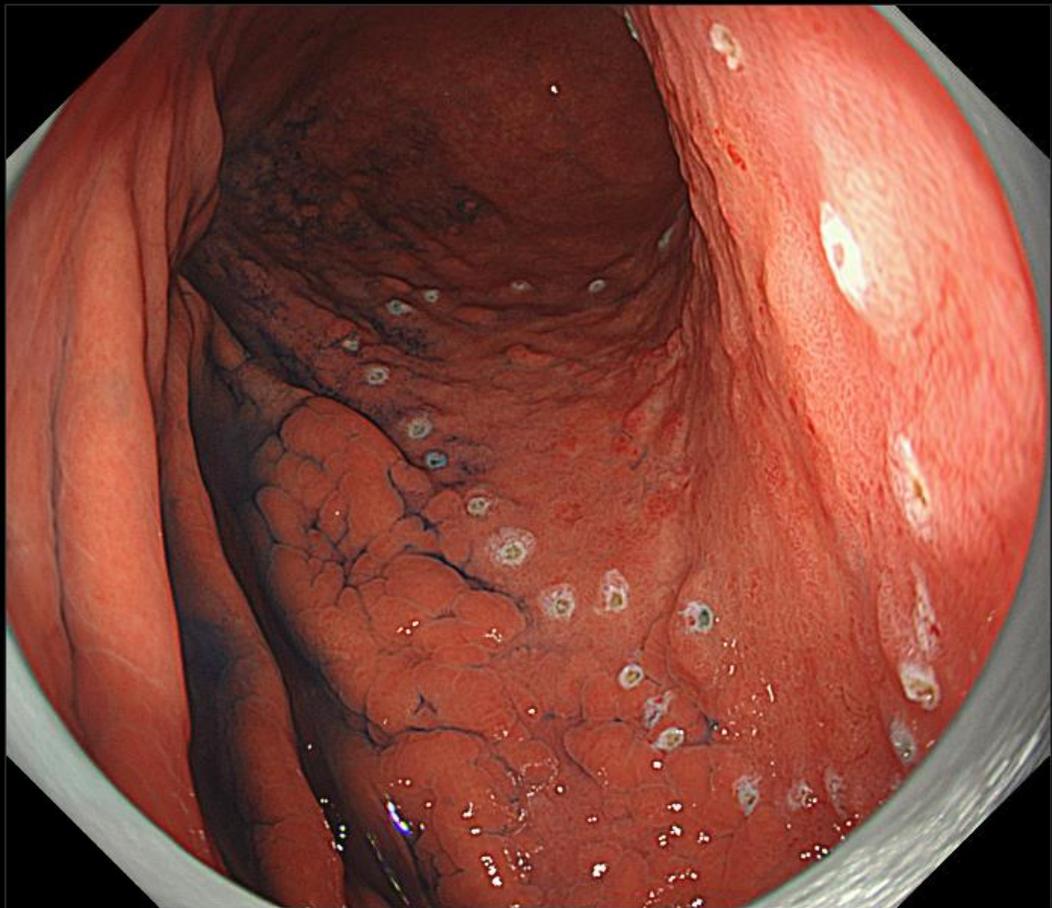

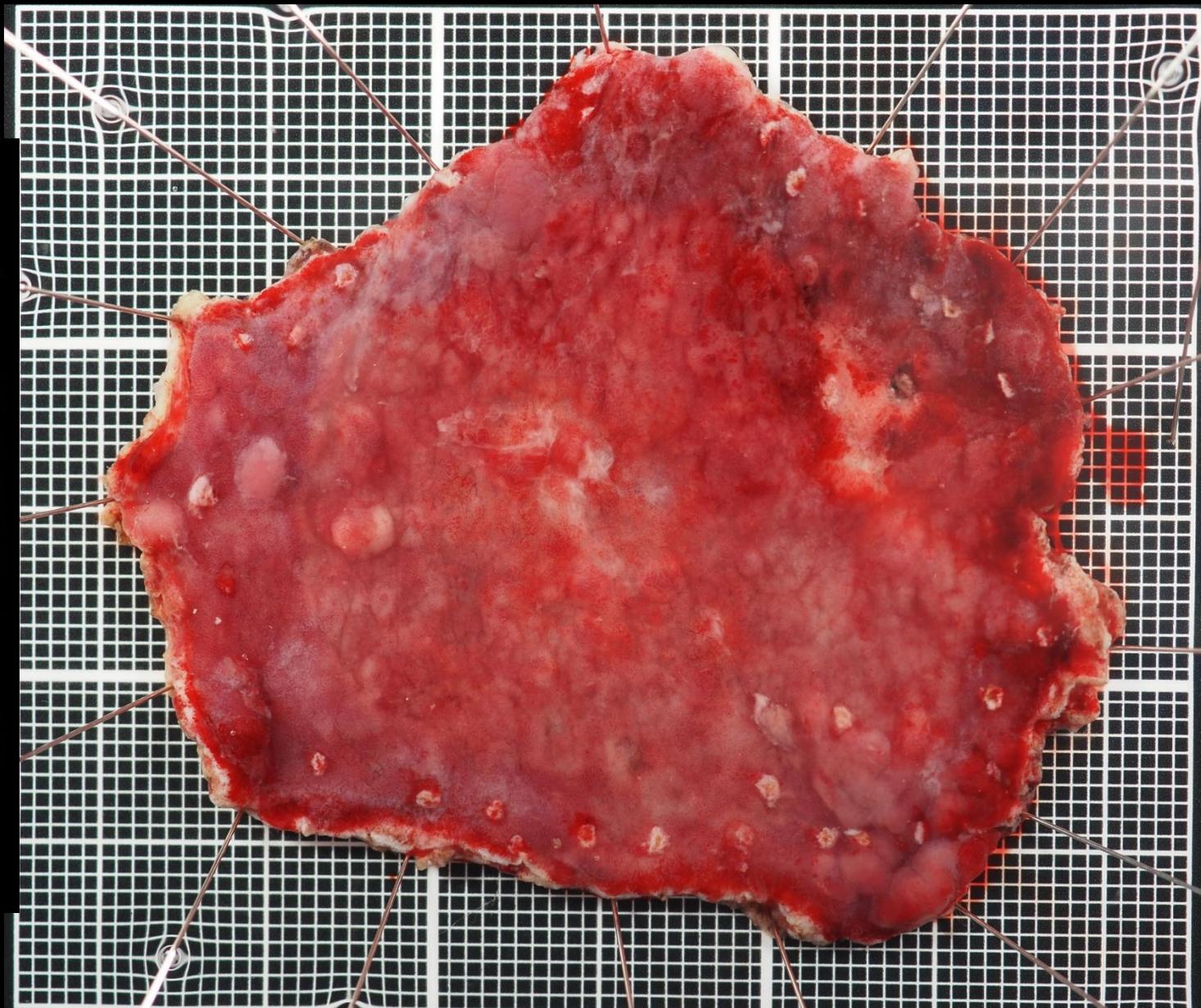

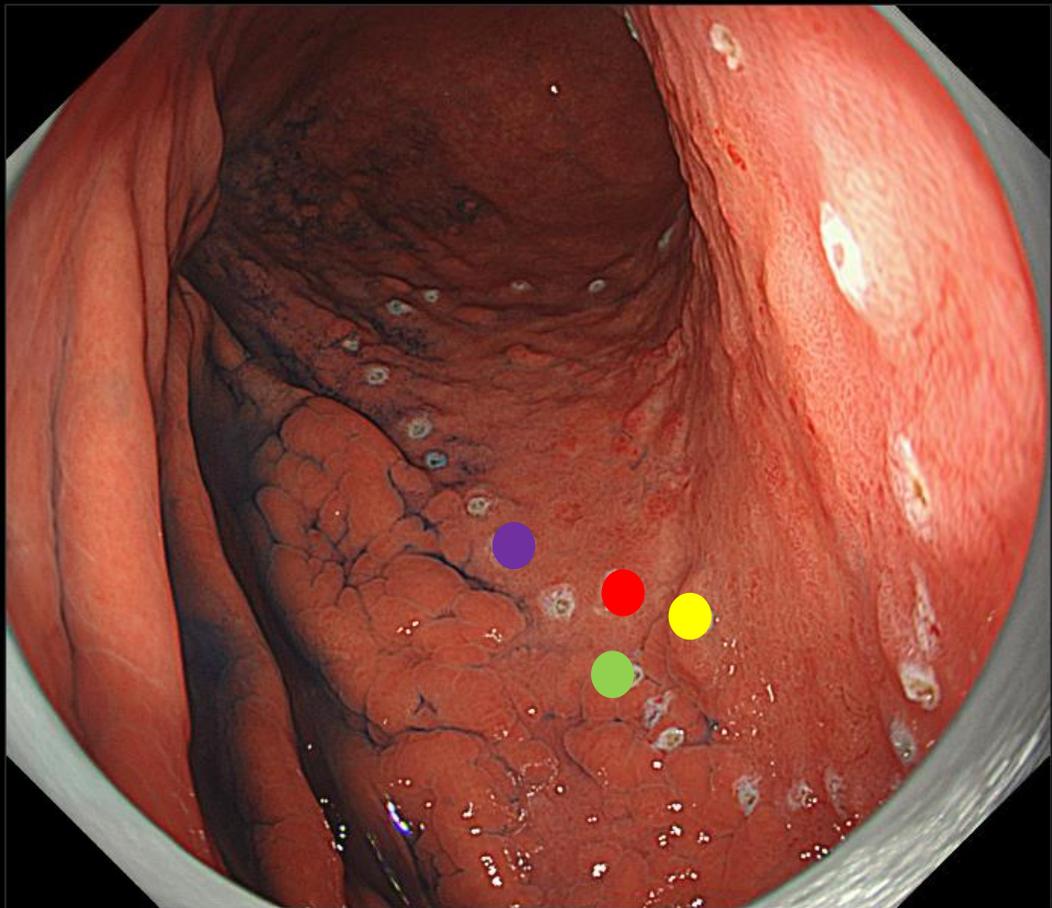

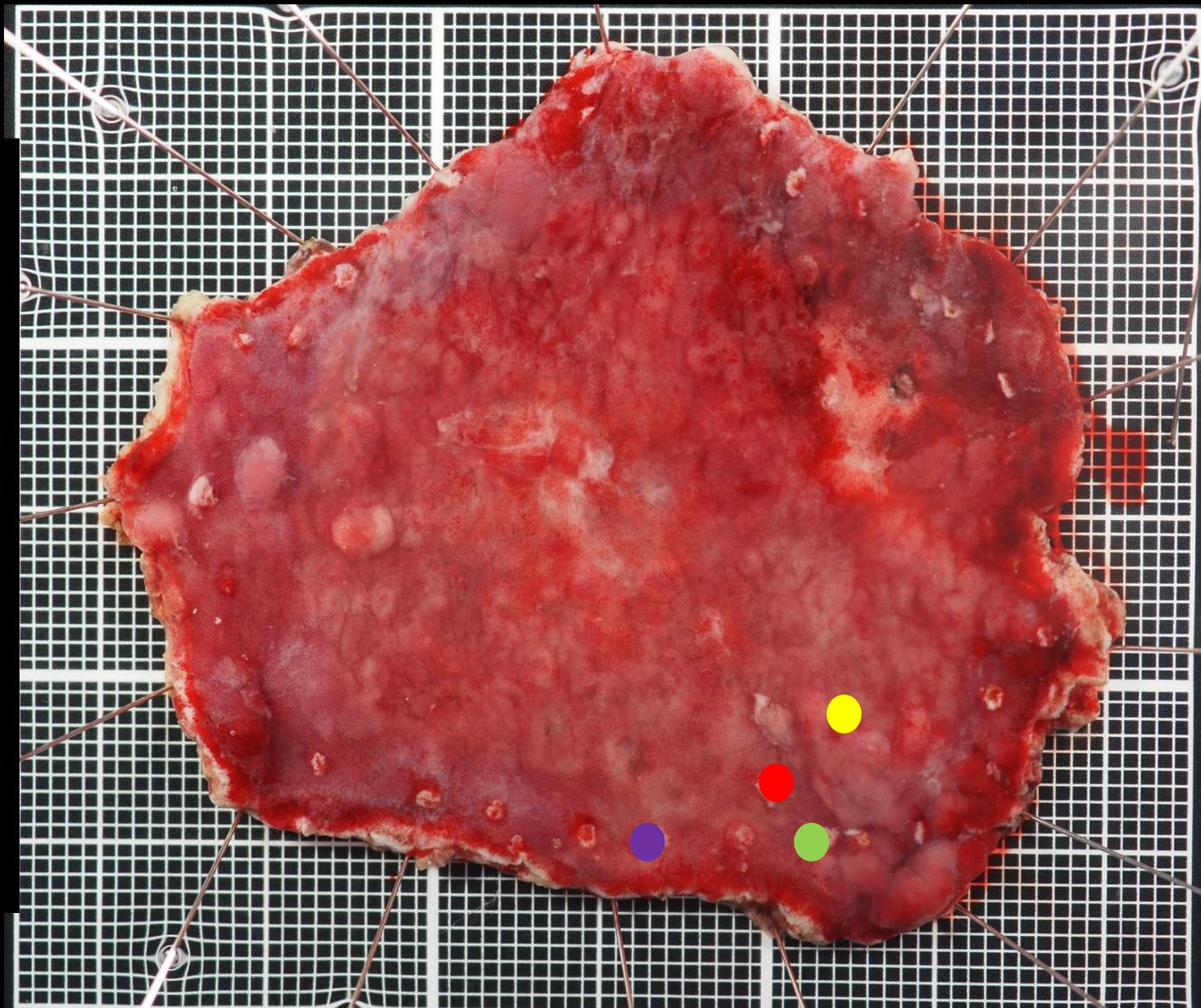

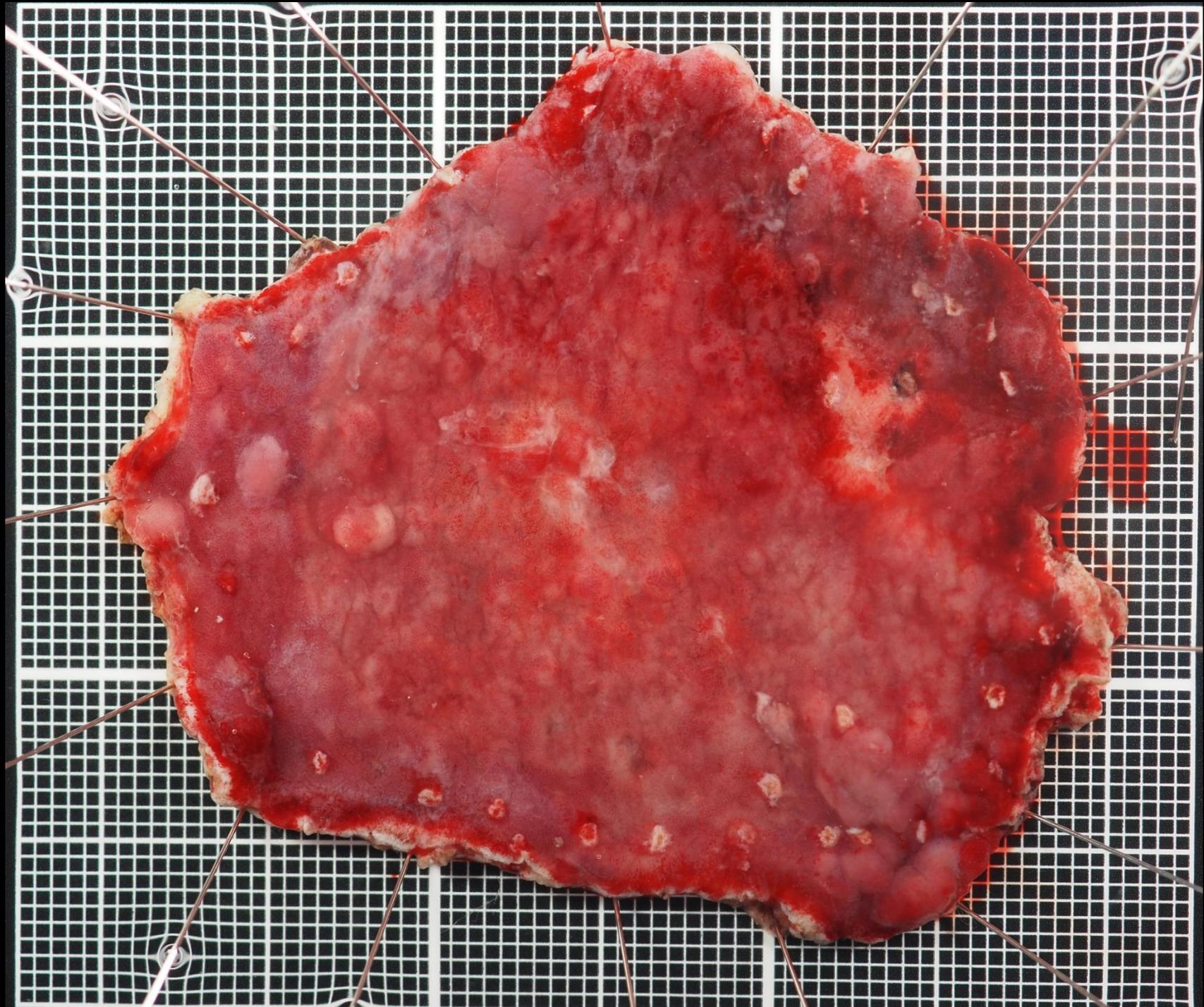

口側



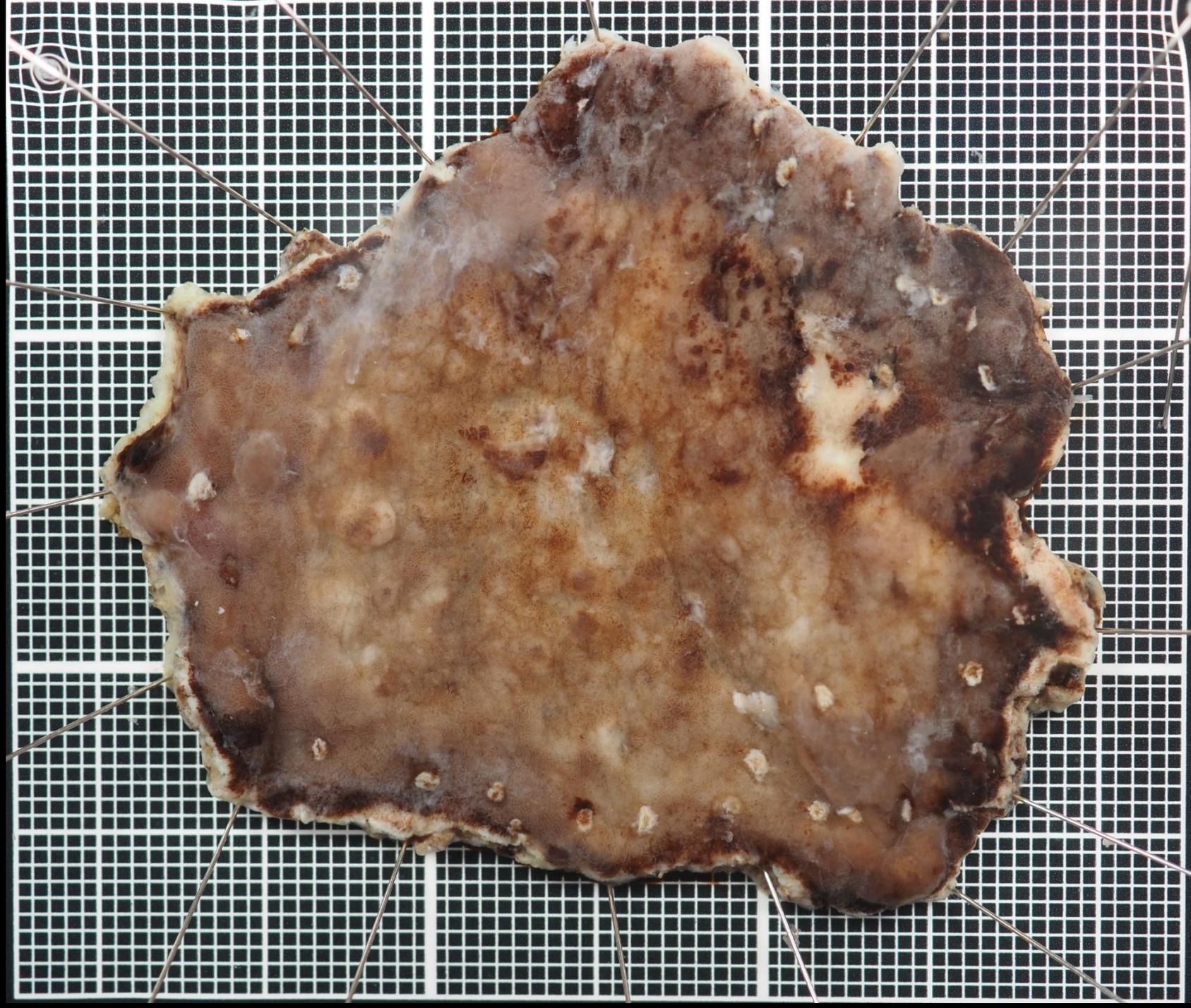

口側



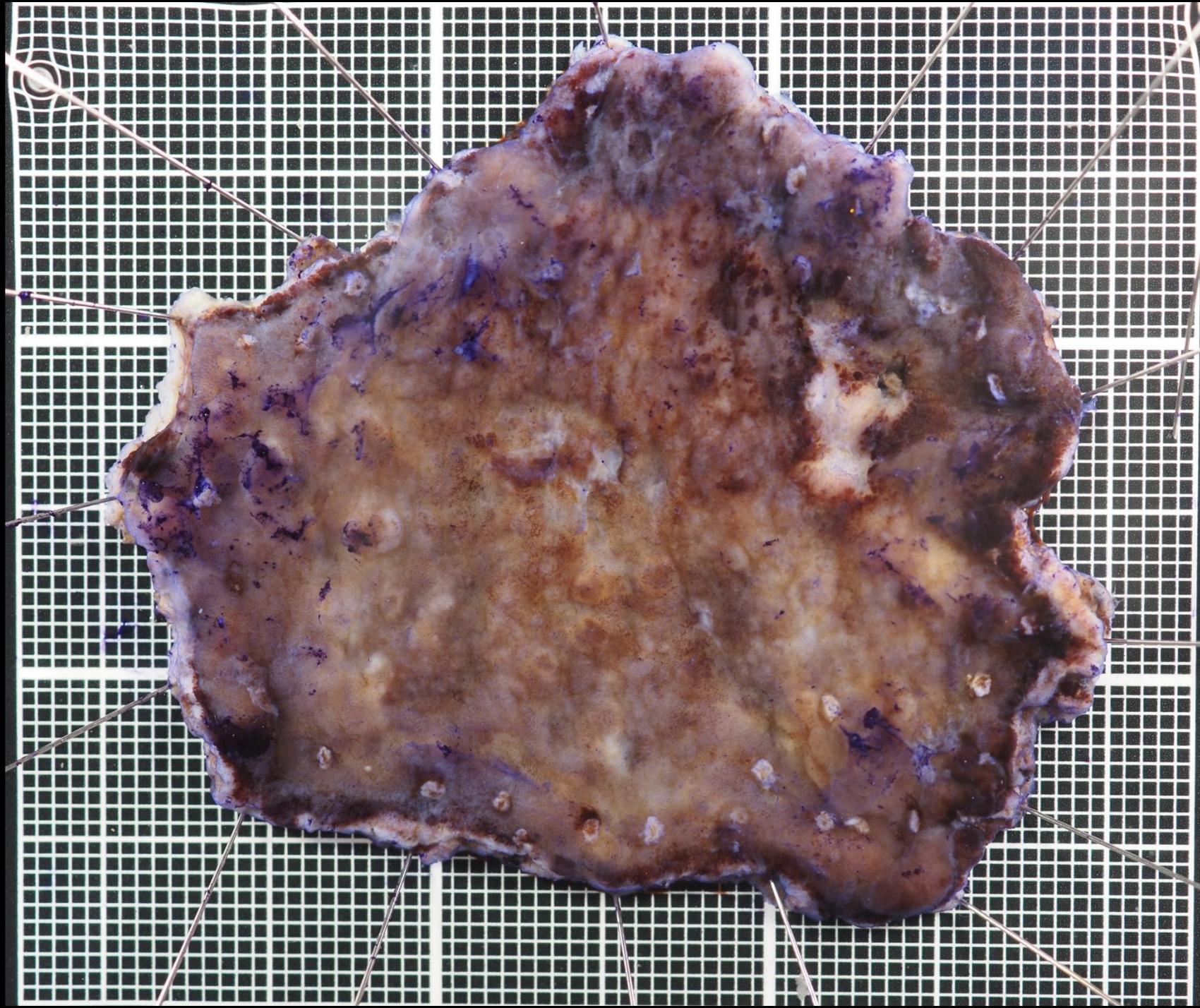

口側



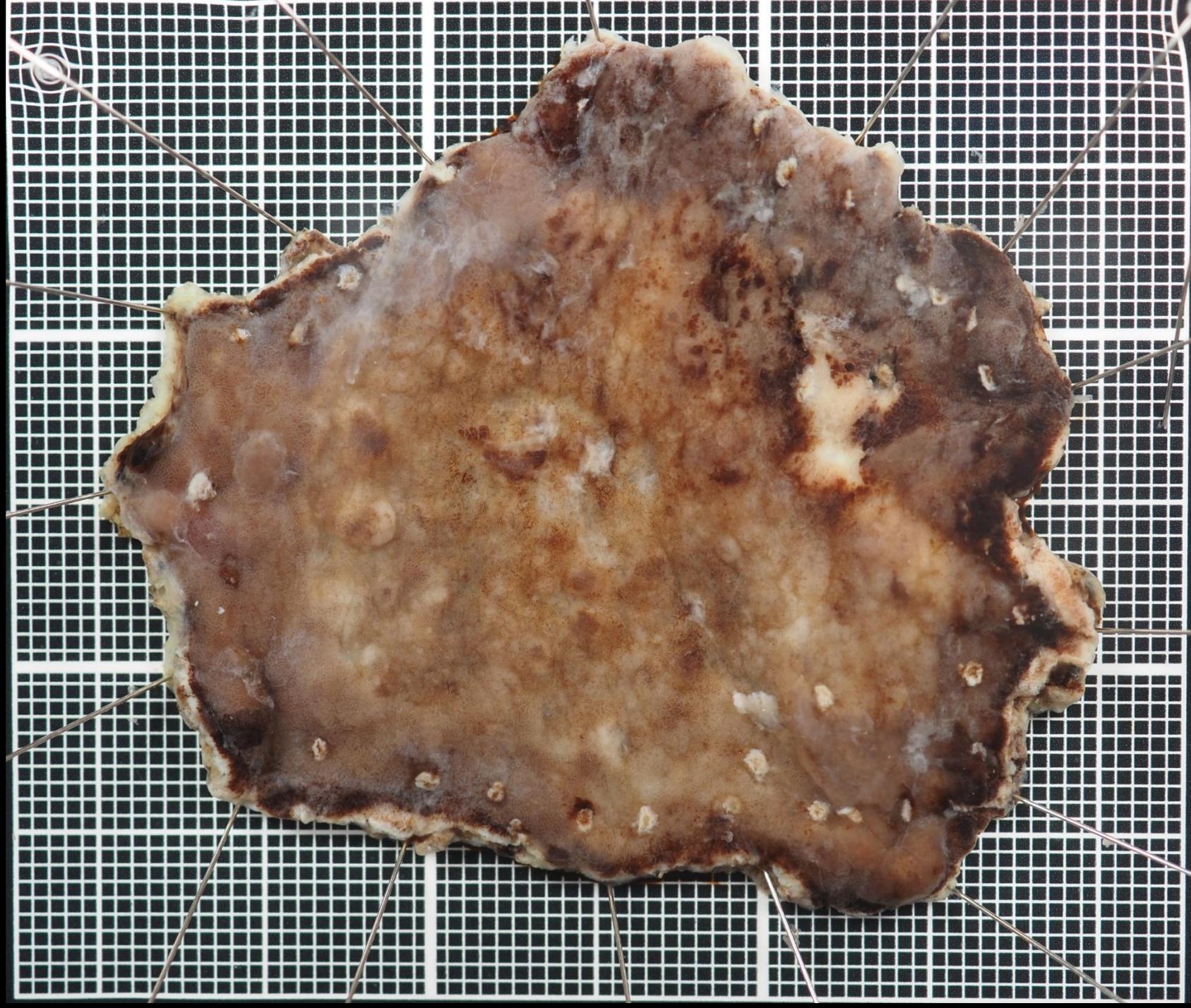

口側



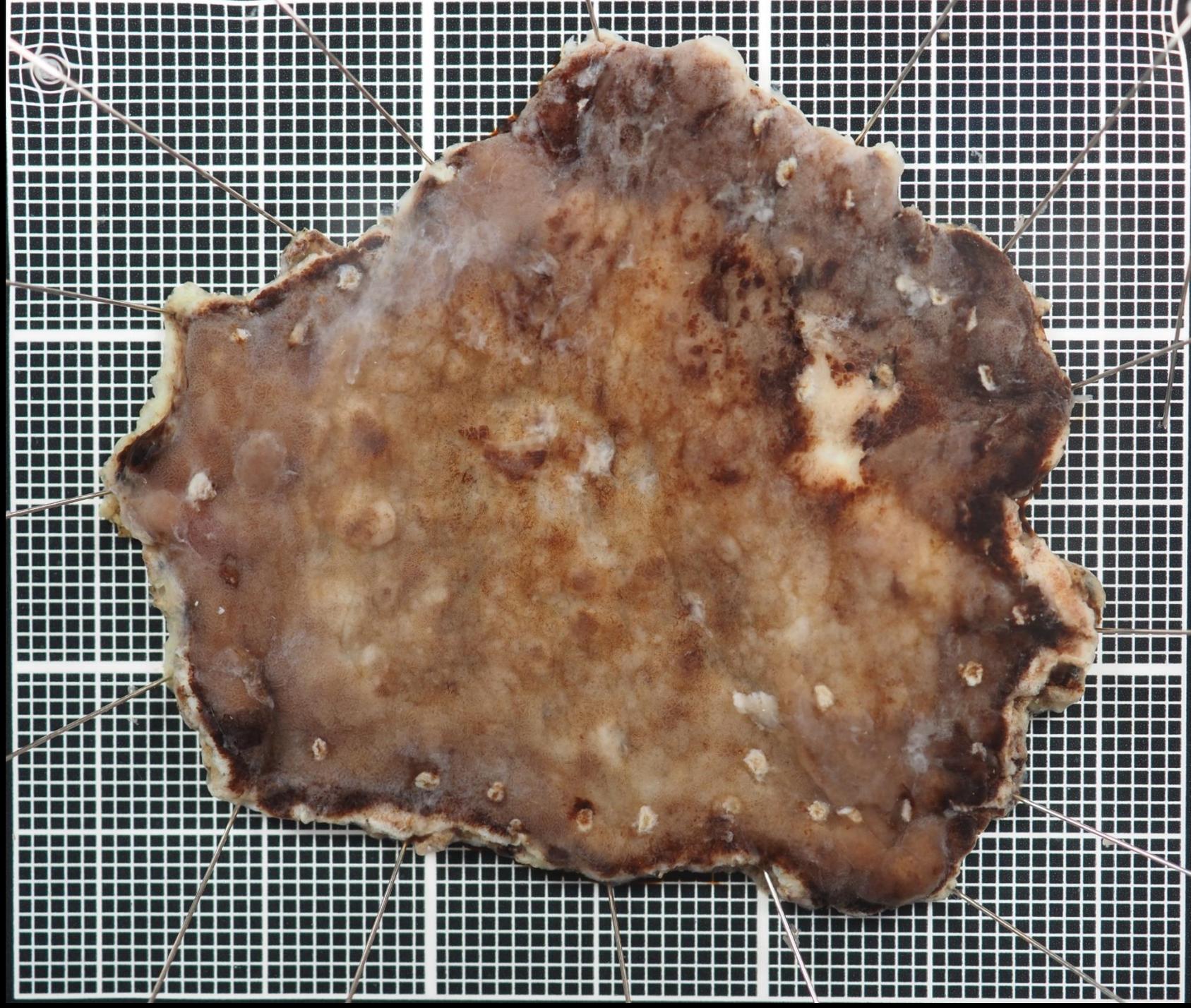

口側



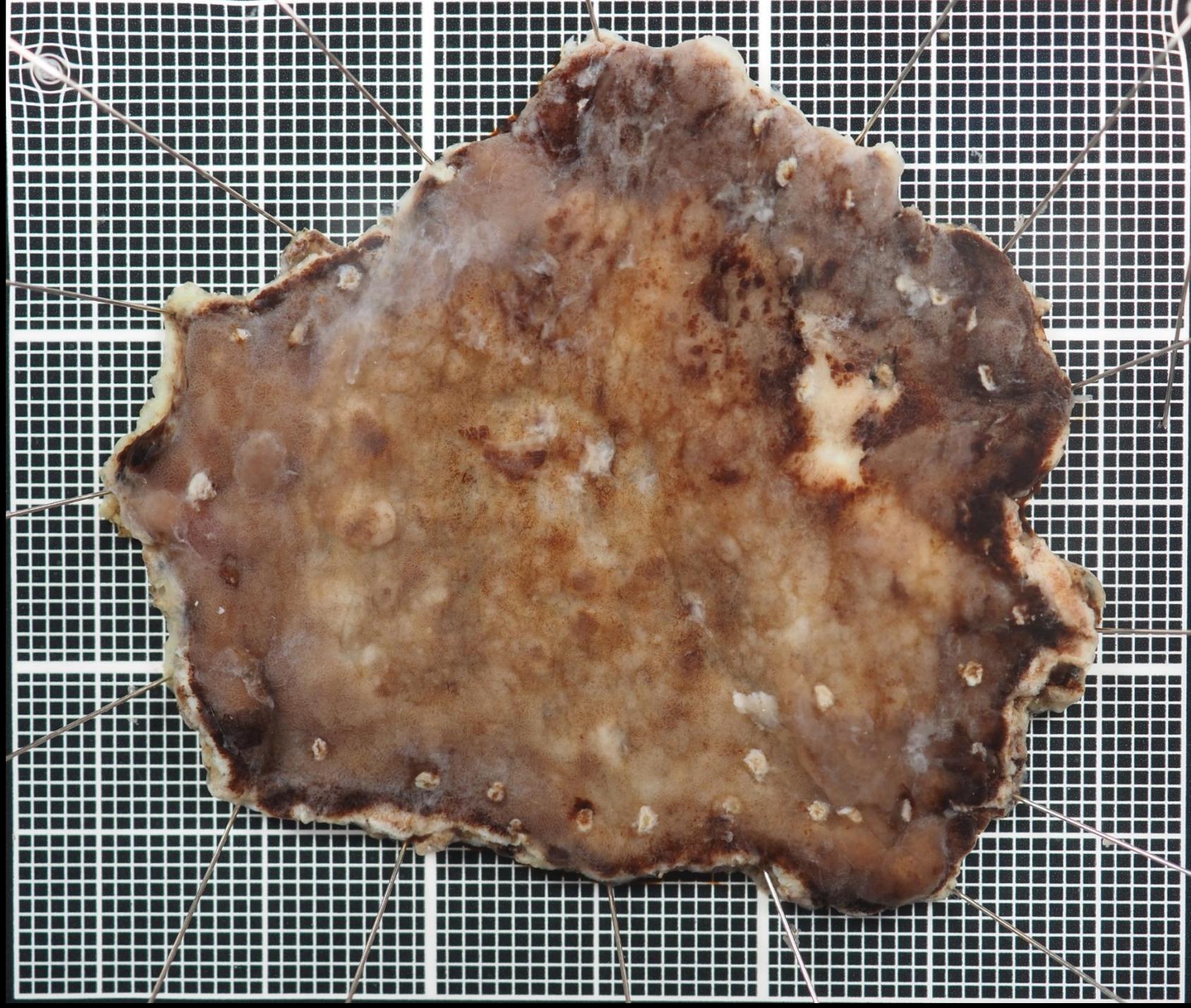

口側



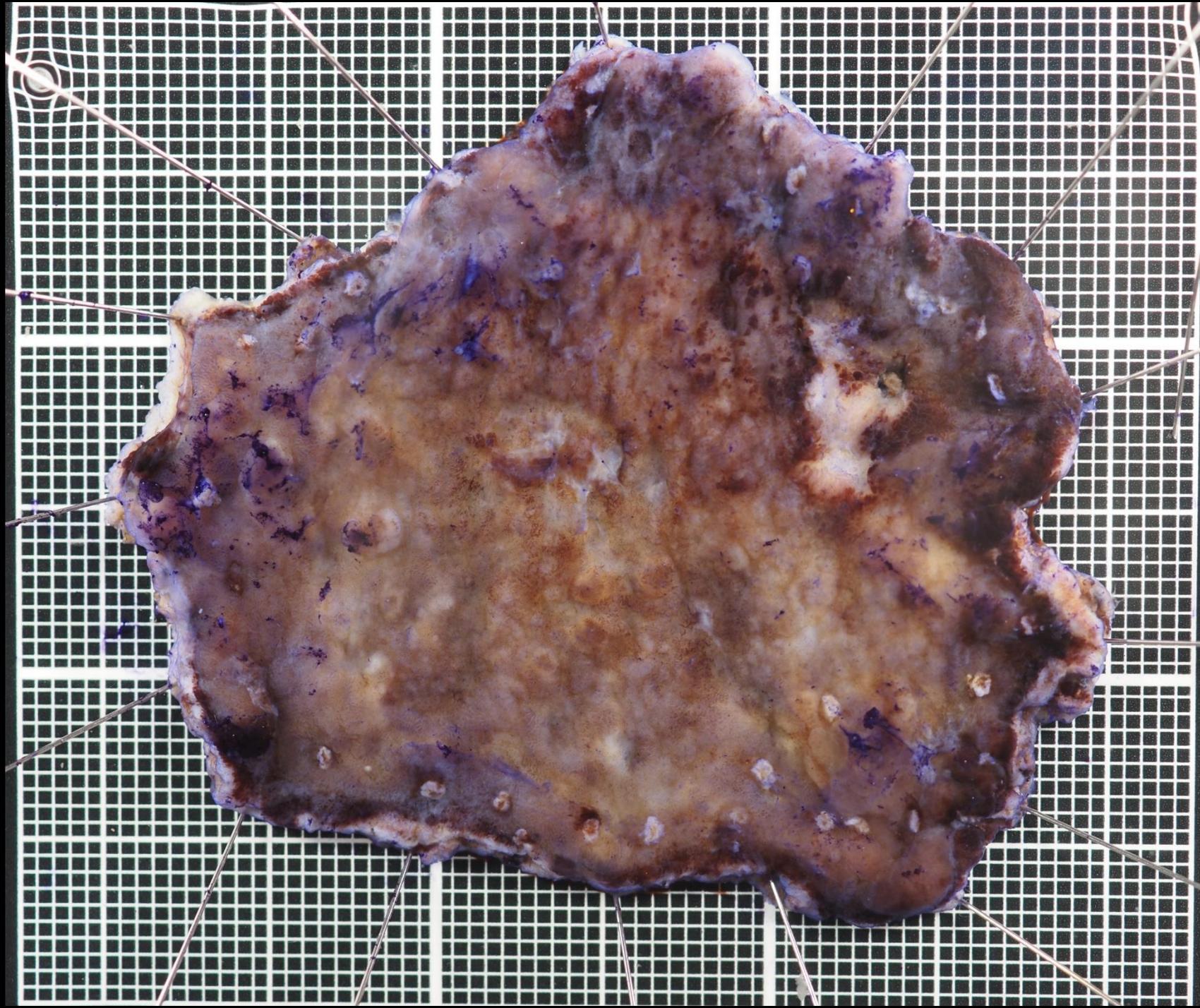

口側



口側

16

1



口側

16

1



口側

口側

16

1

Key Slice



口側



16

6



口側

6



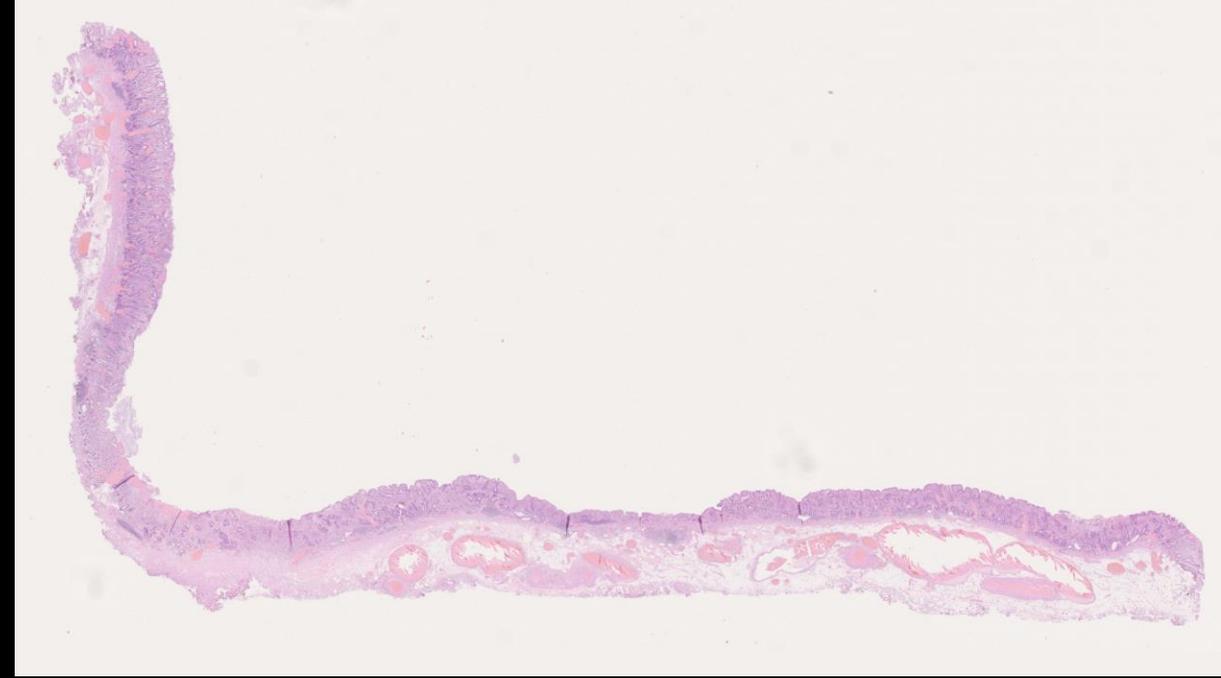

6



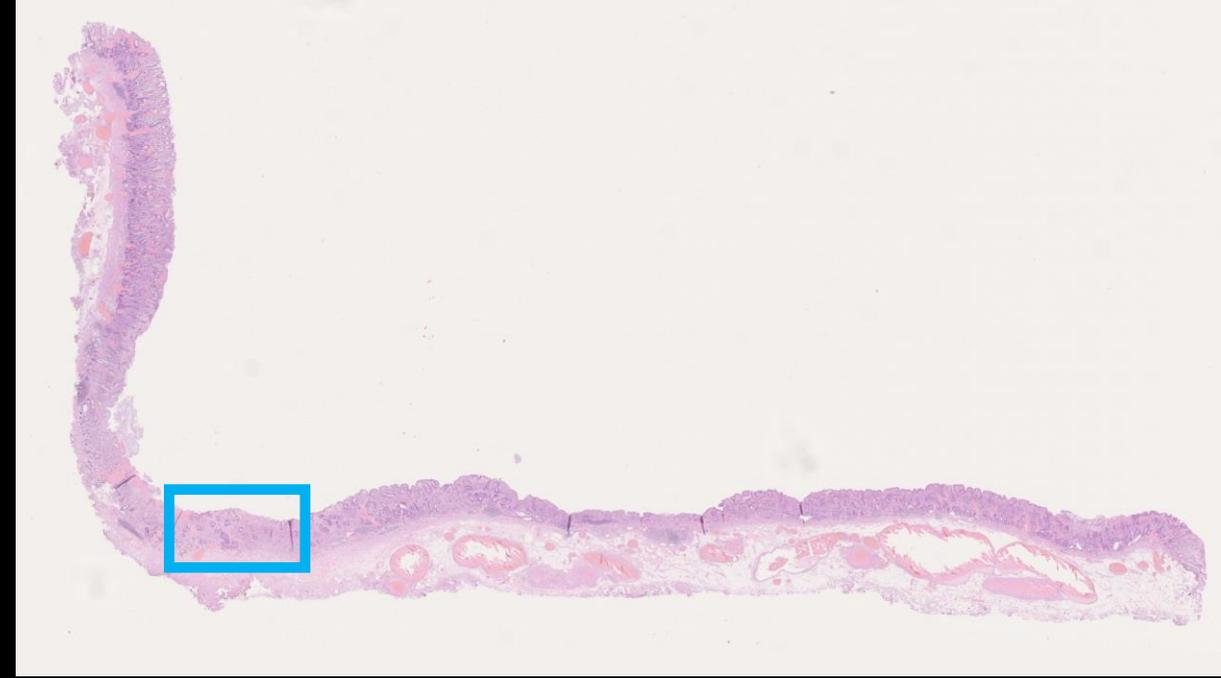

6



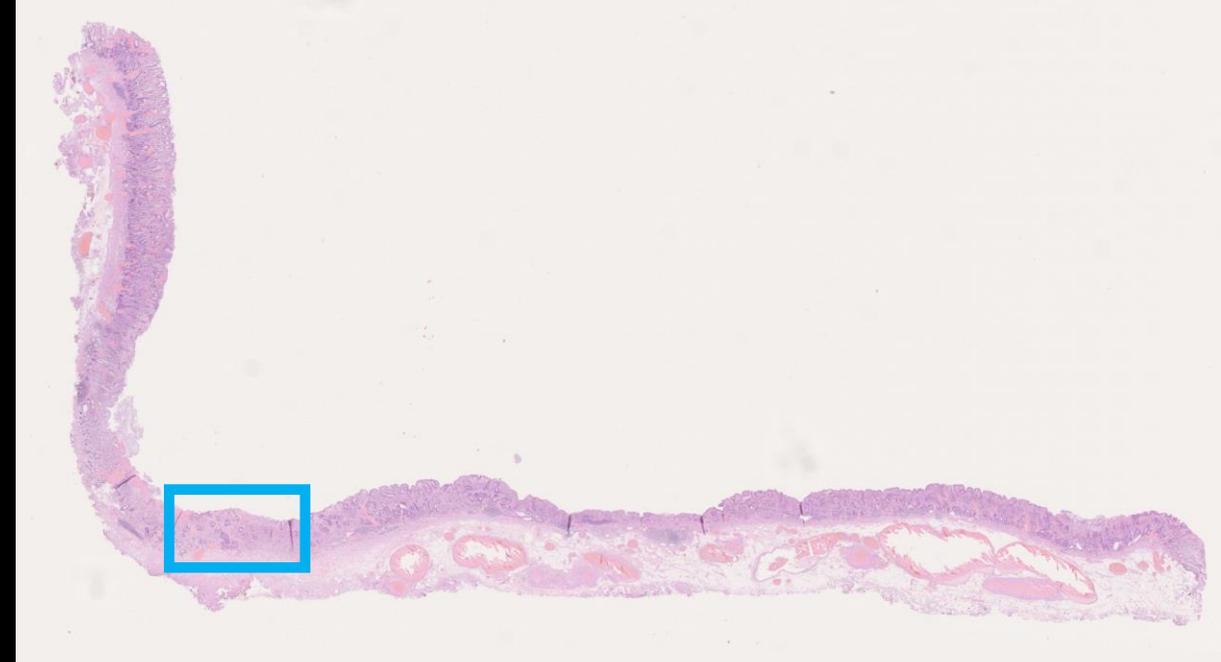

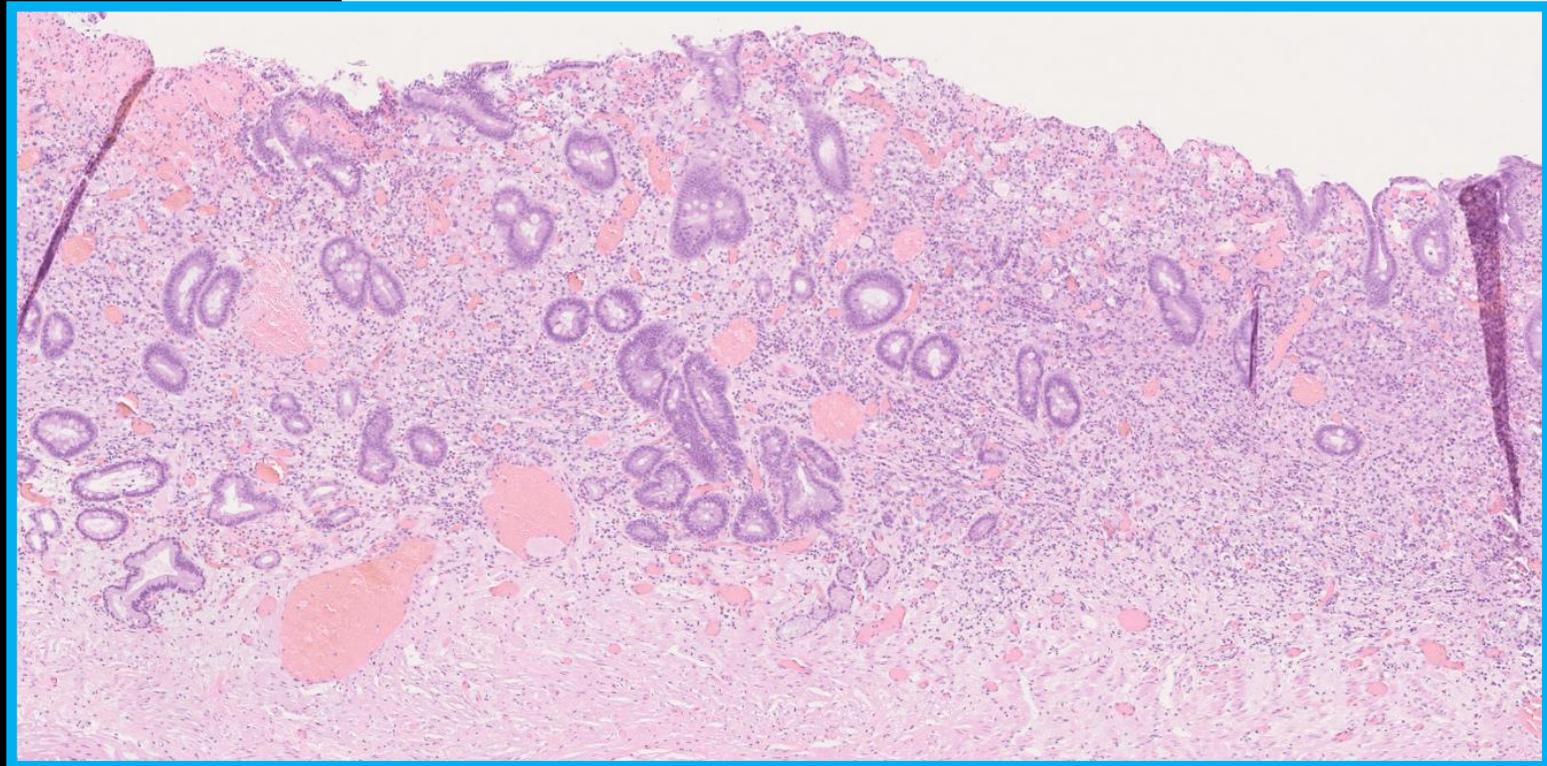

6

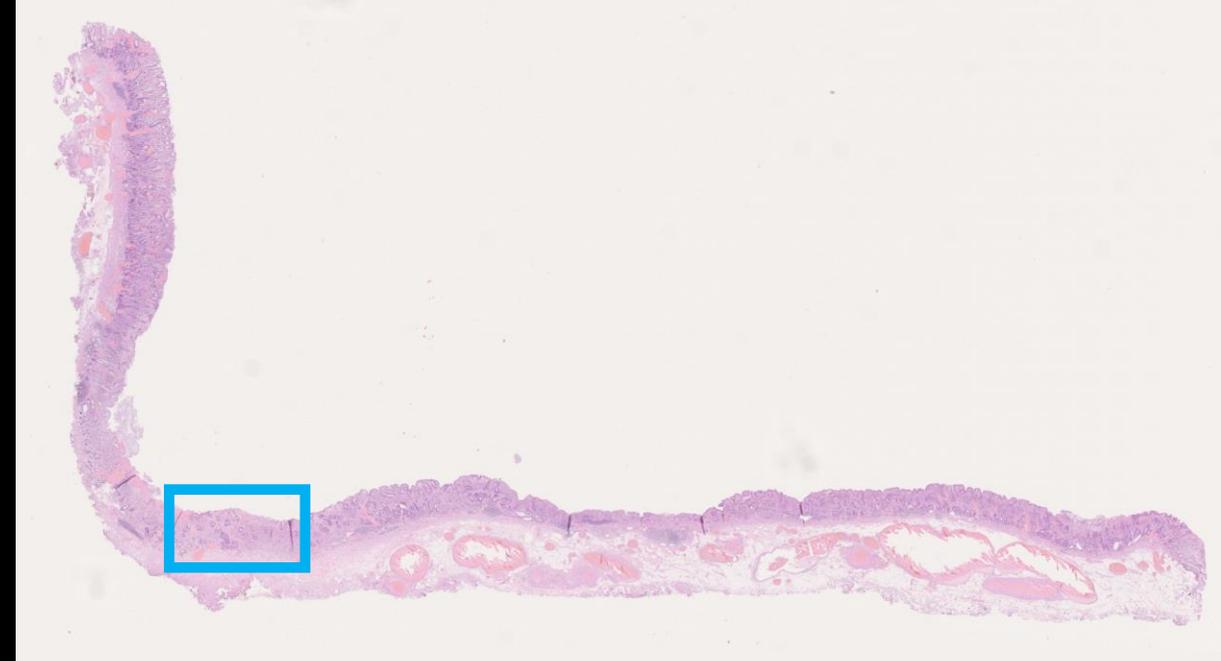

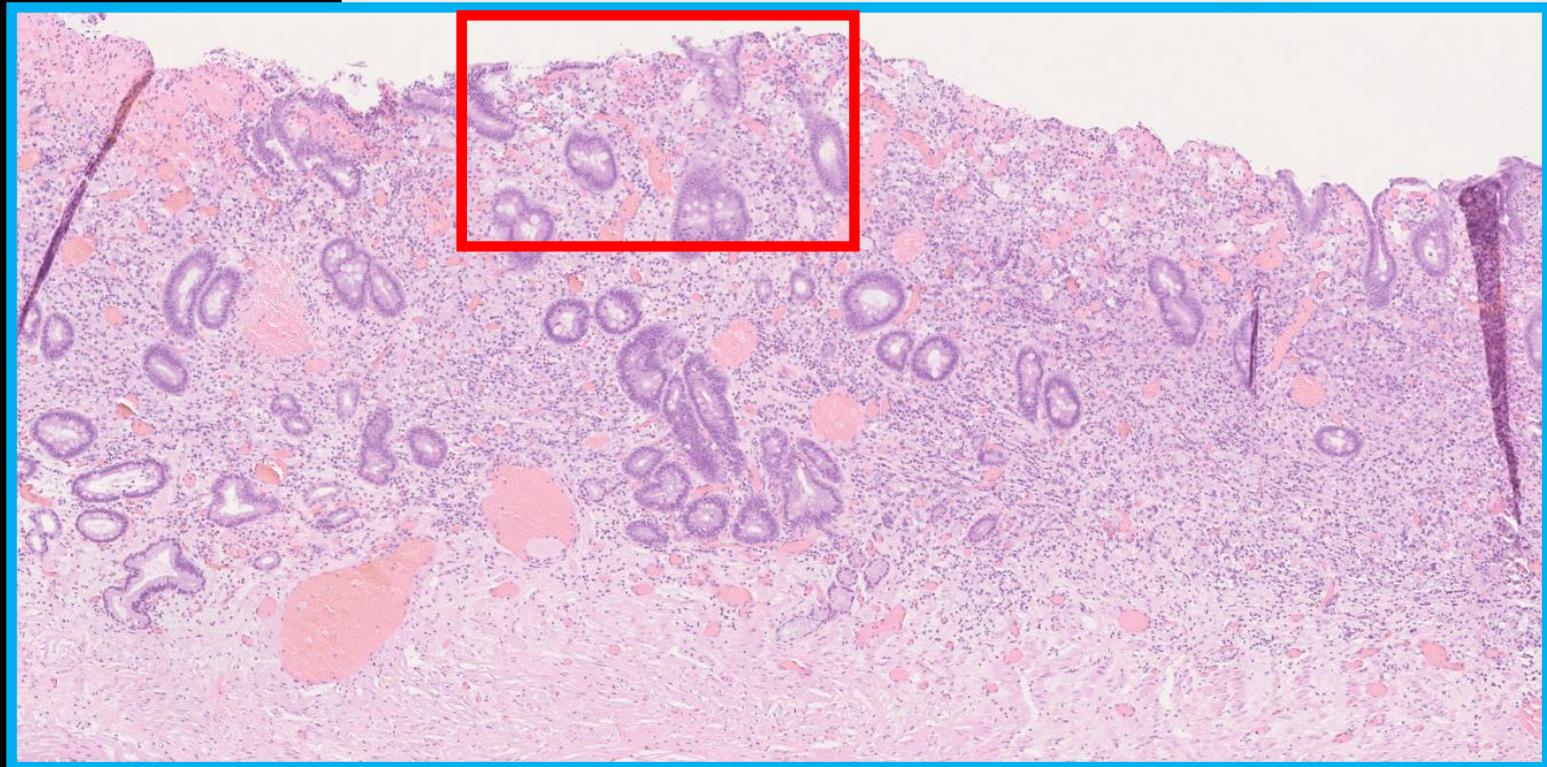

6



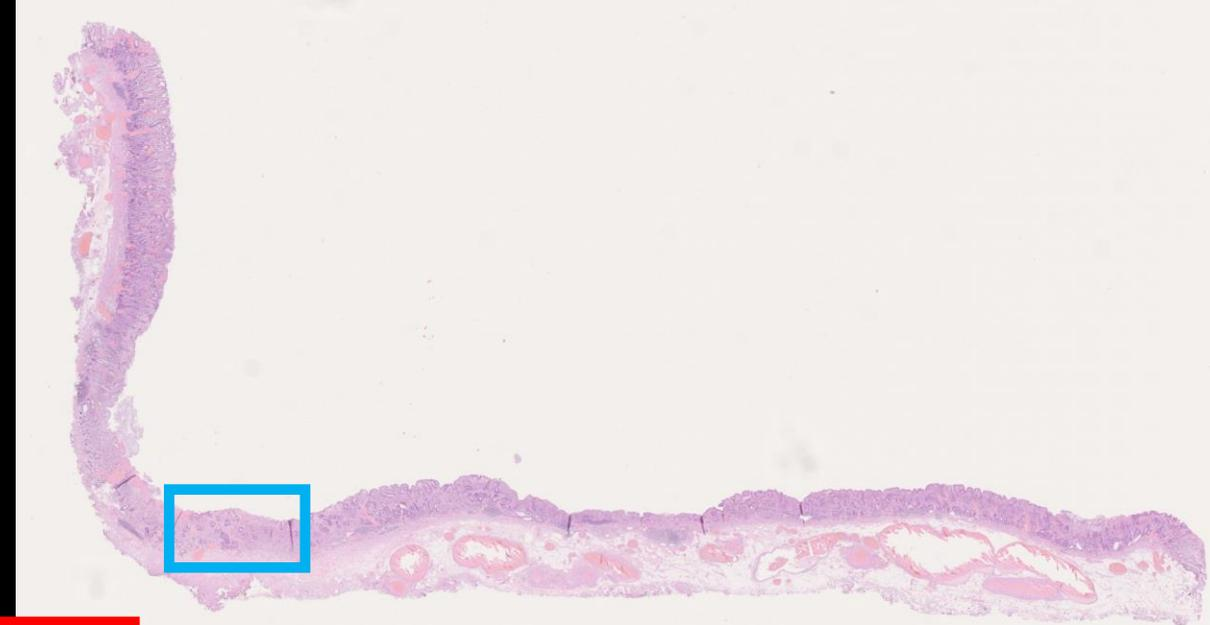

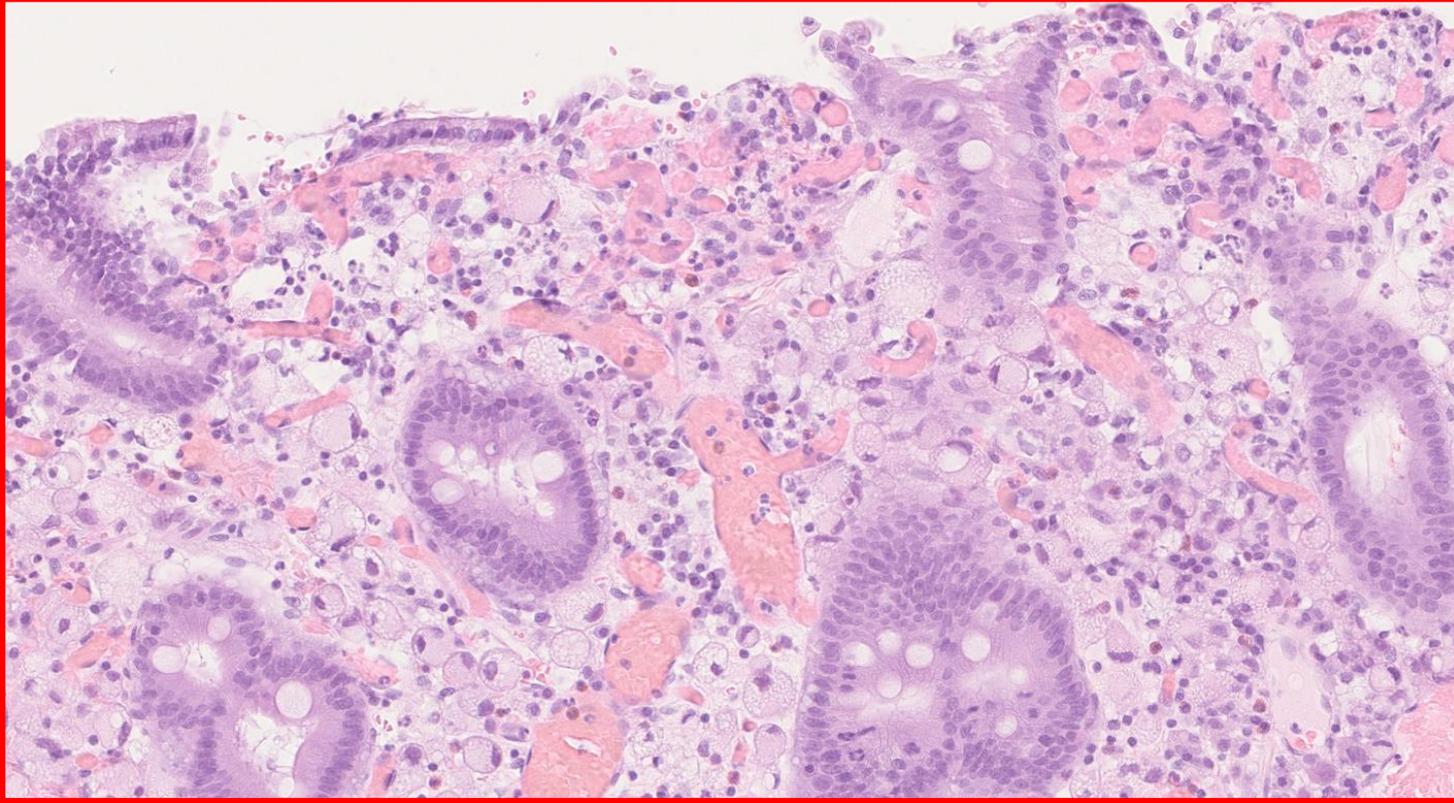

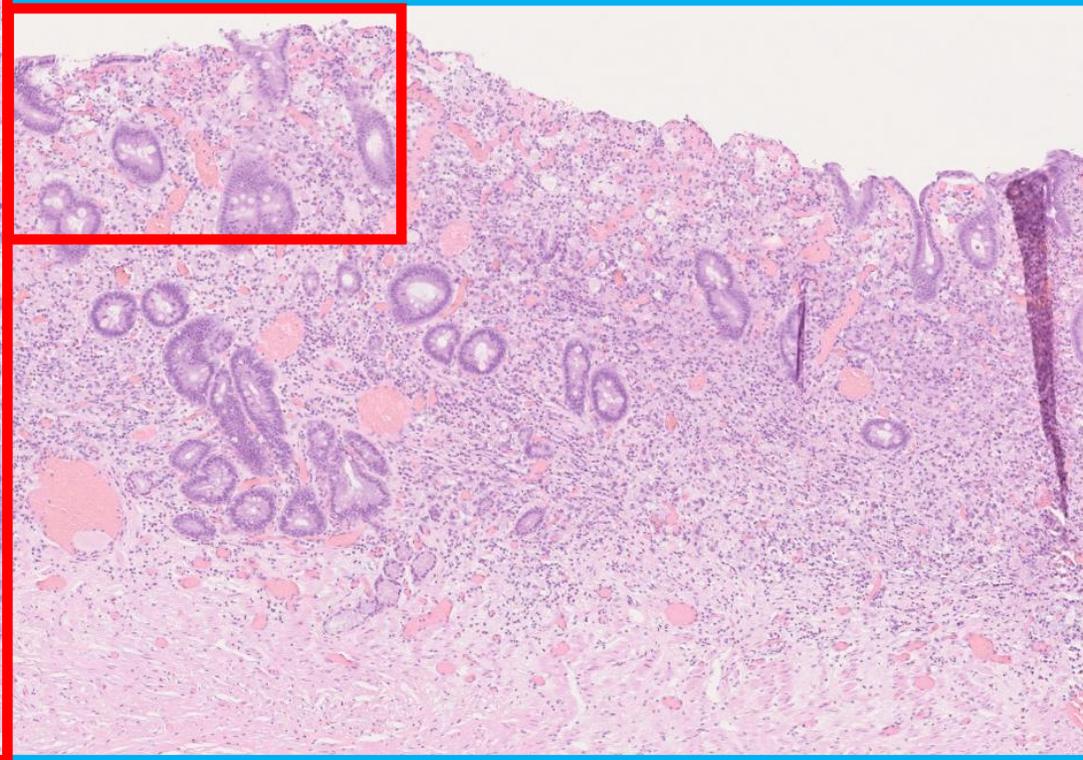

6

AE1/AE3



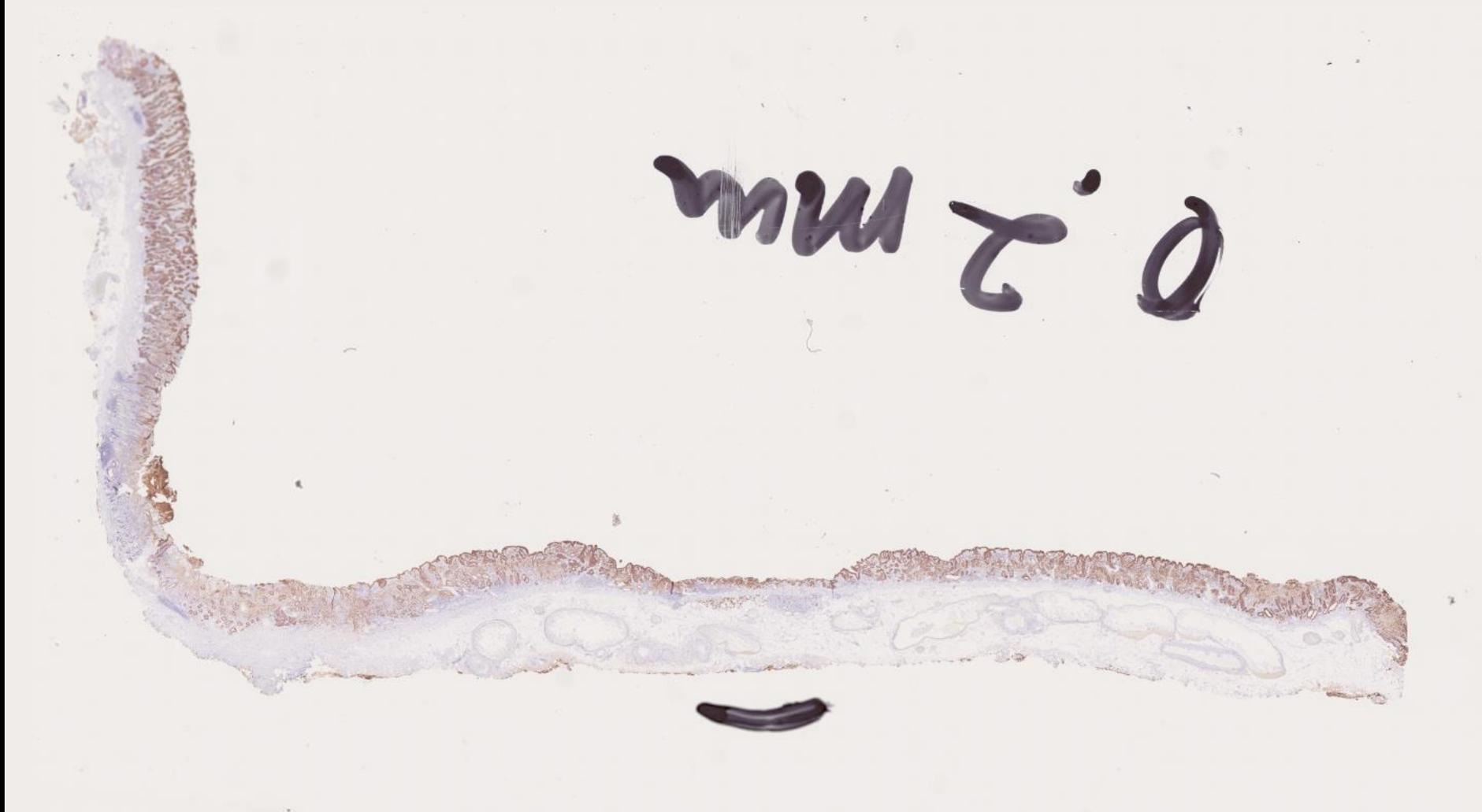

6

AE1/AE3

6

AE1/AE3

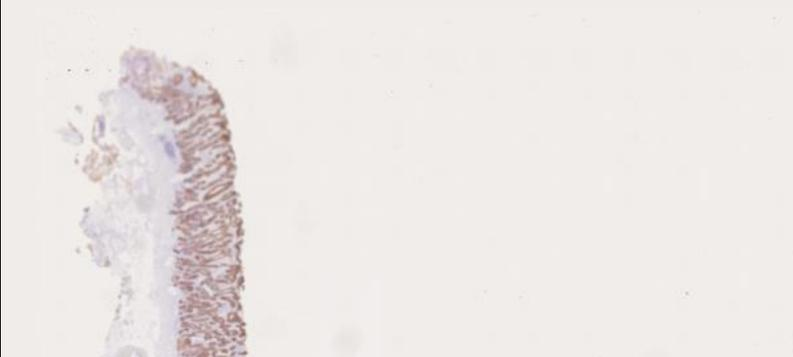

0.2 mm

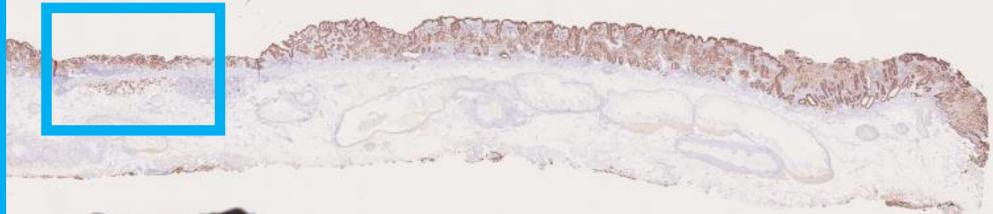

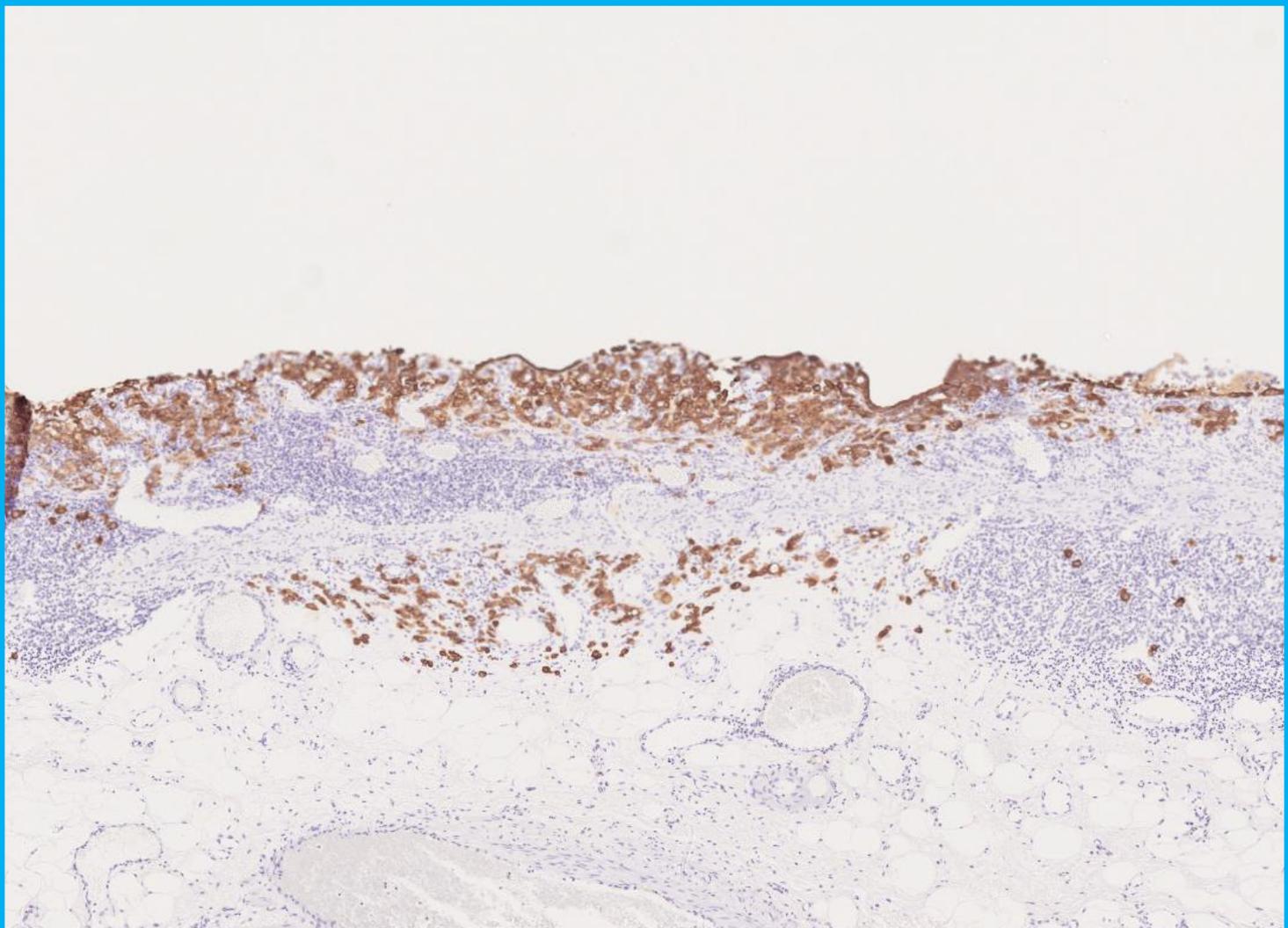

6

D2-40



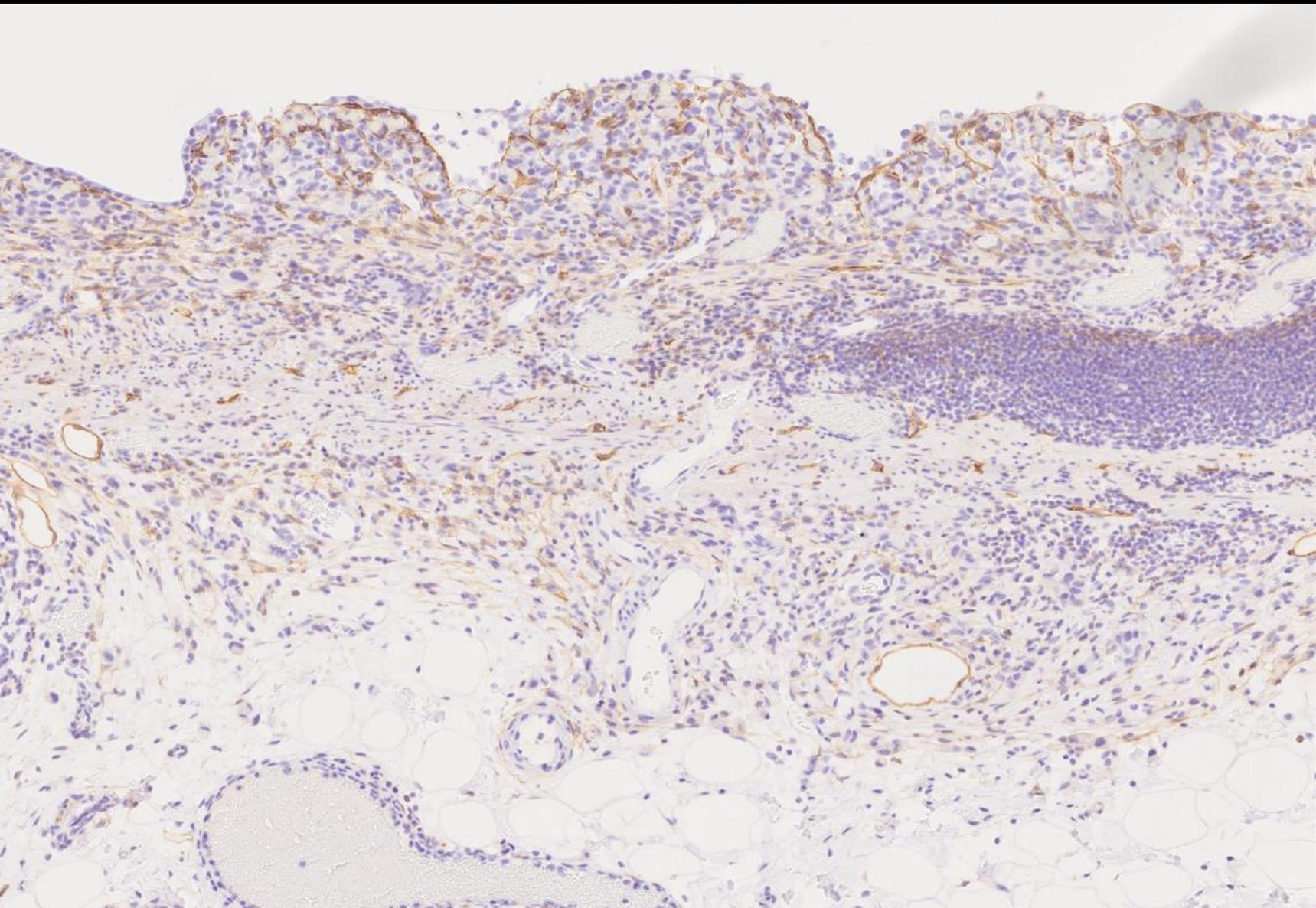

6



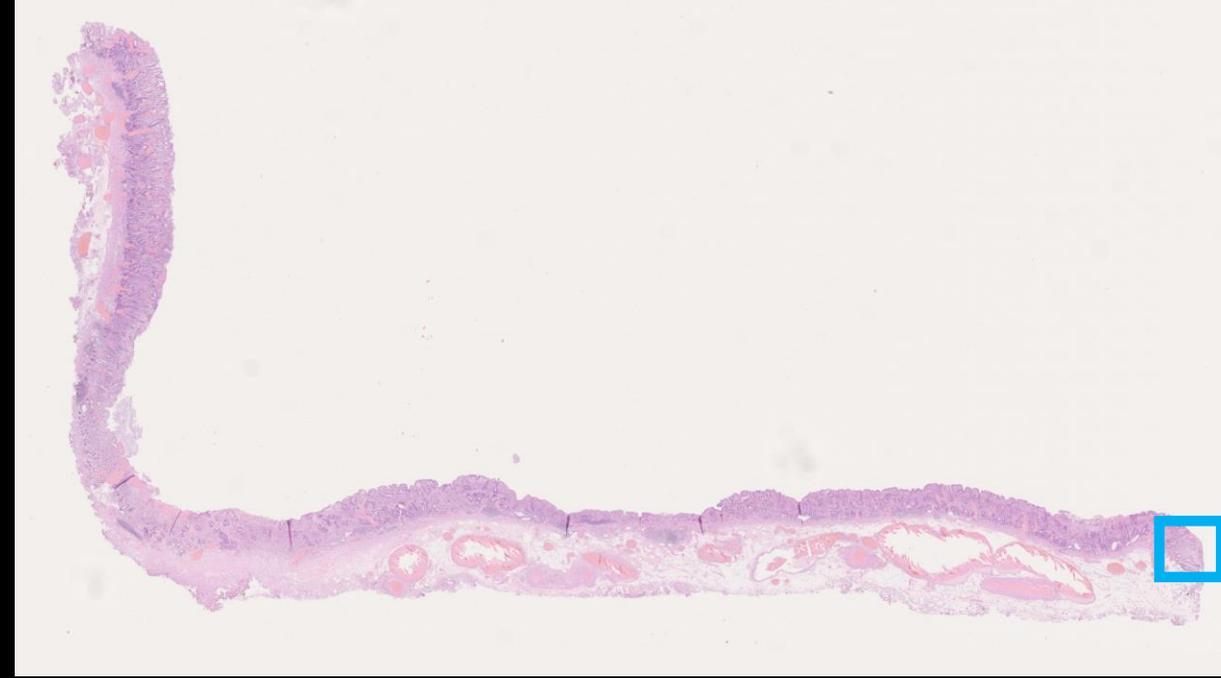

6

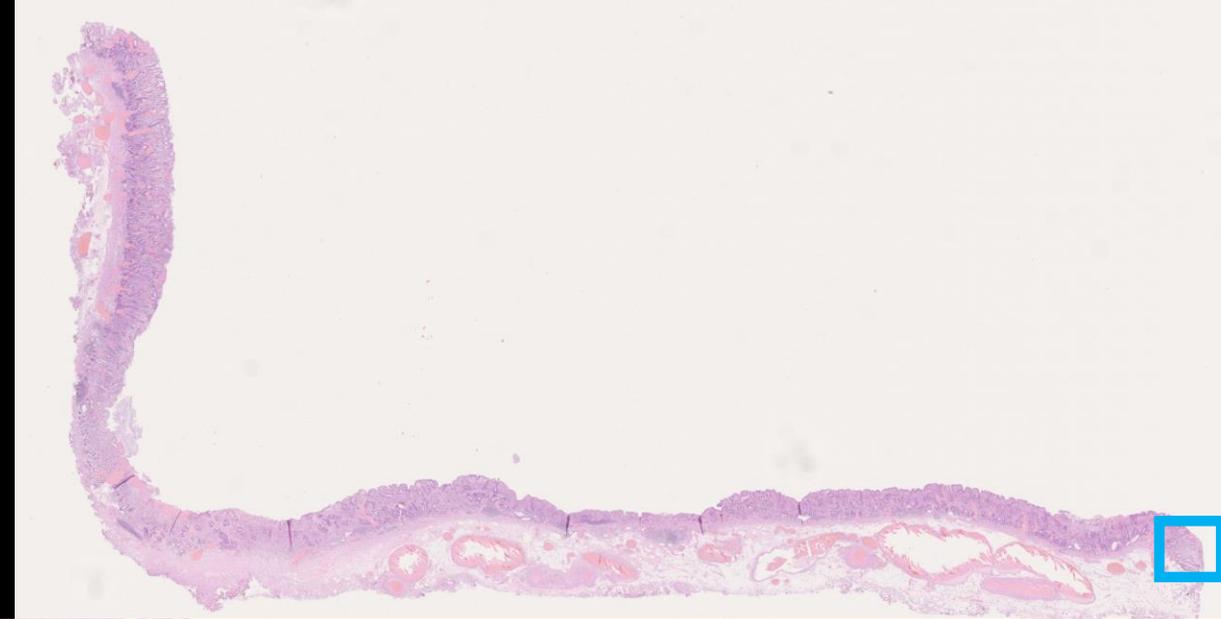

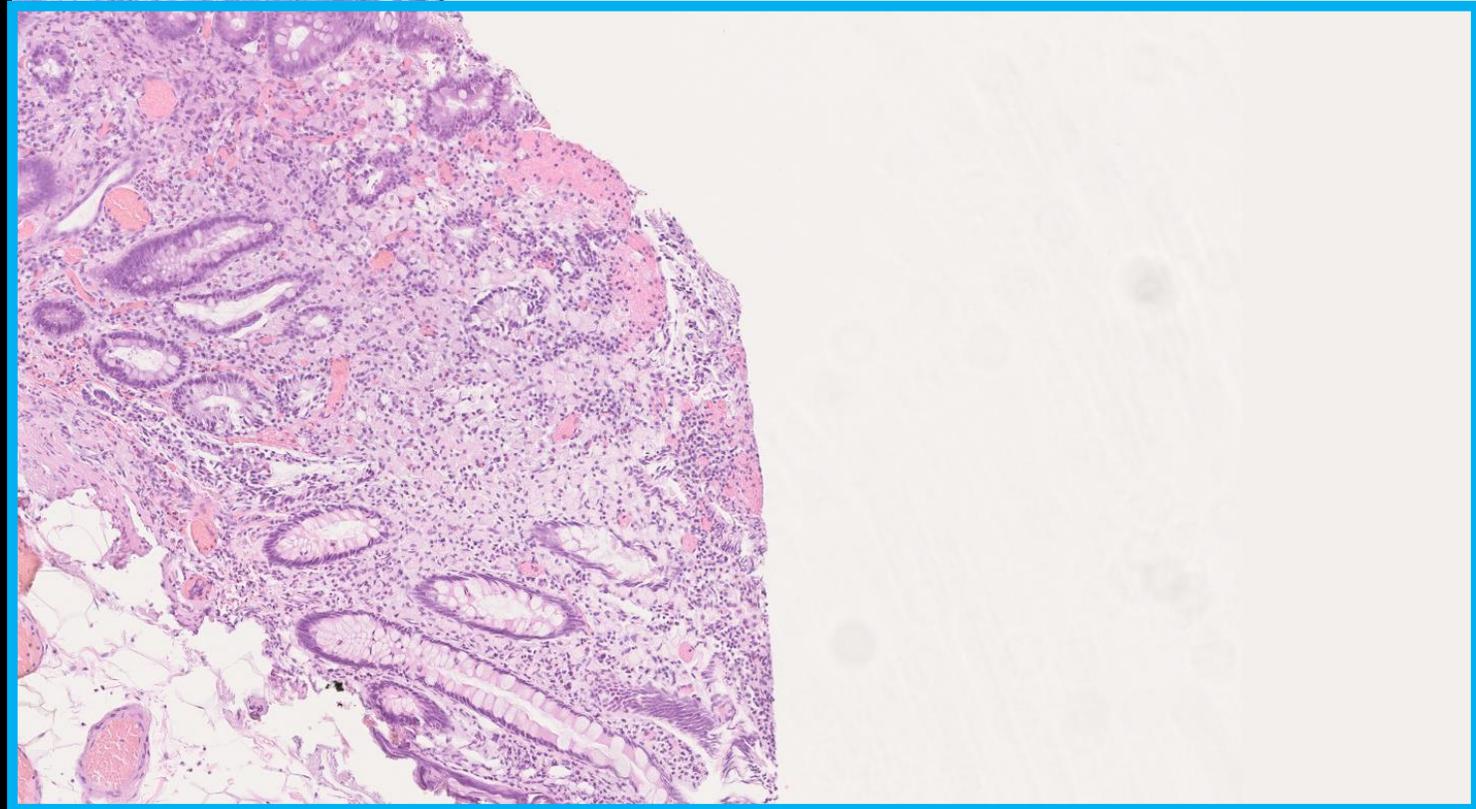

6

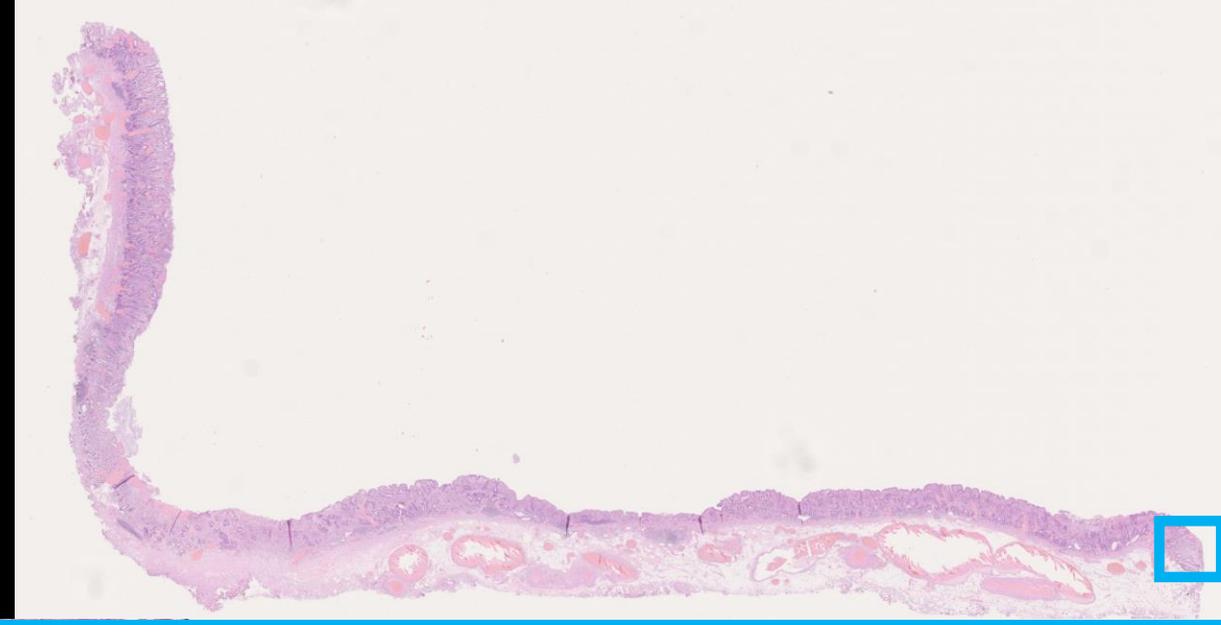

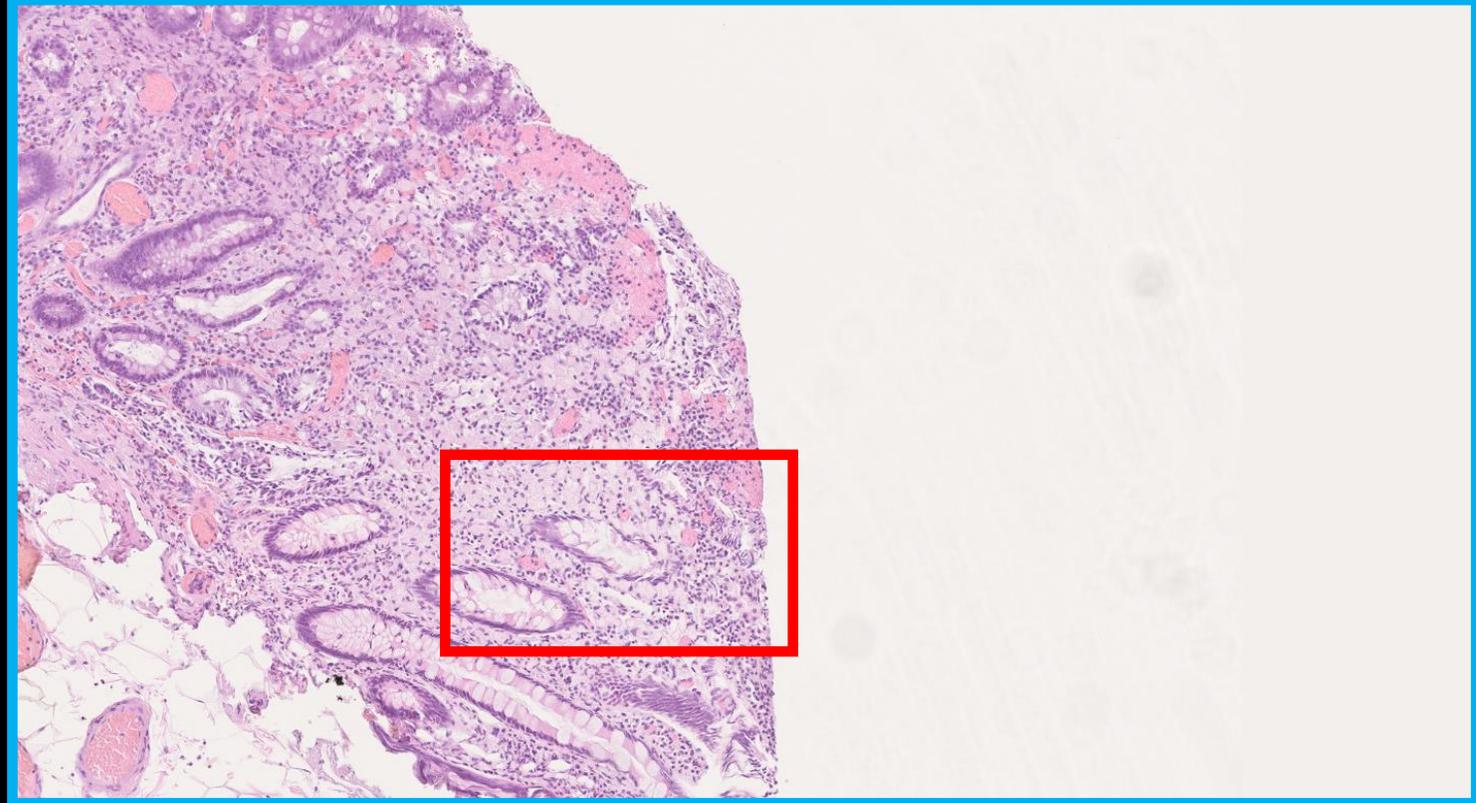

6





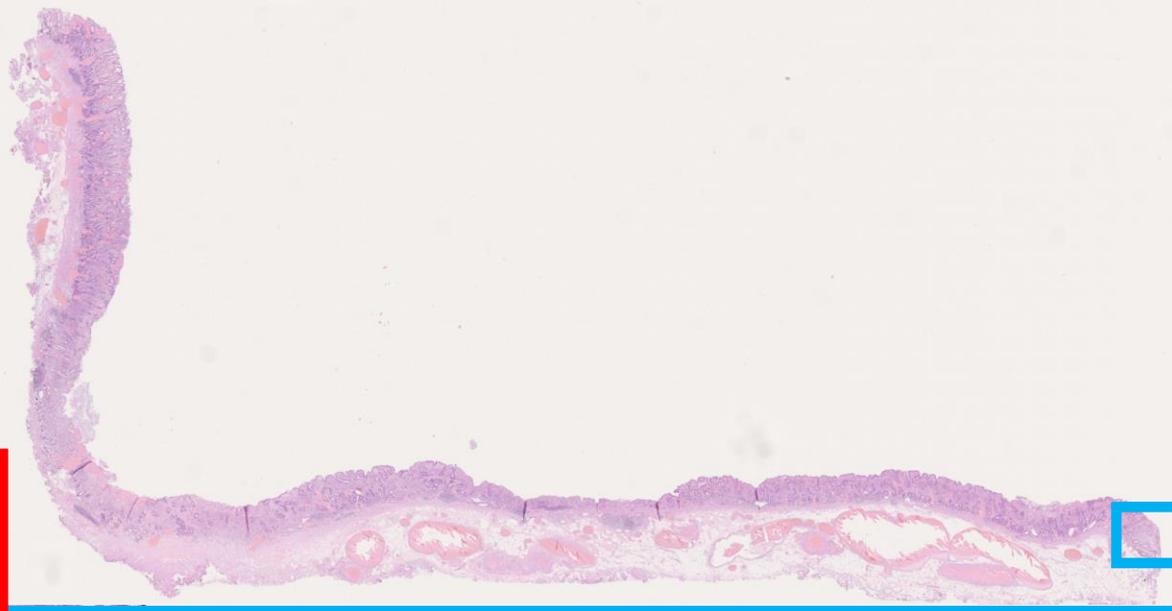

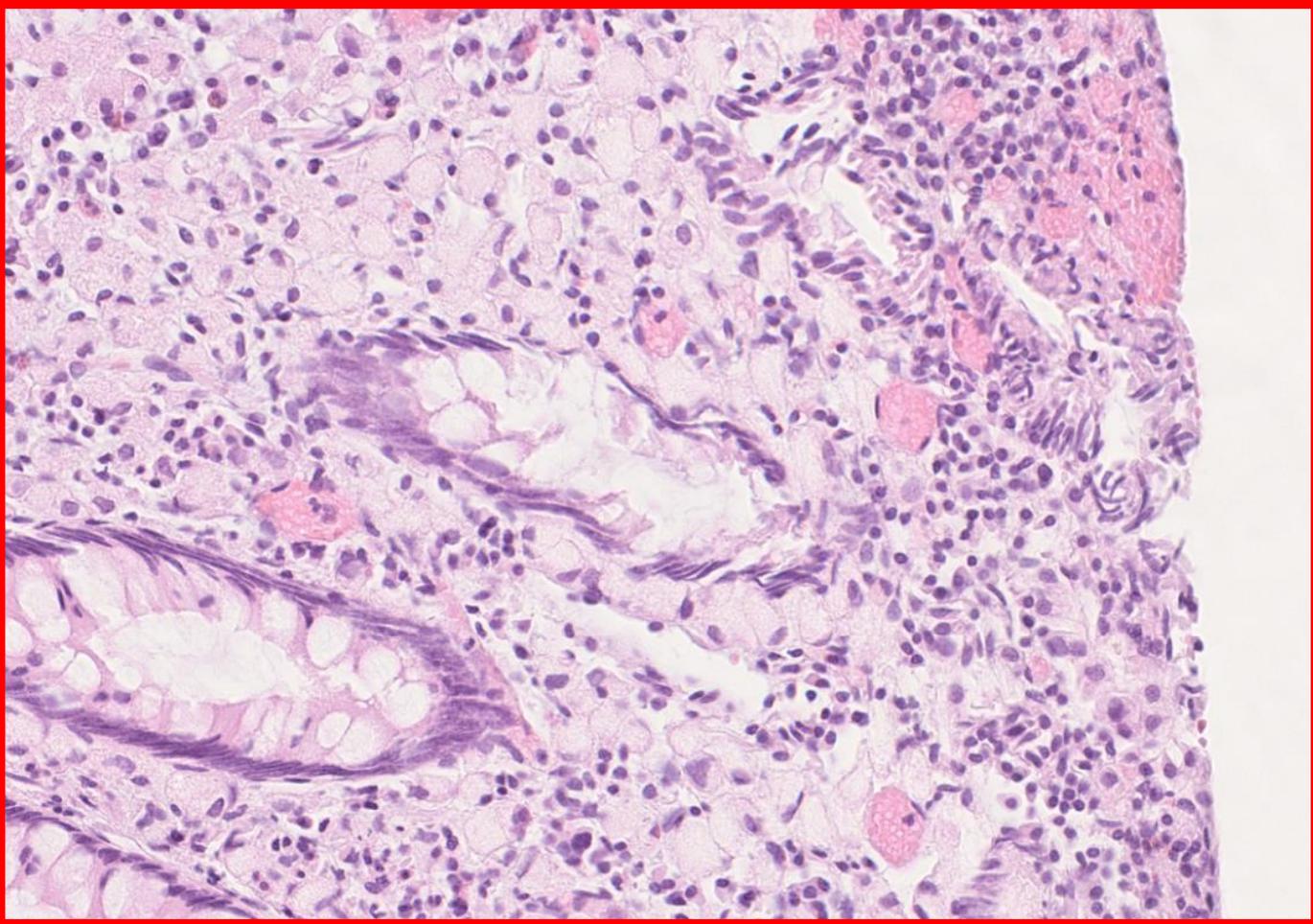

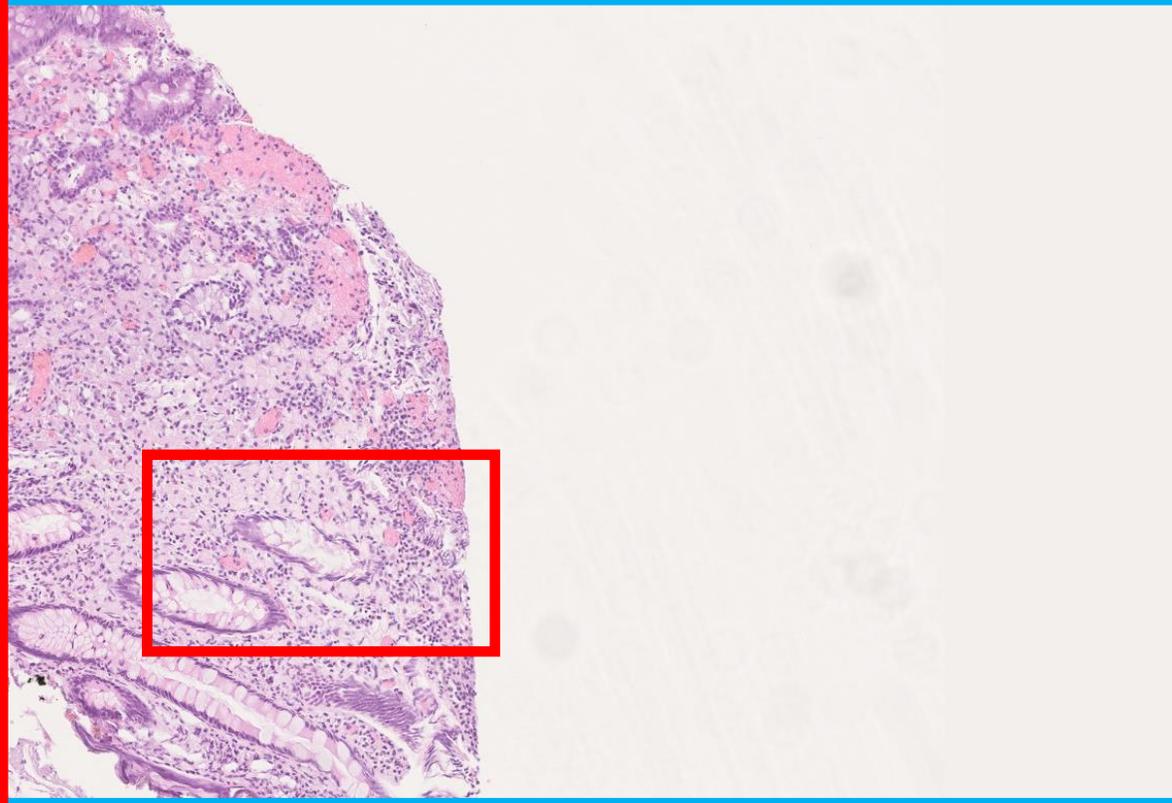

口側



口側

16

6

5

1



口側

# 病理組織診断

Stomach, ESD:

signet-ring cell carcinoma (sig>por2),

pT1b1 (SM1, 0.4mm), INFc, Ly0, V0, UL1, pHM1, pVMX.

# Mapping



口側

16

10

9

6

5

1











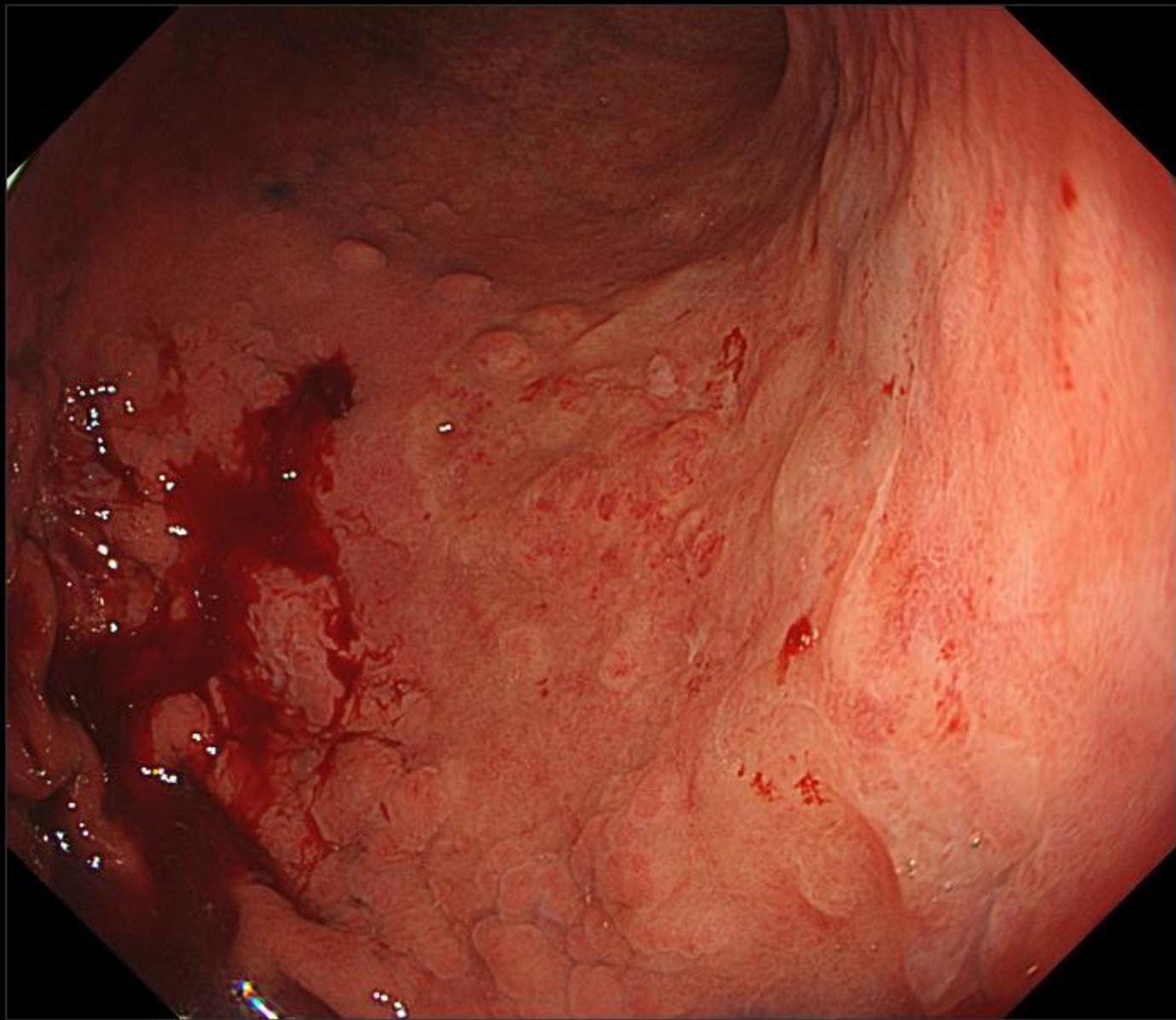

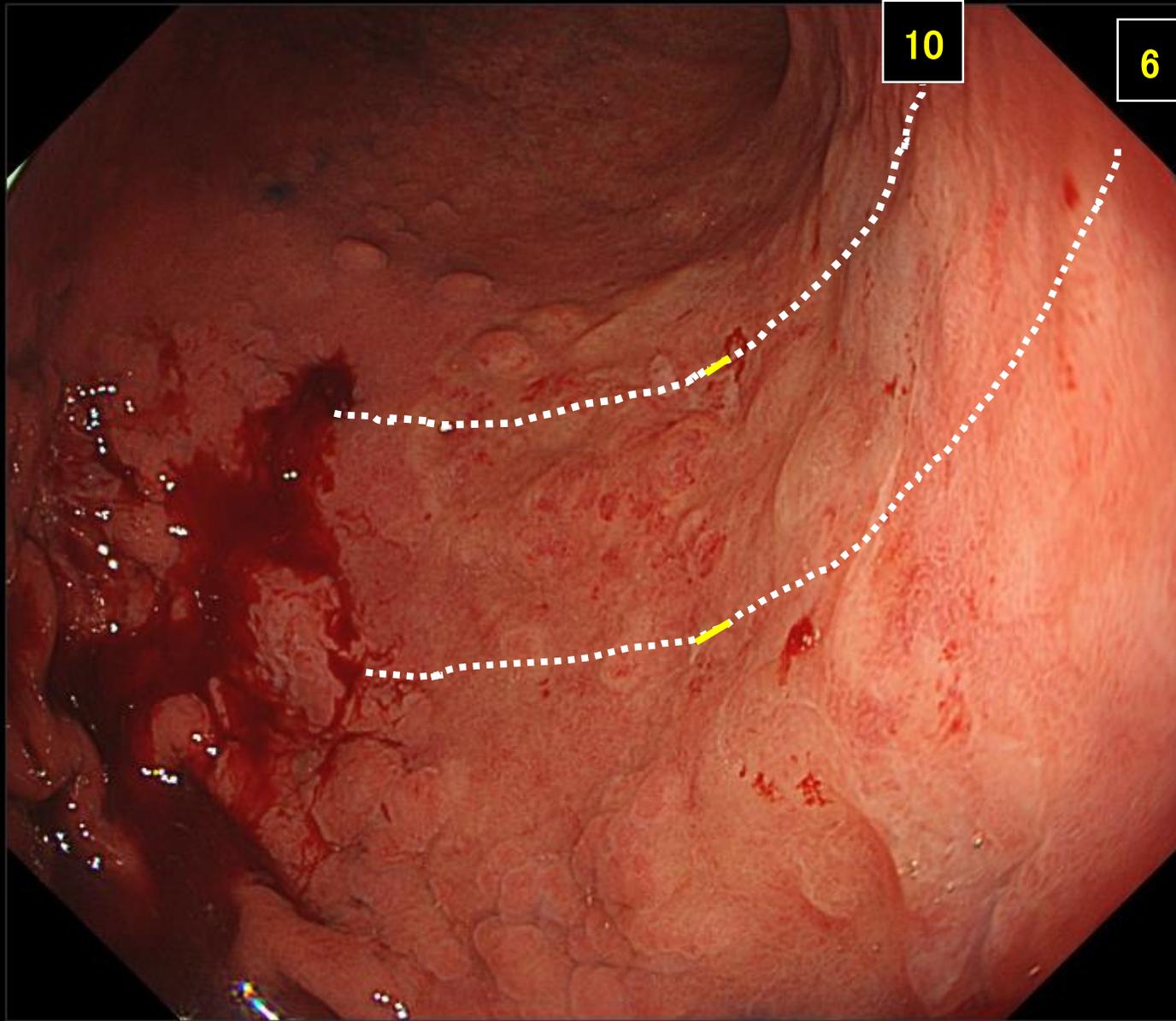

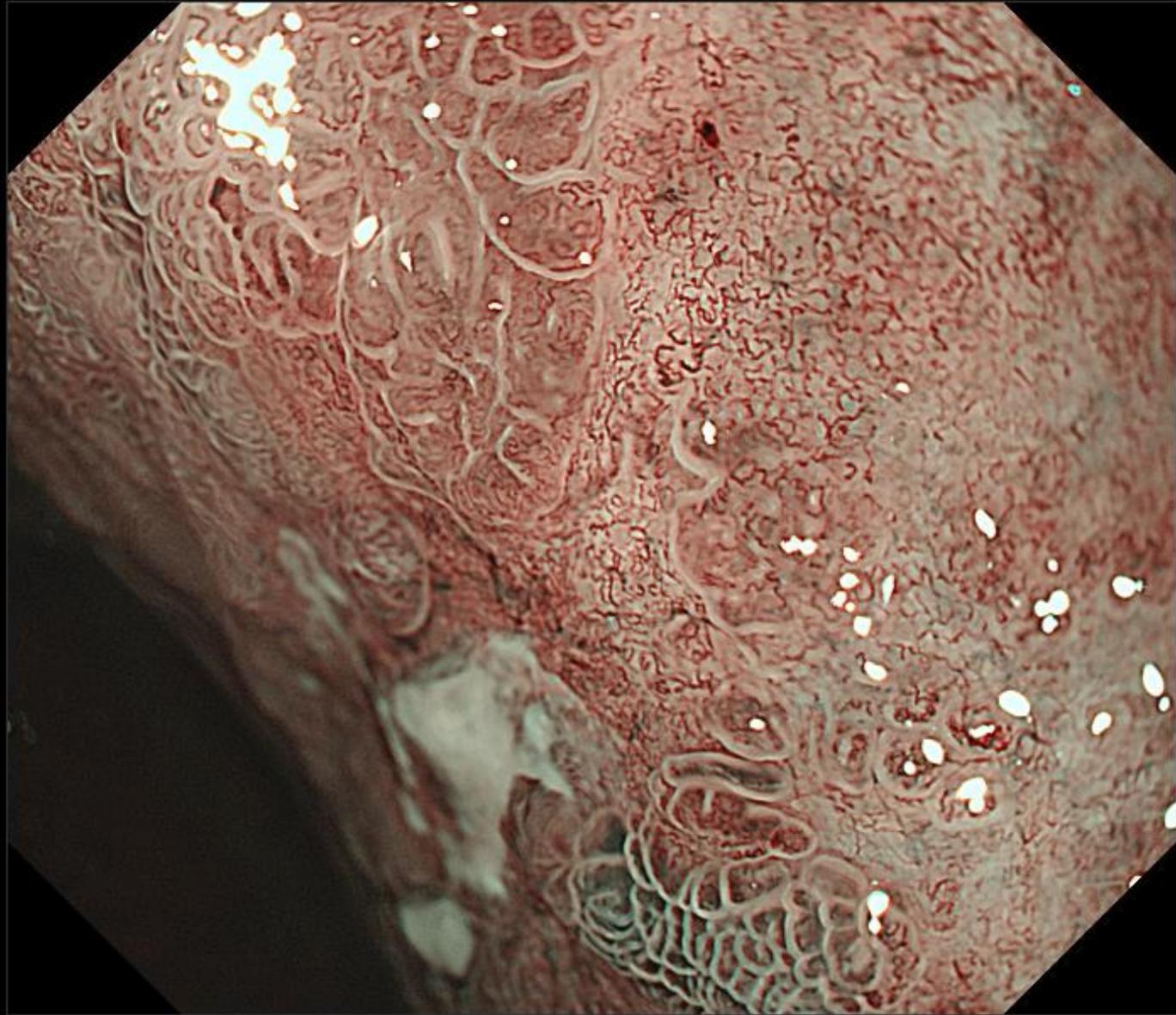

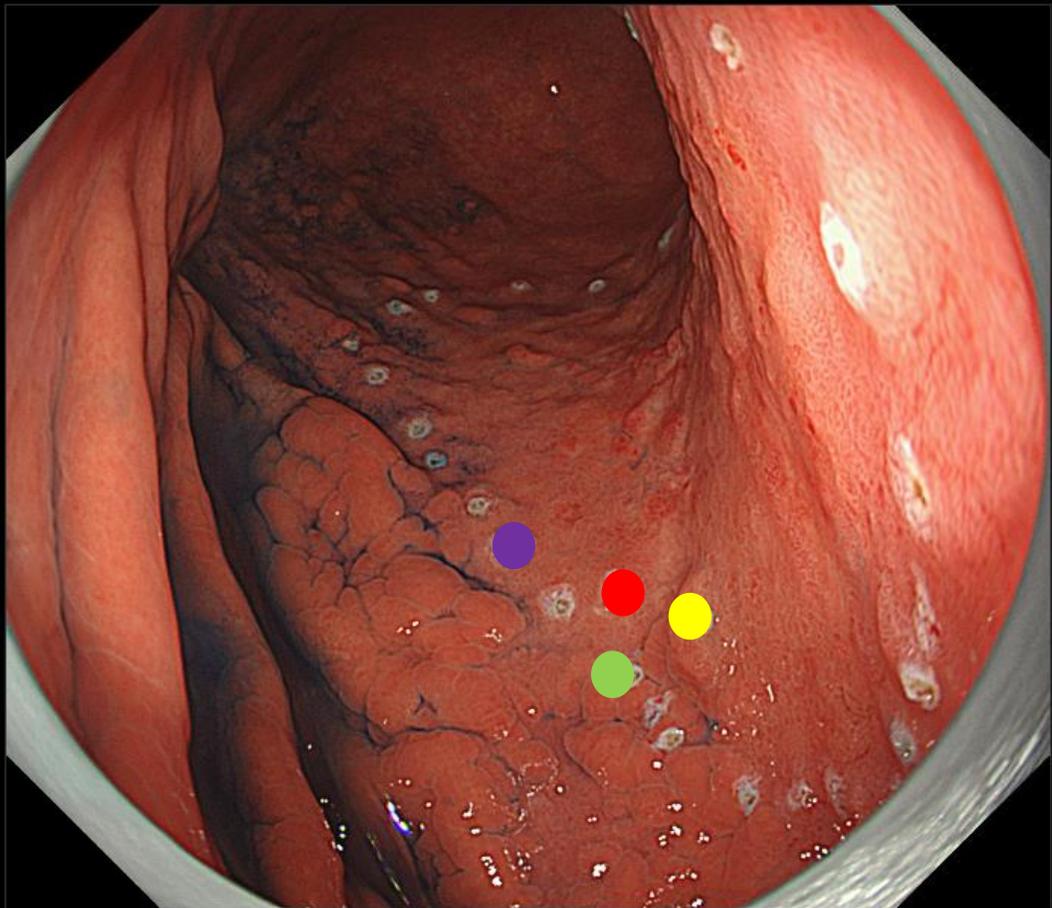

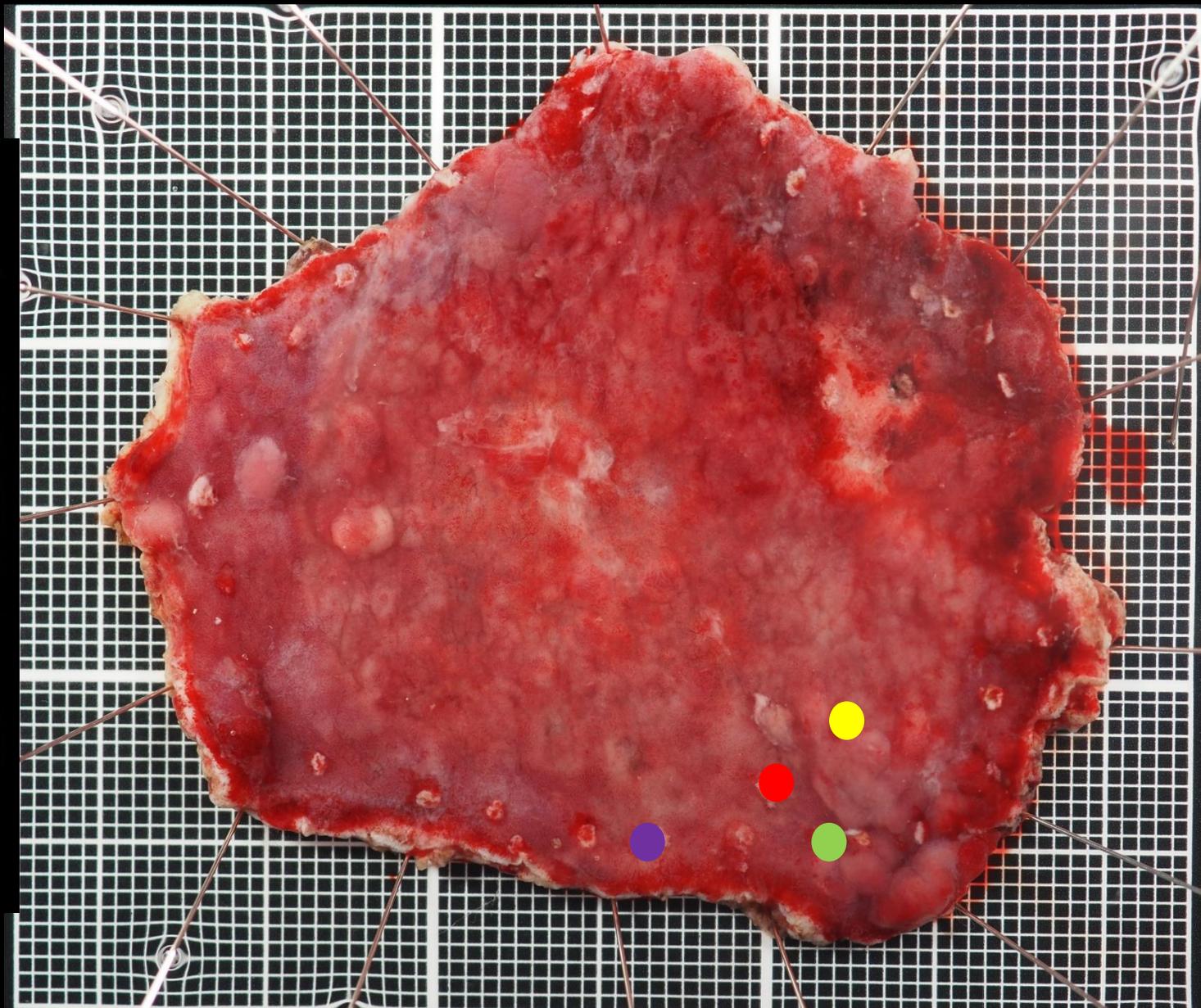

口側

16

10

9

6

1

