消化管mapping

胃体上部後壁

白色光
(5枚)



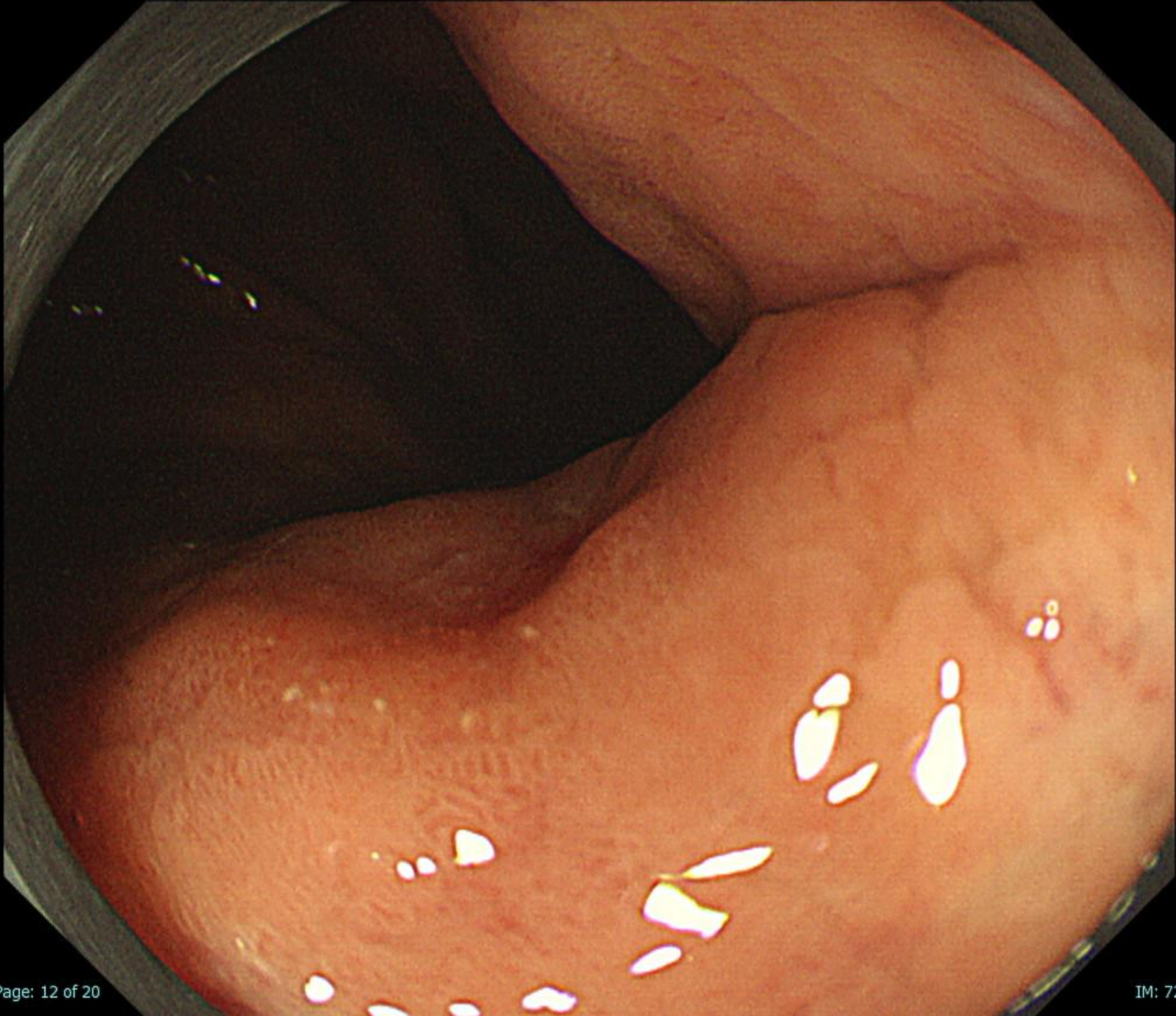

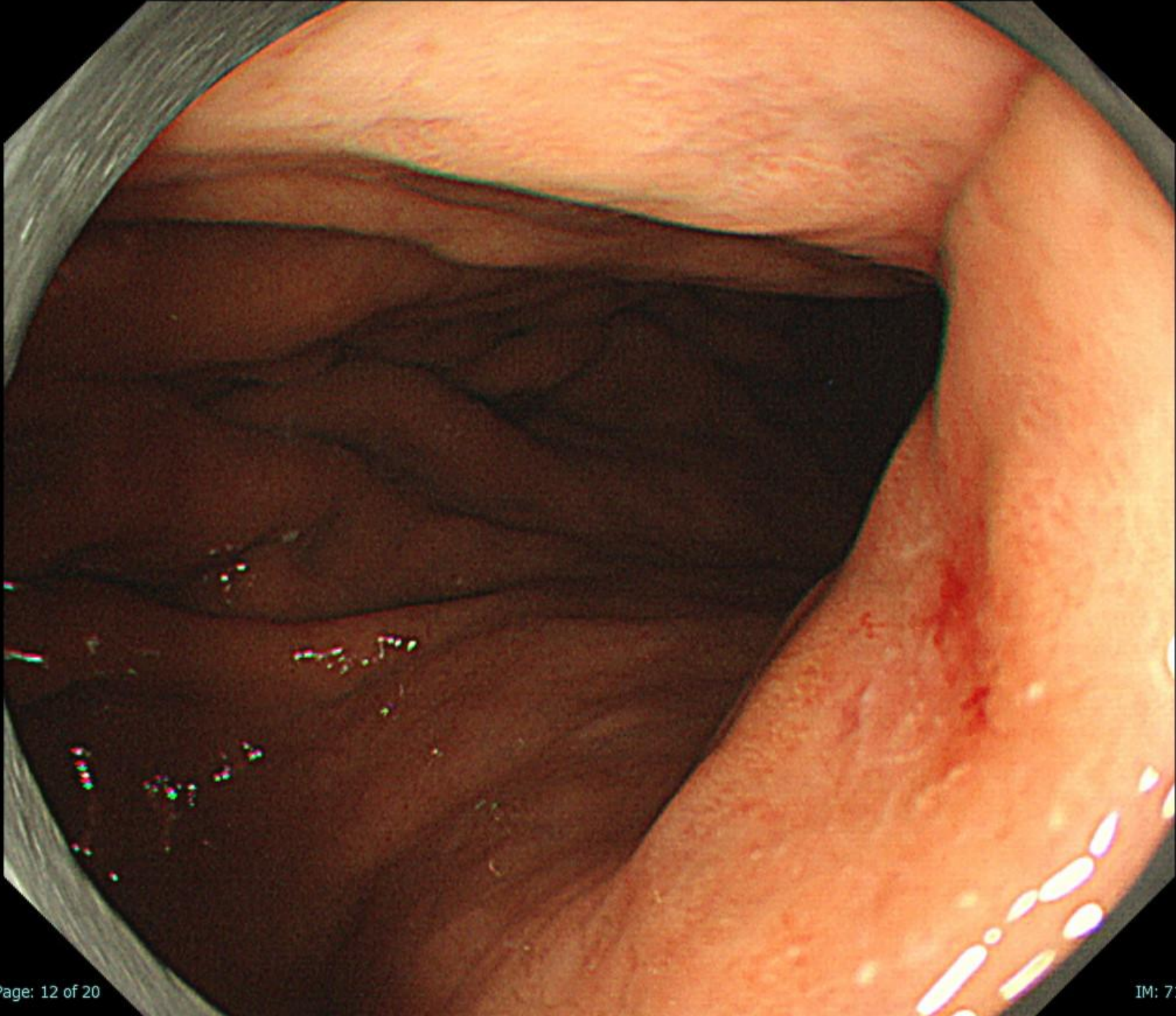

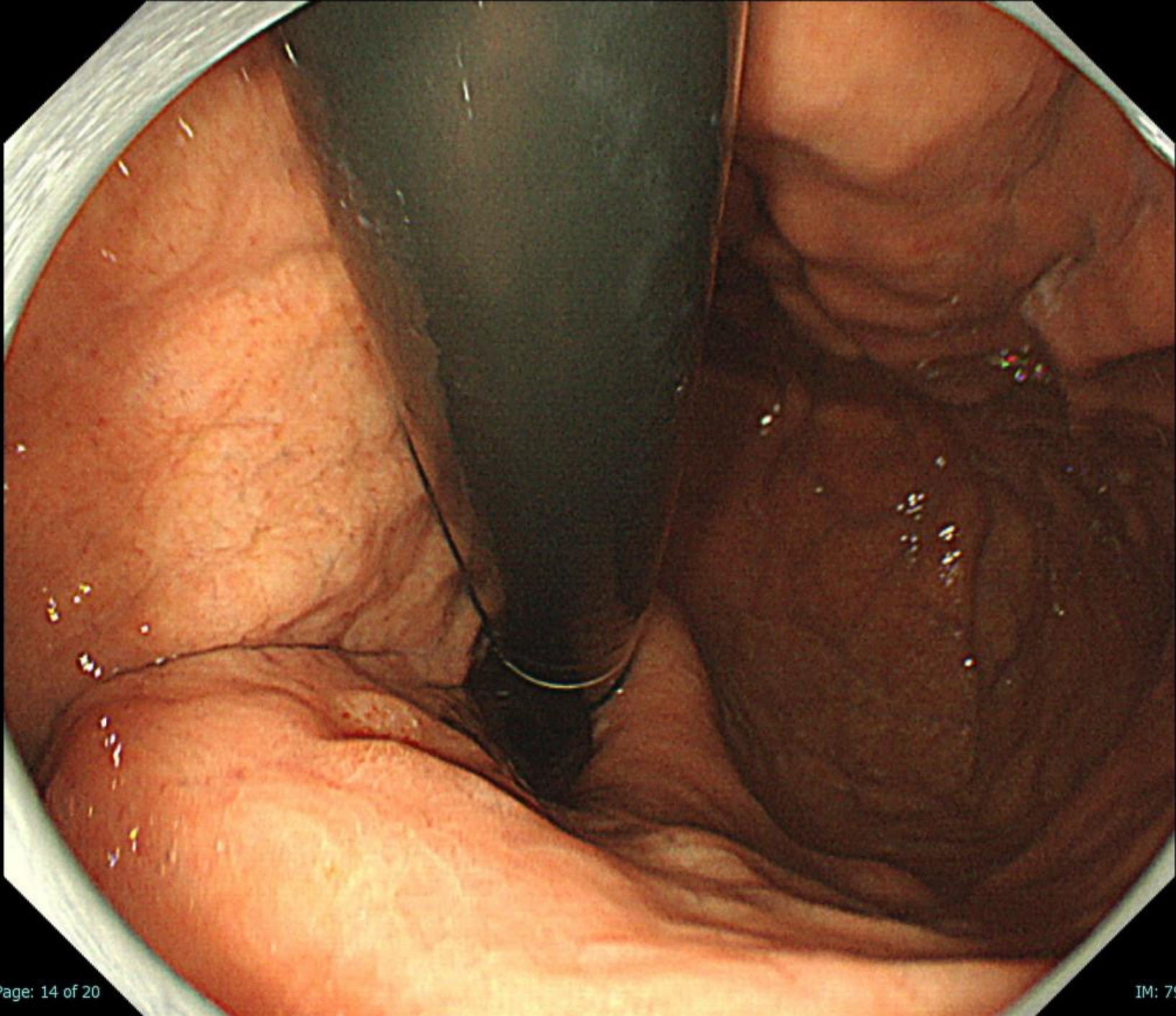

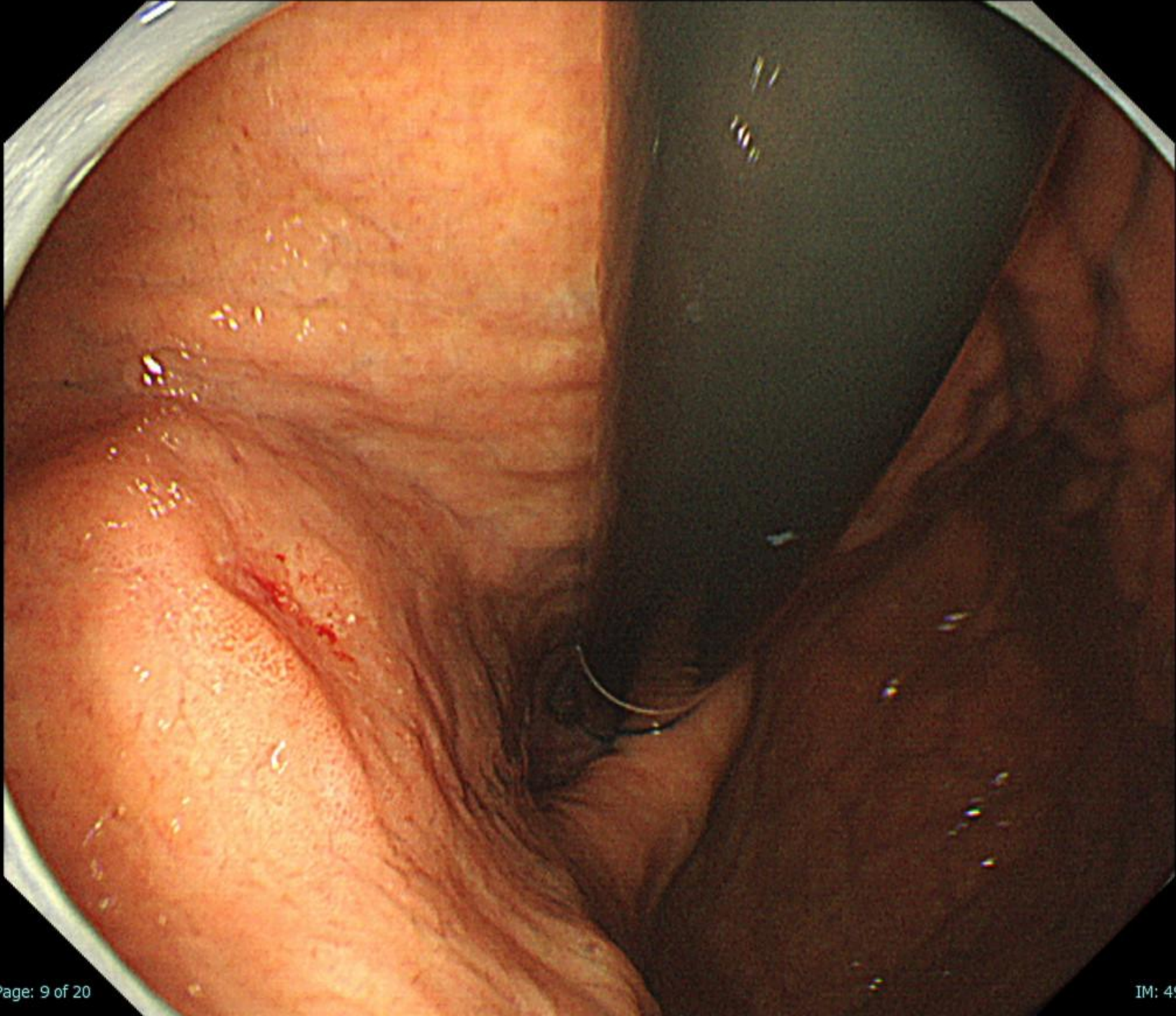

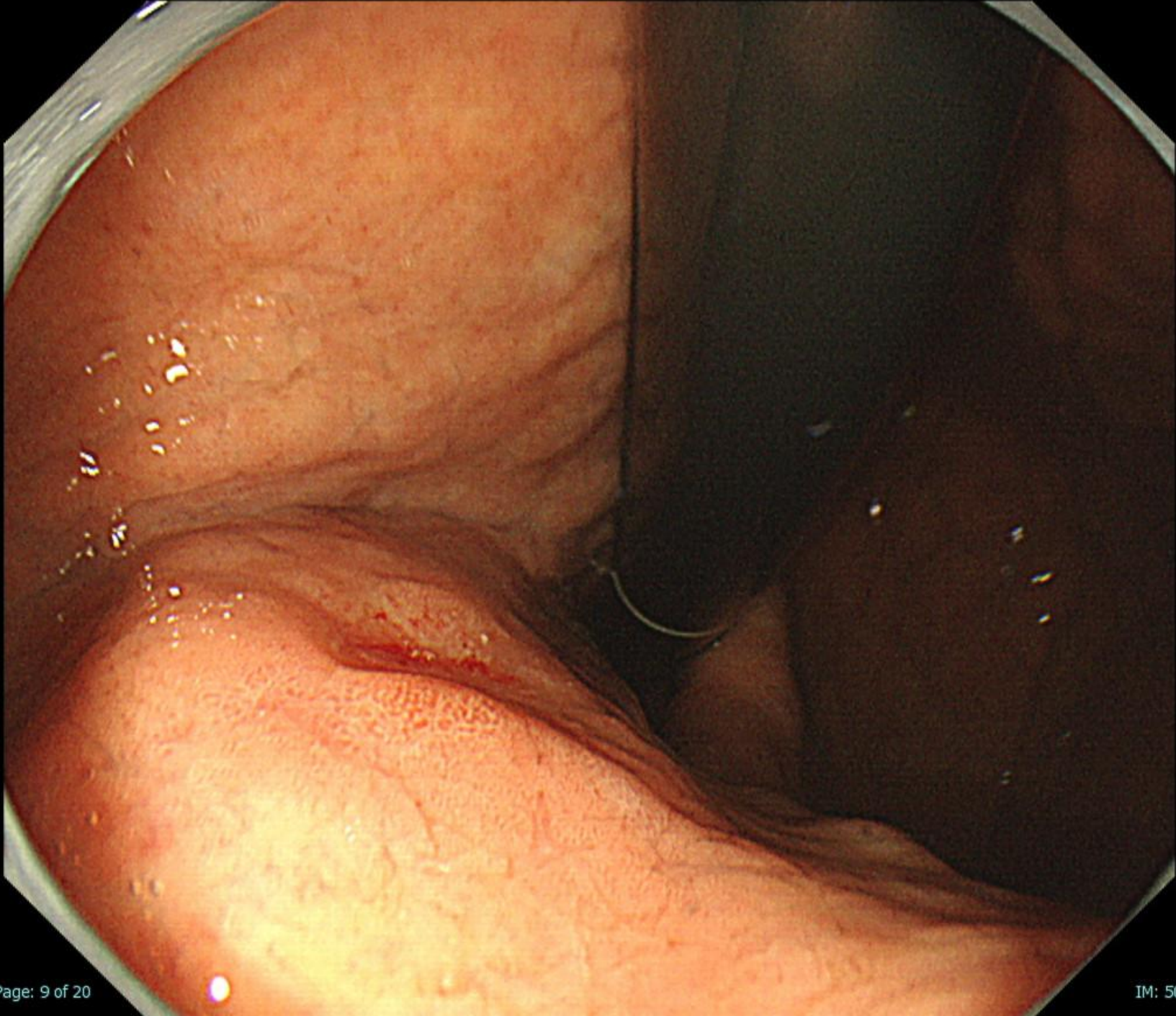

インジゴカルミン散布
(5枚)



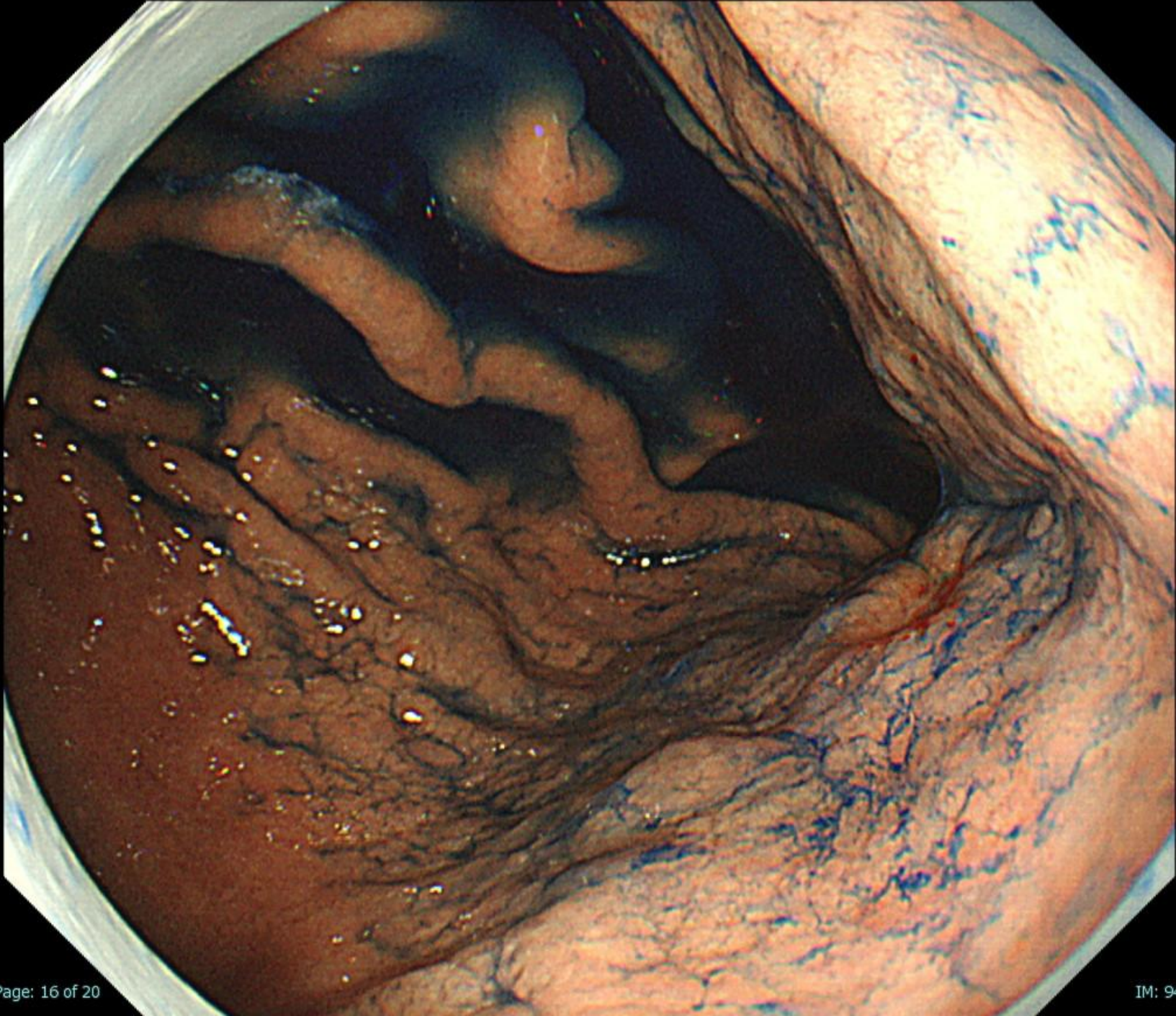

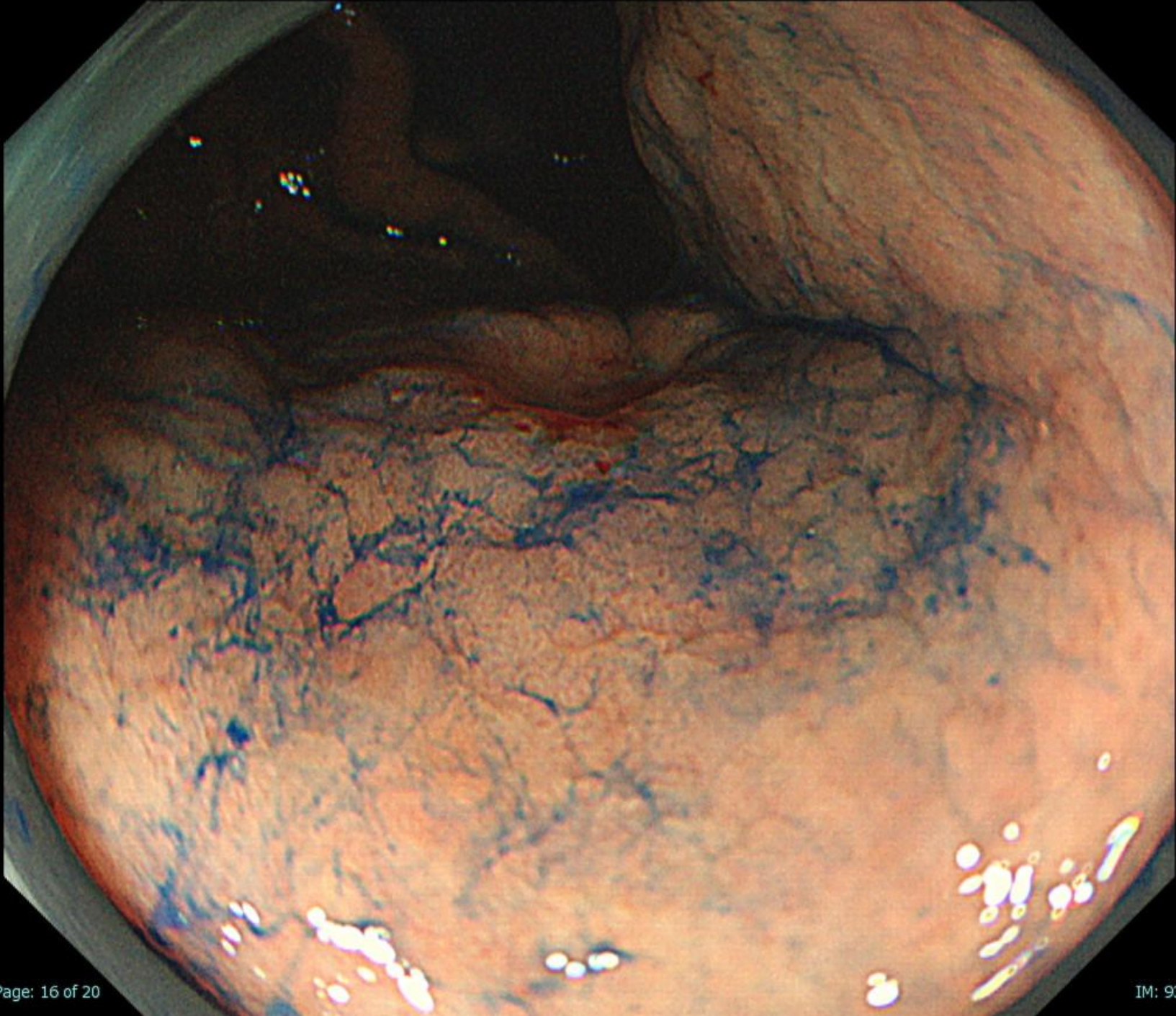

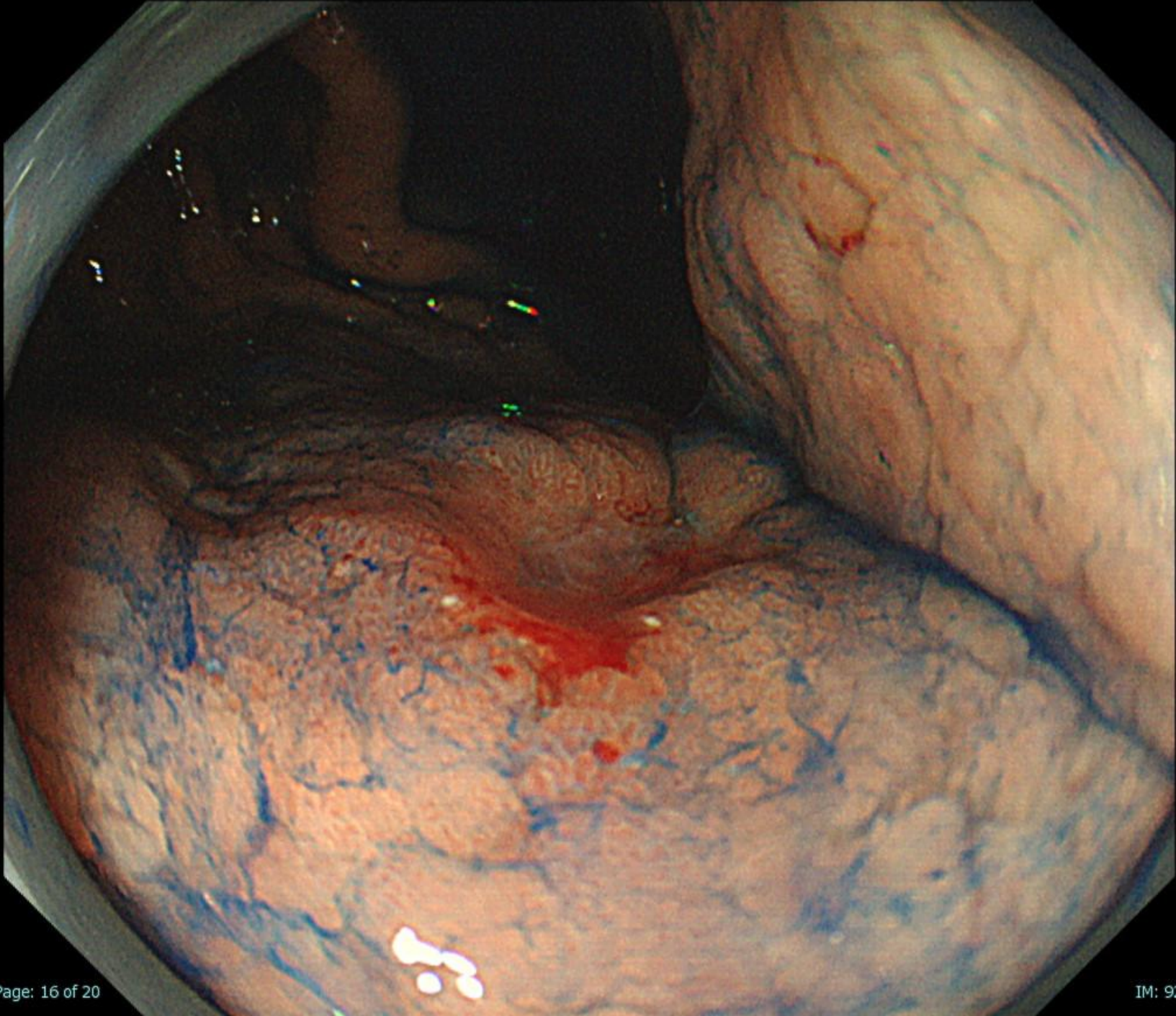

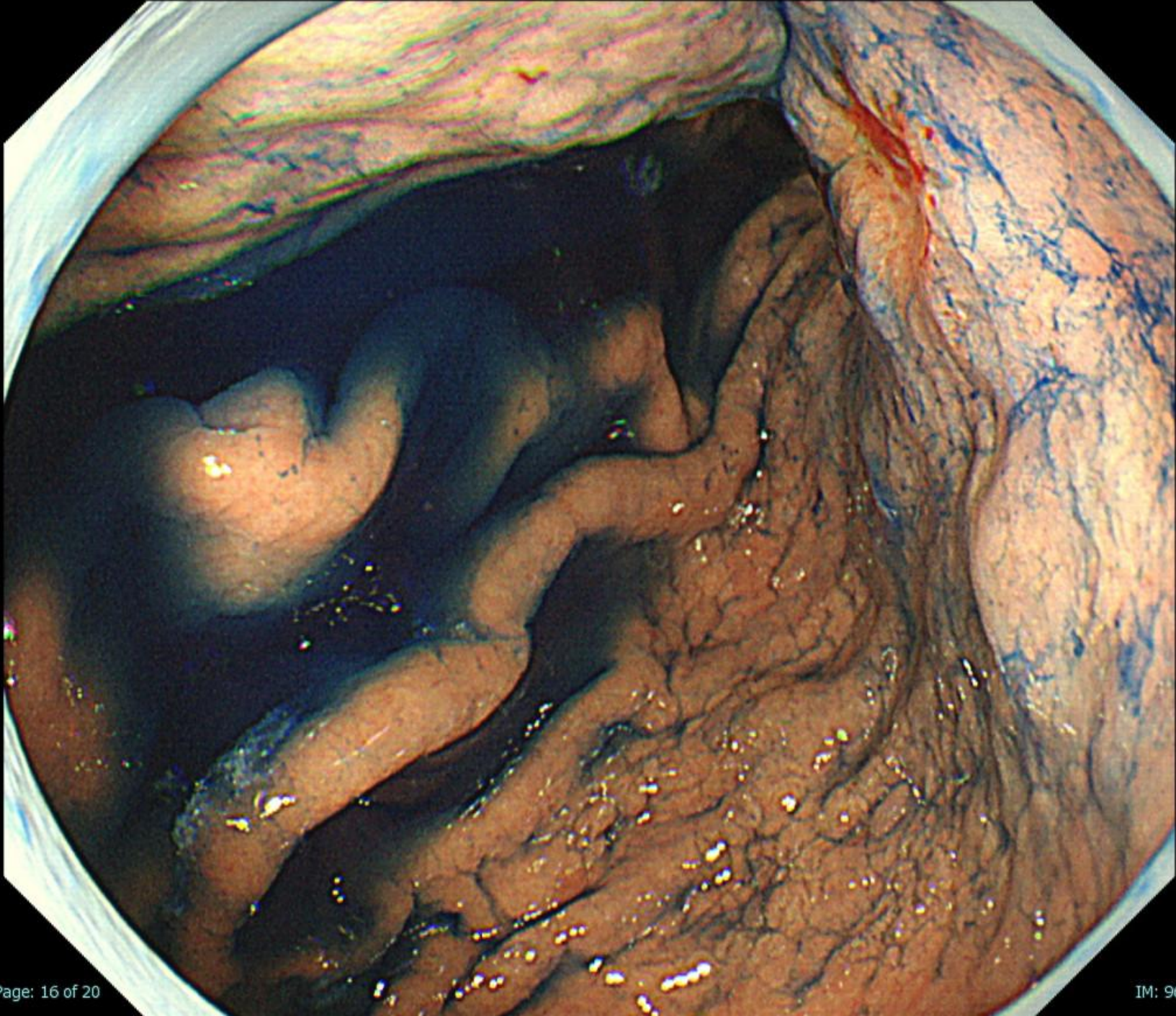

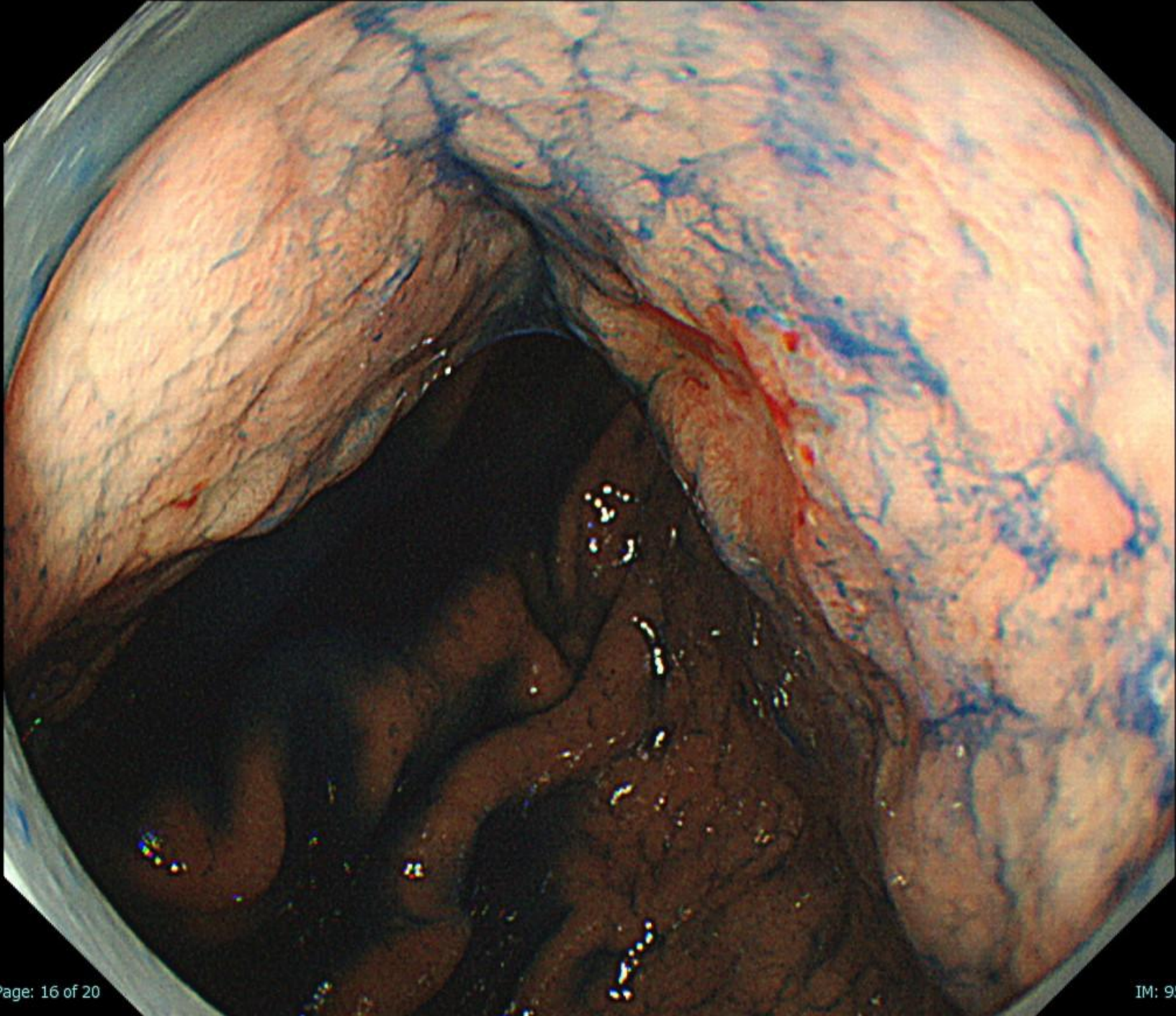

NBI
(12枚)

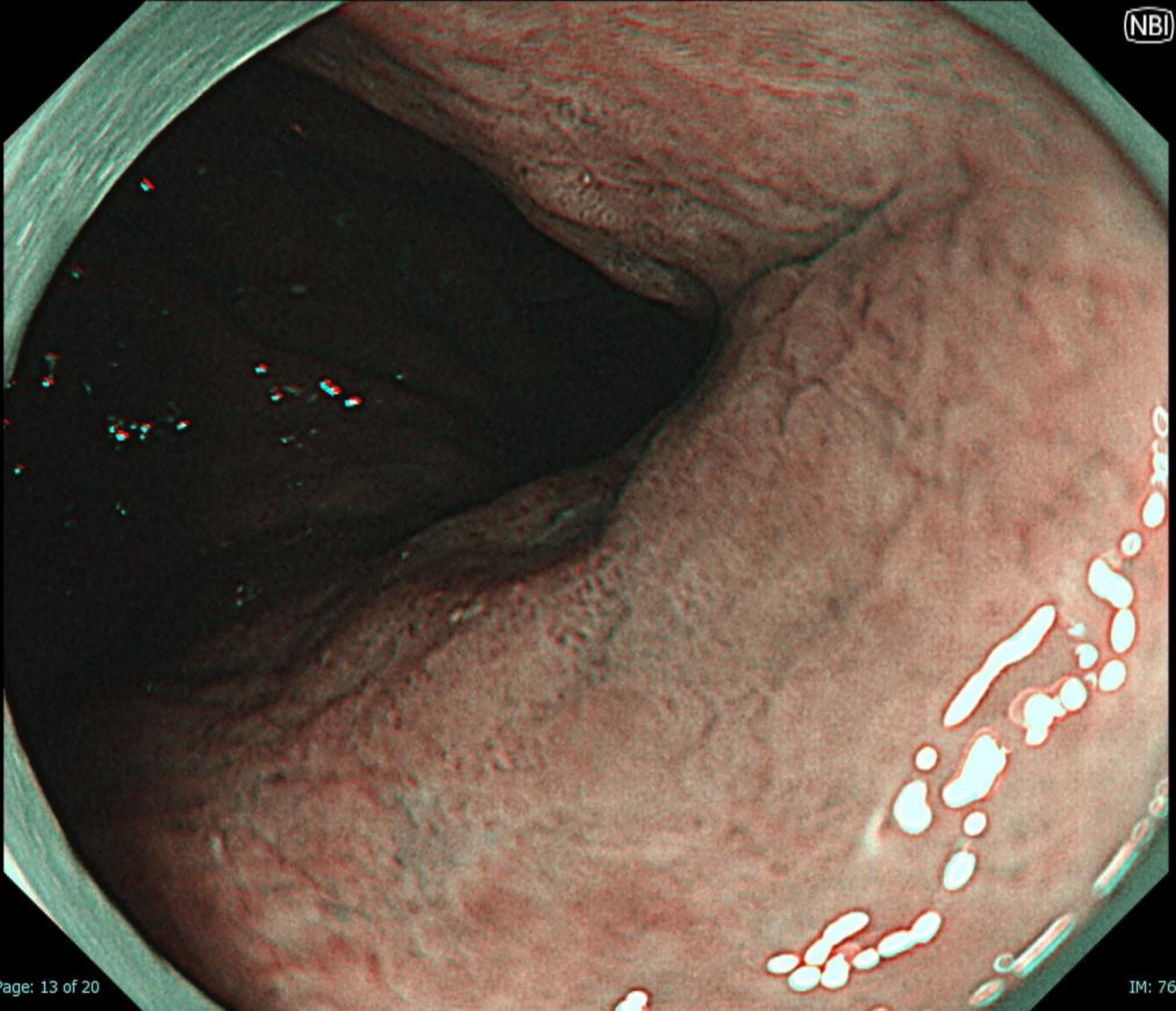

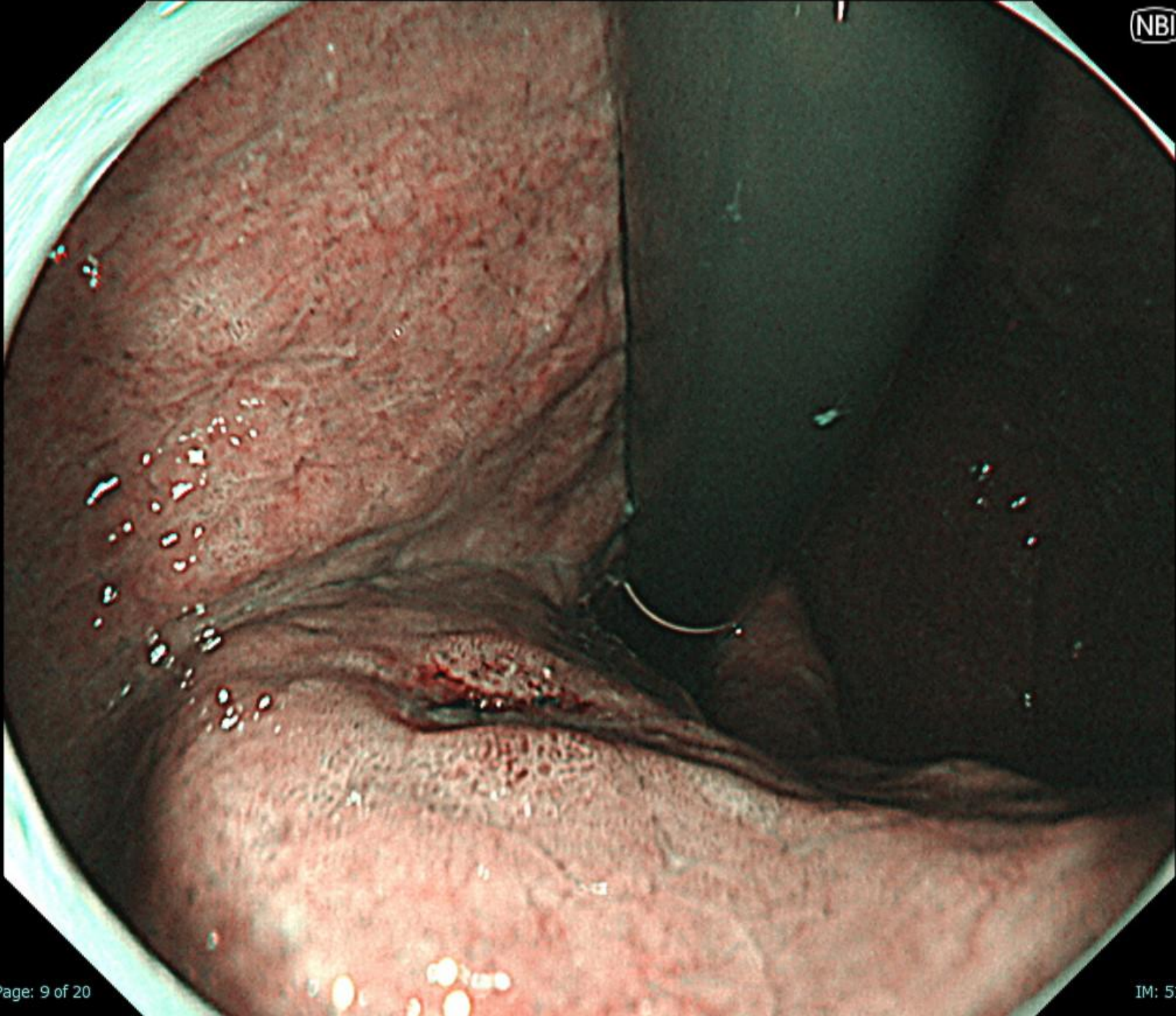

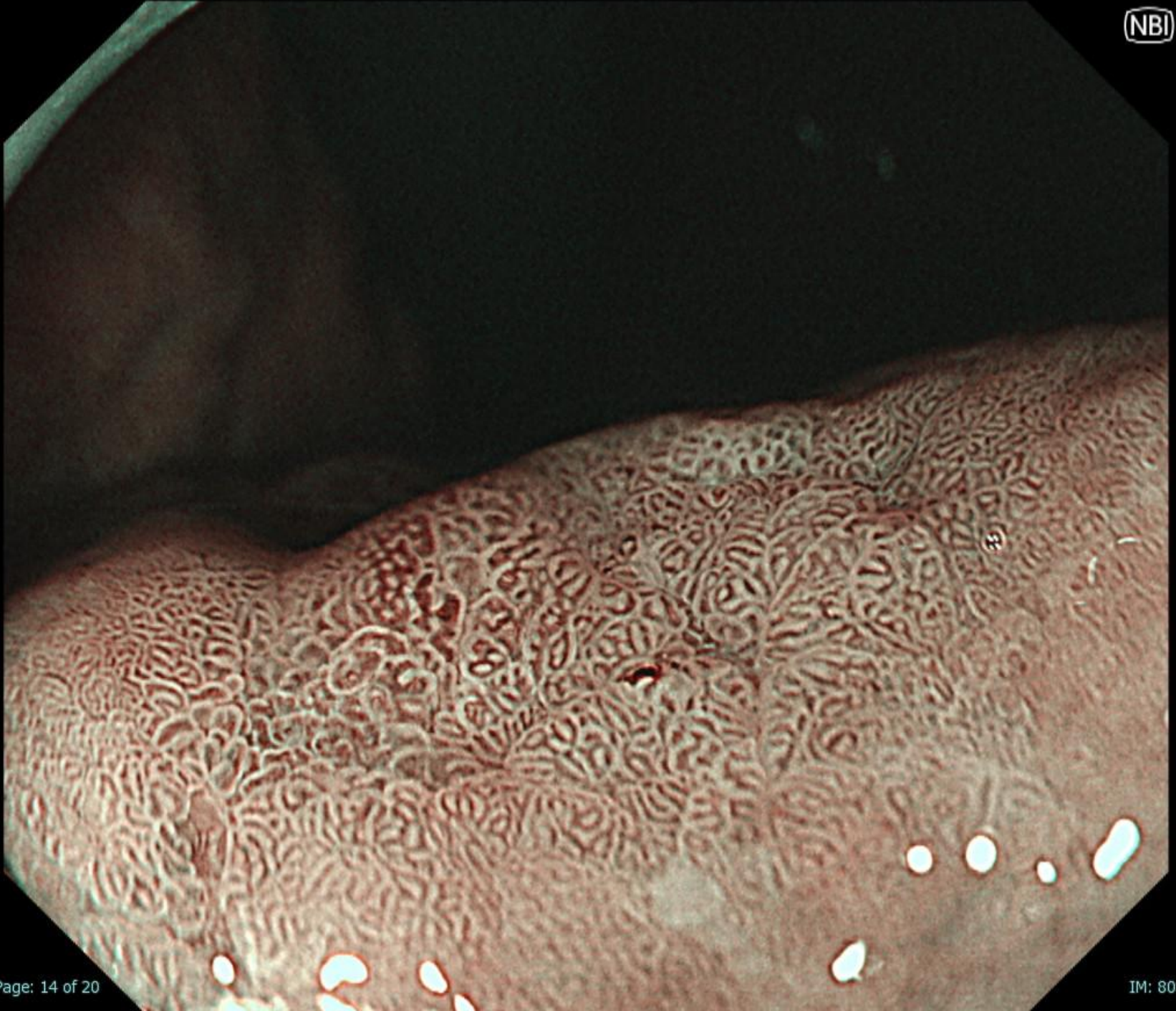

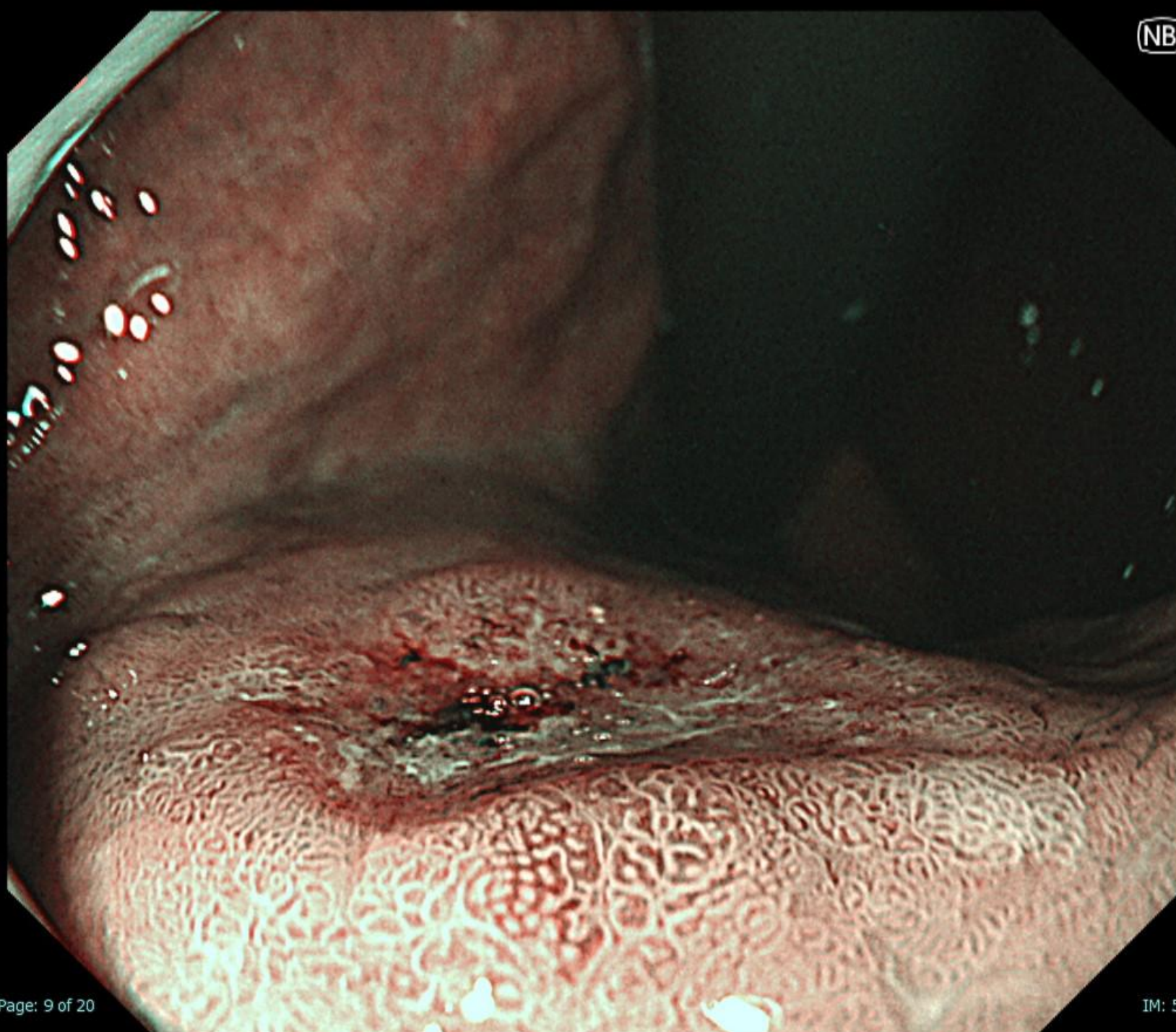

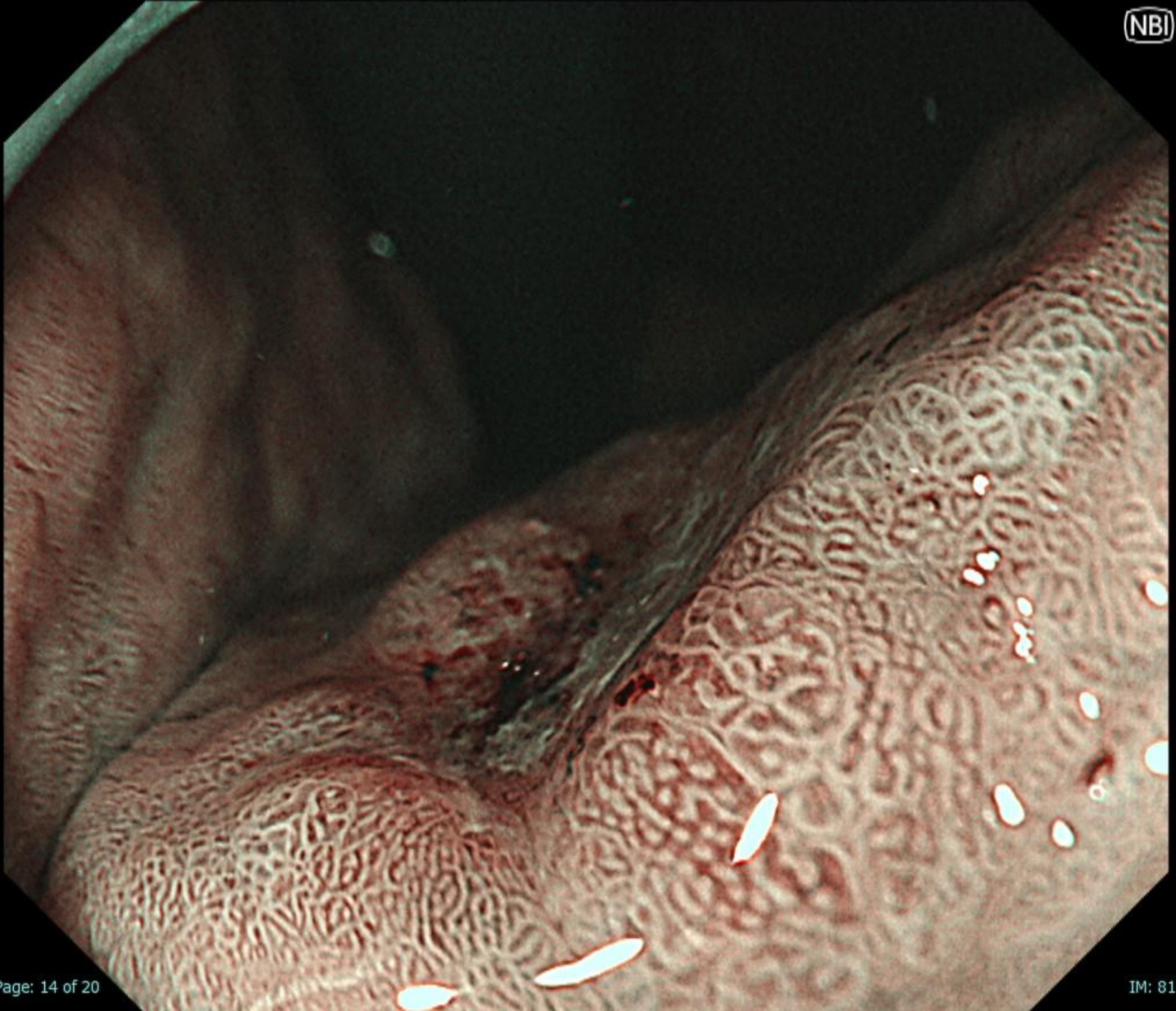

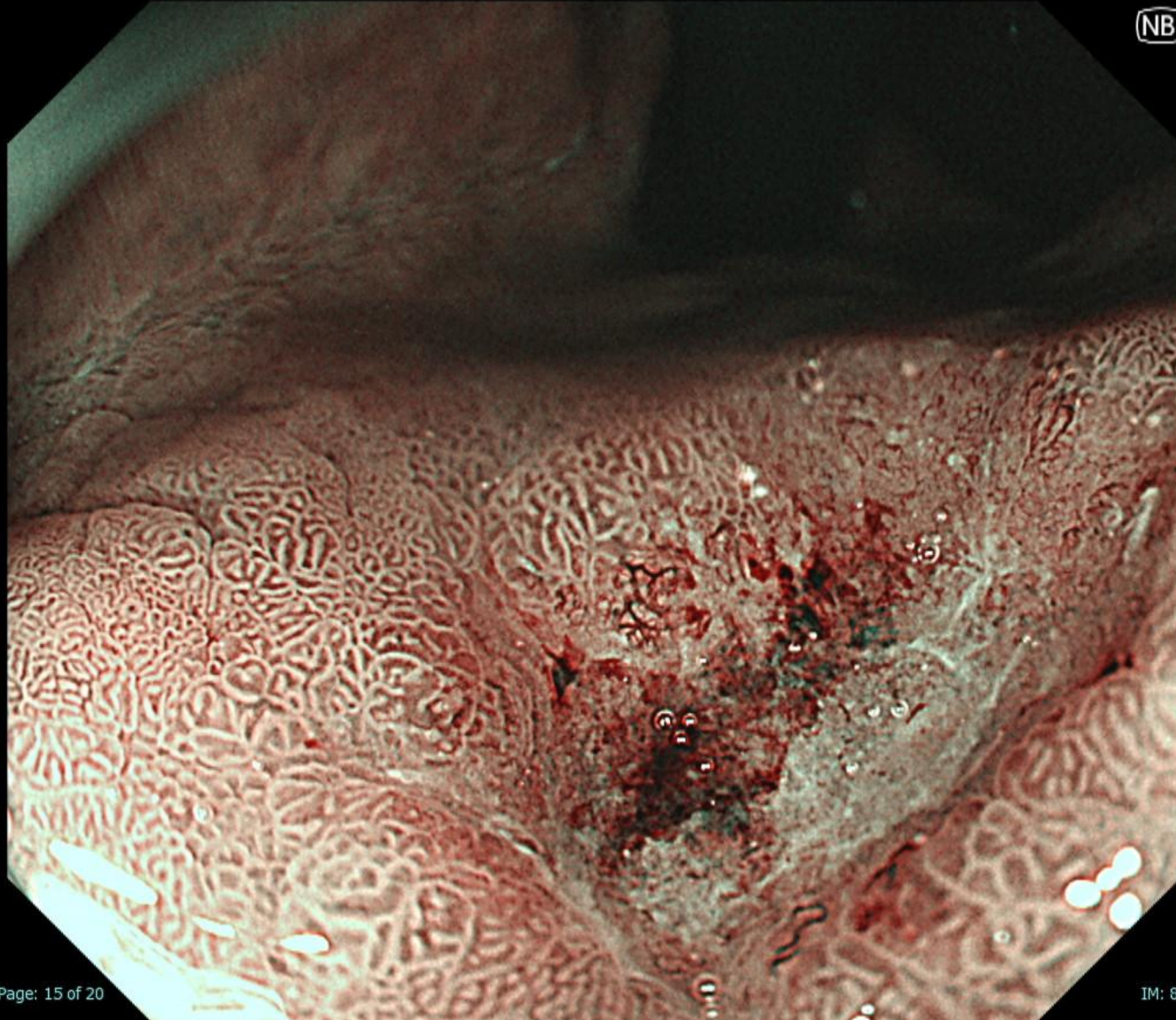

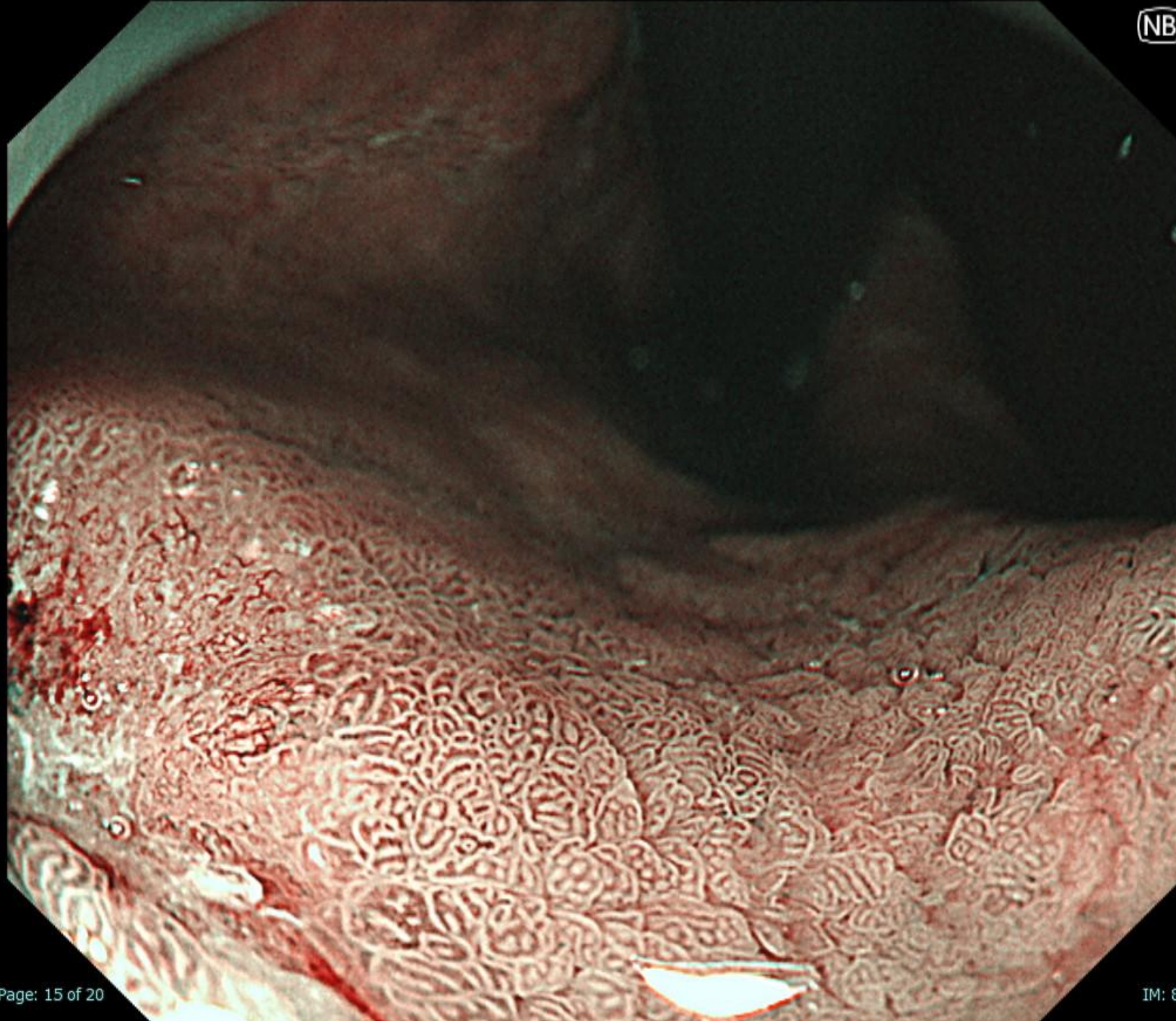

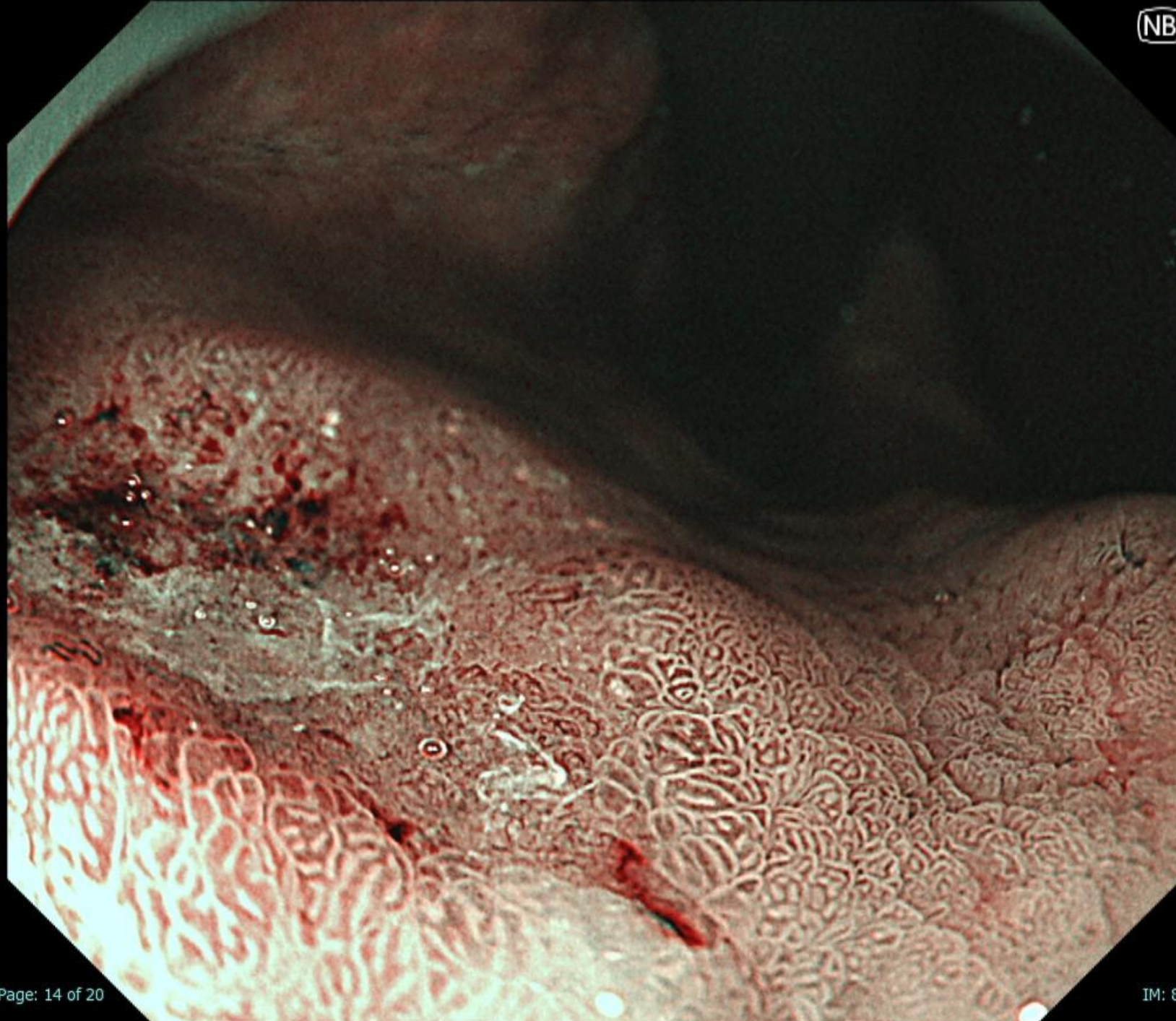

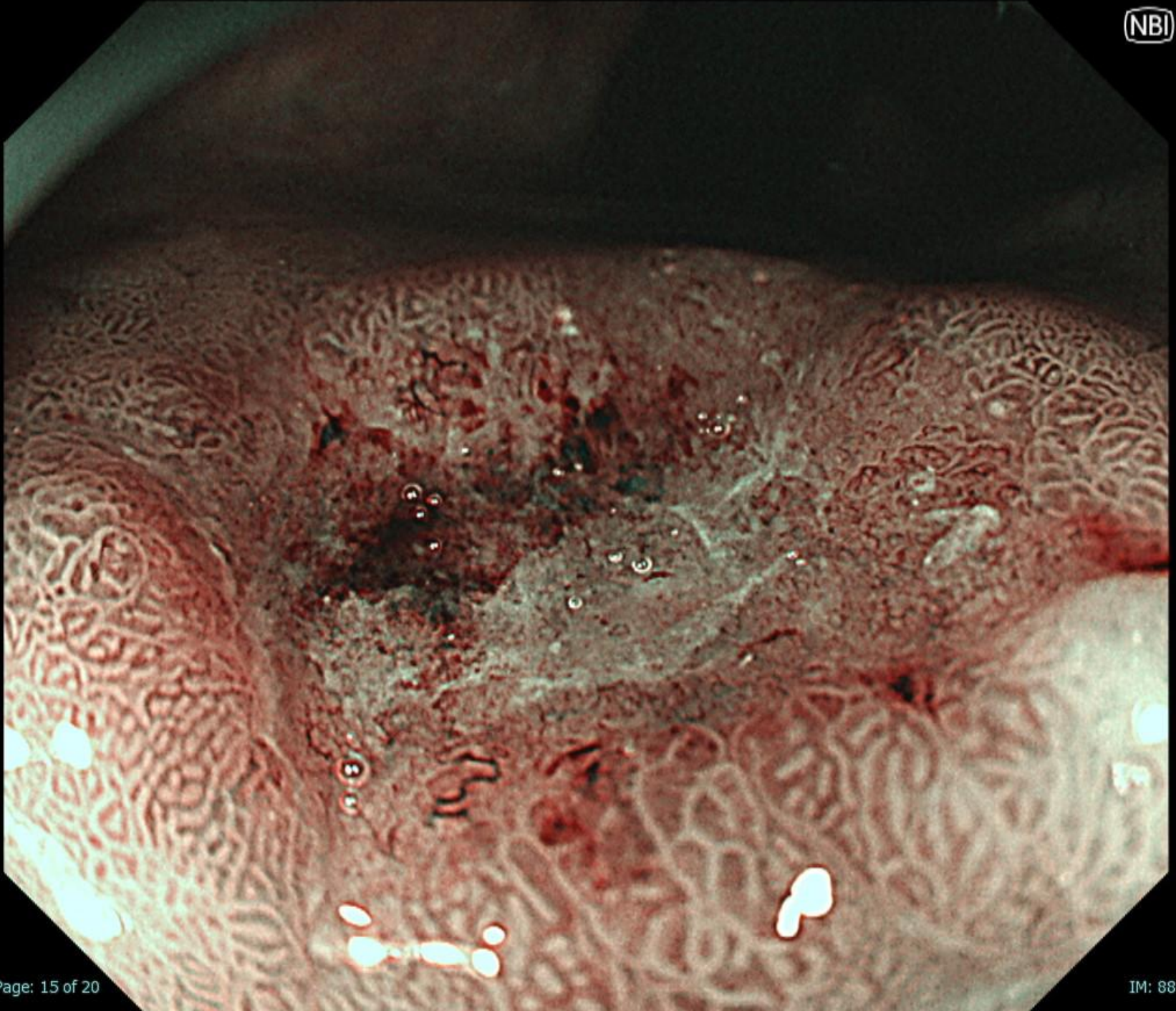

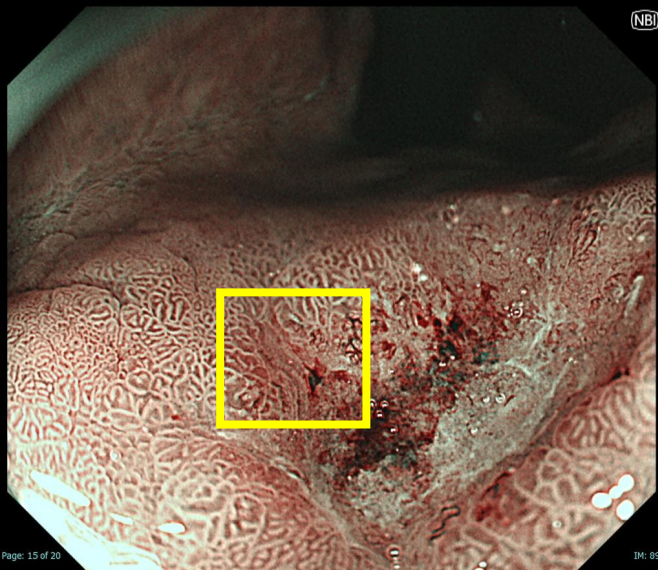

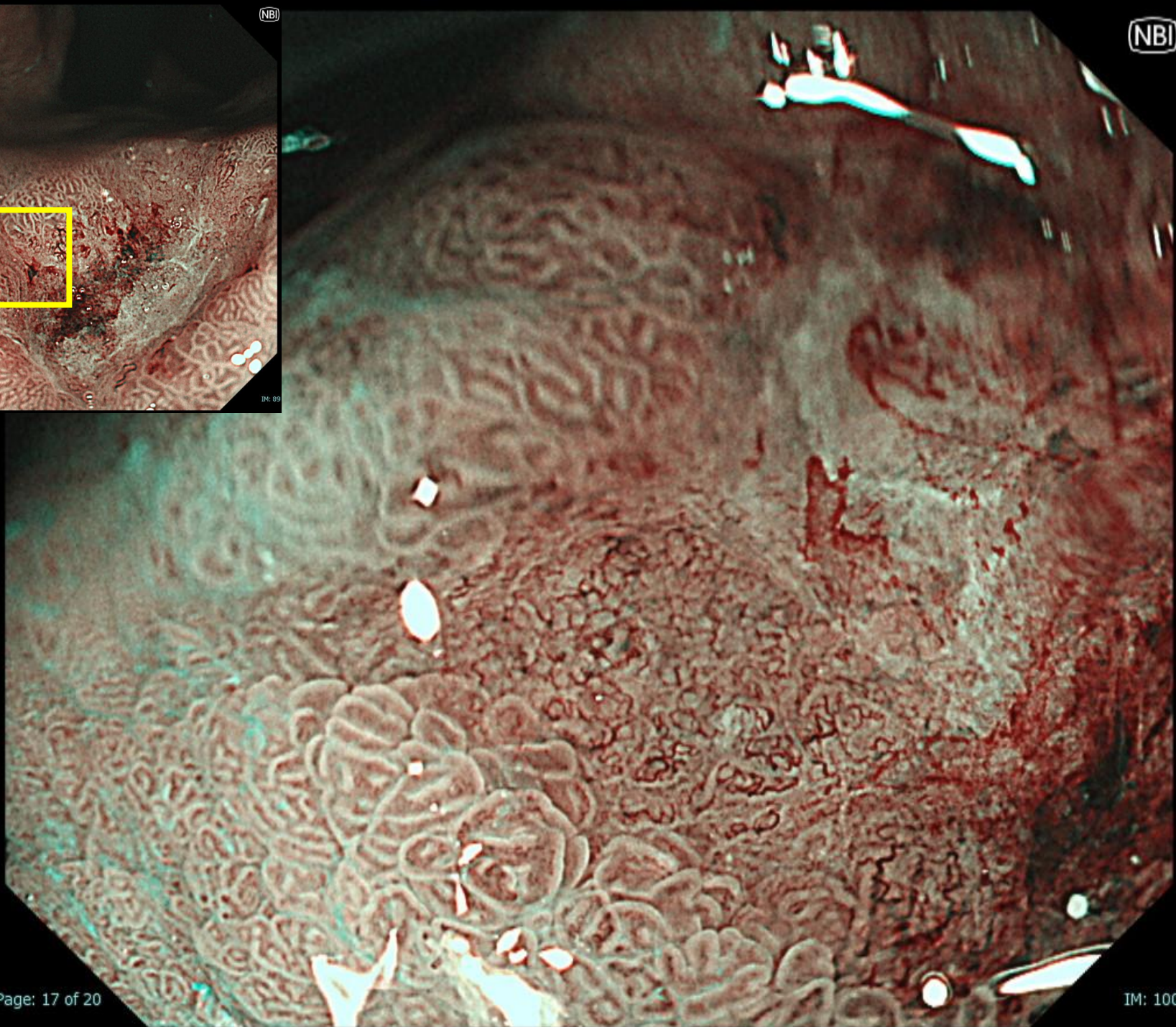

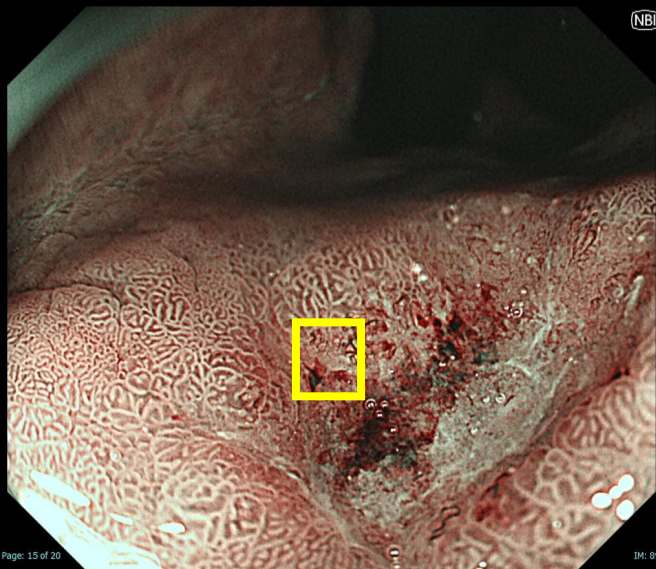

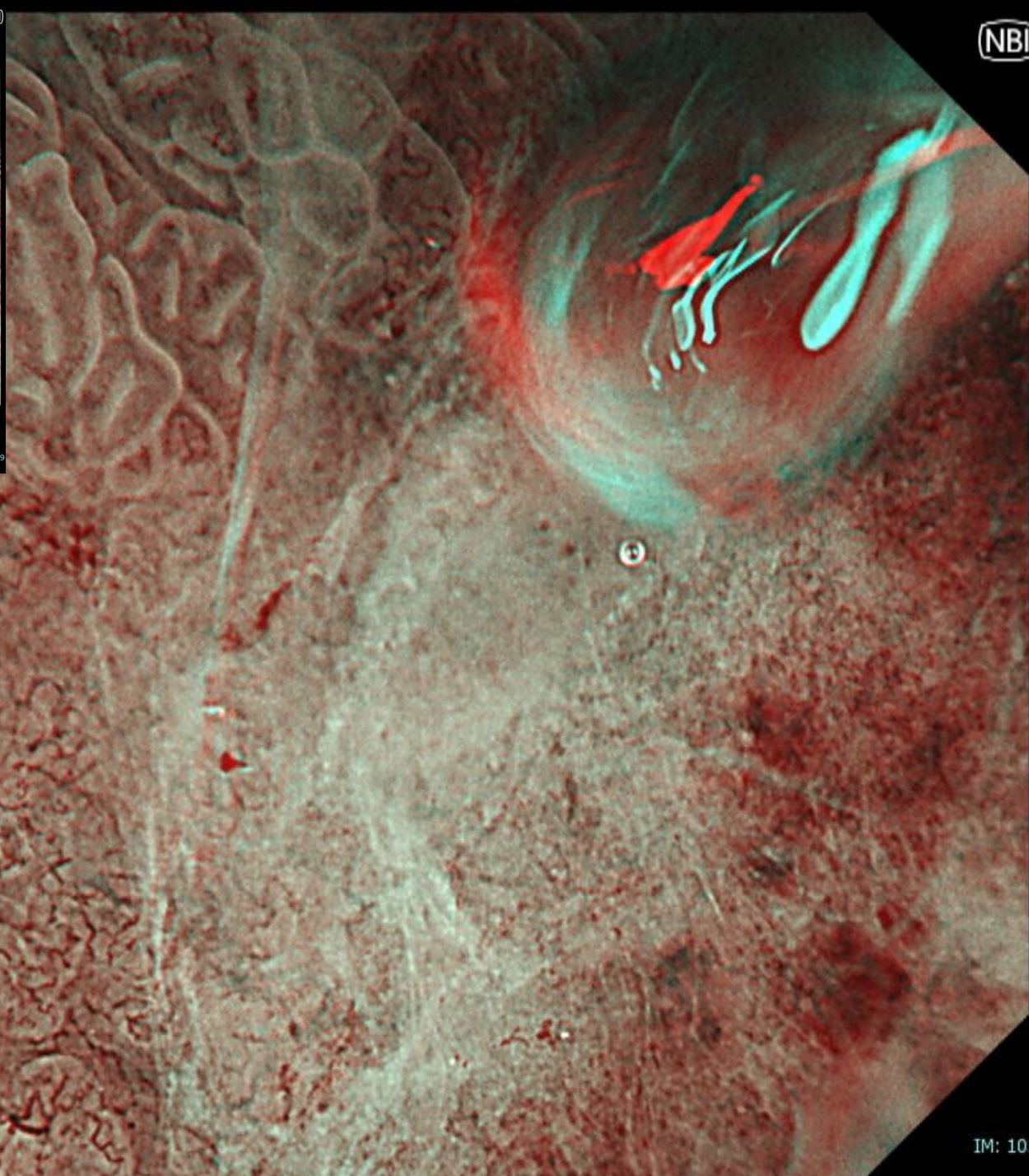

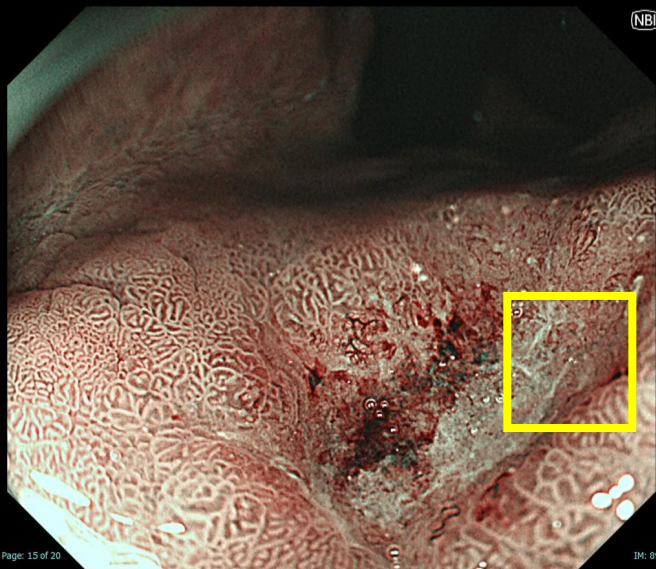

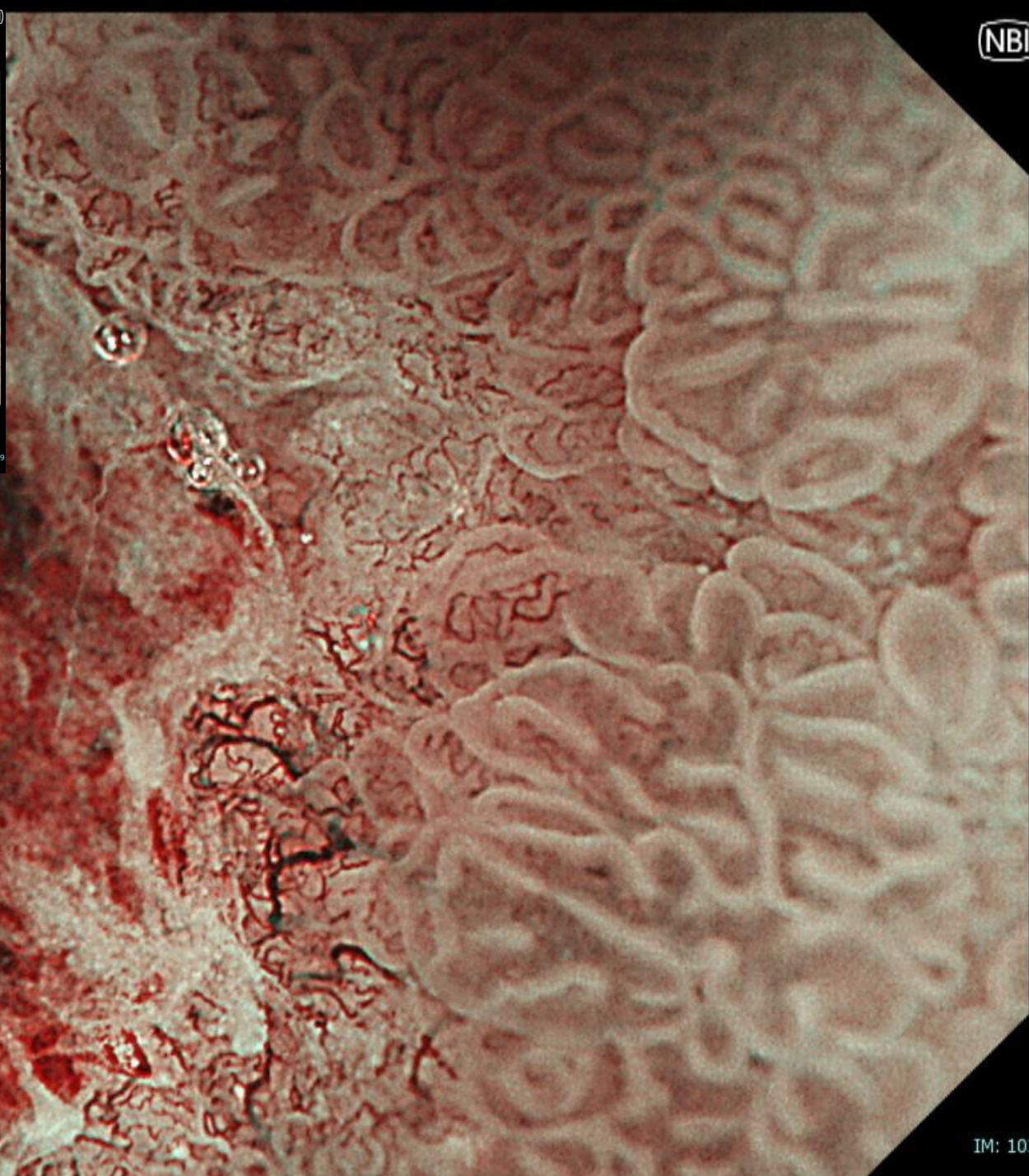

ESD

ESD前

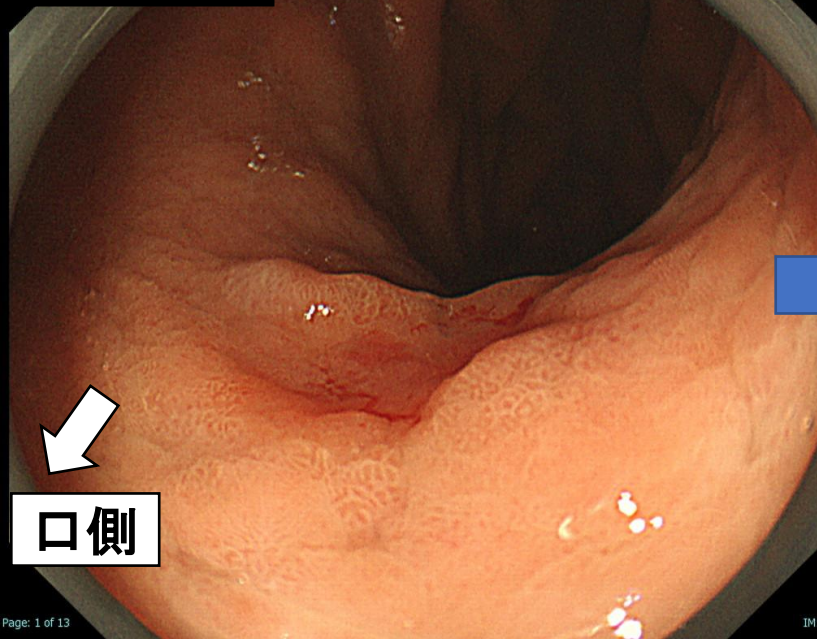

マーキング

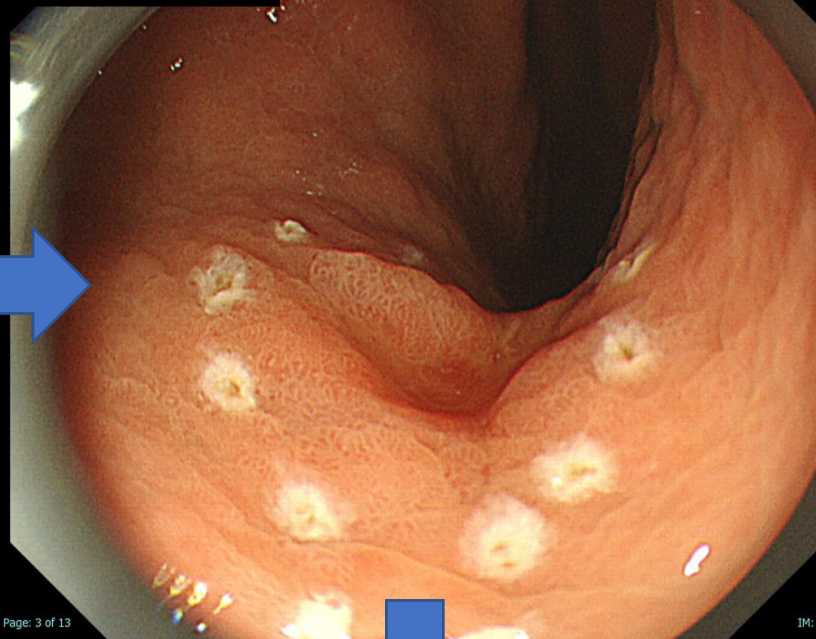

ESD後







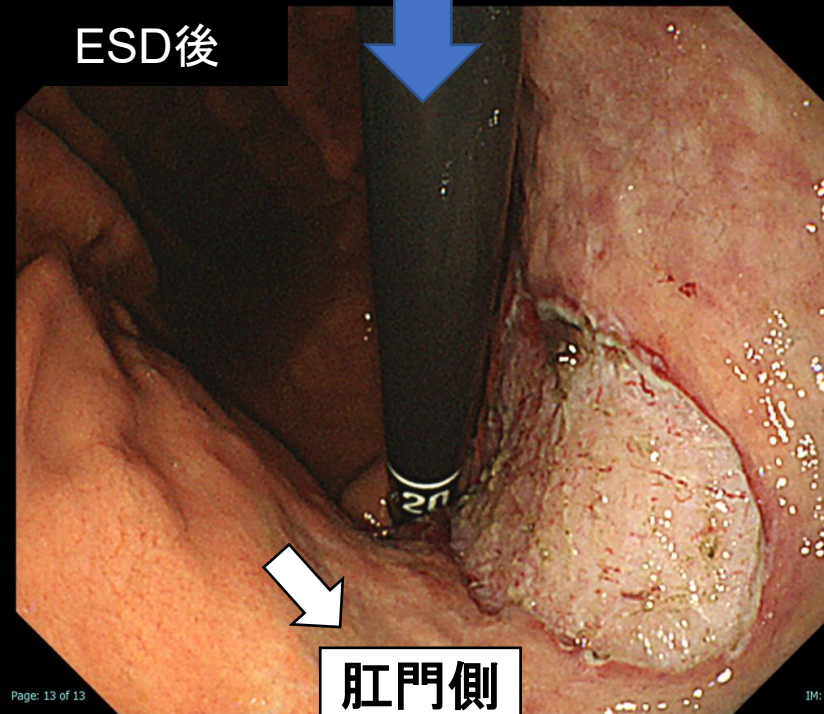

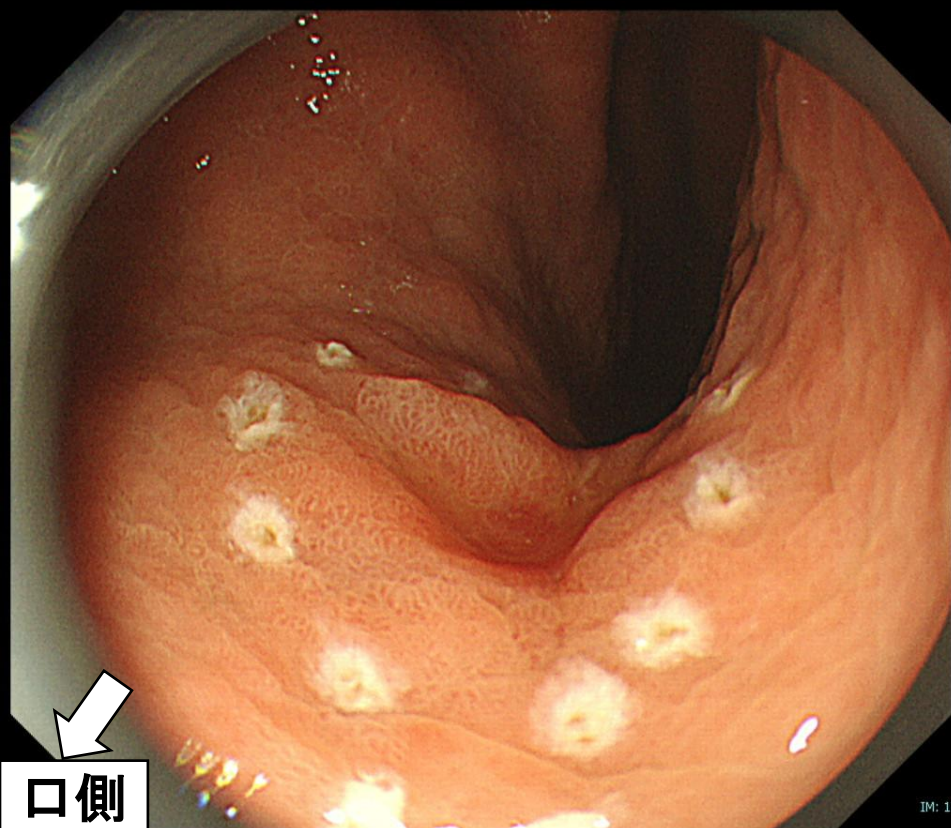

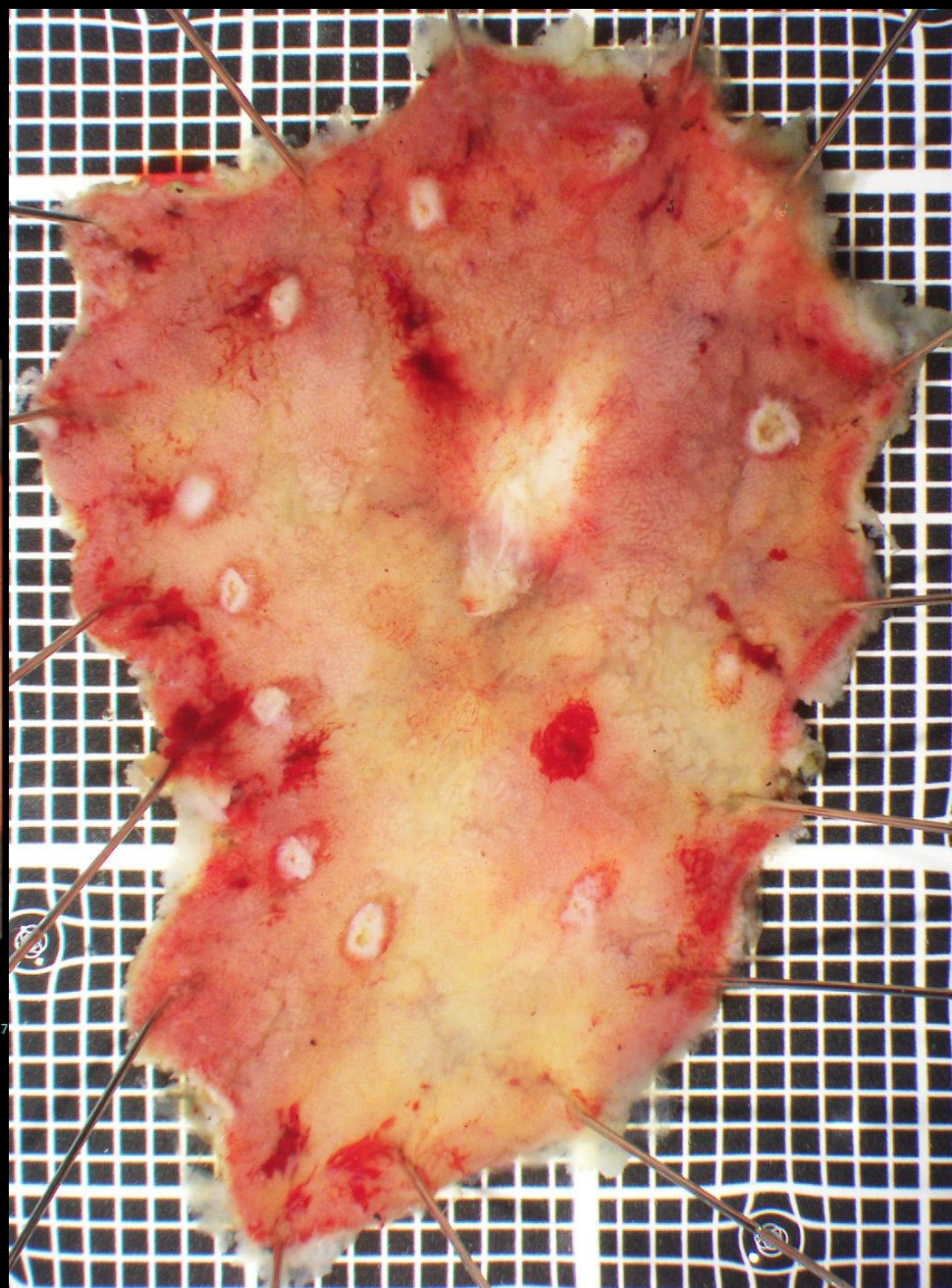

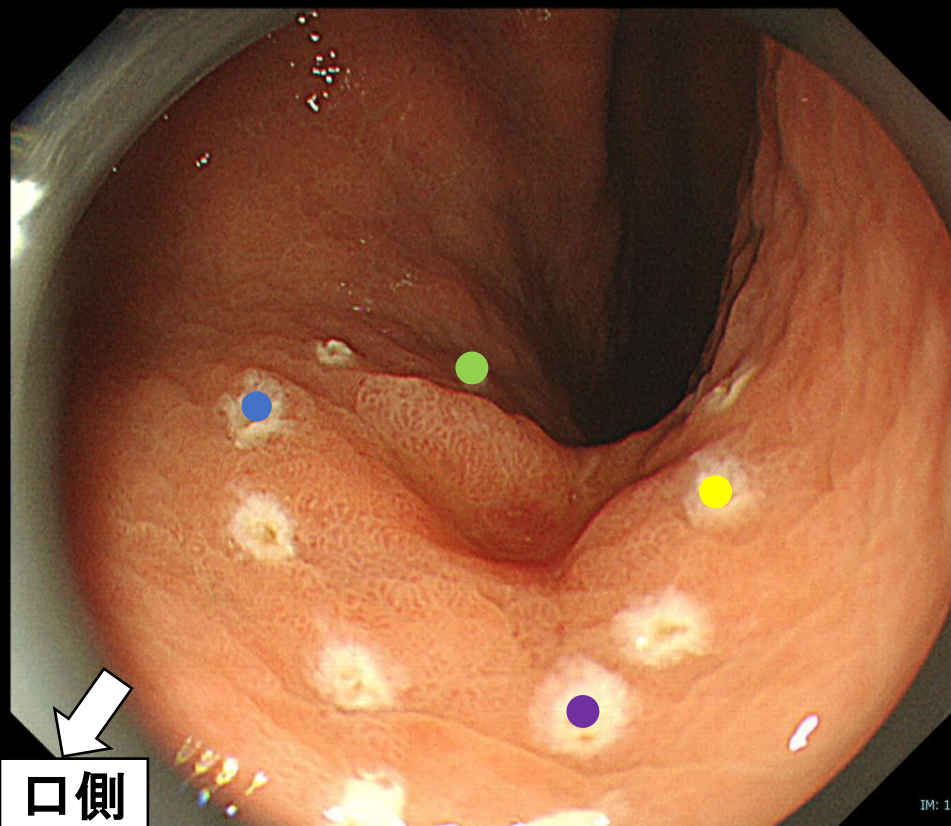

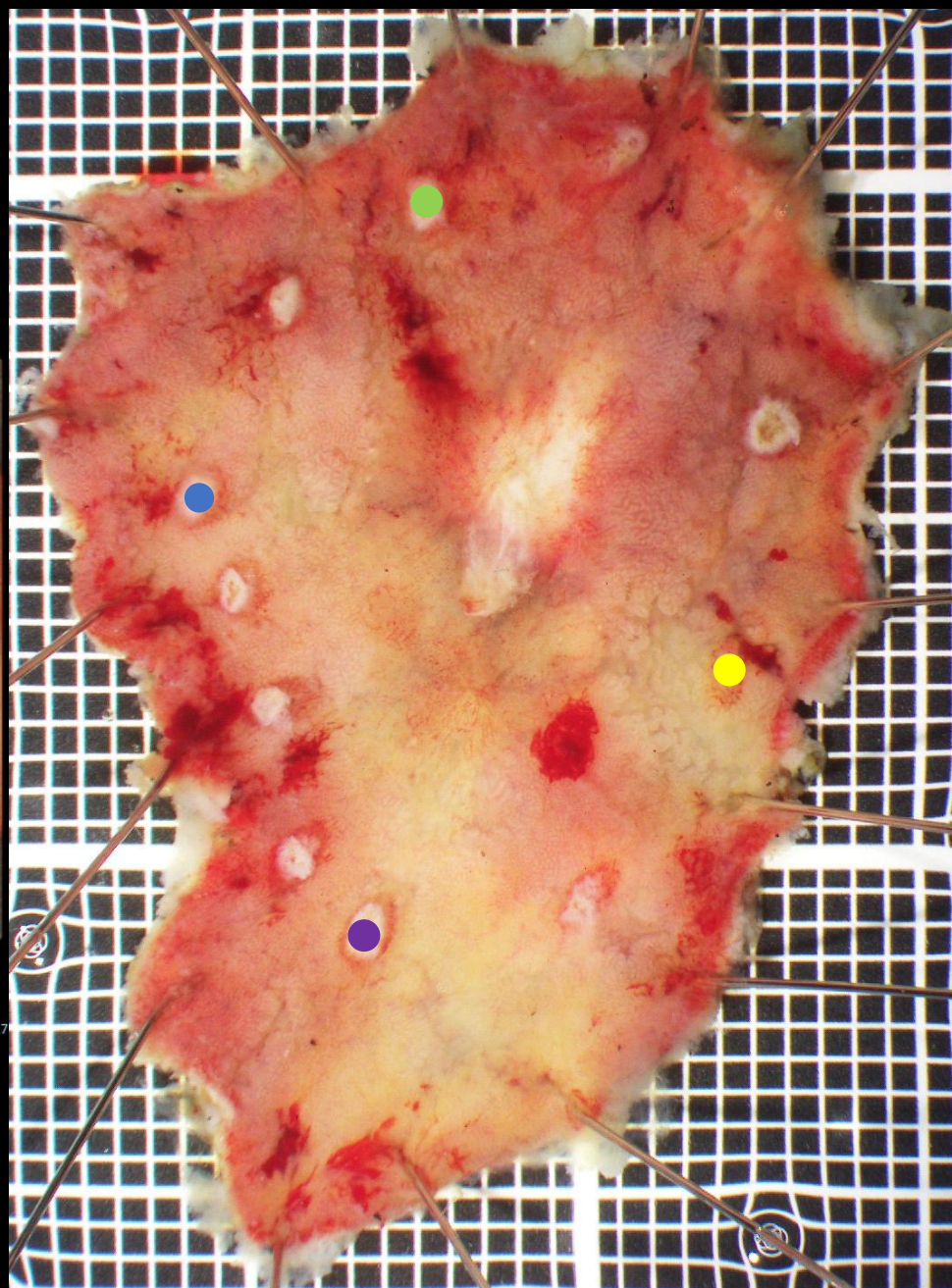

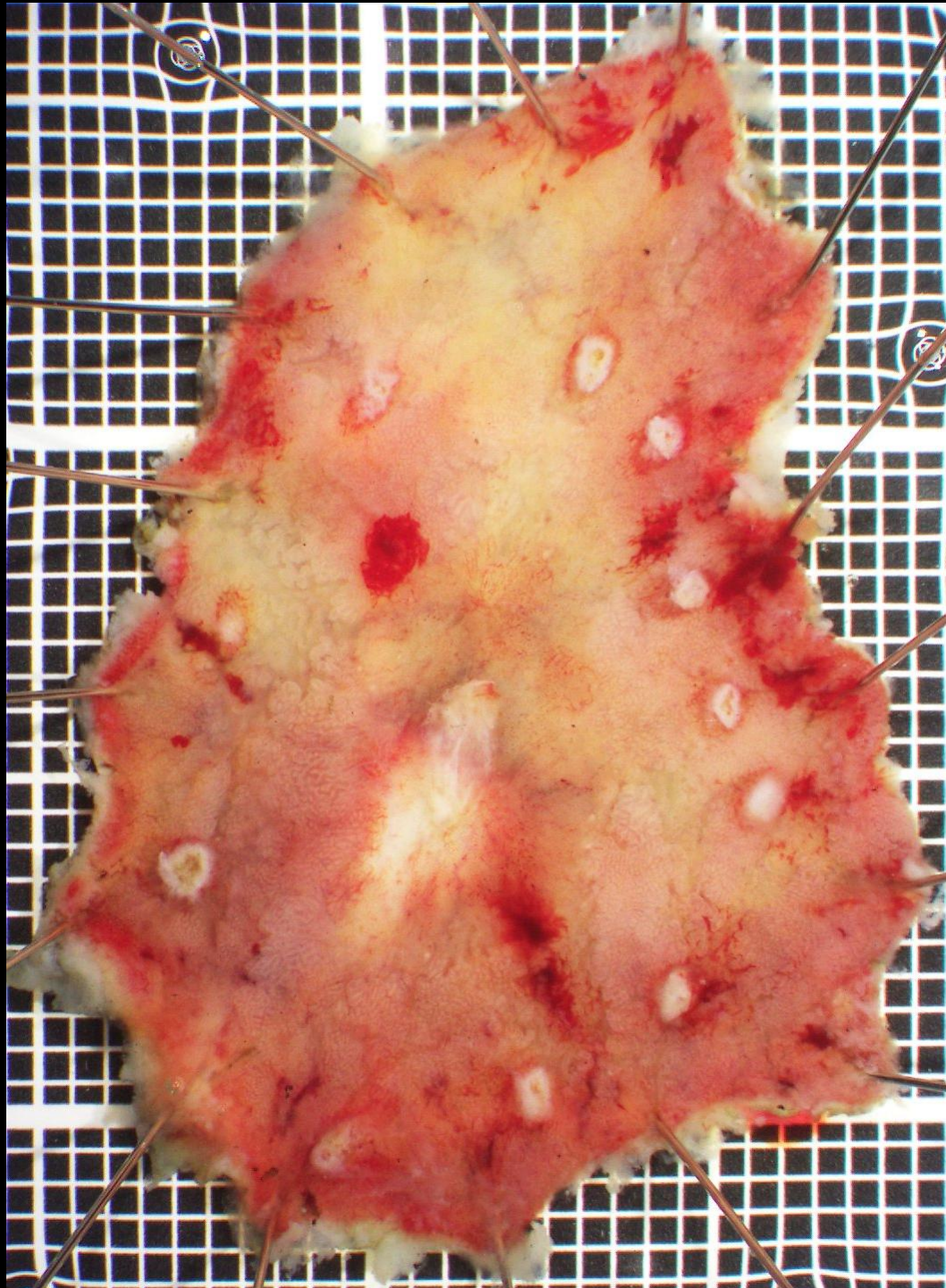

口側



肛門側



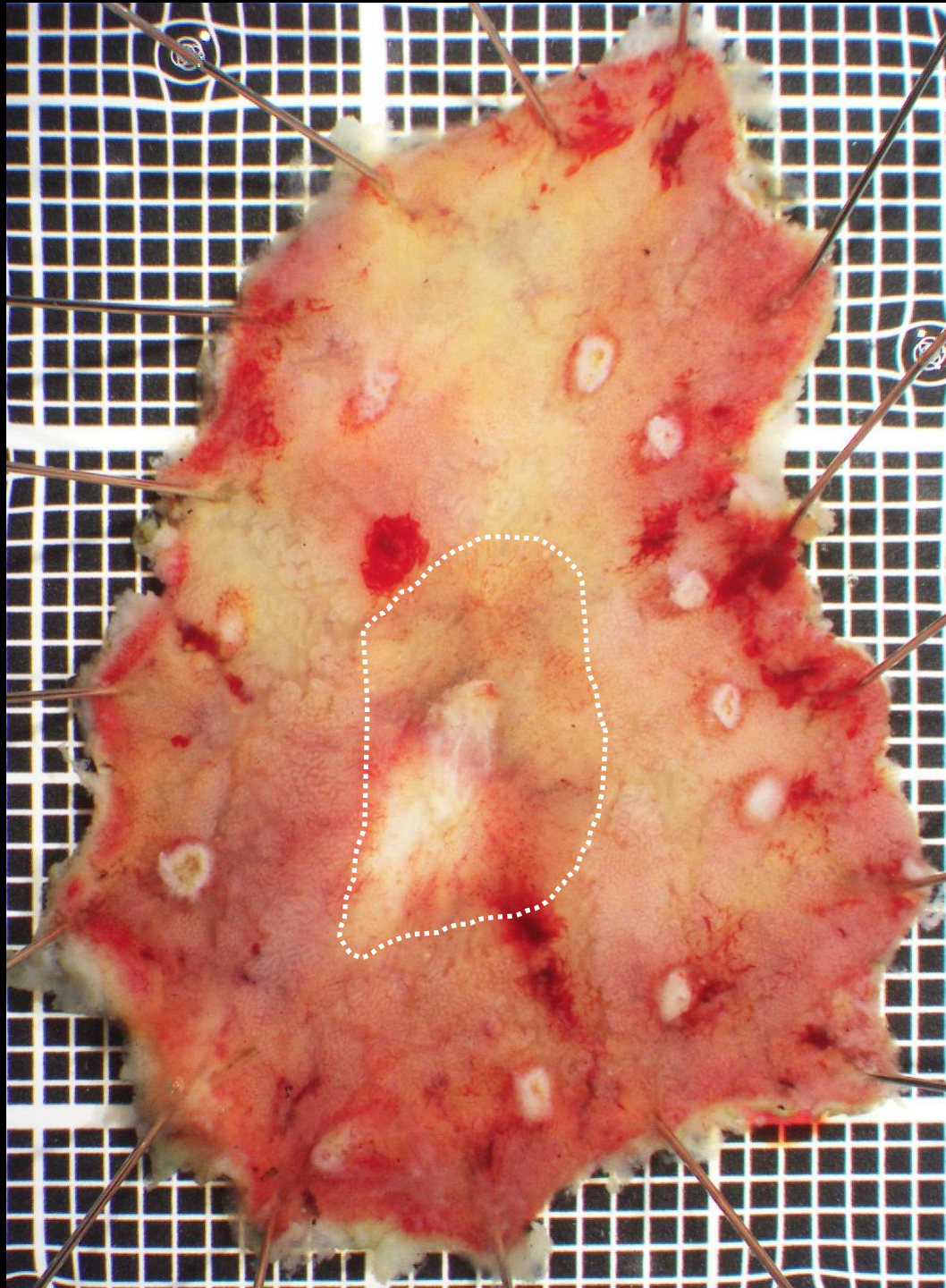

口側





肛門側





口側





肛門側



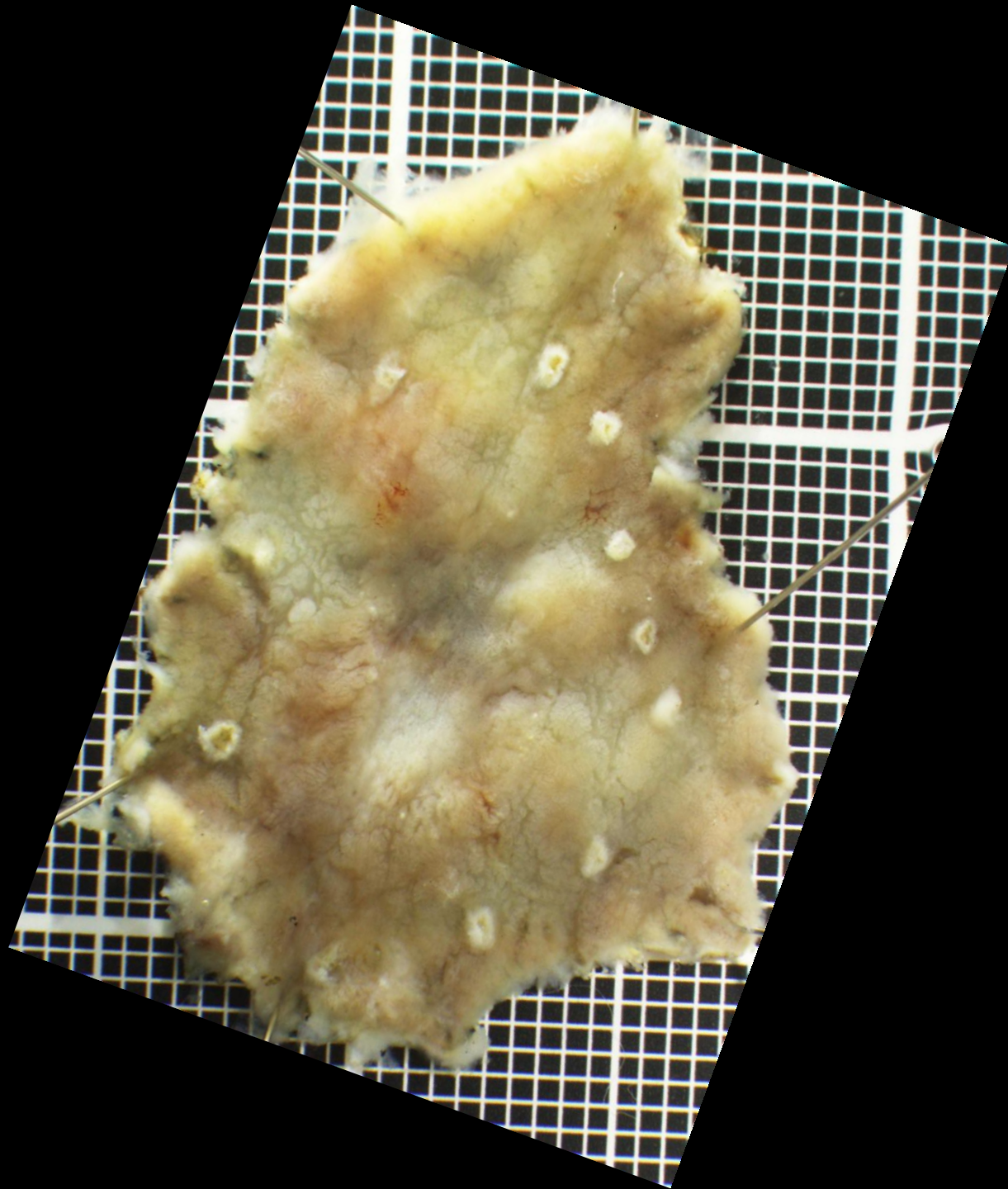

口側





肛門側

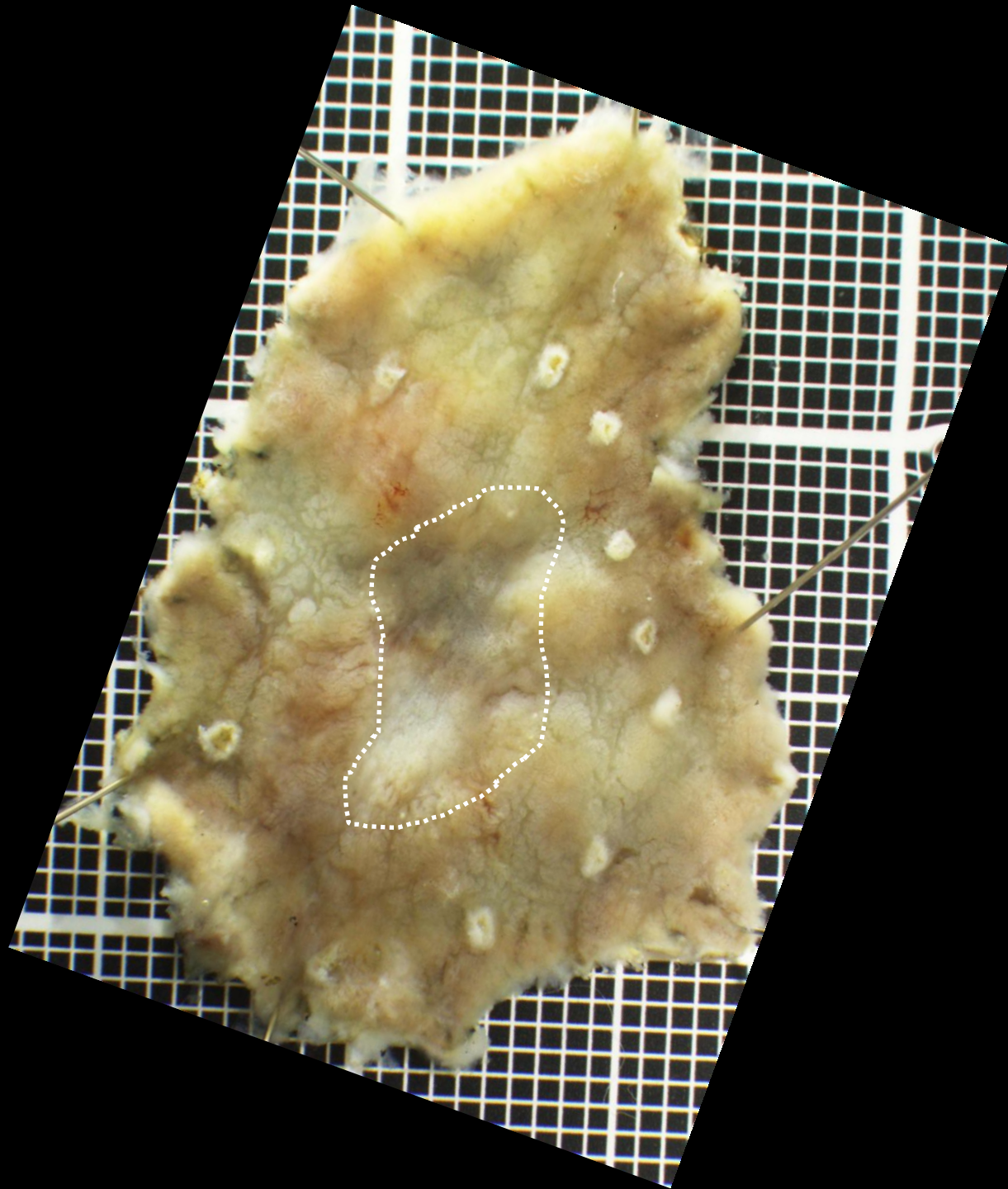

口側



肛門側

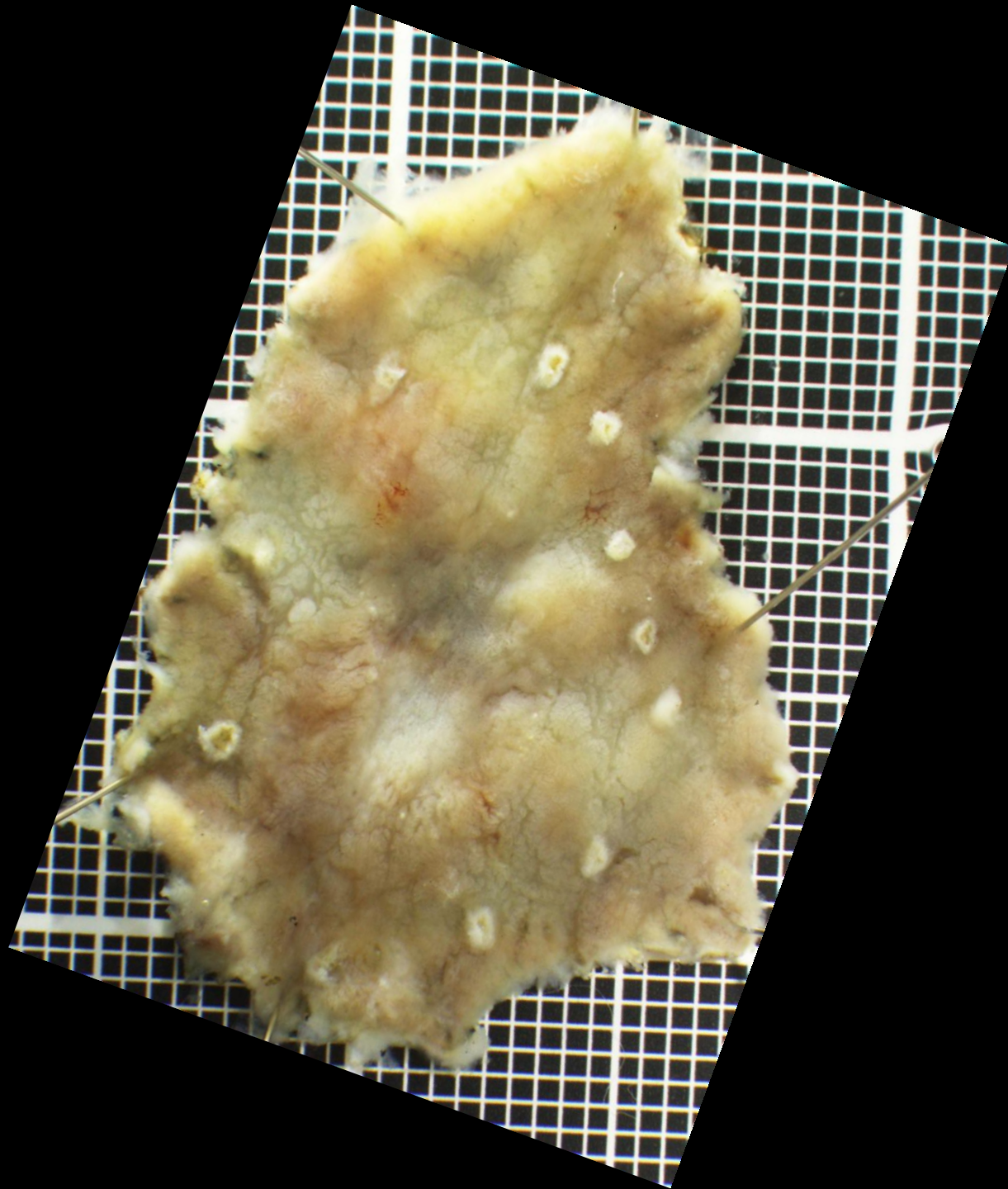

口側



肛門側

口側



肛門側



口側



肛門側





口側





肛門側





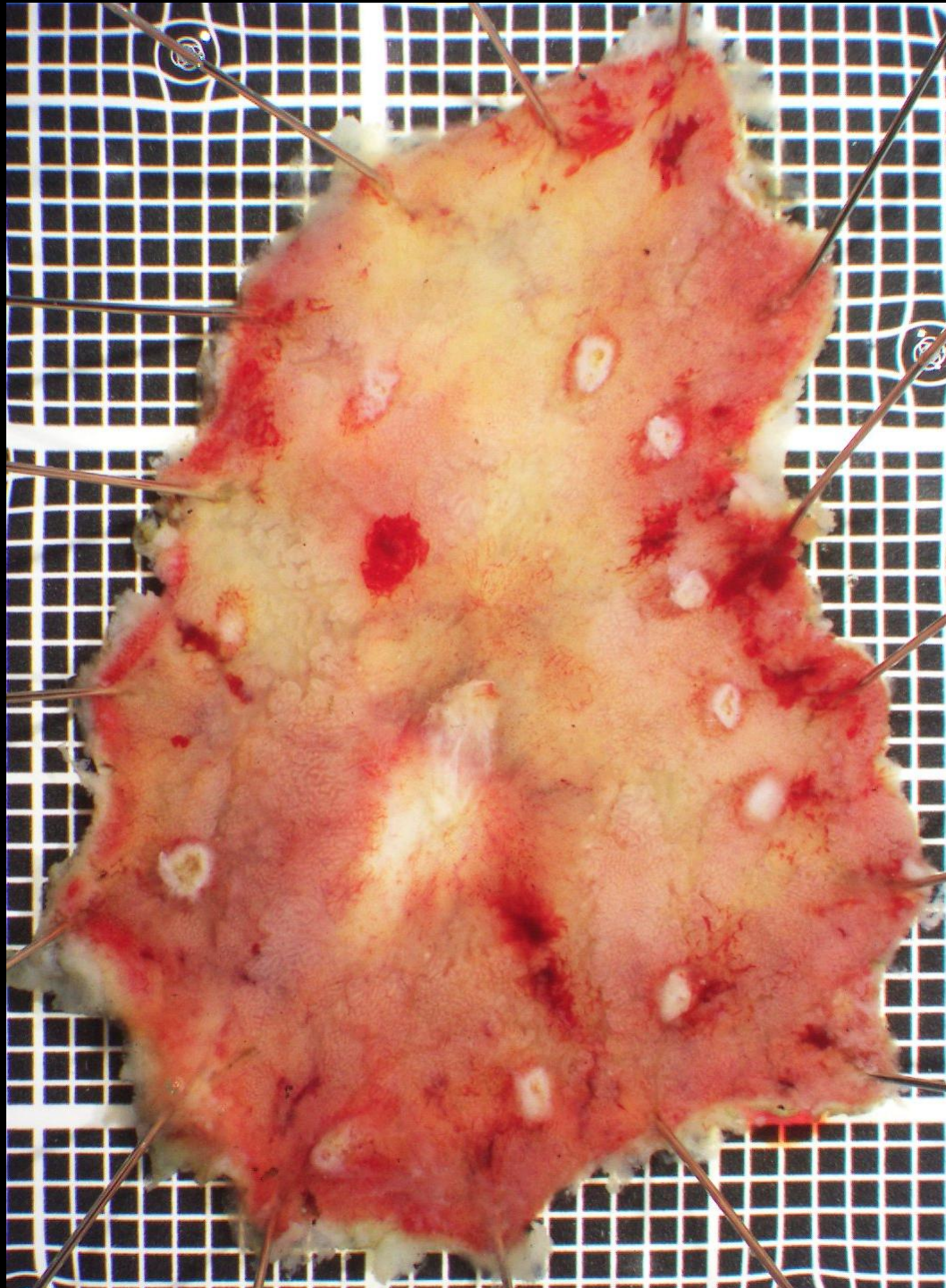

口側



肛門側







口側



肛門側





①

口側





⑭

肛門側



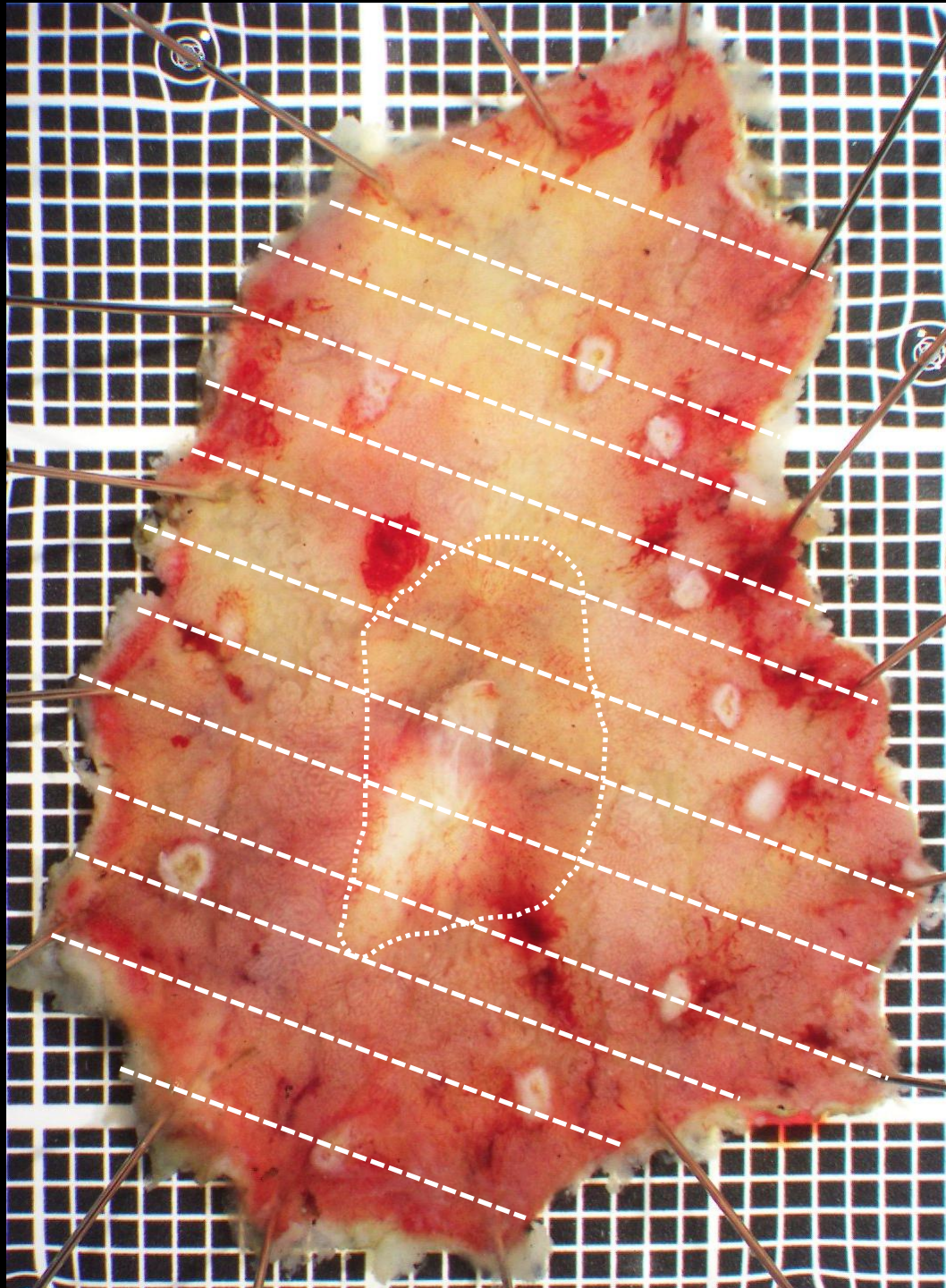



口側





肛門側





口側





肛門側





口側



肛門側



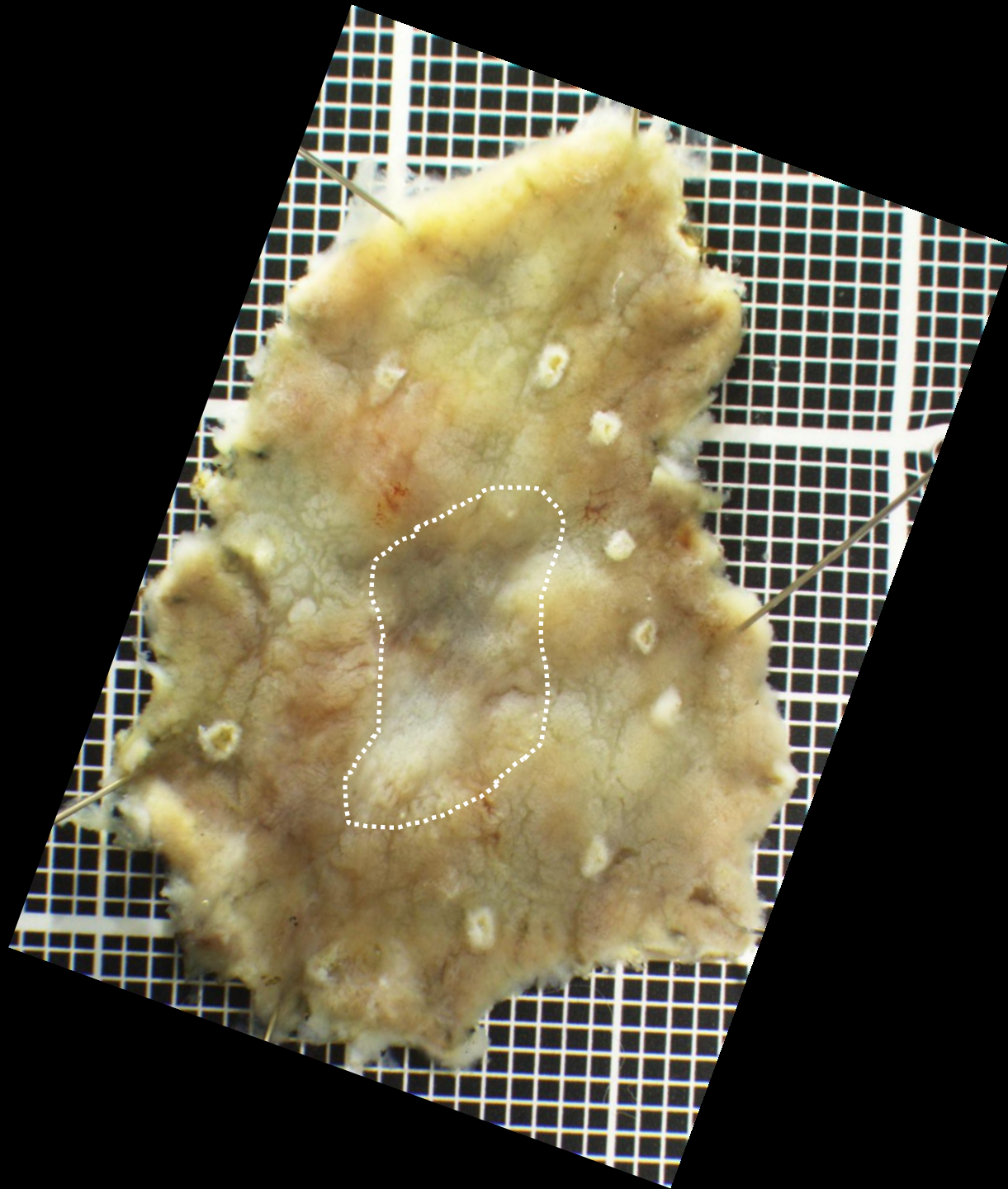

口側



肛門側





①

口側



⑭

肛門側





口側



肛門側



口側







肛門側

口側





肛門側





口側



肛門側



①

口側

肛門側



⑭





口側





肛門側







口側





肛門側





①

口側



肛門側



⑭



①

口側

肛門側



⑭



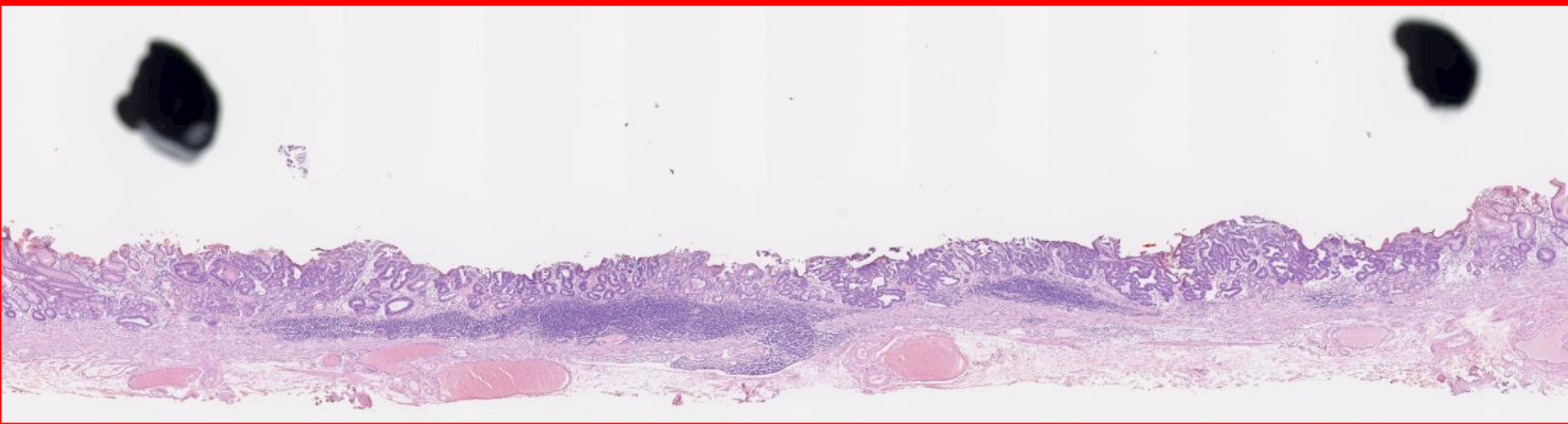

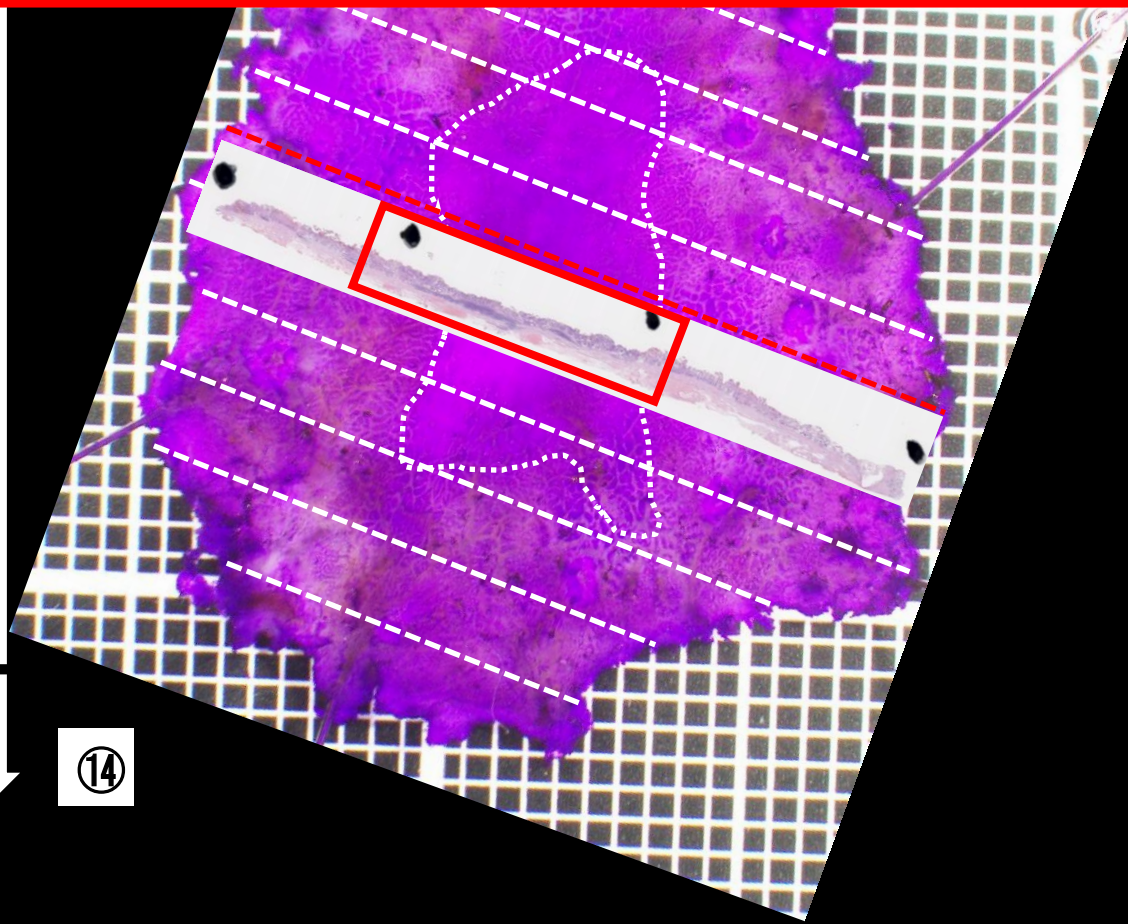

⑭

↓
肛門側



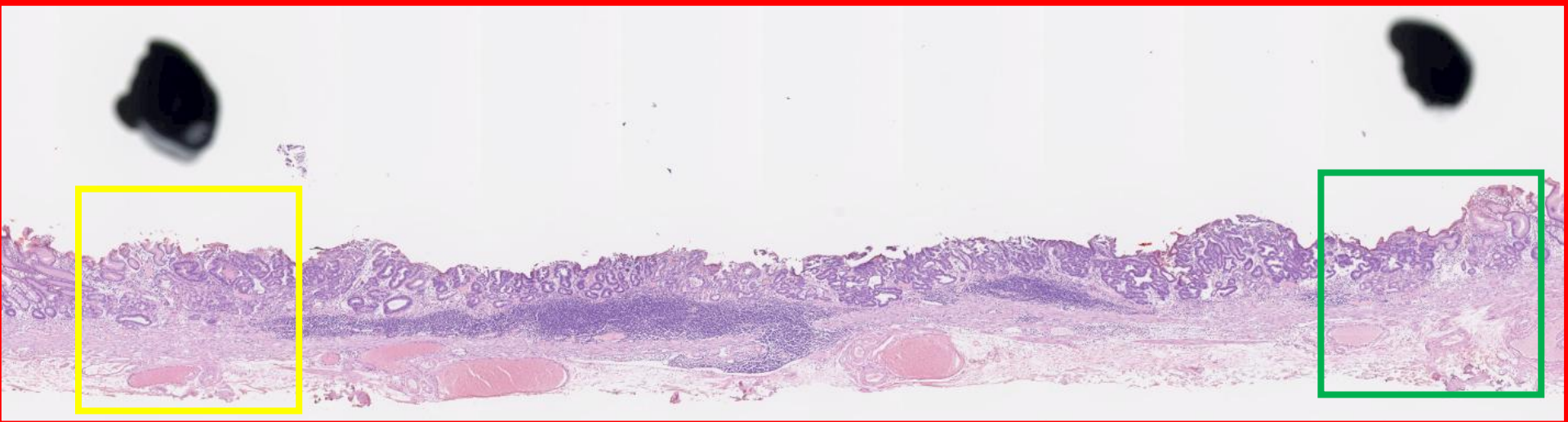

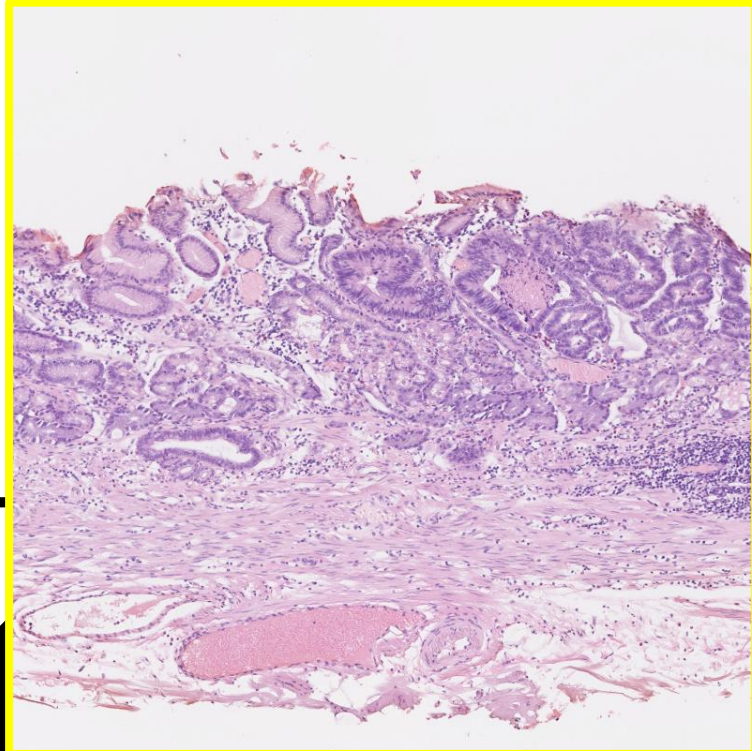

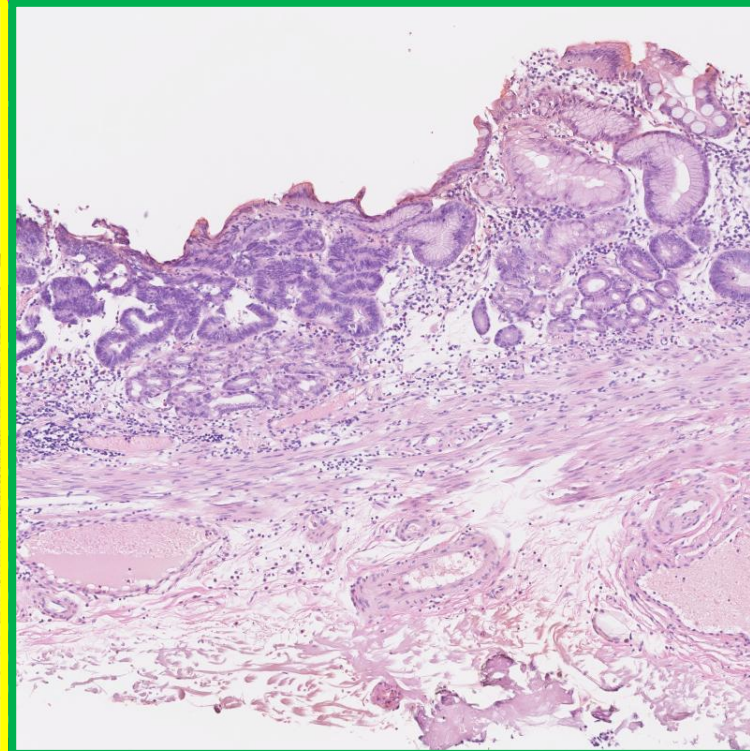

↓
肛門側



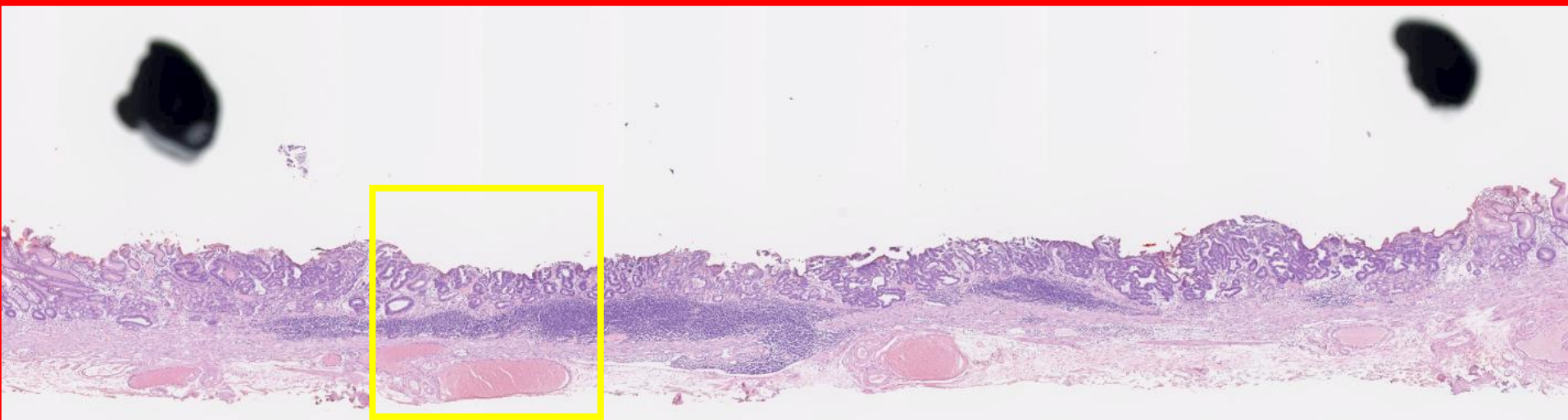

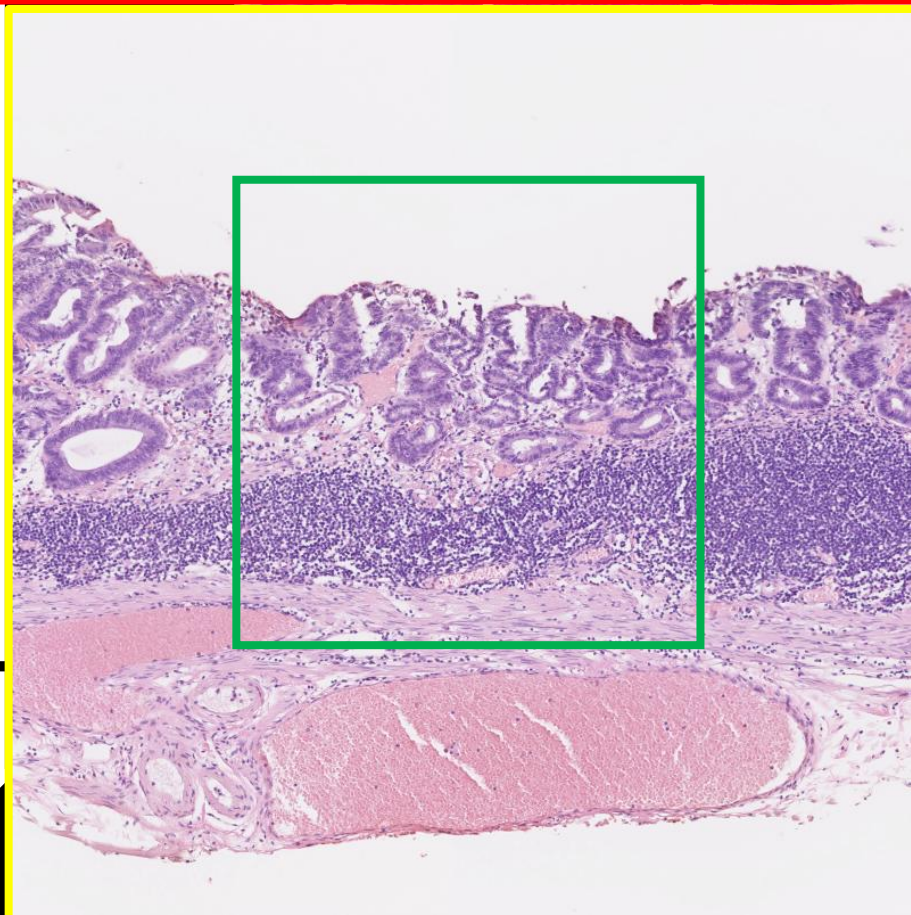

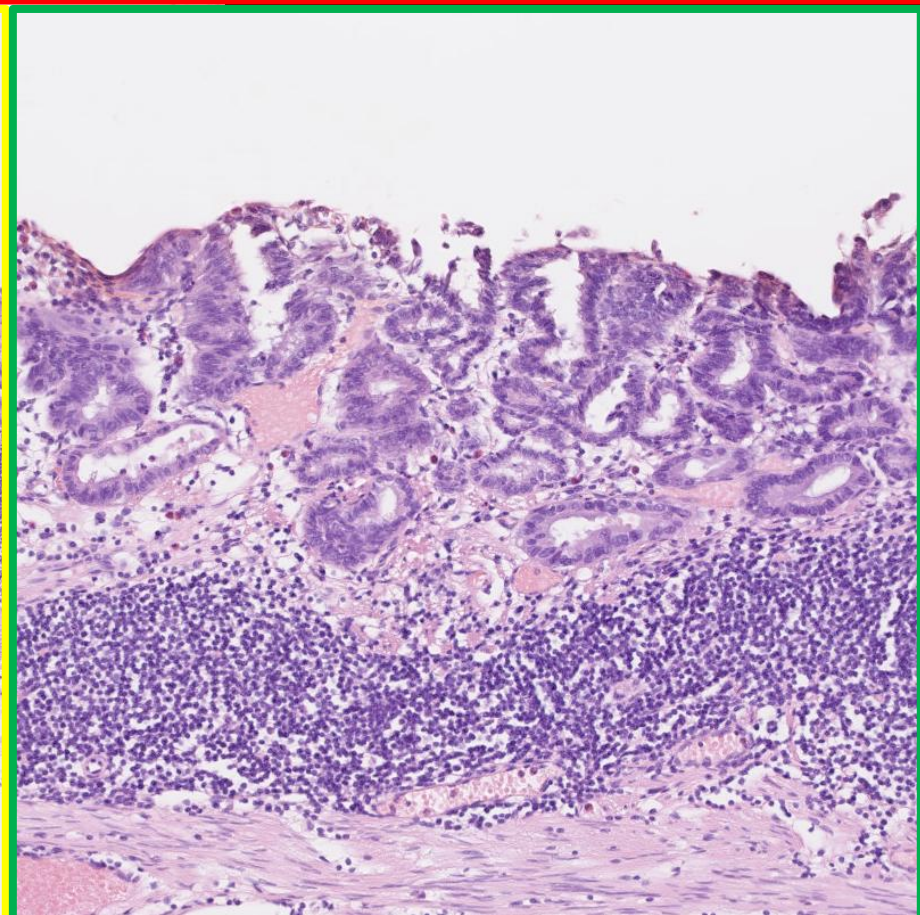

①

口側

肛門側



⑭



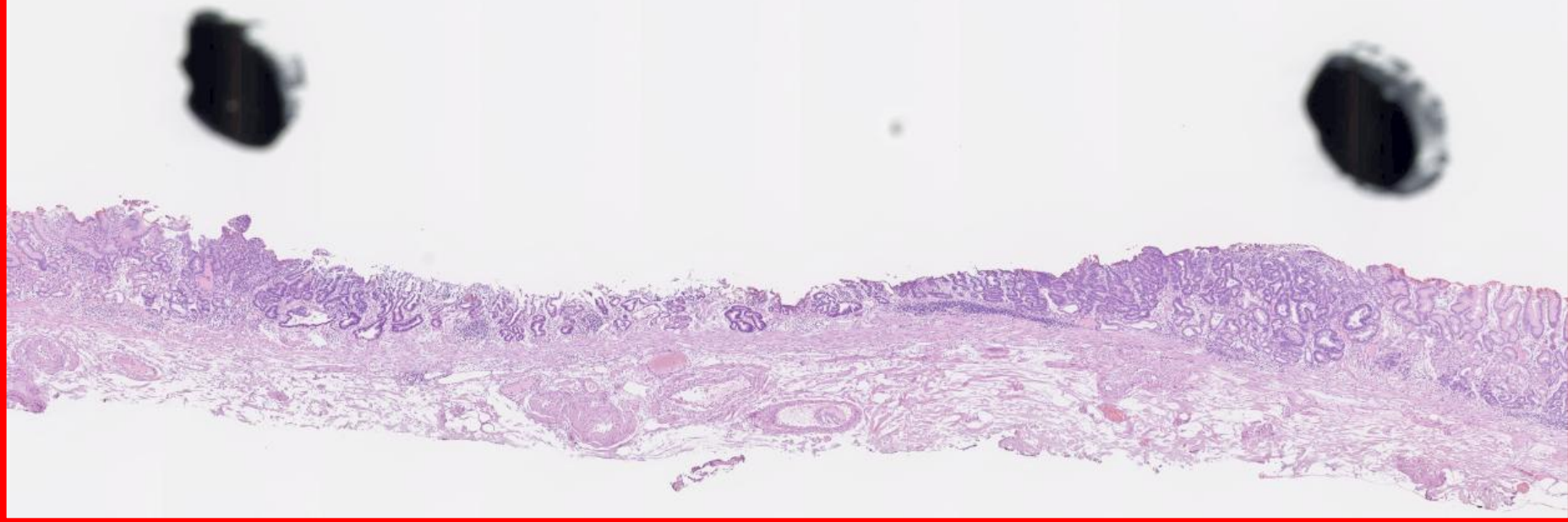

⑭

↓
肛門側



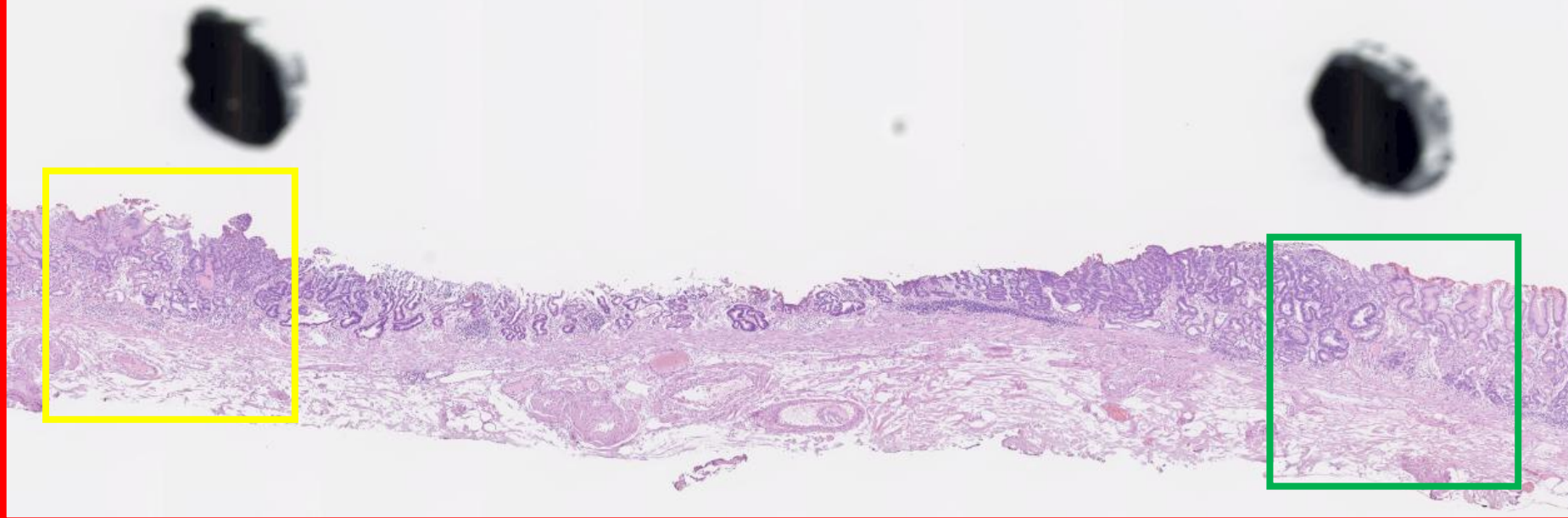

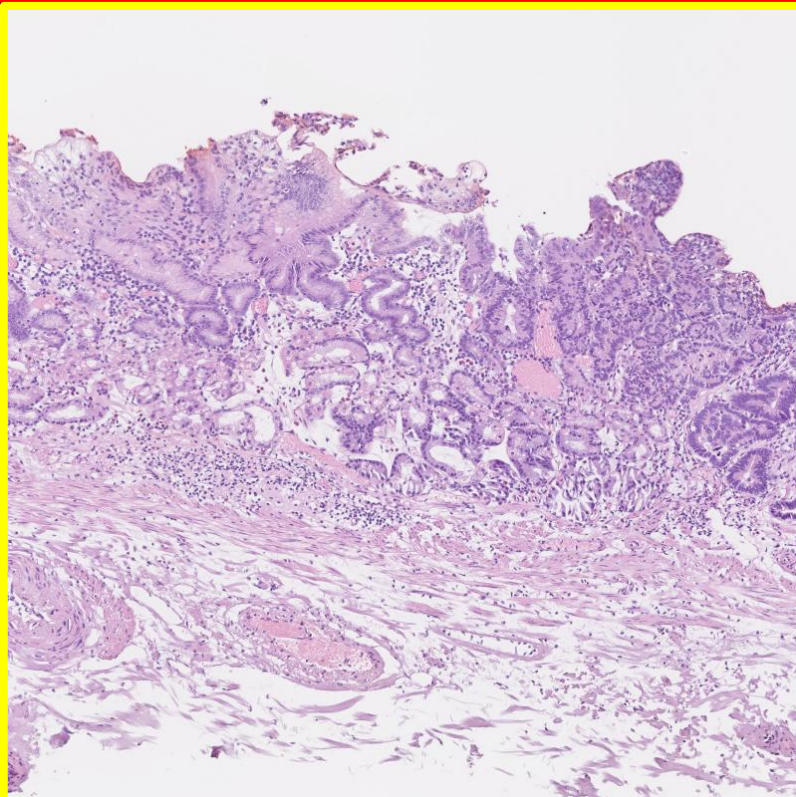

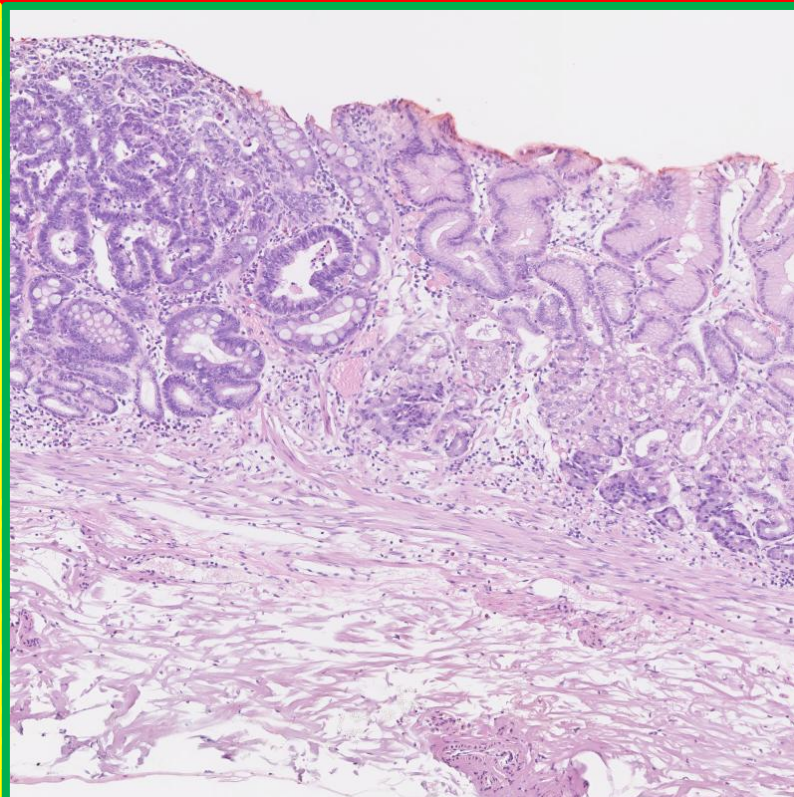

↓
肛門側



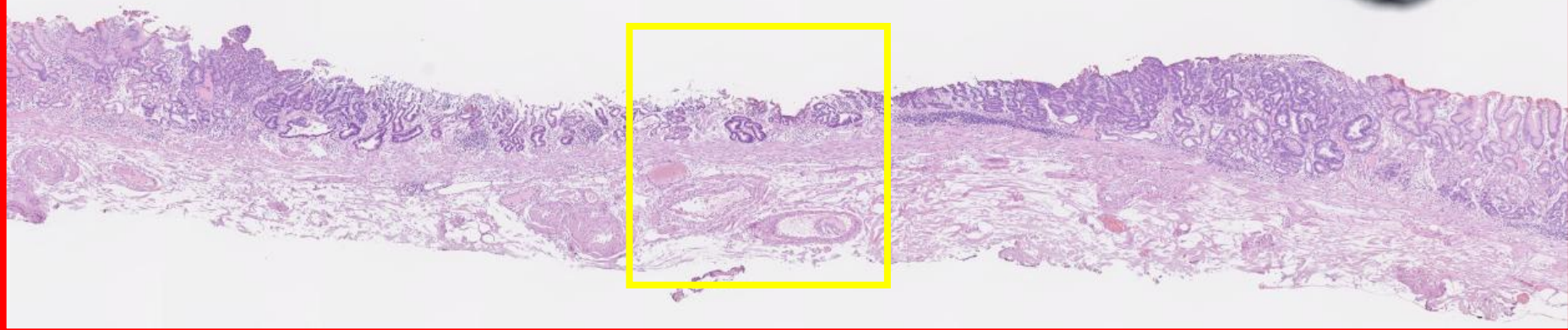

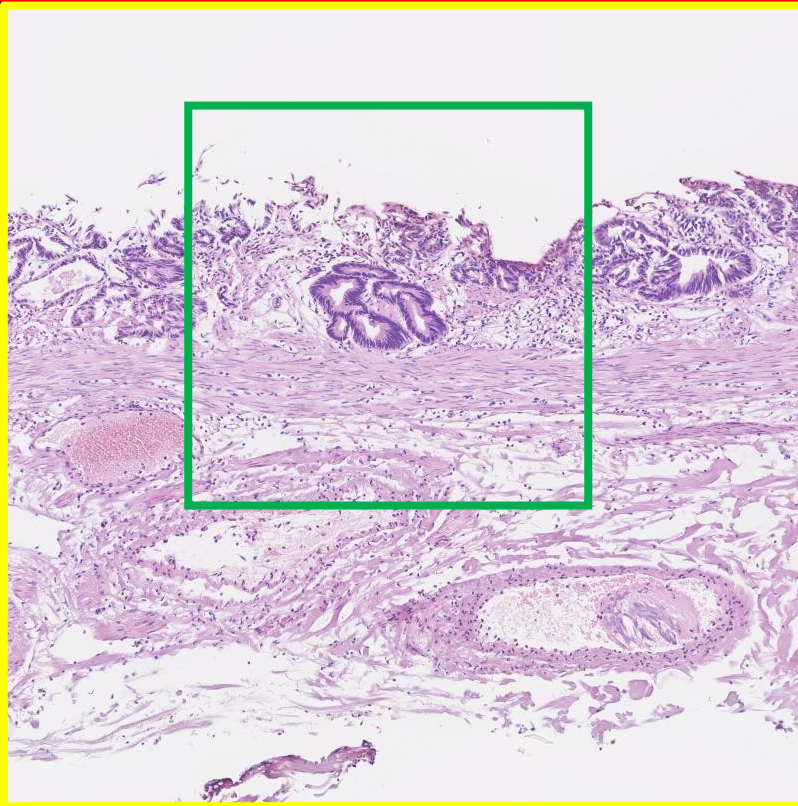

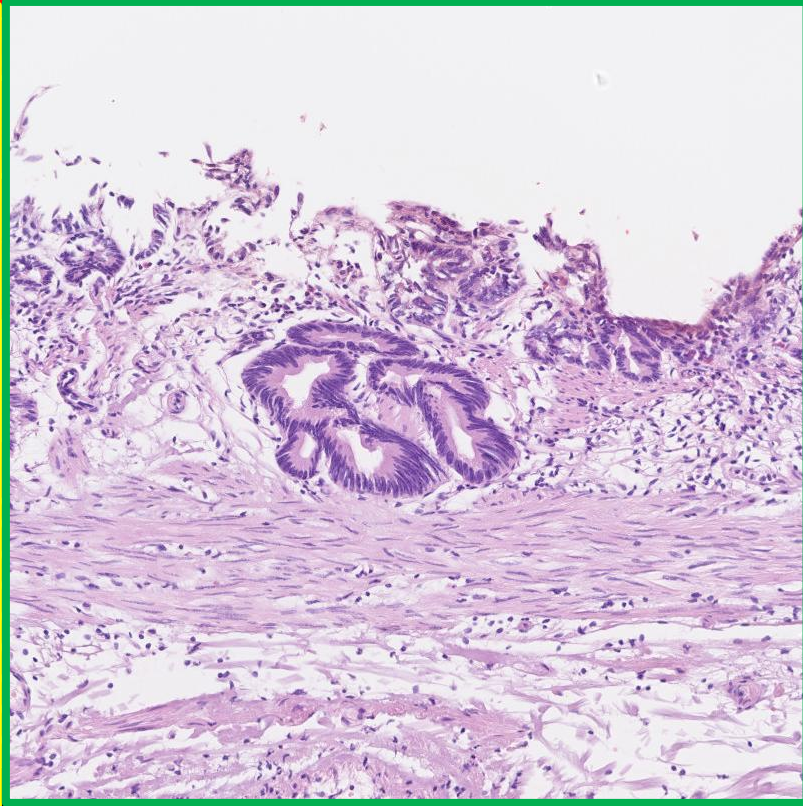

↓
肛門側

①

口側



肛門側



⑭



①

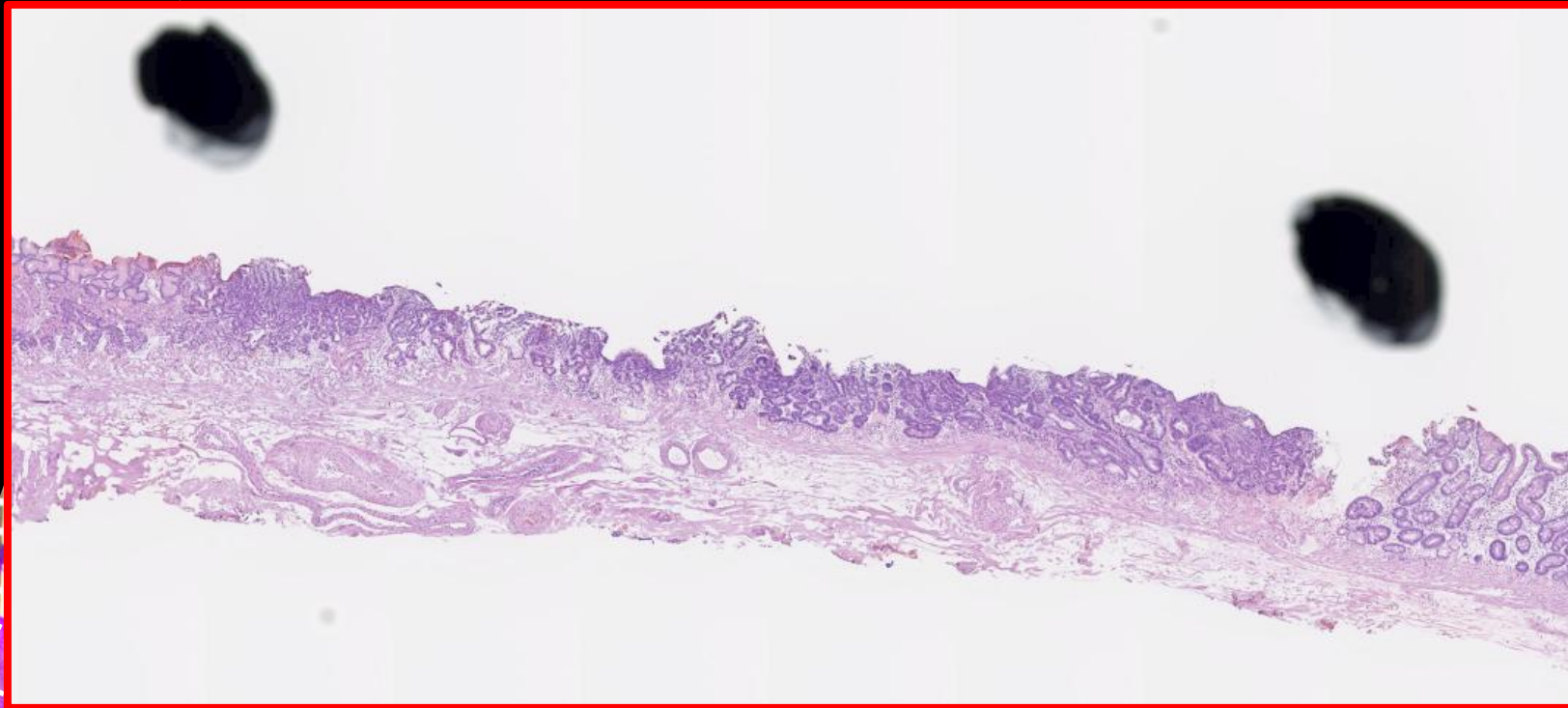

⑭



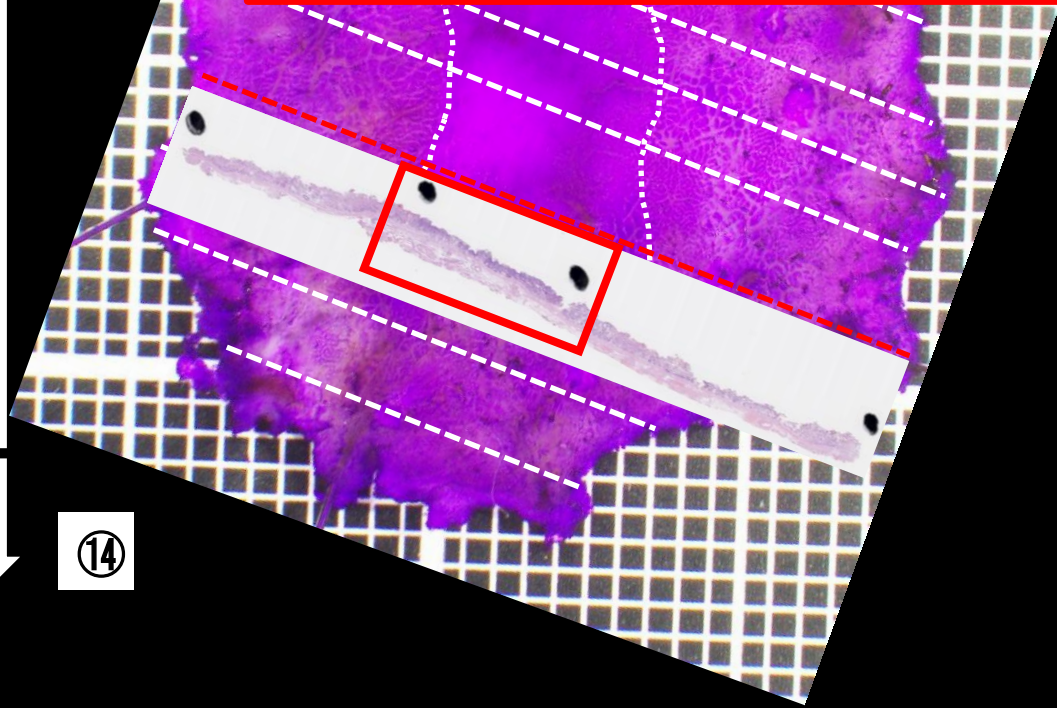

↓
肛門側

①



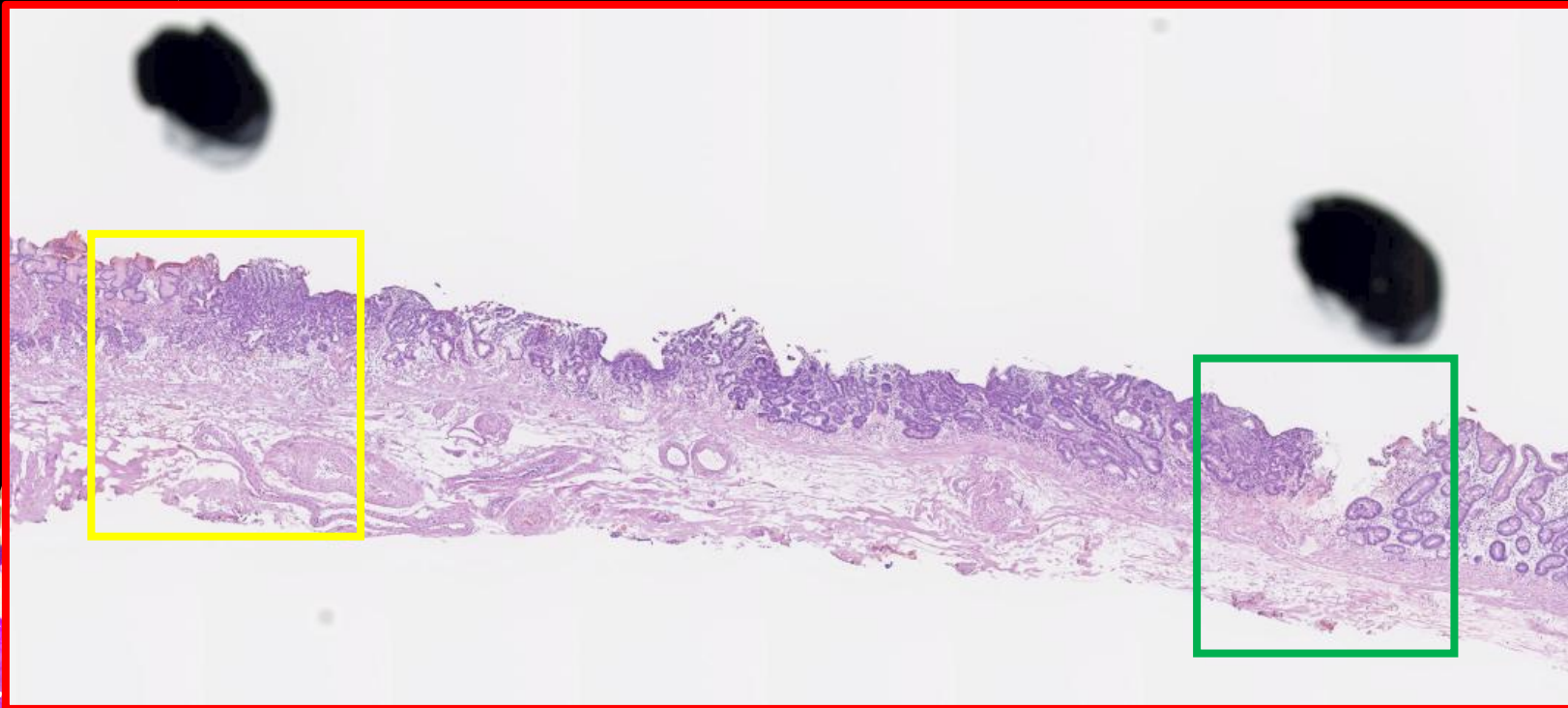

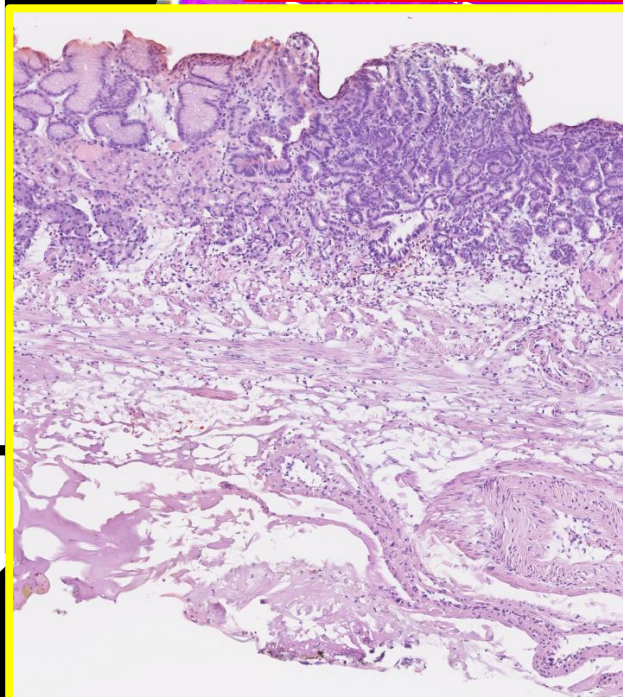

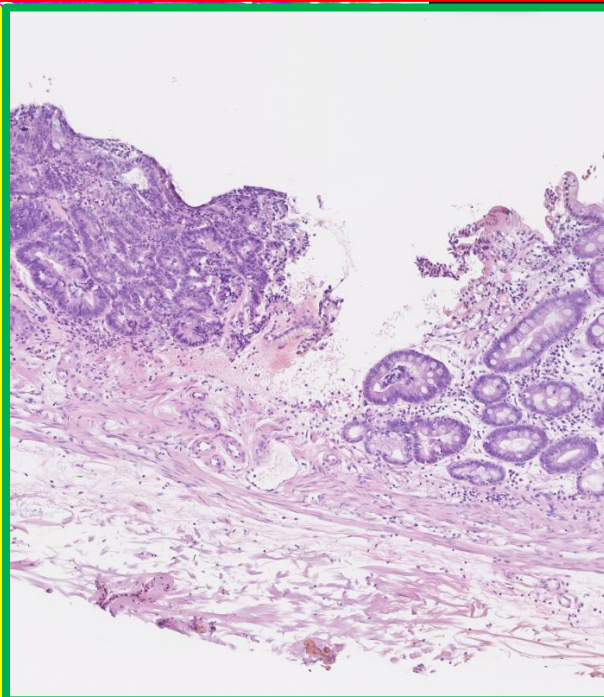

肛門側

①



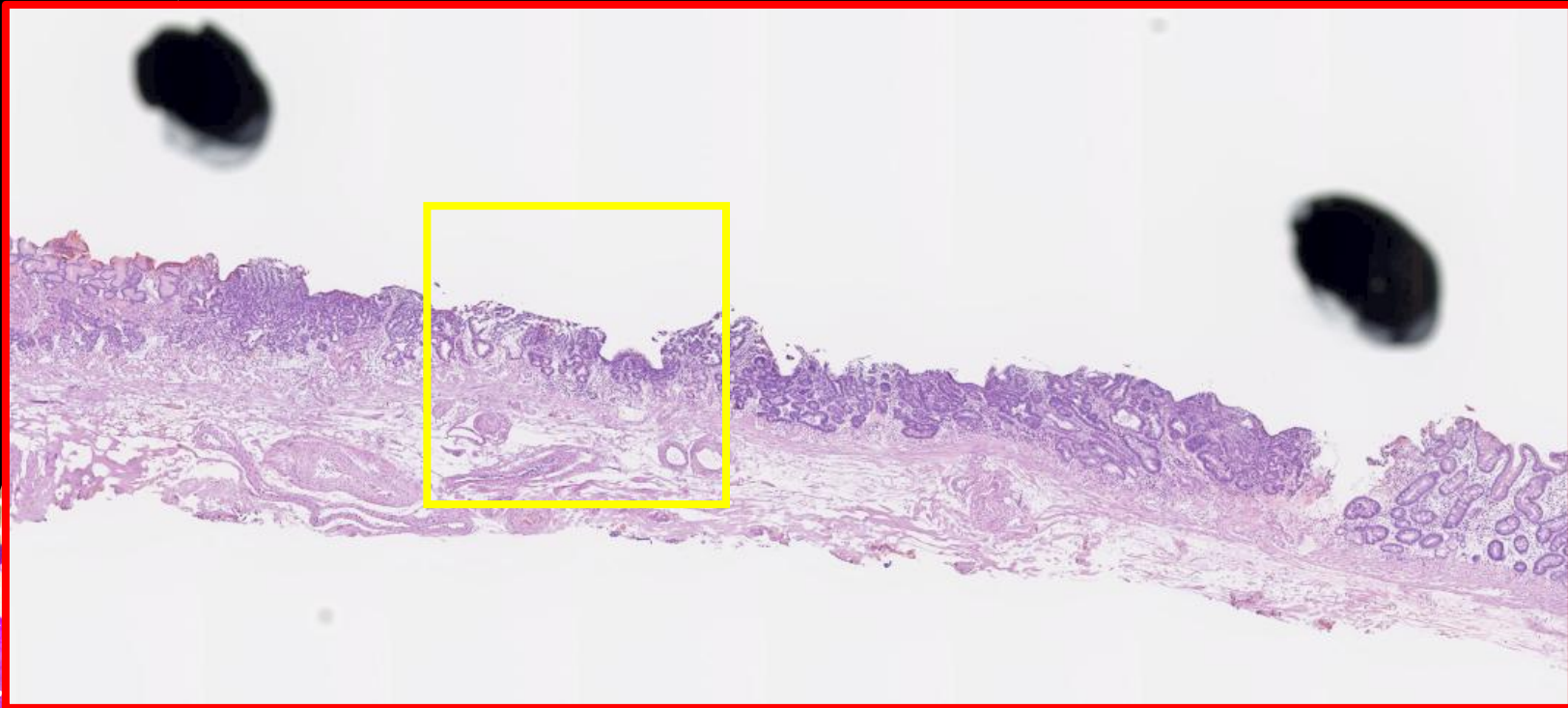

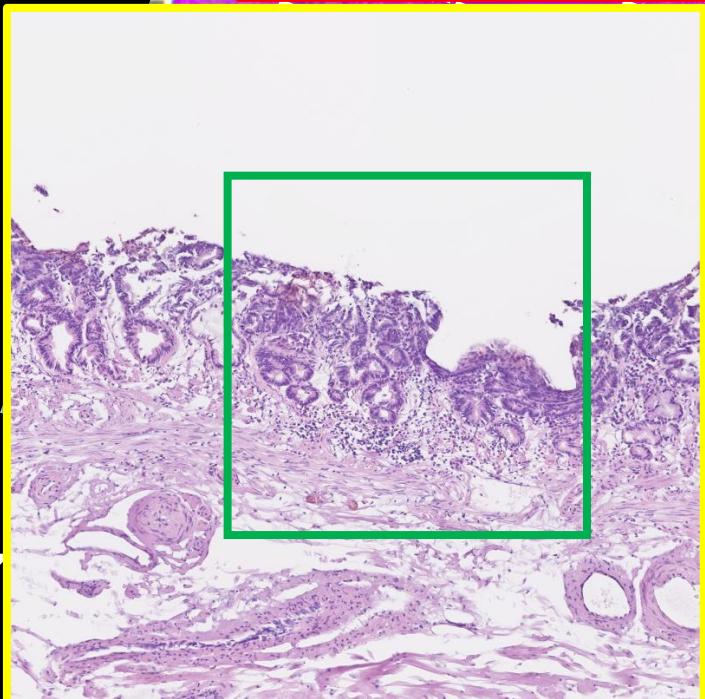

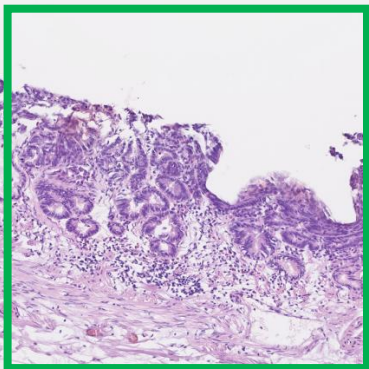

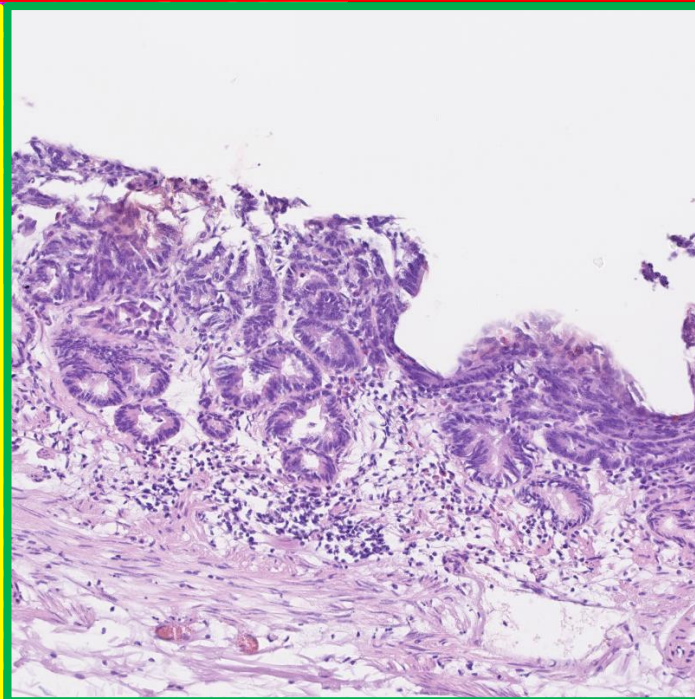

↓
肛門側

mapping



口側





肛門側









口側





肛門側





①

口側





⑭

肛門側







①

口側



⑭

肛門側



— M



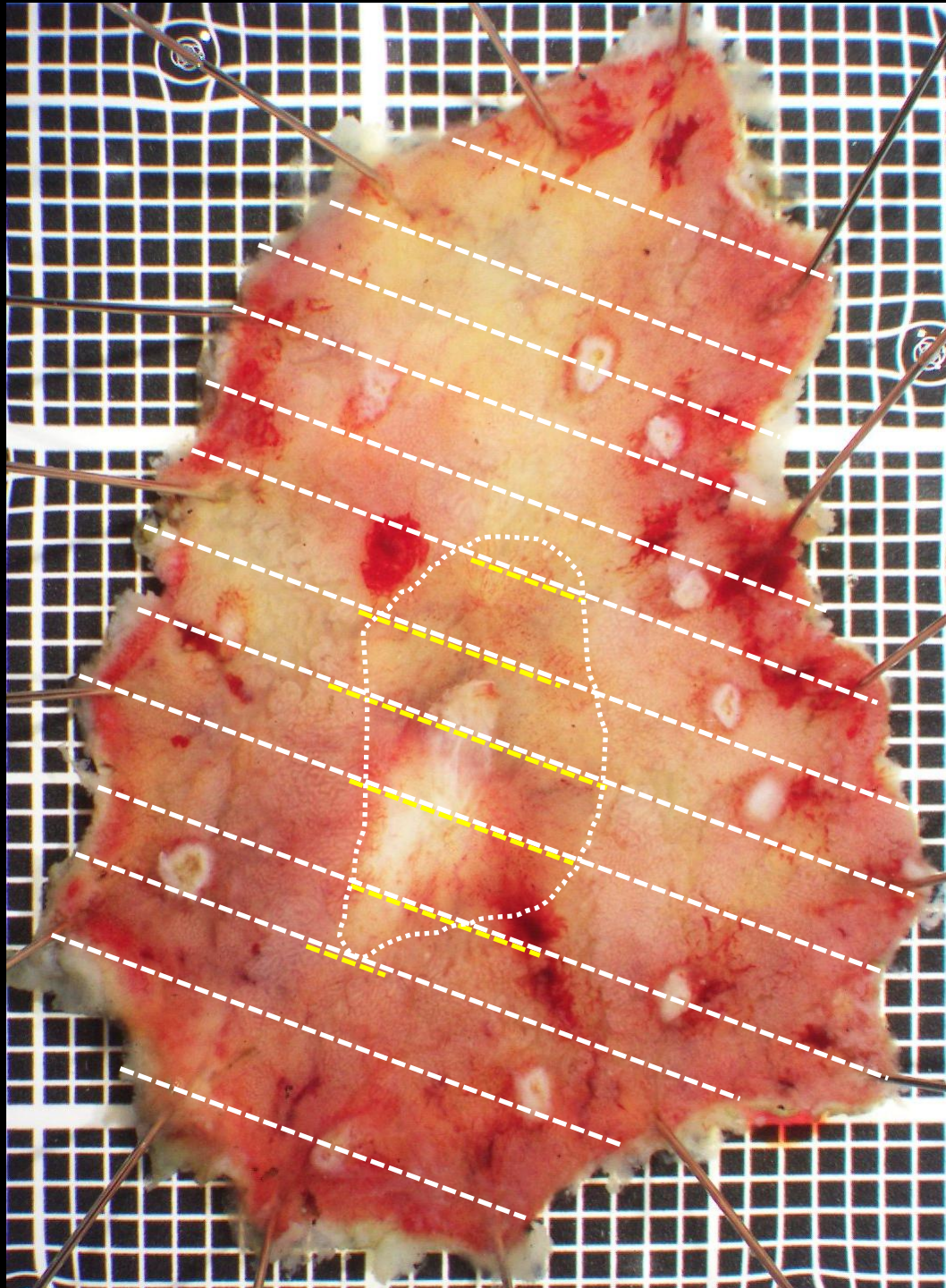

①

⑭

口側



肛門側



— M



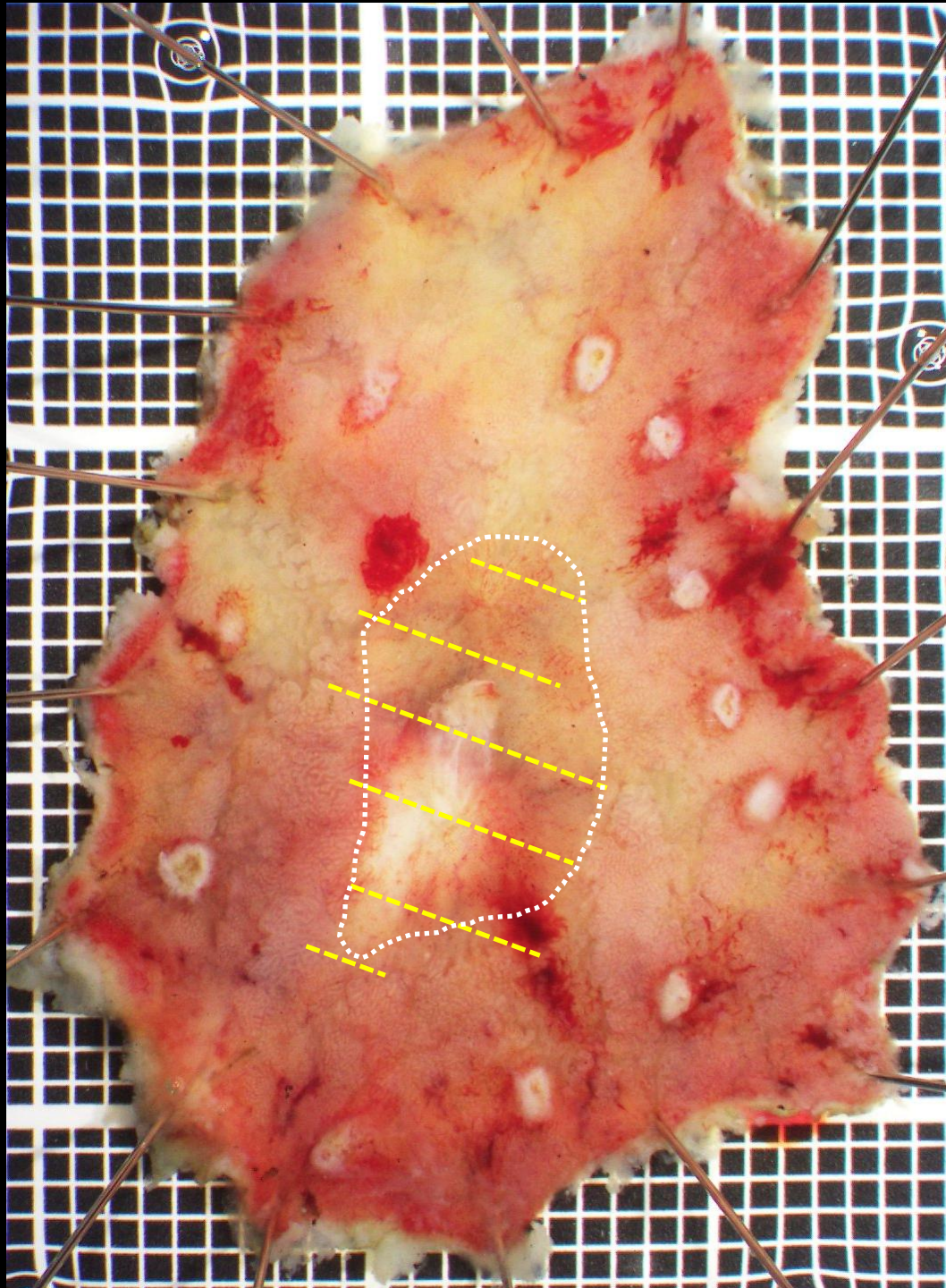

①

口側



⑭

肛門側





— M



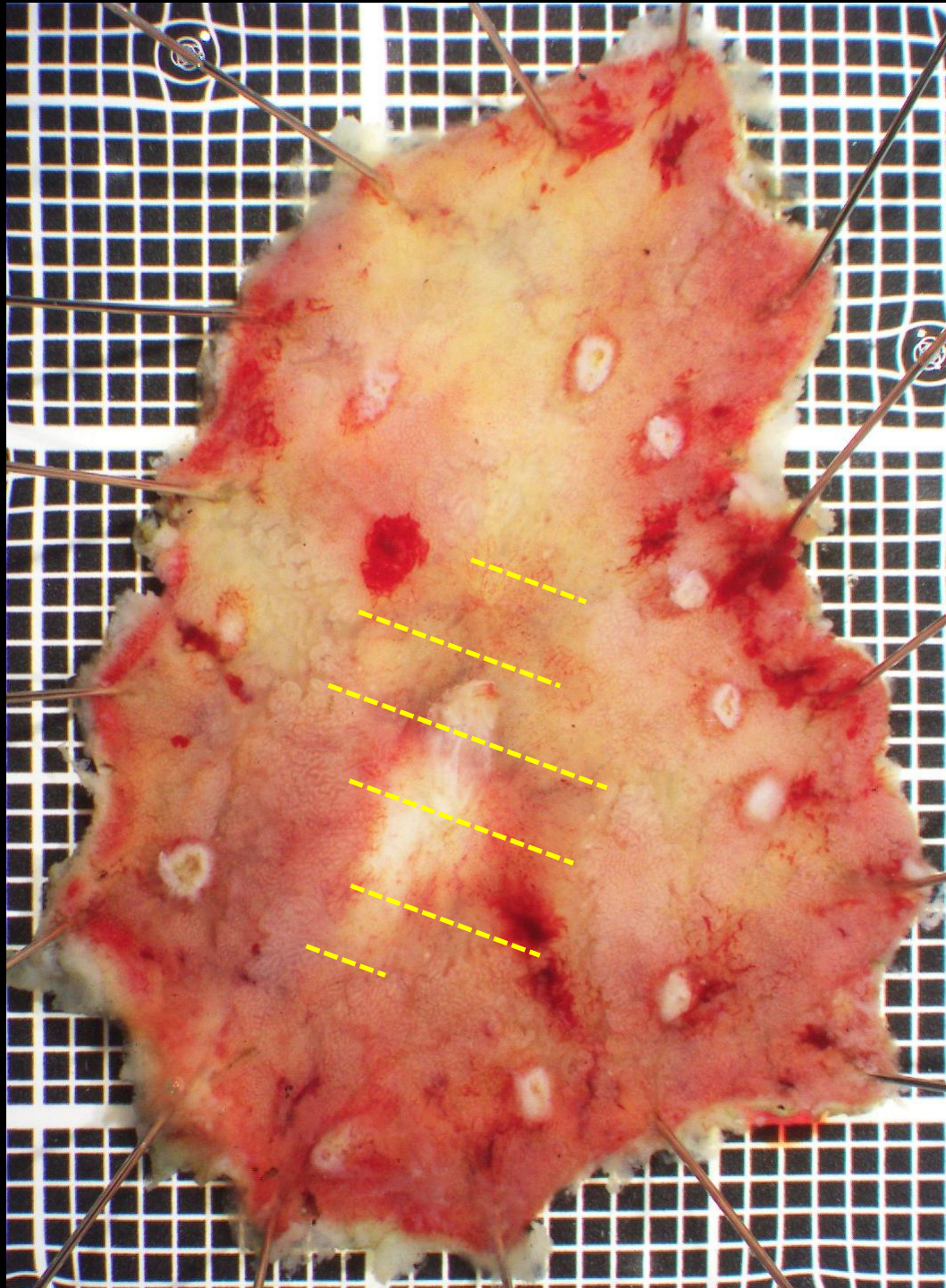



口側





肛門側









口側





肛門側





①

口側





⑭

肛門側





①

口側





⑭

肛門側





— Tub1

①

口側





⑭

肛門側





— Tub1

①

口側

⑭

肛門側



— Tub1





口側



肛門側





口側





肛門側





①

口側





⑭

肛門側





①

口側



⑭

肛門側



— M



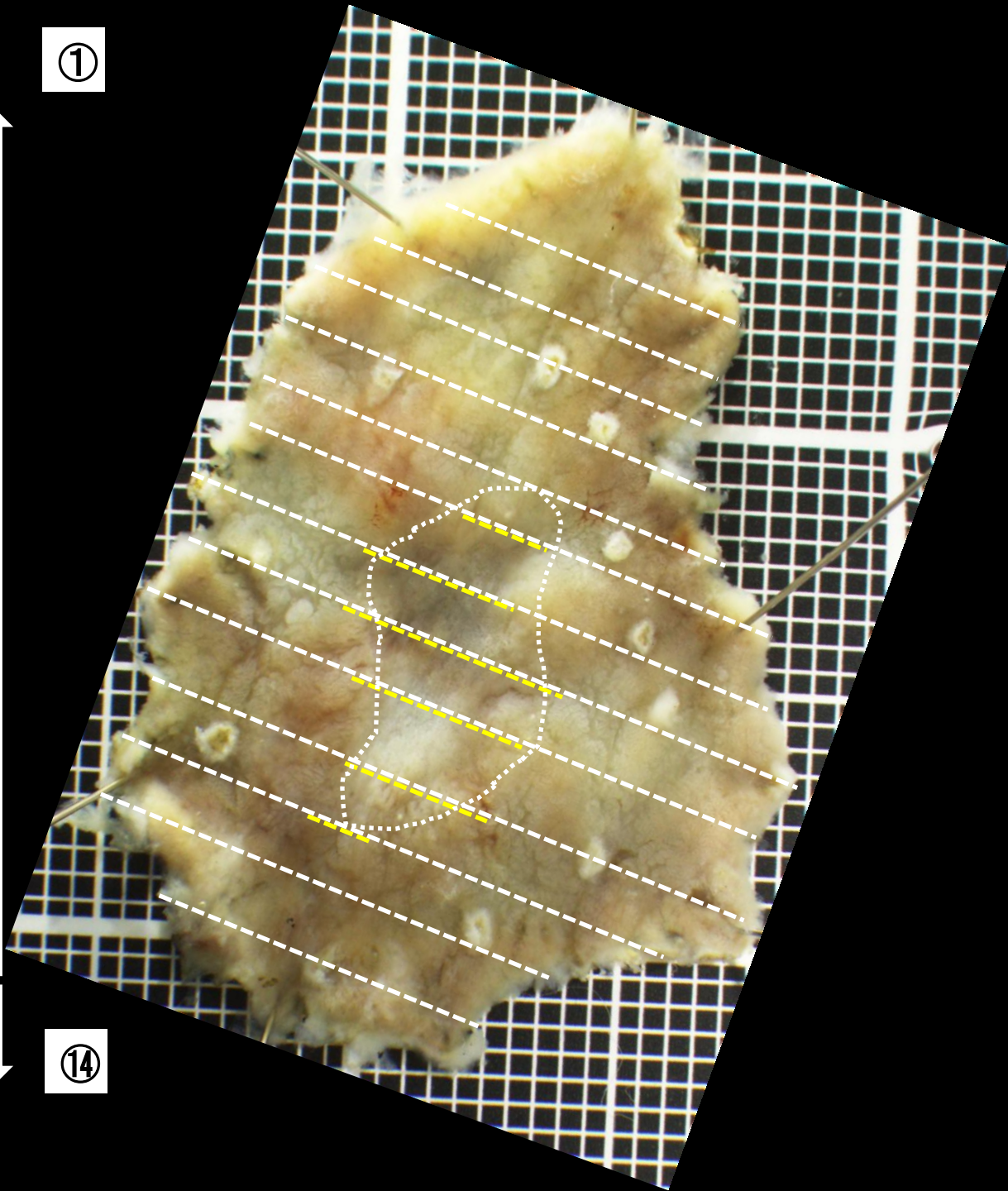

①

口側



⑭

肛門側





— M



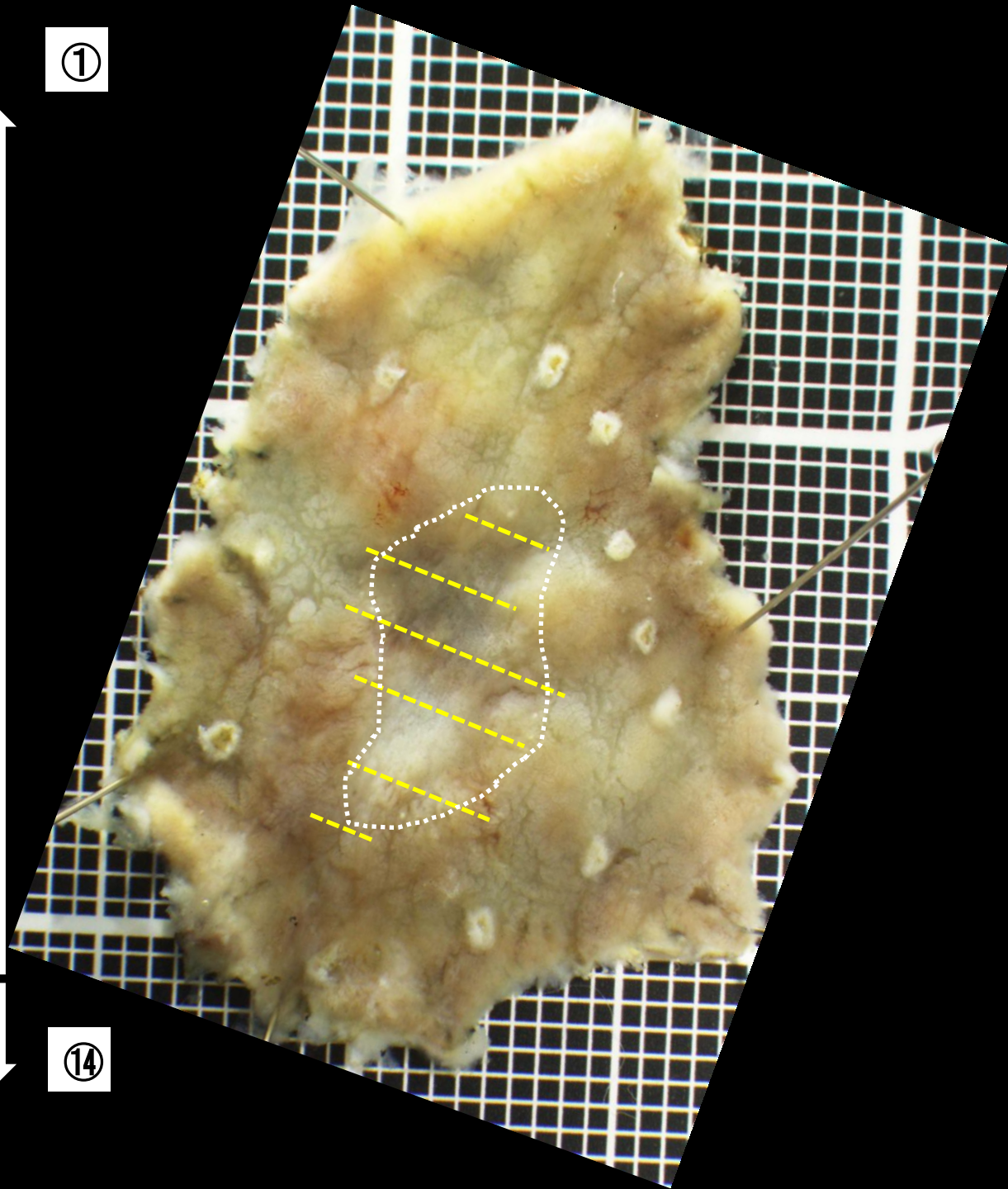

①

口側



⑭

肛門側





— M

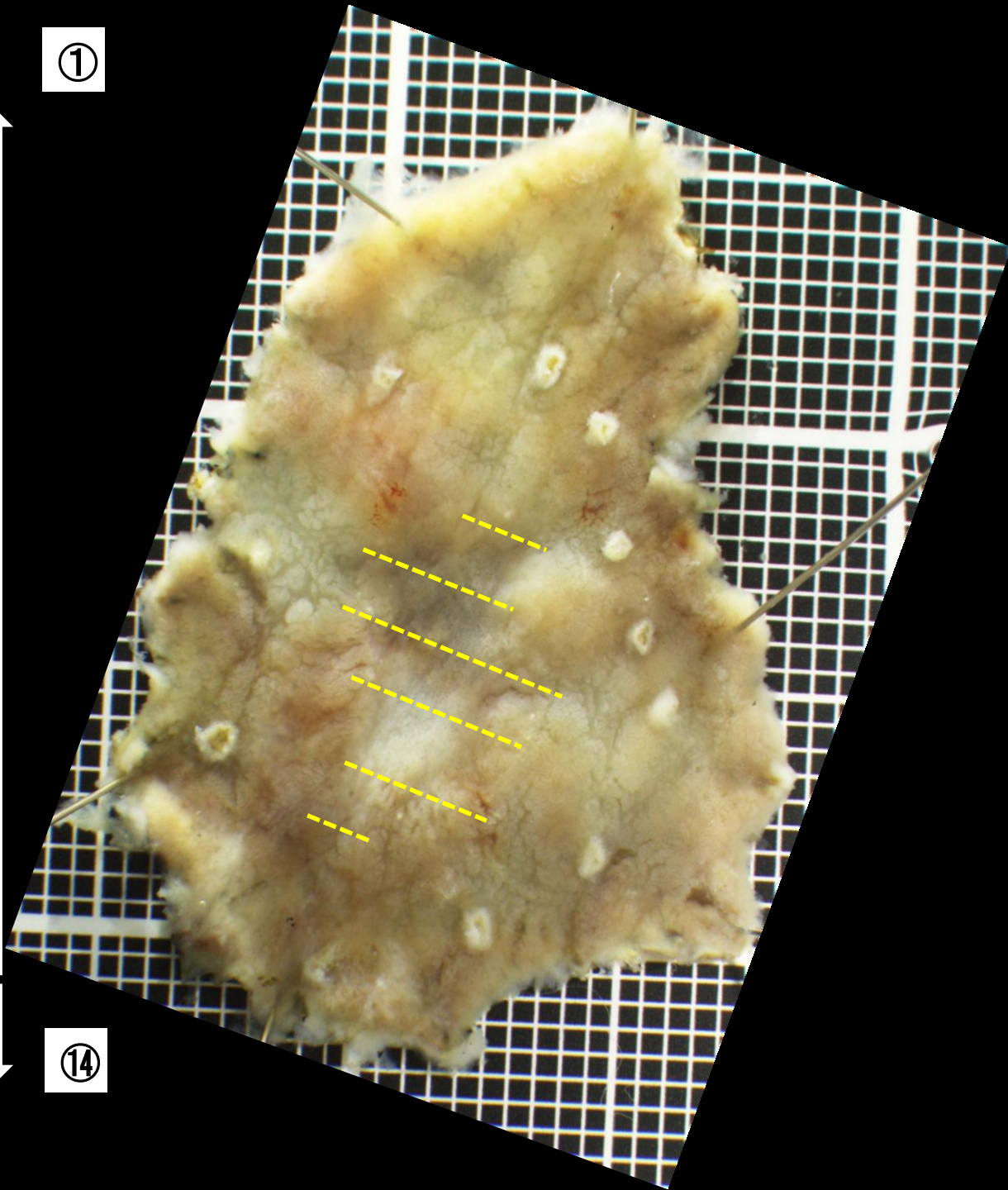



口側







肛門側





口側





肛門側





①

口側





⑭

肛門側







①

口側



⑭

肛門側



— Tub1

①

口側



⑭

肛門側





— Tub1



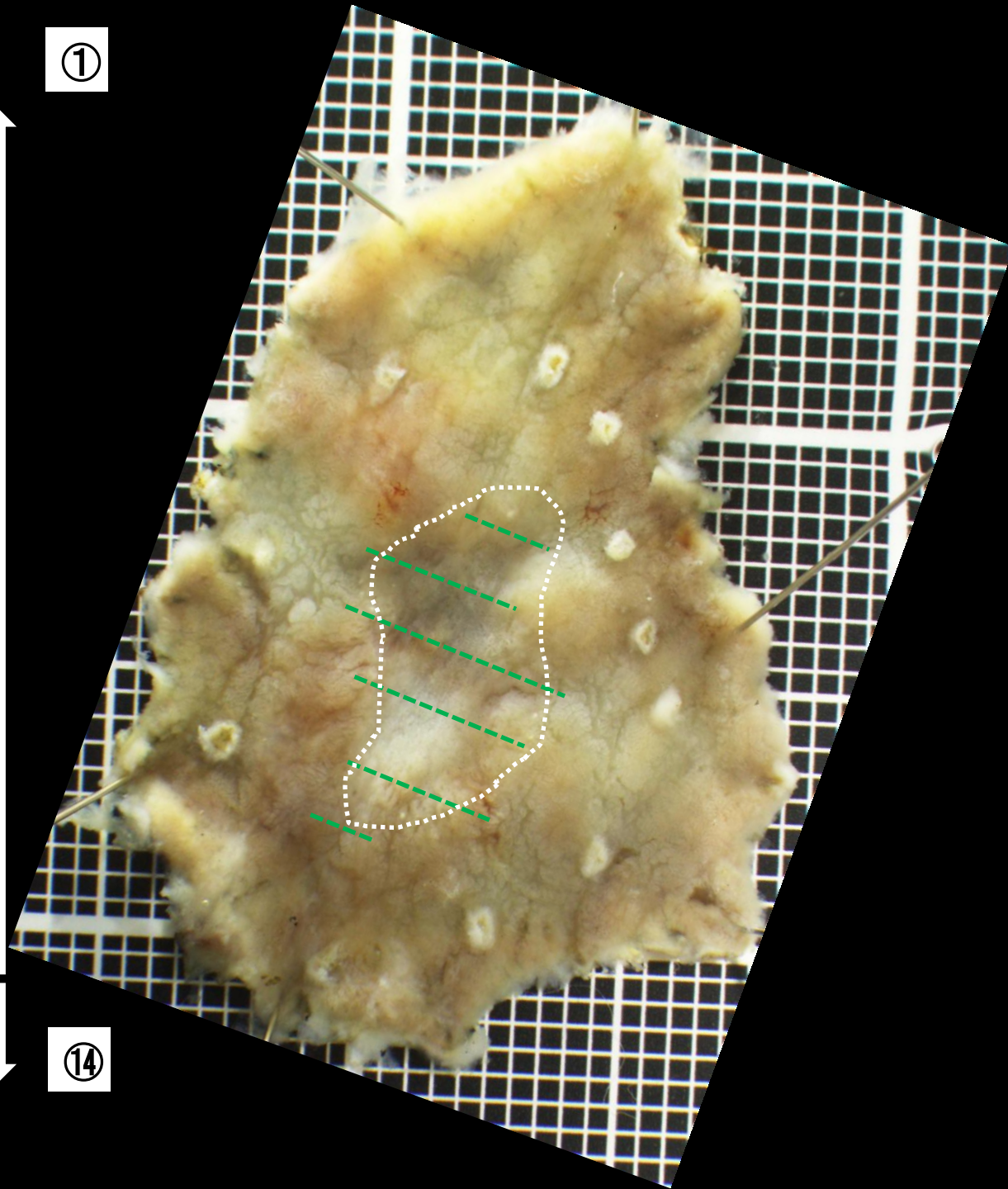

①

口側



⑭

肛門側





— Tub1



口側





肛門側









口側



肛門側



①

口側





肛門側





⑭



①

口側



肛門側





⑭

— M



①

口側

肛門側



⑭

— M



①

口側

肛門側



— M

⑭





口側





肛門側









口側





肛門側





①

口側





肛門側





⑭



①

口側





⑭

肛門側



— Tub1

①

口側



肛門側





⑭

— Tub1



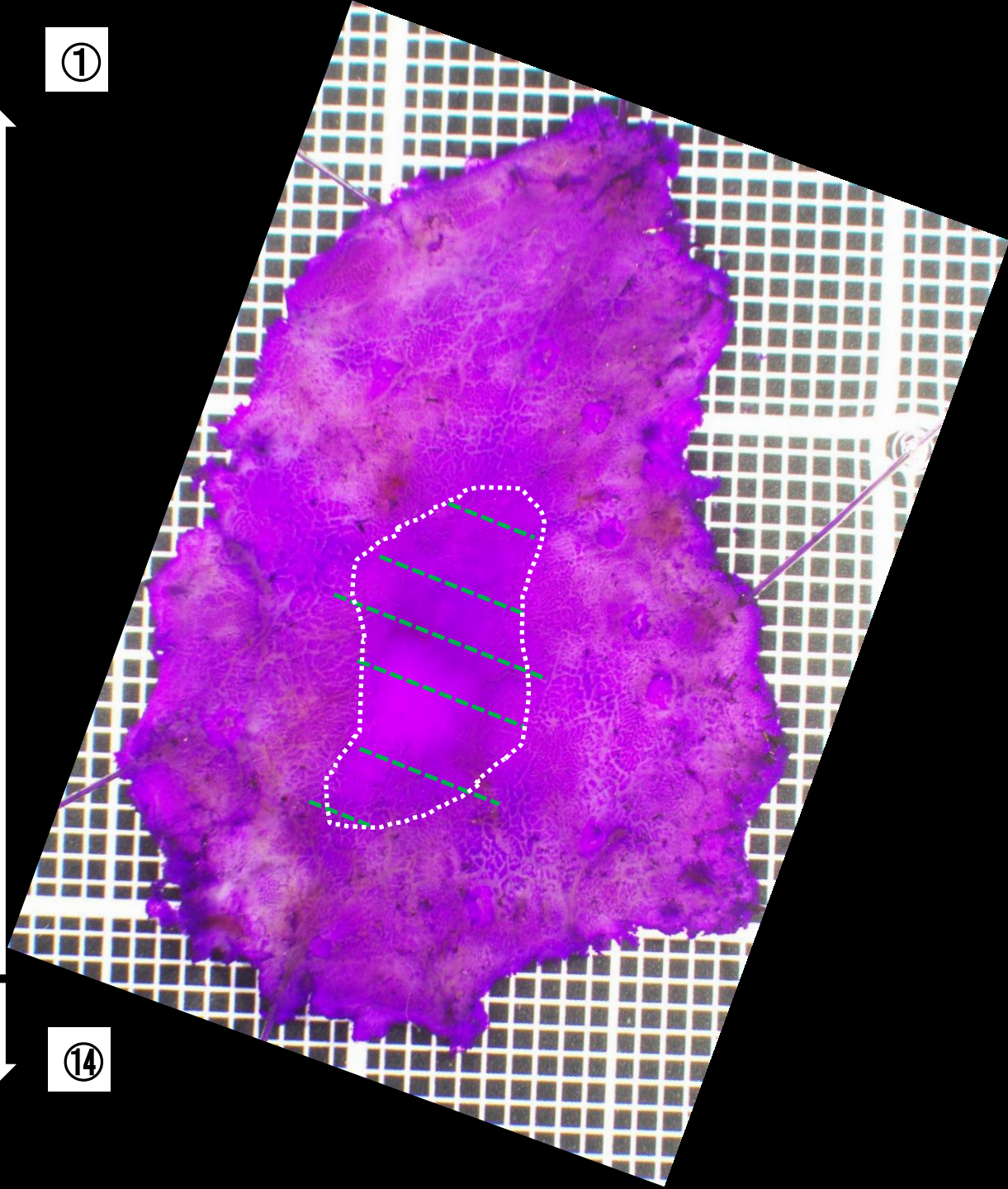

①

口側

肛門側



⑭

— Tub1



○最終診断

Stomach, ESD:tubular adenocarcinoma, well differentiated(tub1), pT1a(M), Ly0, V0, pUL0, pHM0(6mm), pVM0





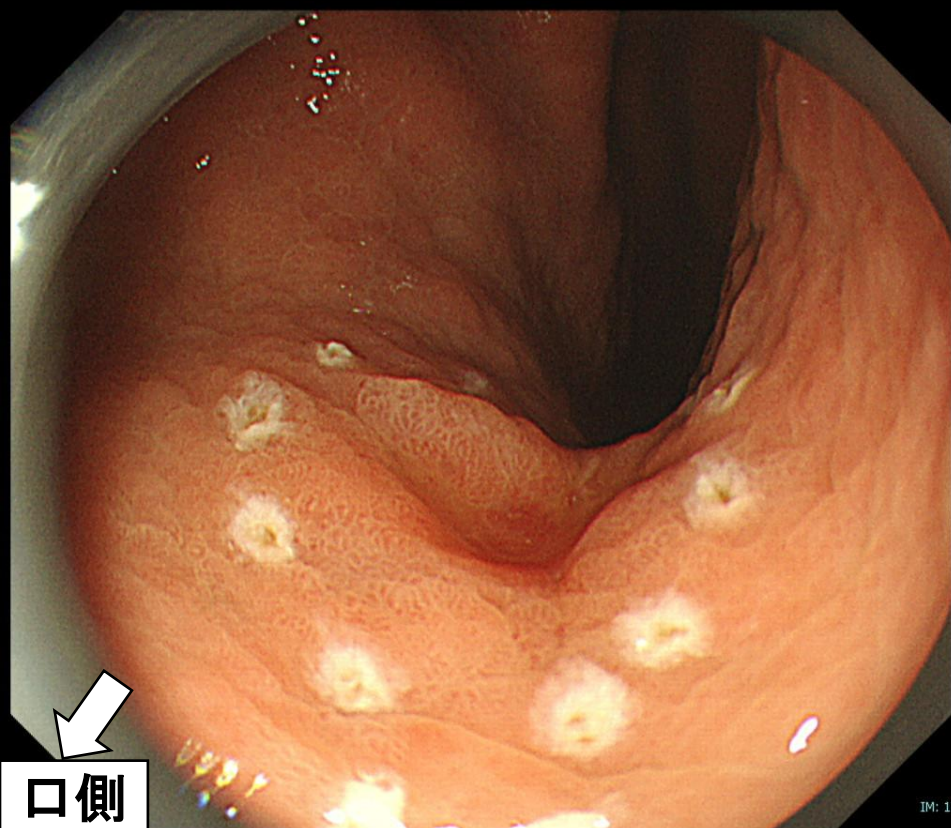

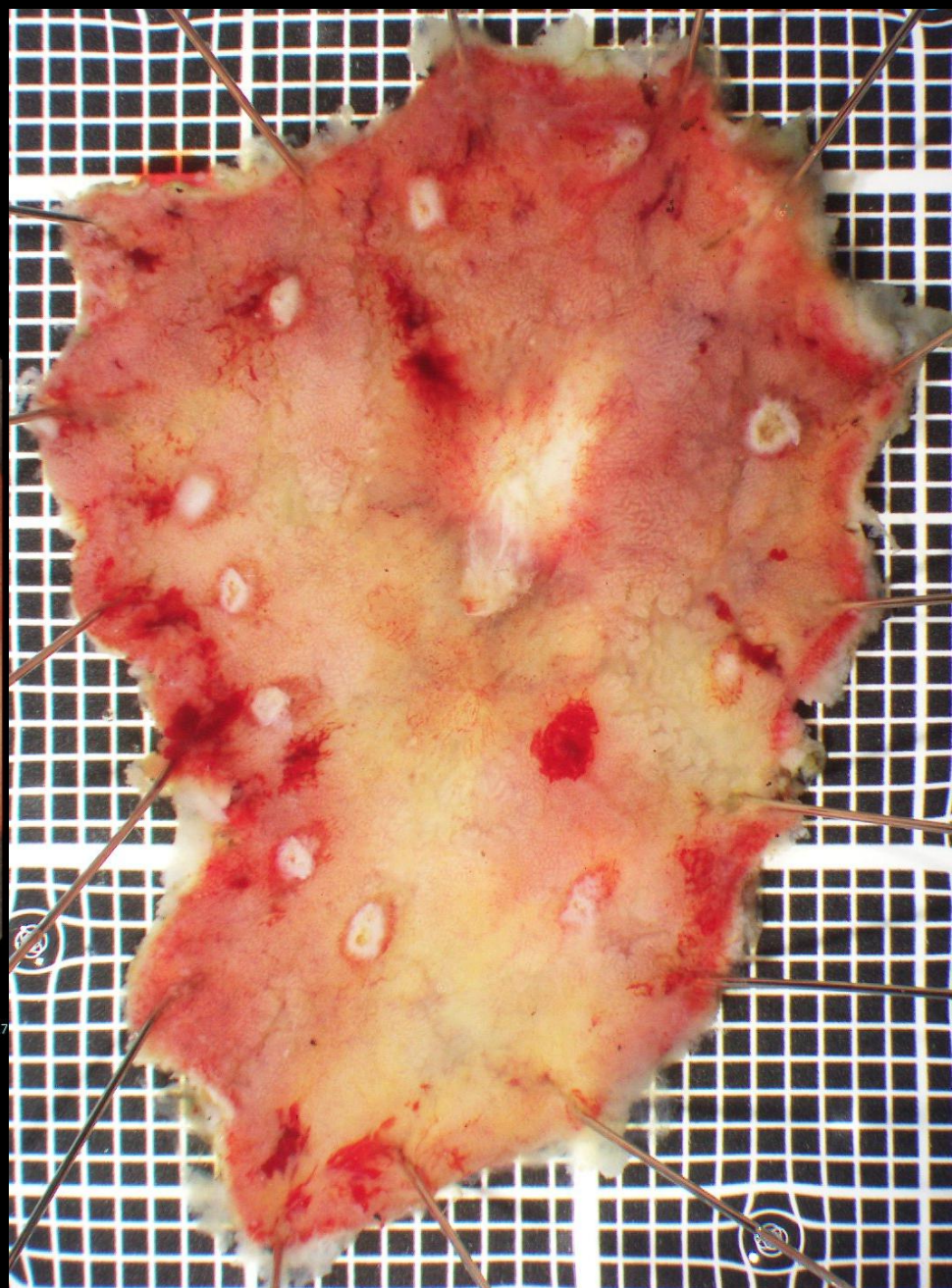

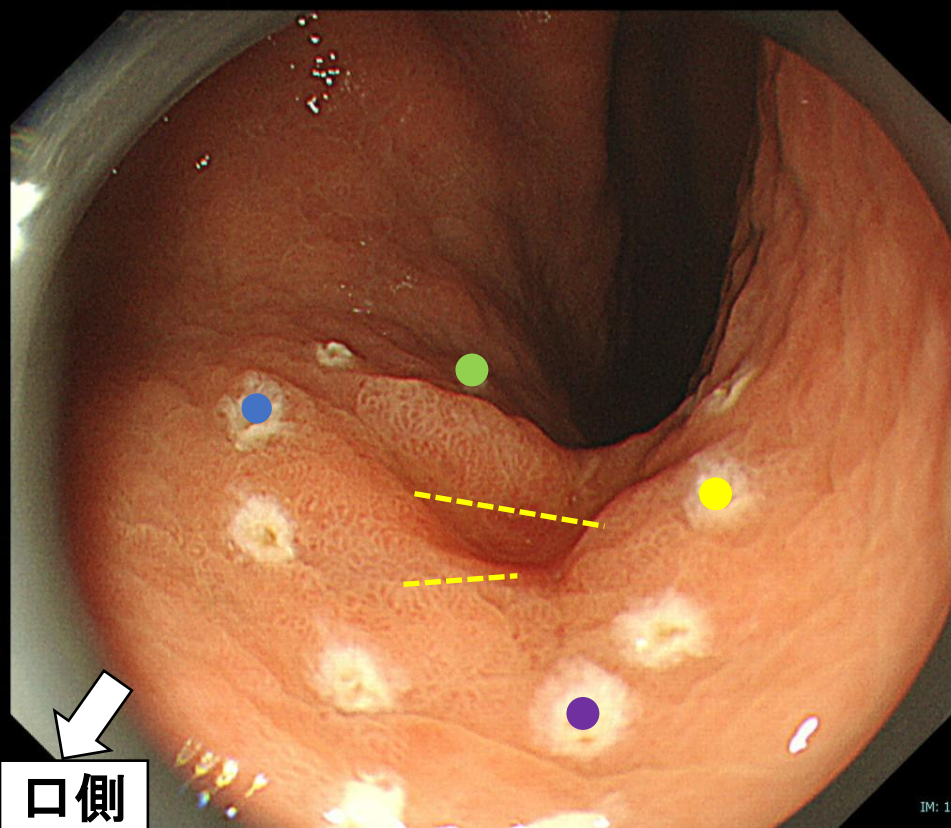

IM: 17

