# 消化管mapping

胃前庭部小弯

担当：浜崎 龍平

白色光  
(2枚)





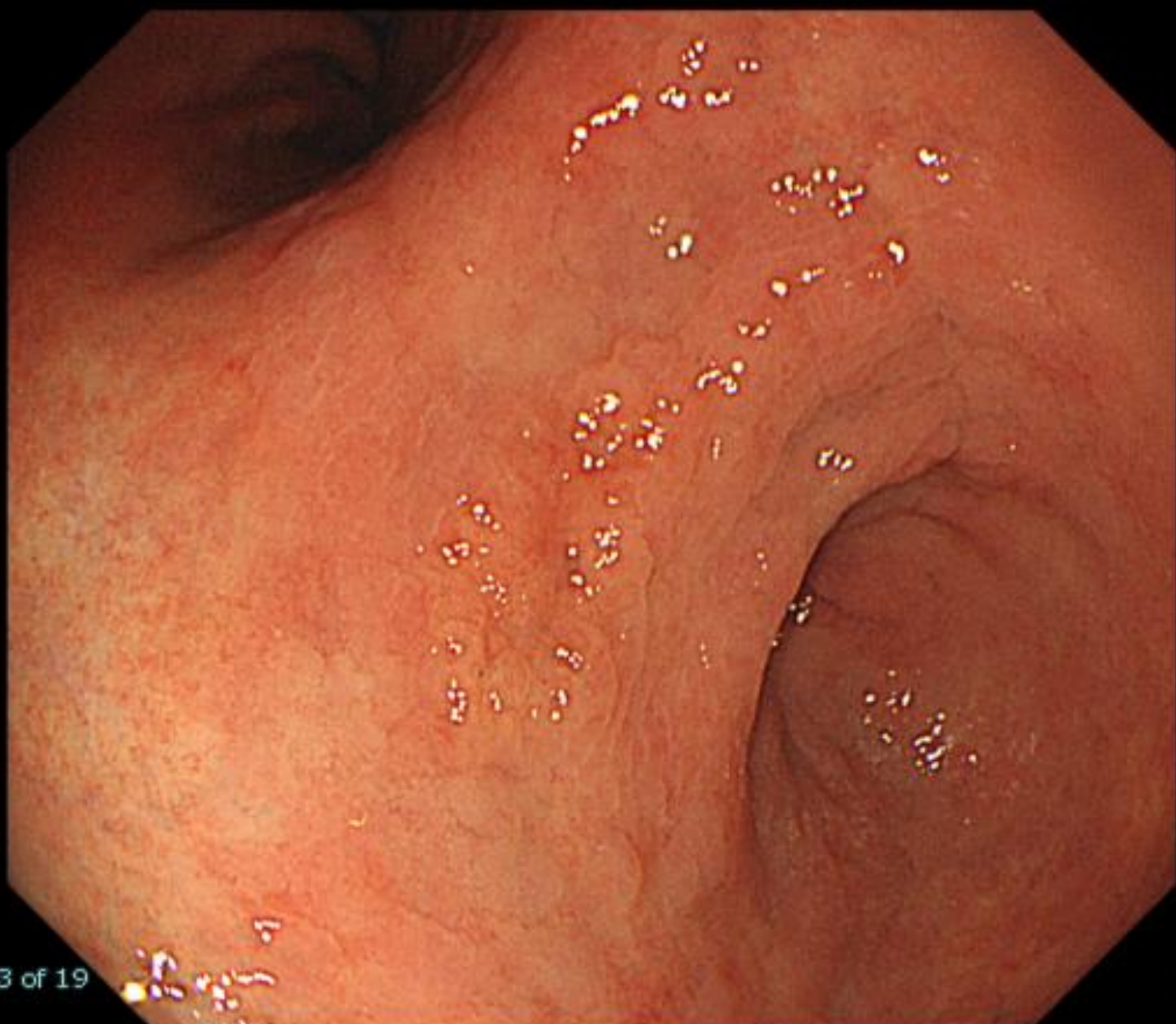

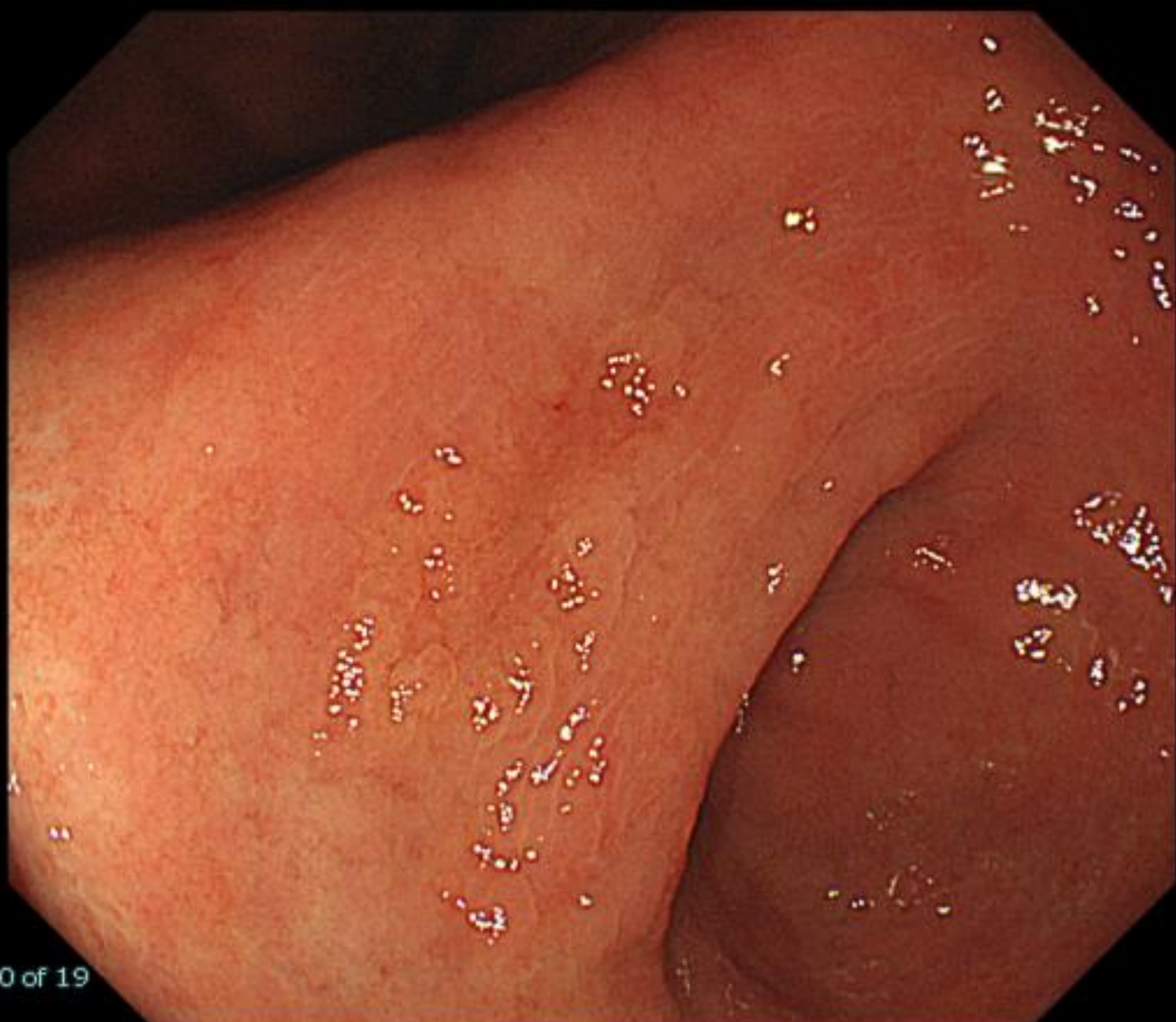

インジゴカルミン散布  
(2枚)

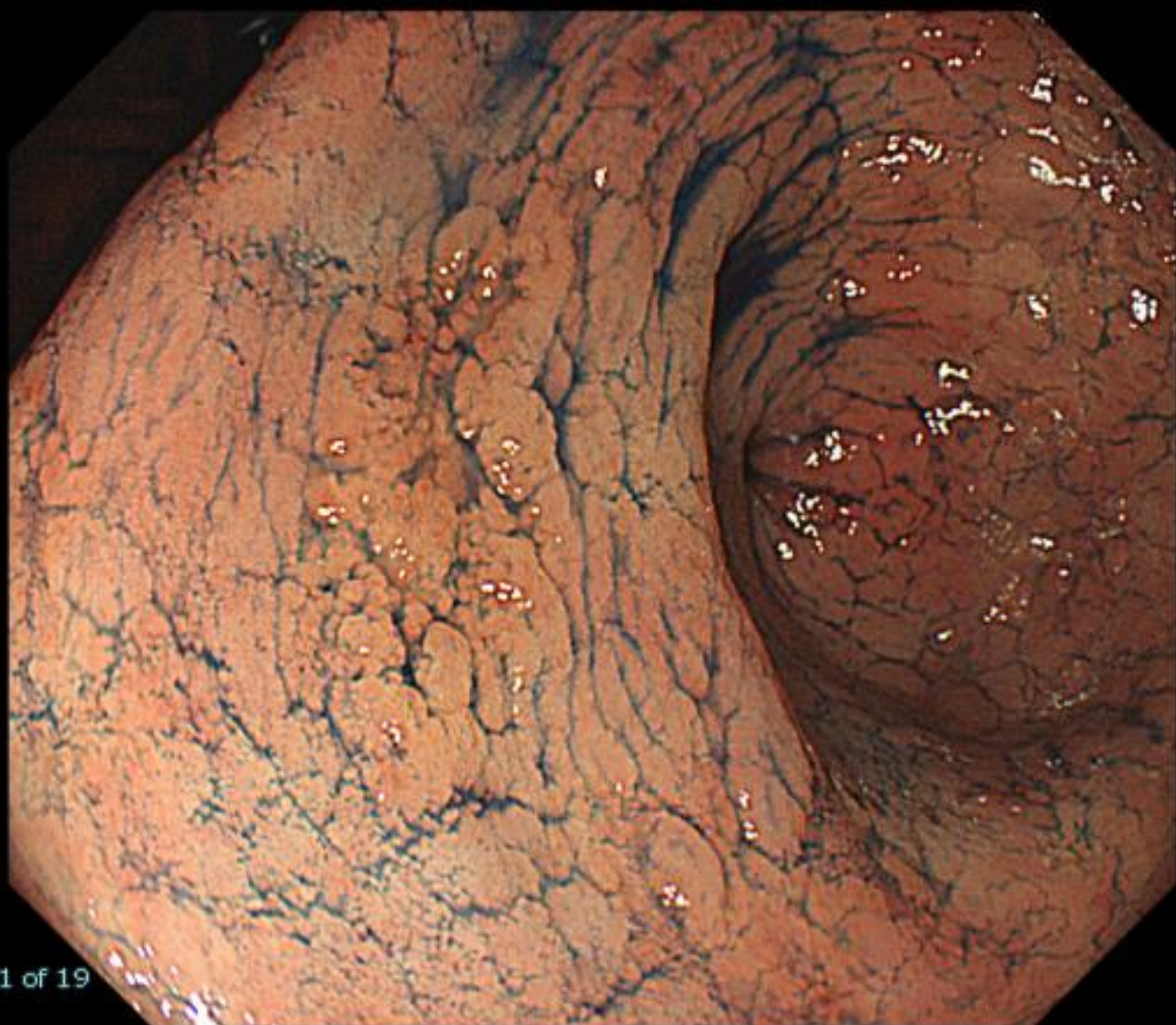

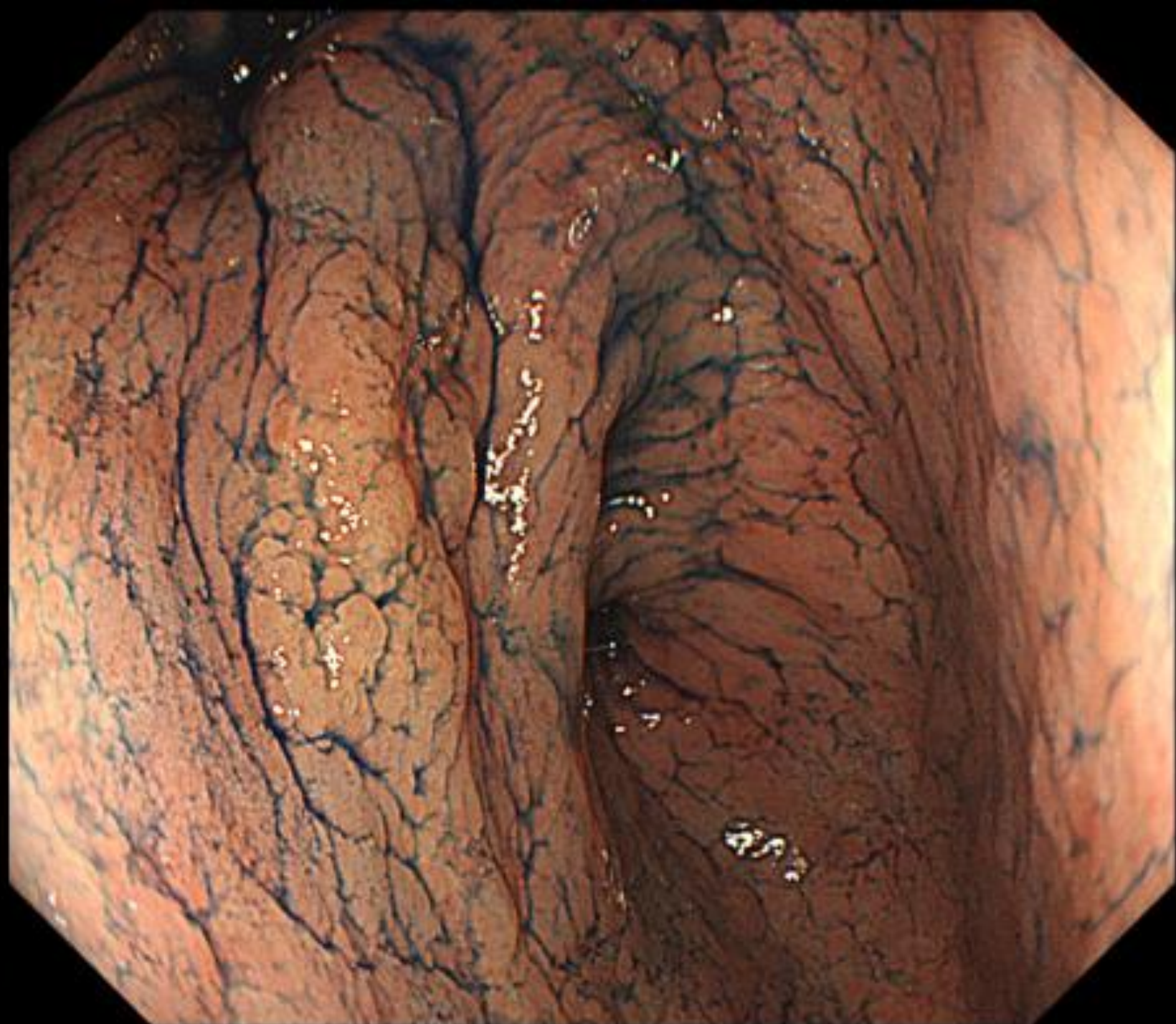

NBI  
(13枚)

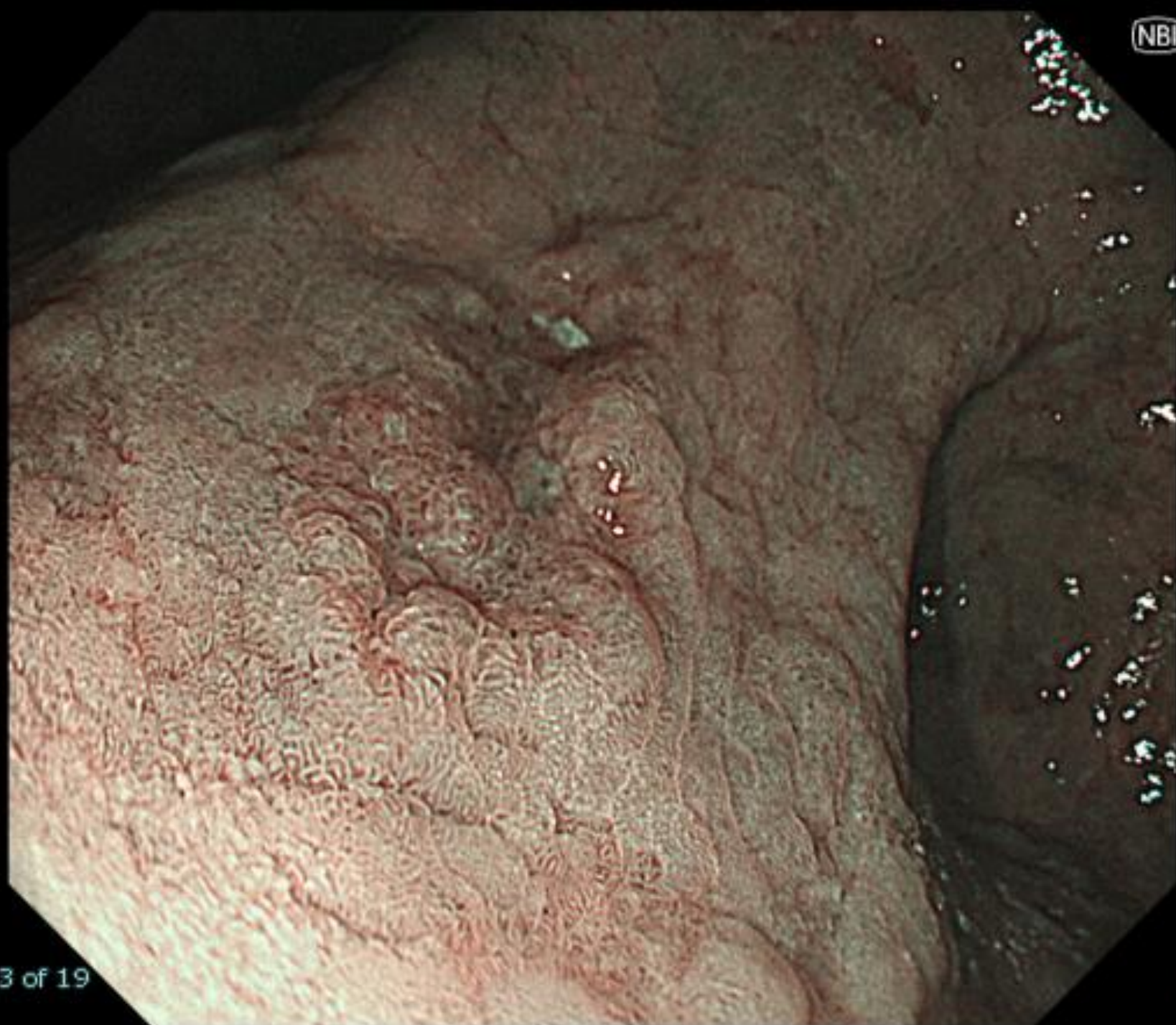

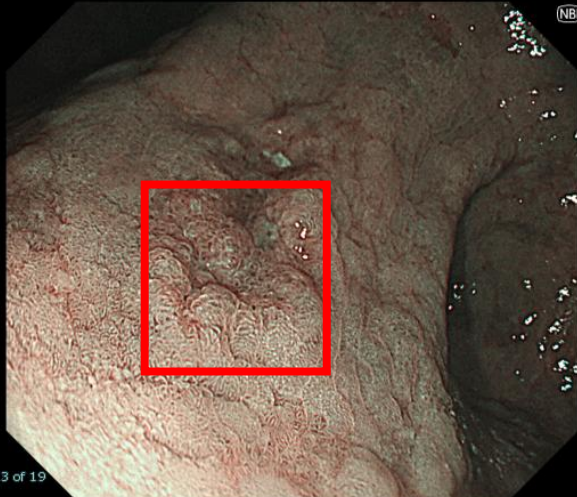

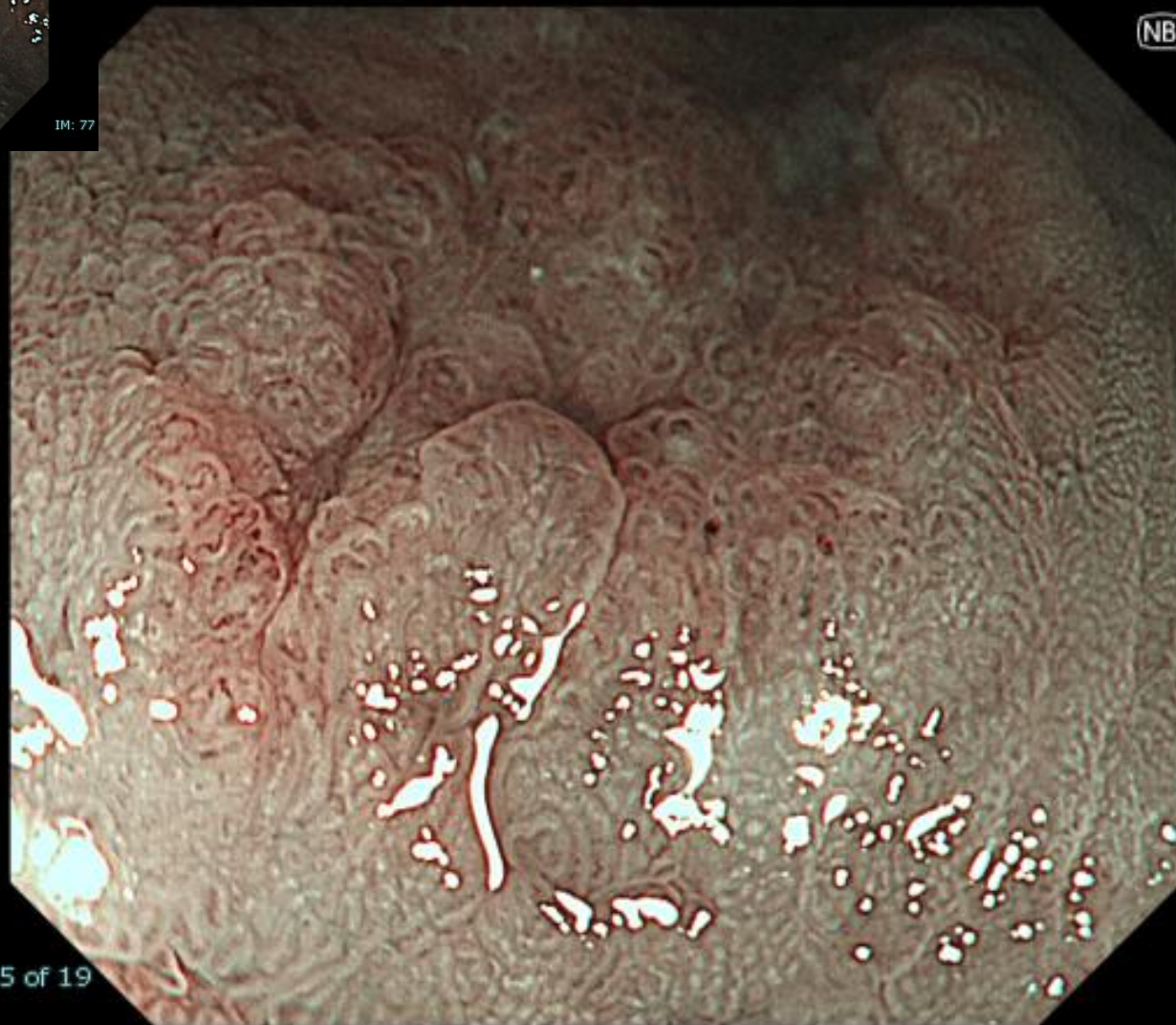

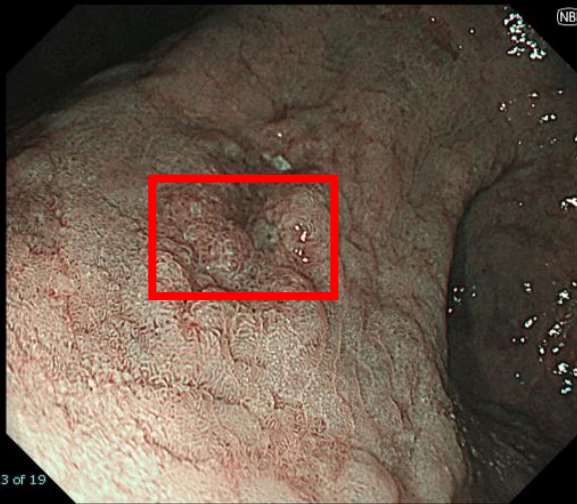

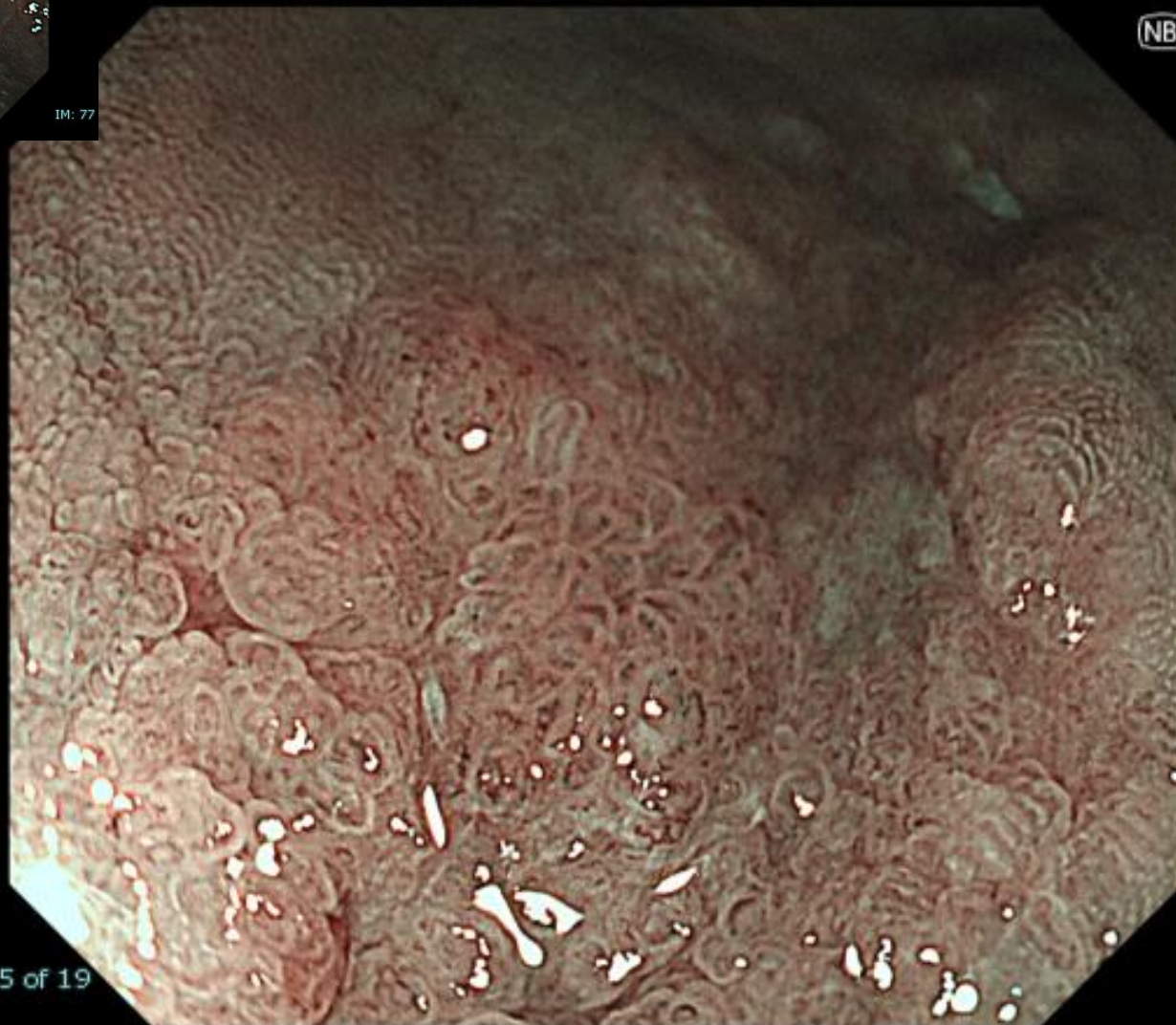

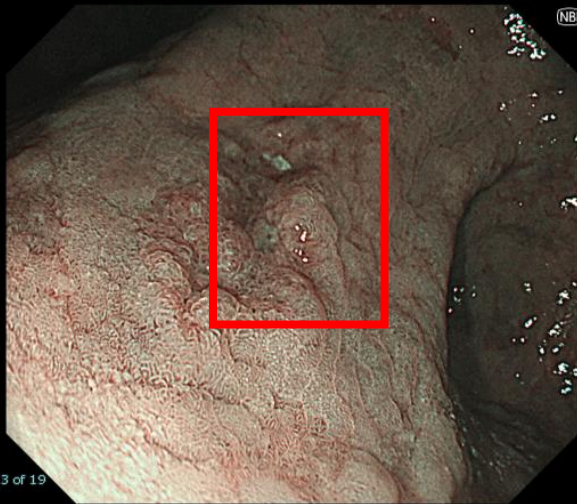

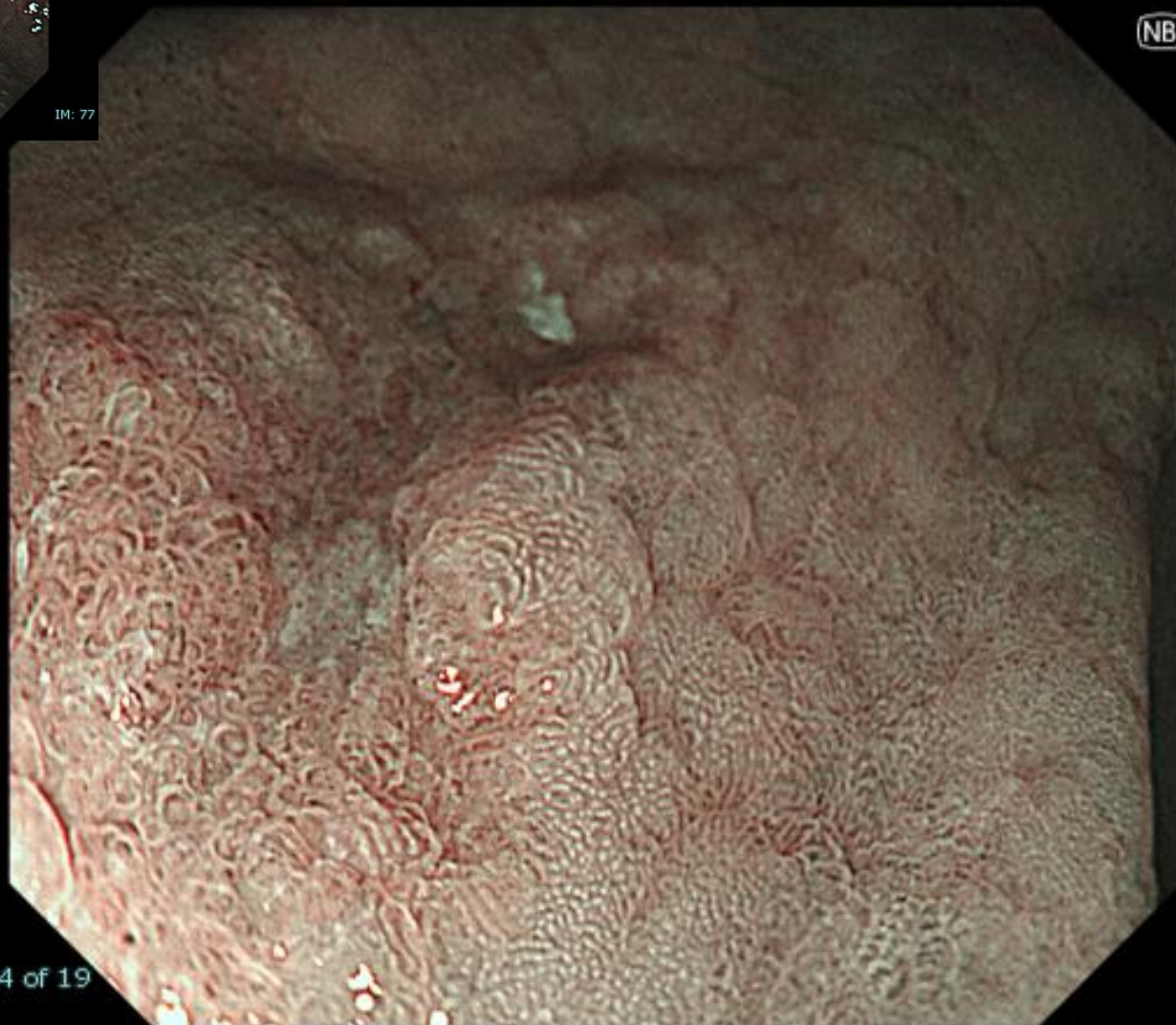

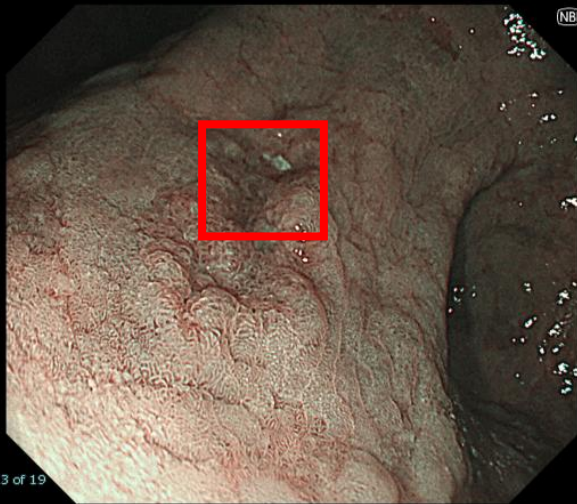

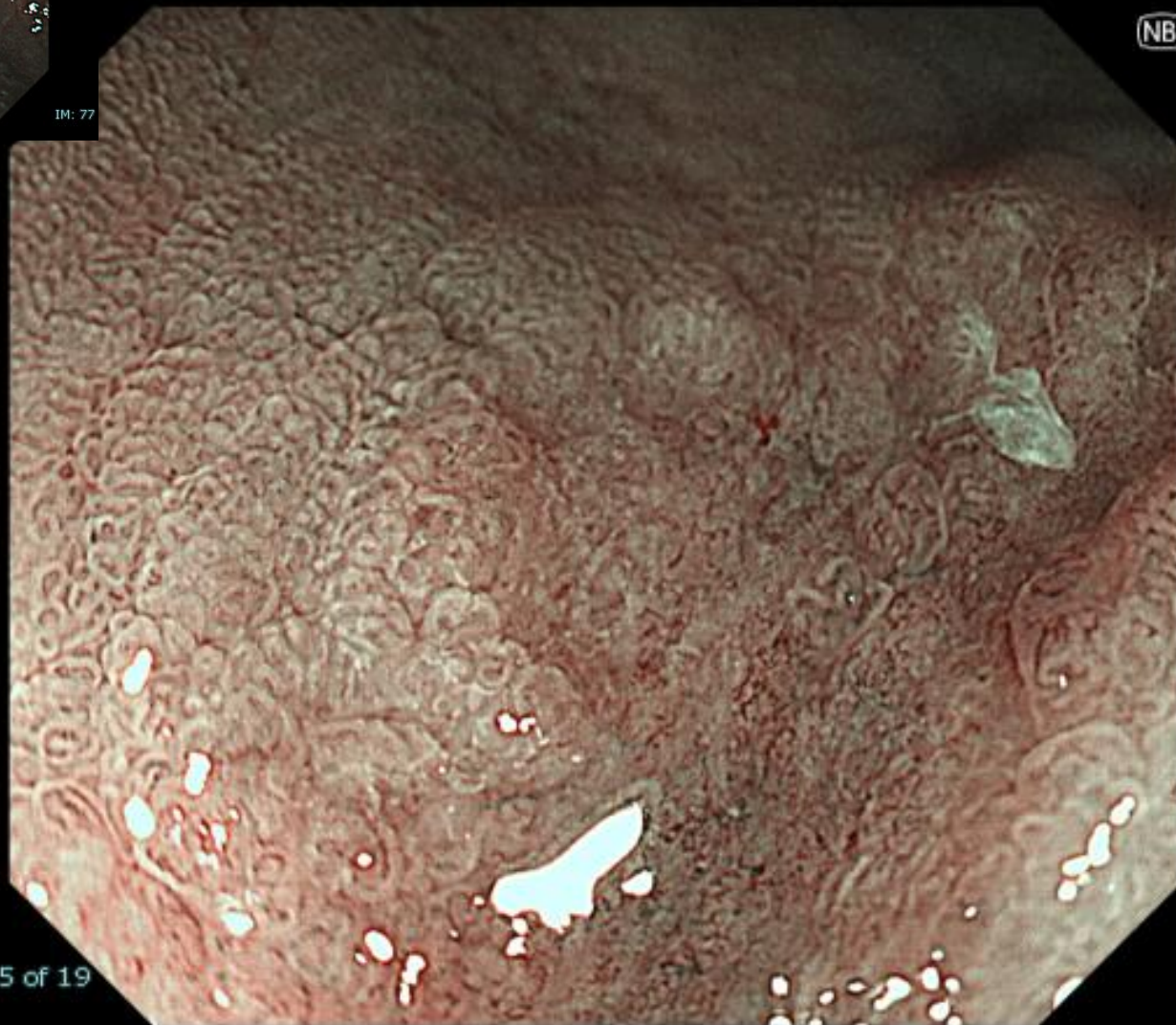

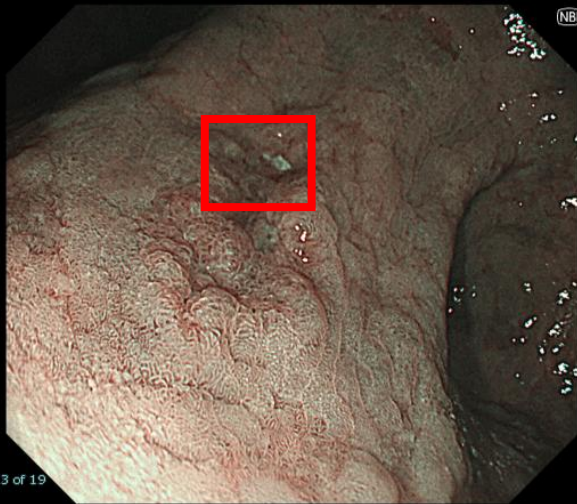

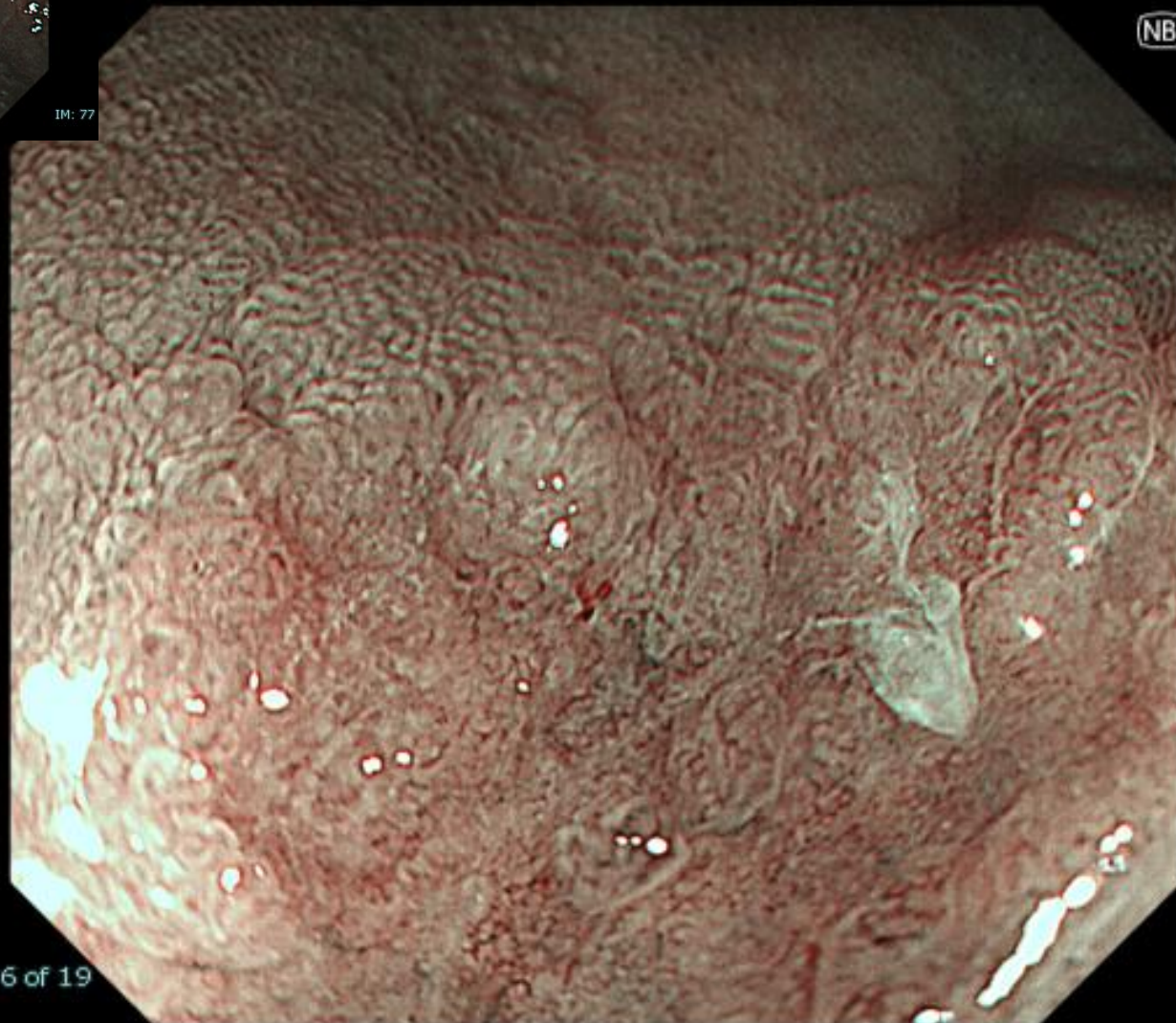

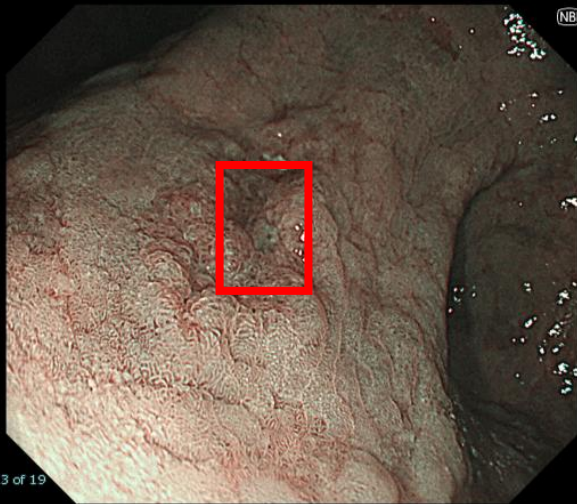

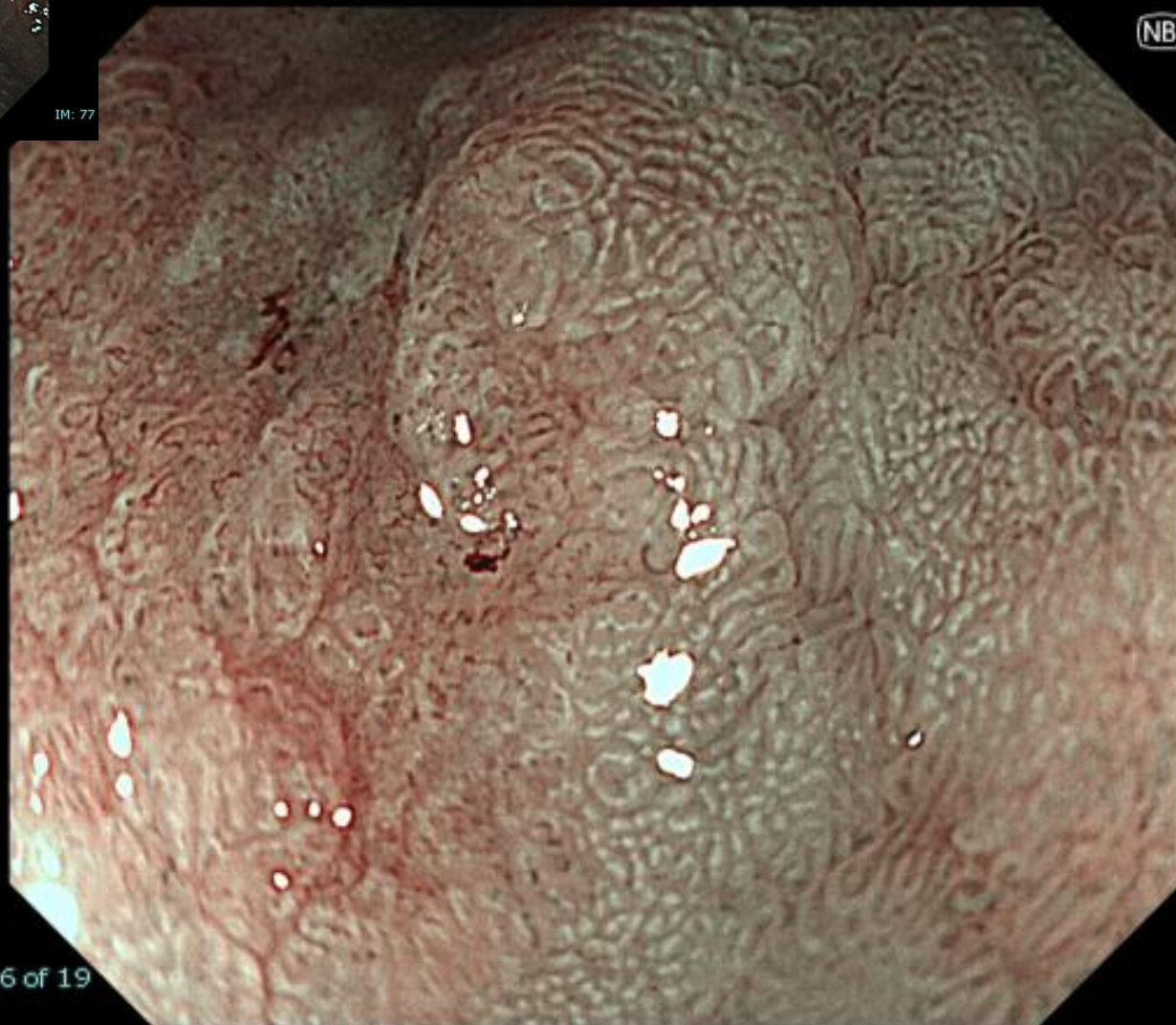

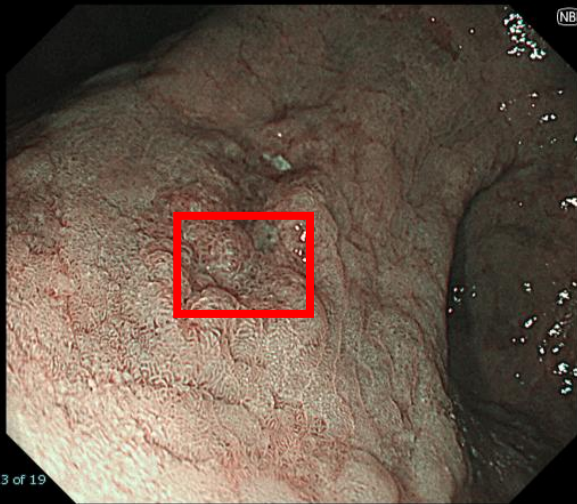

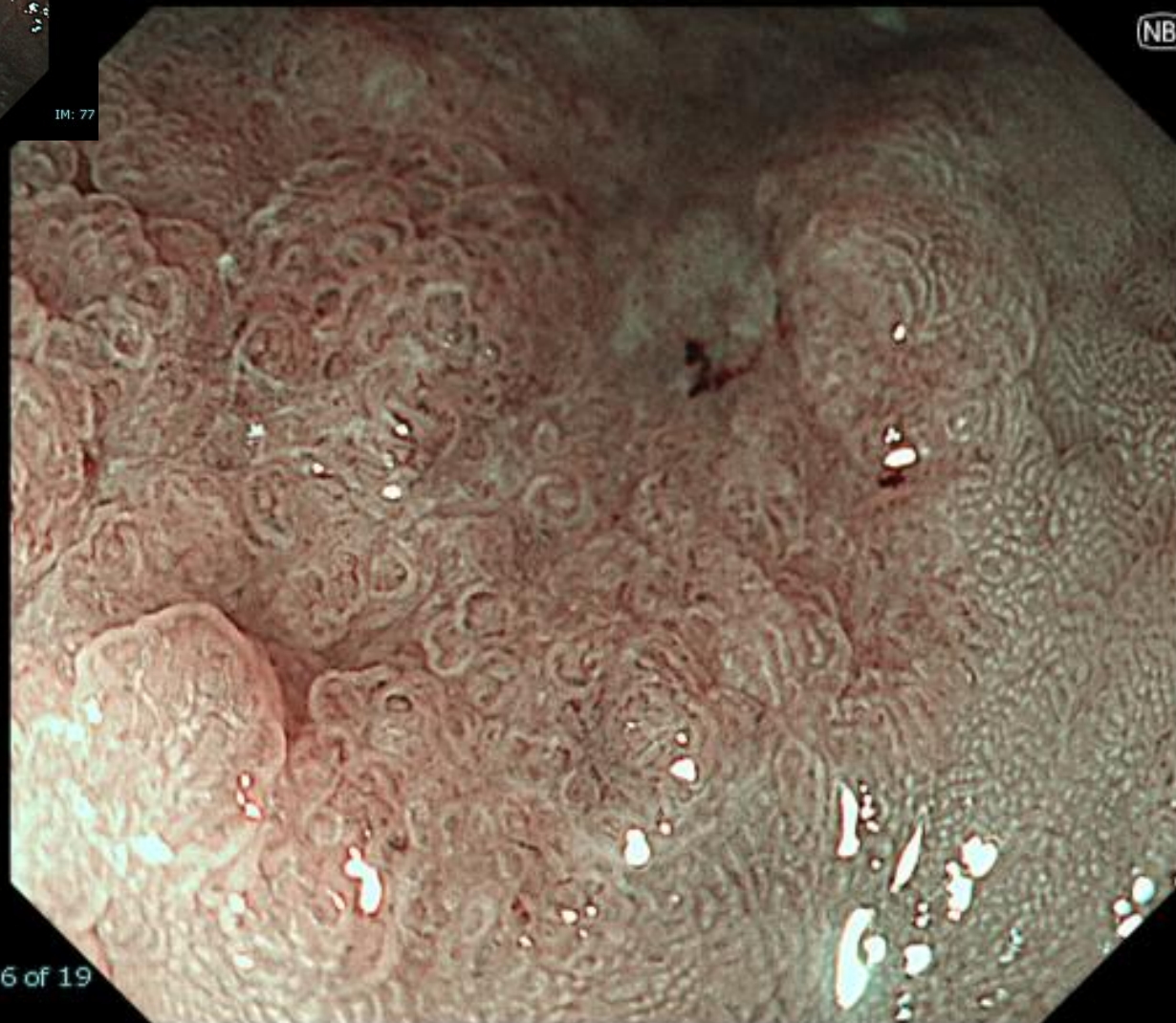

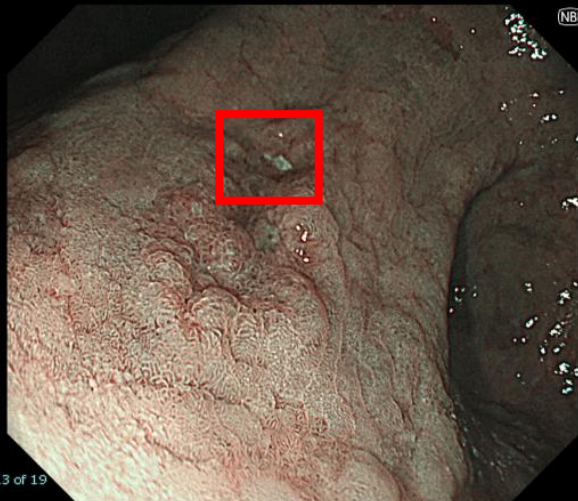

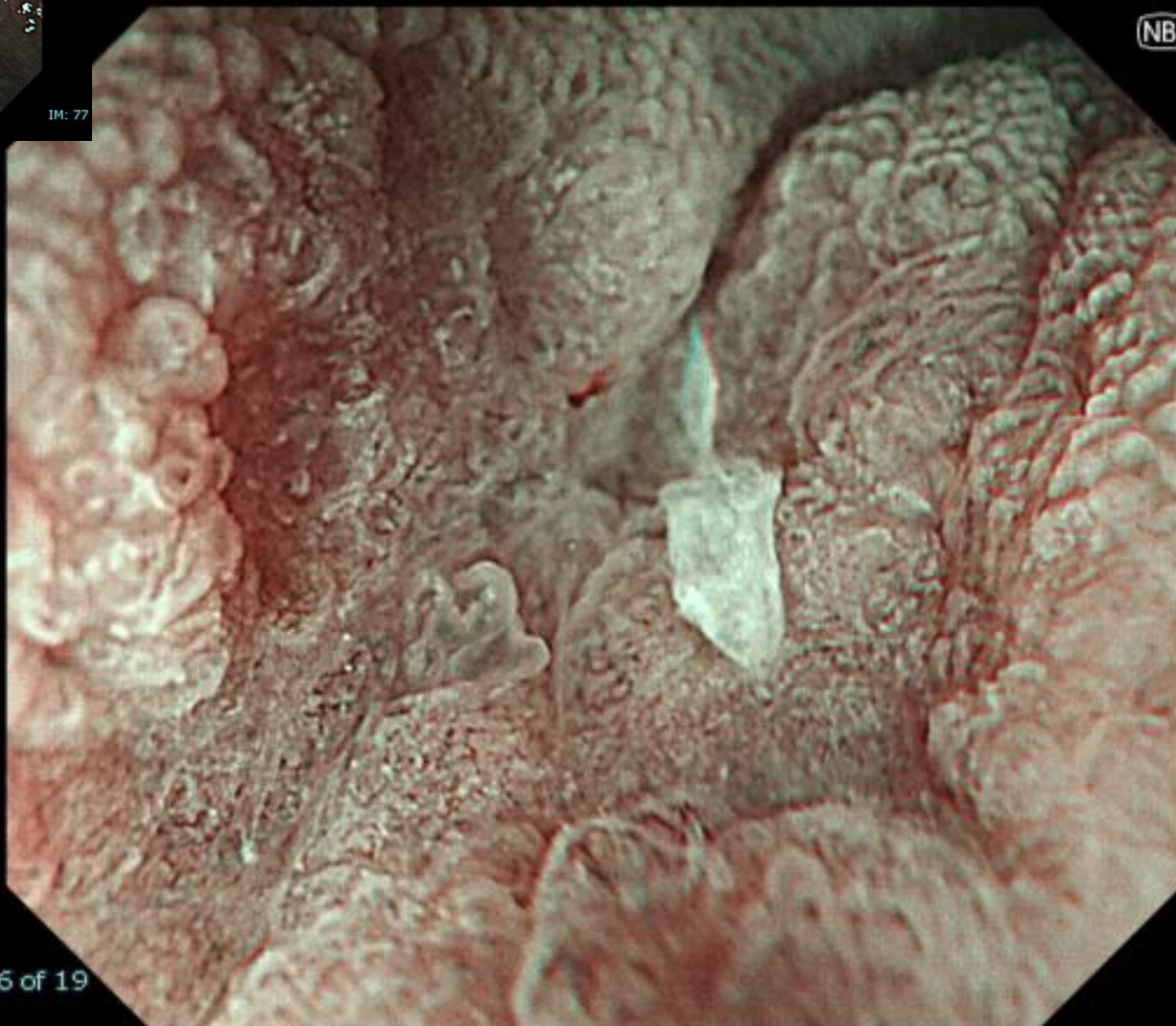

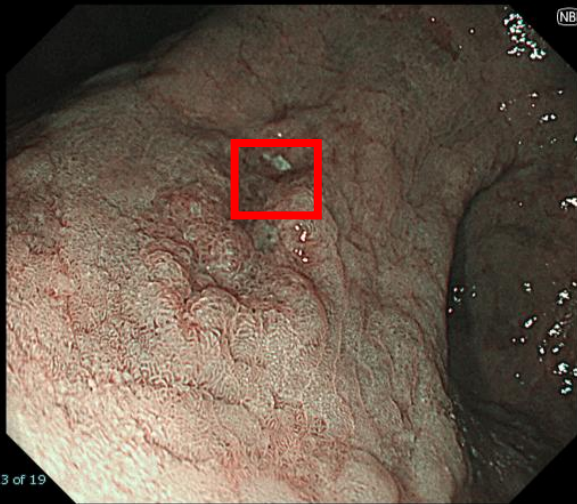

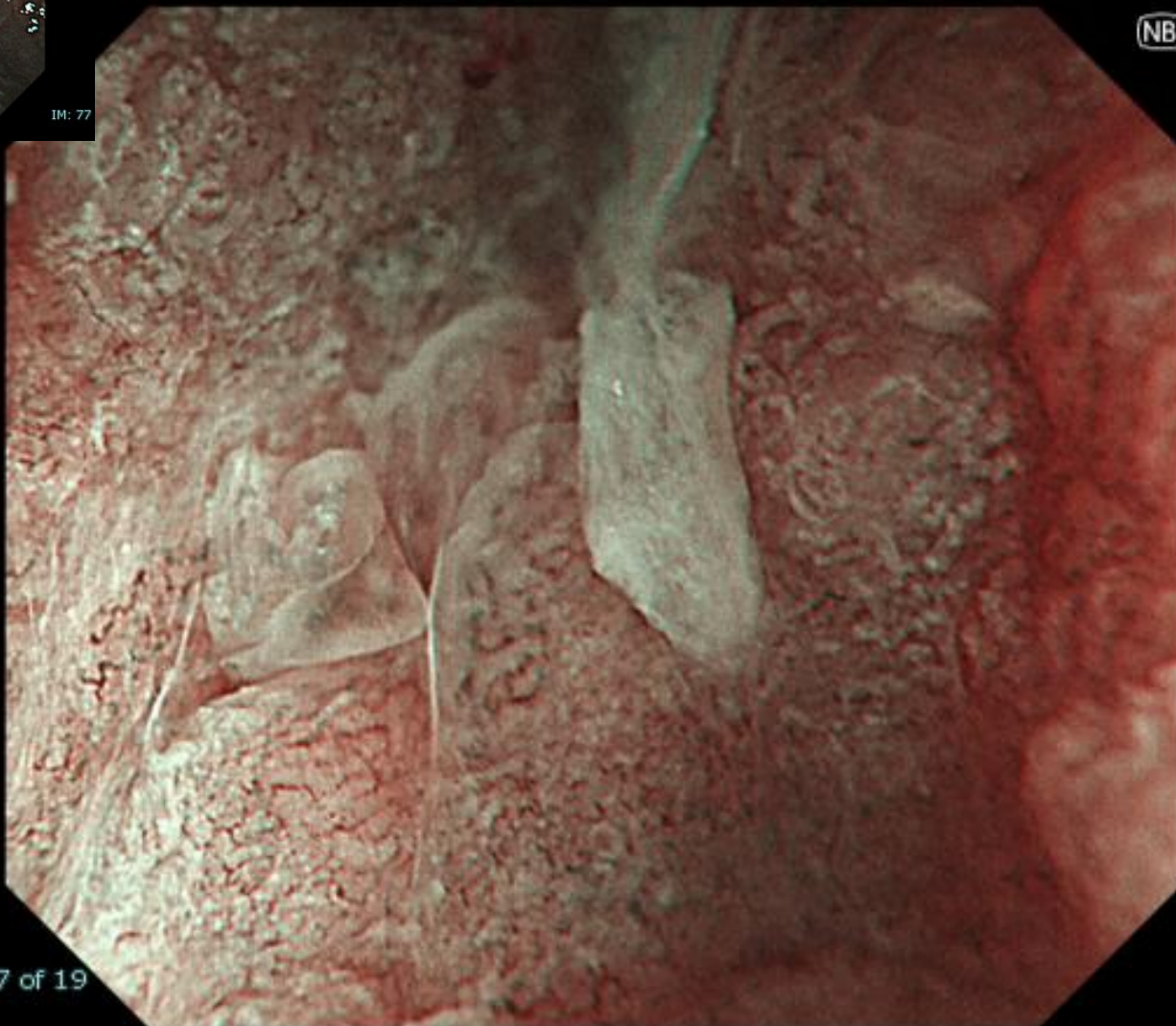

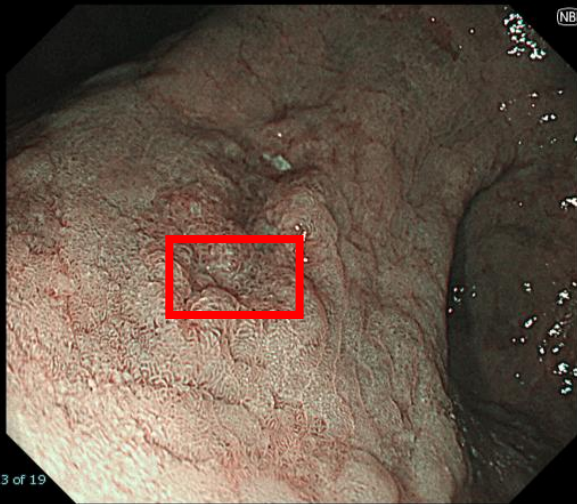

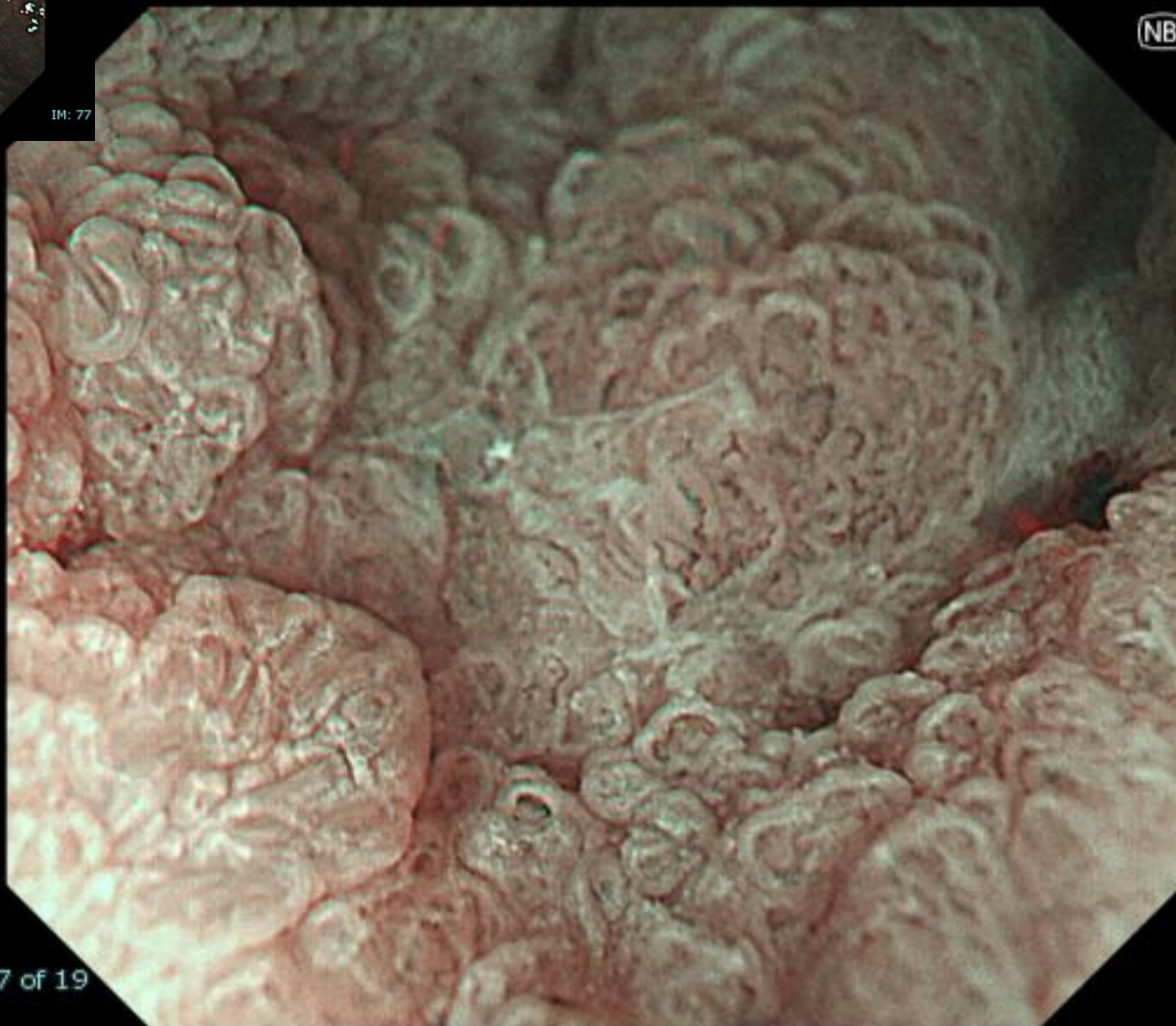

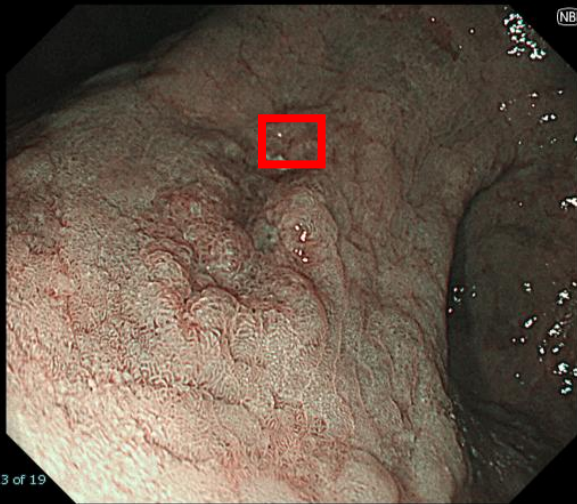

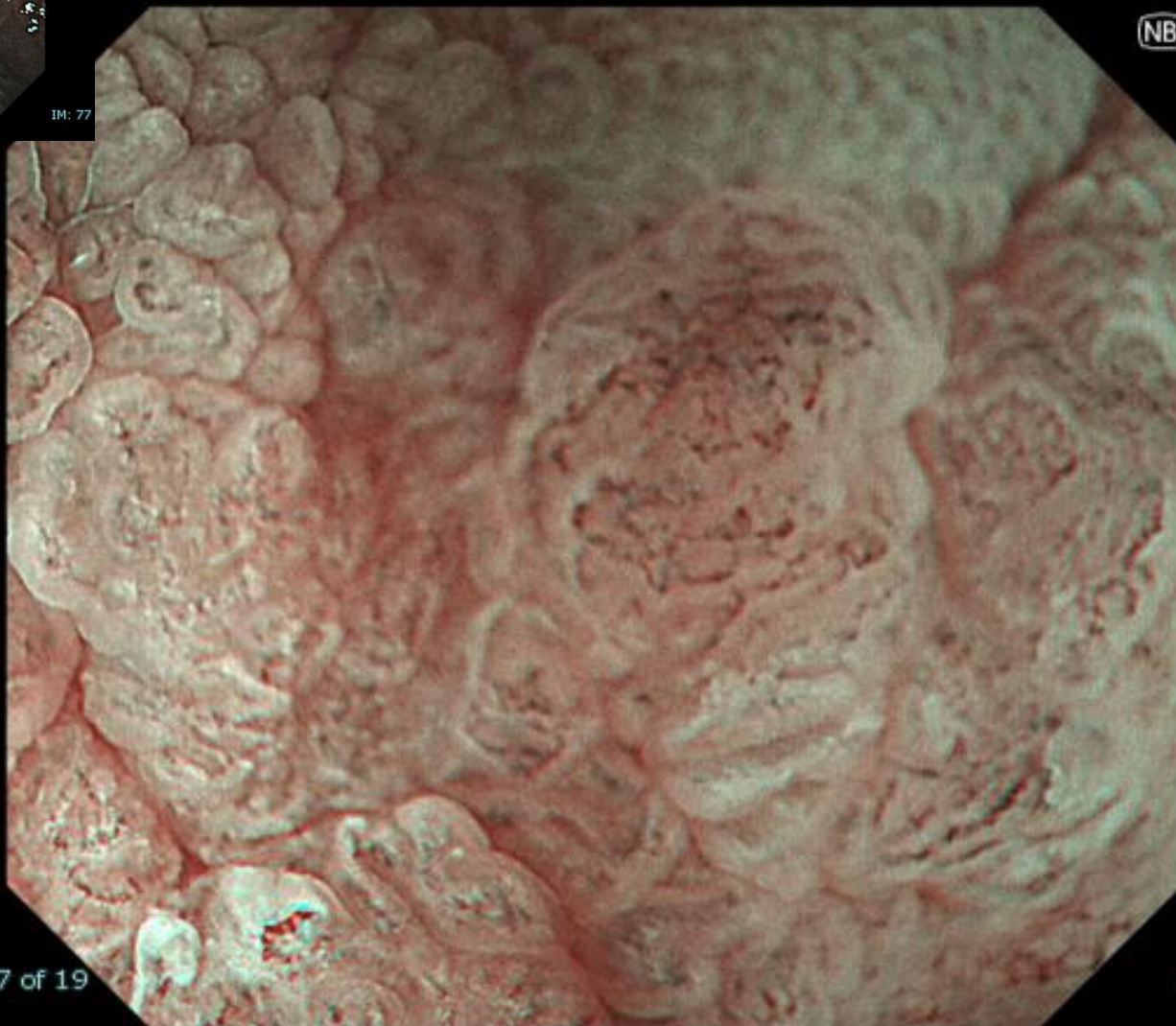

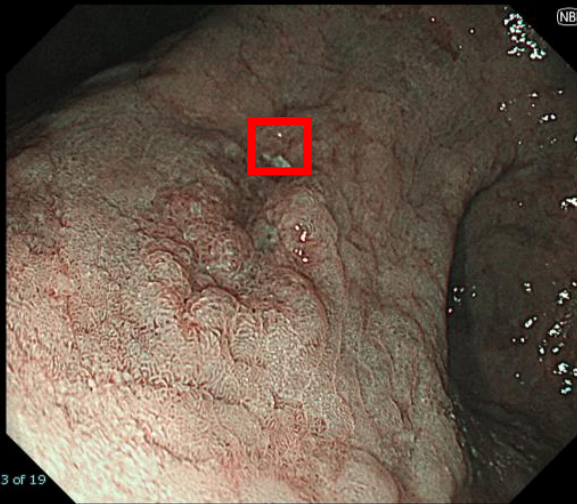

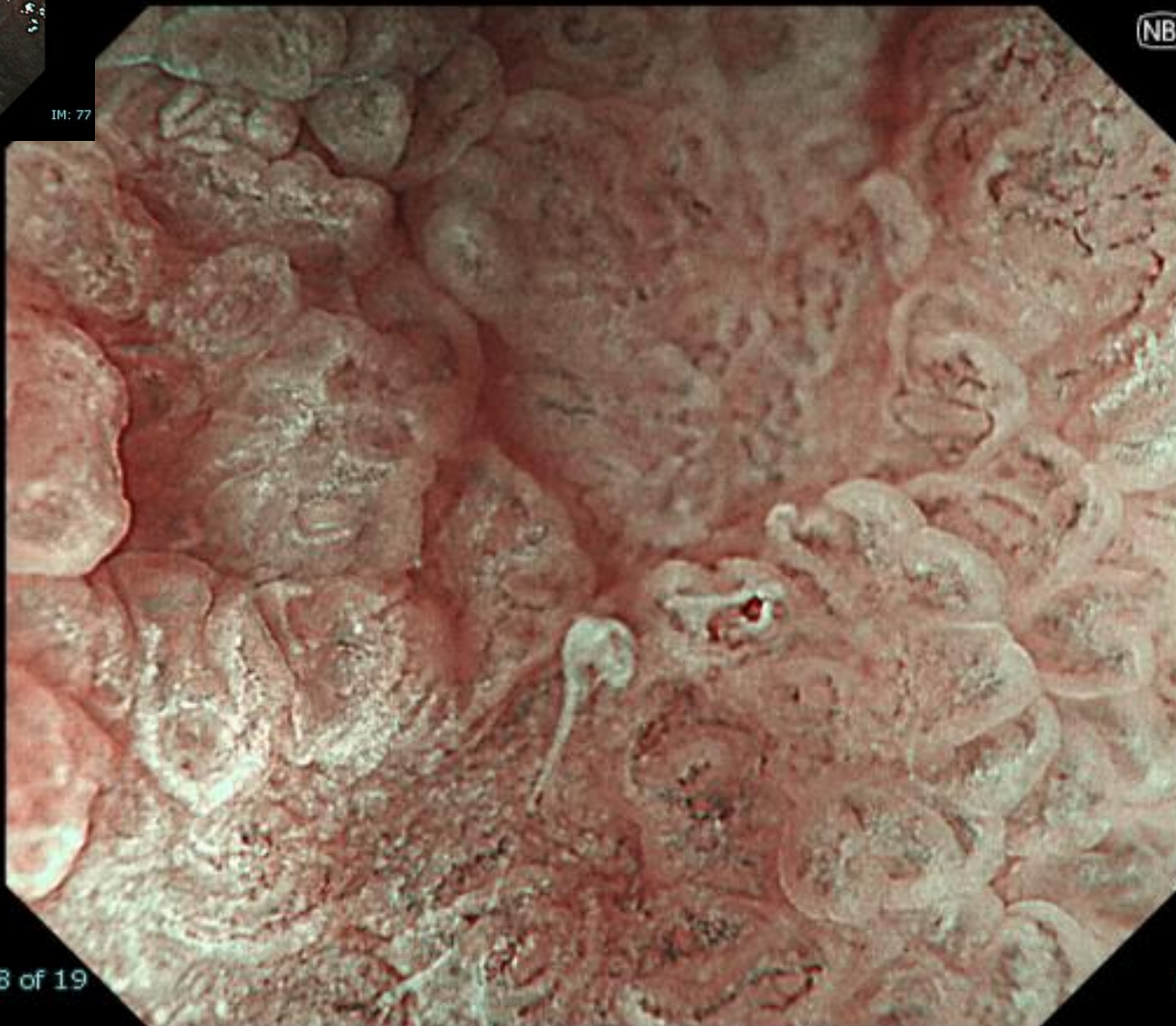

ESD

口側



ESD前



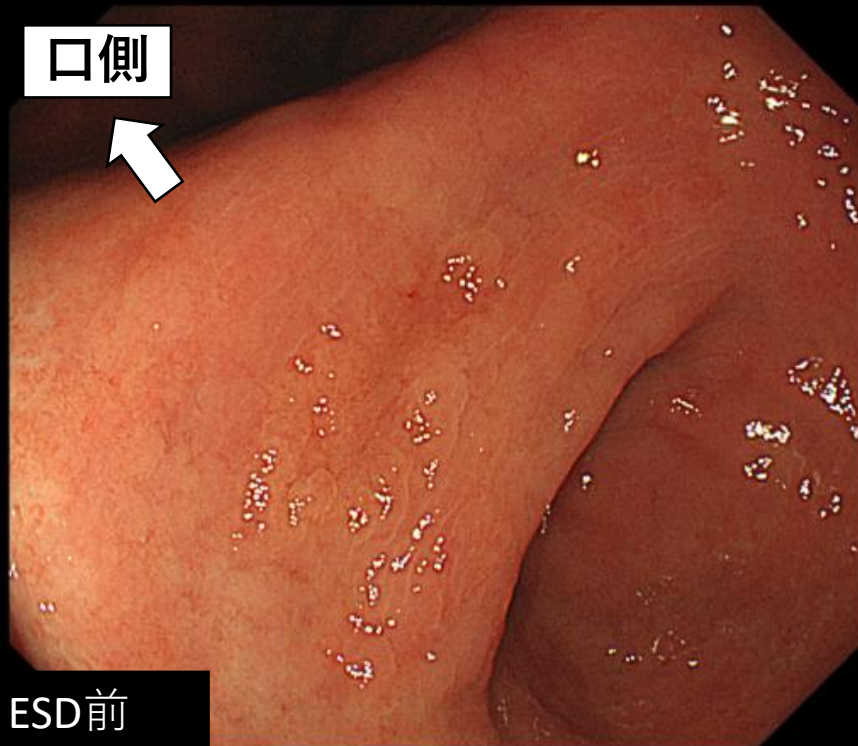

マーキング



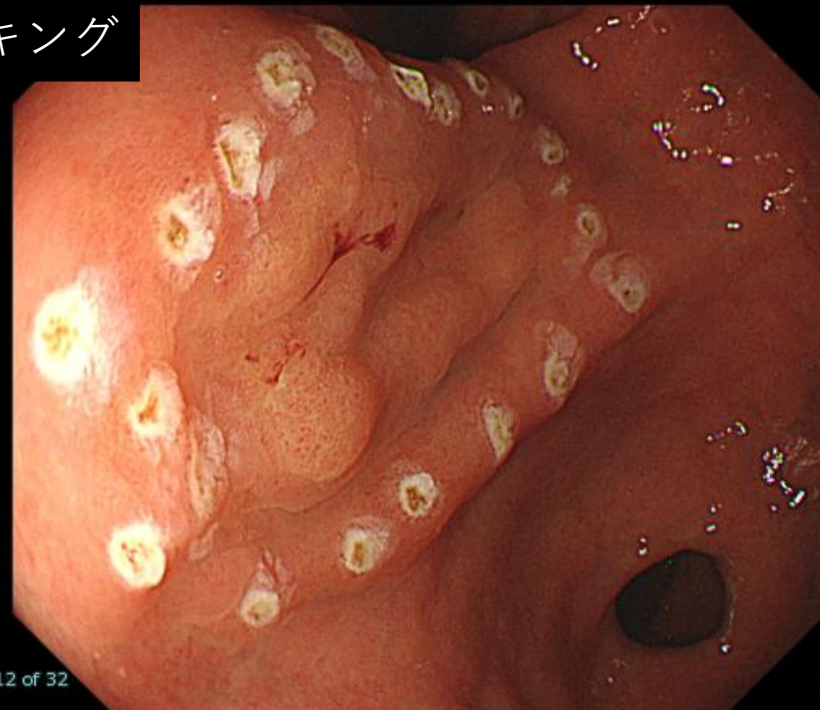

Page: 12 of 32

IM: 59

ESD後



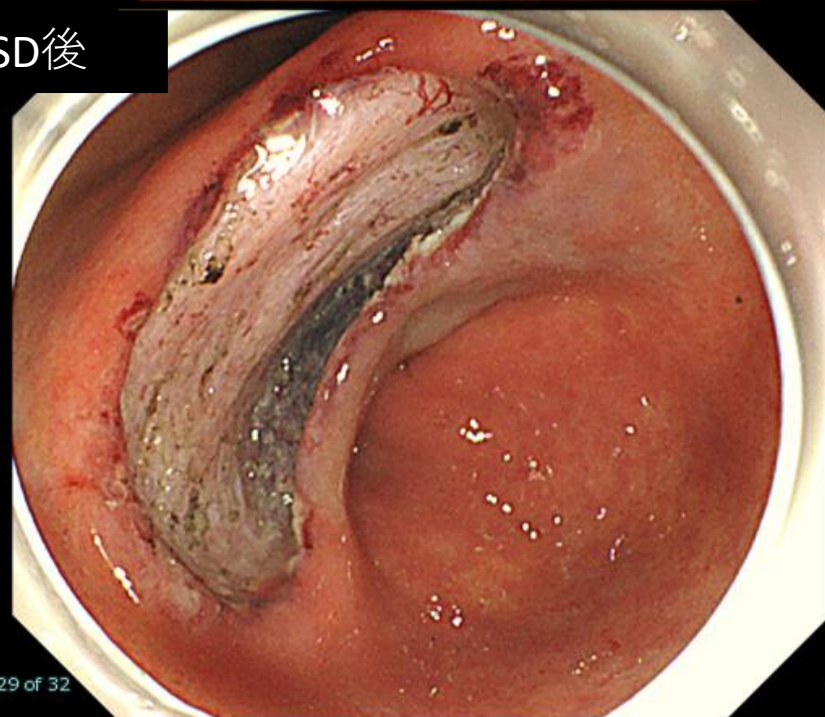

Page: 29 of 32

IM





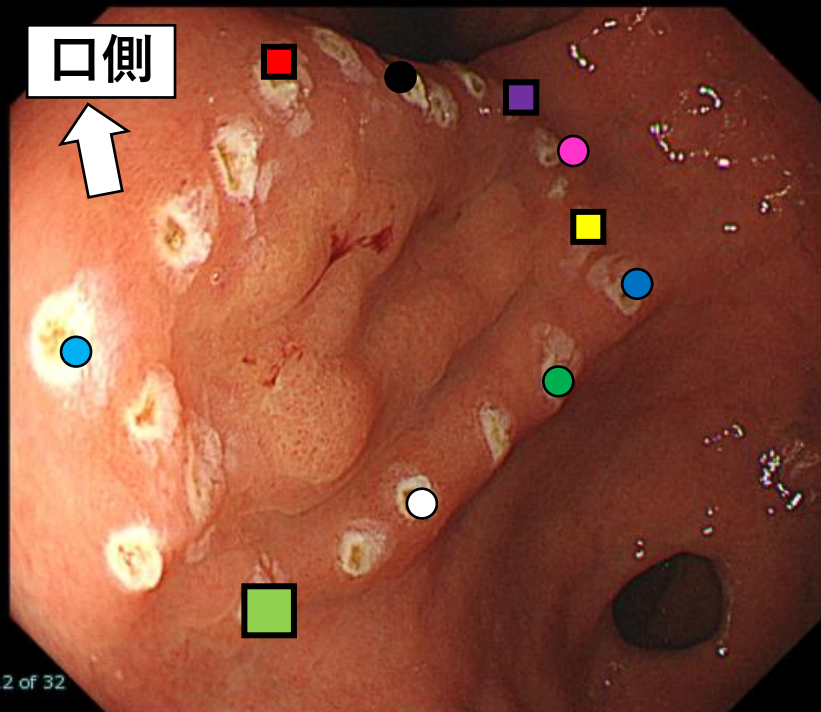

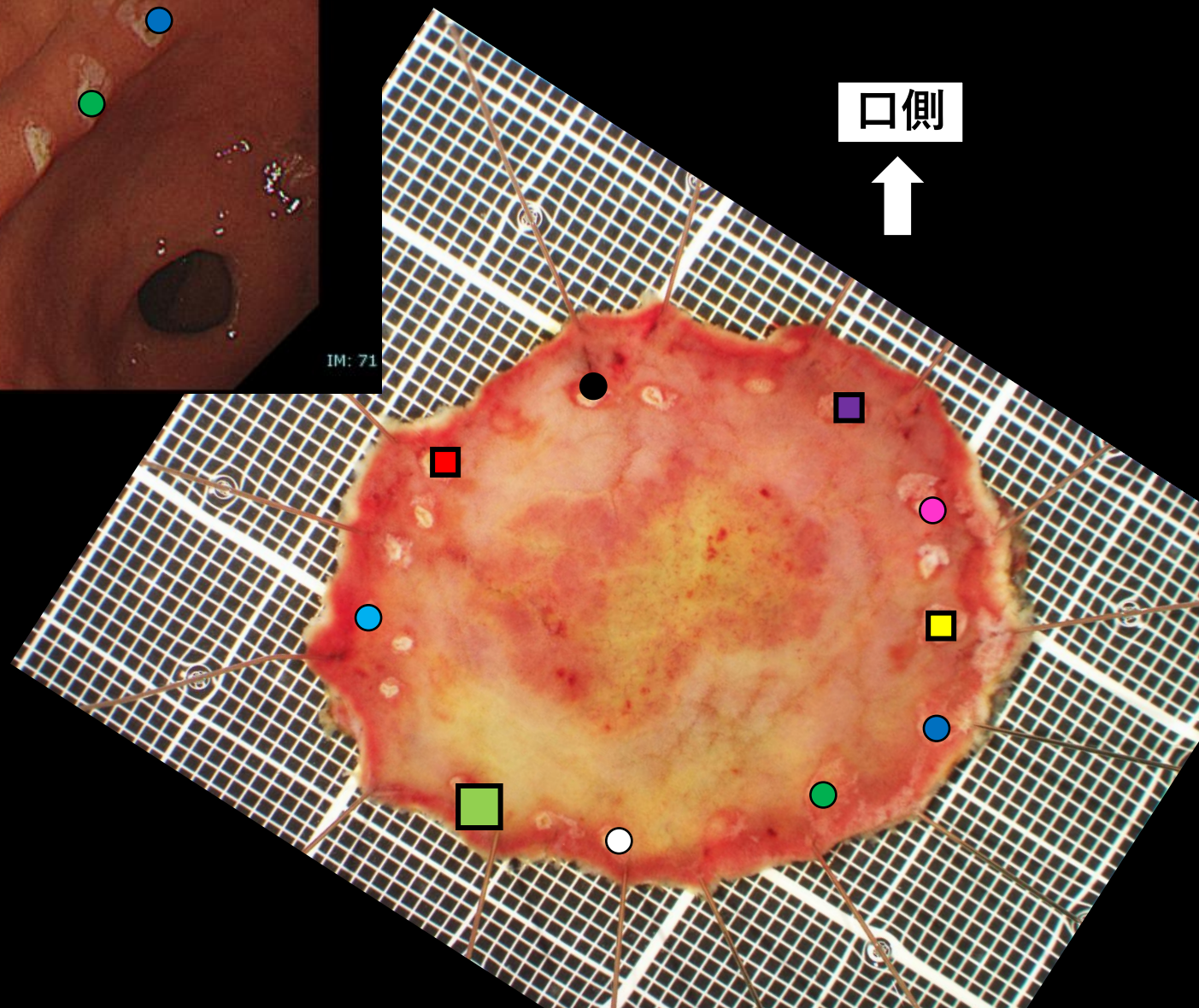

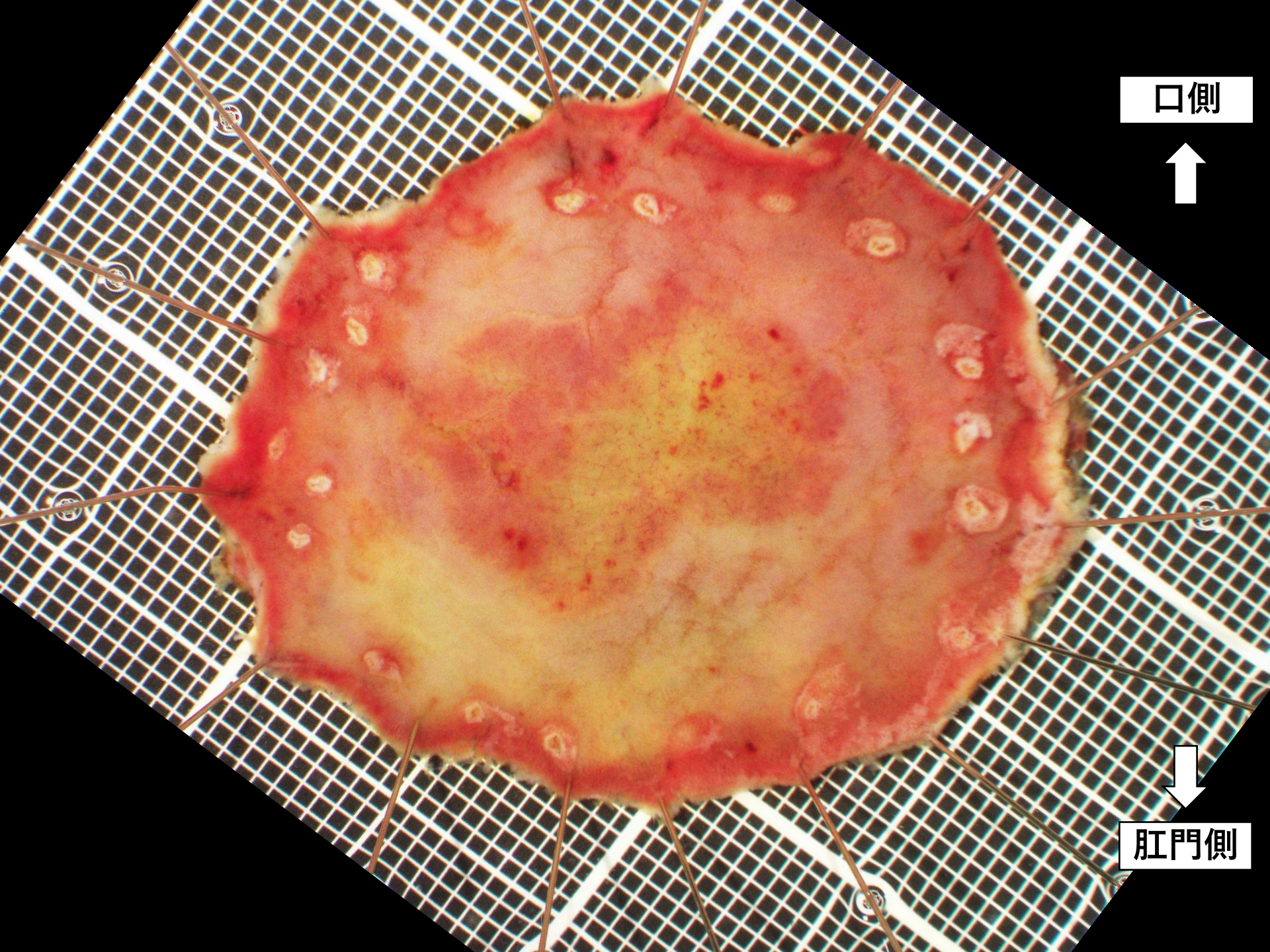

口側



肛門側

口側



**肛門側**



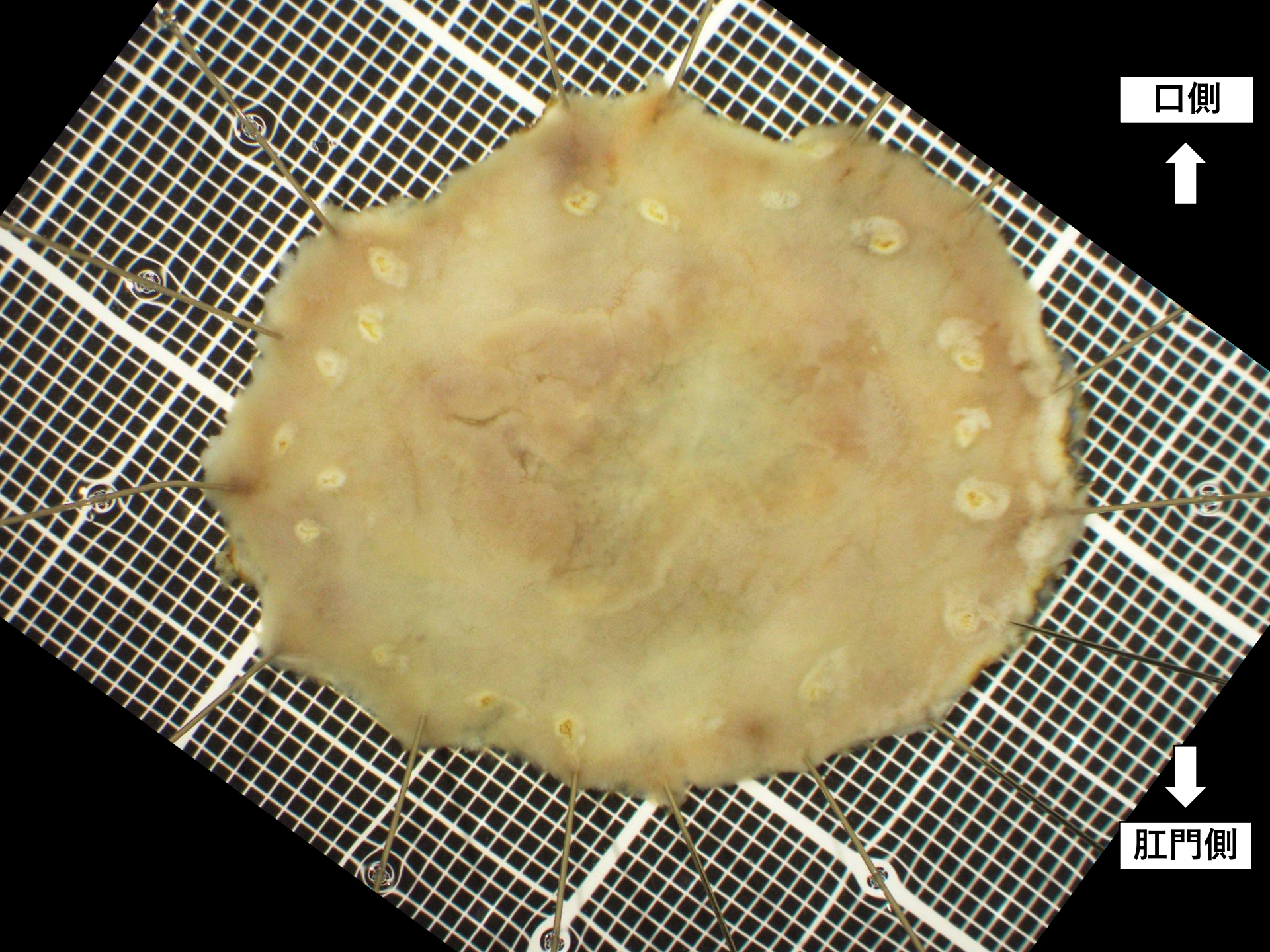

口側



肛門側



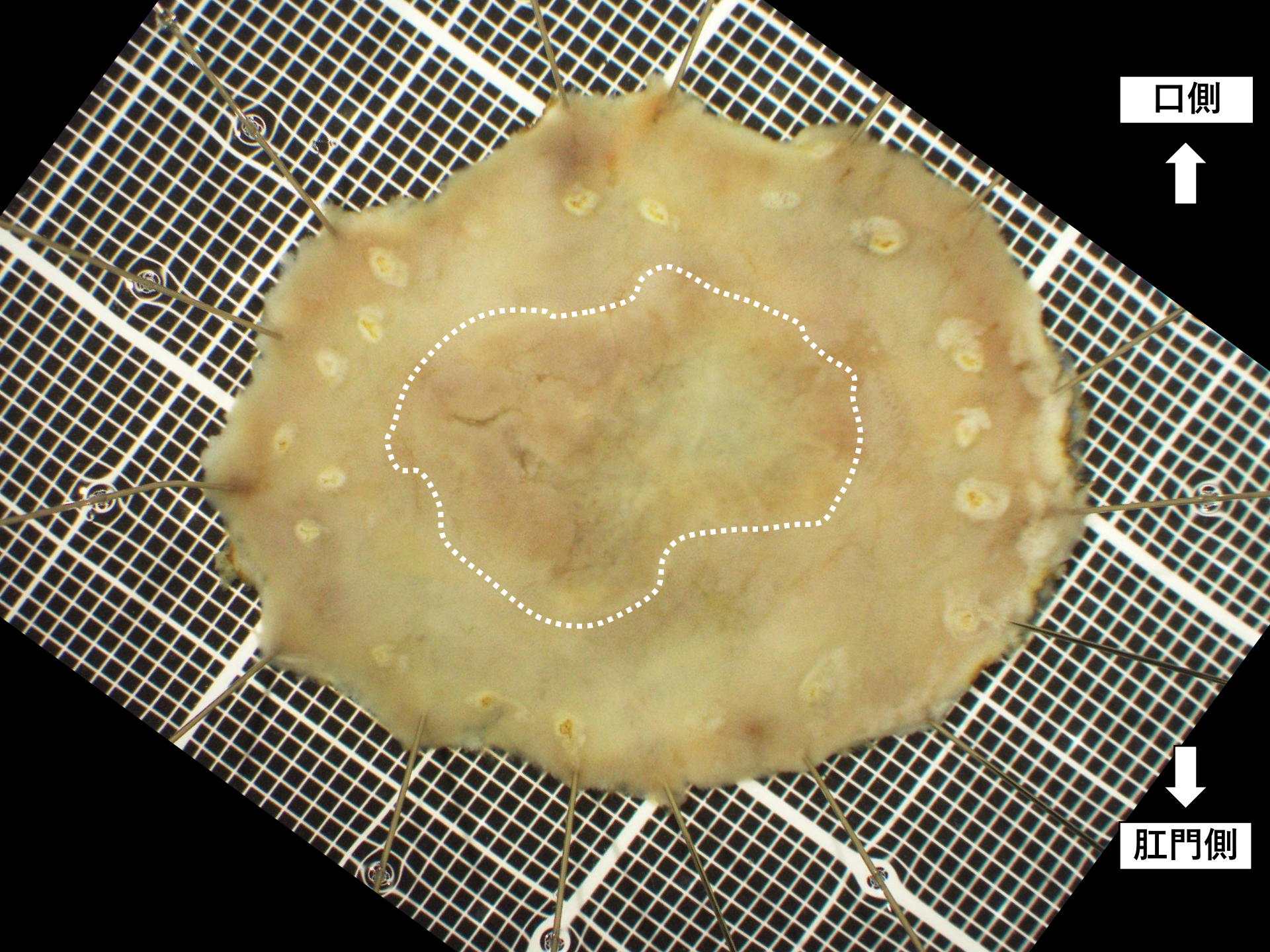

口側



肛門側



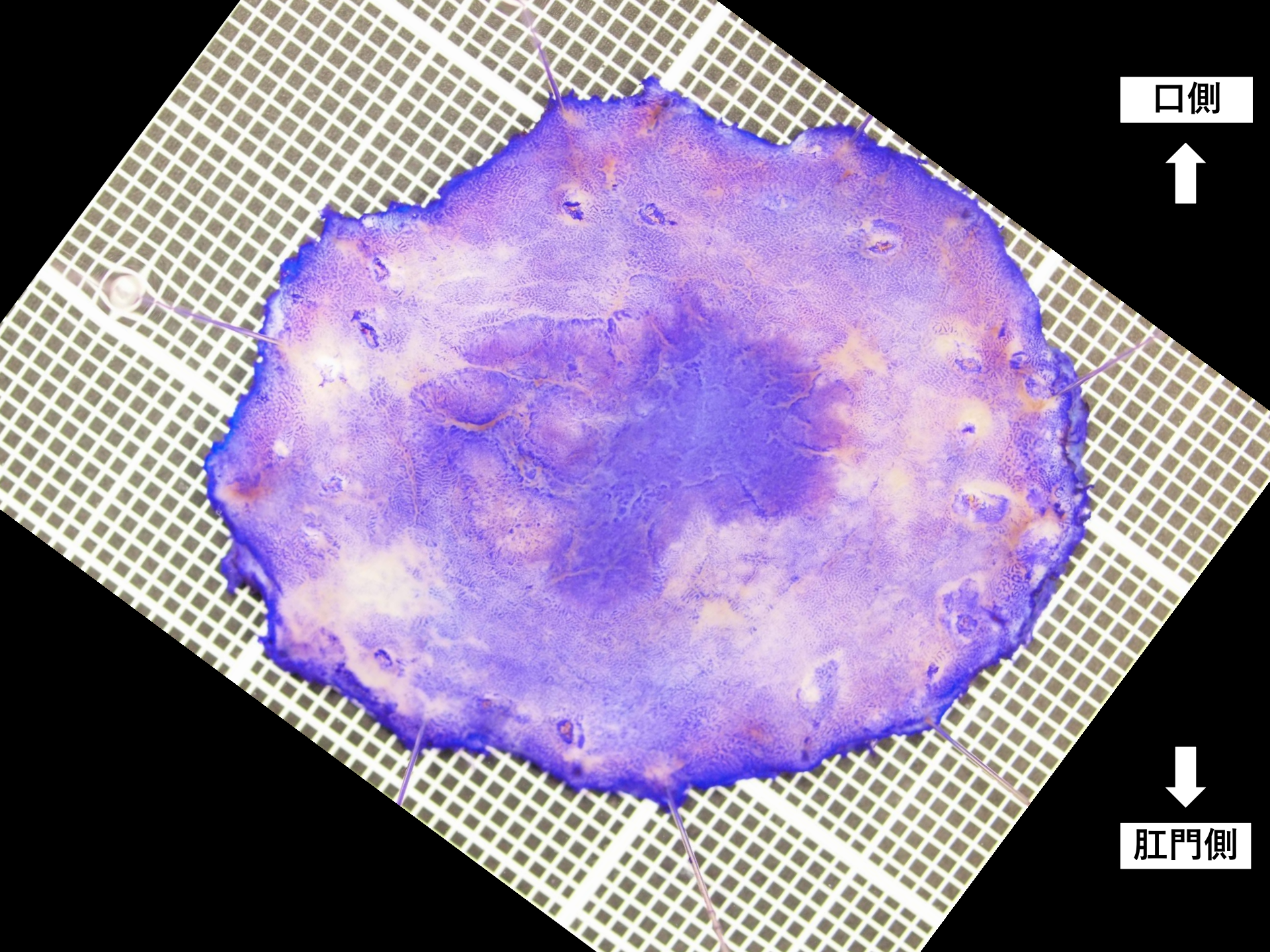

口側



肛門側



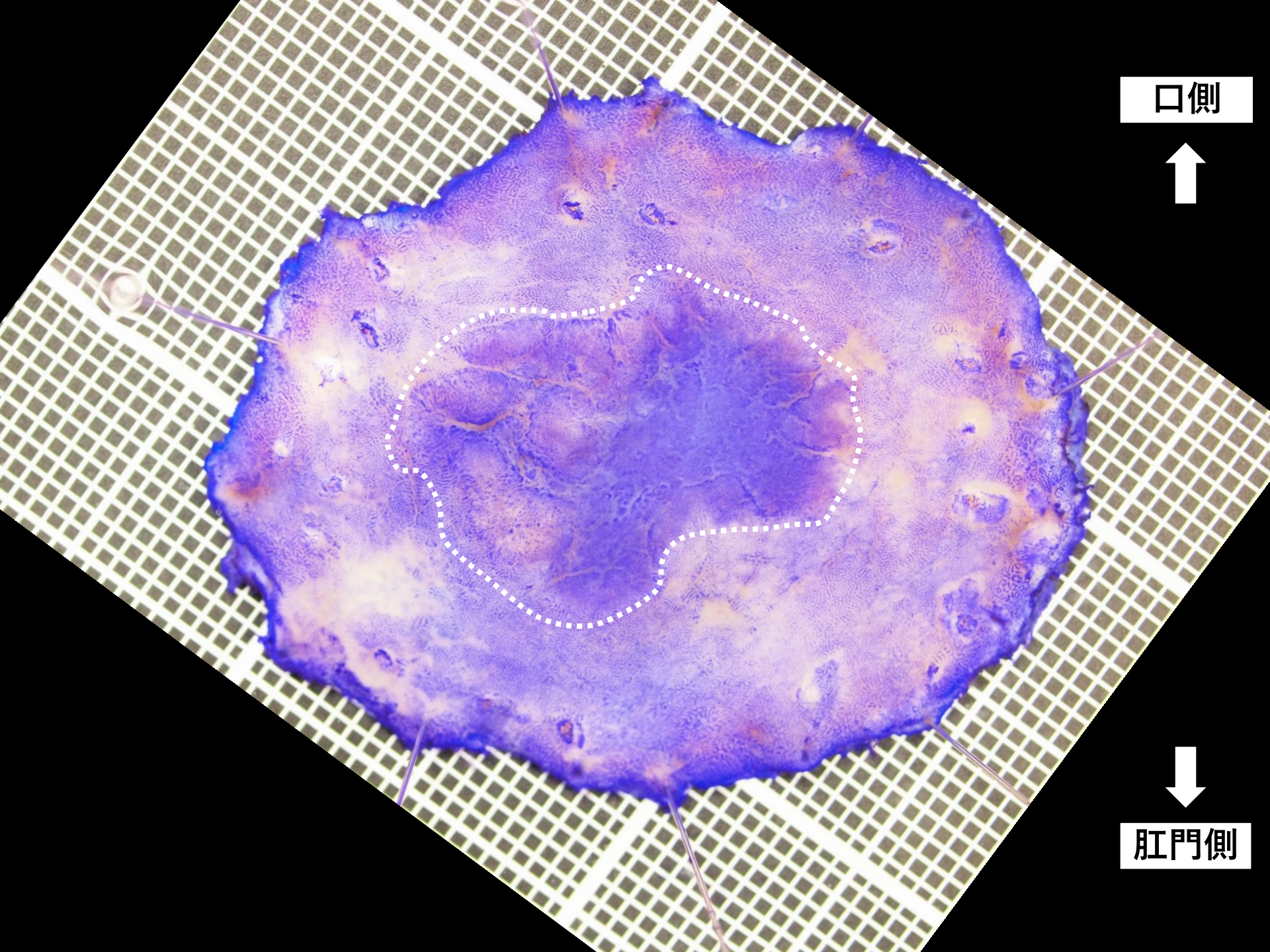

口側



肛門側





13

1



13

1

口側



肛門側



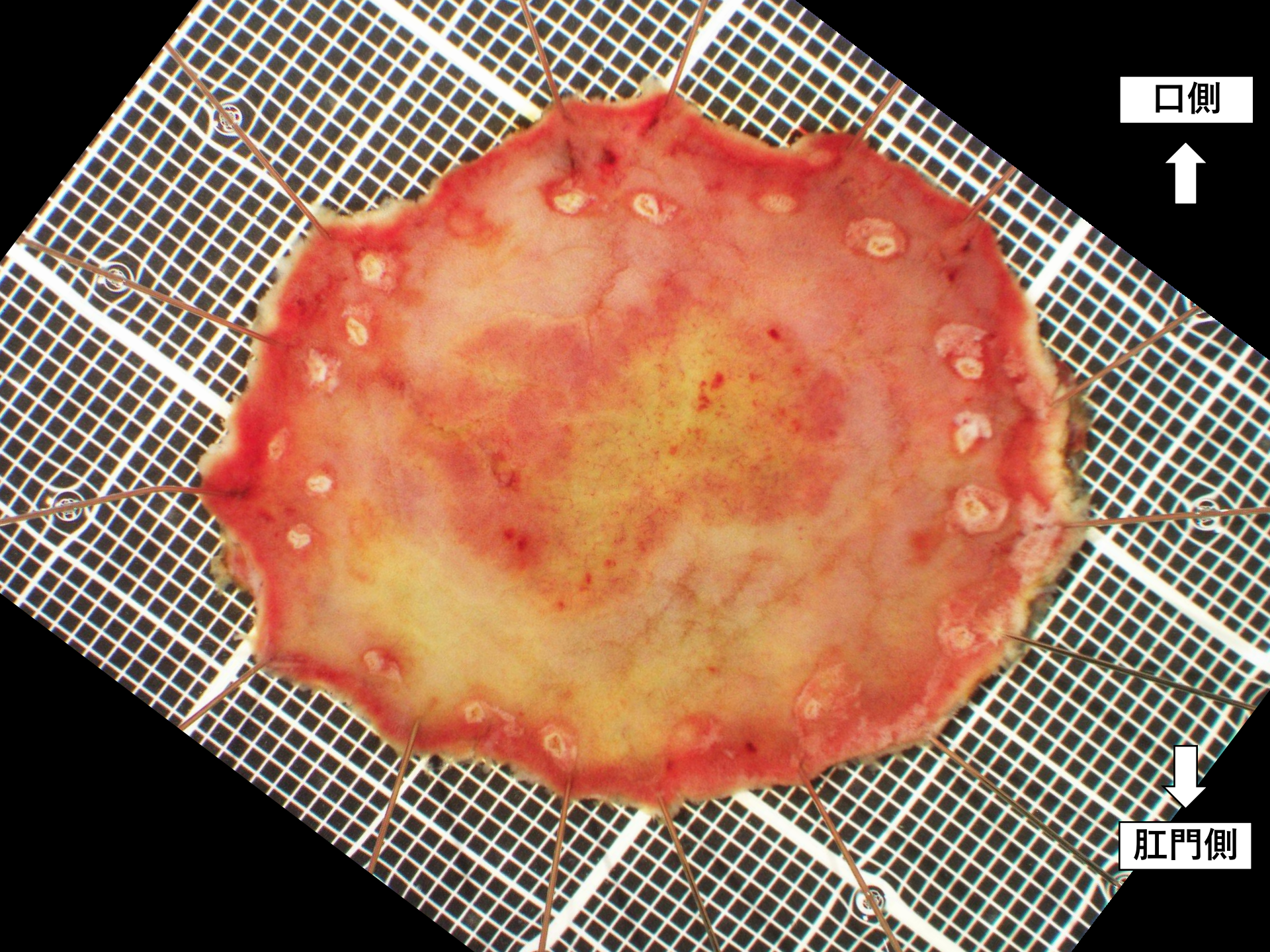

口側



肛門側



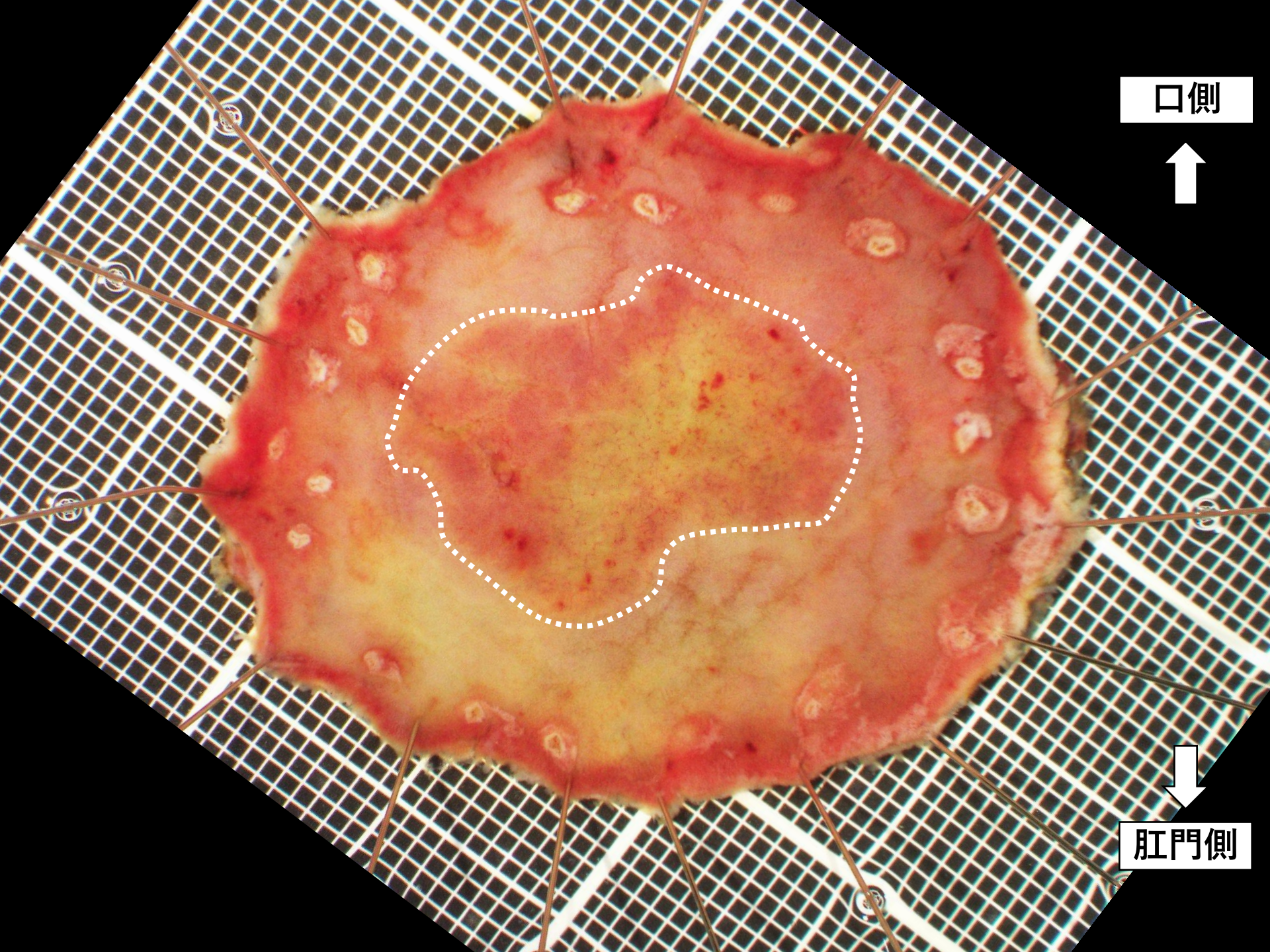

口側



肛門側

口側



肛門側

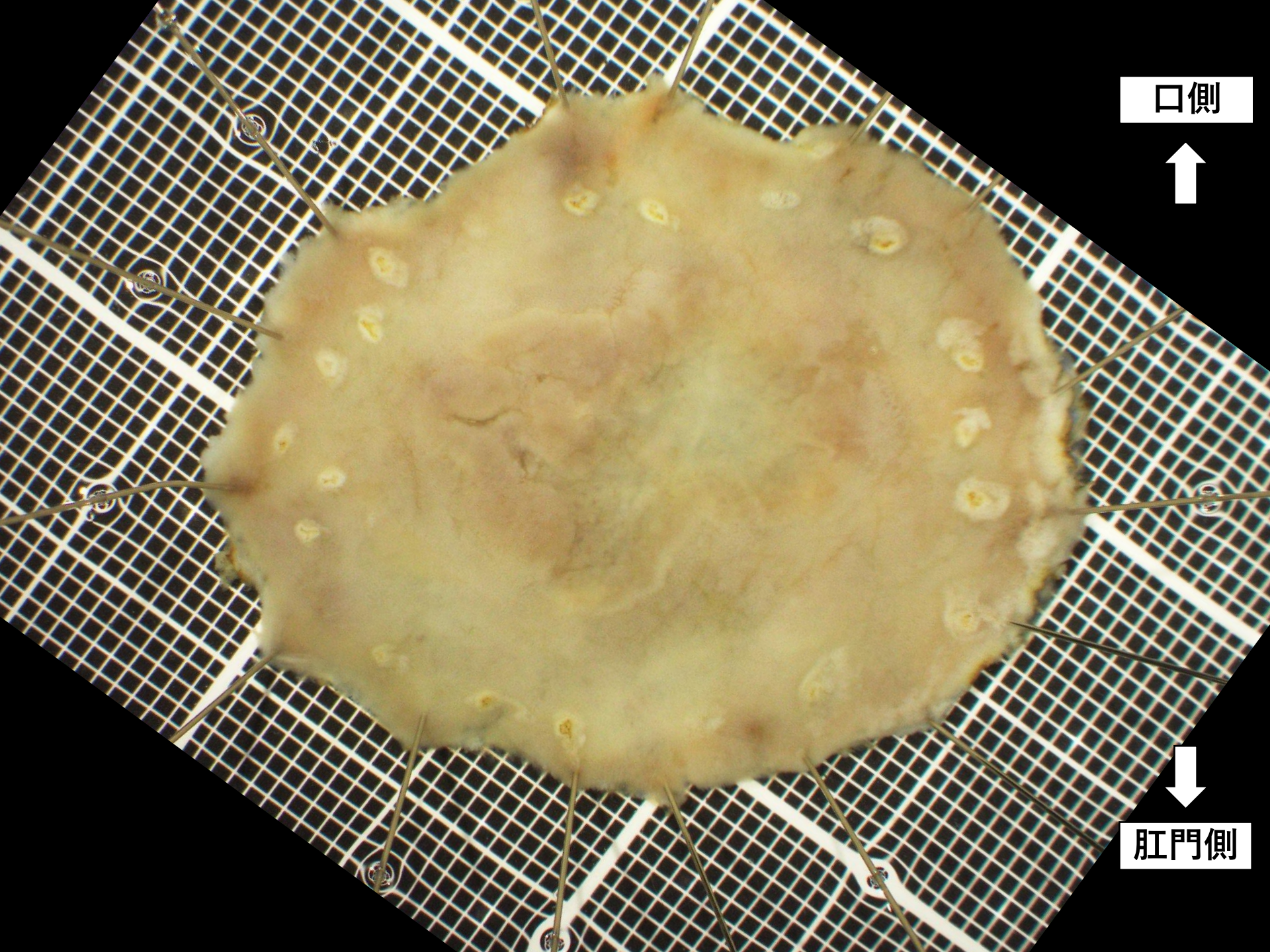

口側



肛門側



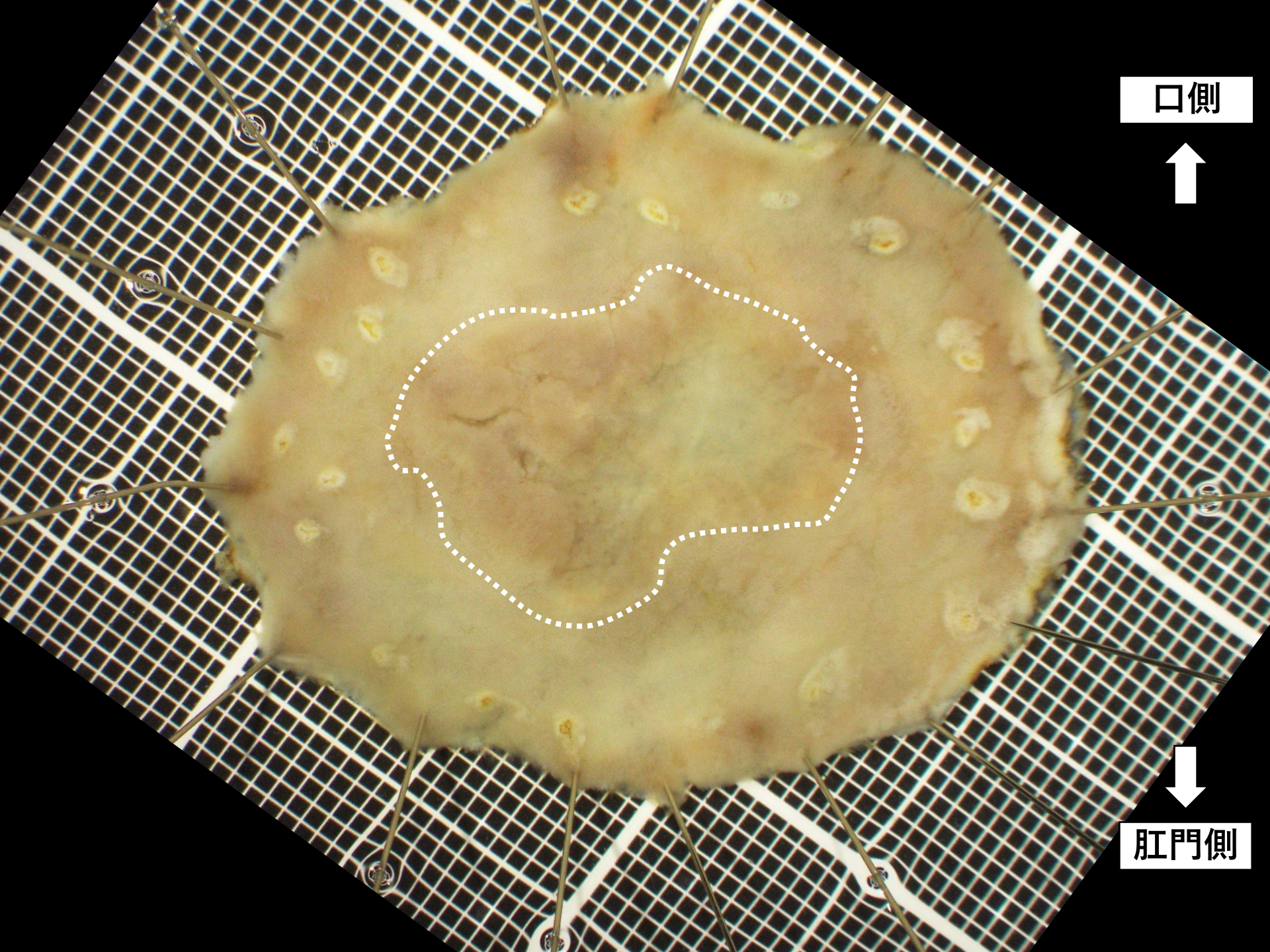

口側



肛門側



口側



肛門側



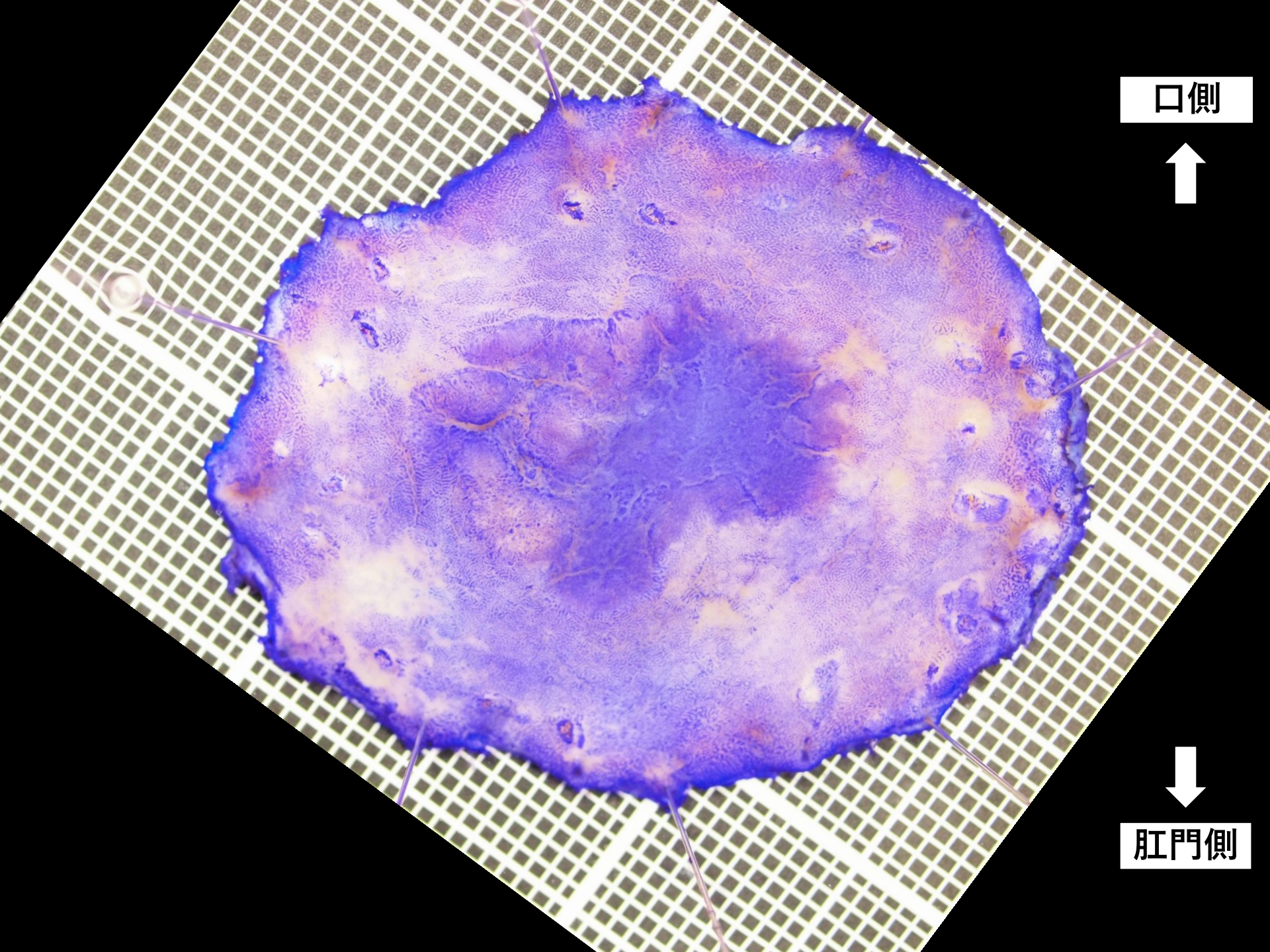

口側



肛門側



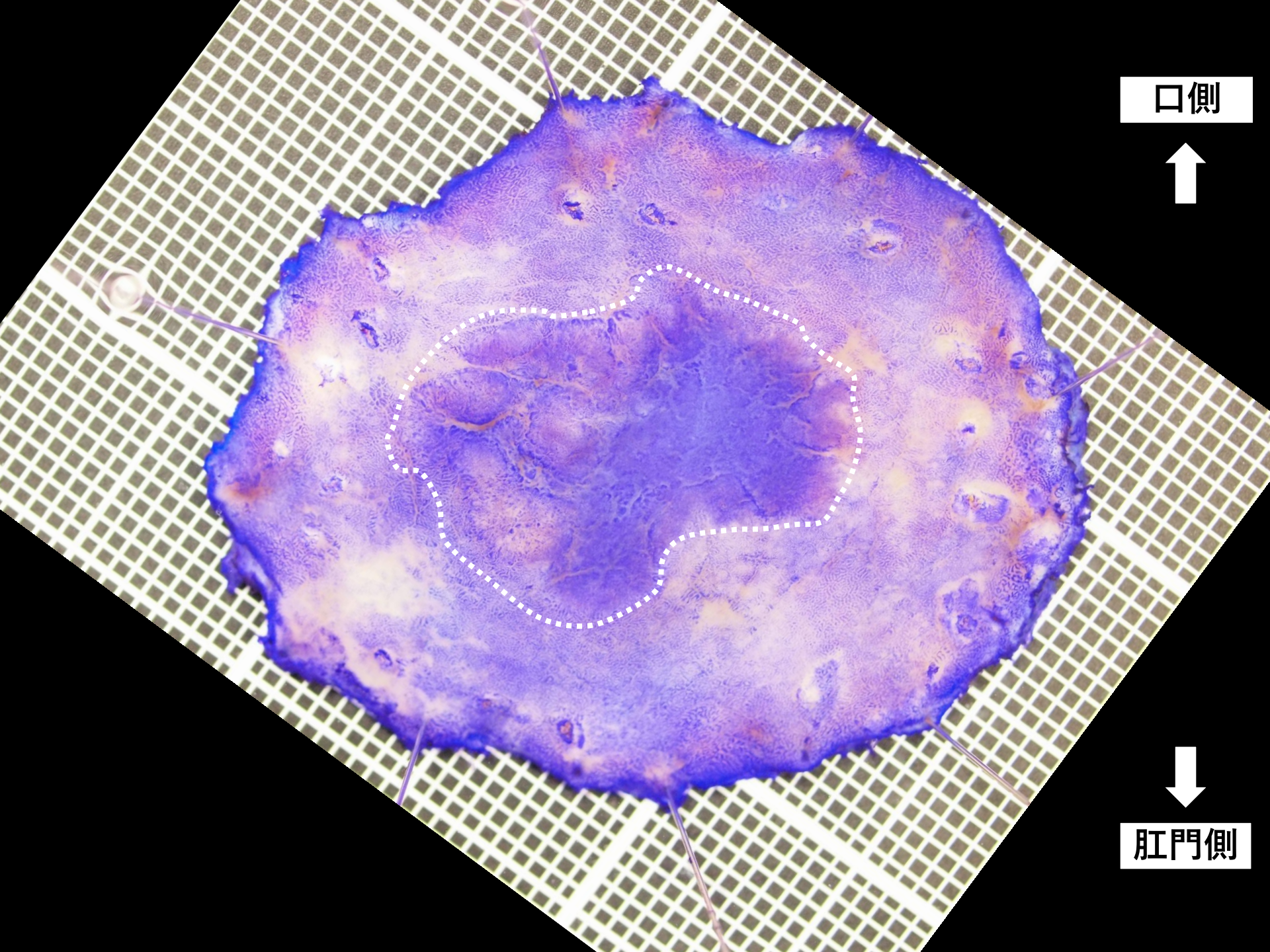

口側



肛門側



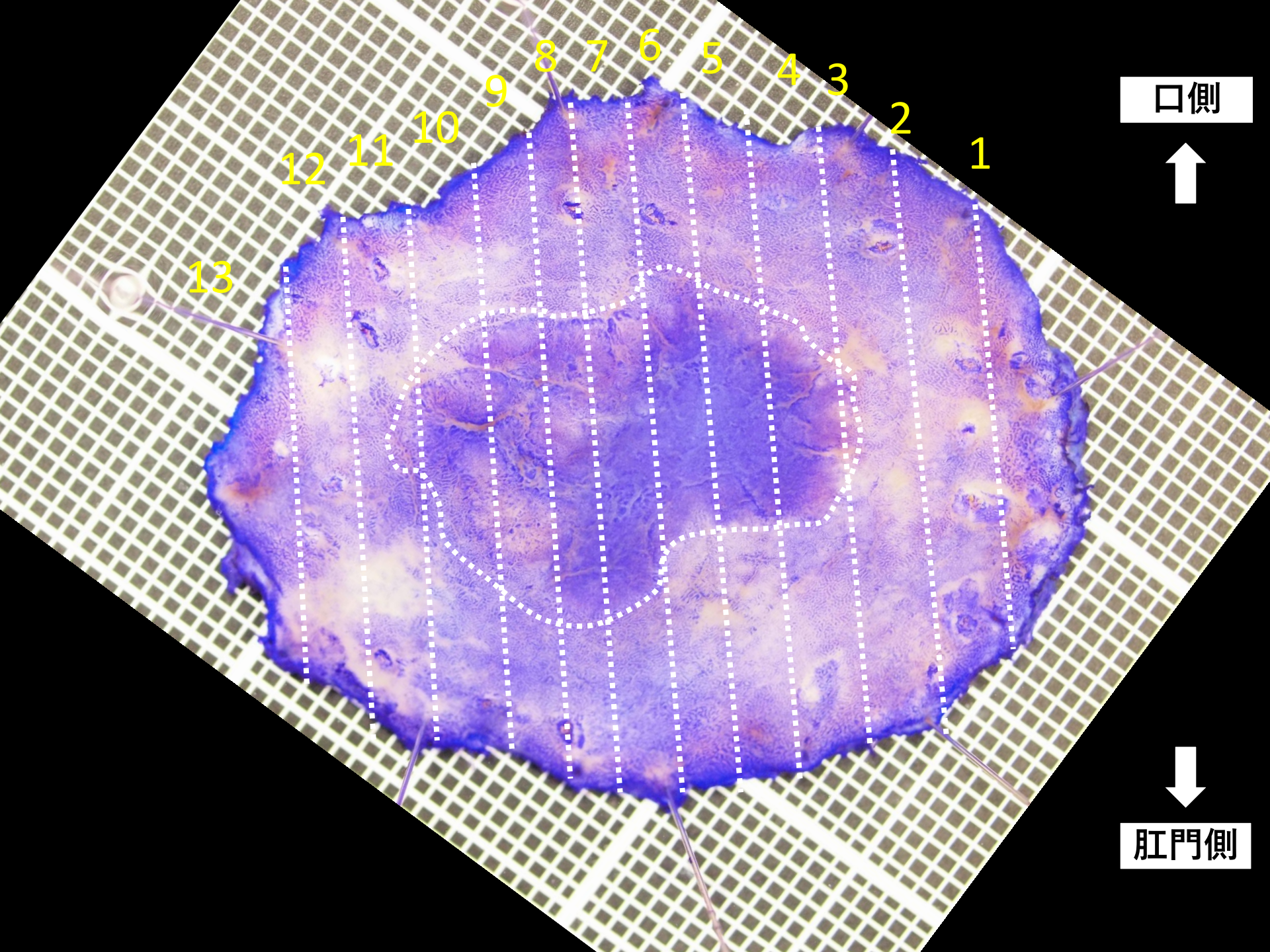

口側



肛門側



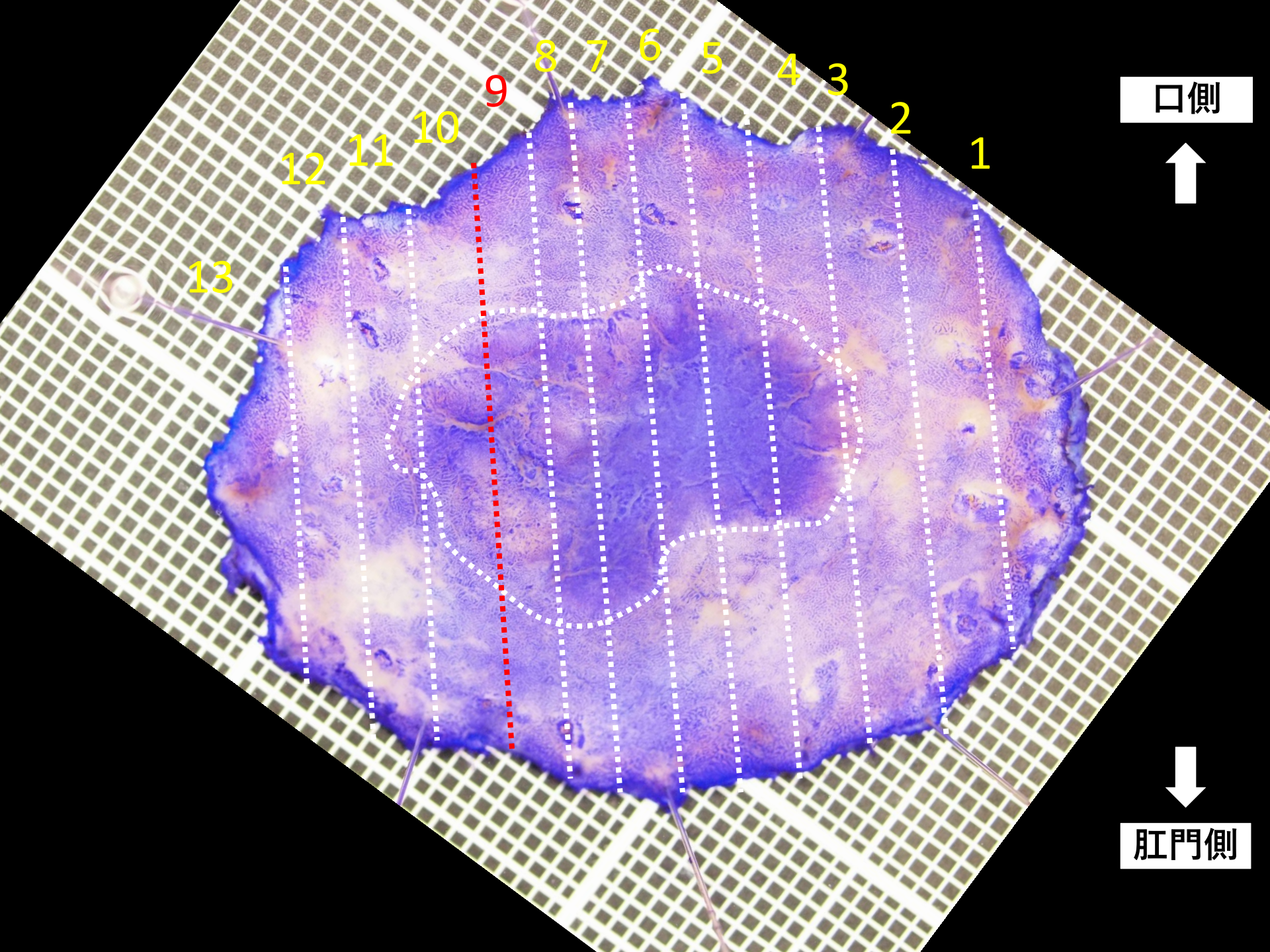

口側



肛門側



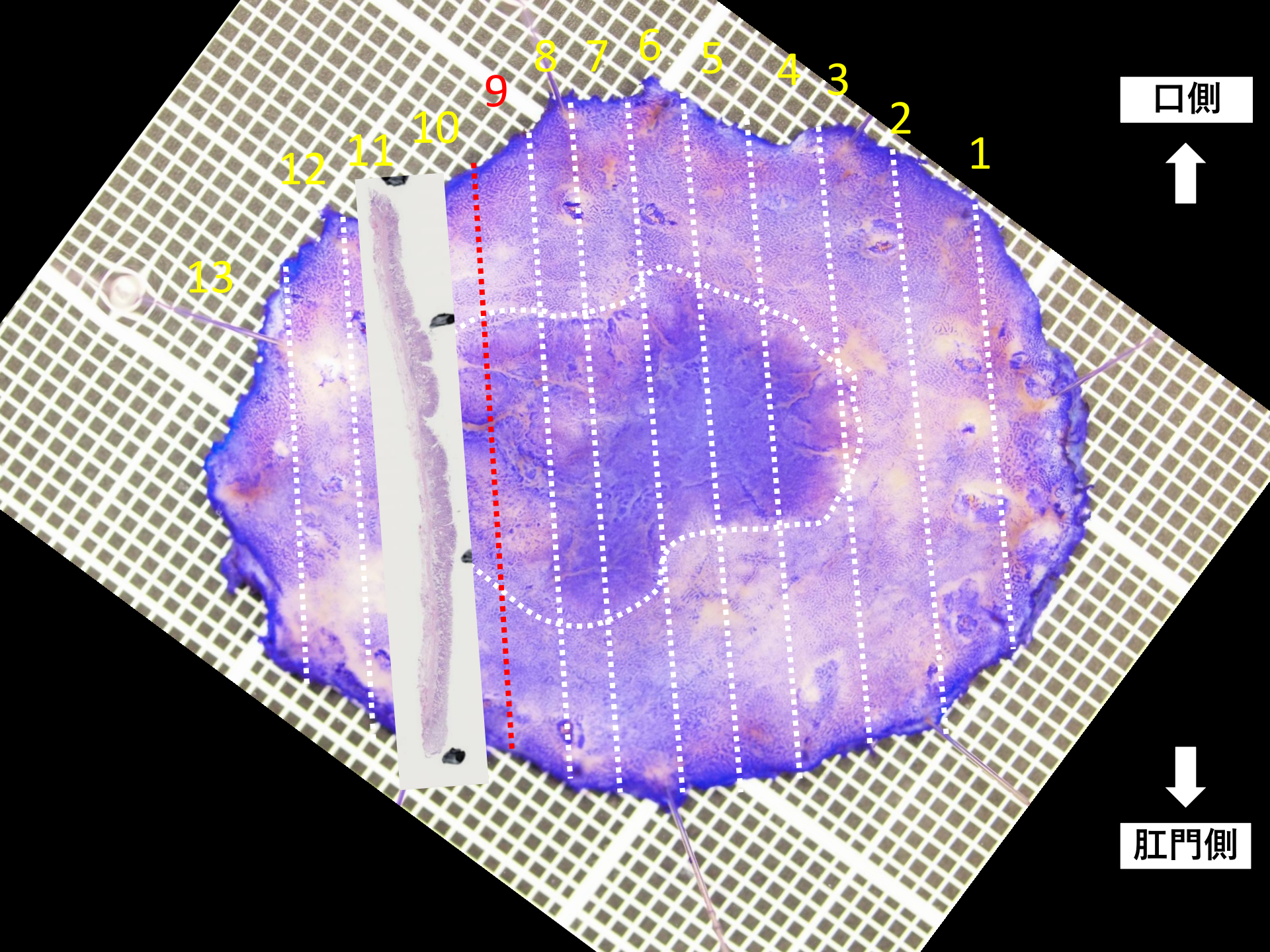

口側

肛門側

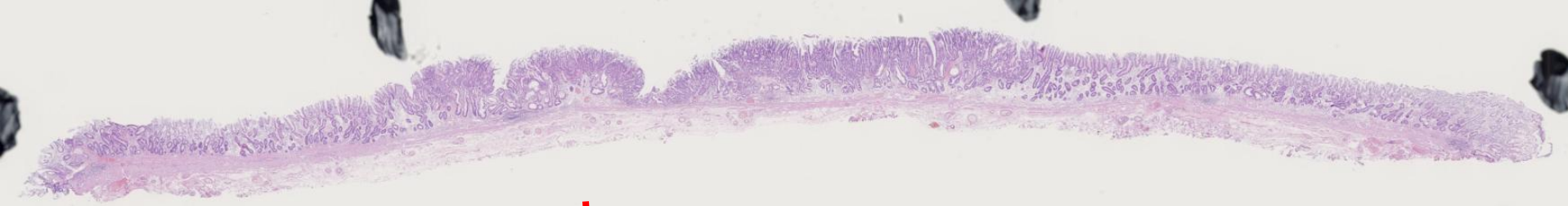

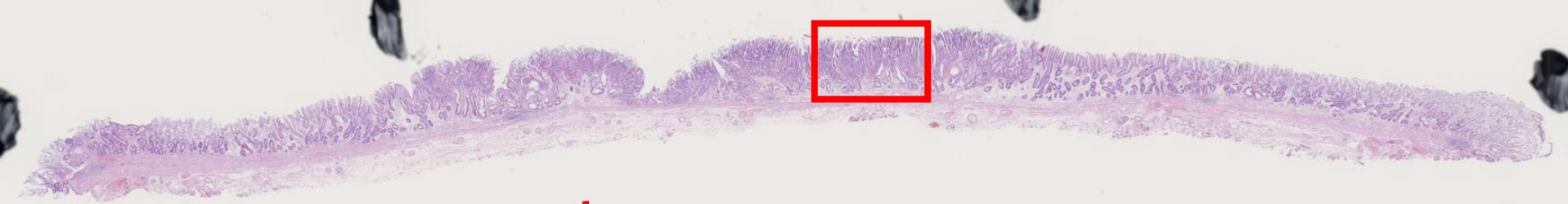

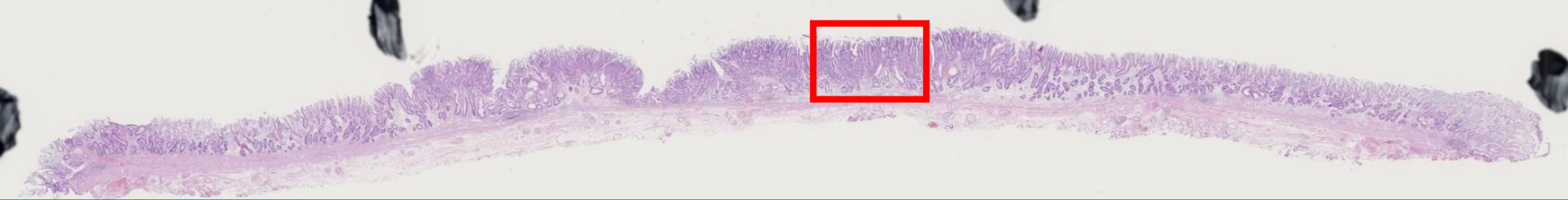

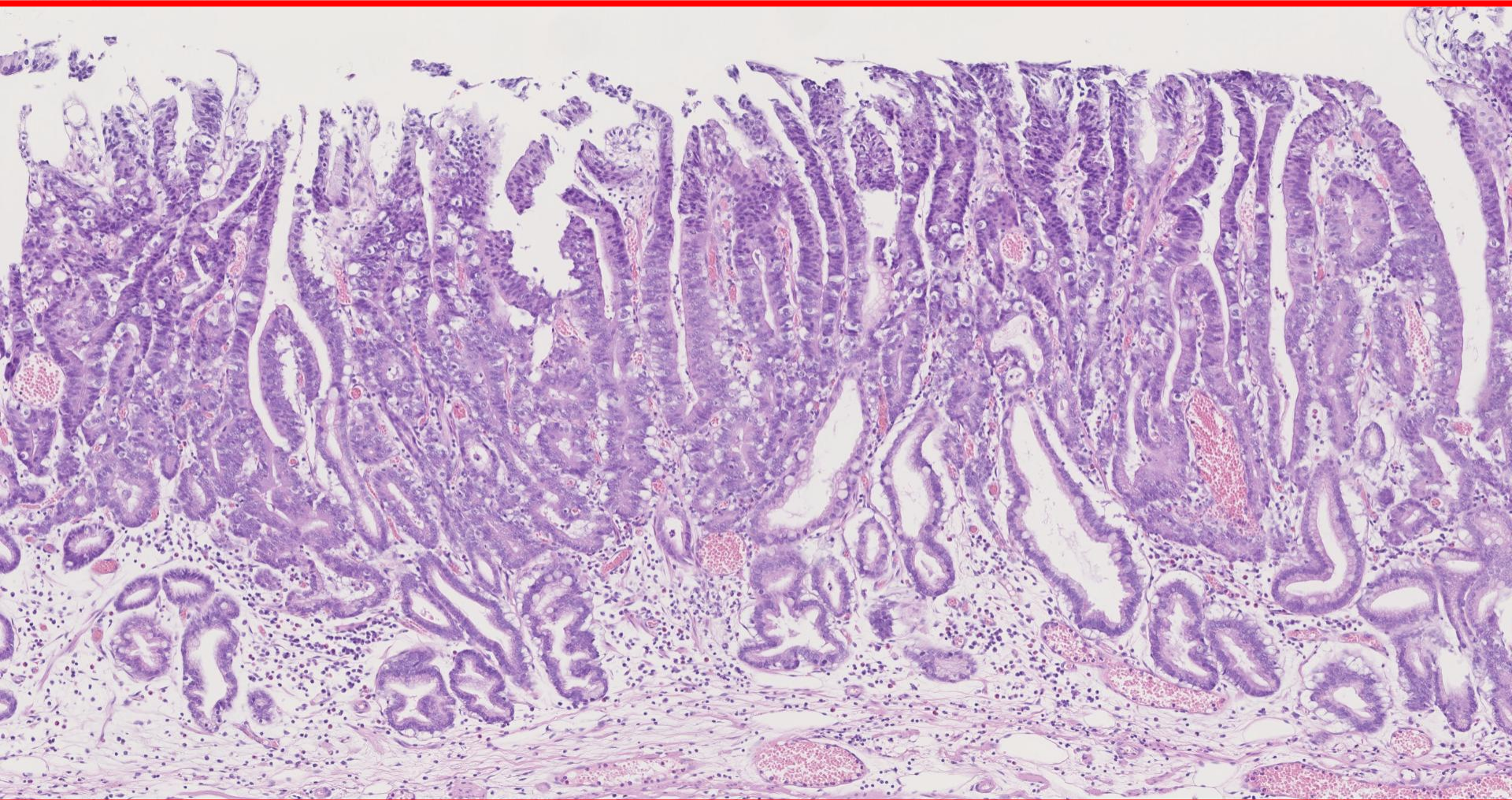

肛門側

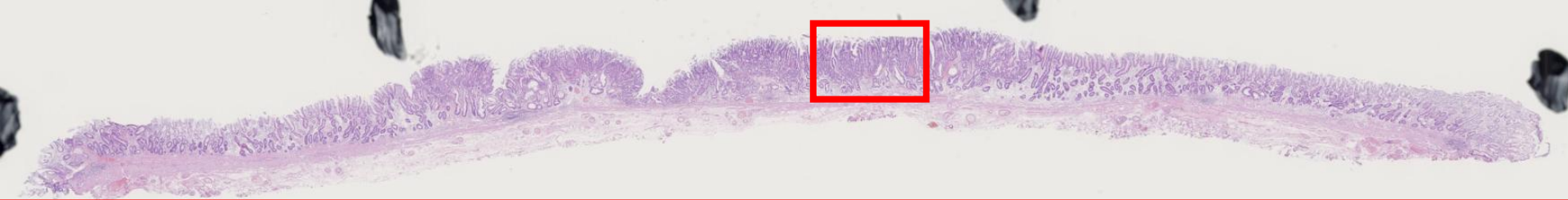

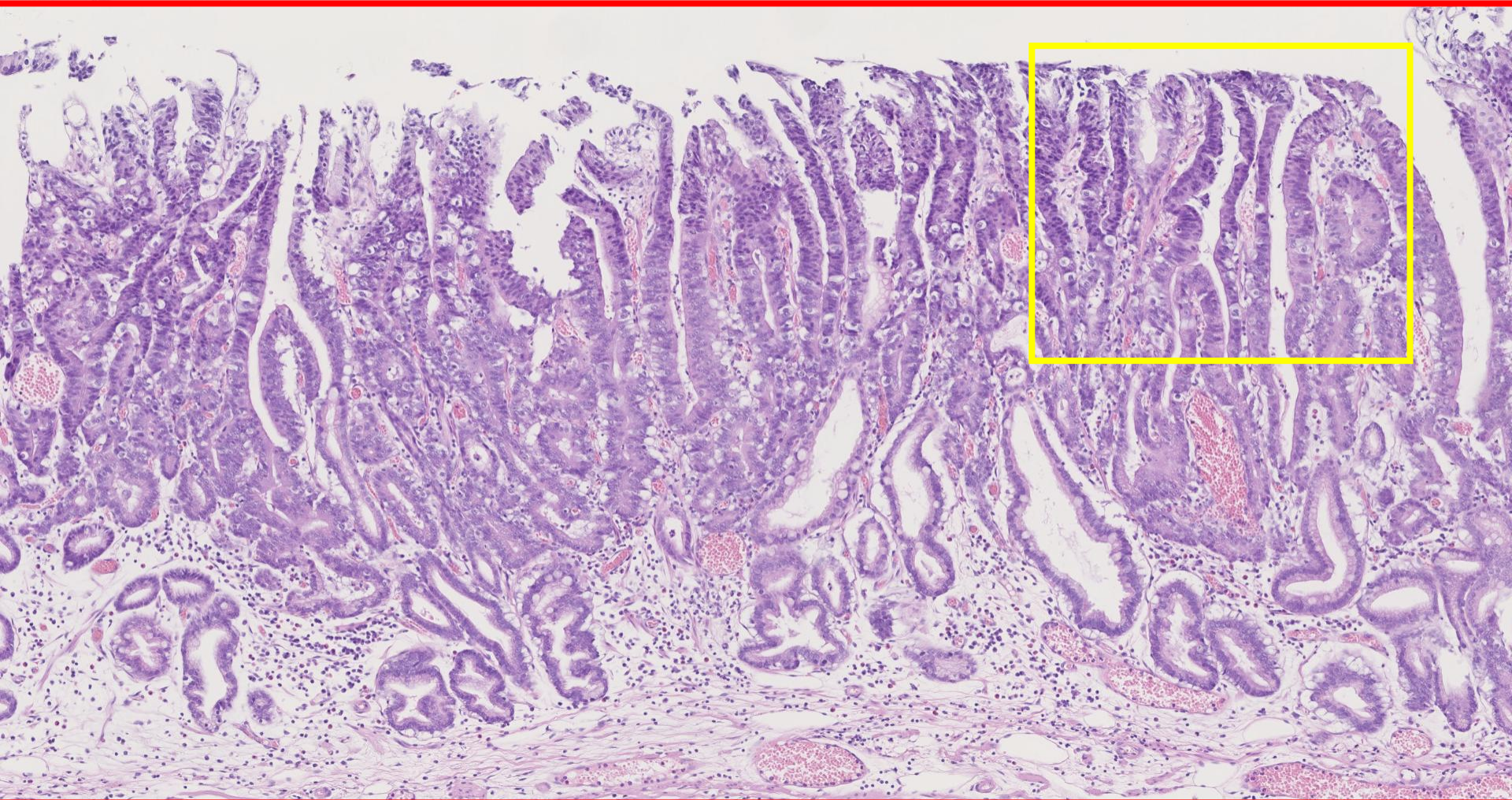

肛門側



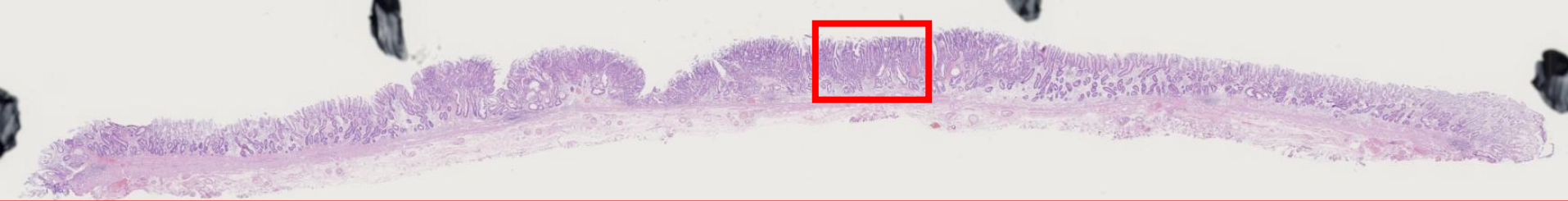

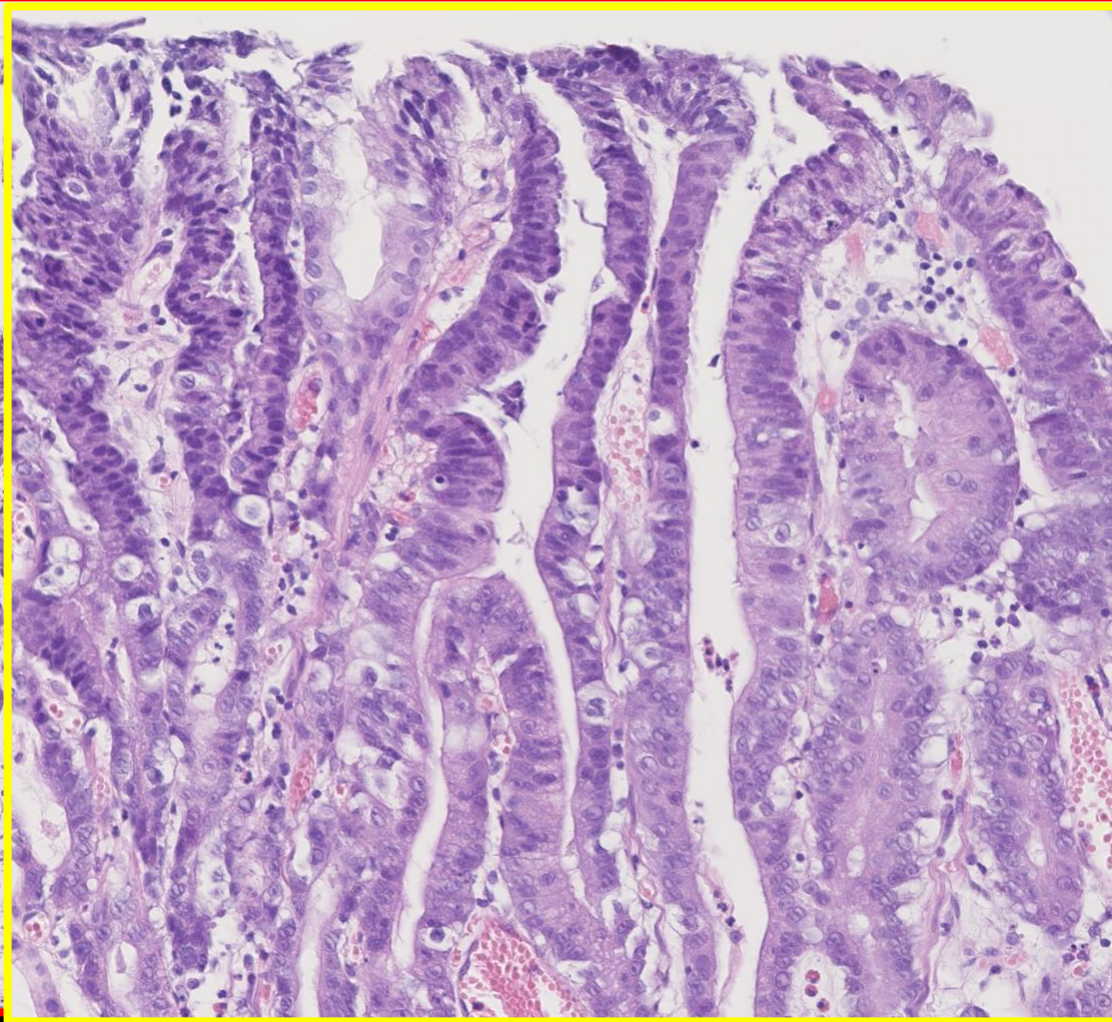

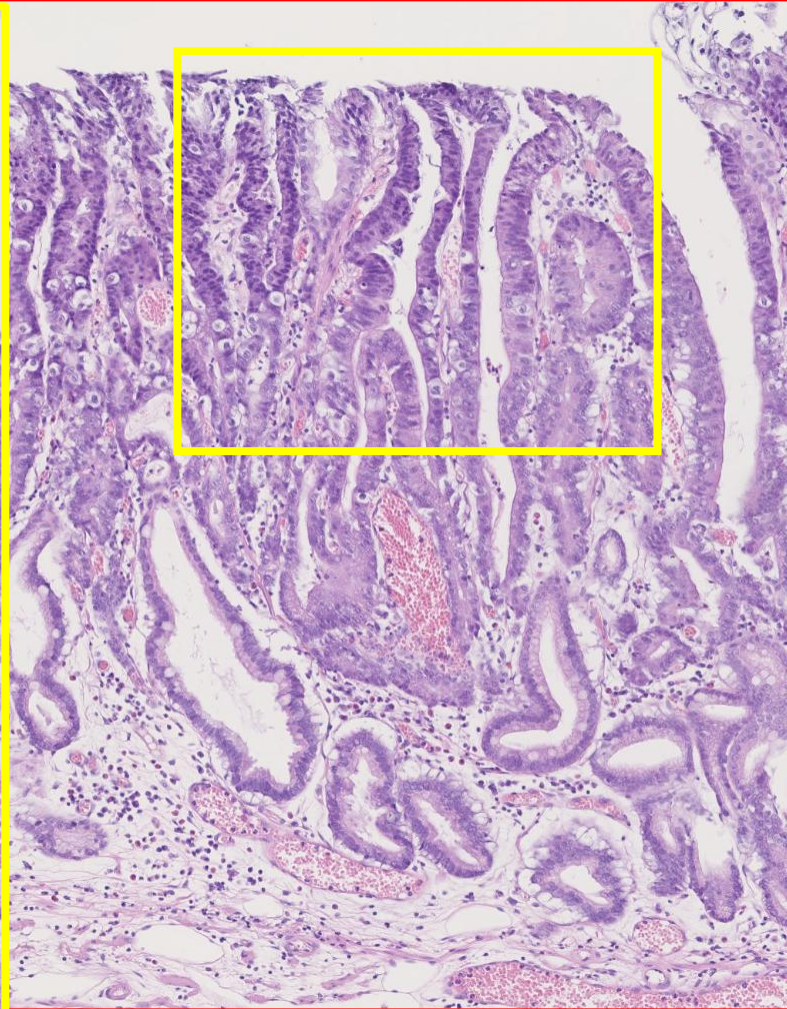

tub1

肛門側

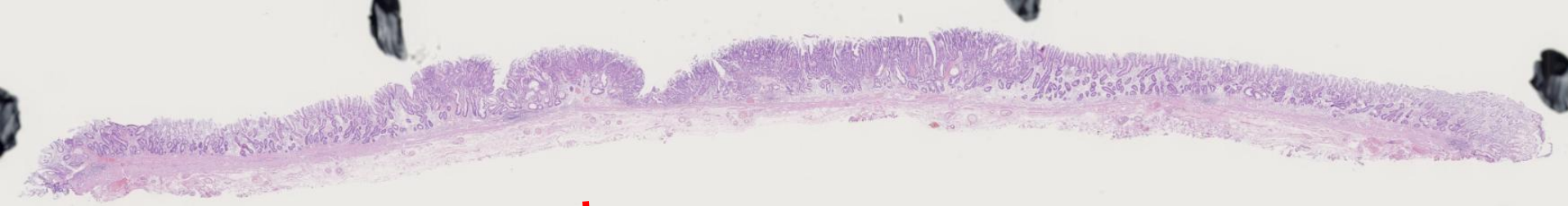

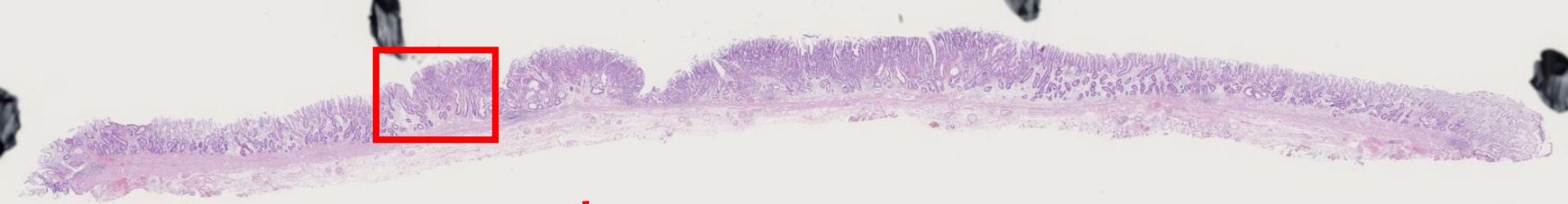

↓  
肛門側



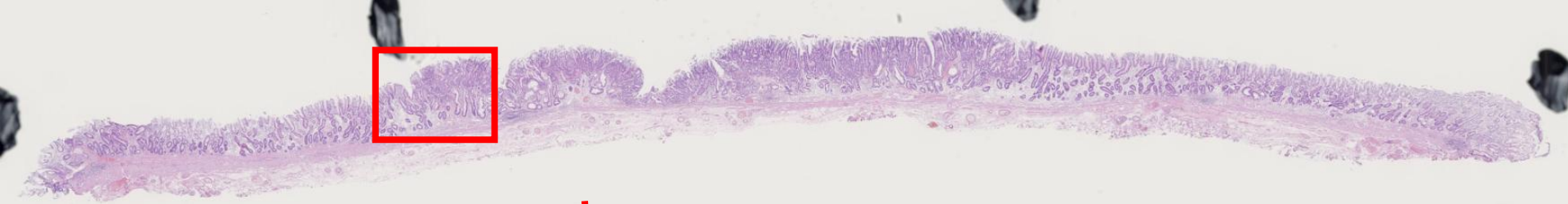

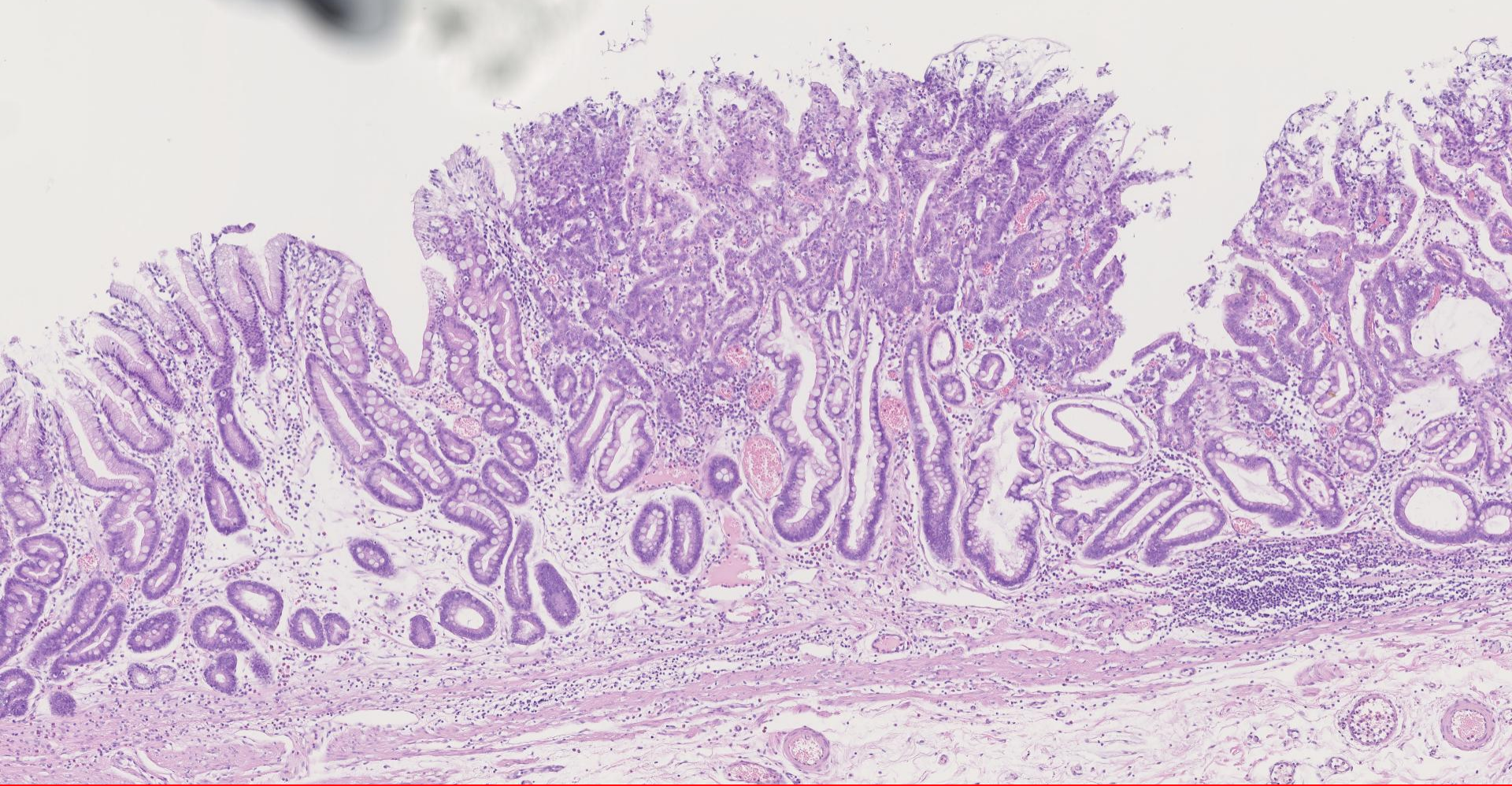

肛門側



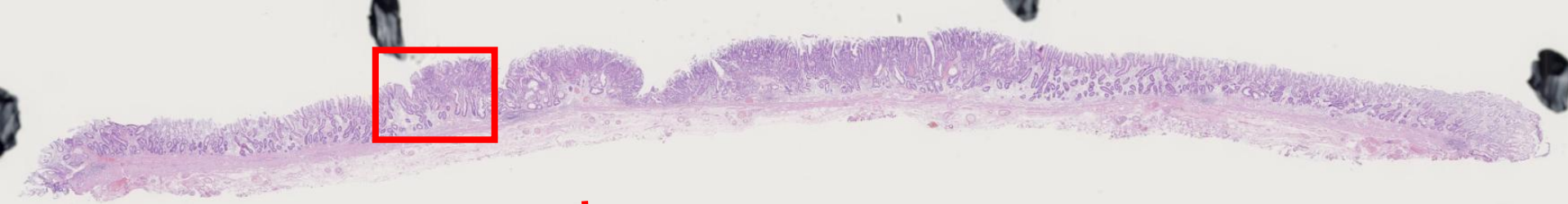

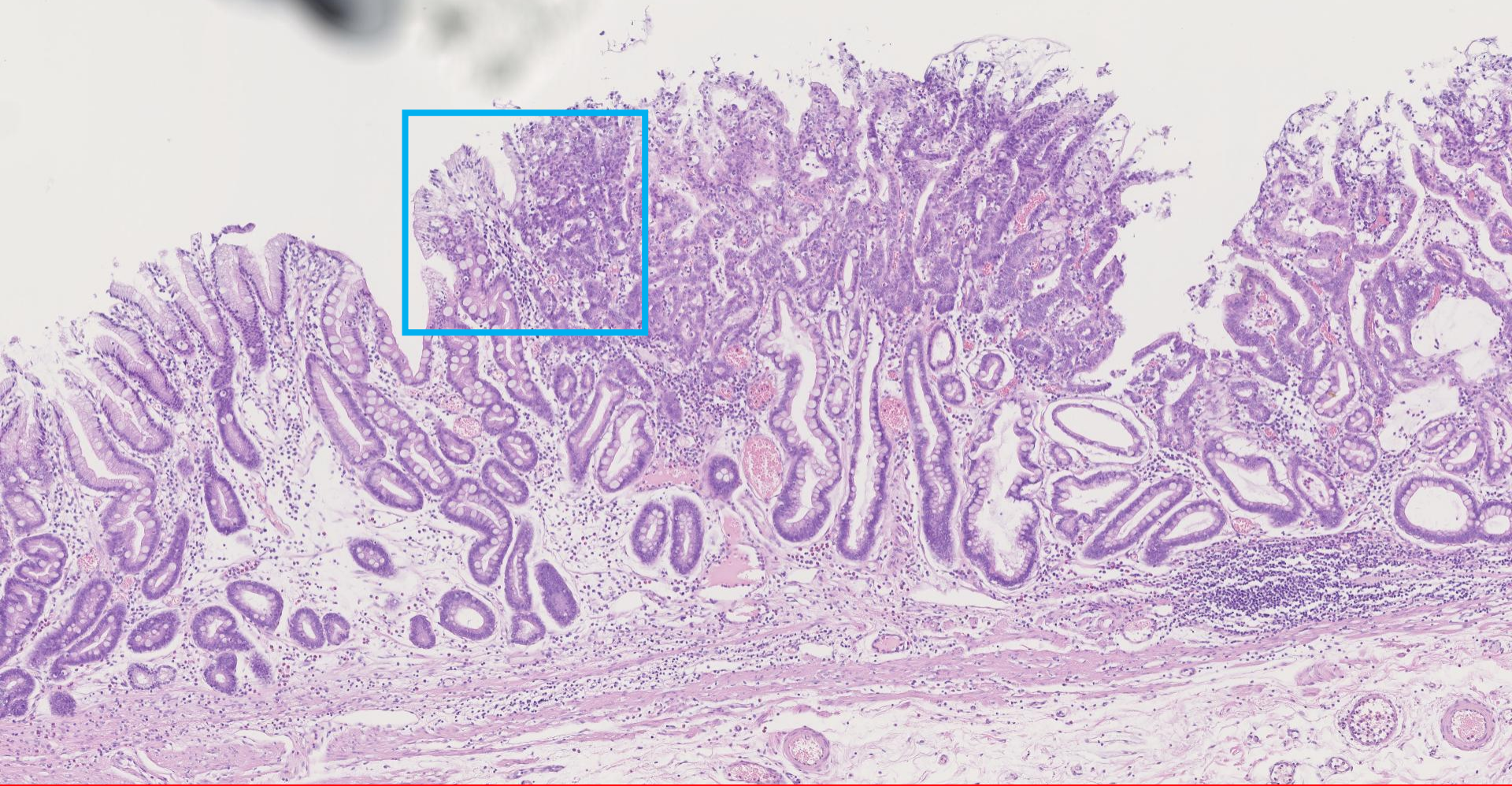

肛門側



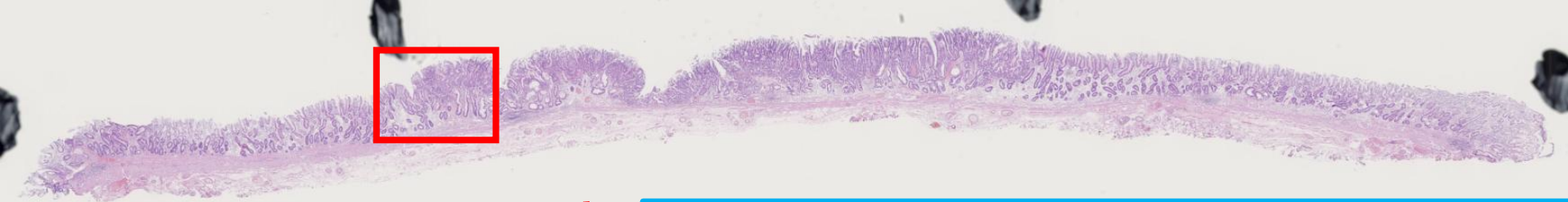

tub2



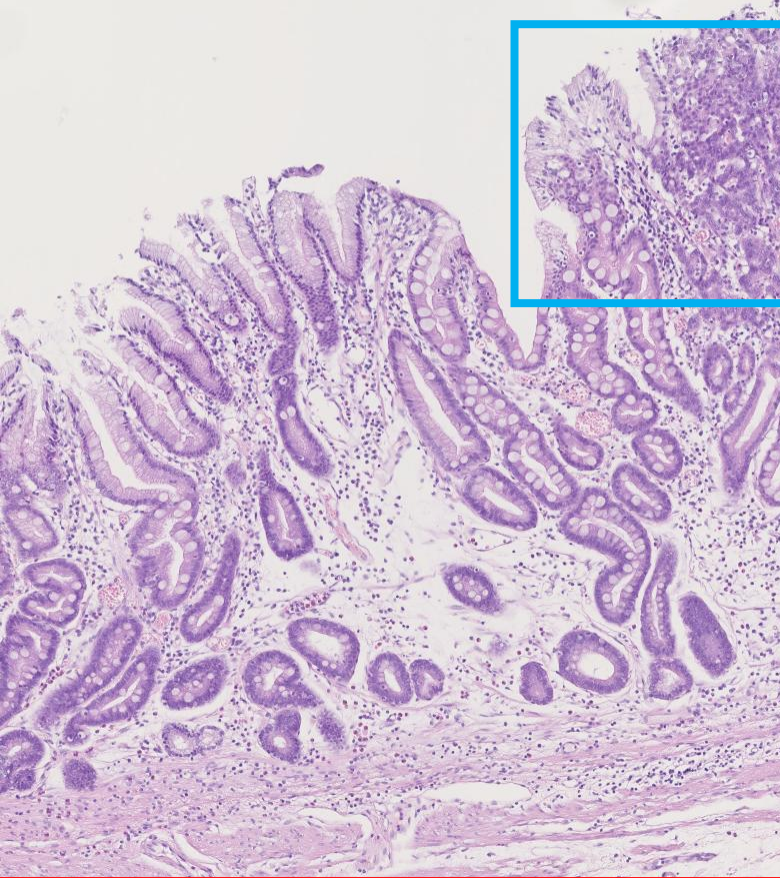

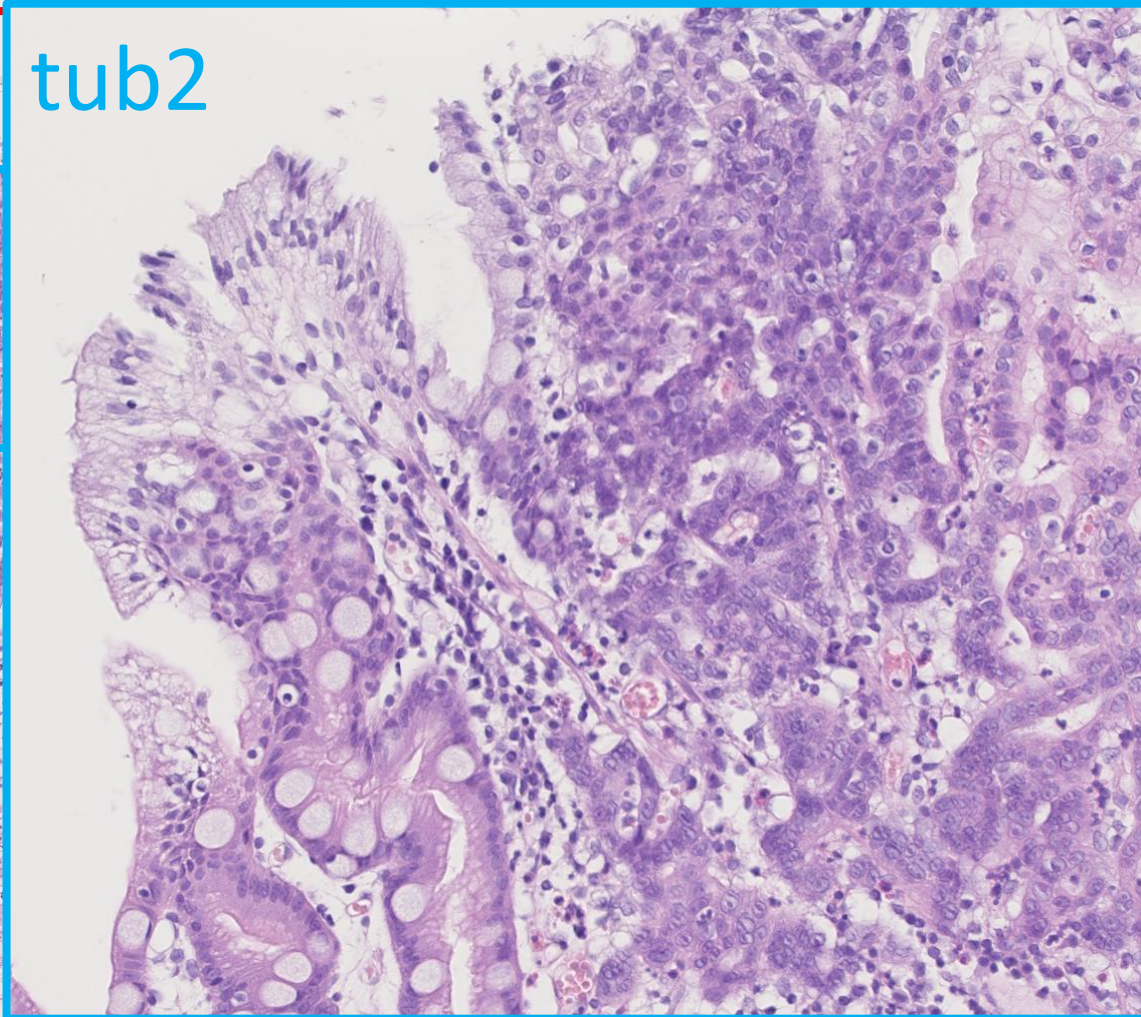

肛門側

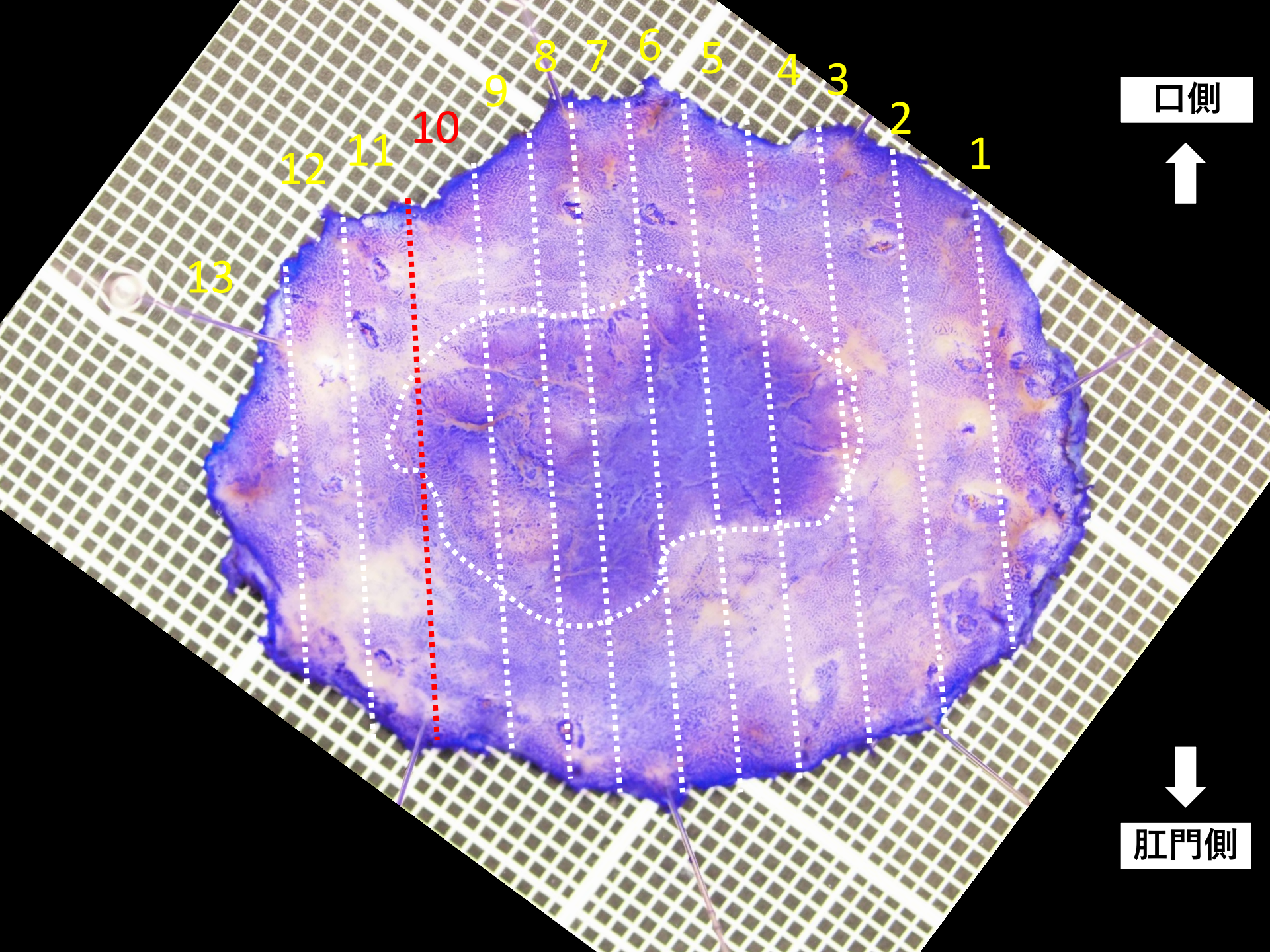

口側



肛門側

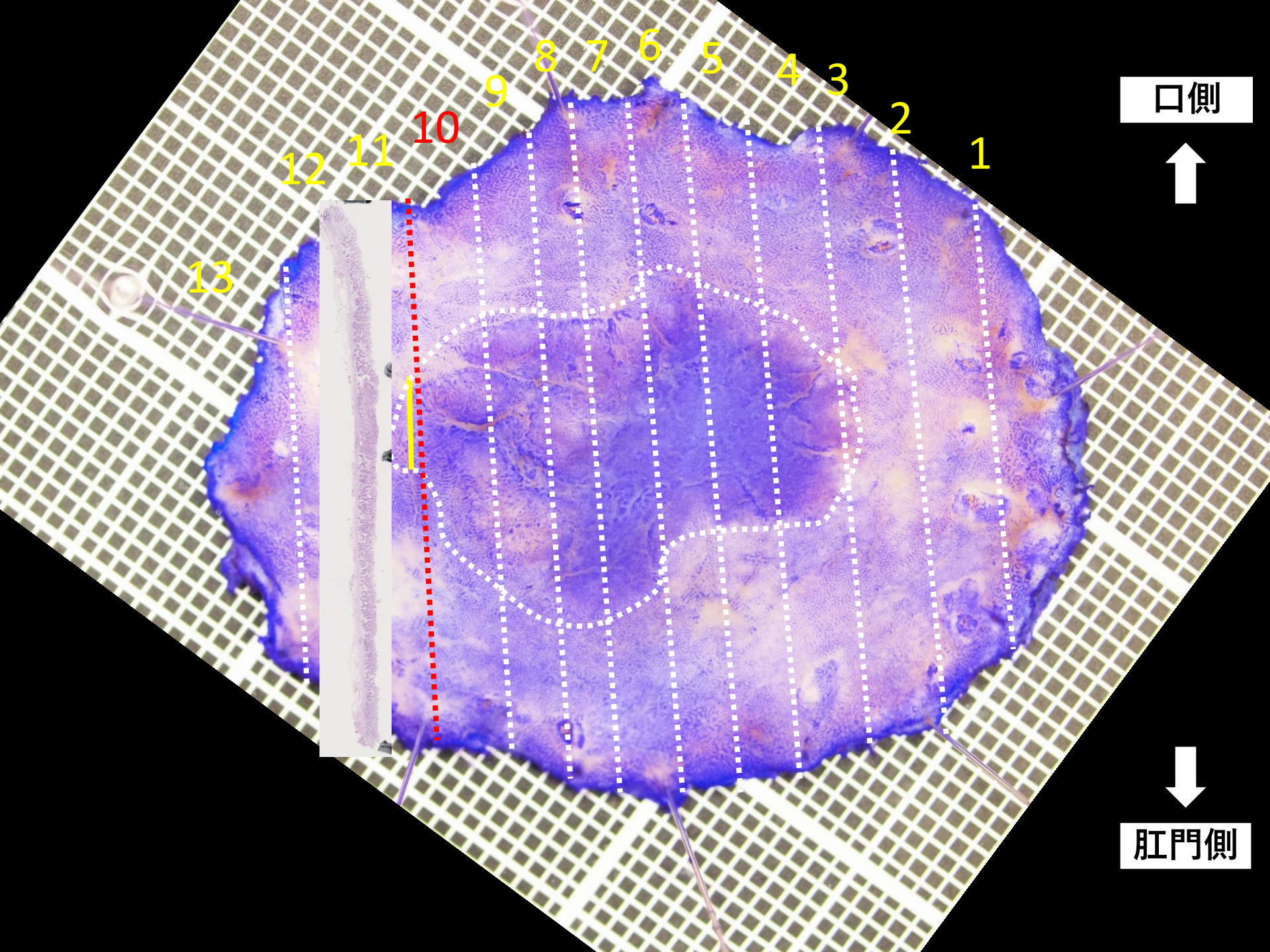

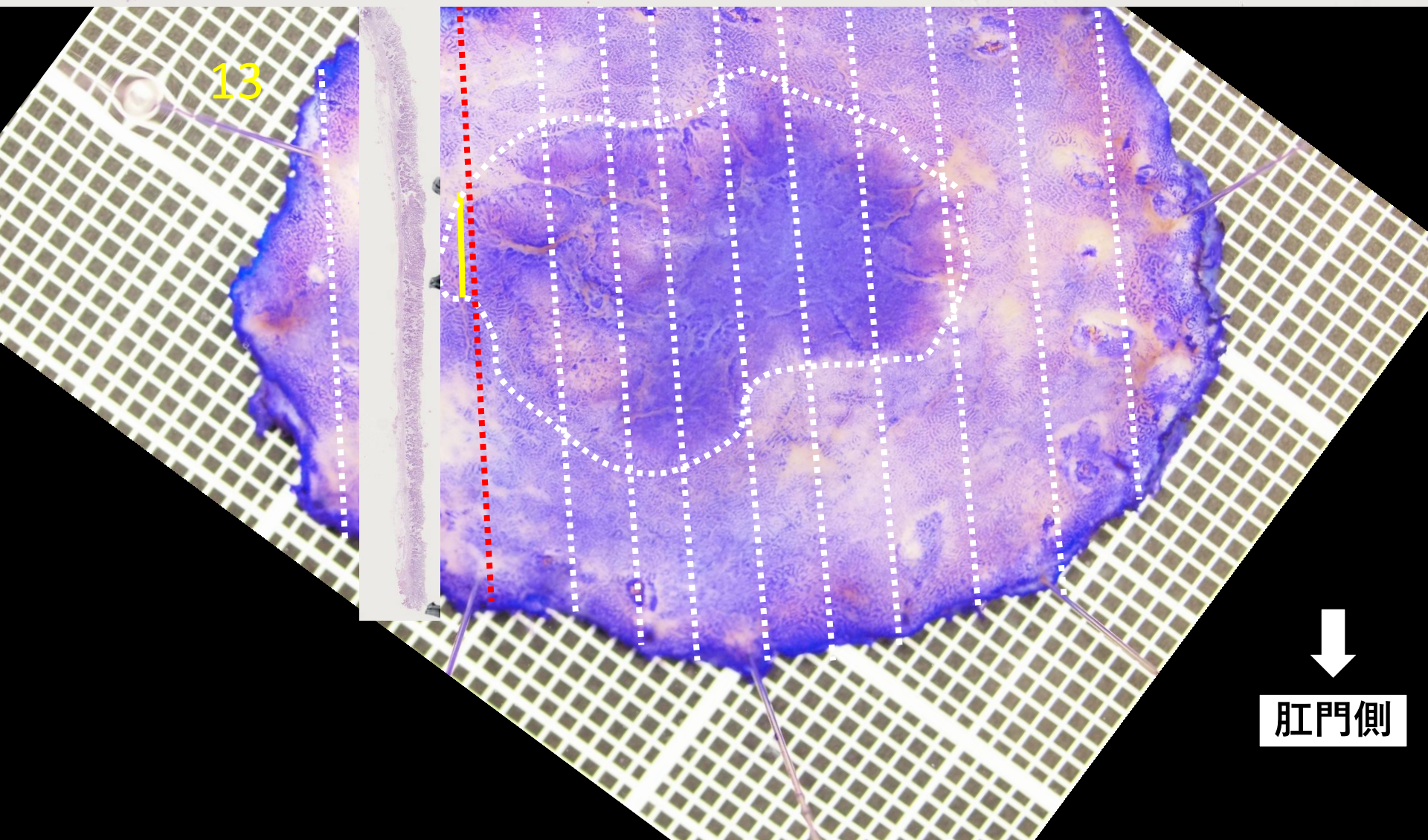

肛門側









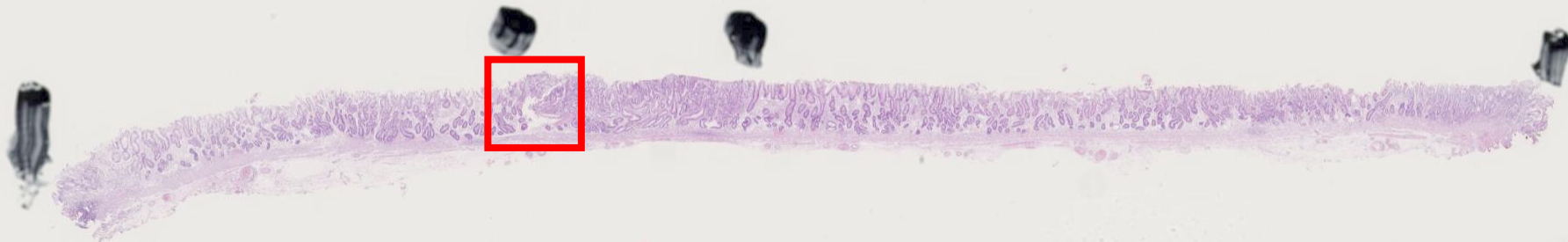

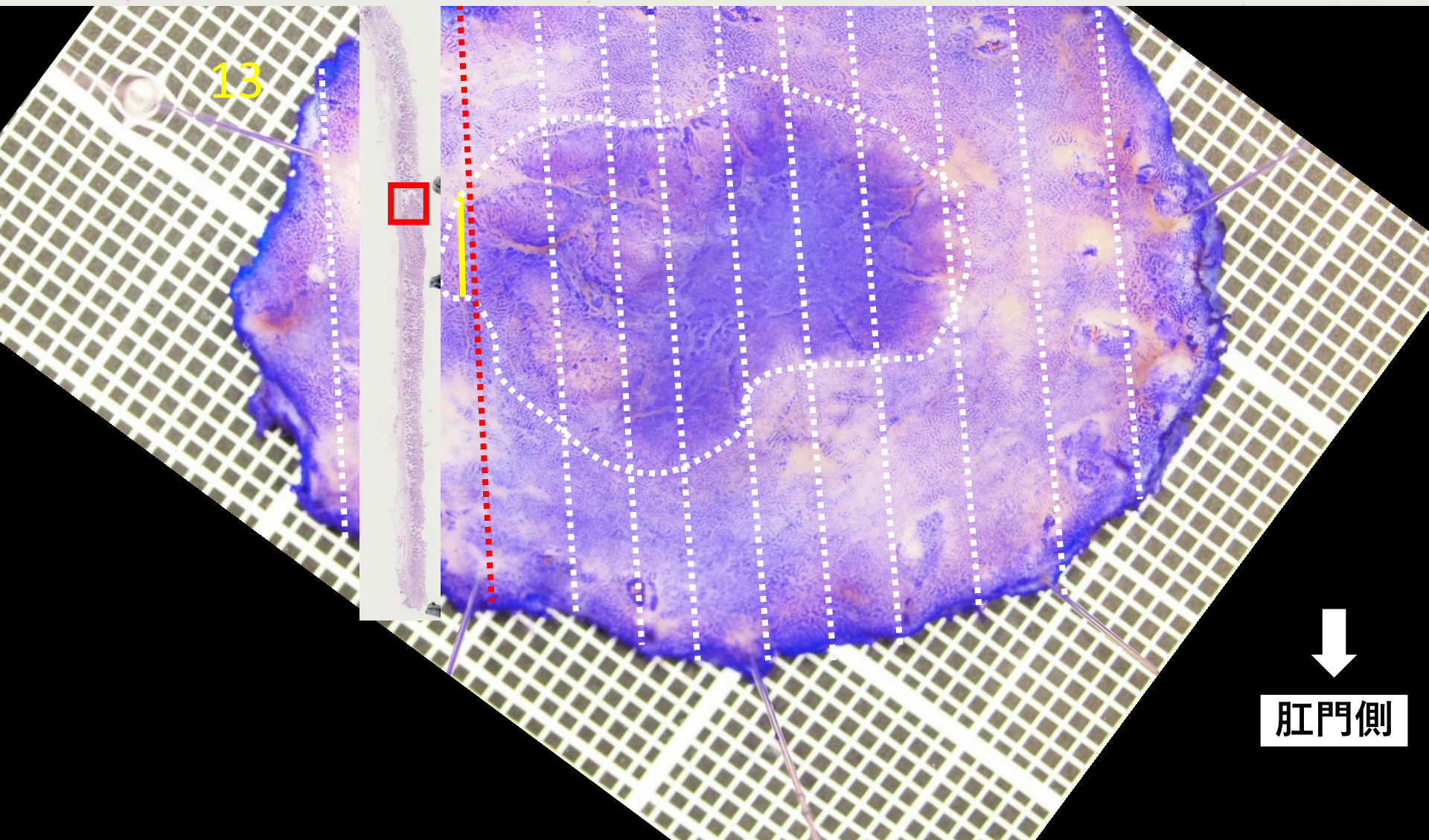

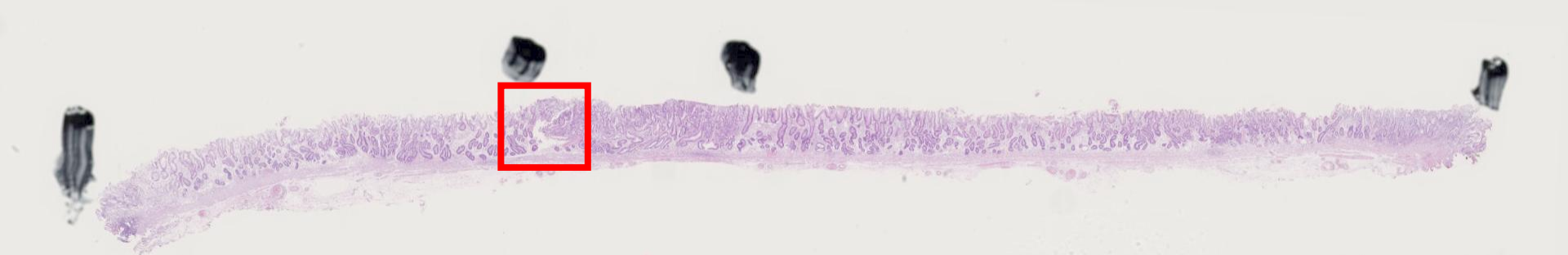

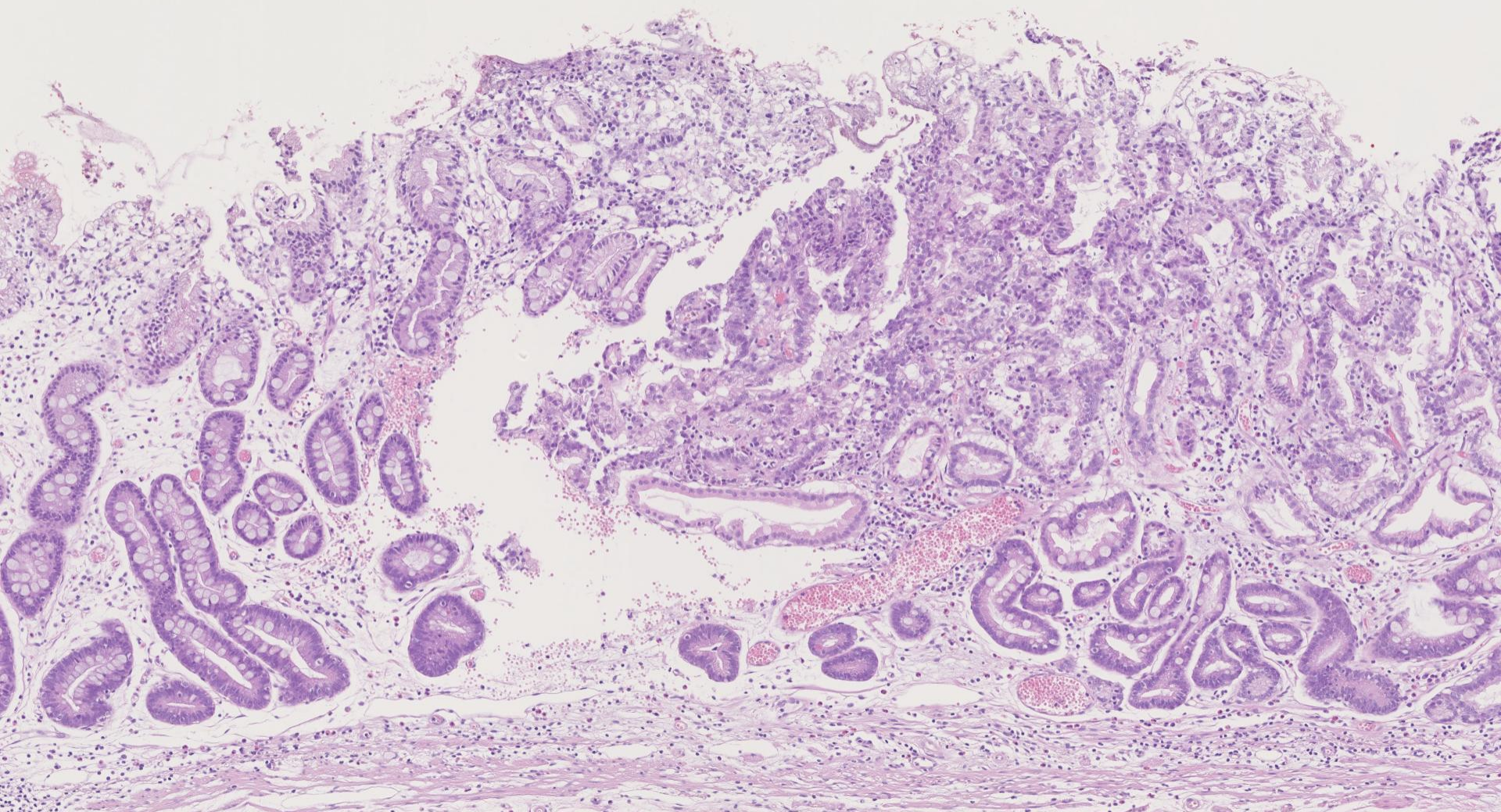

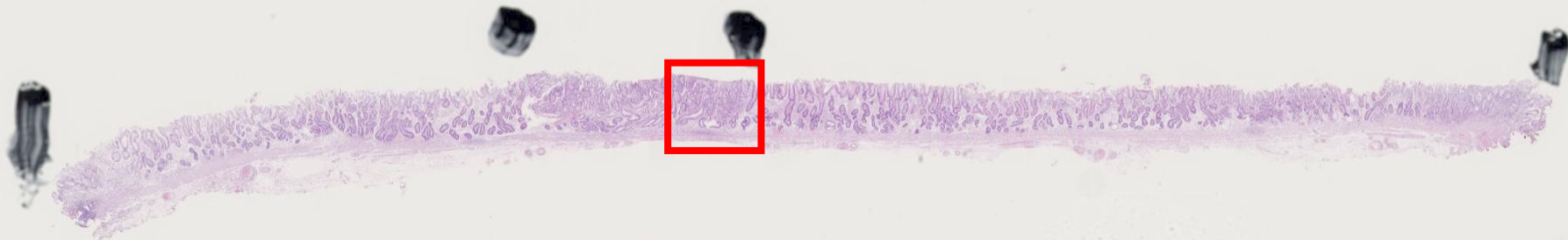

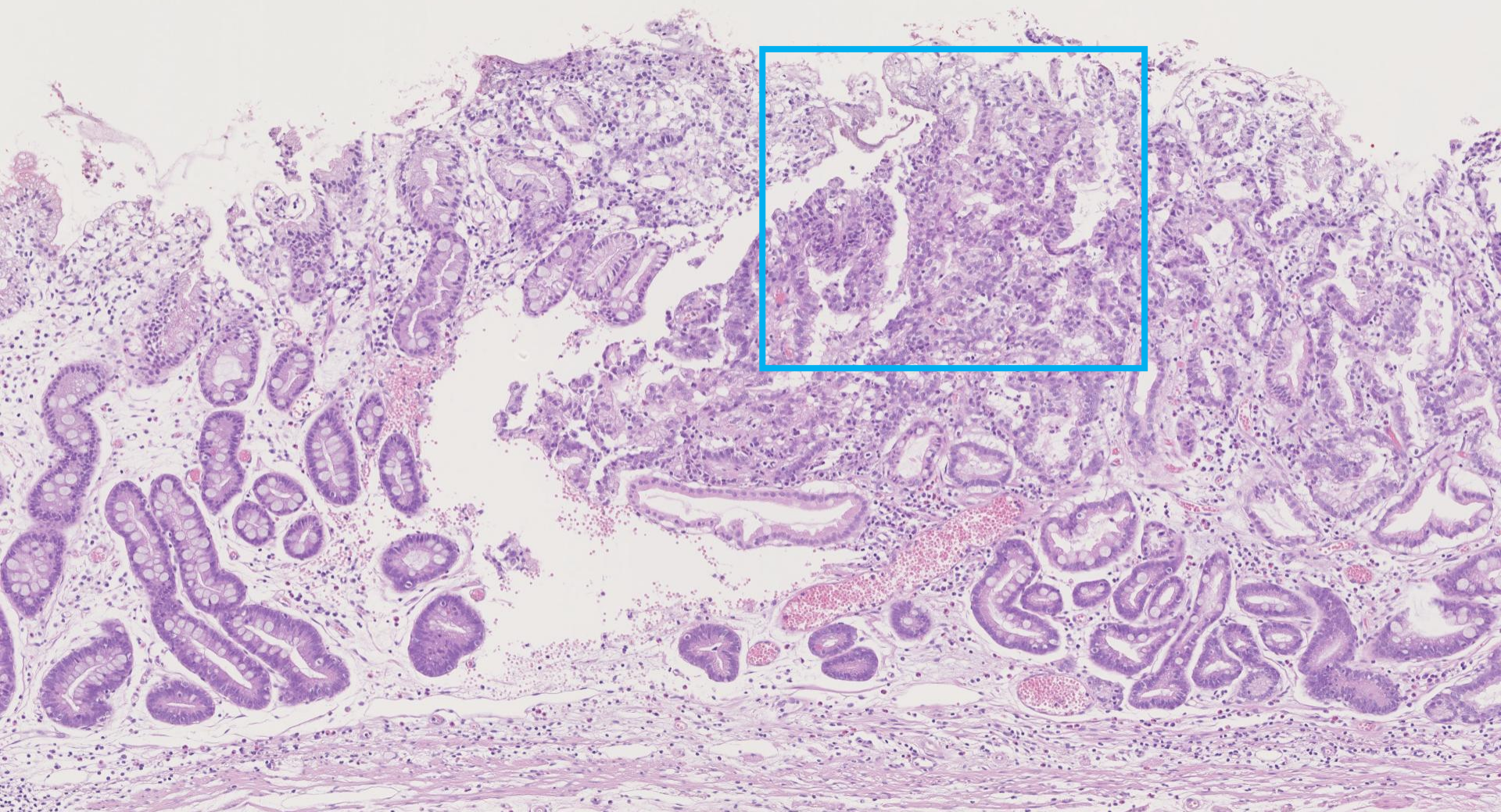

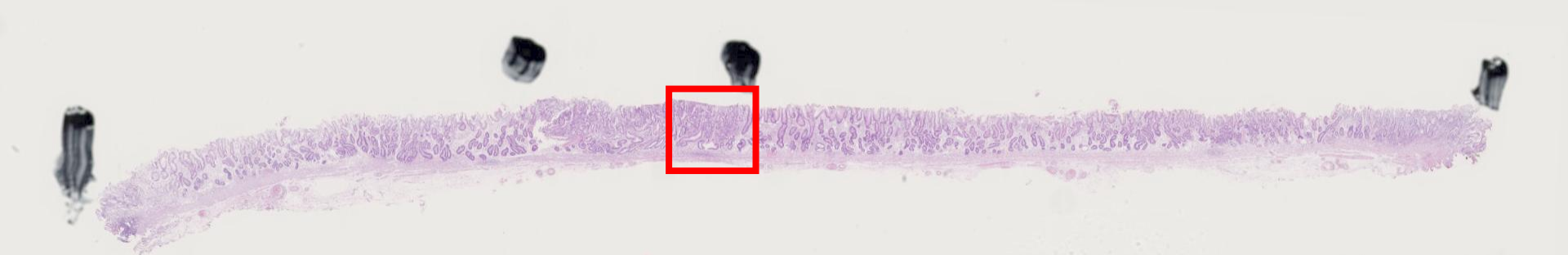

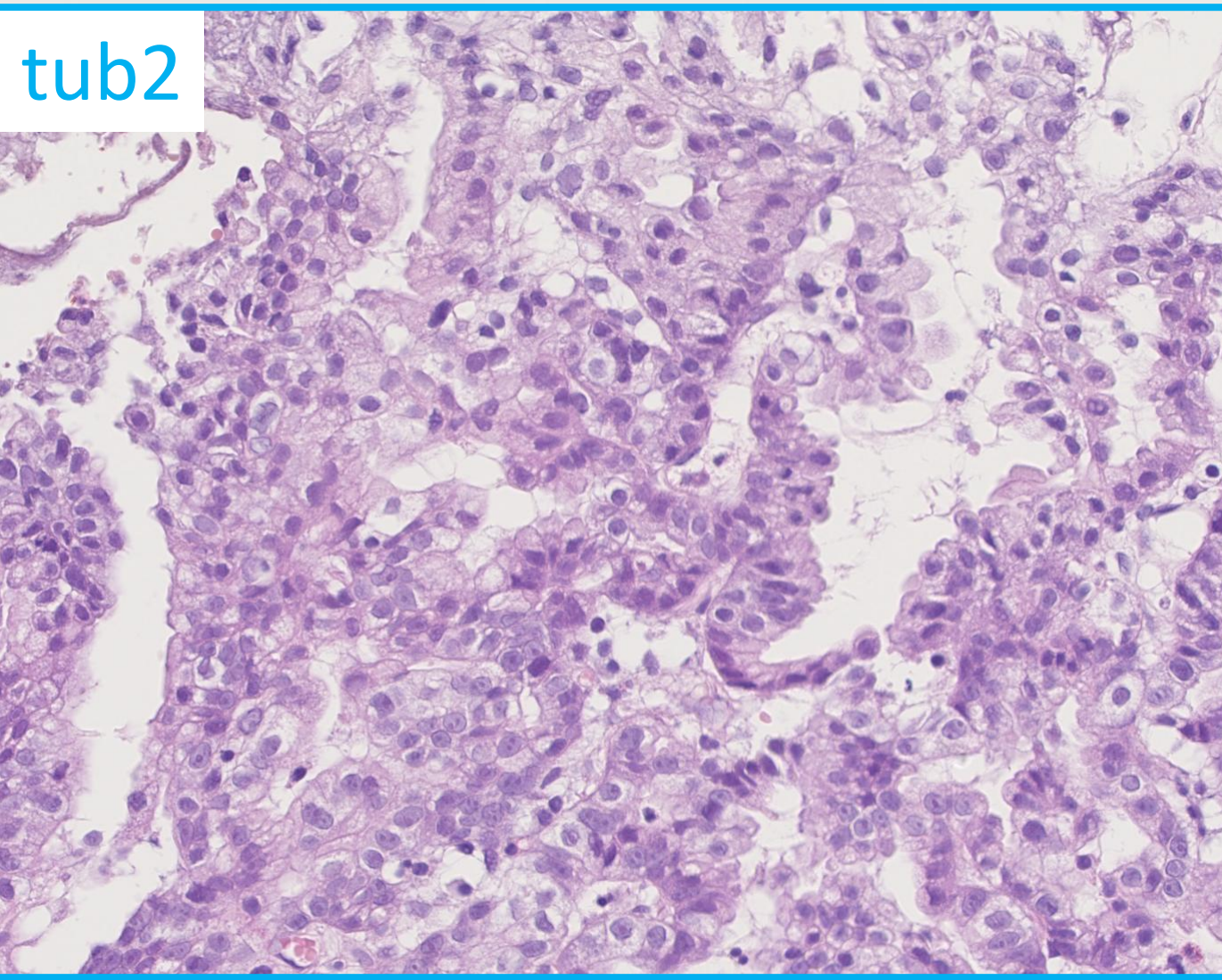

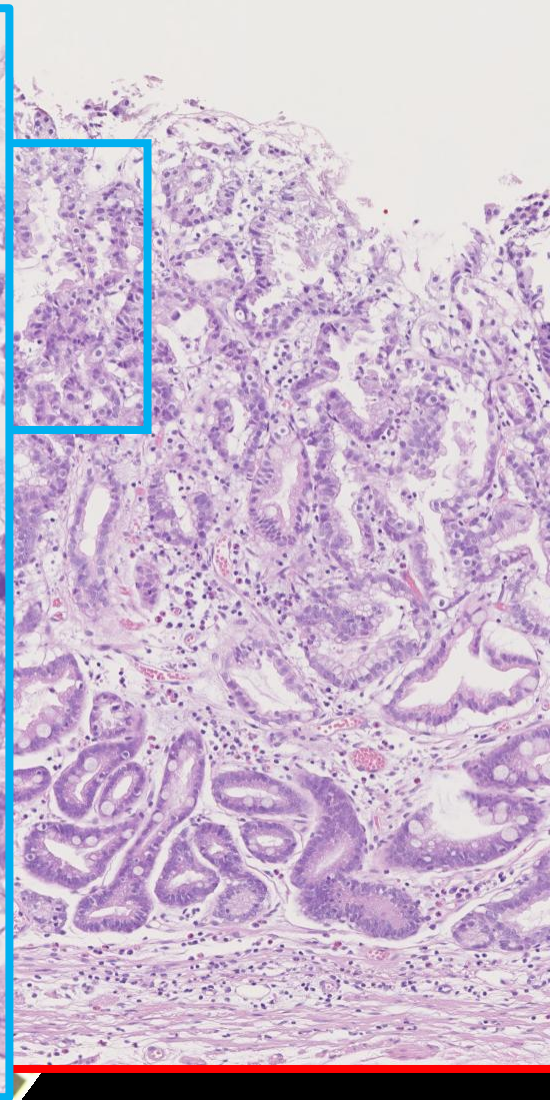

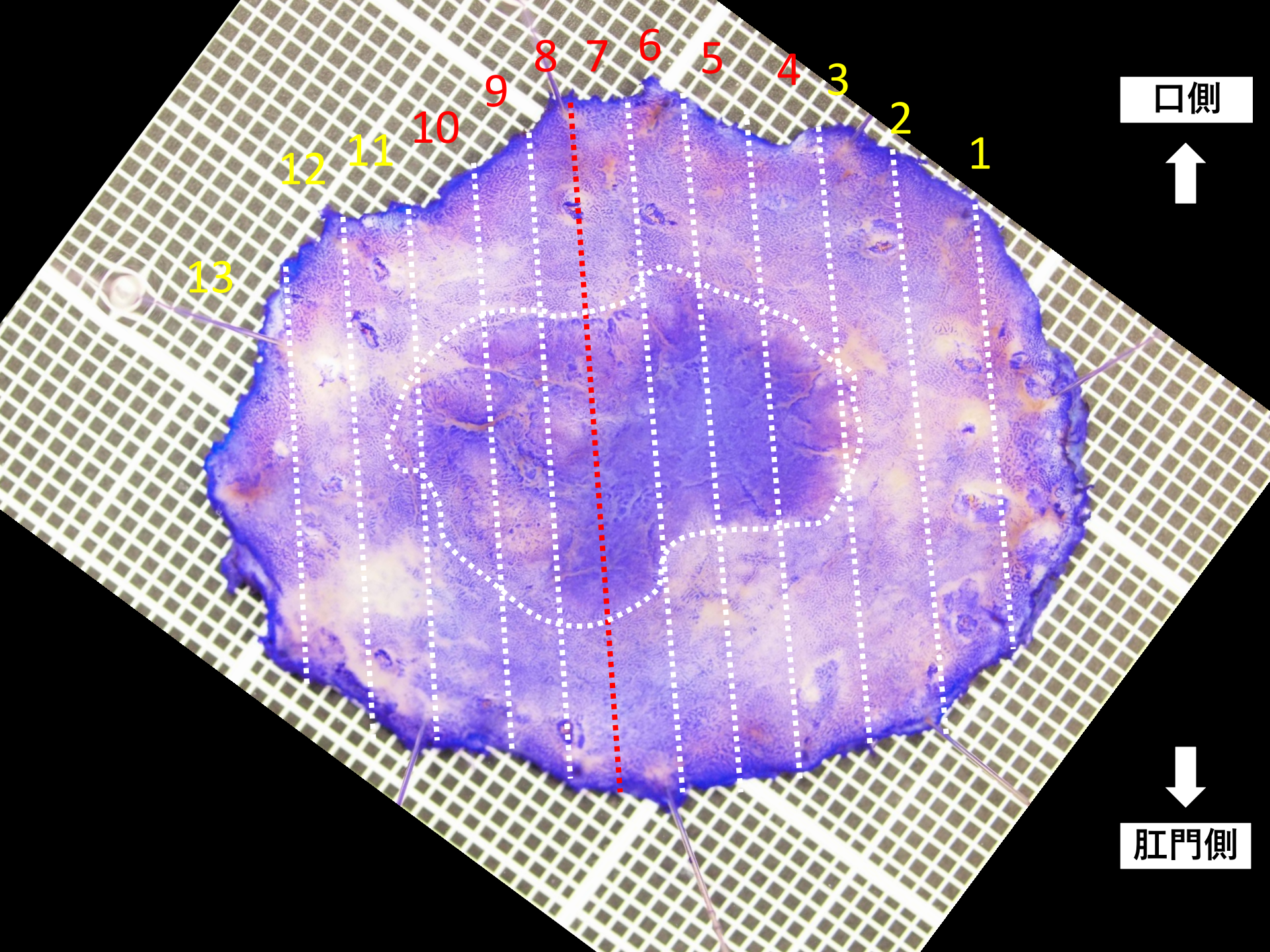

口側



肛門側



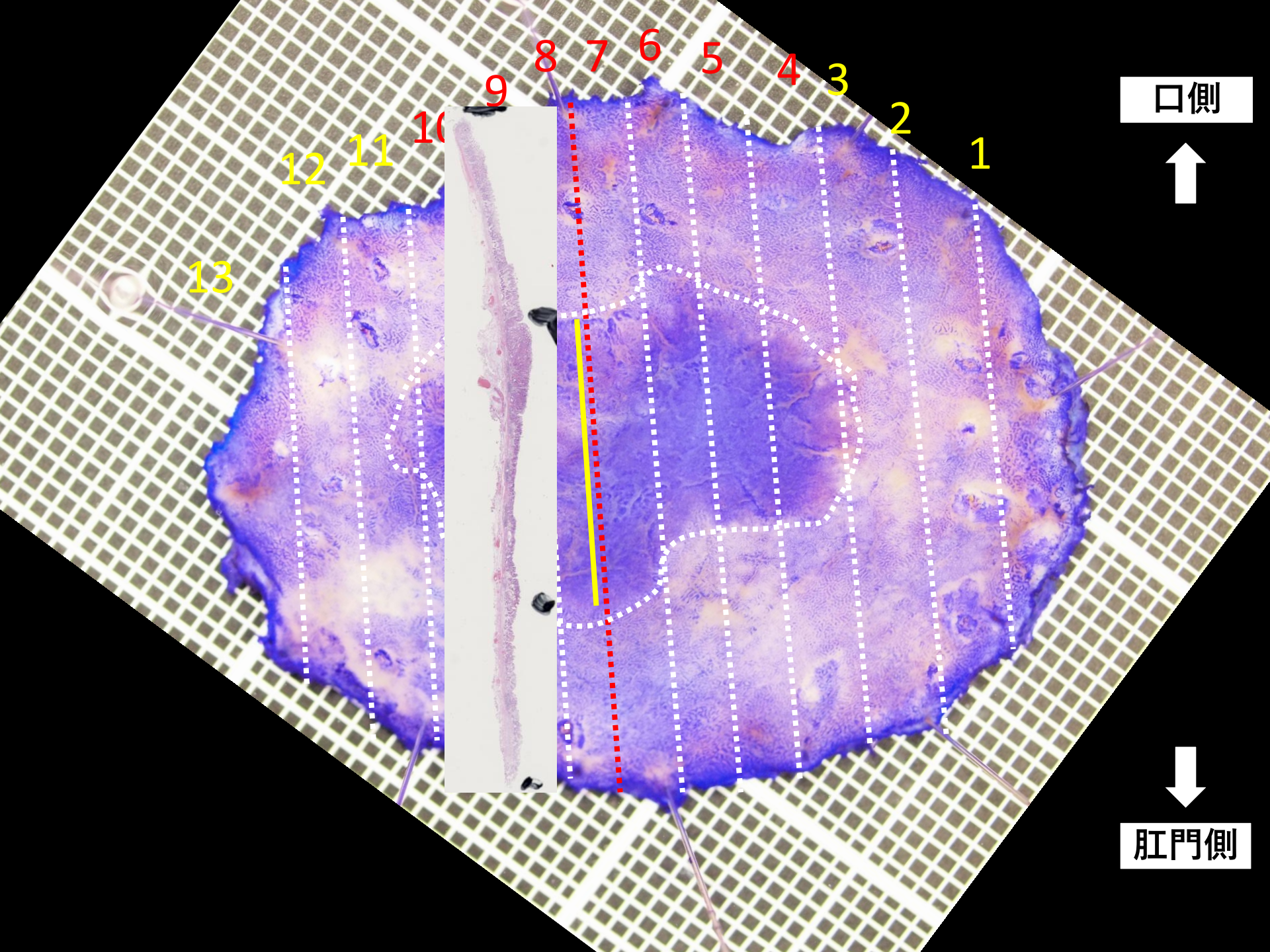

口側

肛門側

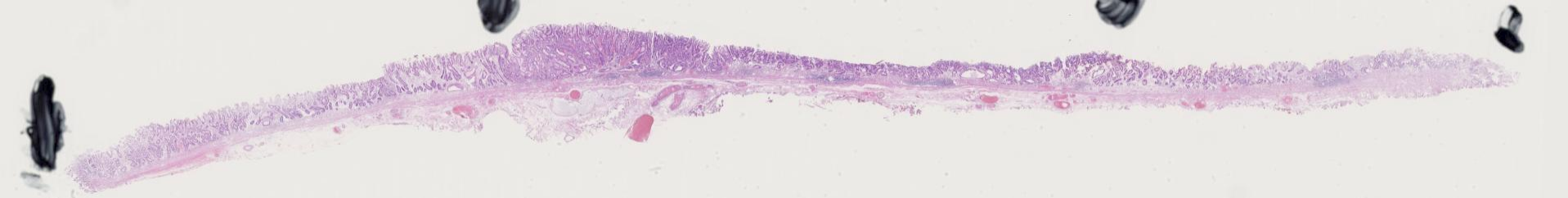

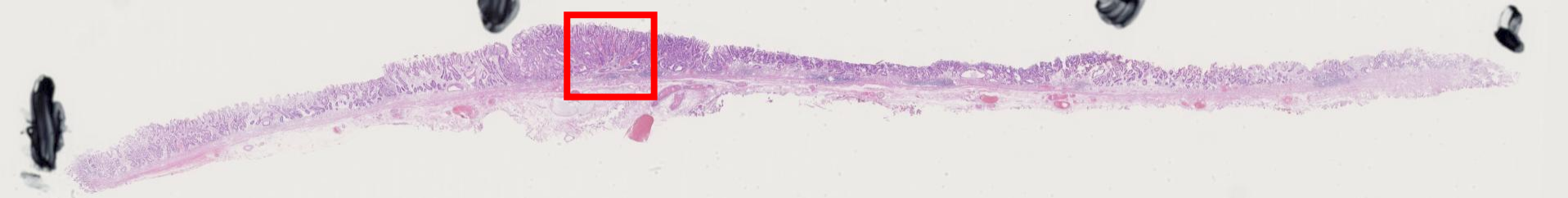

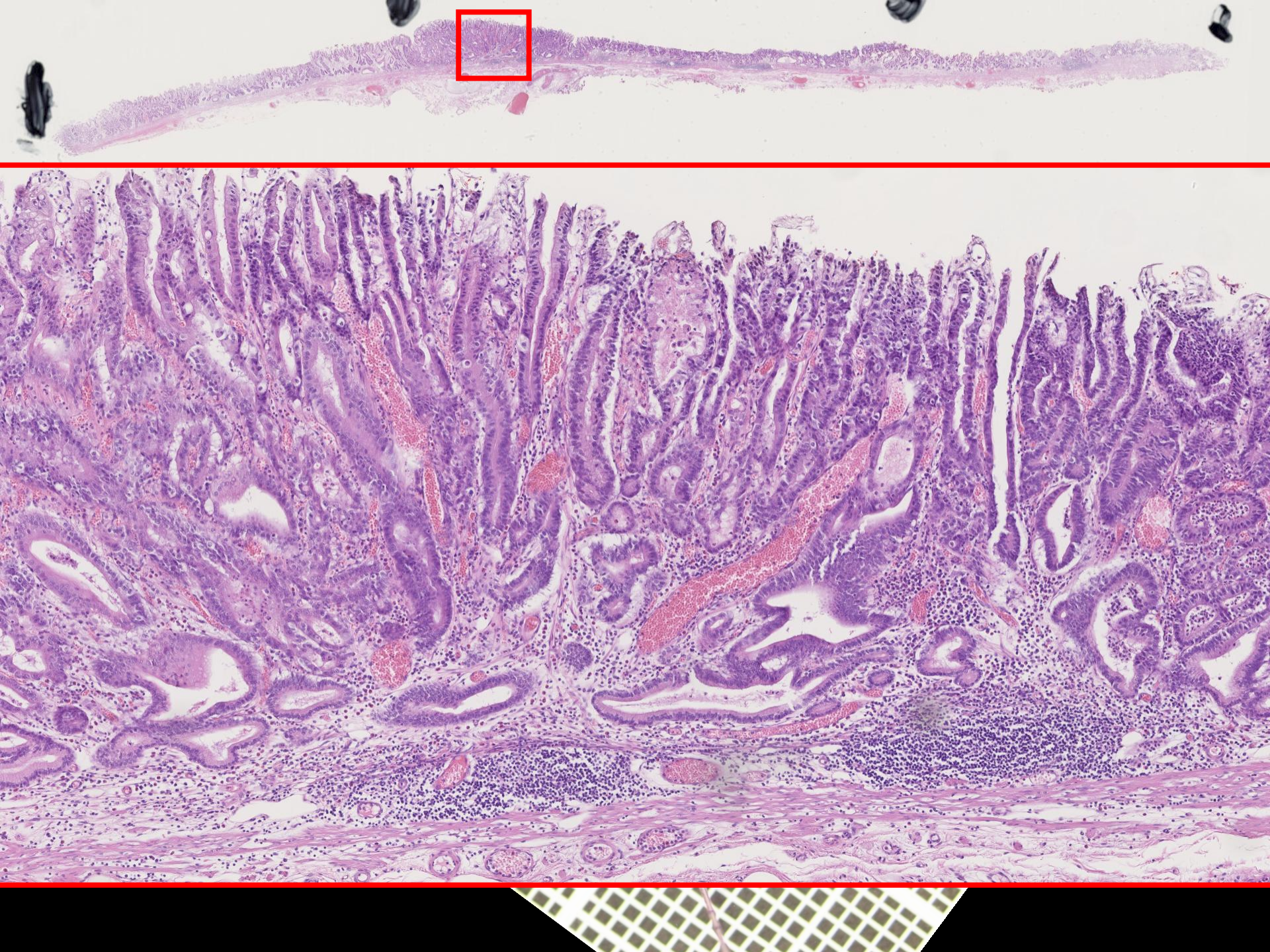

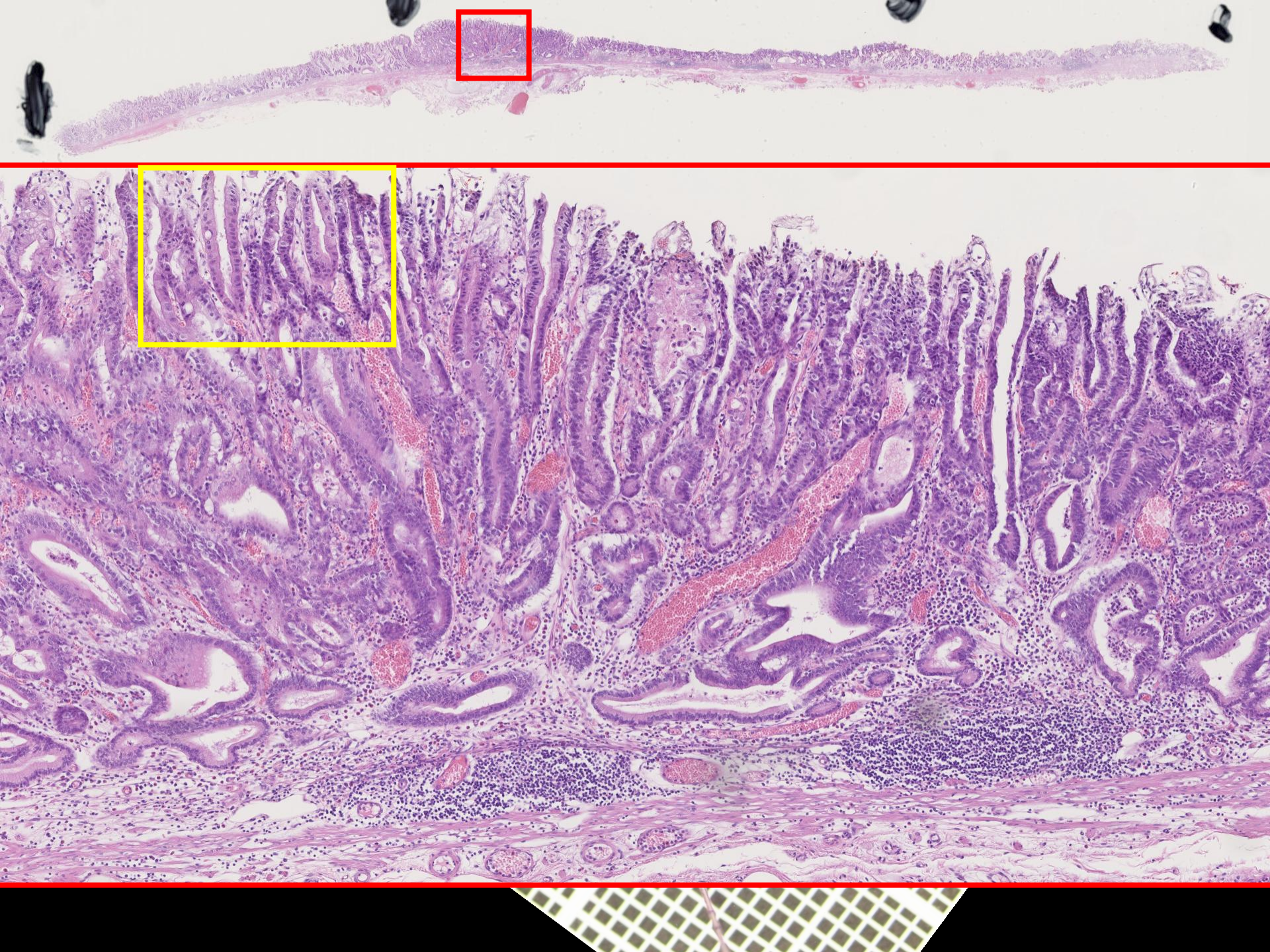

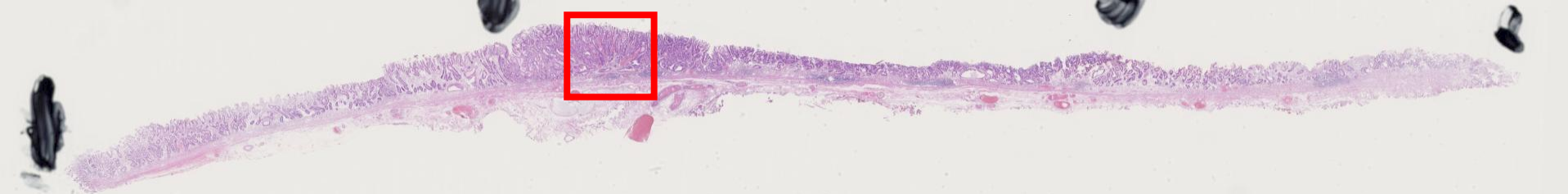

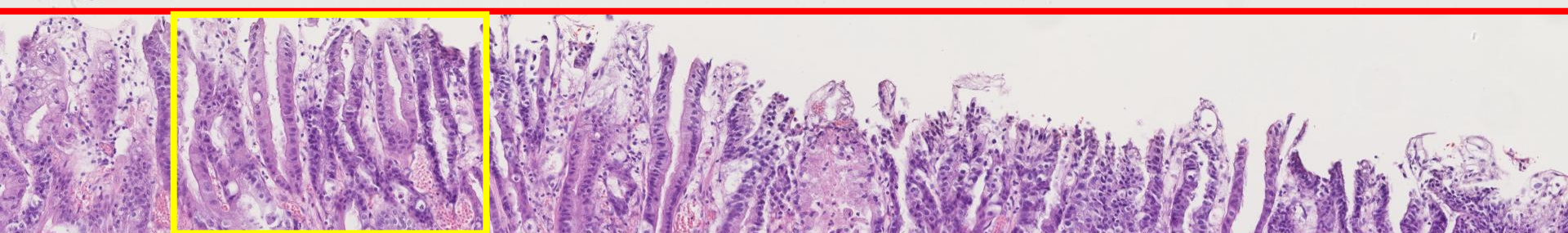

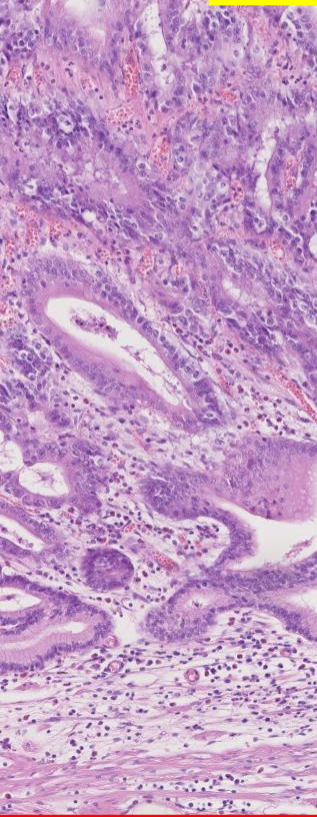

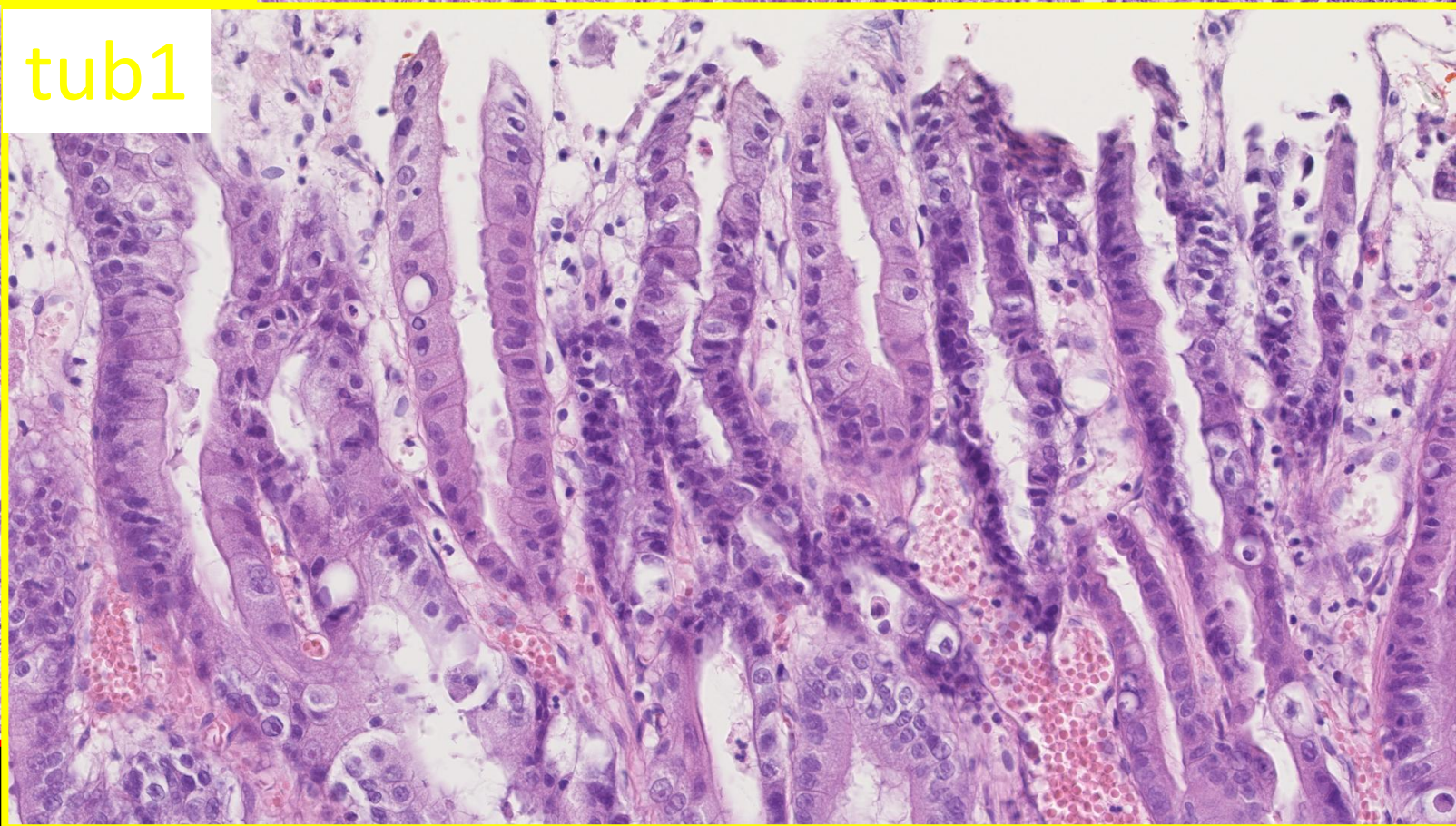

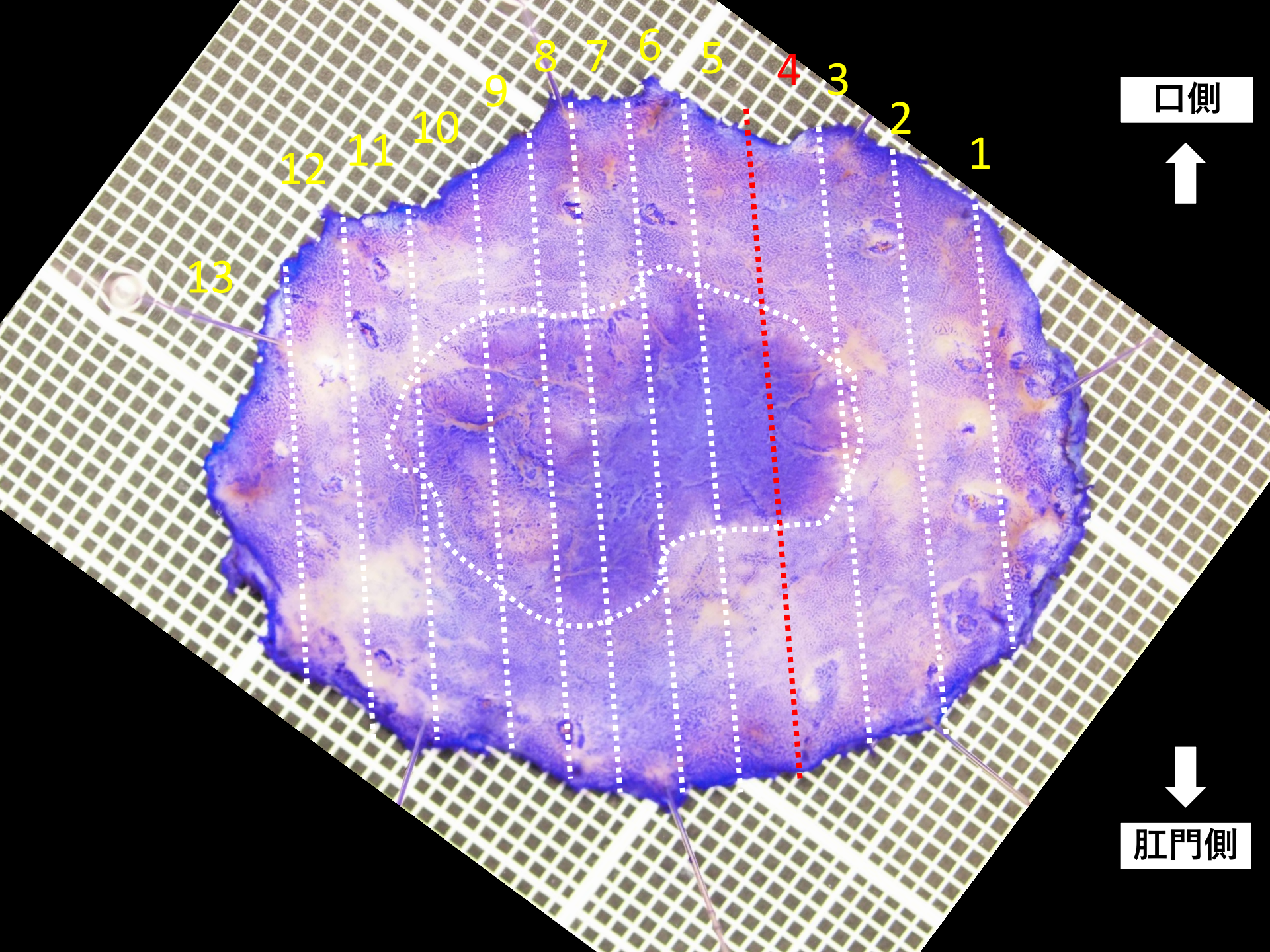

口側



肛門側



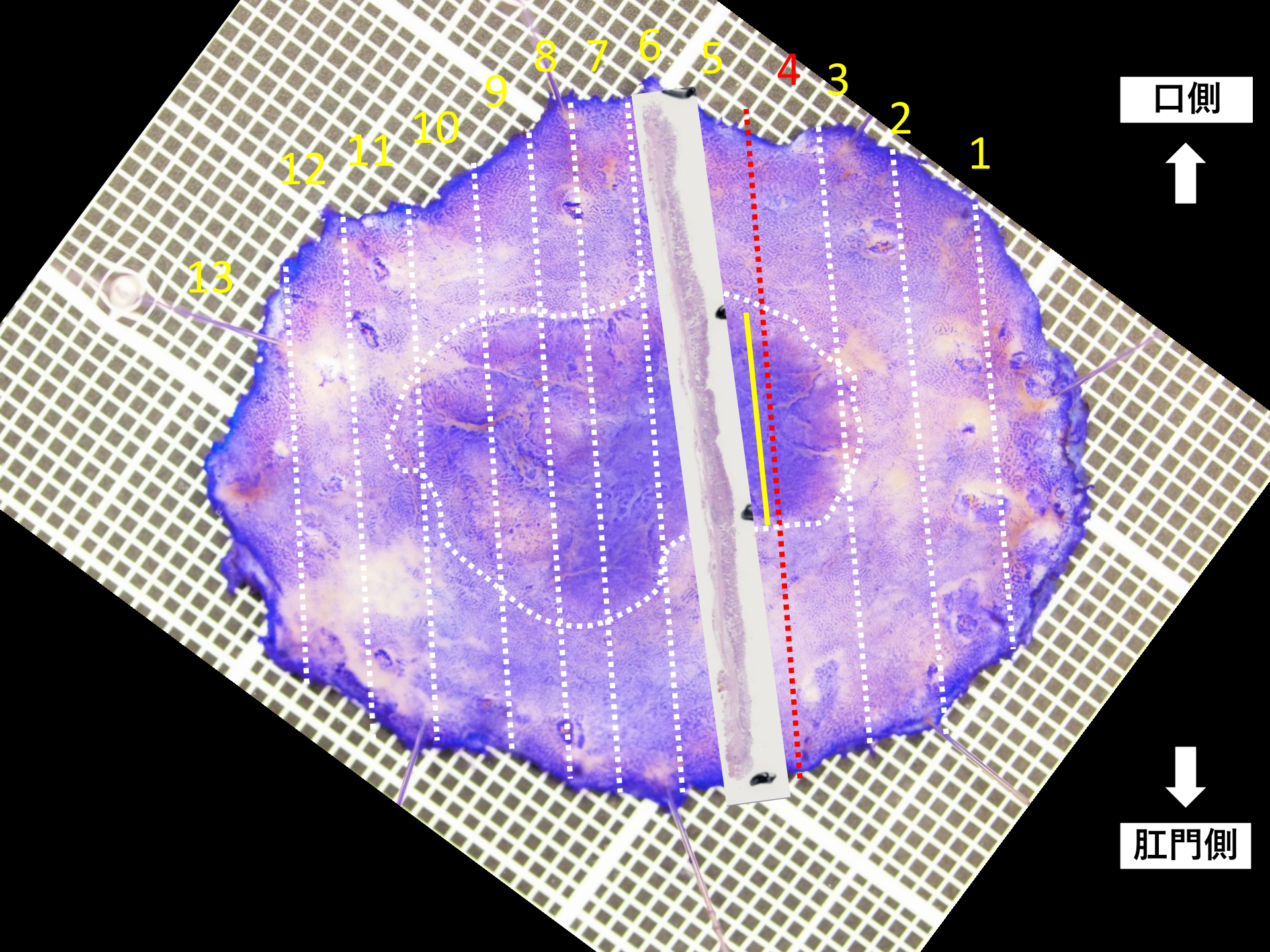

口側

肛門側

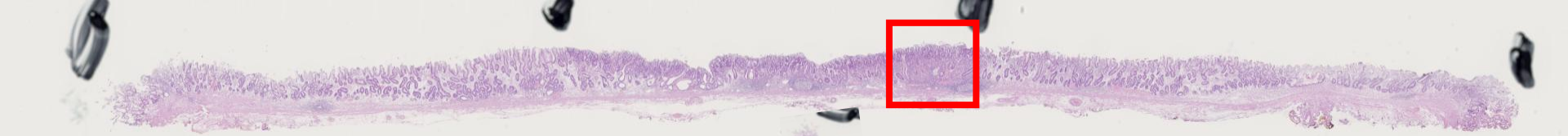

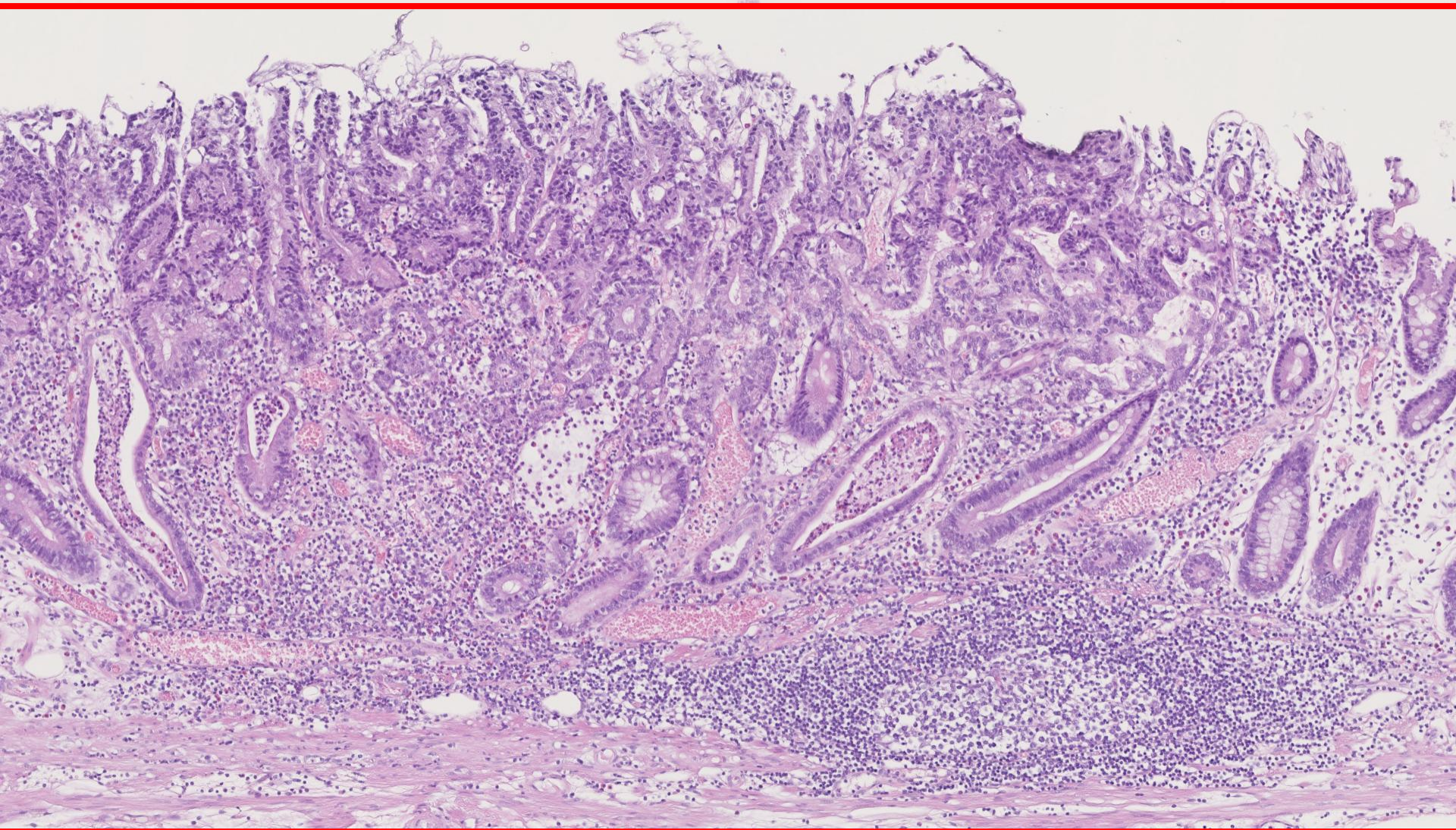

肛門側



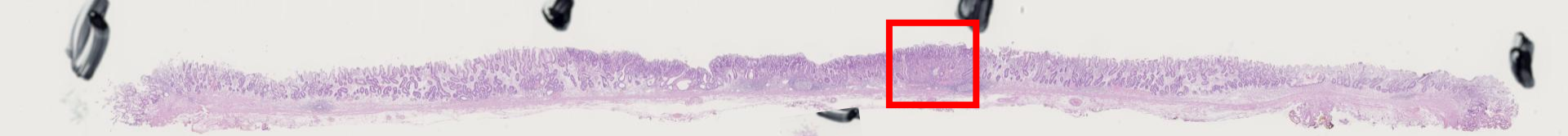

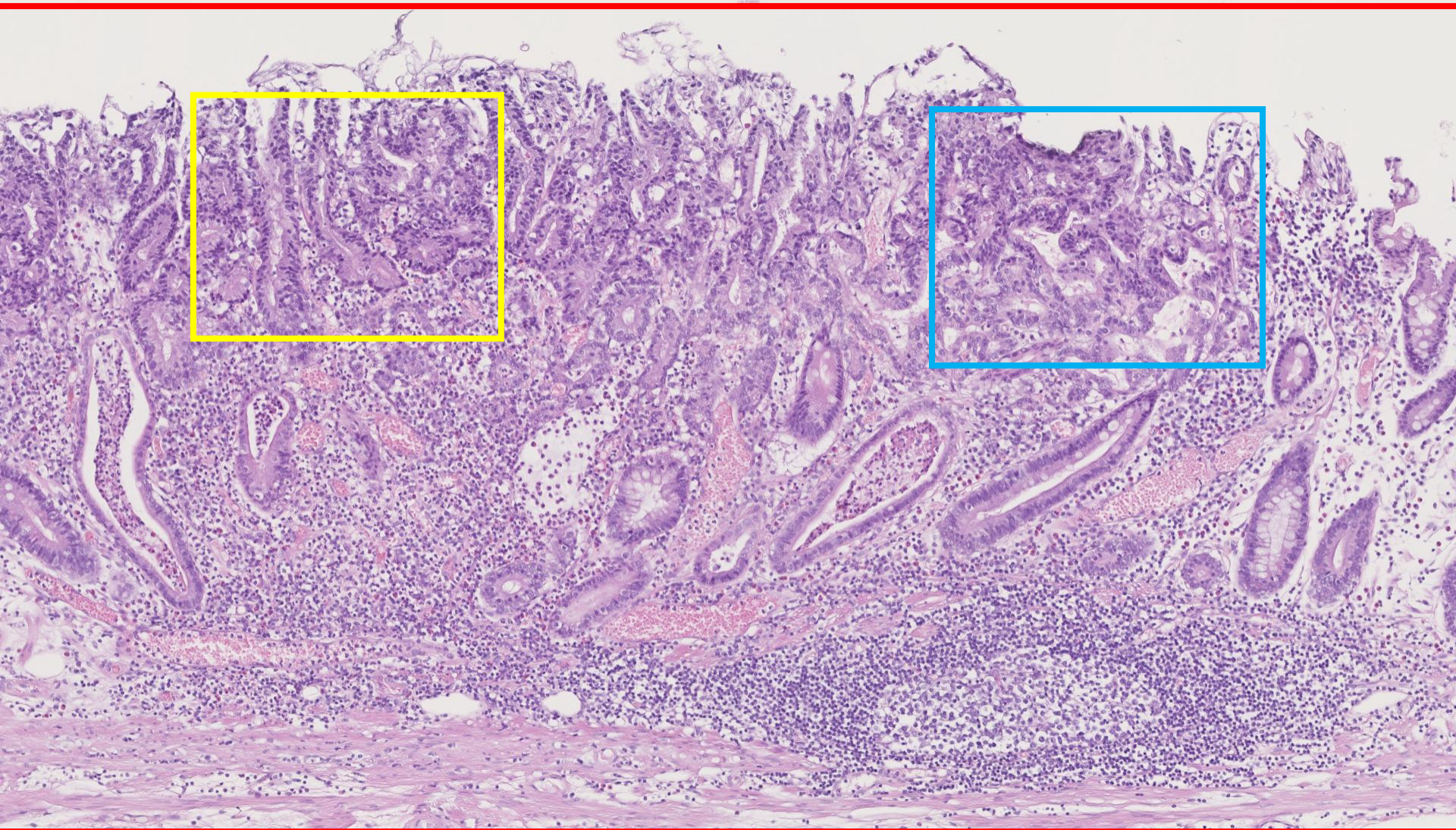

肛門側



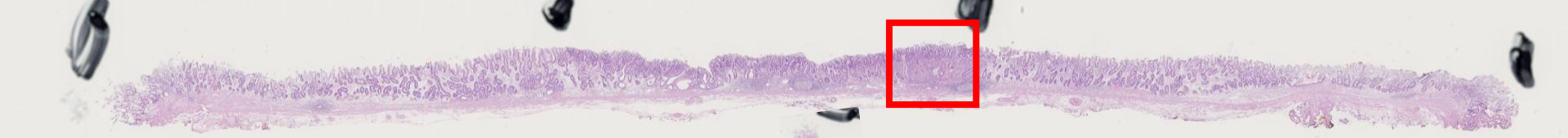

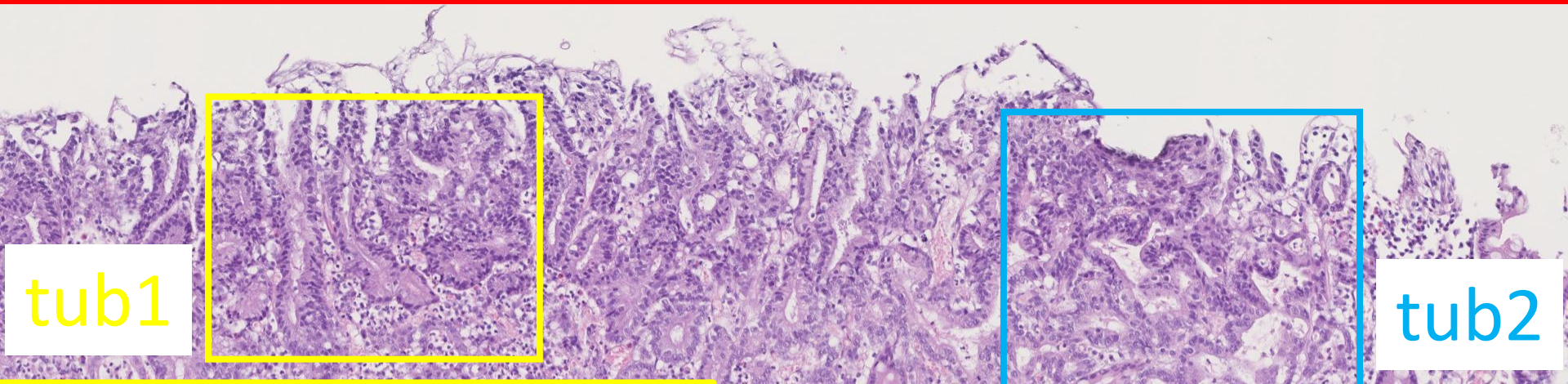

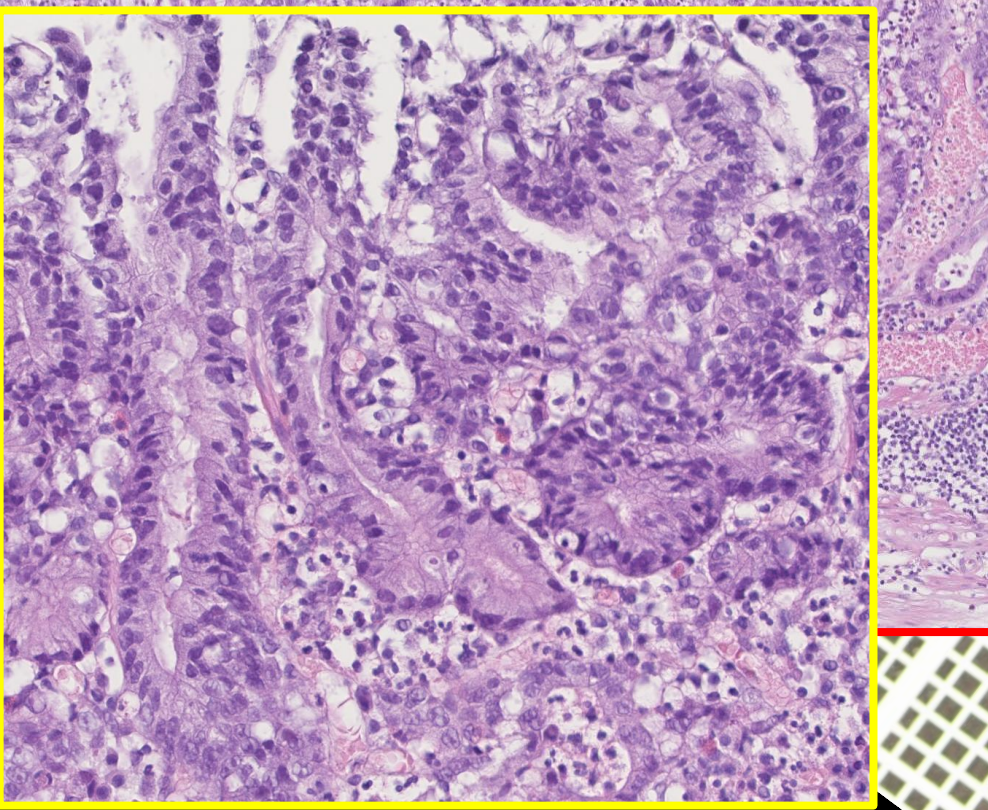

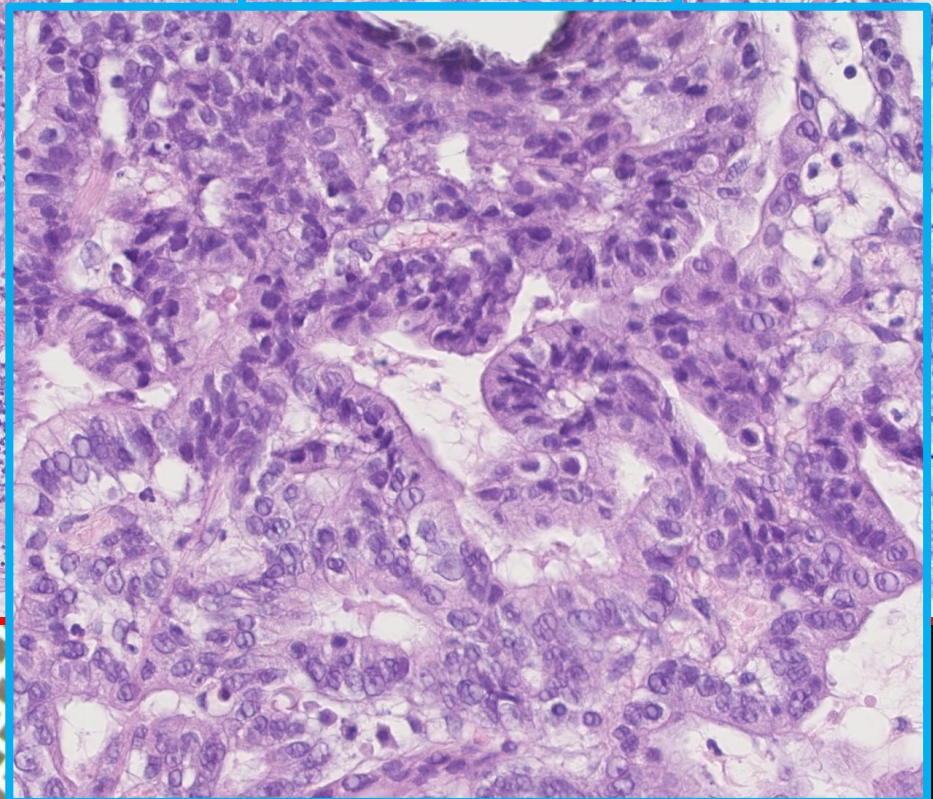

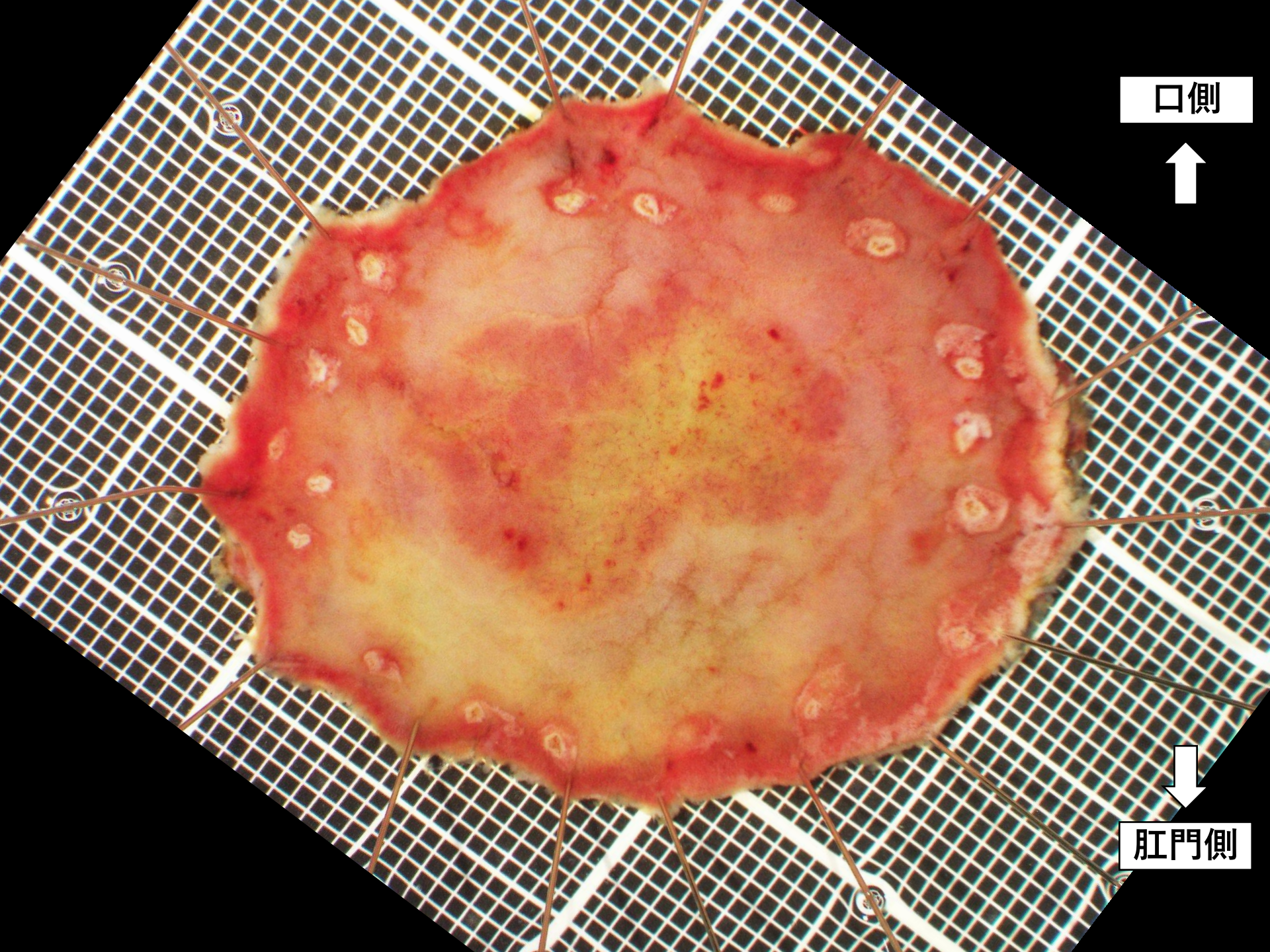

口側



肛門側



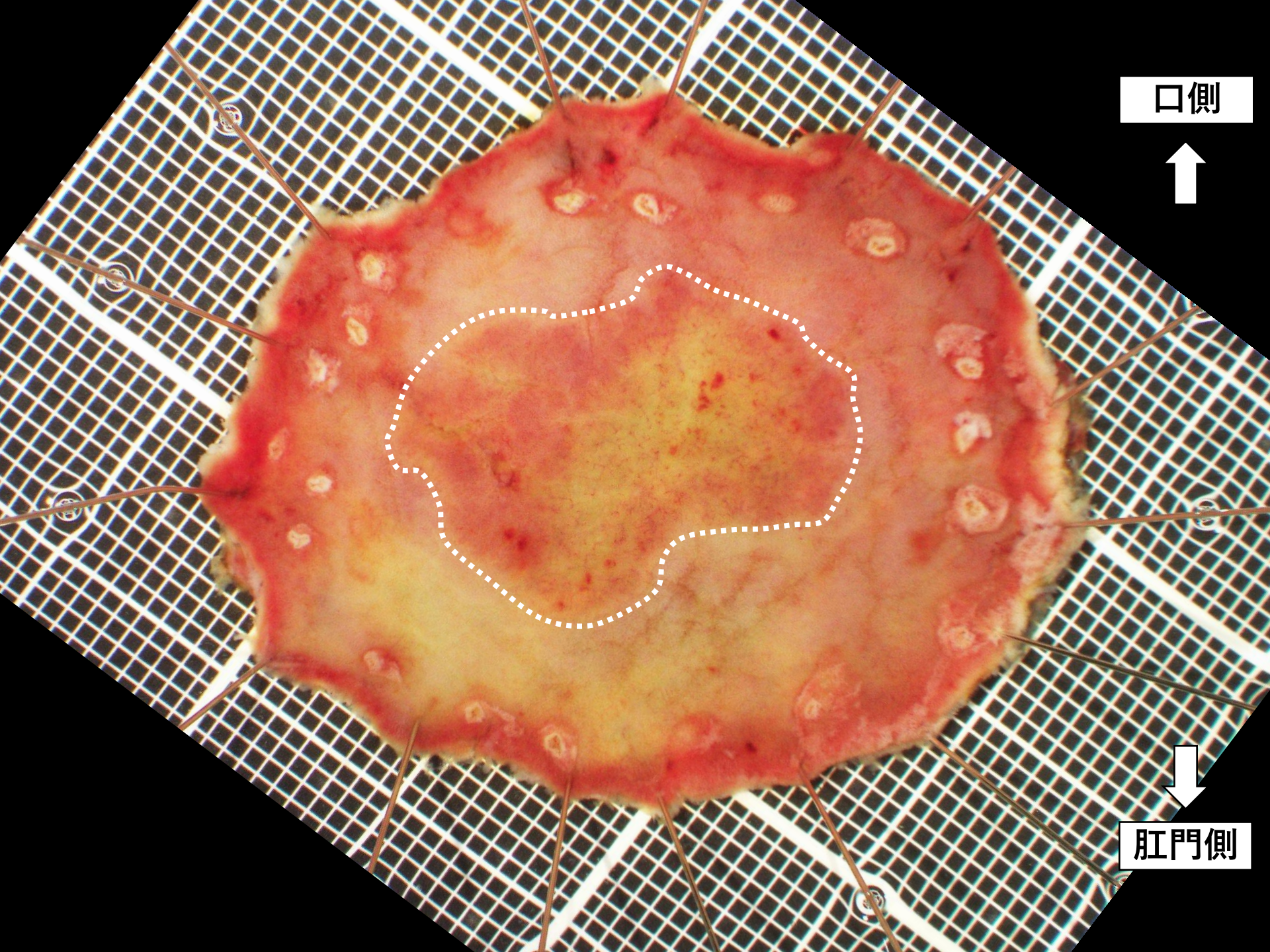

口側



肛門側



口側



肛門側





口側



肛門側



M



口側



肛門側



tub1  
tub2

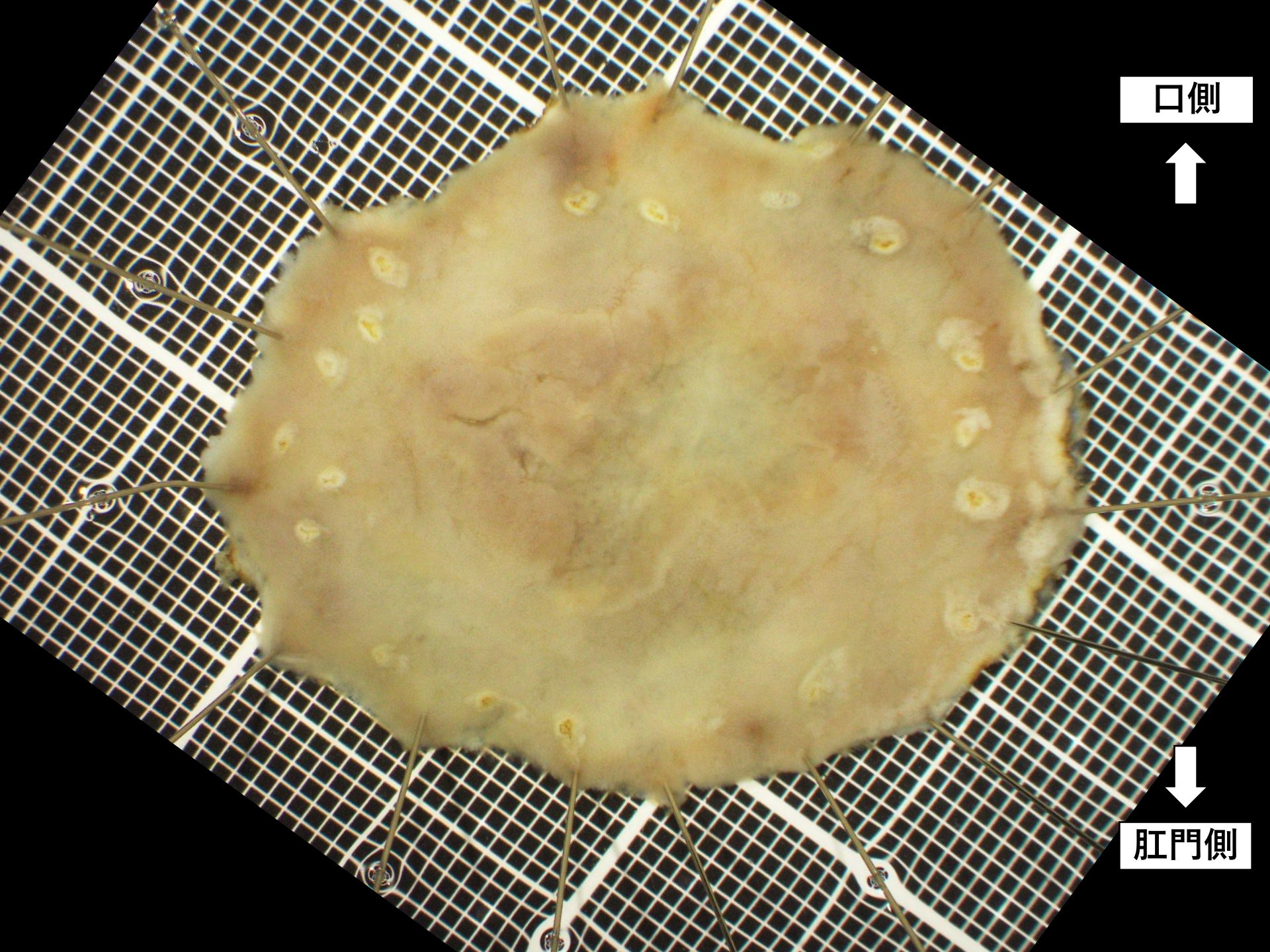

口側



肛門側



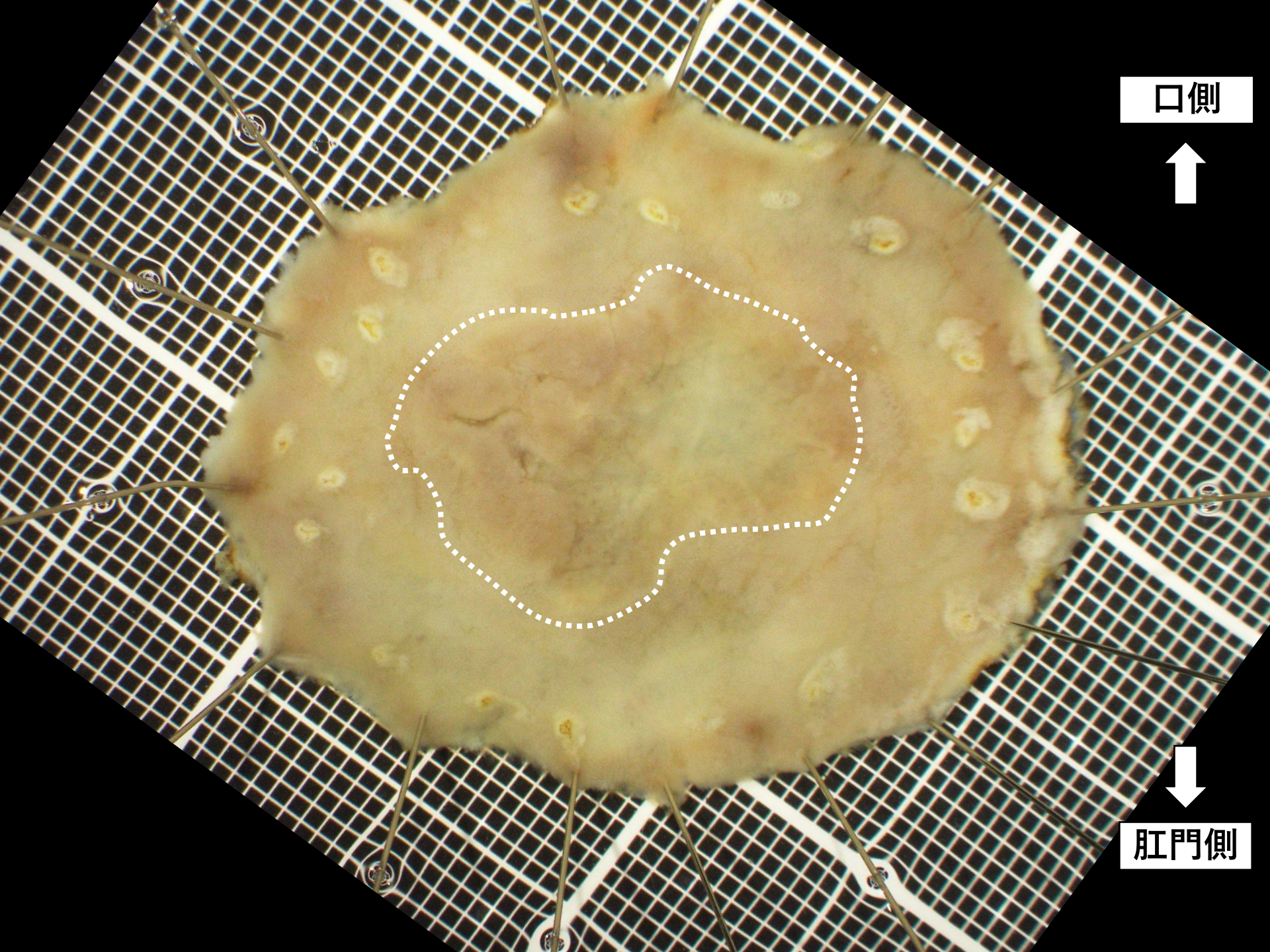

口側



肛門側



口側



肛門側





口側

肛門側



M



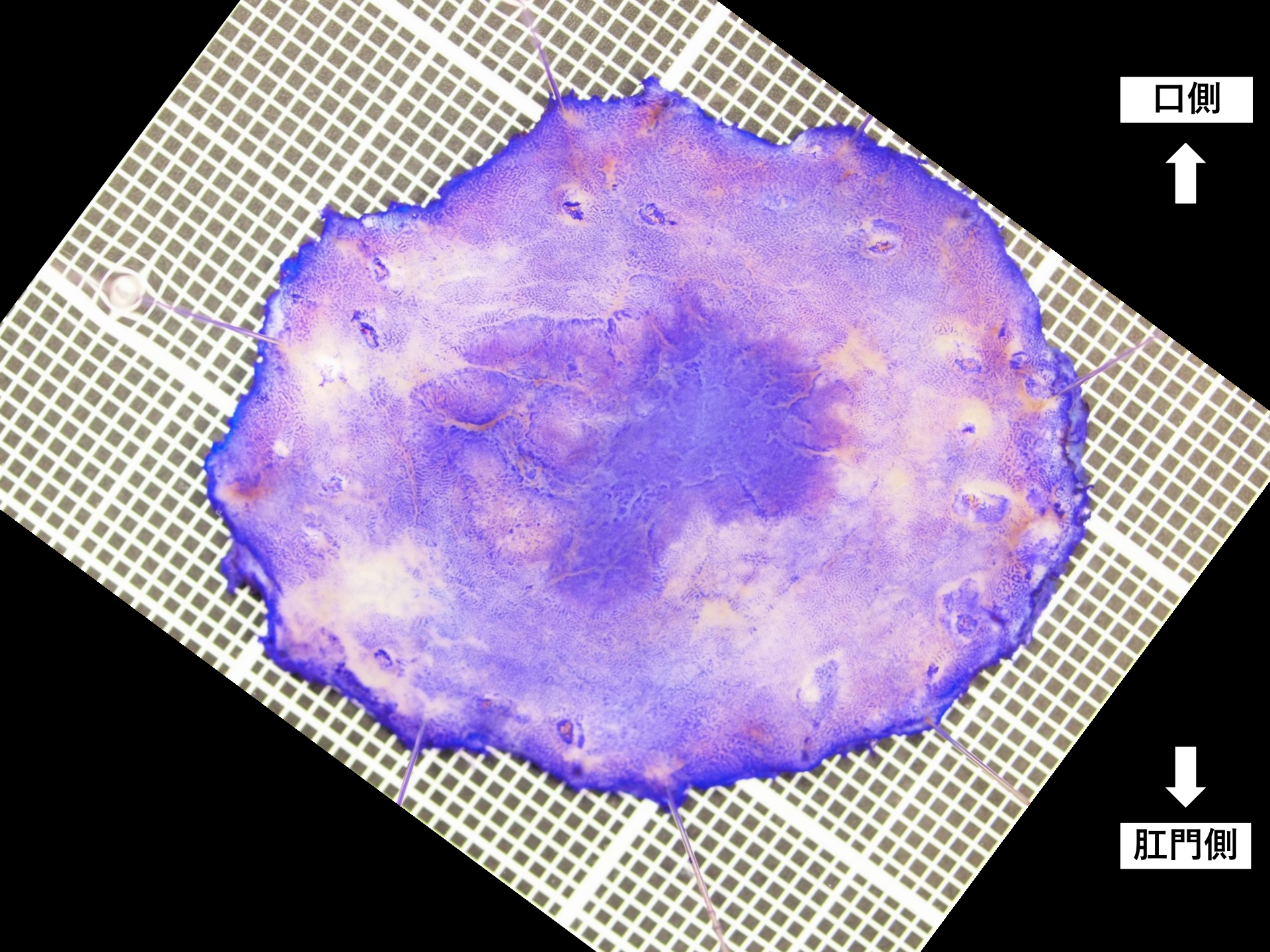

口側



肛門側



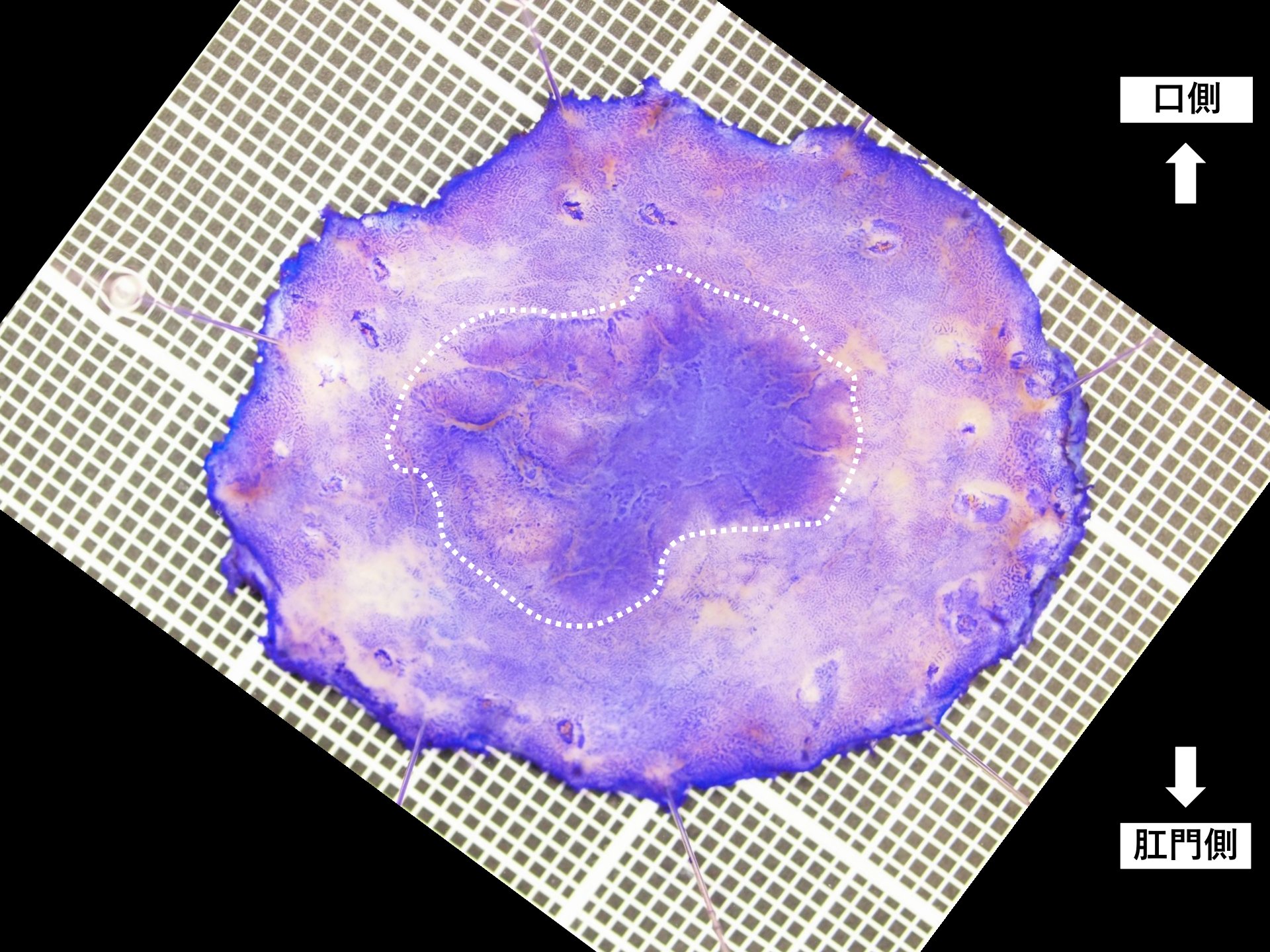

口側



肛門側



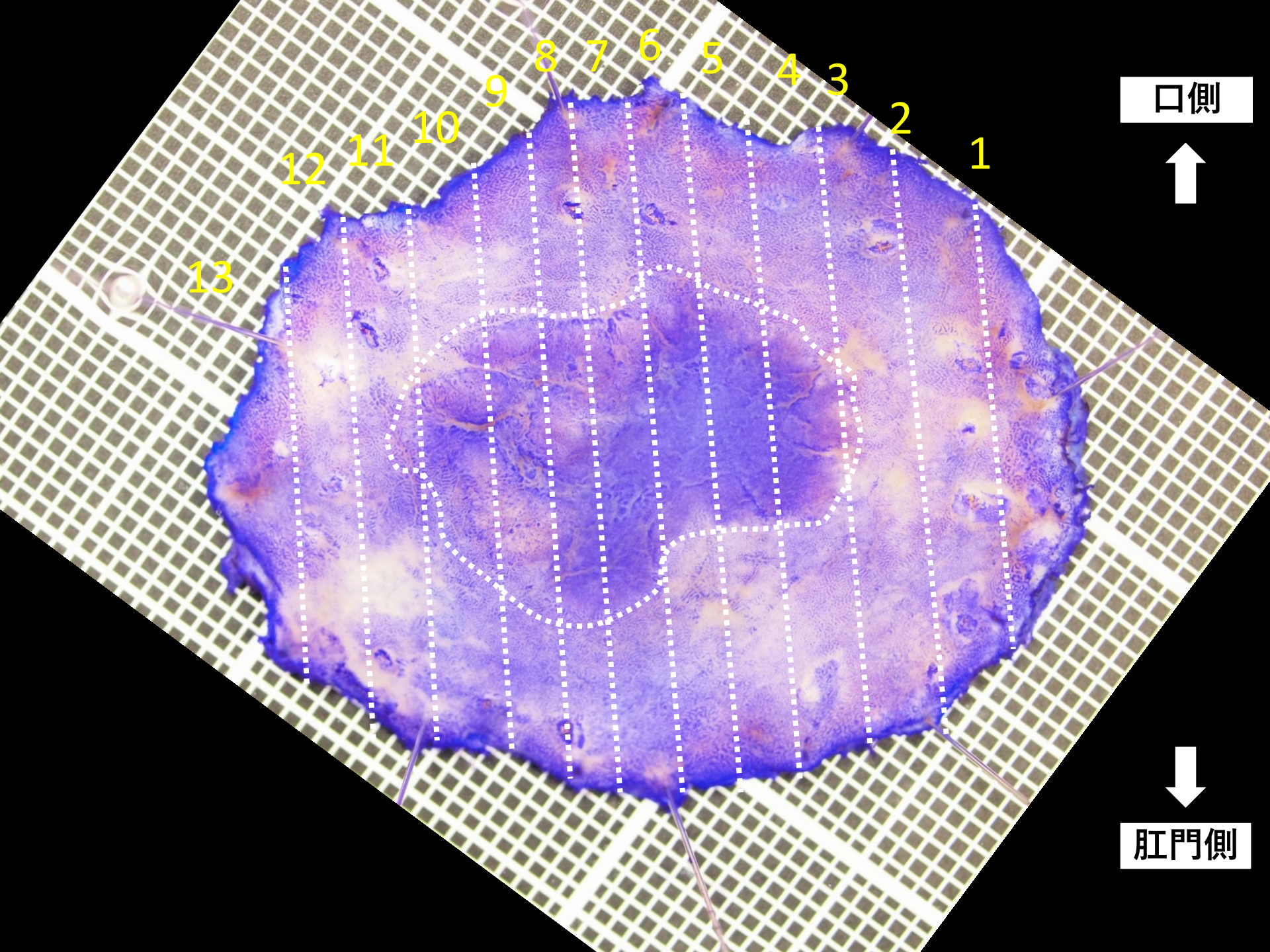

口側



肛門側





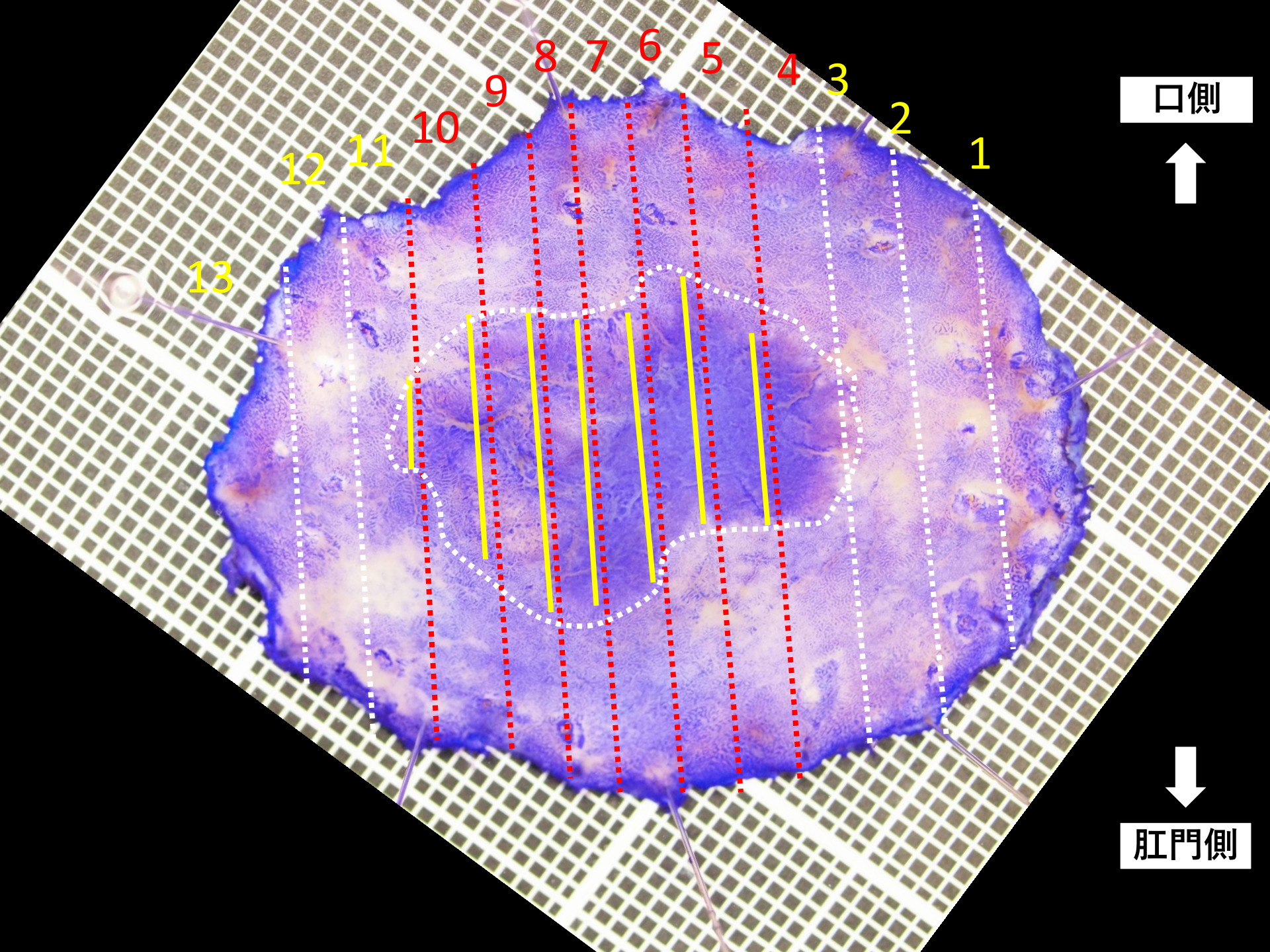

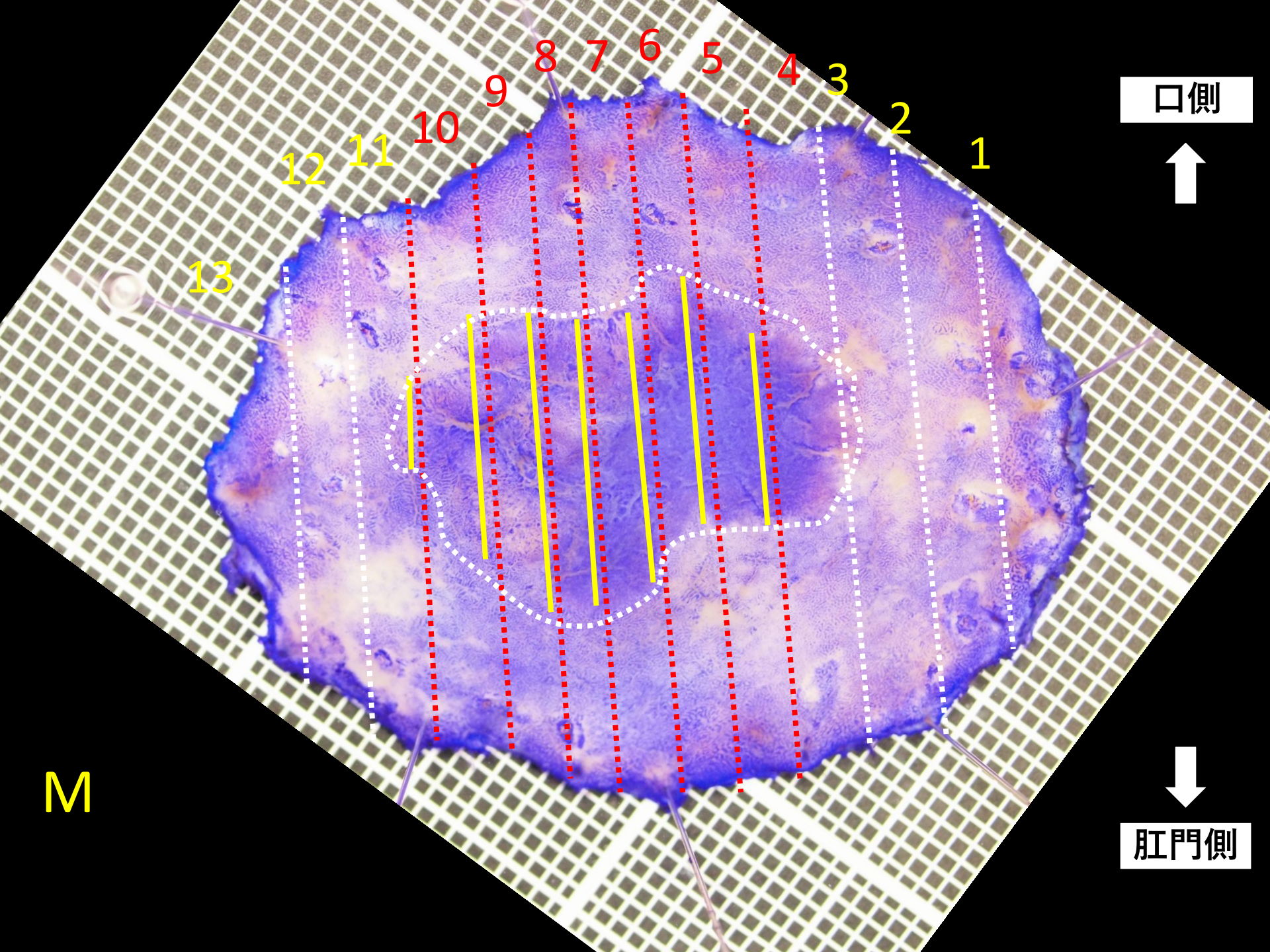

口側



肛門側

M



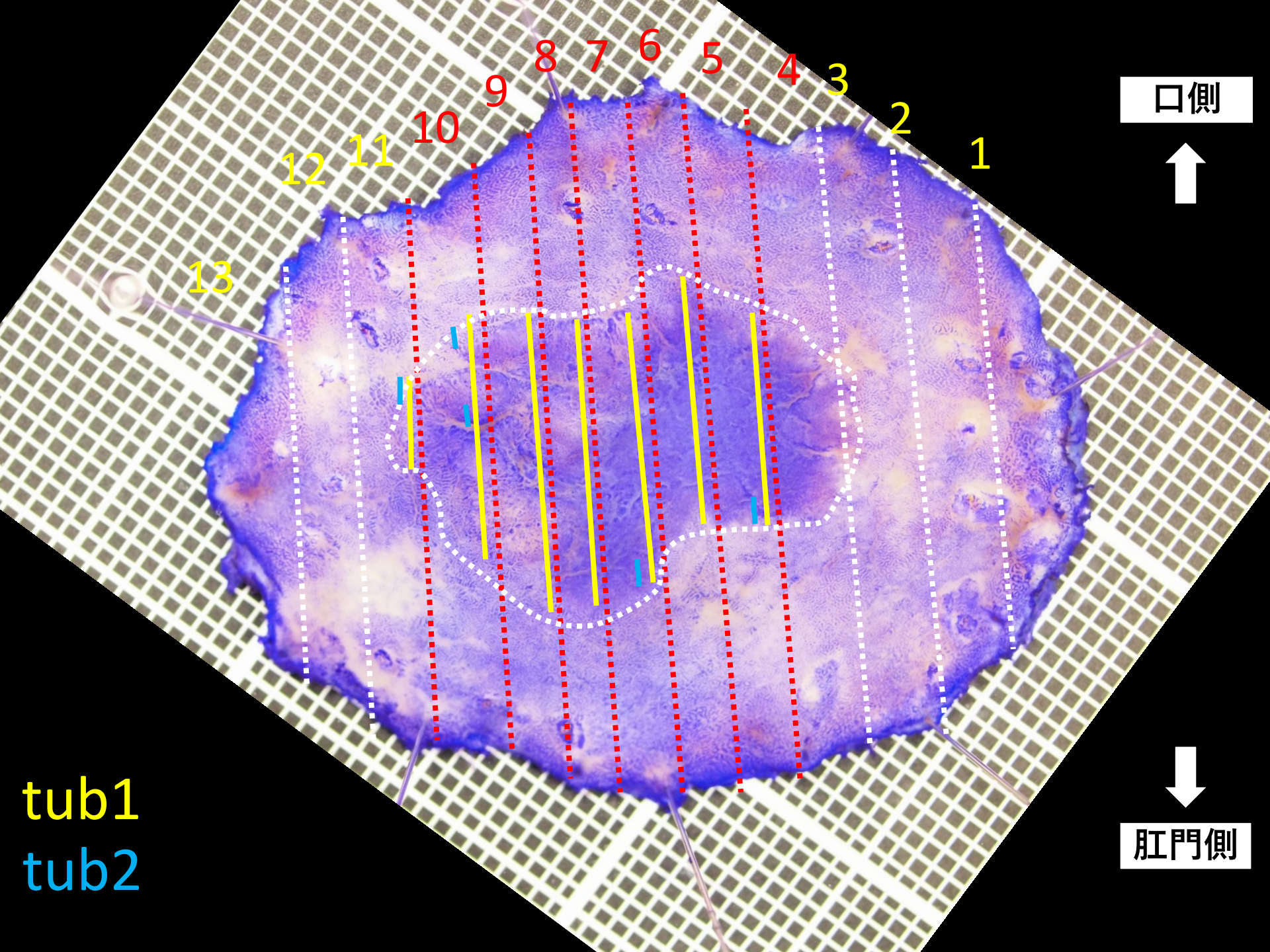

口側



肛門側



tub1  
tub2

# 最終病理組織診斷

Gastric adenocarcinoma

M,Les,Type 0- II a+ II c, 25x16mm(40x38mm)  
tub1 > tub2, pT1a, UL0,  
Ly0, V0, HM0, VM0

**ESD絶対適応病変  
内視鏡的根治度A  
(eCuraA)**

Mapping

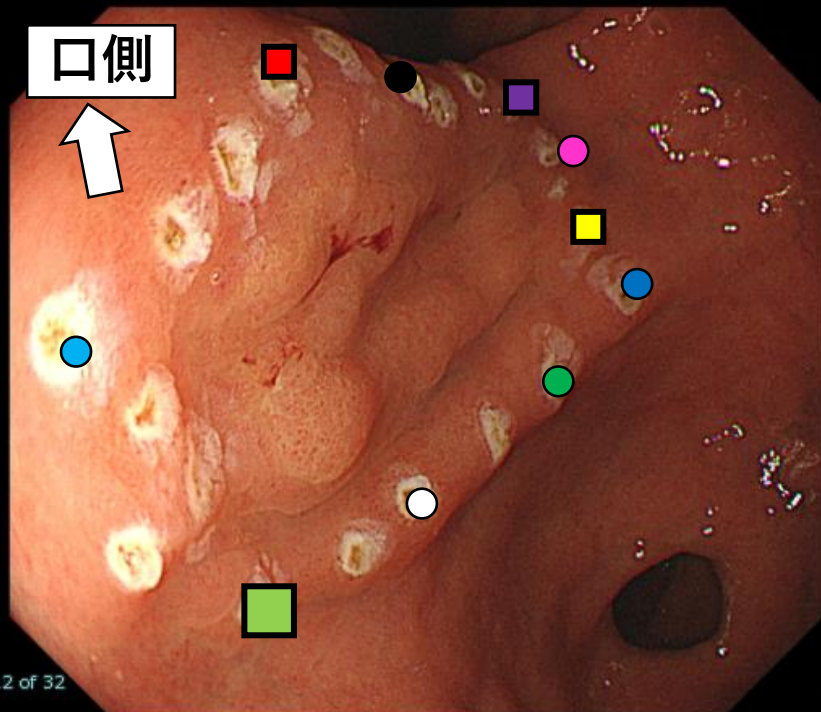

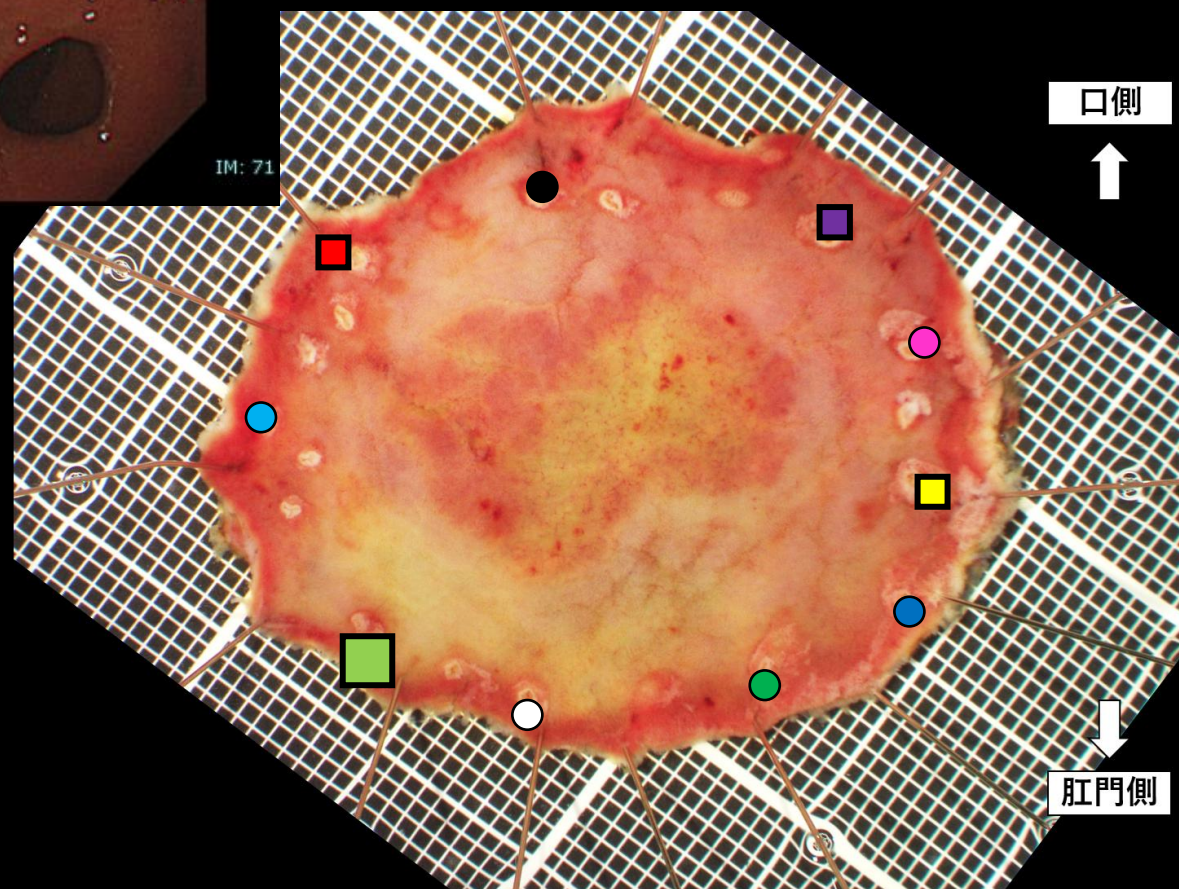

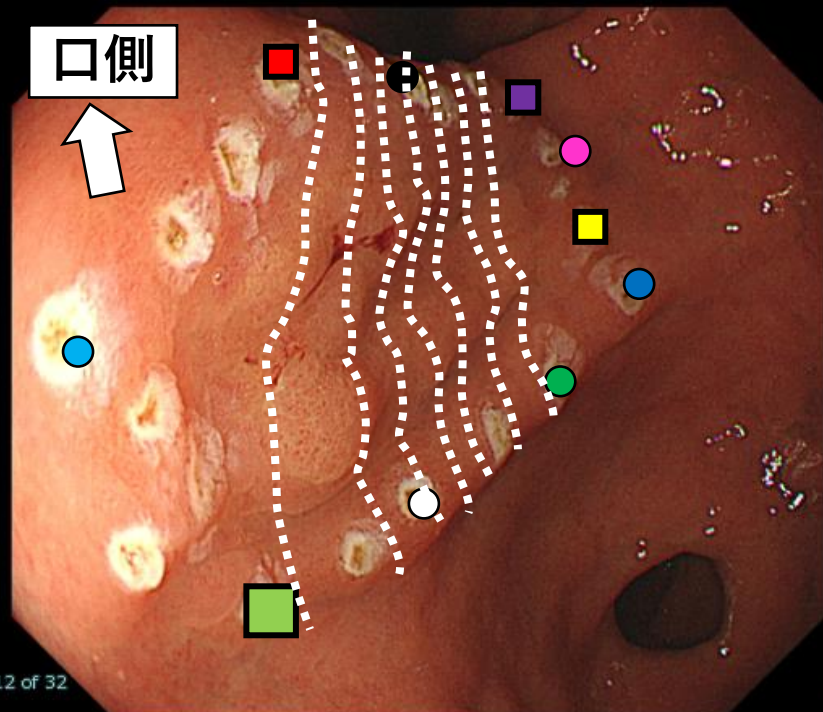

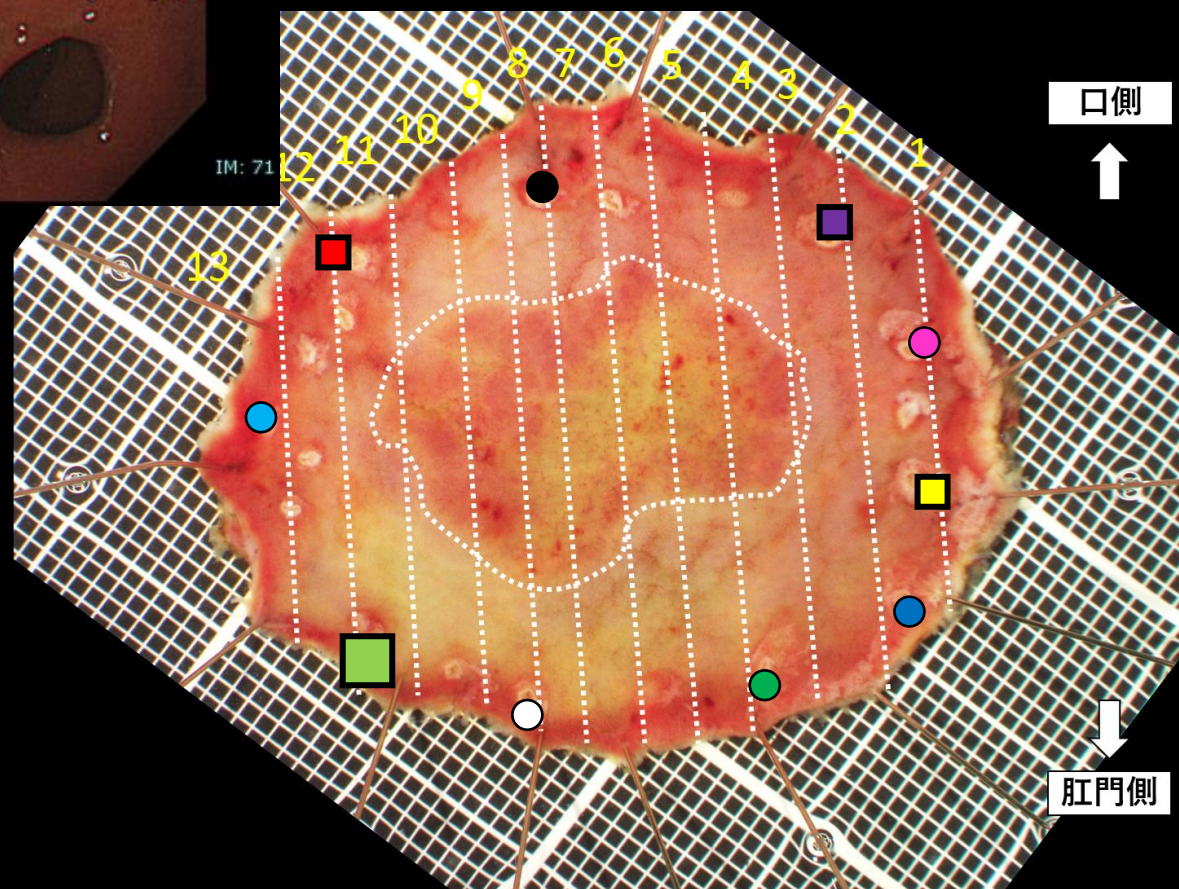

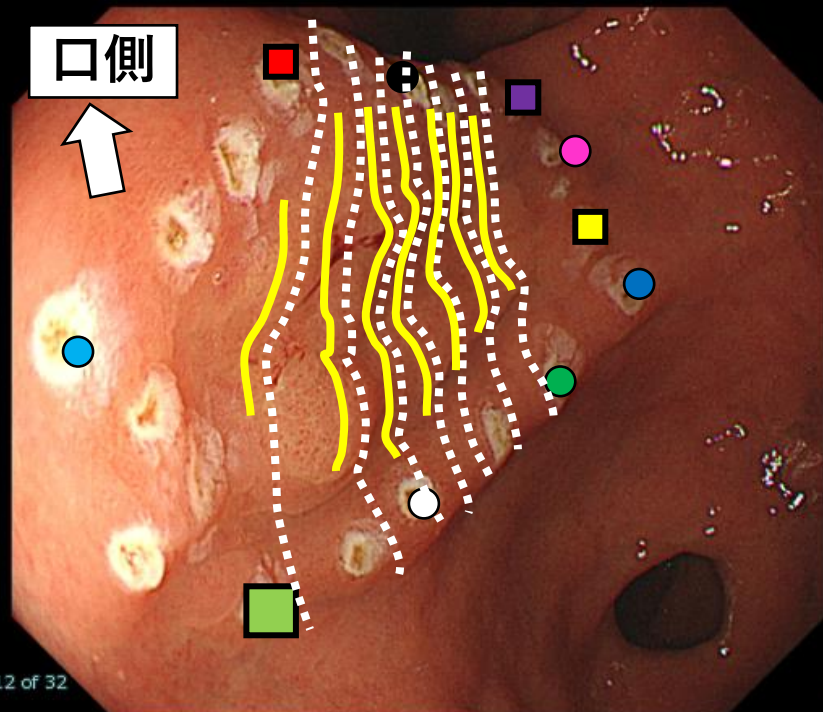

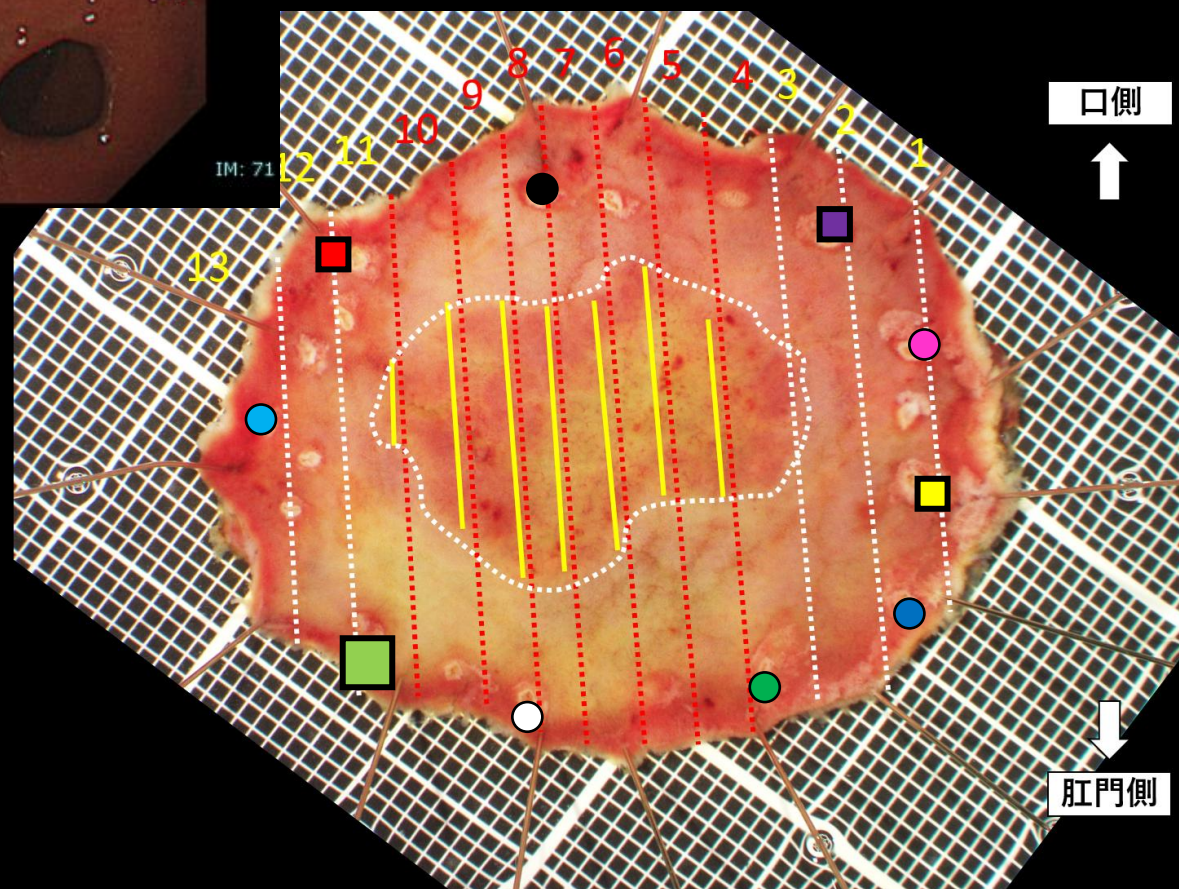

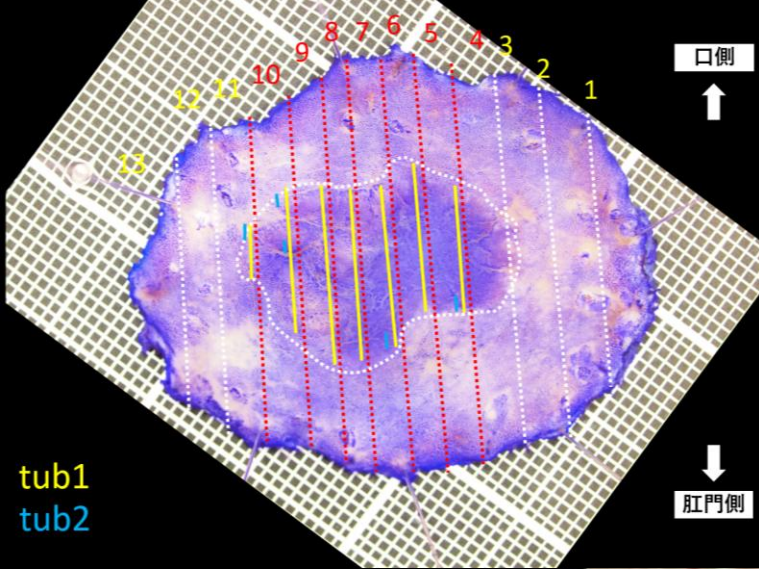

tub1  
tub2





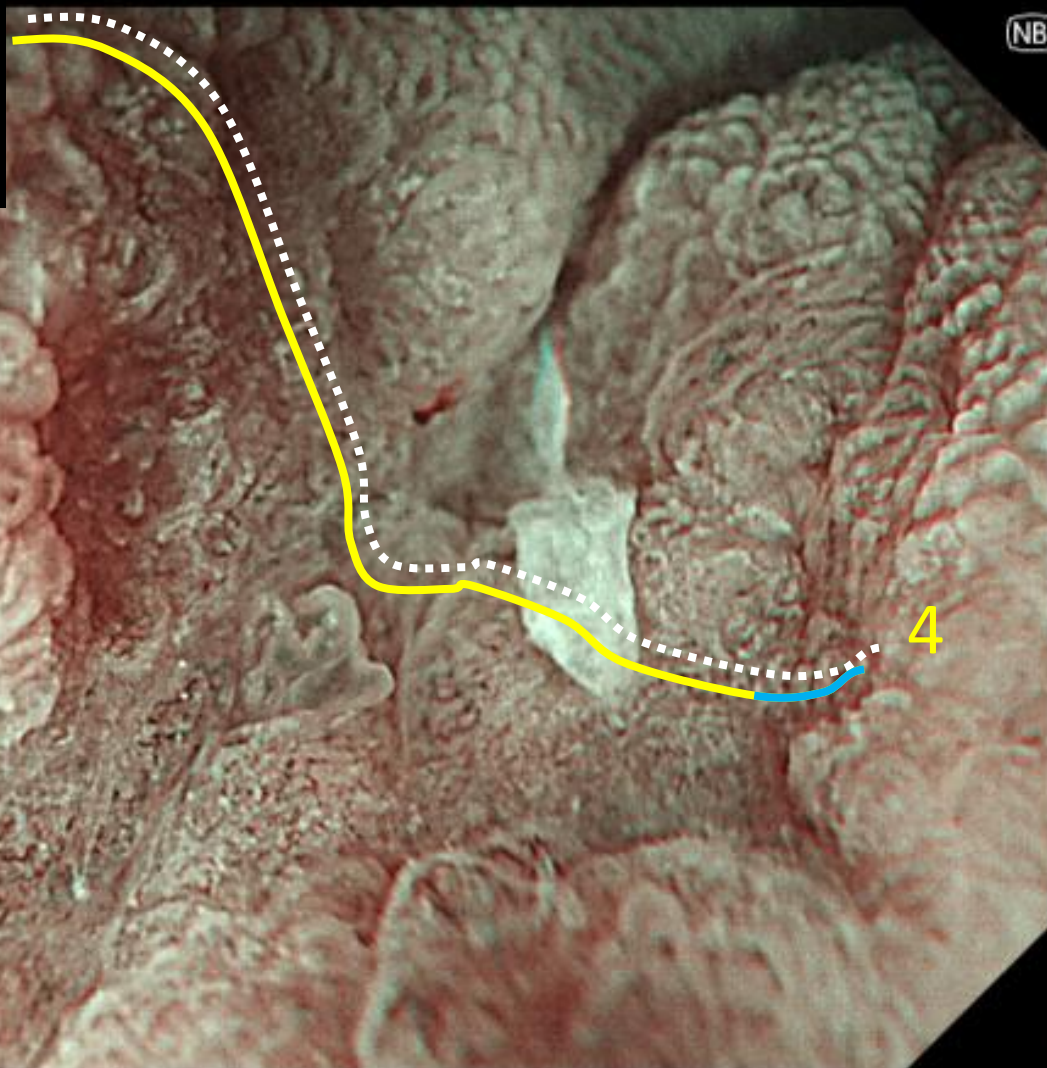

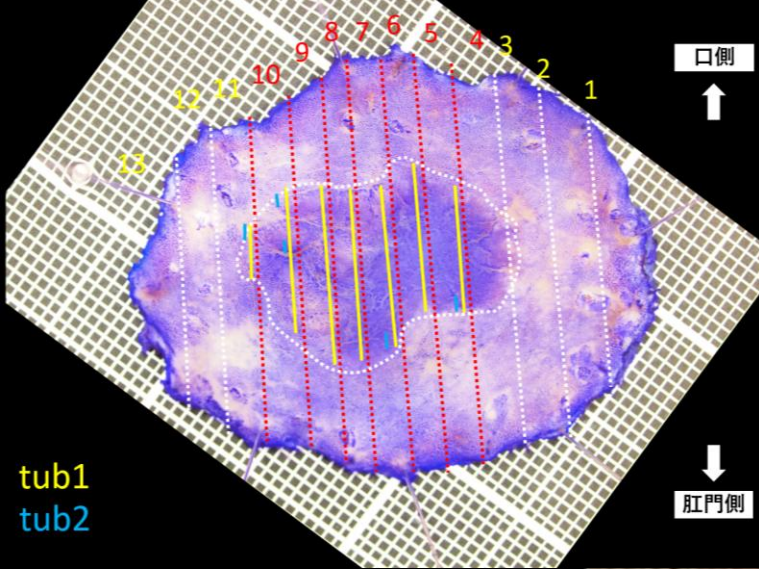

tub1  
tub2





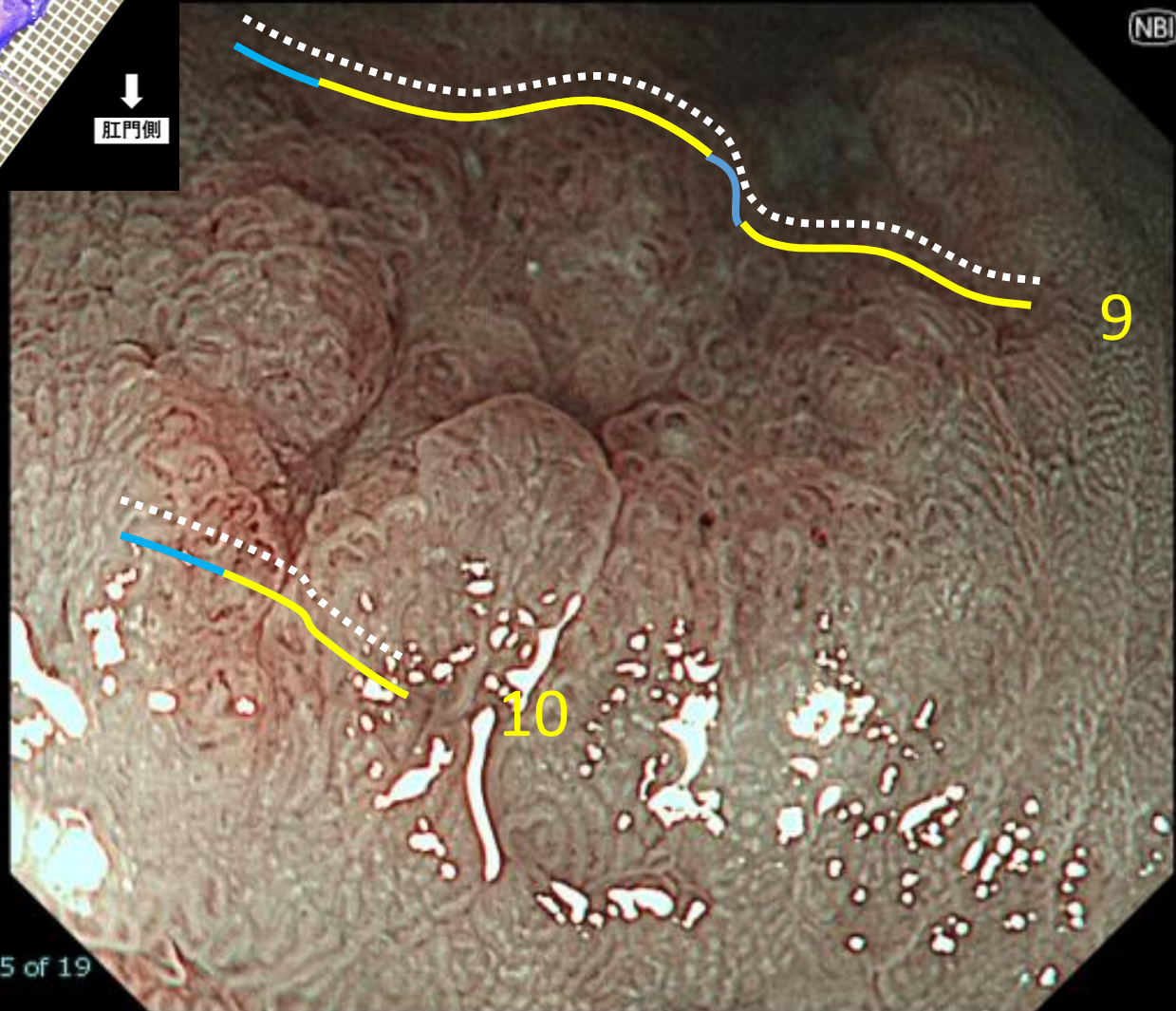

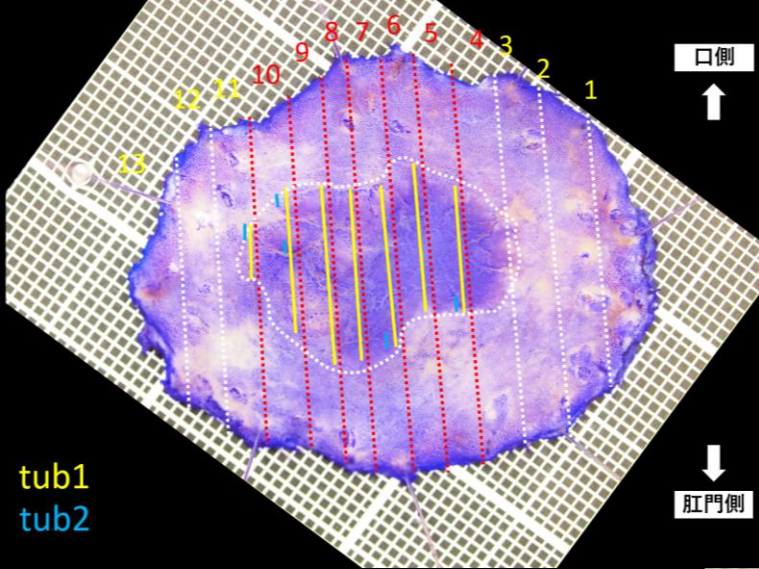

tub1  
tub2

