# 消化管 mapping

胃

発表：川口英人

通常觀察 3枚

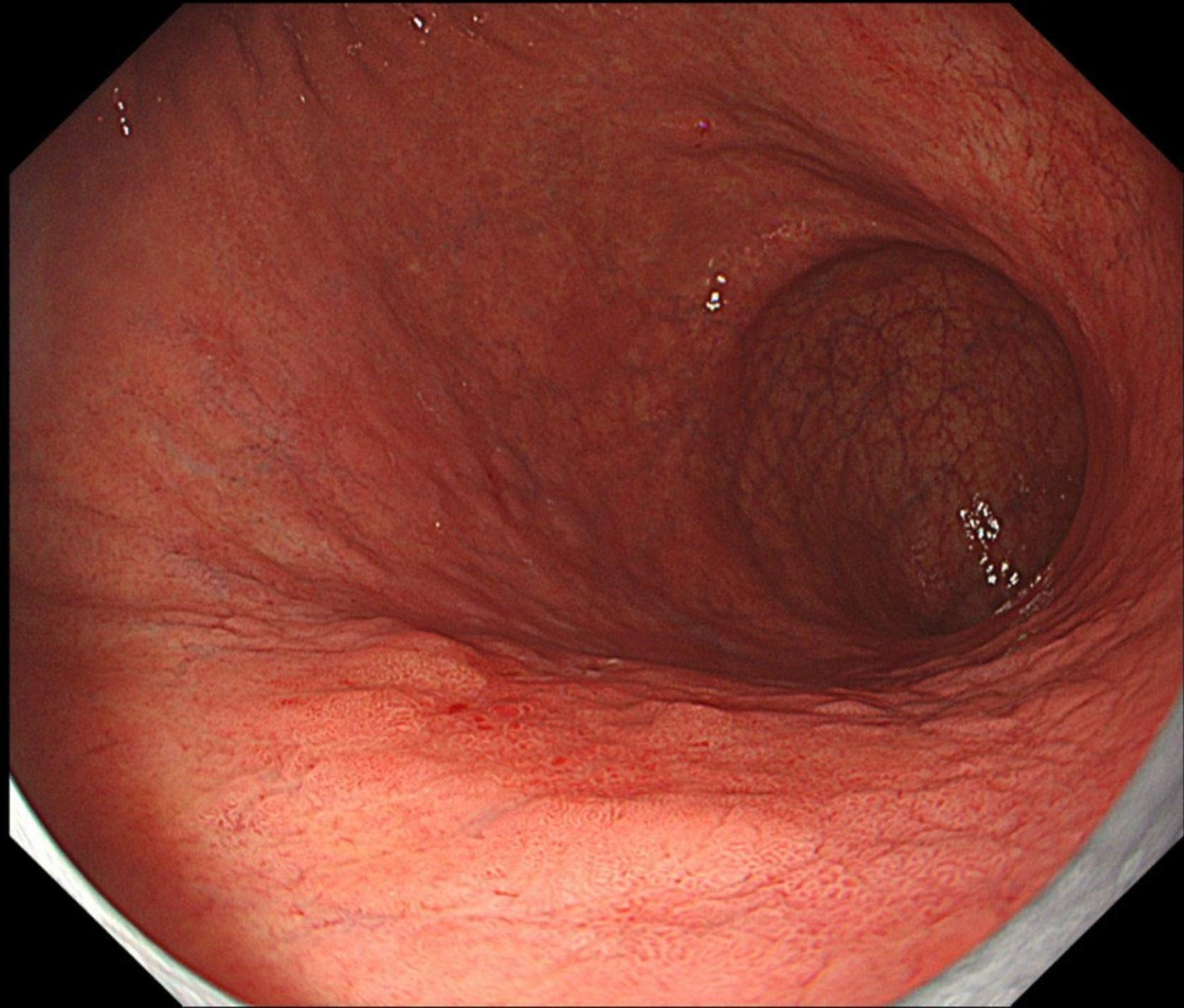

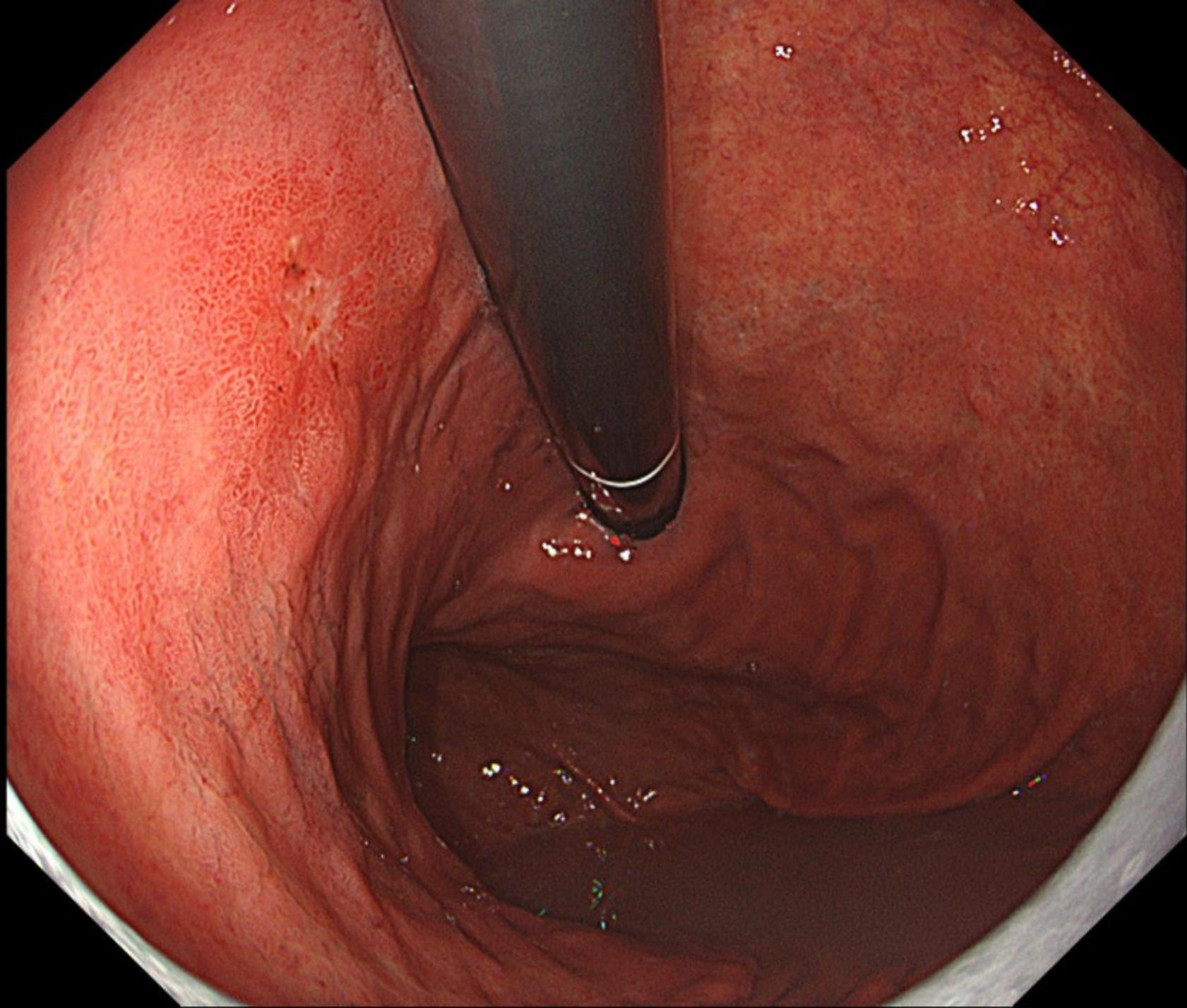

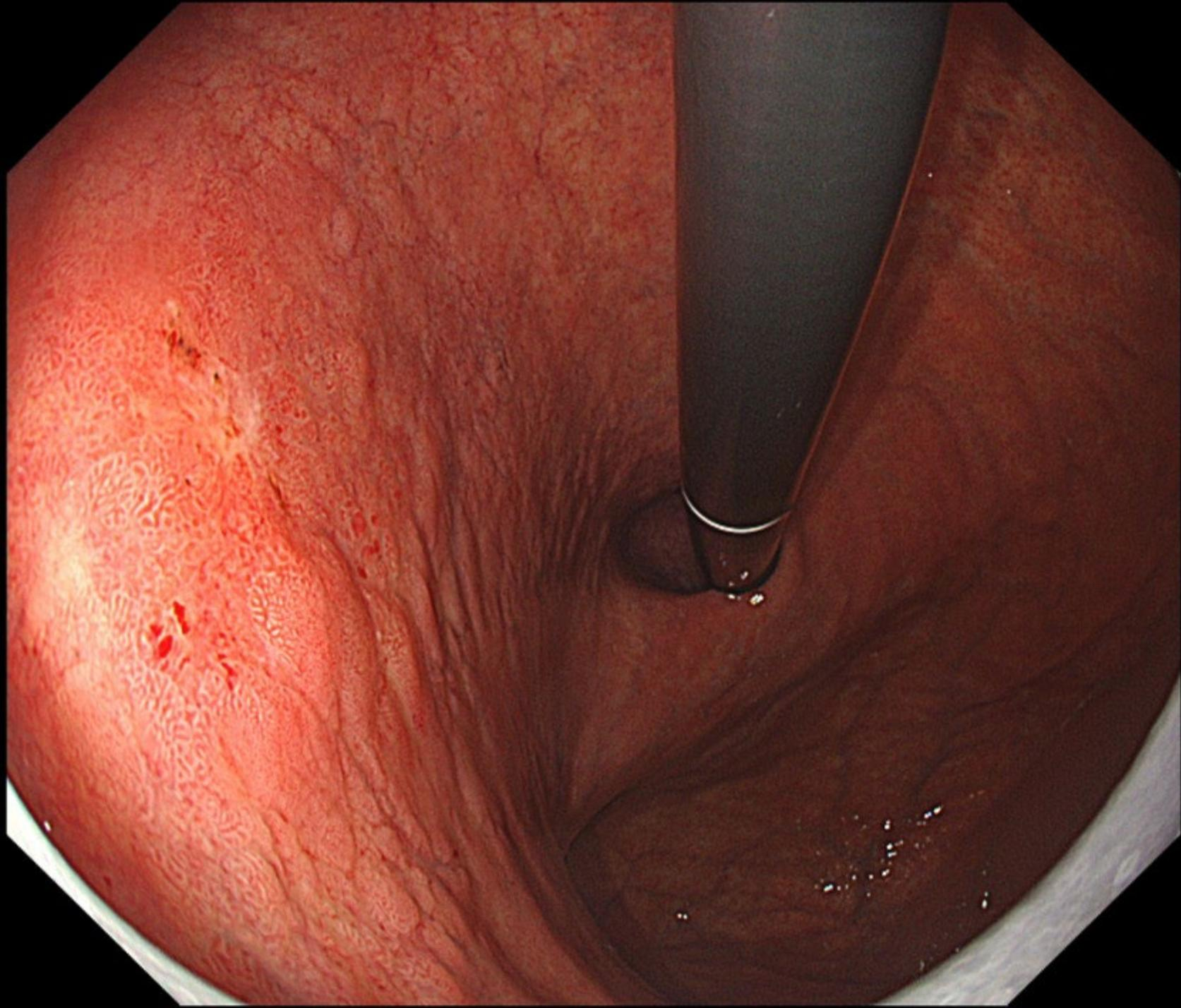

インジゴ散布観察 2枚

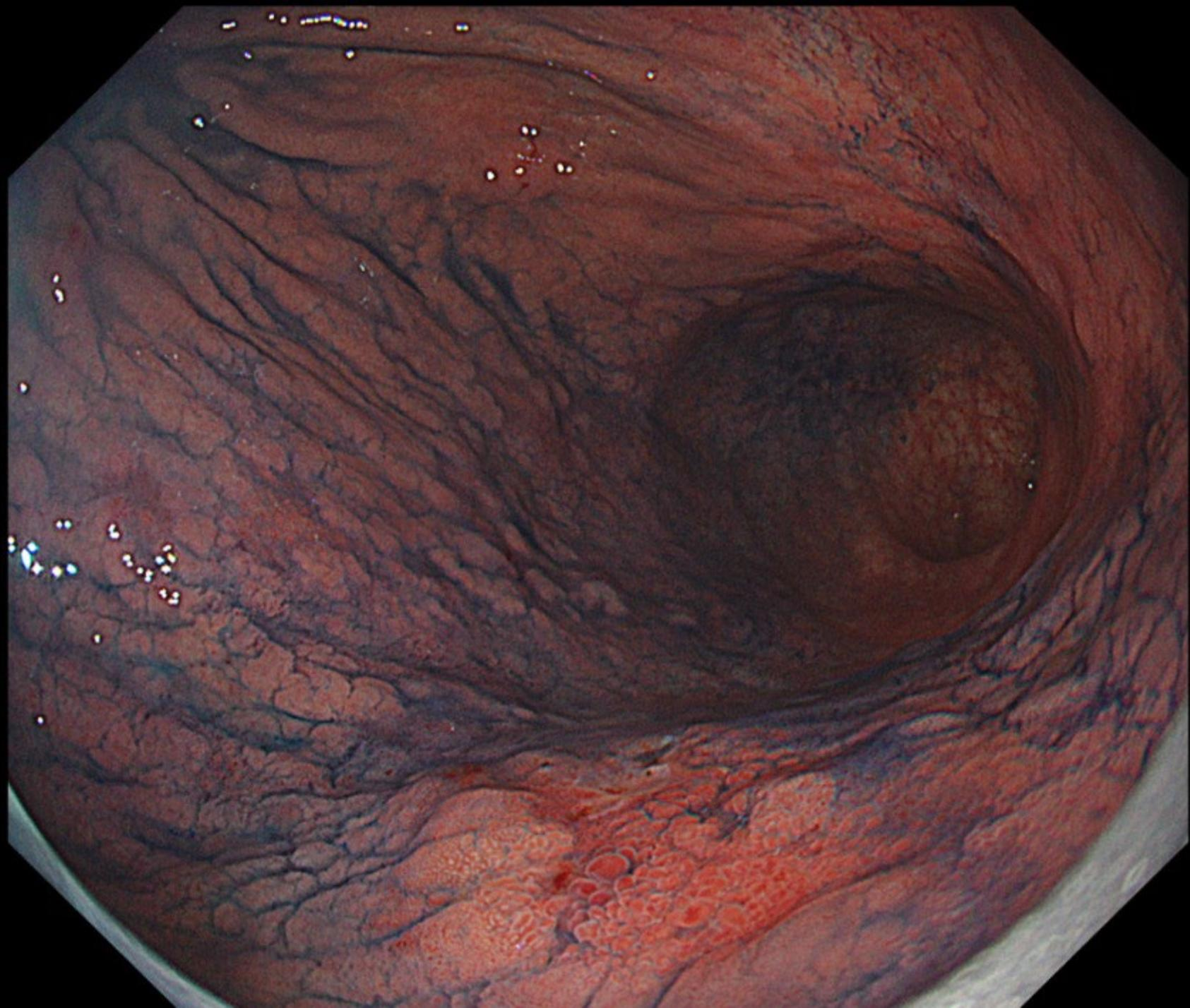

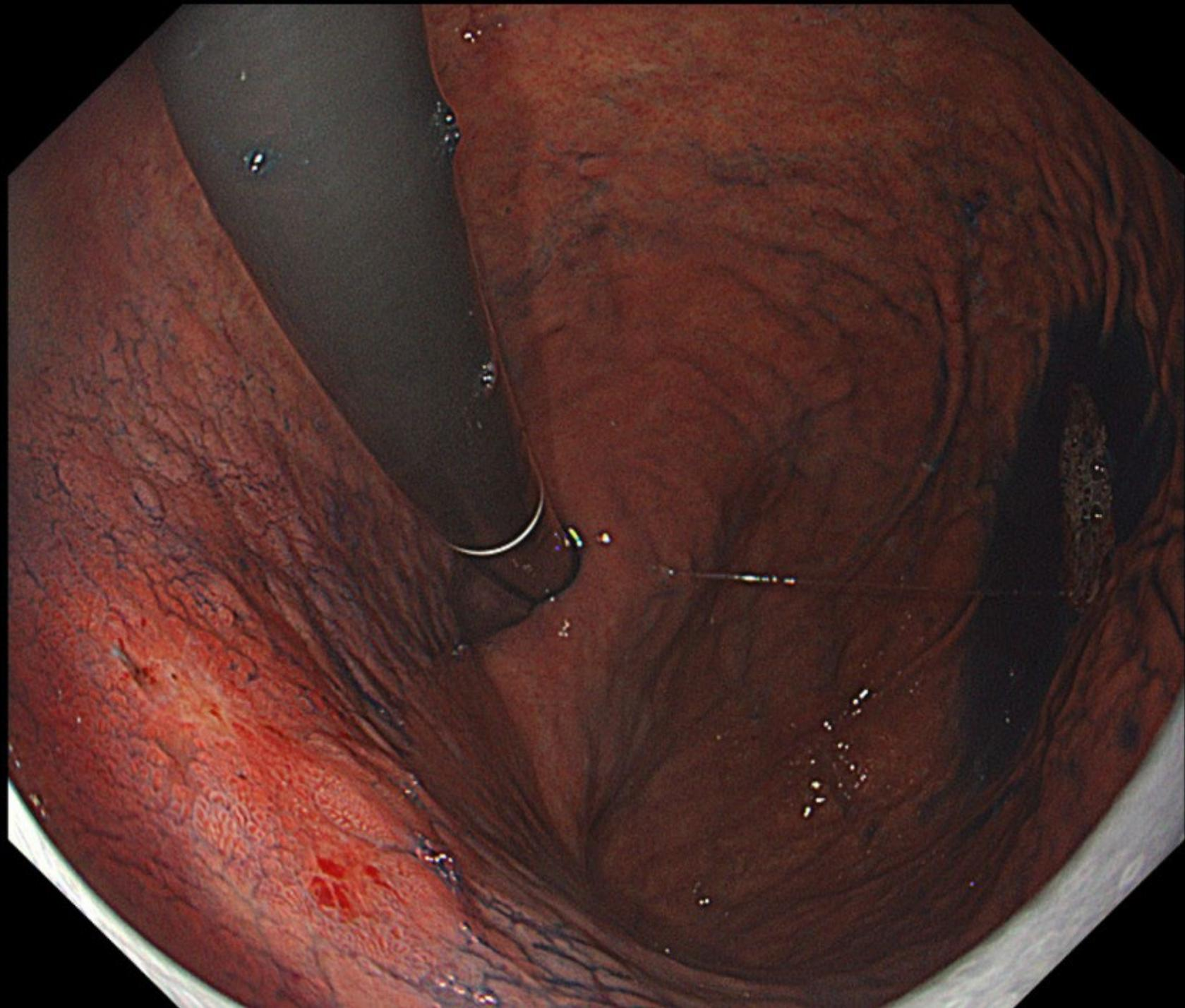

NBI觀察 6枚

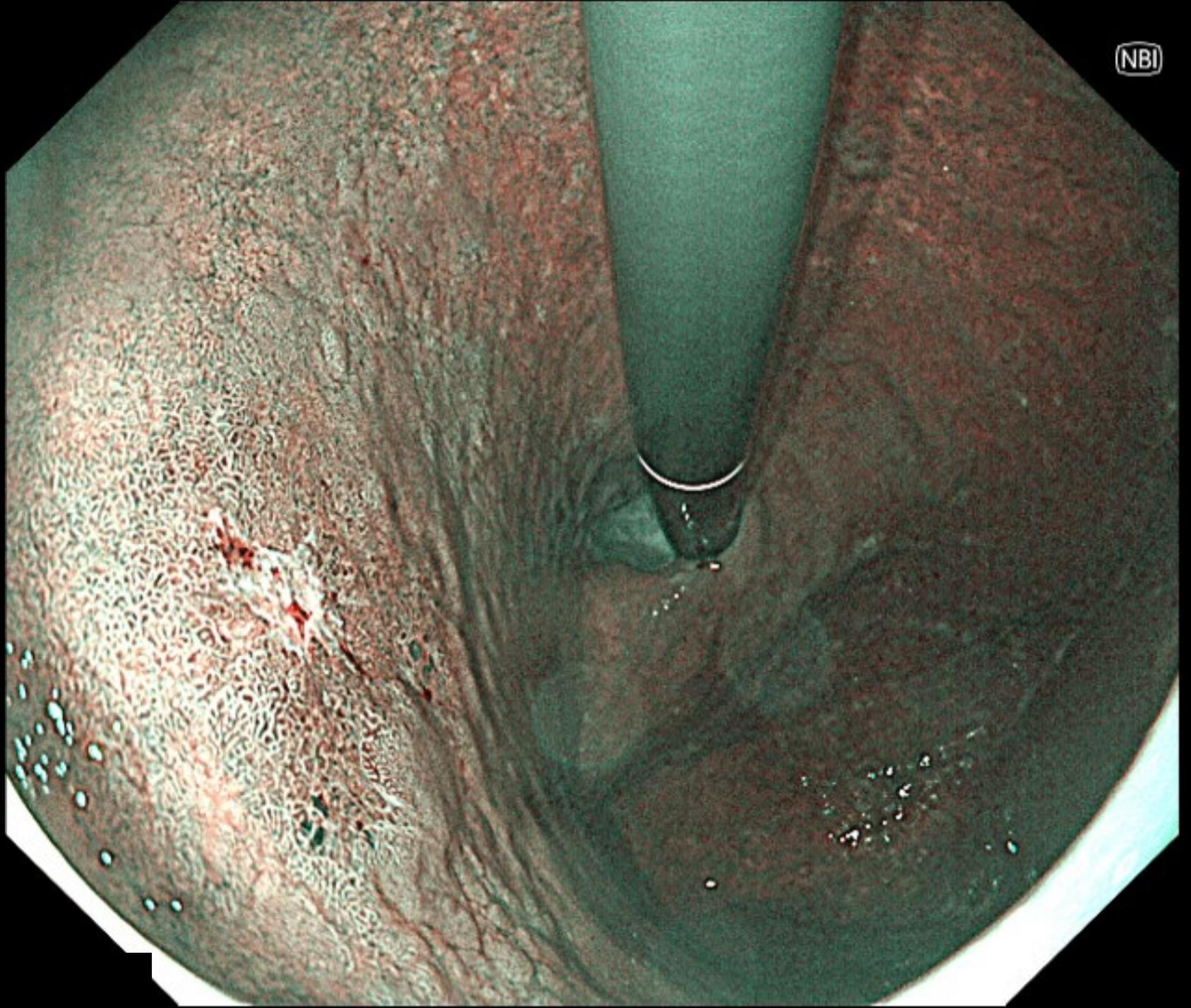

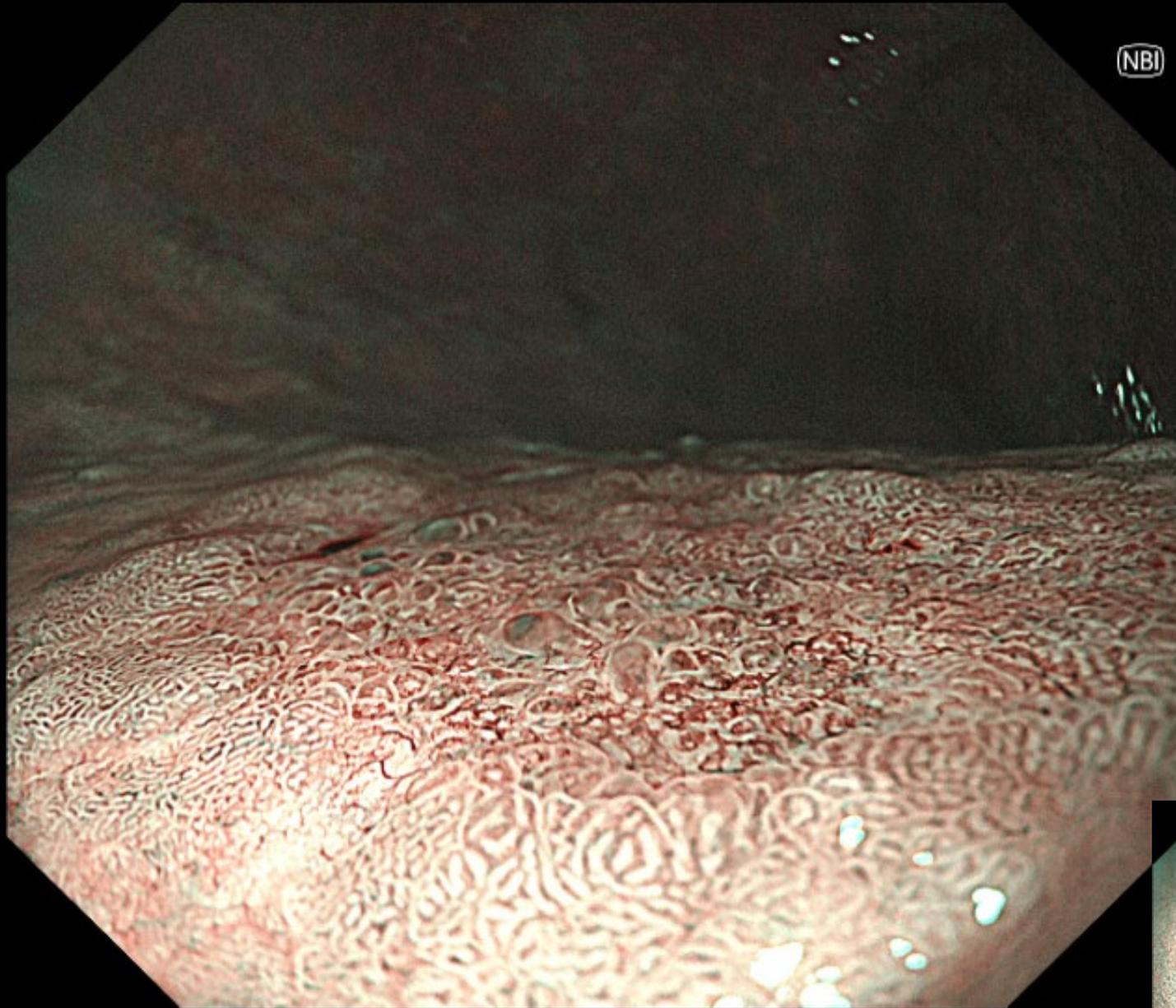

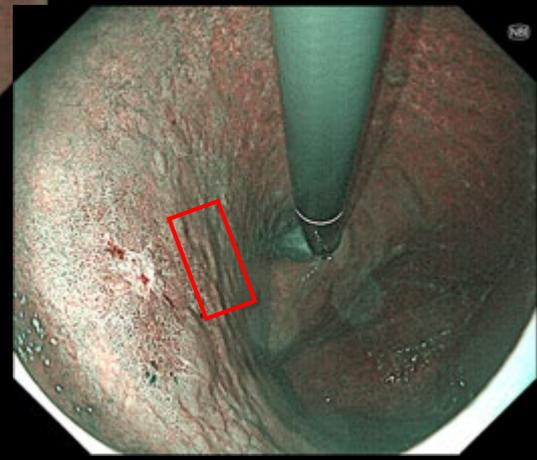

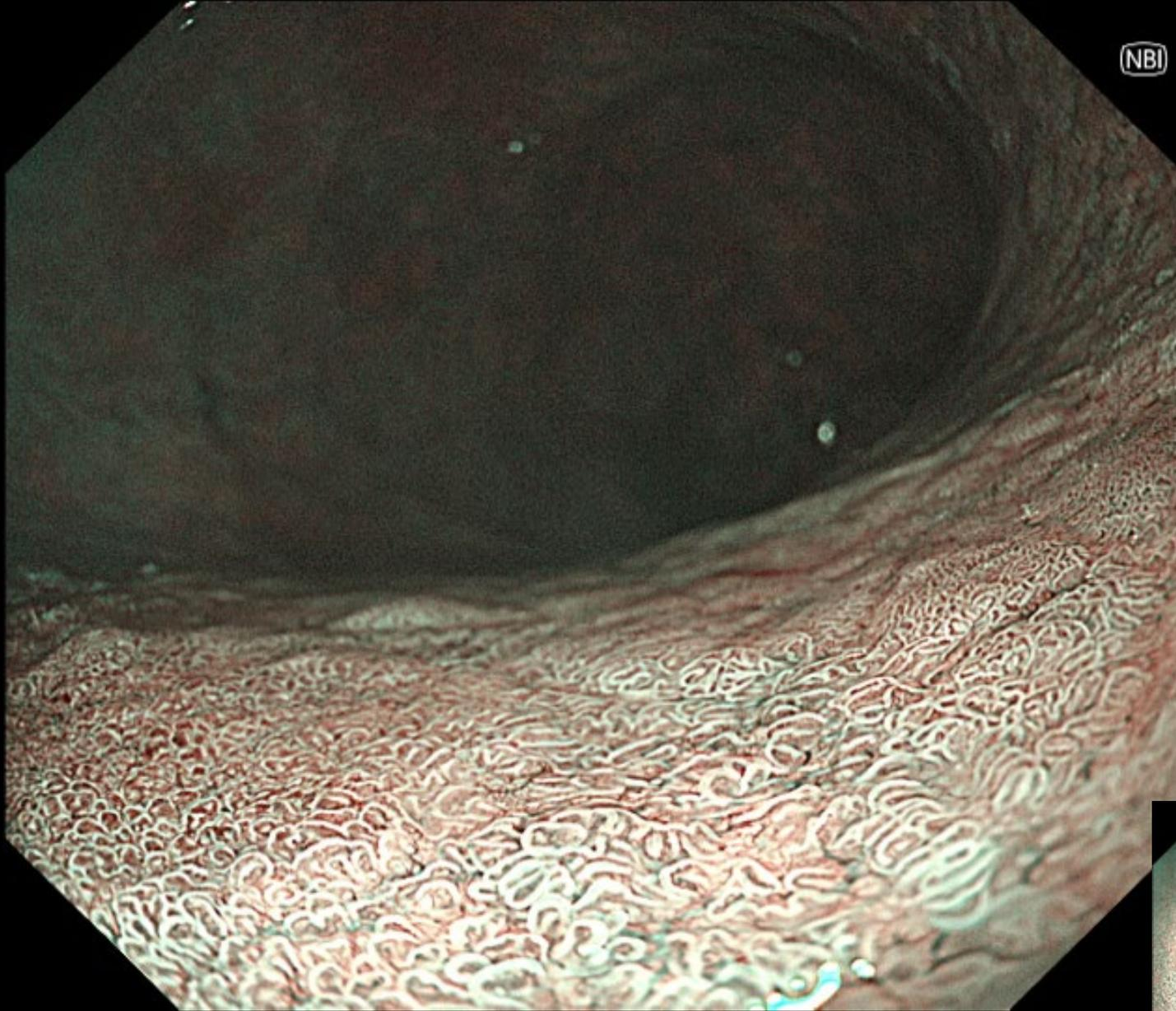

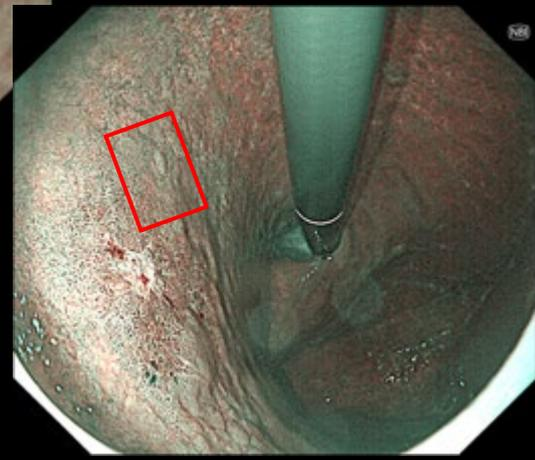

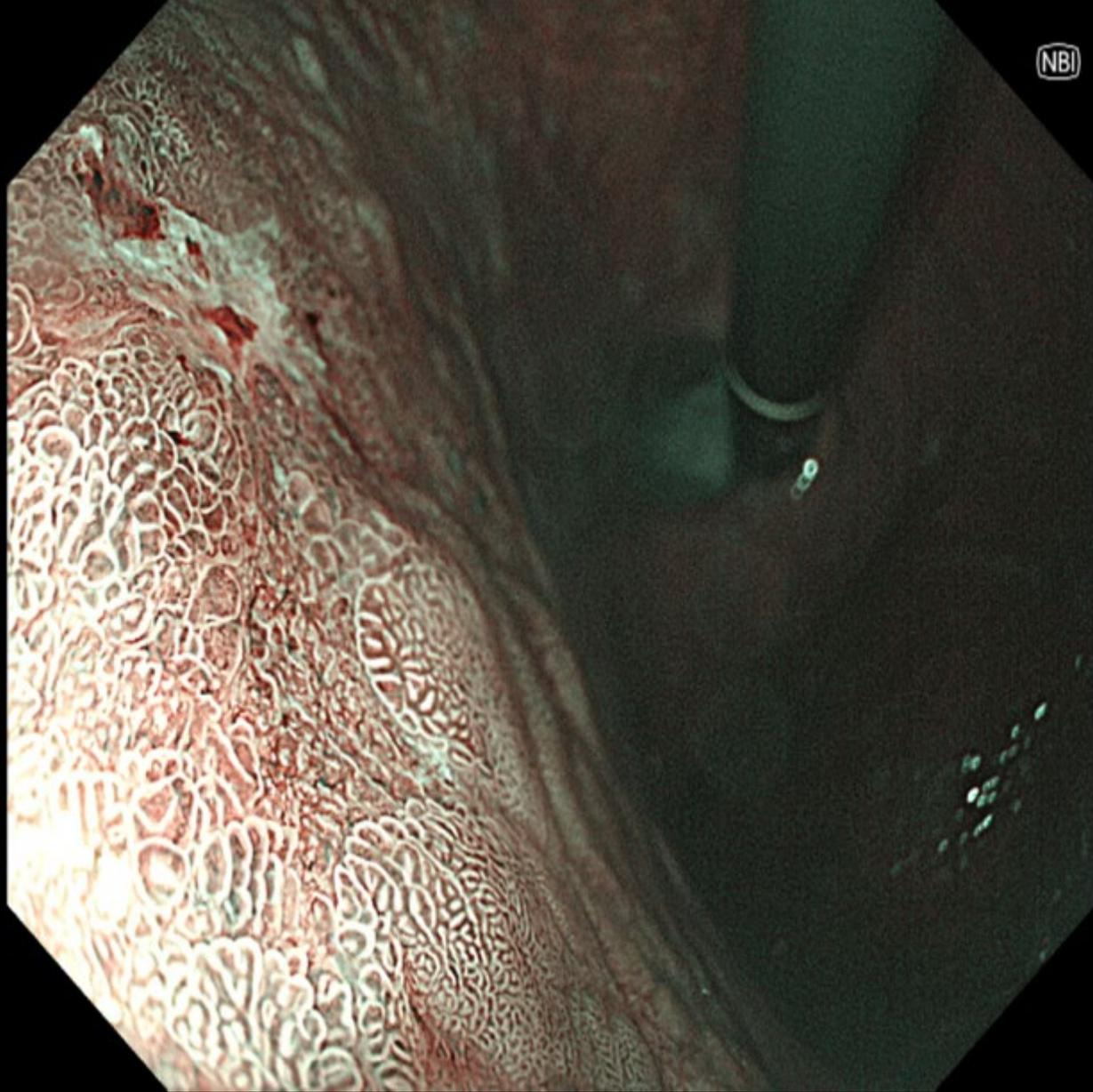

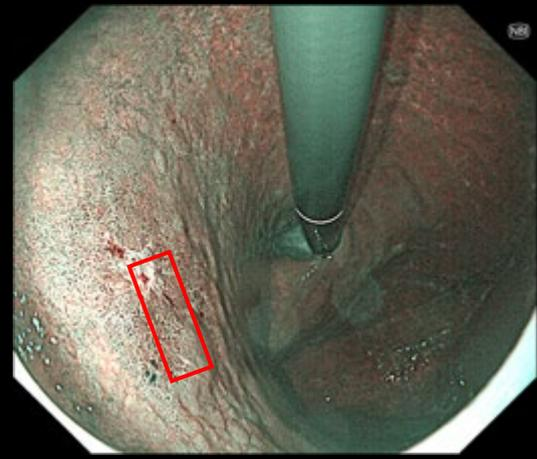

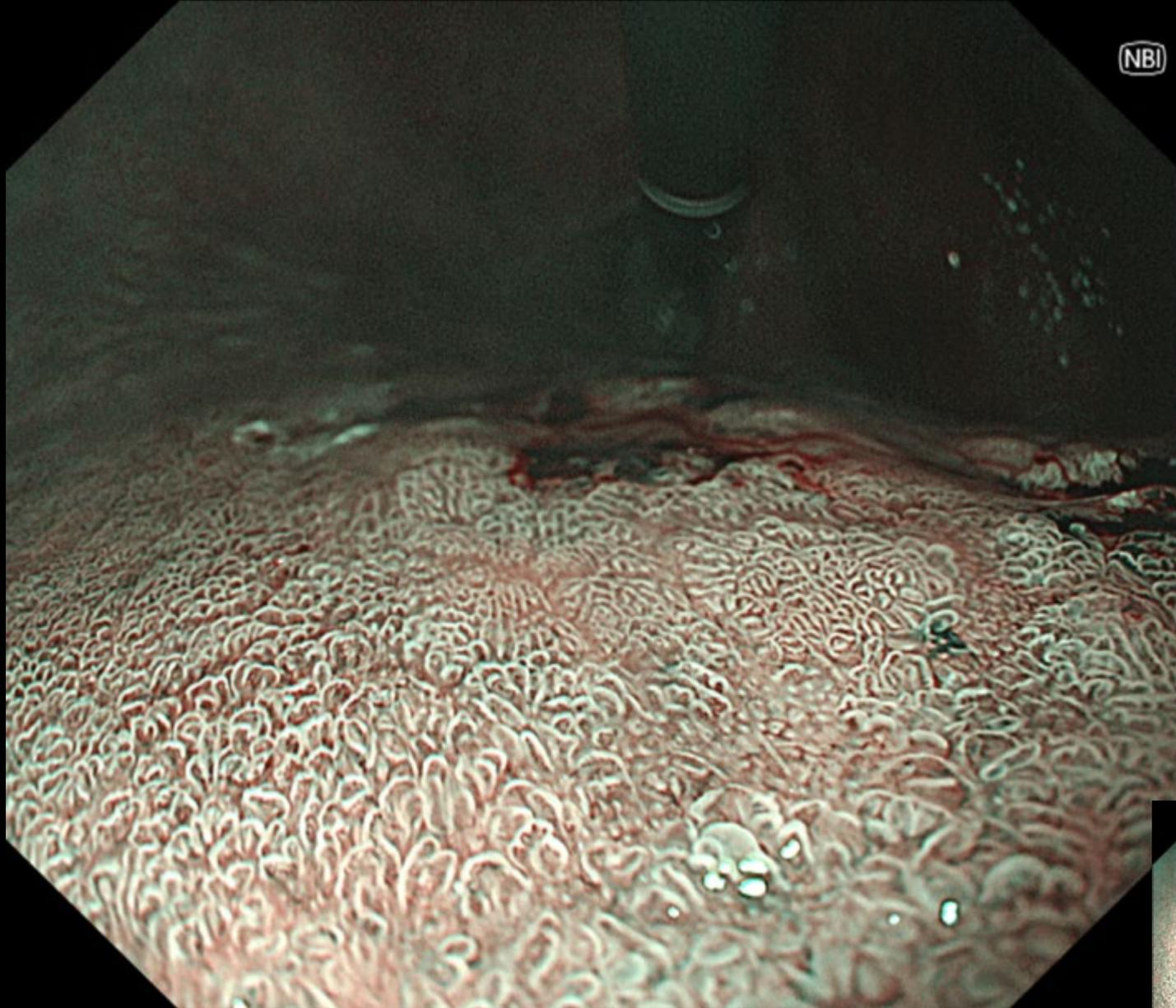

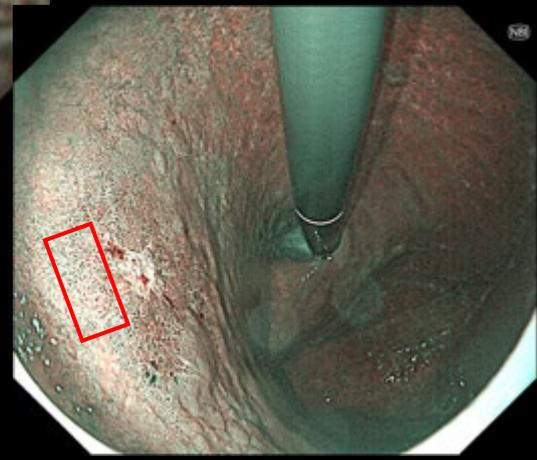

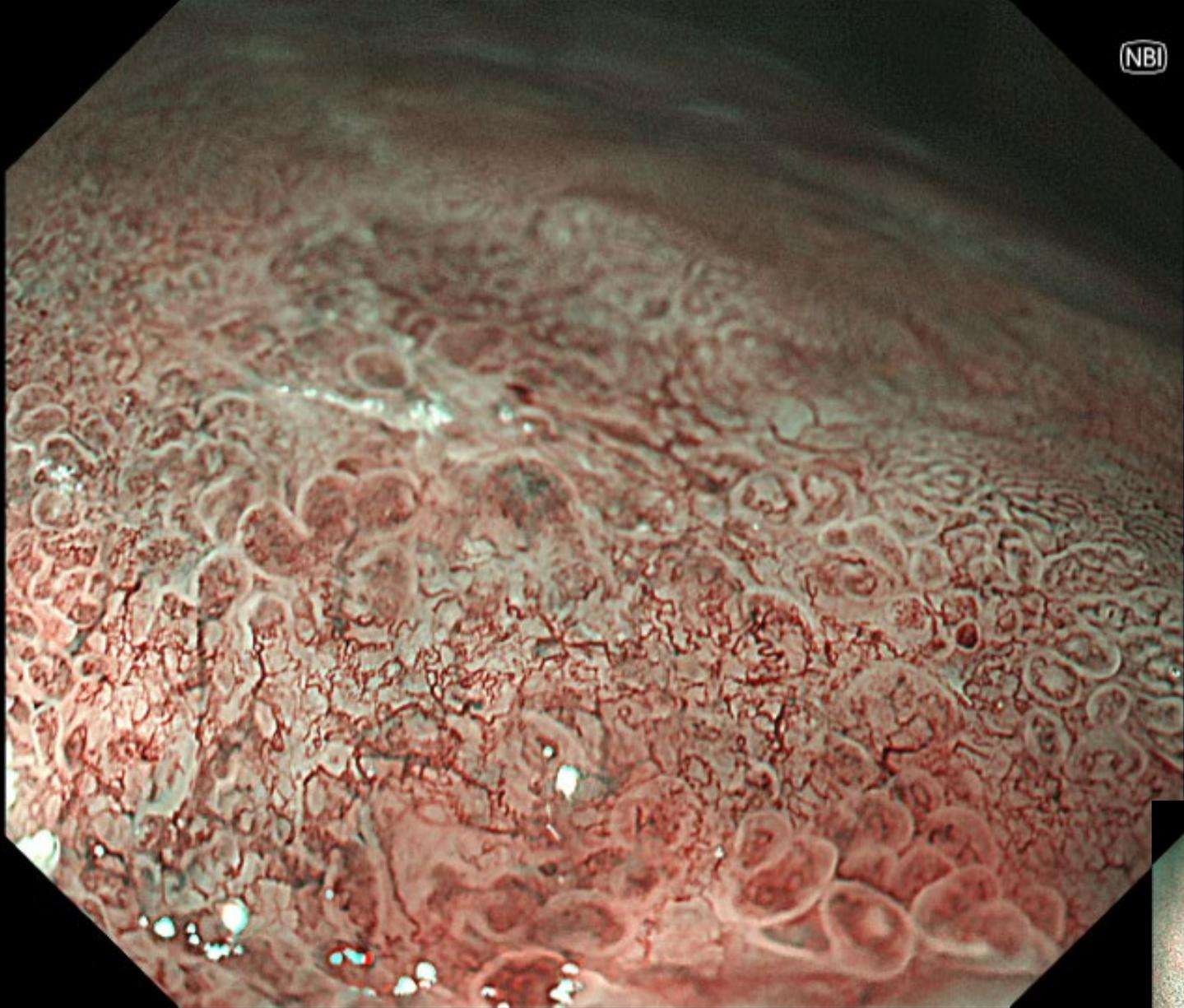

NBI



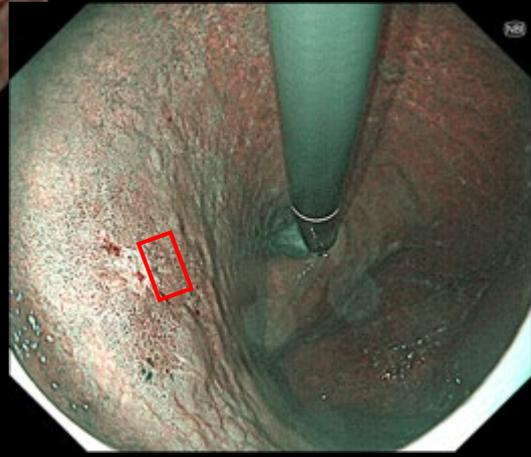

NBI

# 内視鏡診断

早期胃癌 (体中部後壁)

大きさ: 20mm, 0-II c, 未分化型

深達度: M, UL0

NBI観察: DL(±) IMSP(+) IMVP(+)

ESD

陰性生検







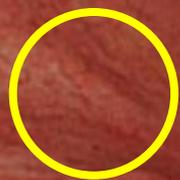

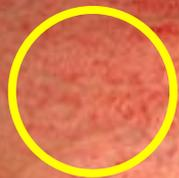

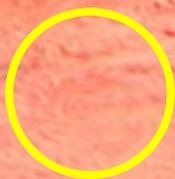

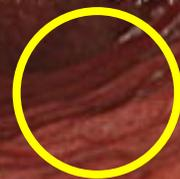

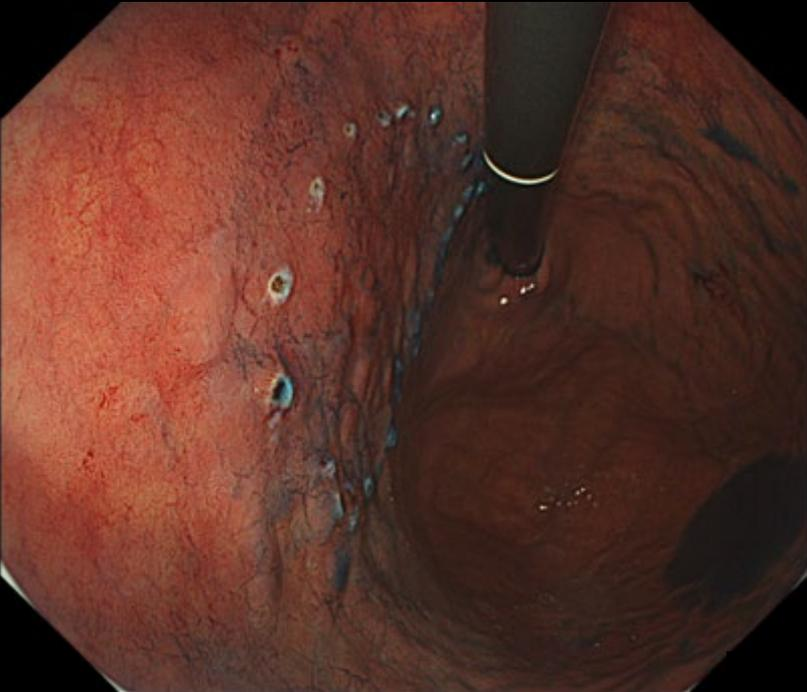

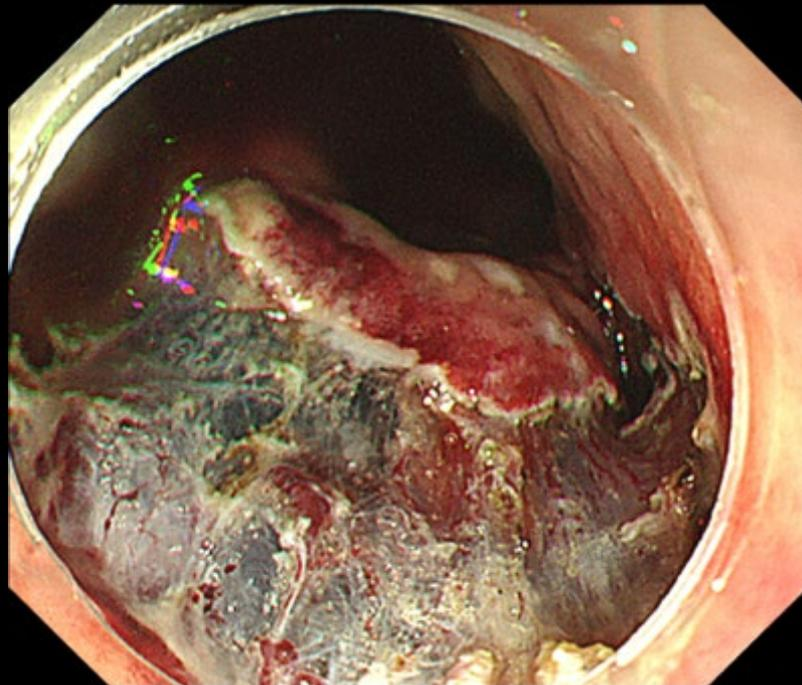

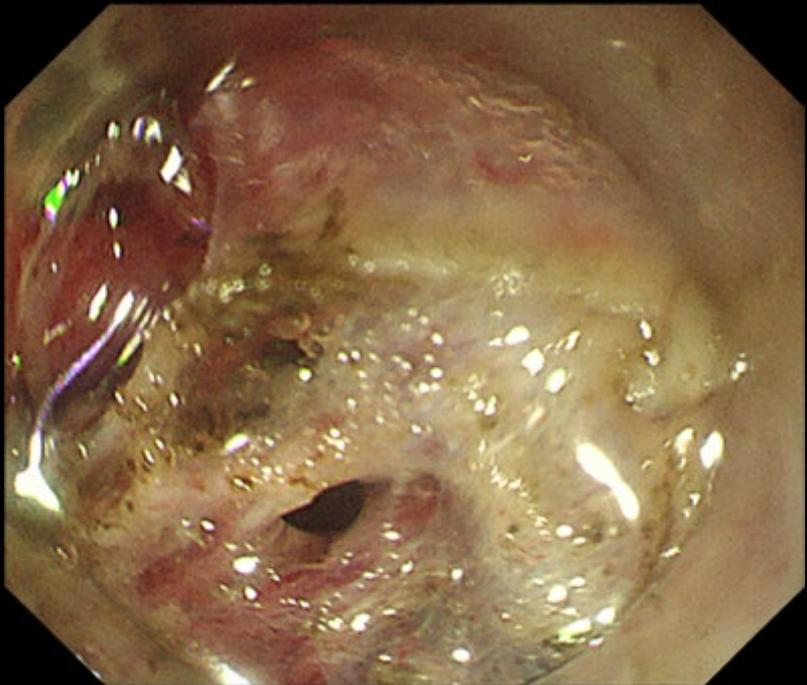

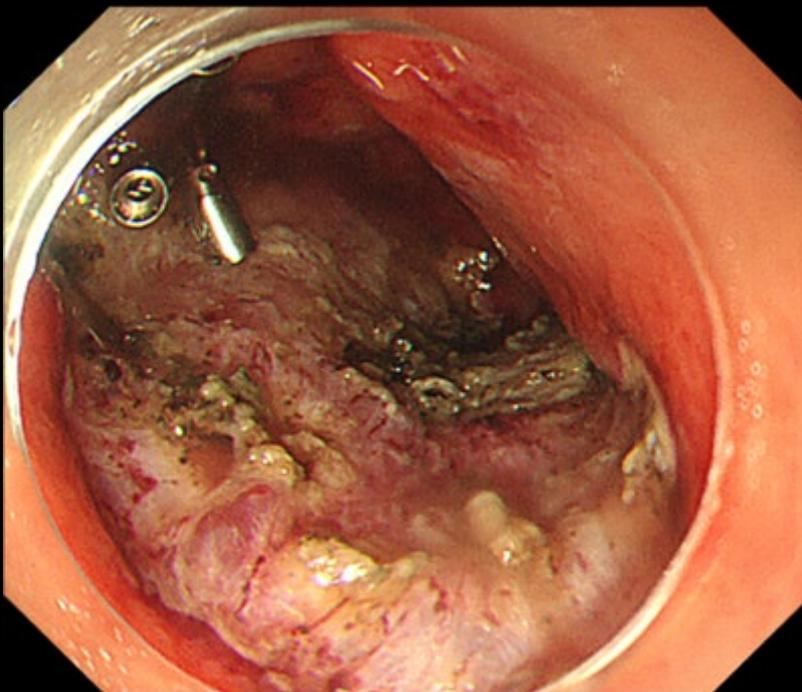

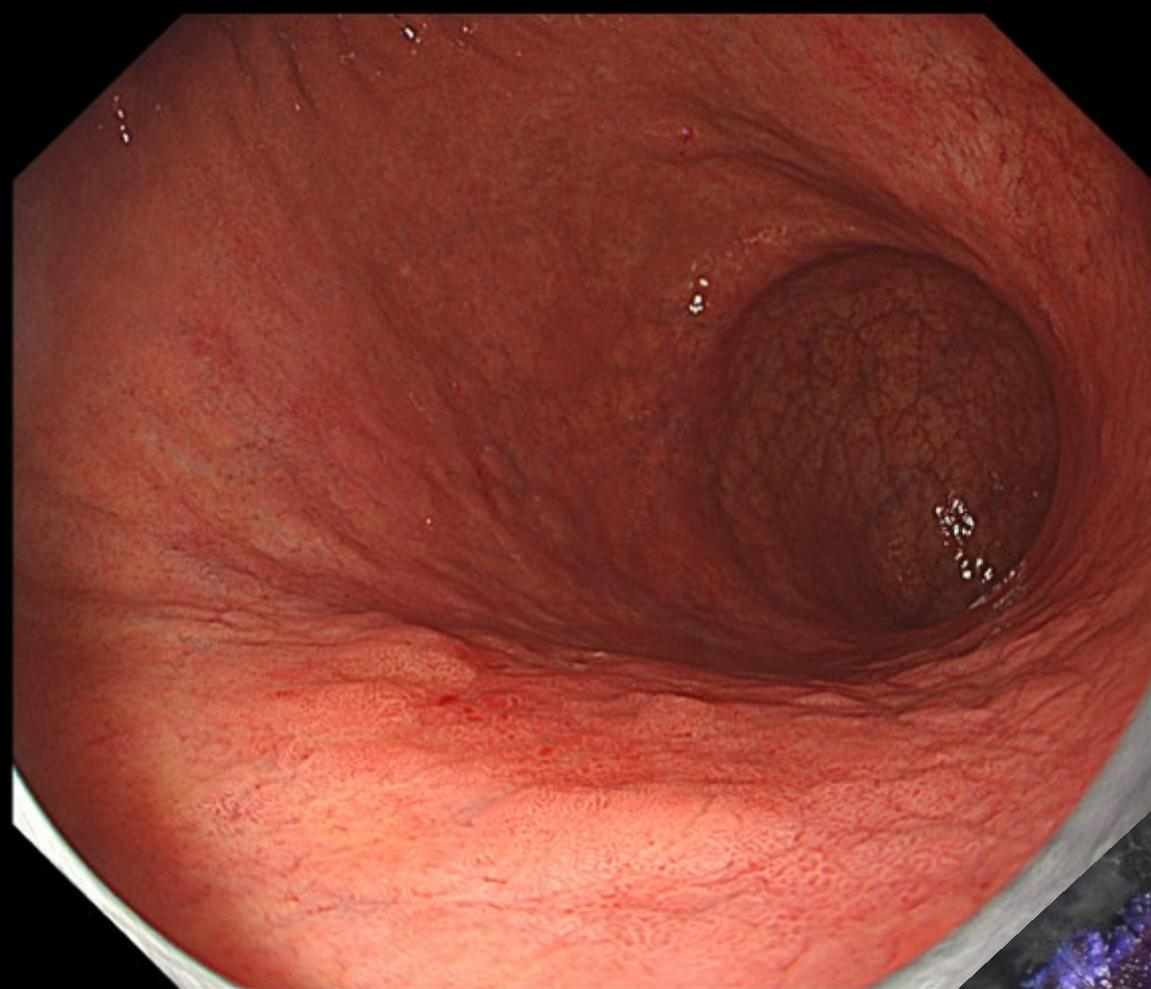

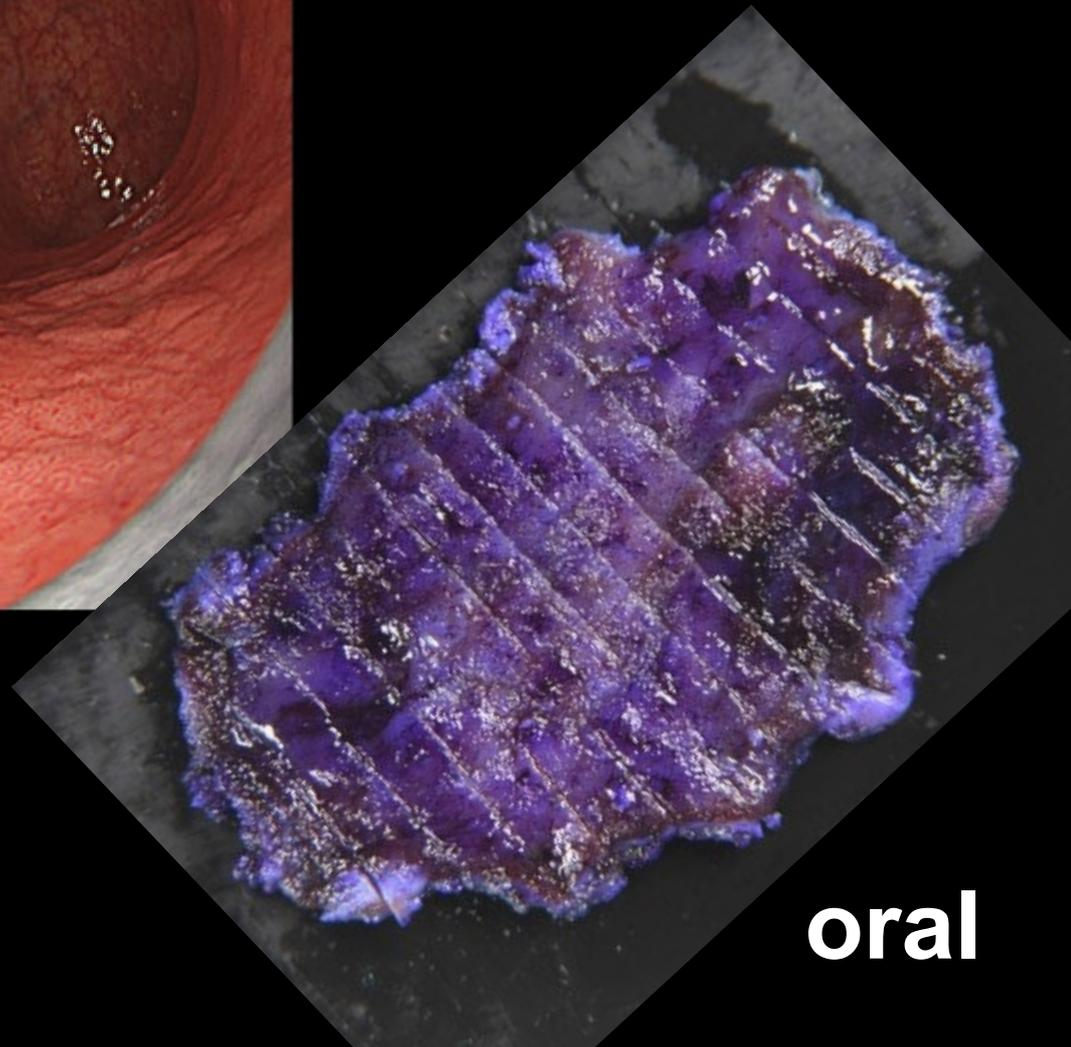

oral



14

1

**oral**



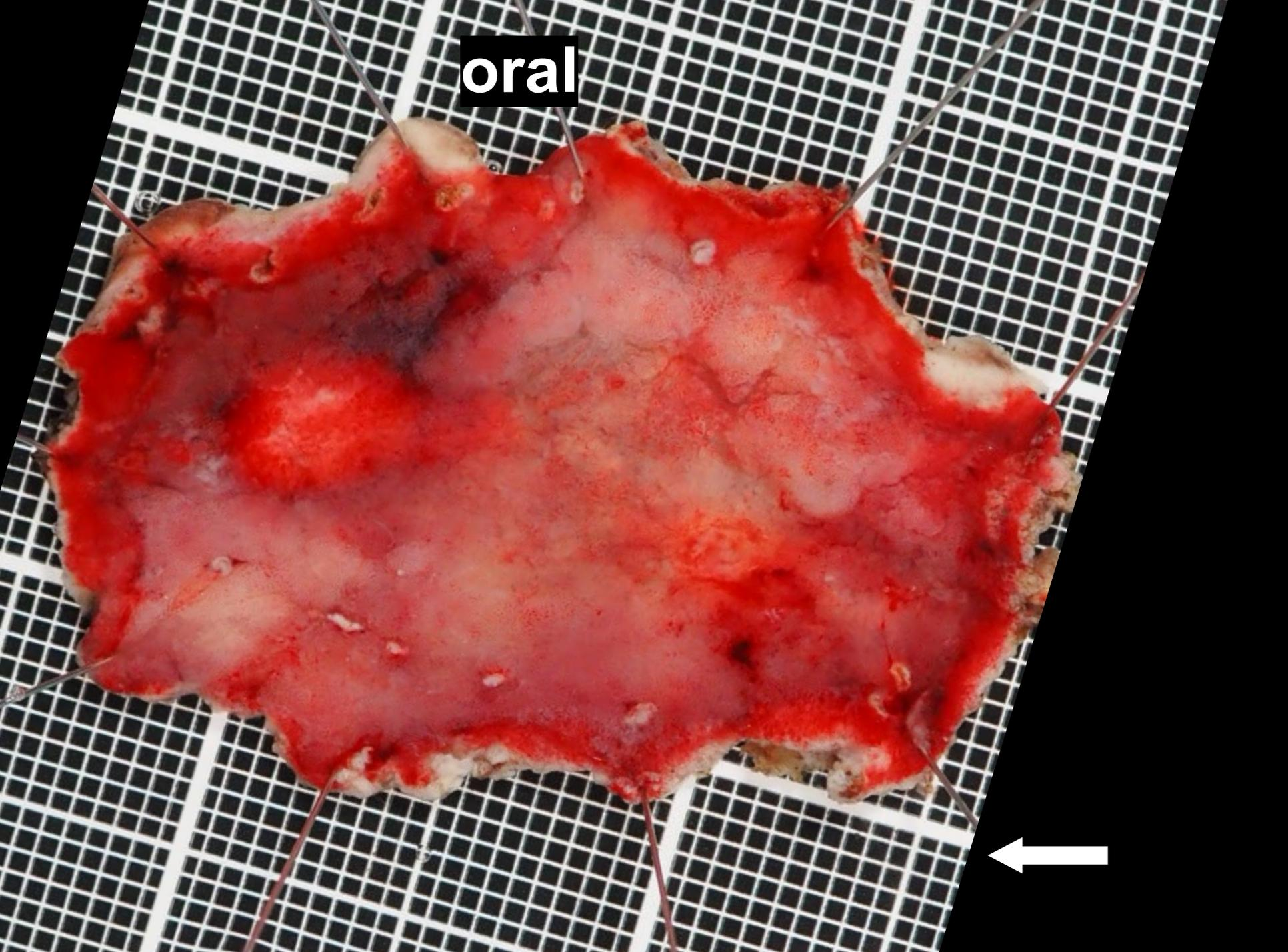

**oral**



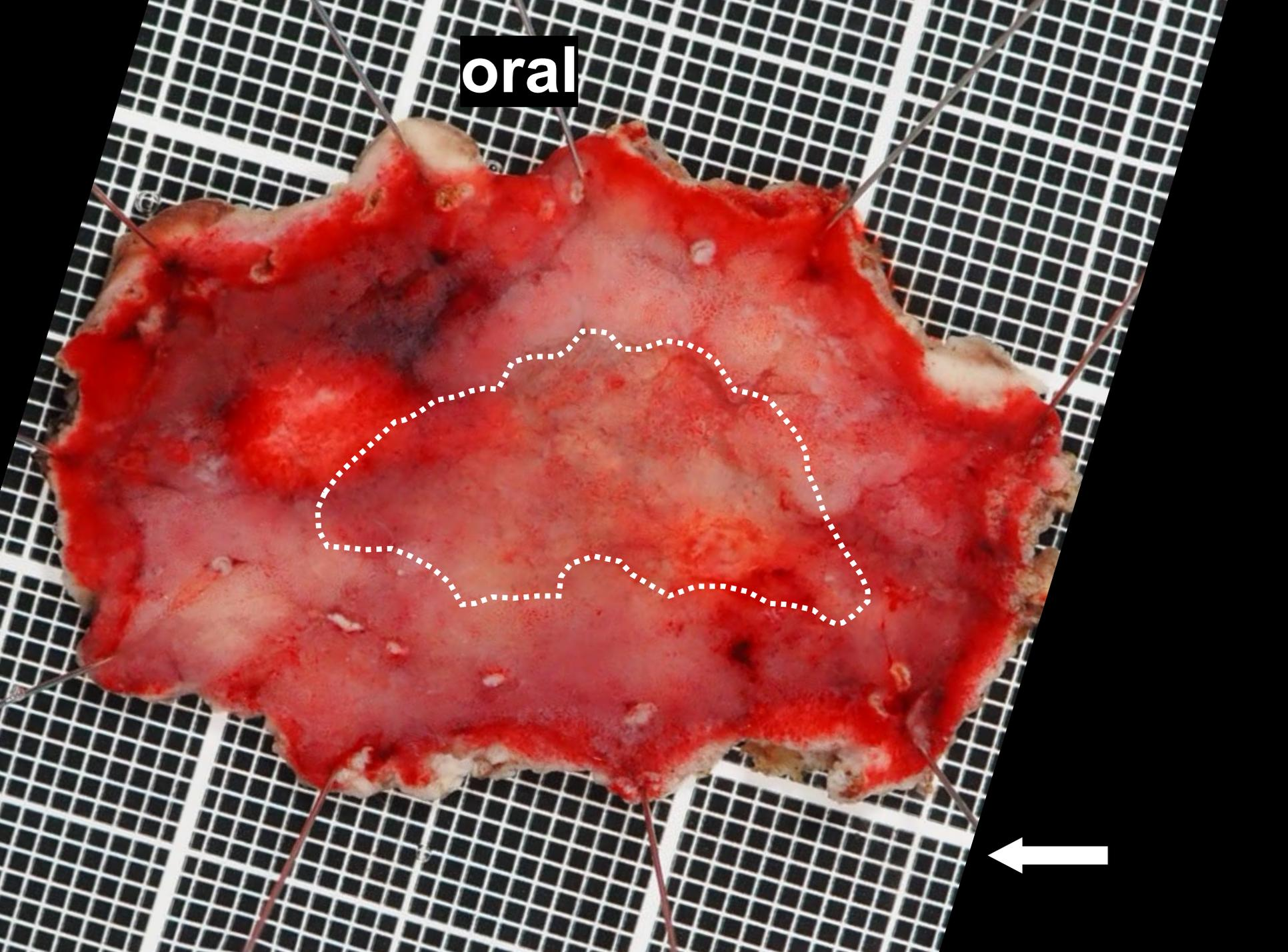

oral

14 13 12 11 10 9 8 7 6 5 4 3 2 1





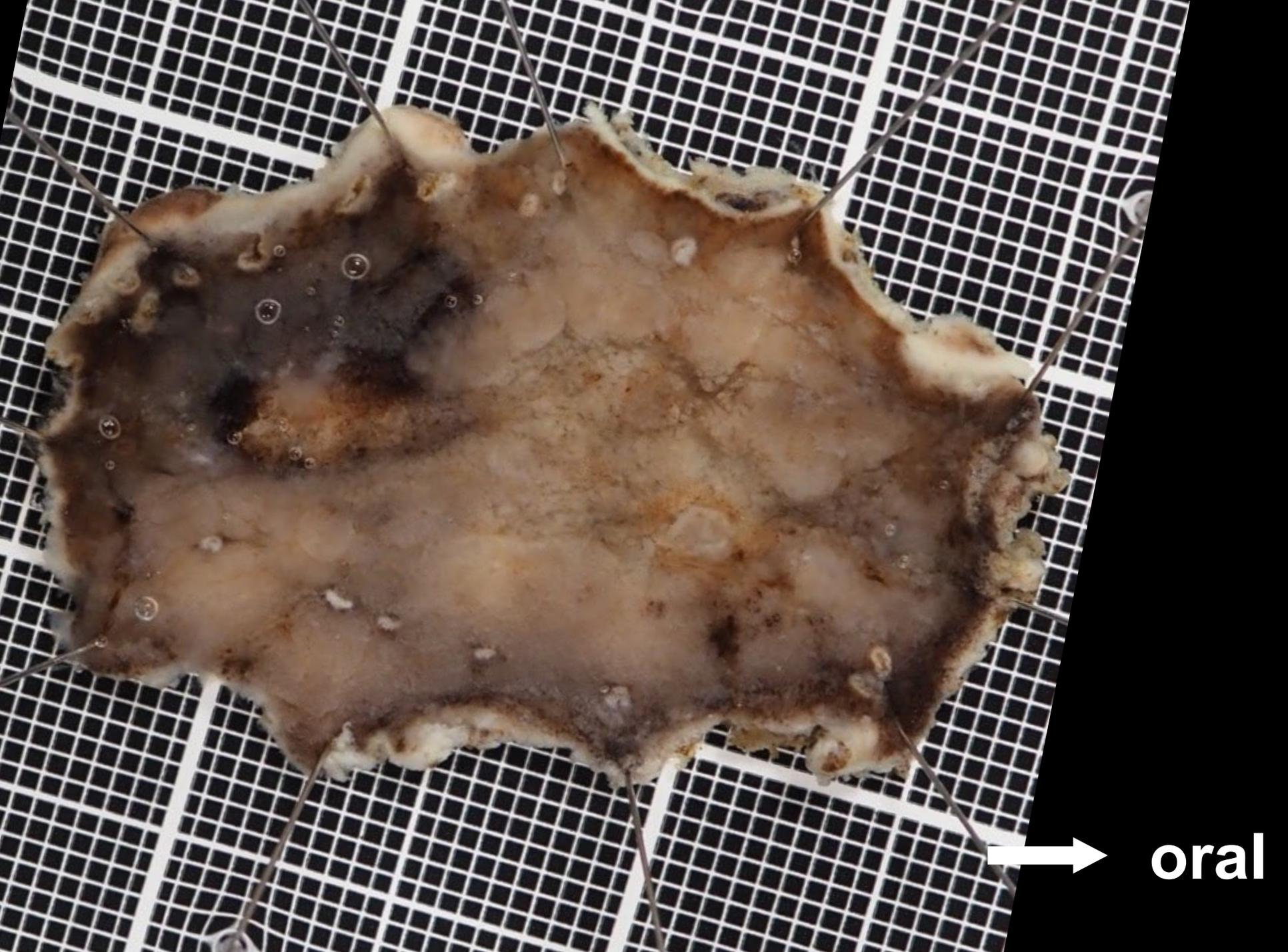

**oral**



**oral**

oral

- 14
- 13
- 12
- 11
- 10
- 9
- 8
- 7
- 6
- 5
- 4
- 3
- 2
- 1



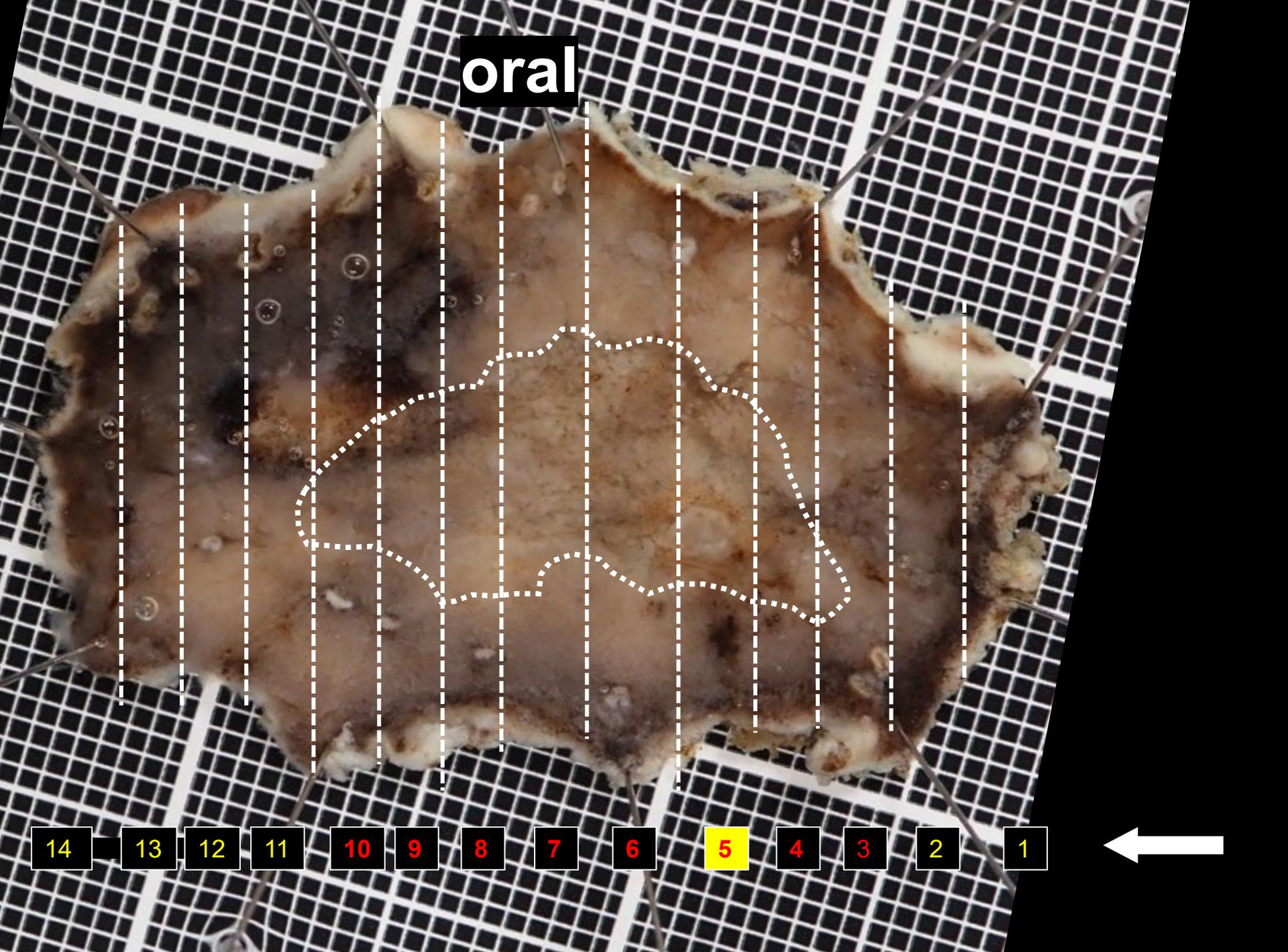

oral

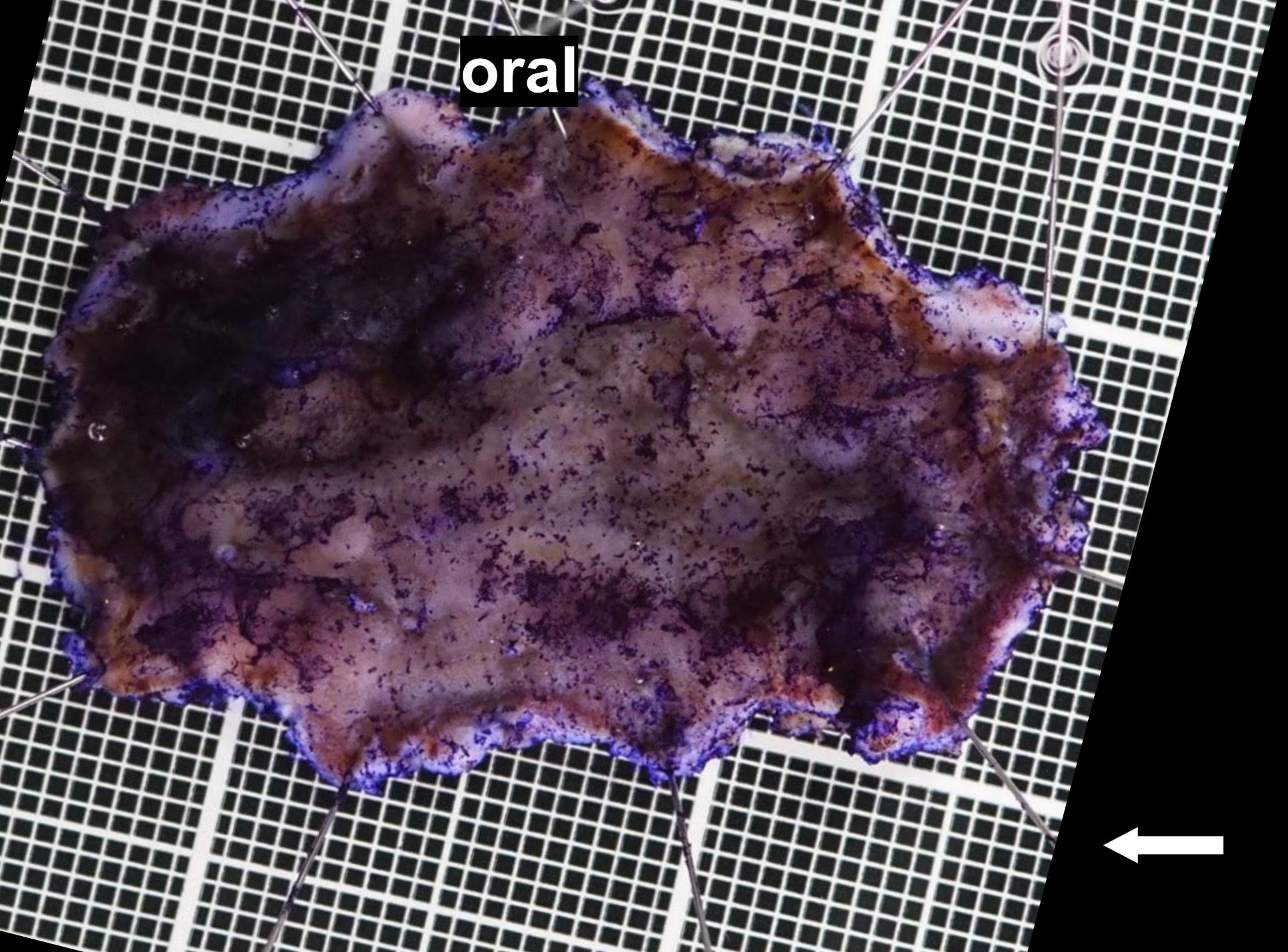

oral



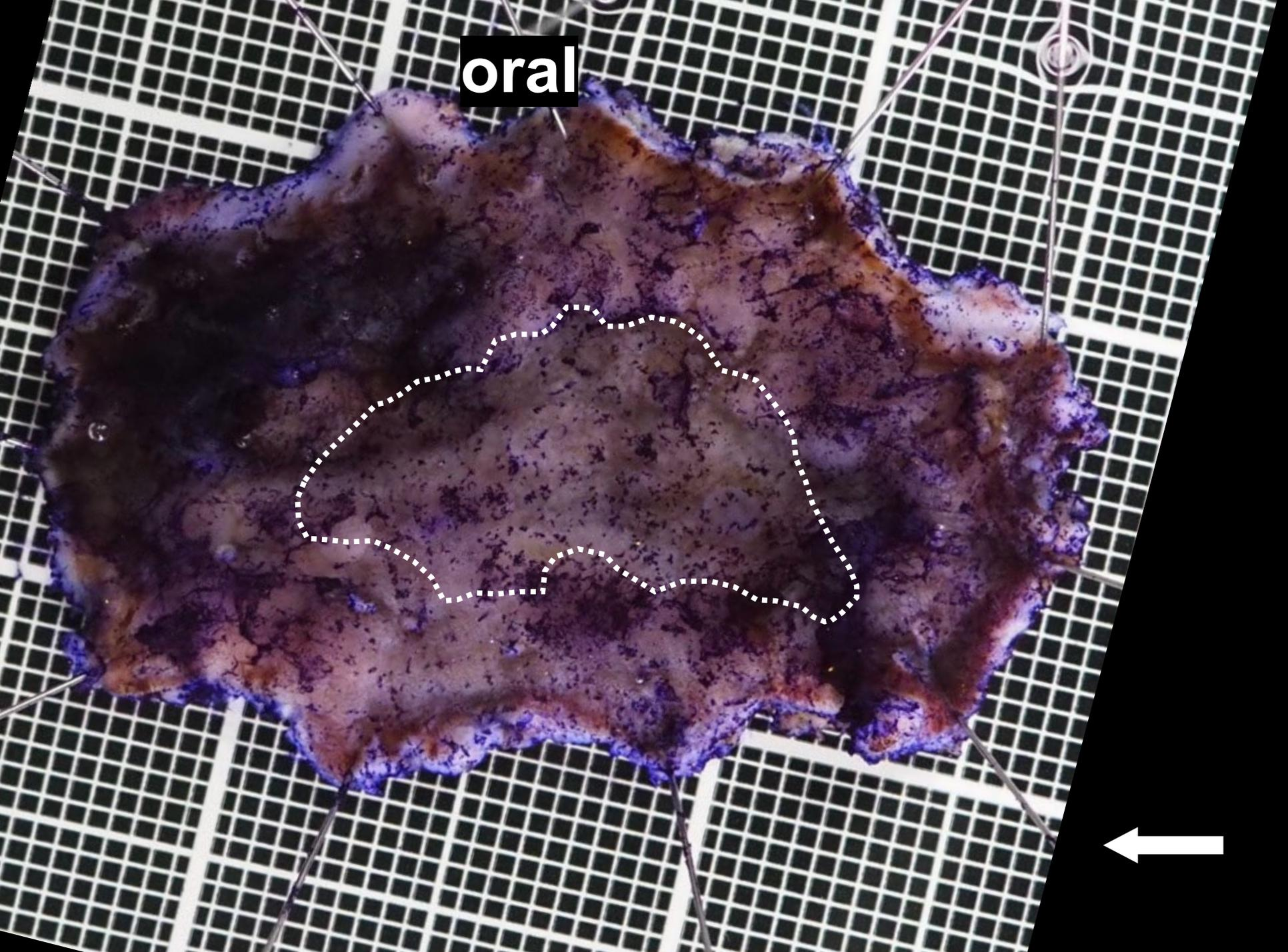

oral

14 13 12 11 10 9 8 7 6 5 4 3 2 1

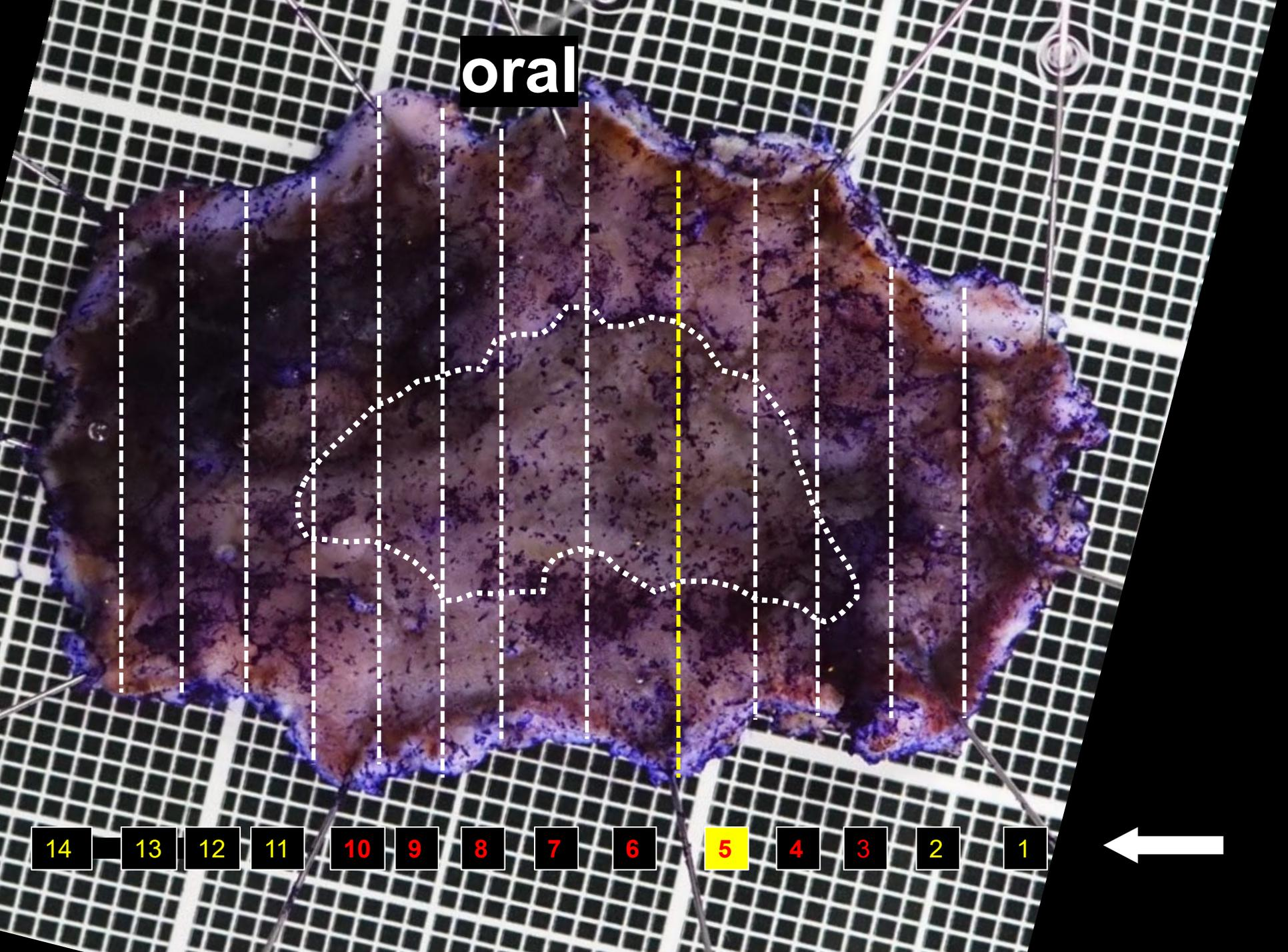

oral

14 13 12 11 10 9 8 7 6 5 4 3 2 1



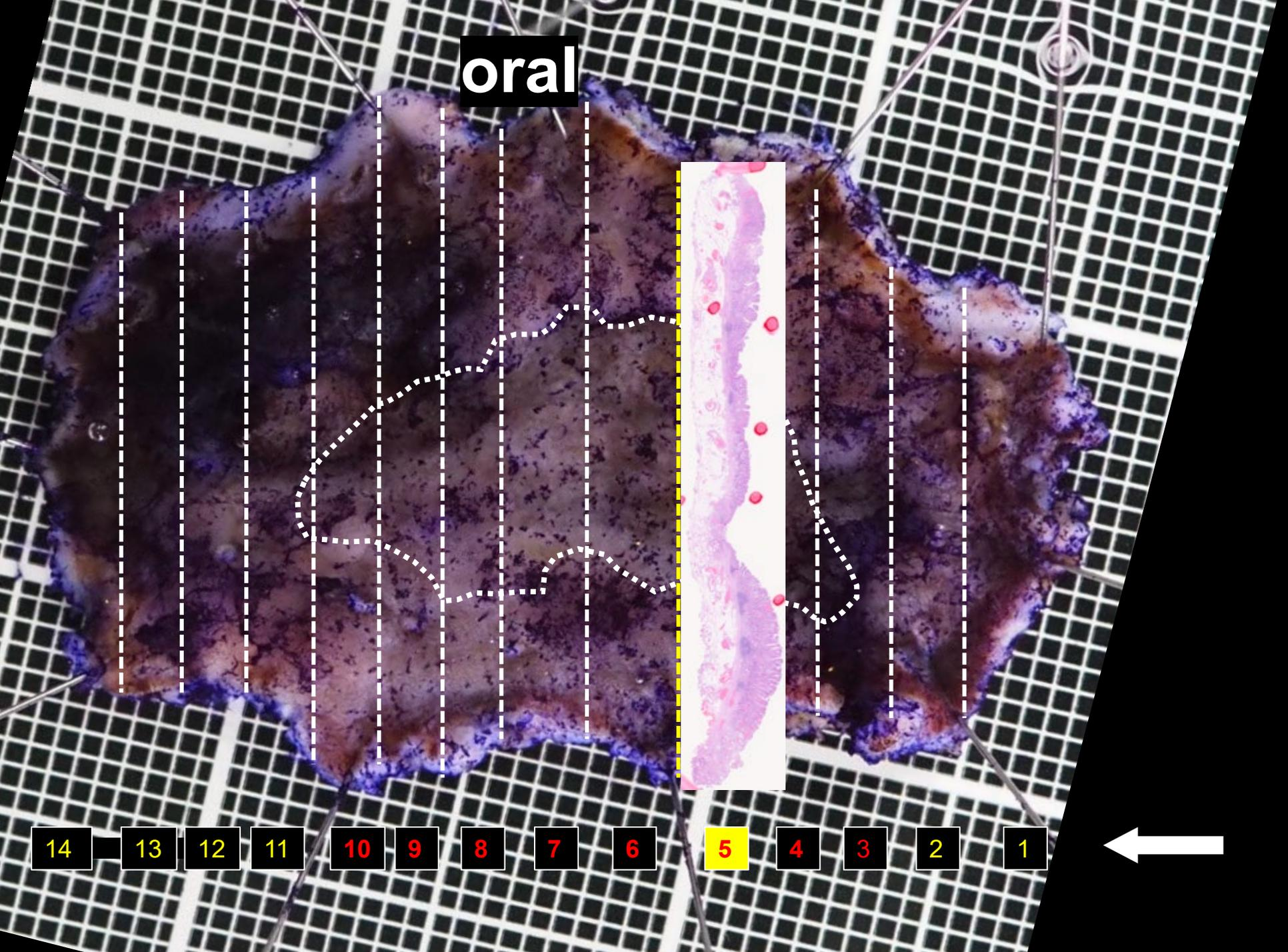

5

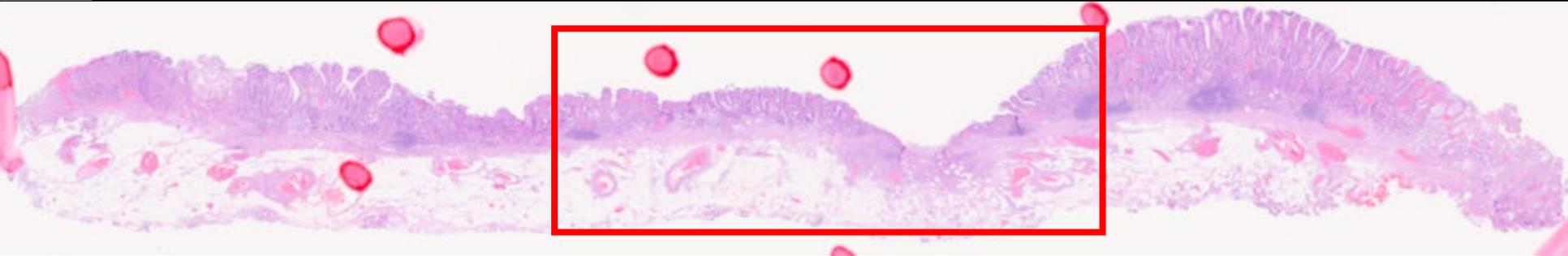

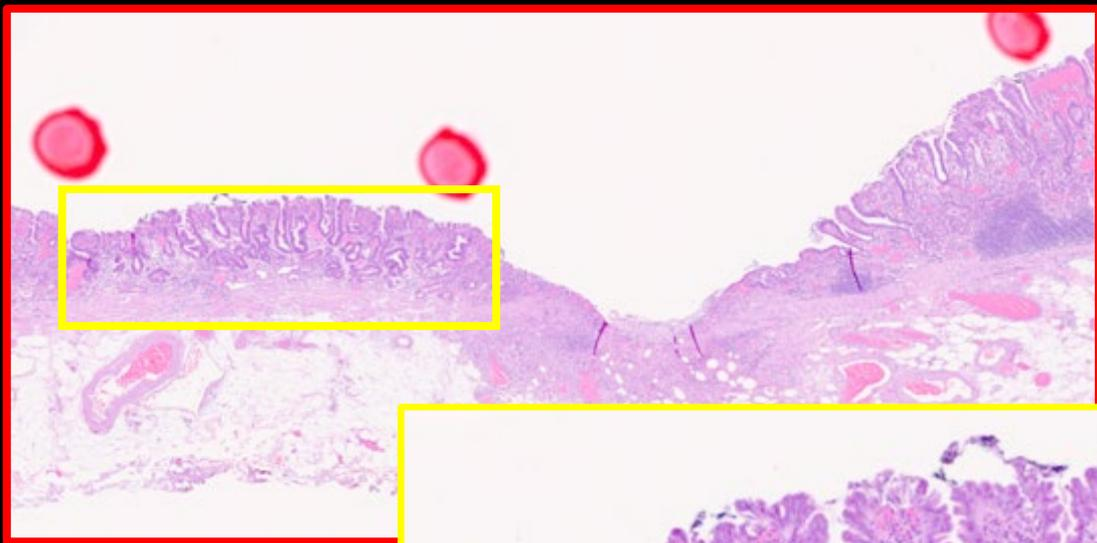

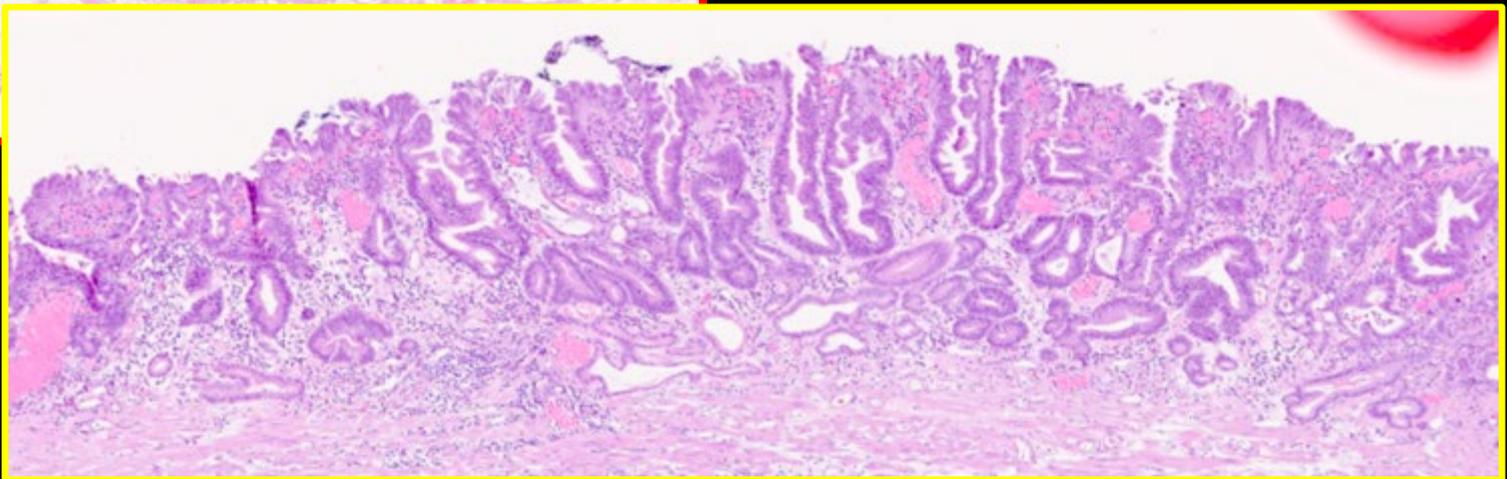

5

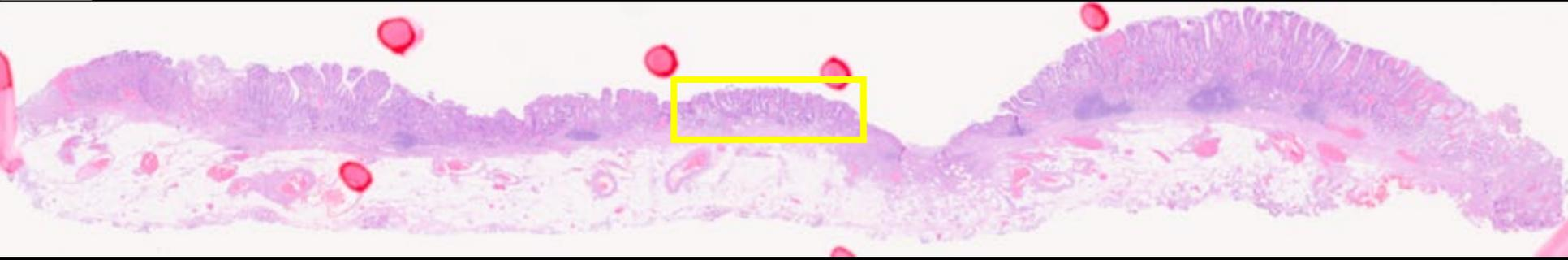

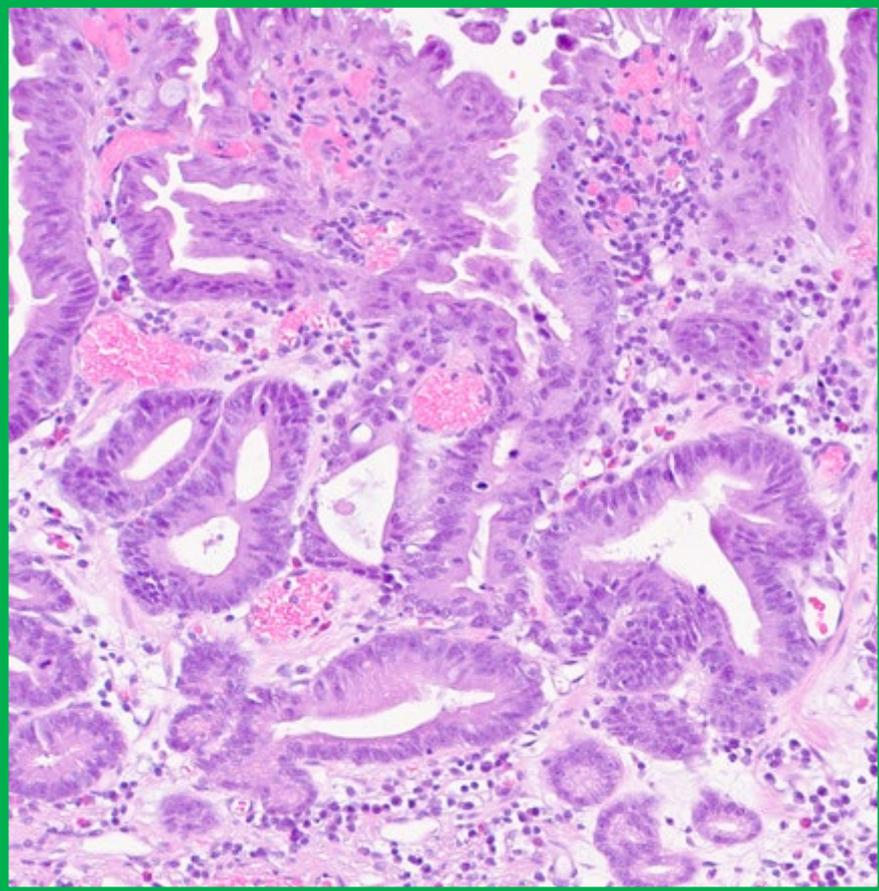

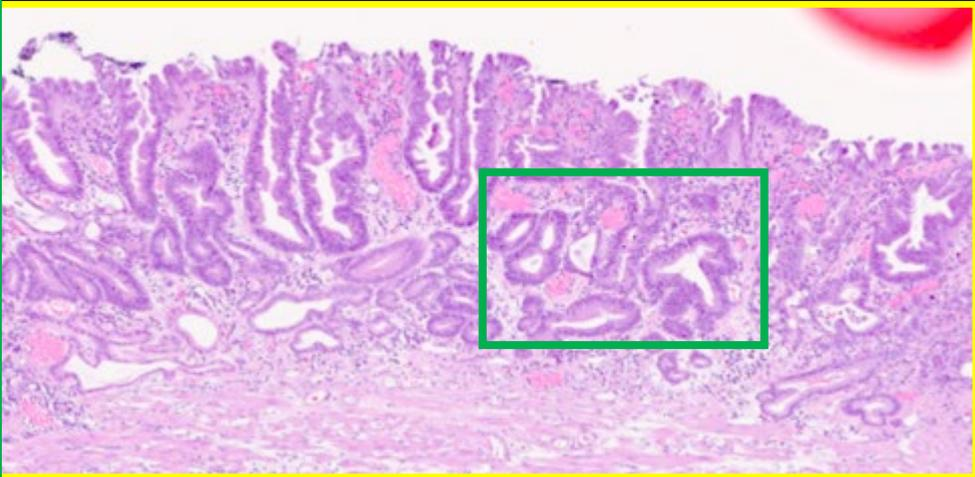

tub2

5

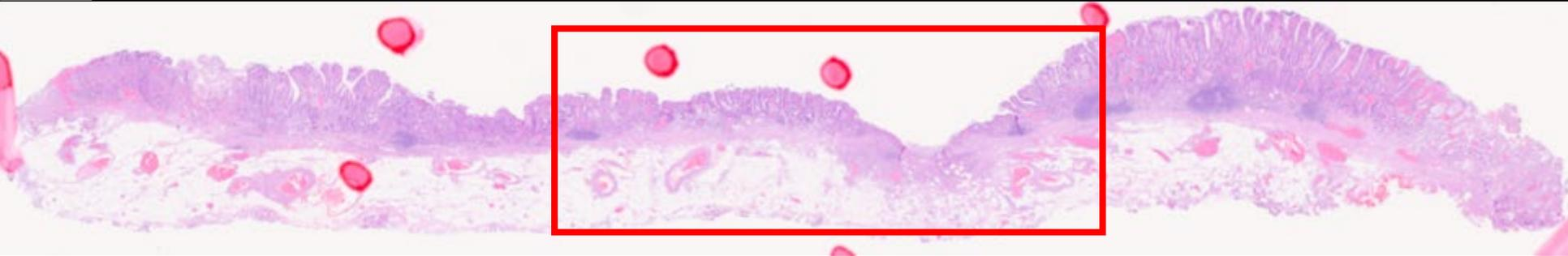

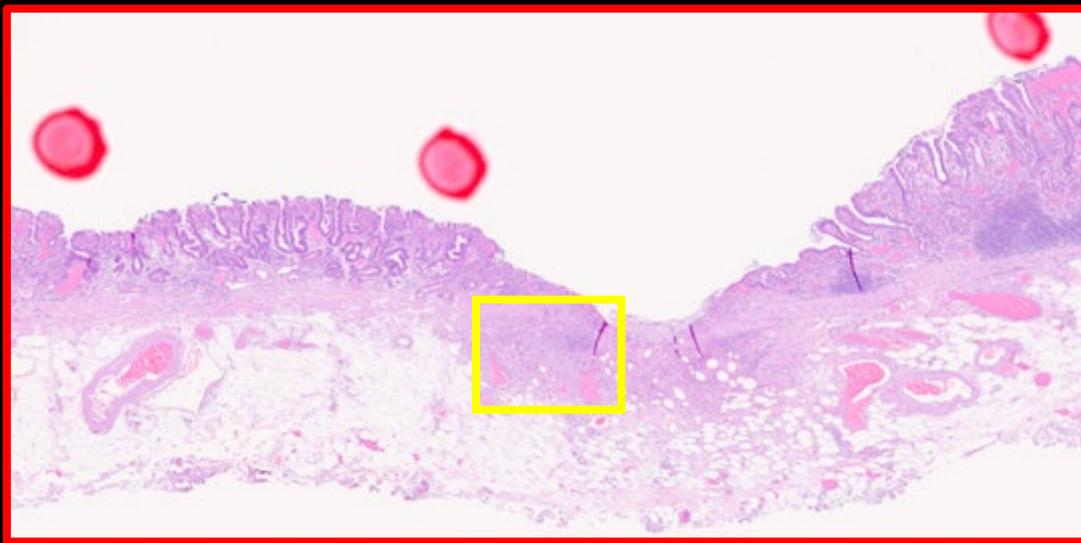

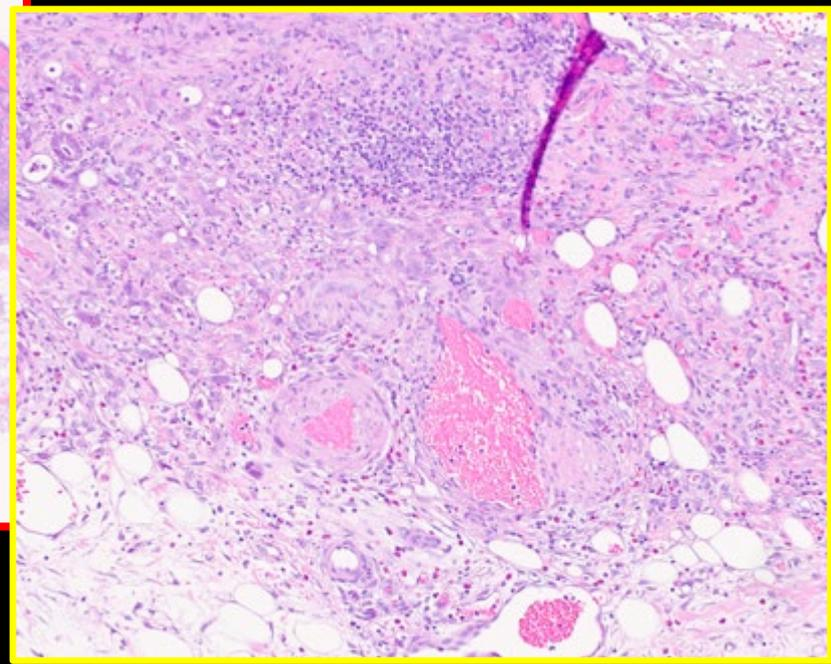

5

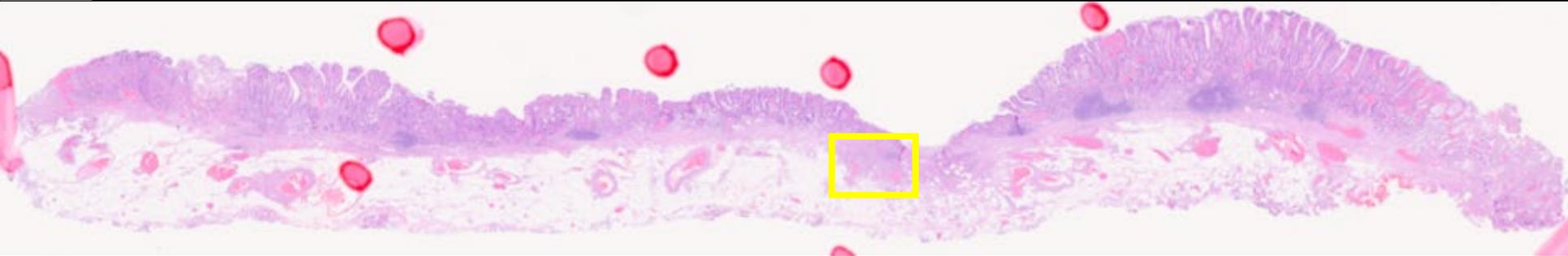

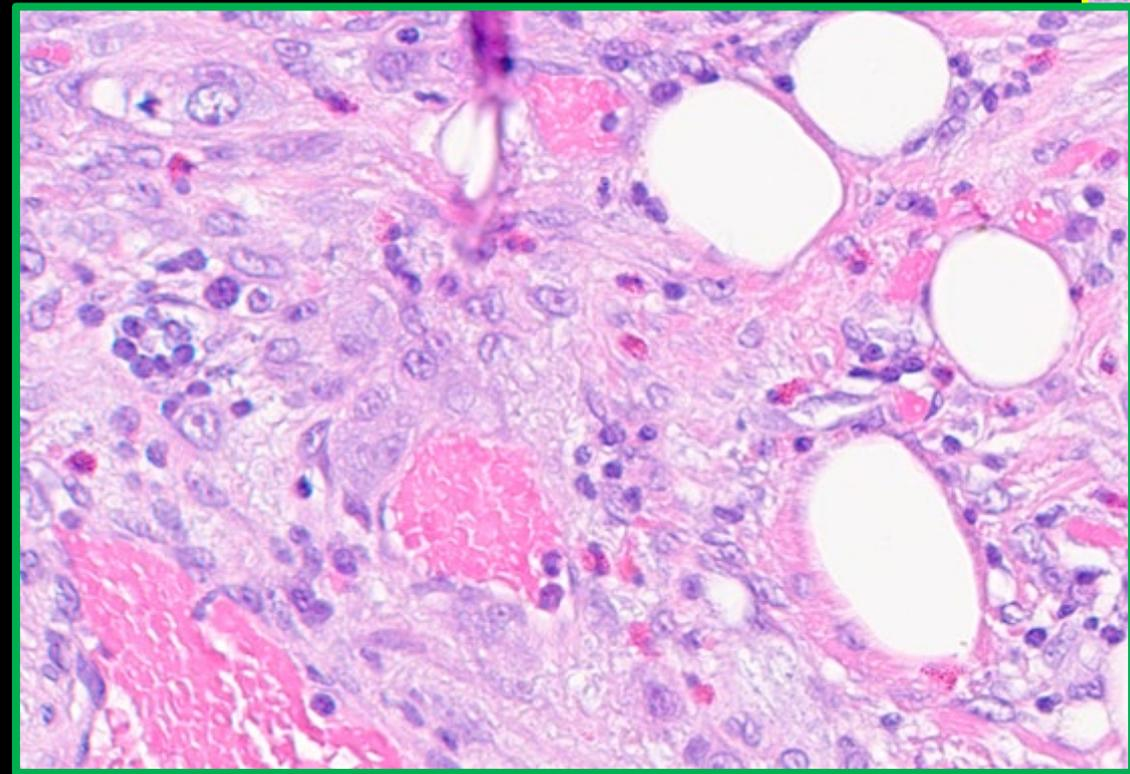

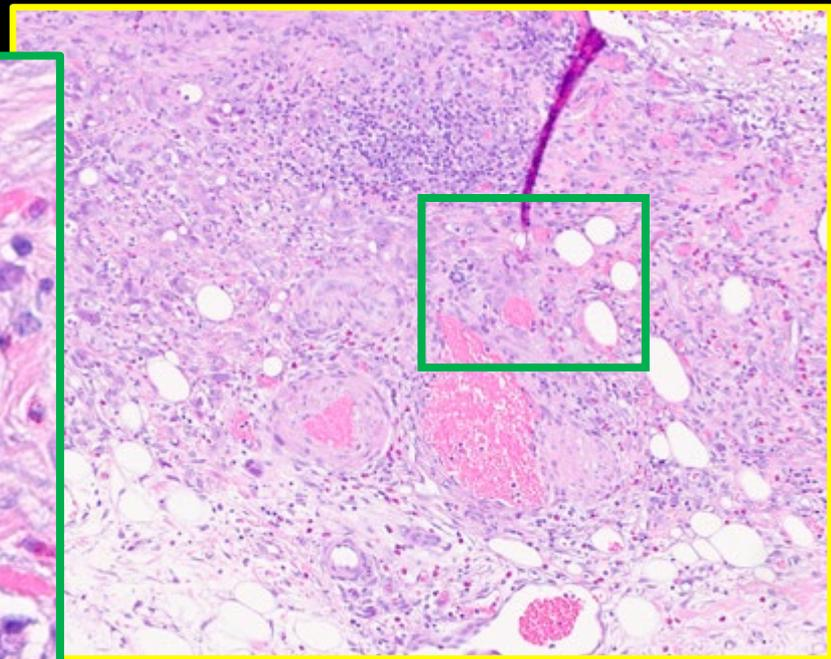

por2

5



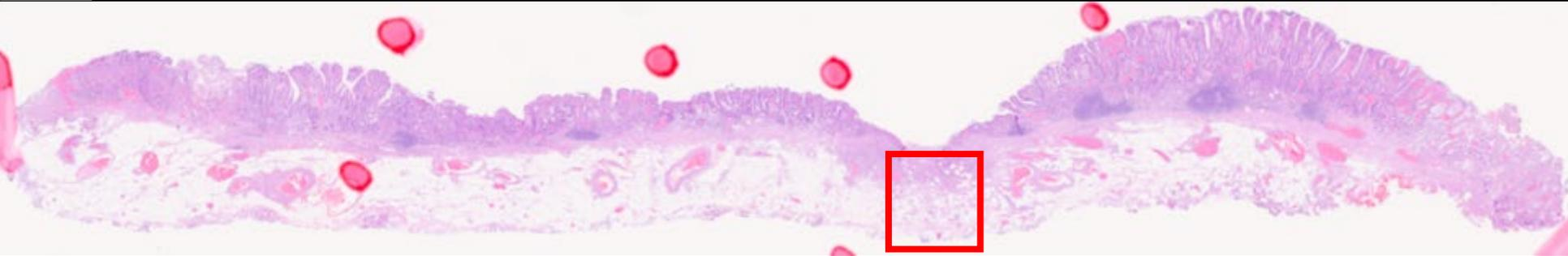

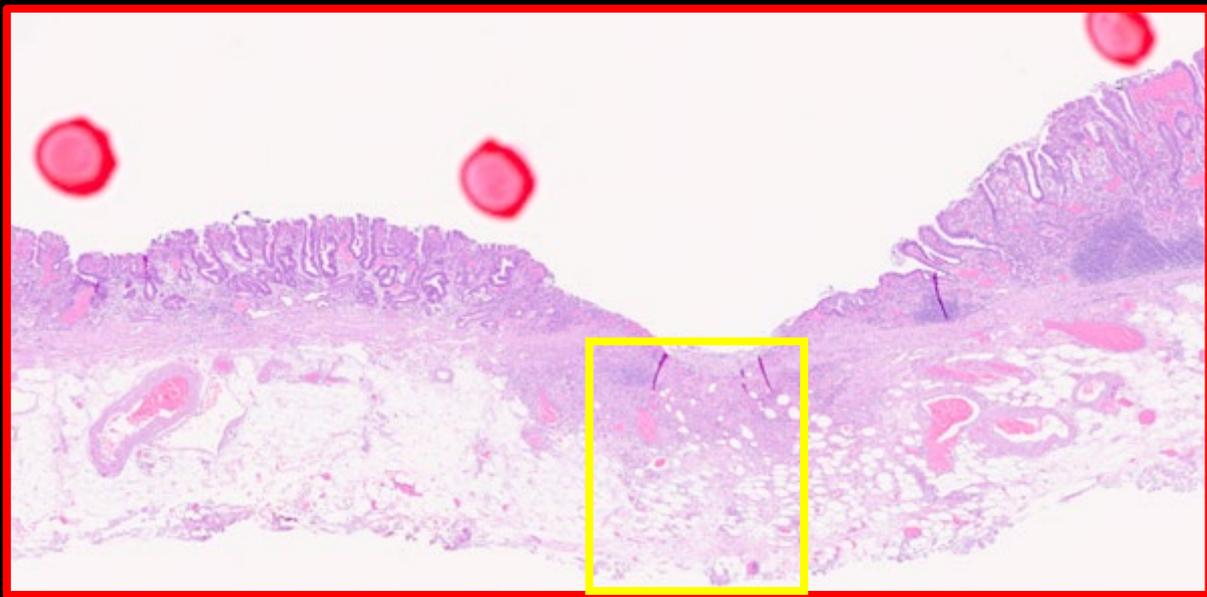

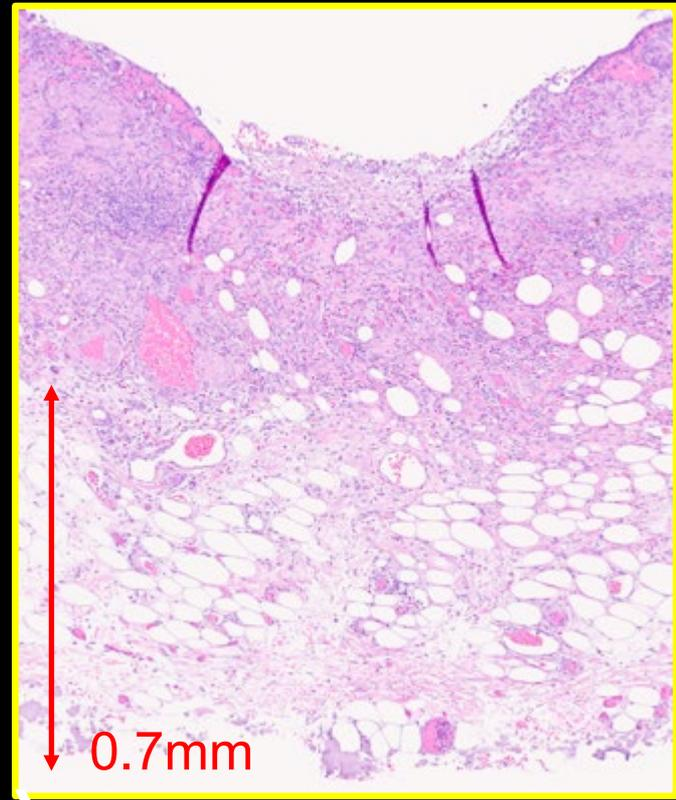

pVM0(0.7mm)

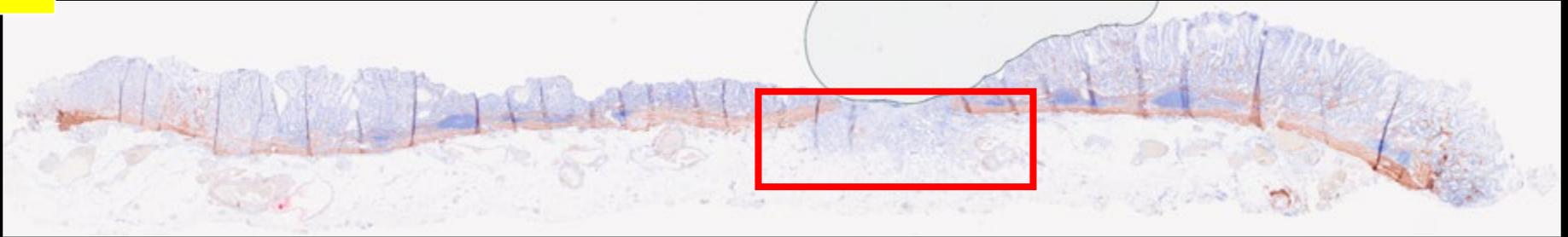

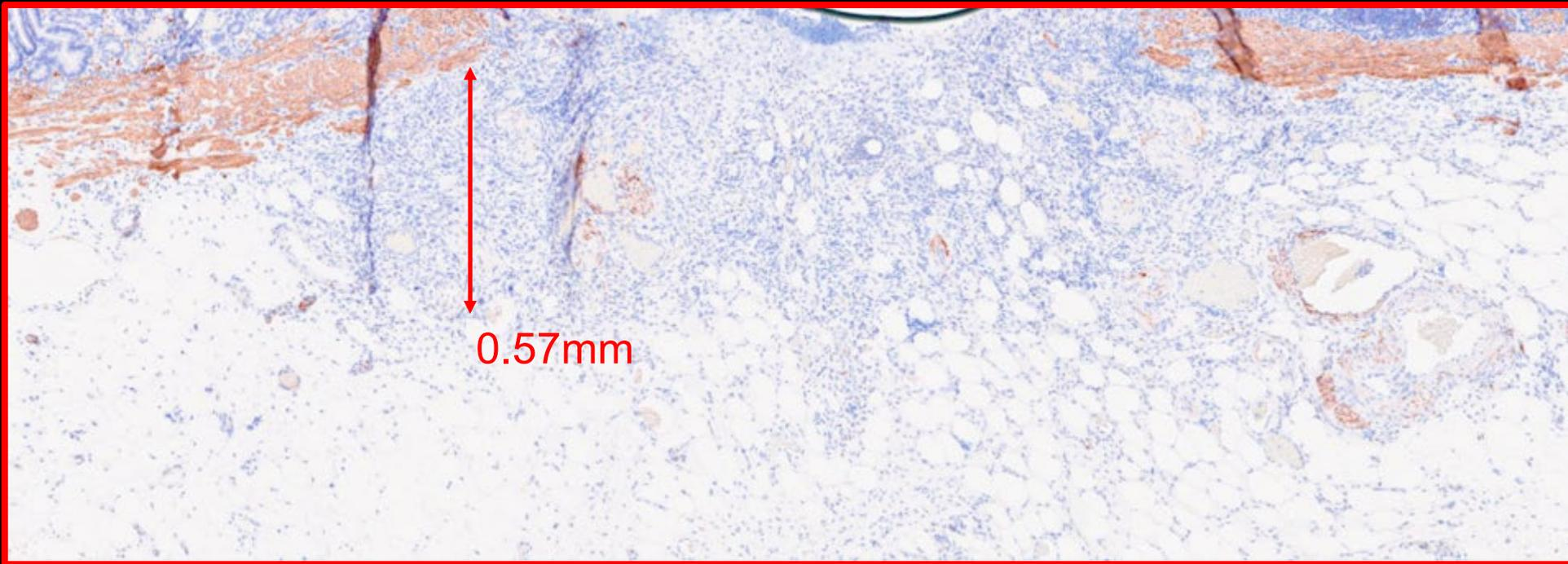

粘膜筋板の断裂あり (UL1)

粘膜筋板～浸潤最深部での距離は0.57mm (SM2)

5

D2-40



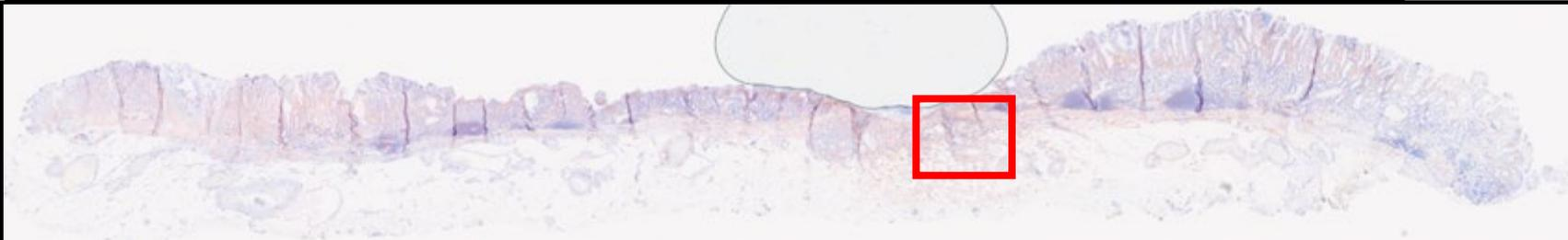

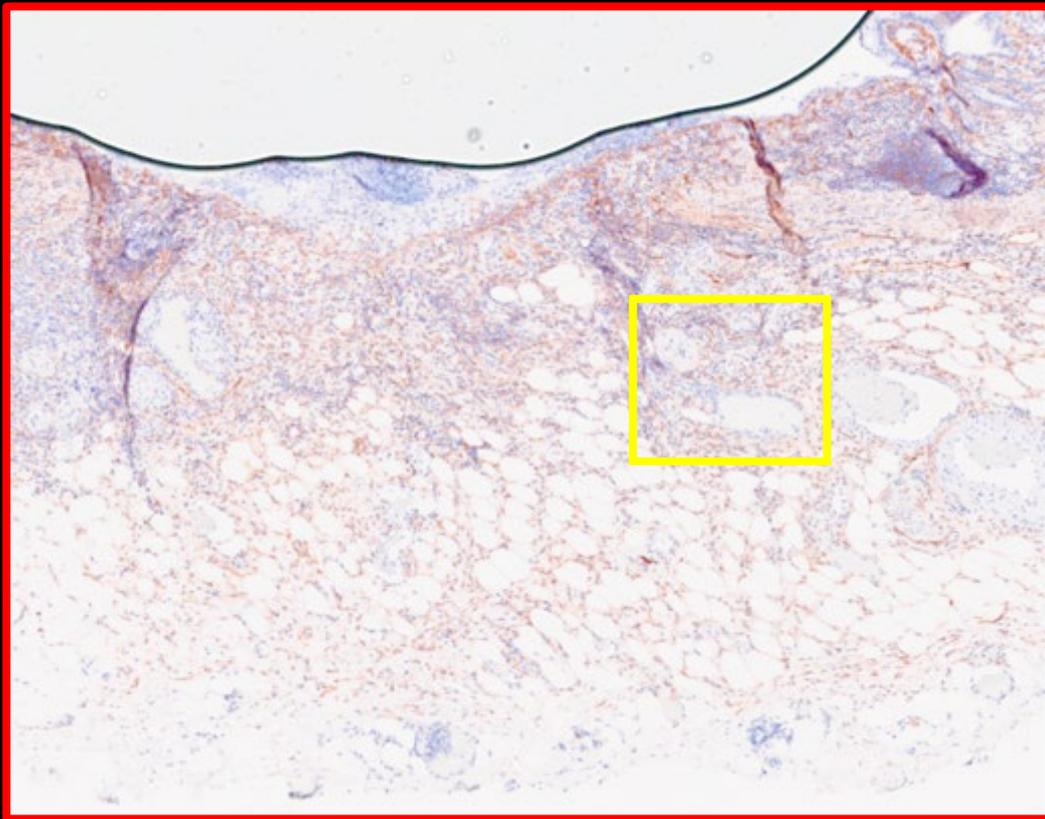

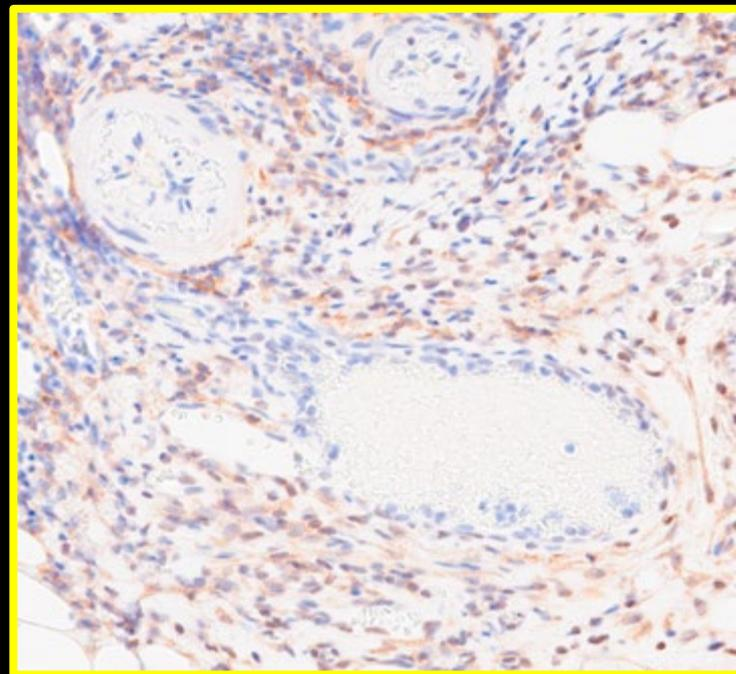

リンパ管侵襲陰性 (Ly0)



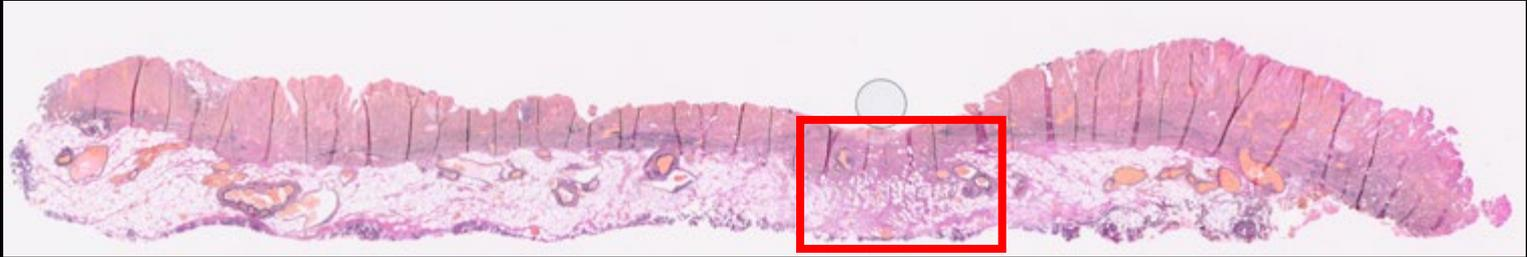

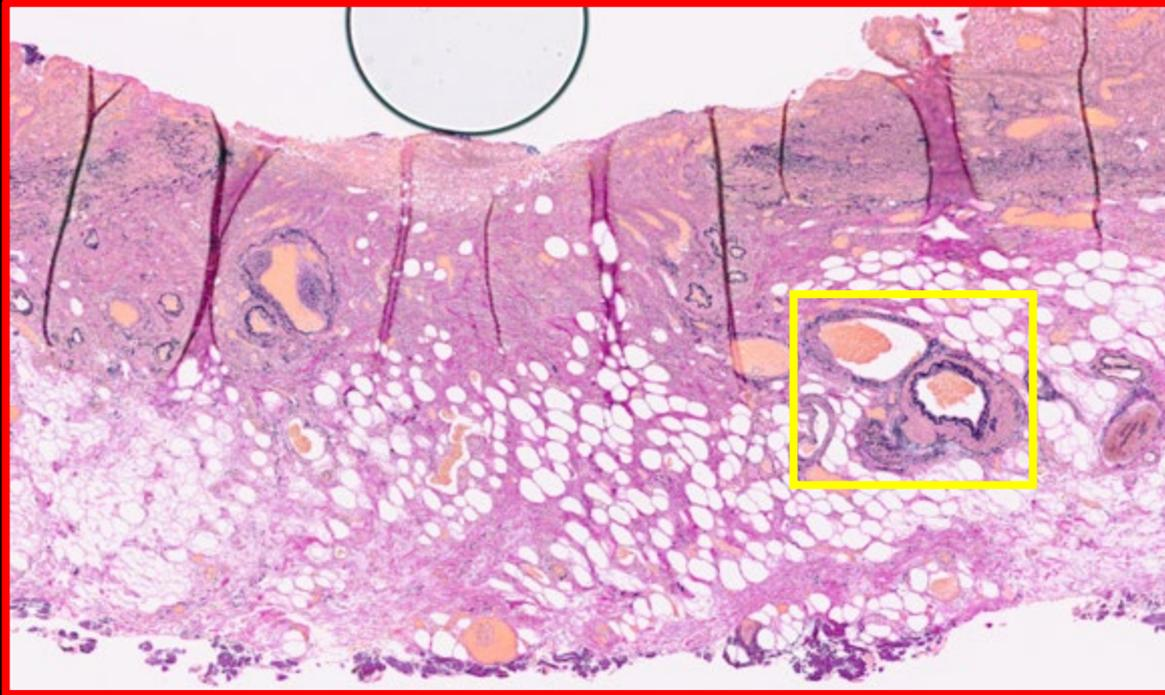

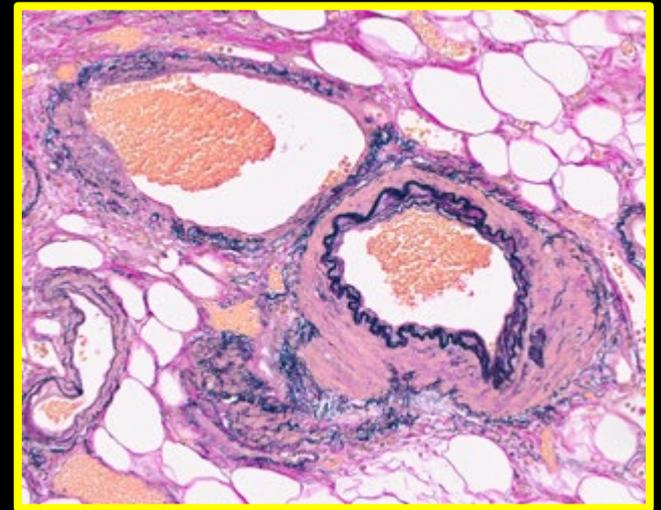

静脈侵襲陰性 (Ly0)

oral

14 13 12 11 10 9 8 7 6 5 4 3 2 1



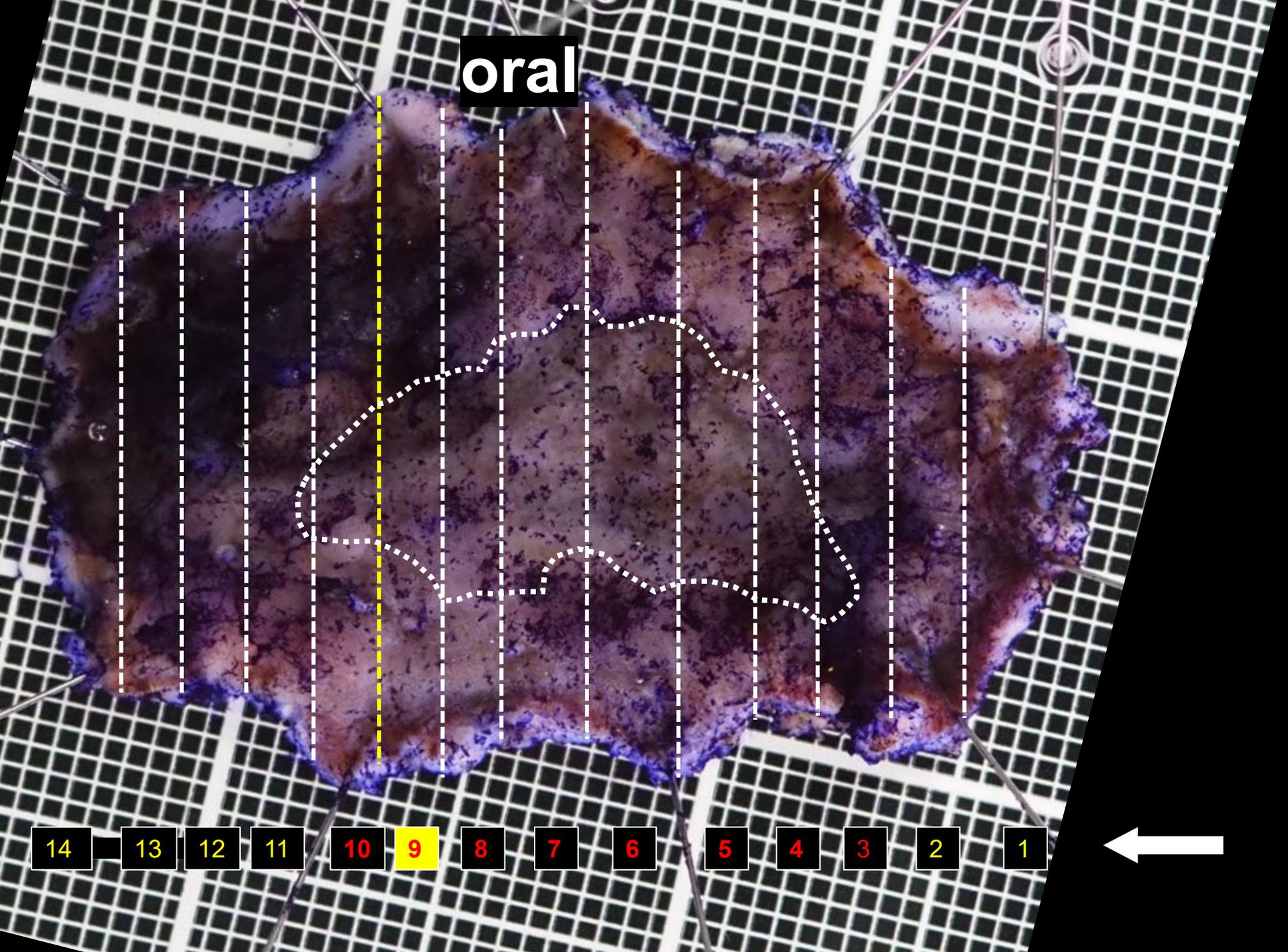

oral



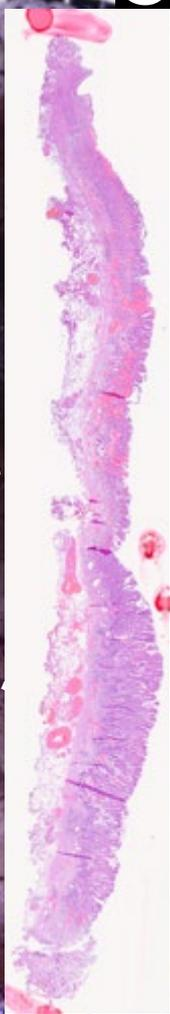

- 14
- 13
- 12
- 11
- 10
- 9
- 8
- 7
- 6
- 5
- 4
- 3
- 2
- 1



9



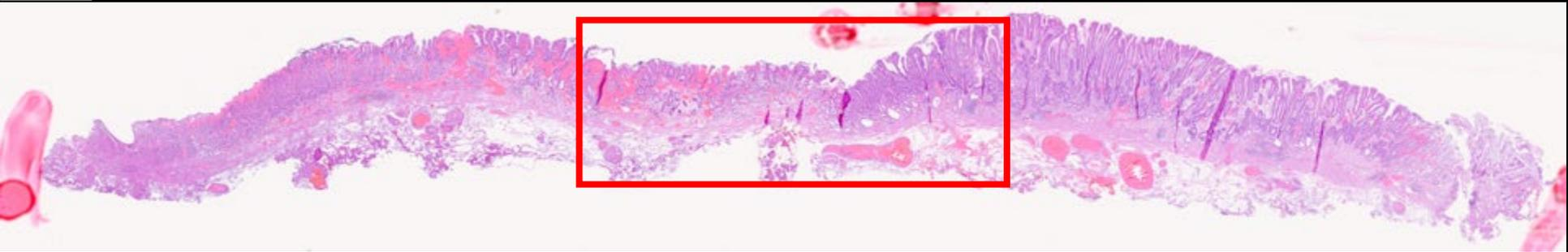

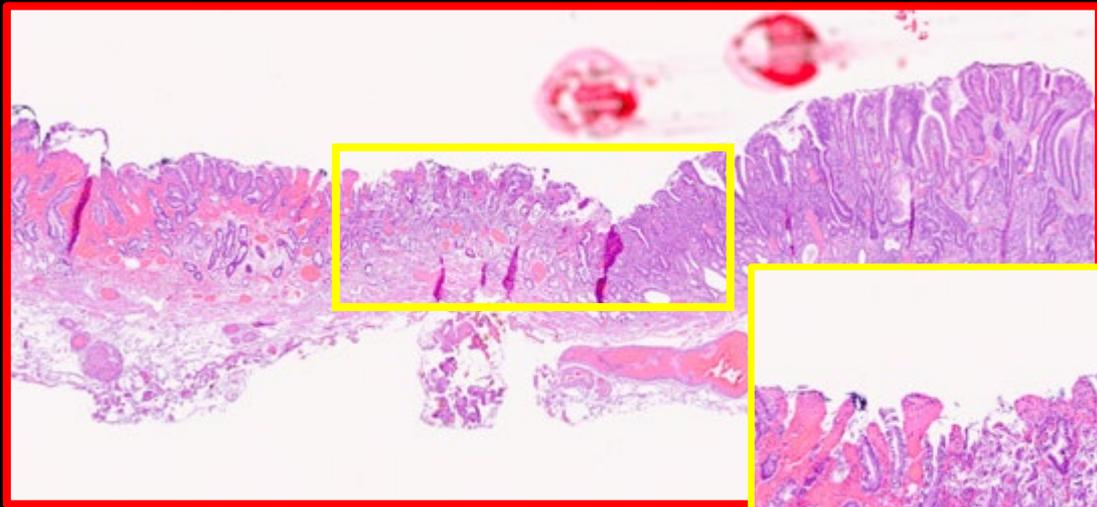

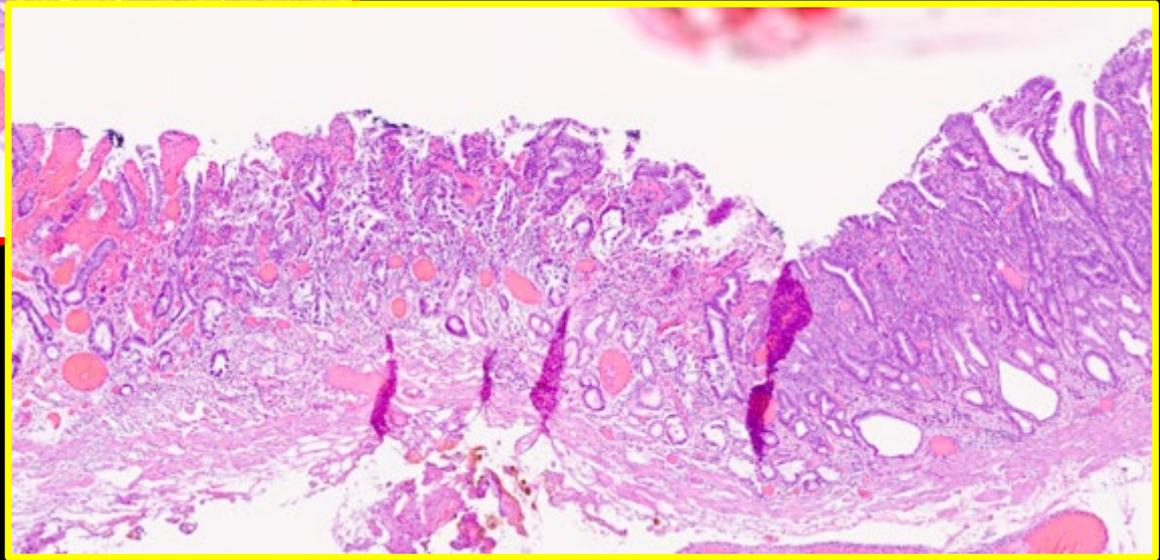

9



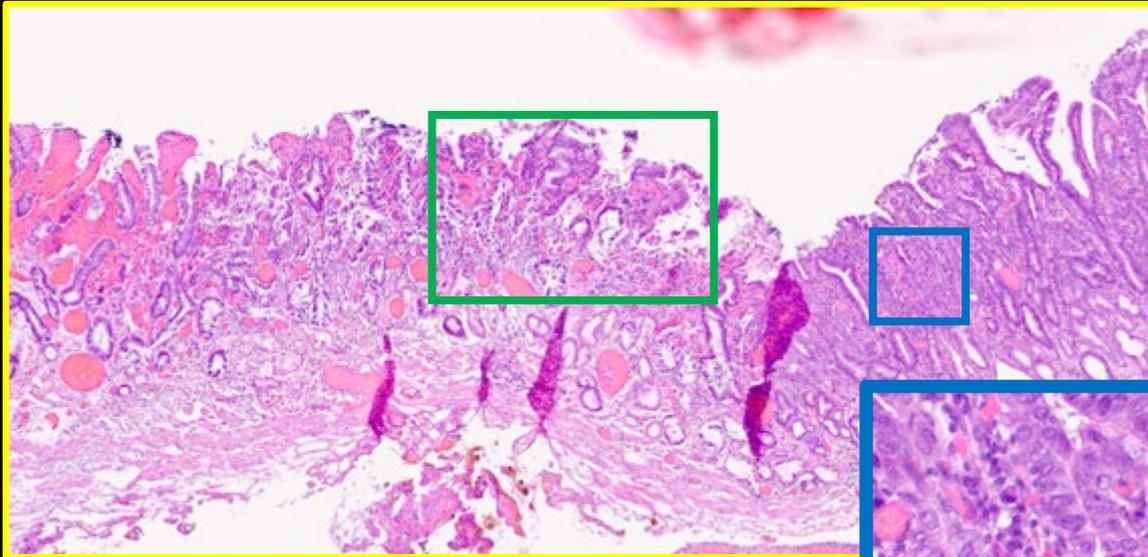

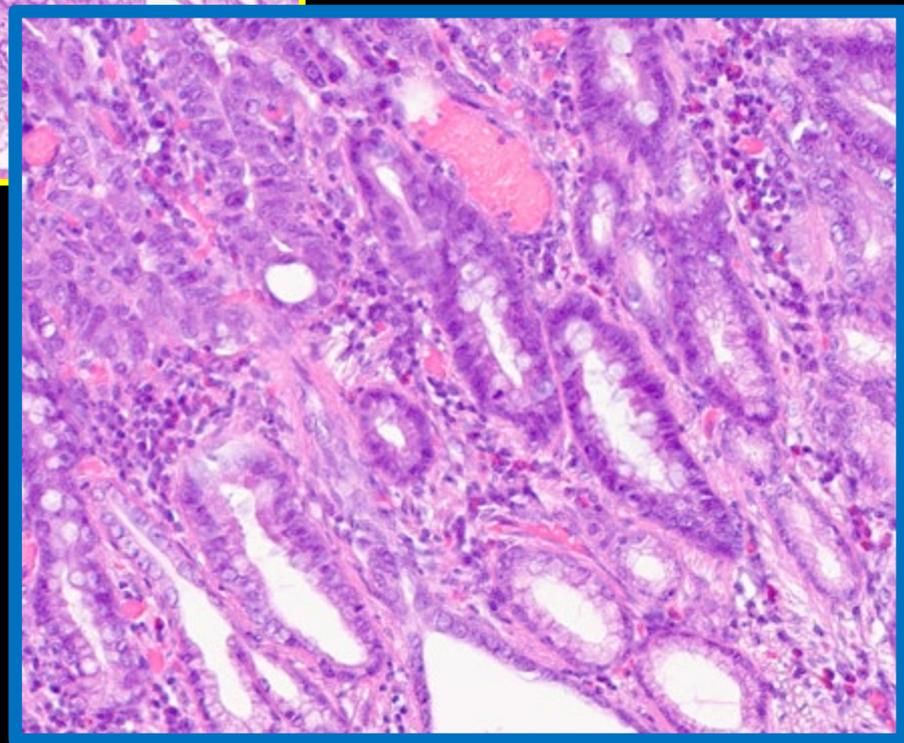

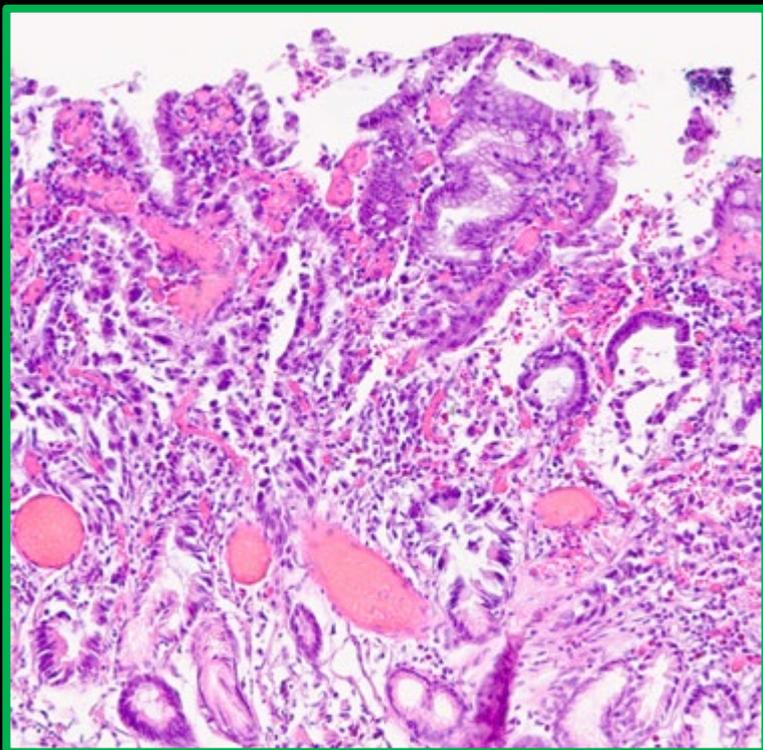

tub2

oral

- 14
- 13
- 12
- 11
- 10
- 9
- 8
- 7
- 6
- 5
- 4
- 3
- 2
- 1

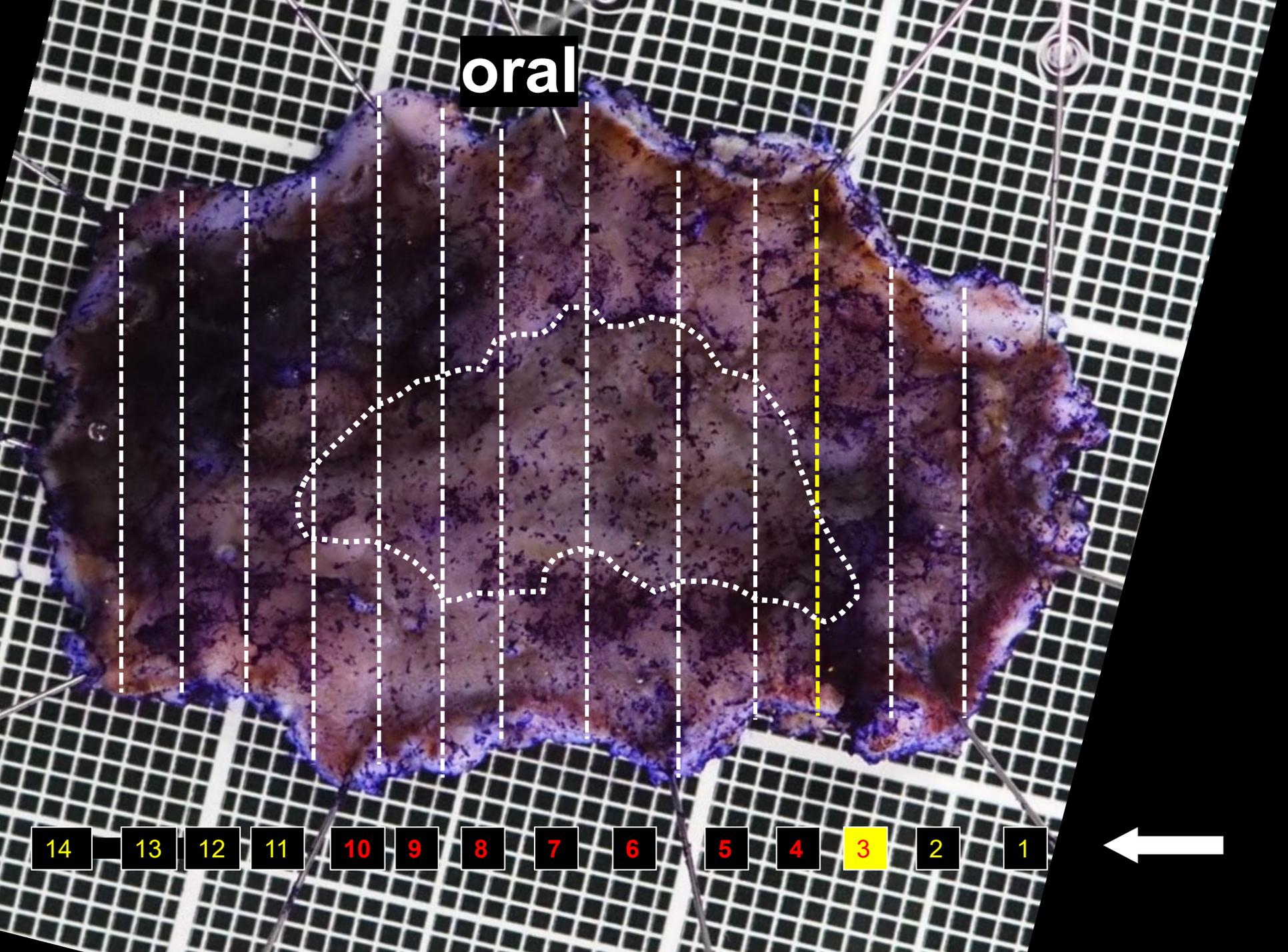

oral

14 13 12 11 10 9 8 7 6 5 4 3 2 1



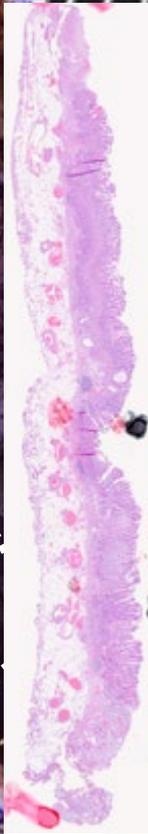

3



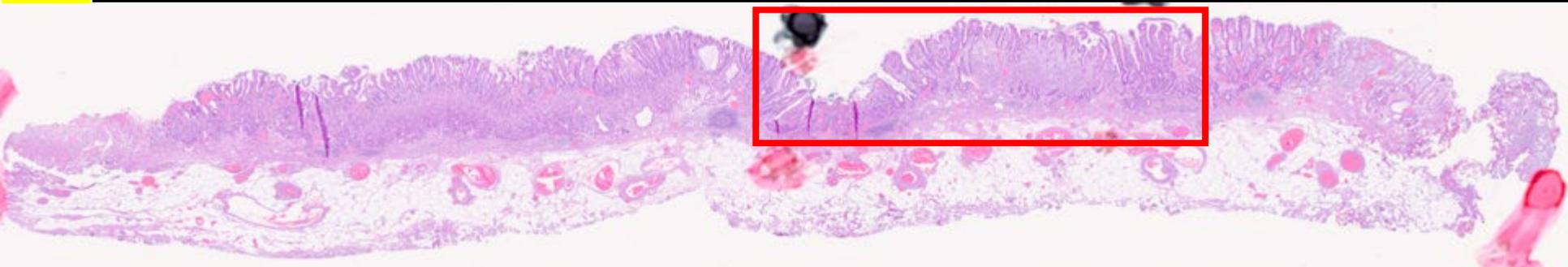

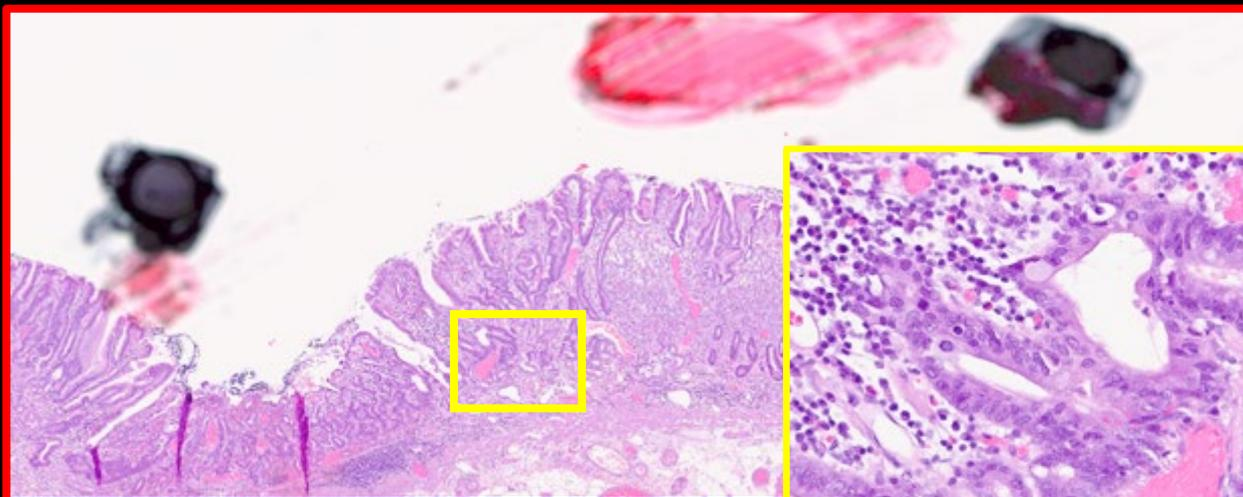

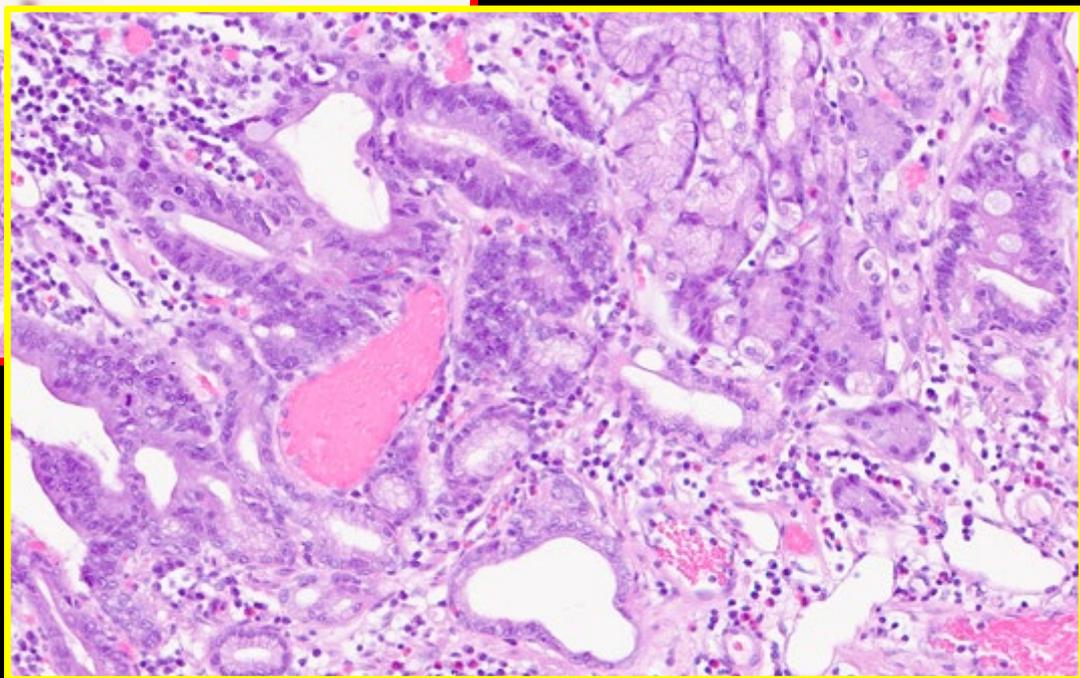

**tub > por**

oral

14 13 12 11 10 9 8 7 6 5 4 3 2 1

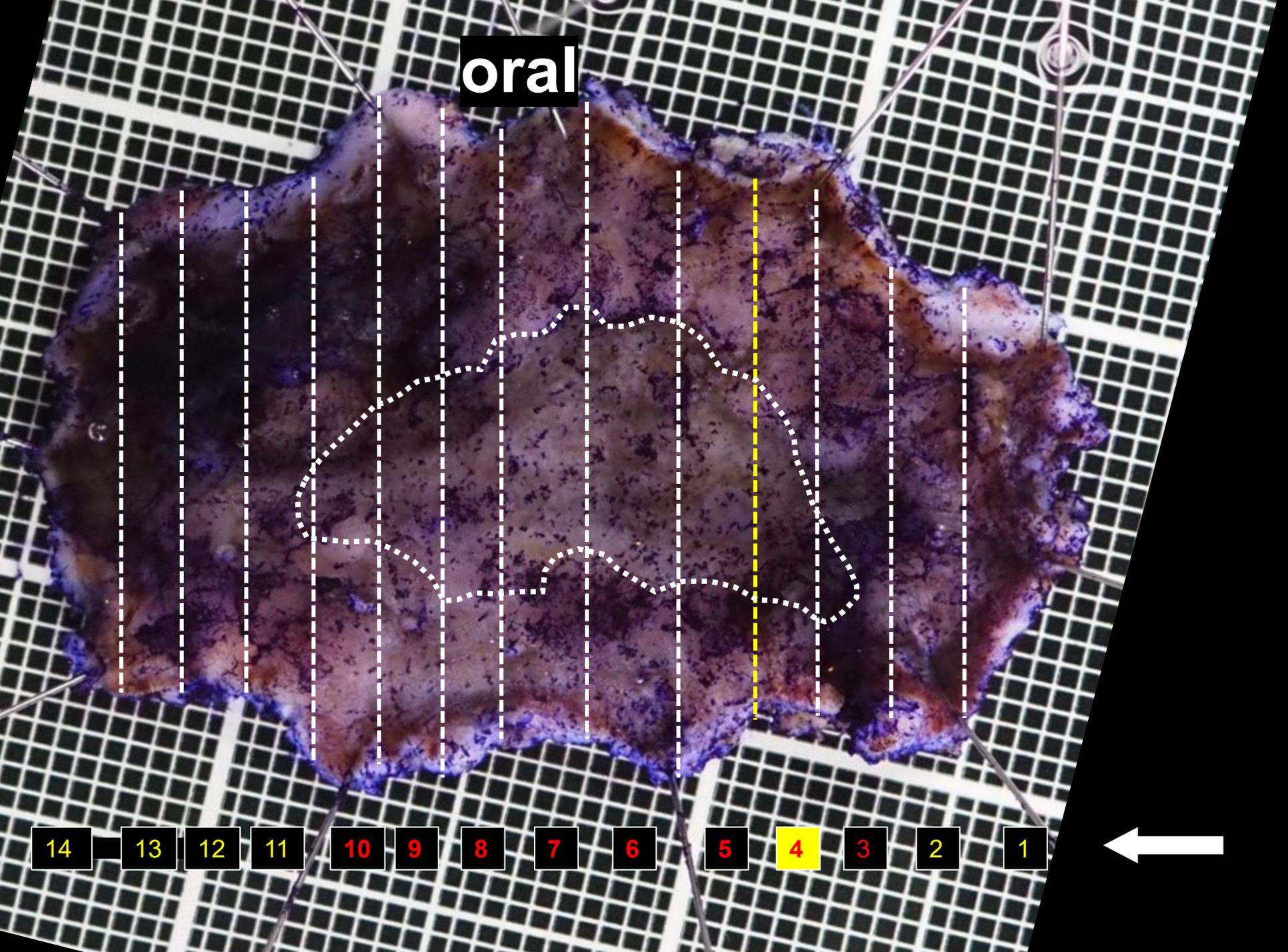

oral

- 14
- 13
- 12
- 11
- 10
- 9
- 8
- 7
- 6
- 5
- 4
- 3
- 2
- 1

4

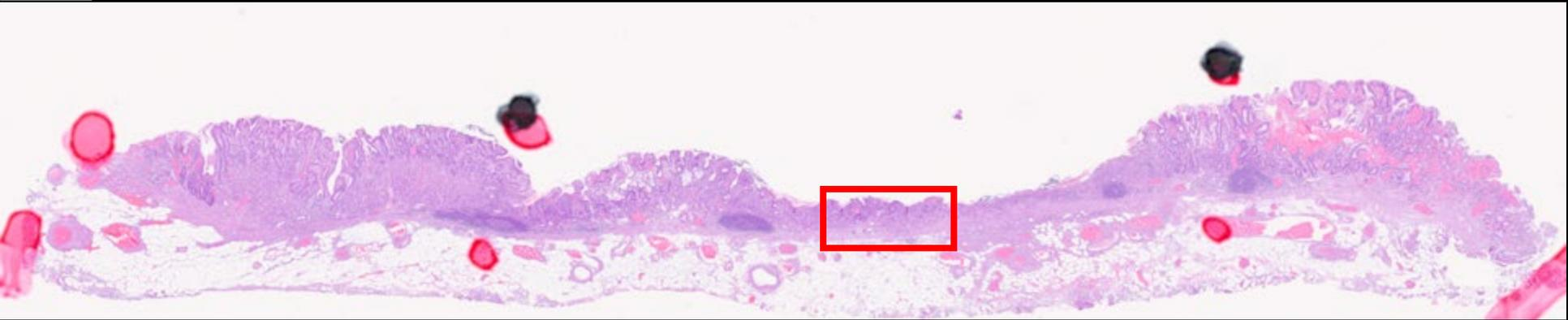

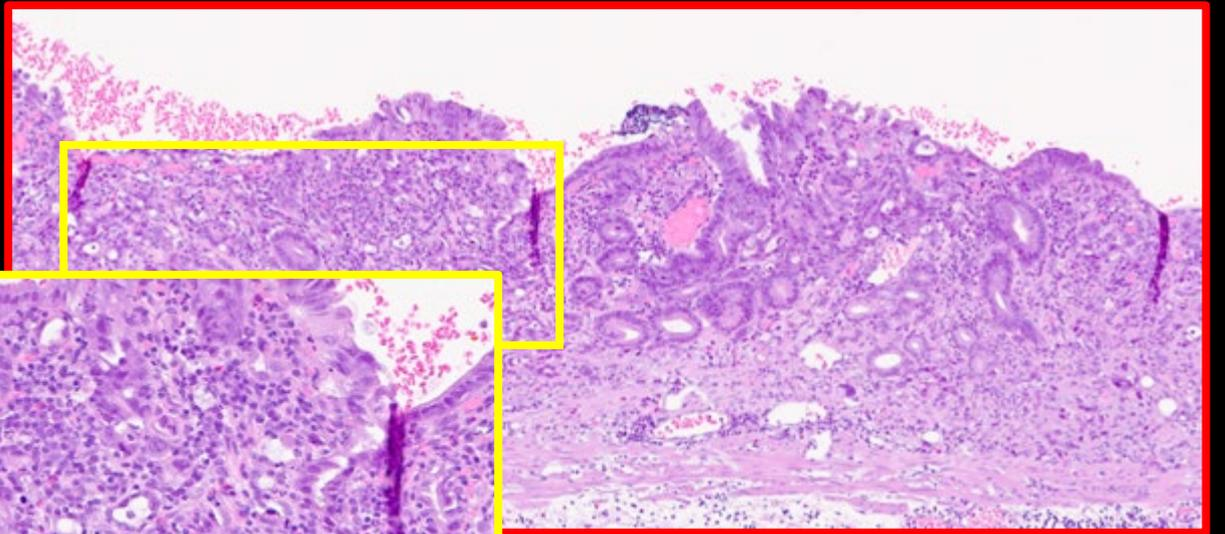

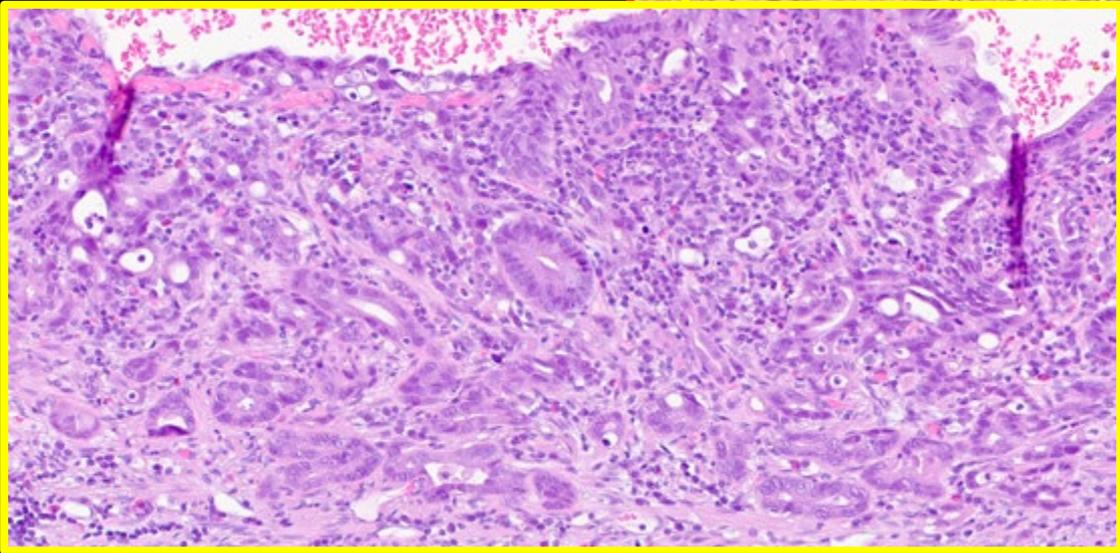

tub > por

oral

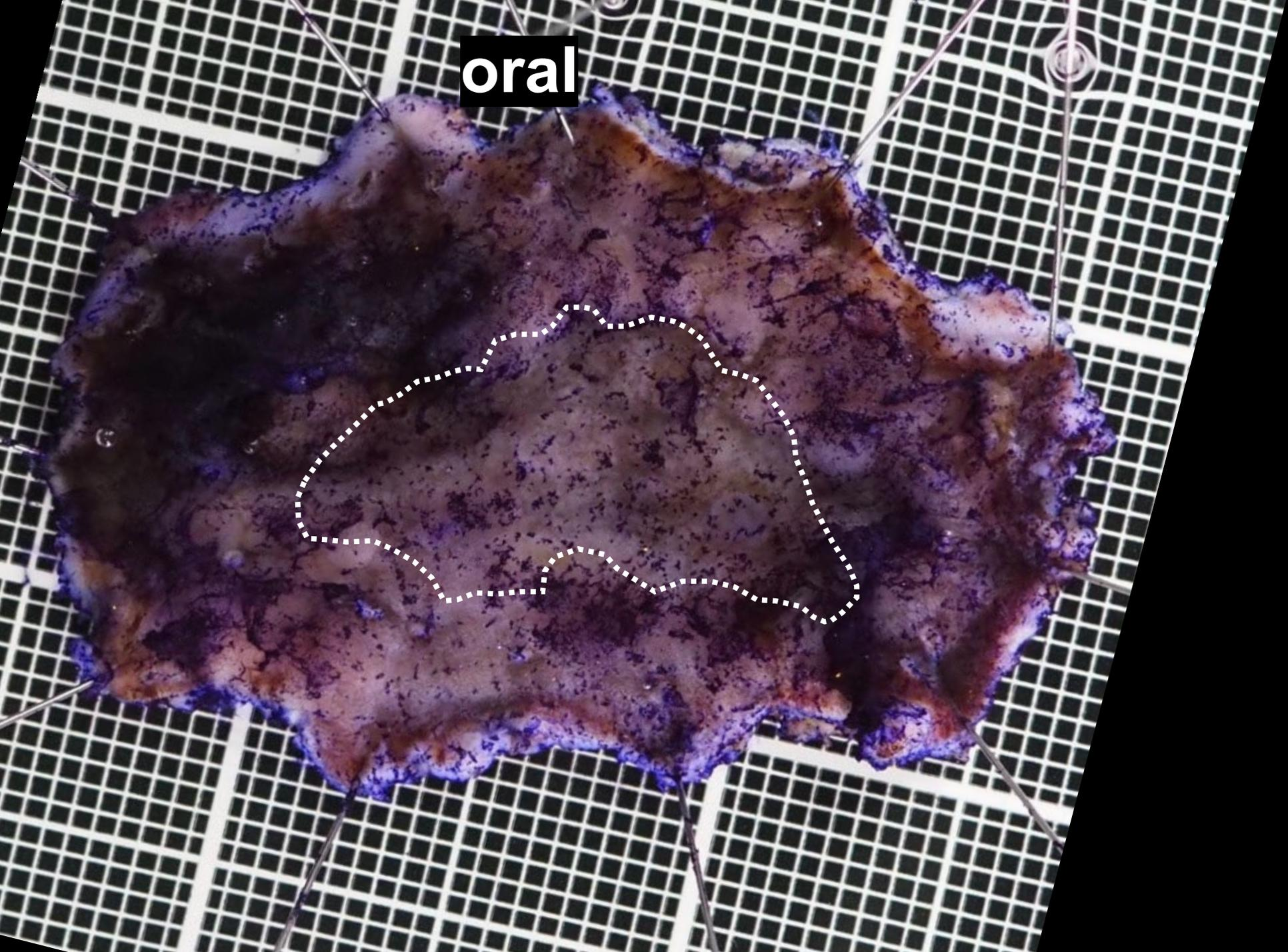

oral



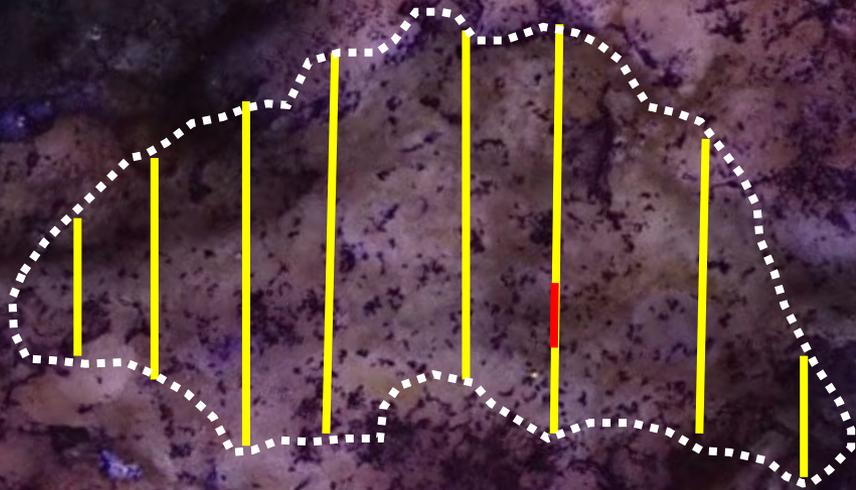

oral

- tub
- por



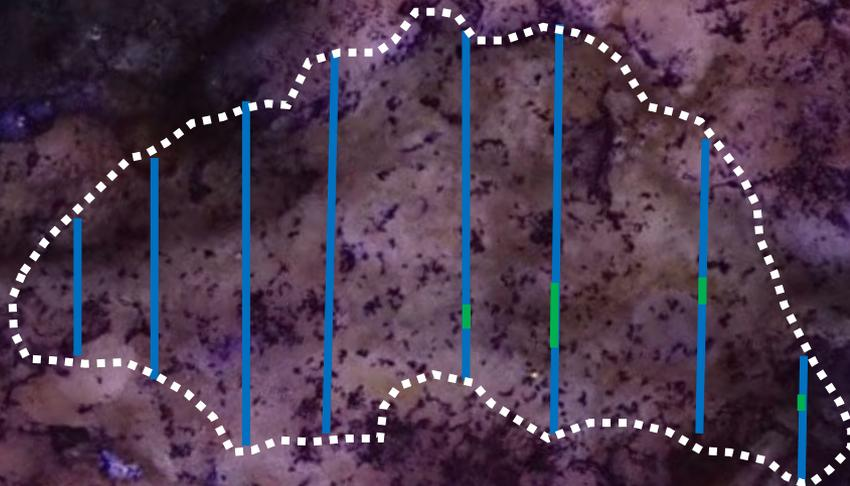

# 病理組織診断

Stomach, ESD: 22 × 11mm

**tubular adenocarcinoma**,

moderately differentiated (tub2>por2),

**pT1b2(SM2, 0.57mm)**, INFb, Ly0, V0,

**UL1**, pHM0(5mm), pVM0(0.7mm) .

**eCura C-2**

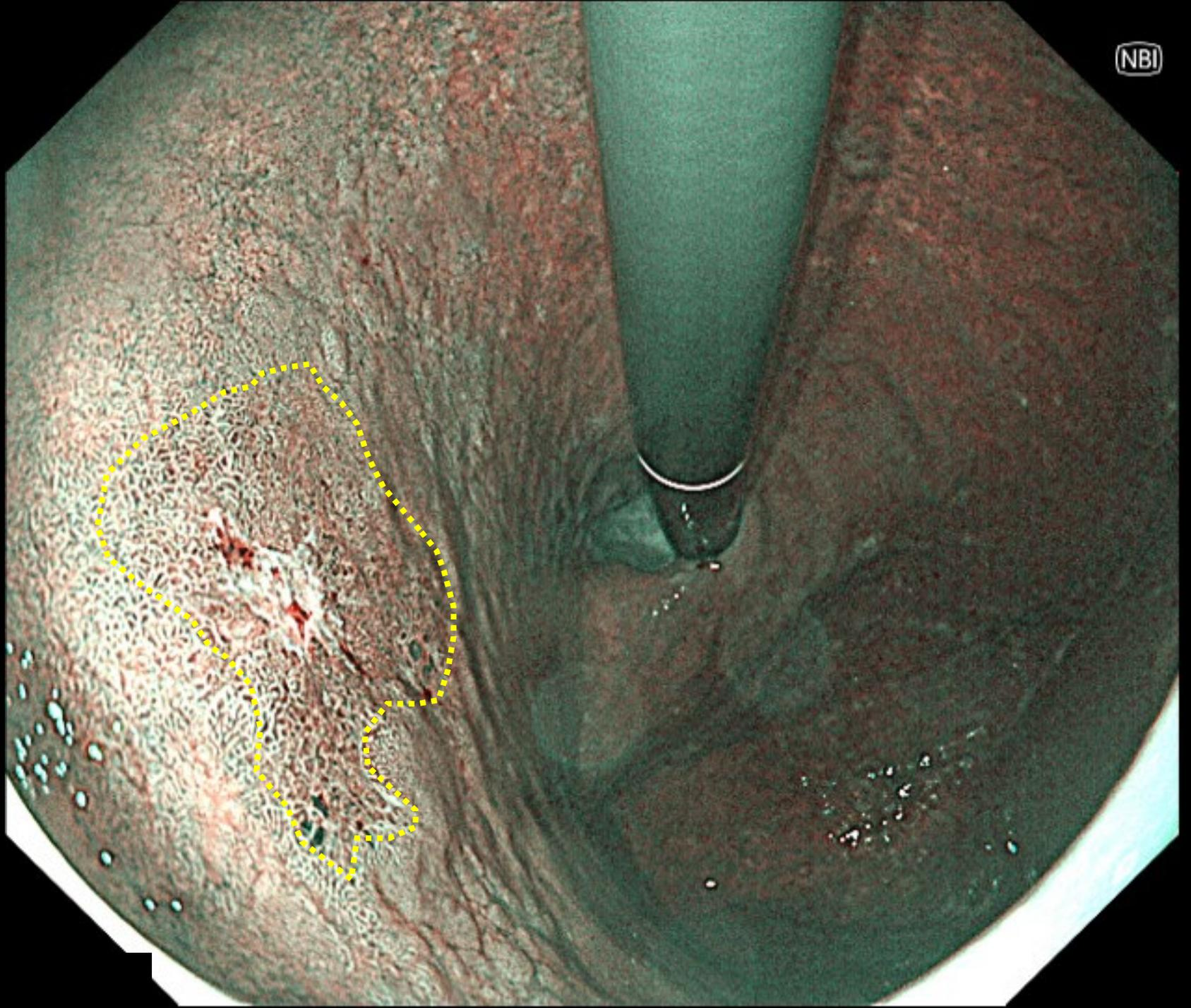

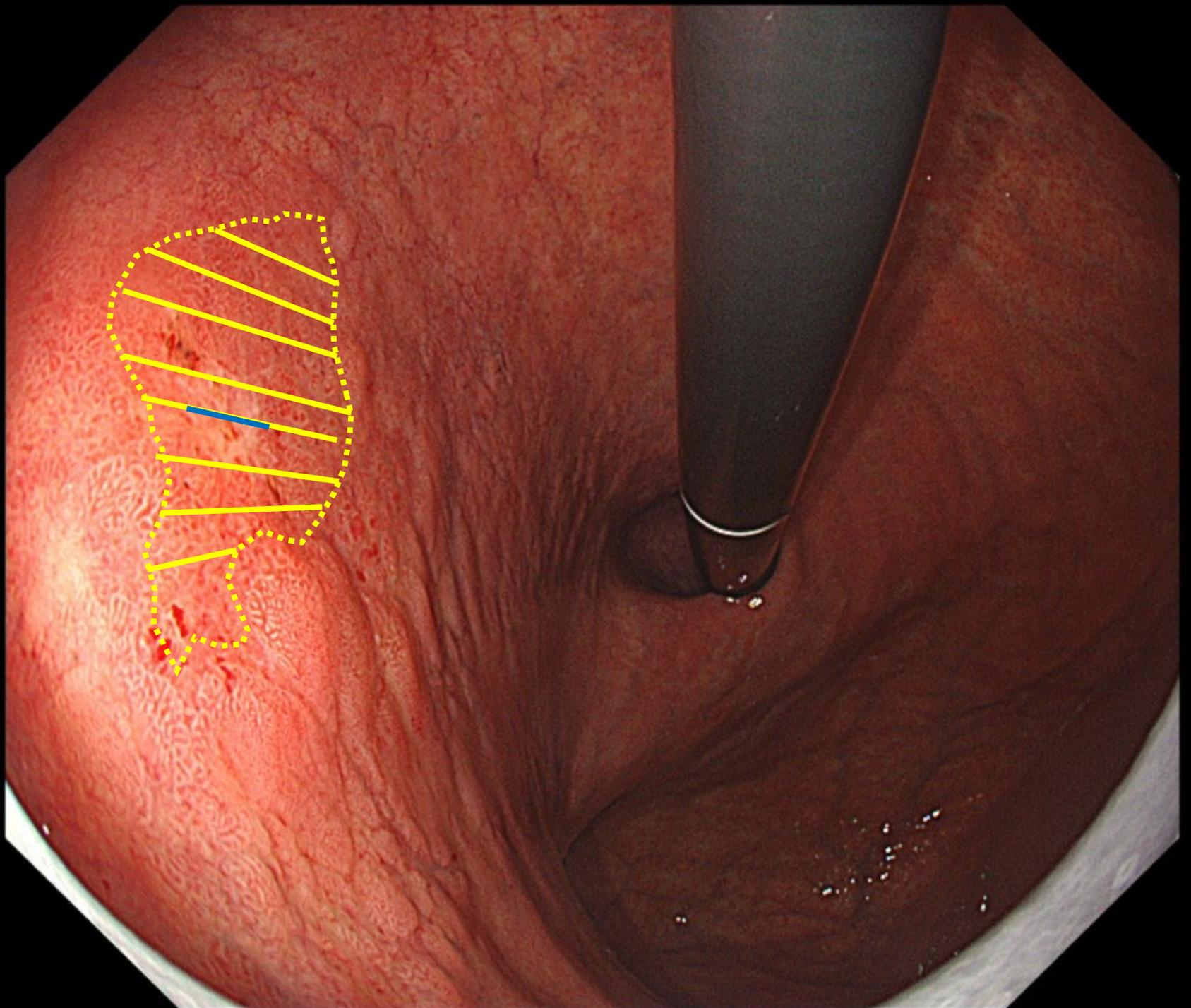

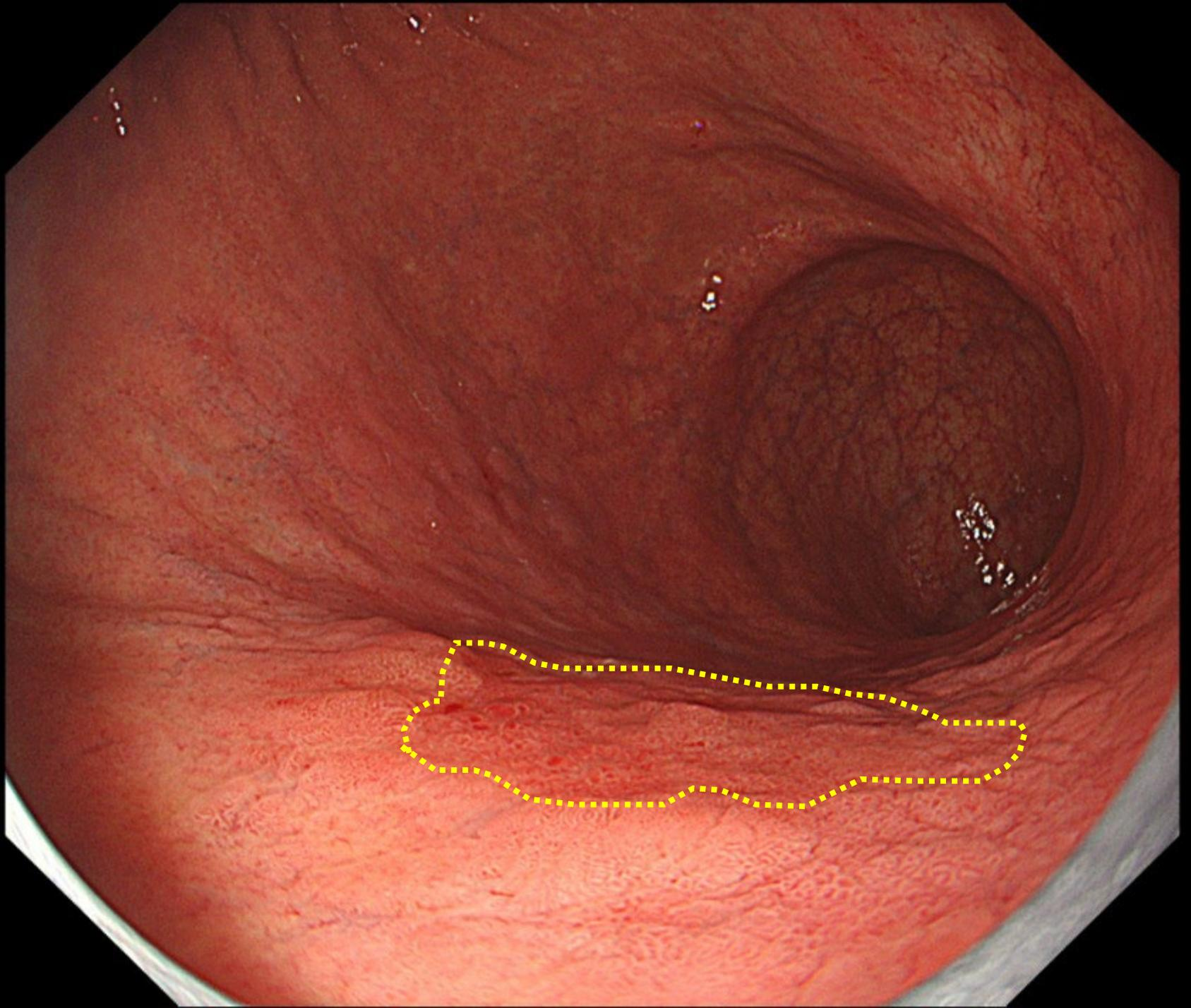

今回

1年前



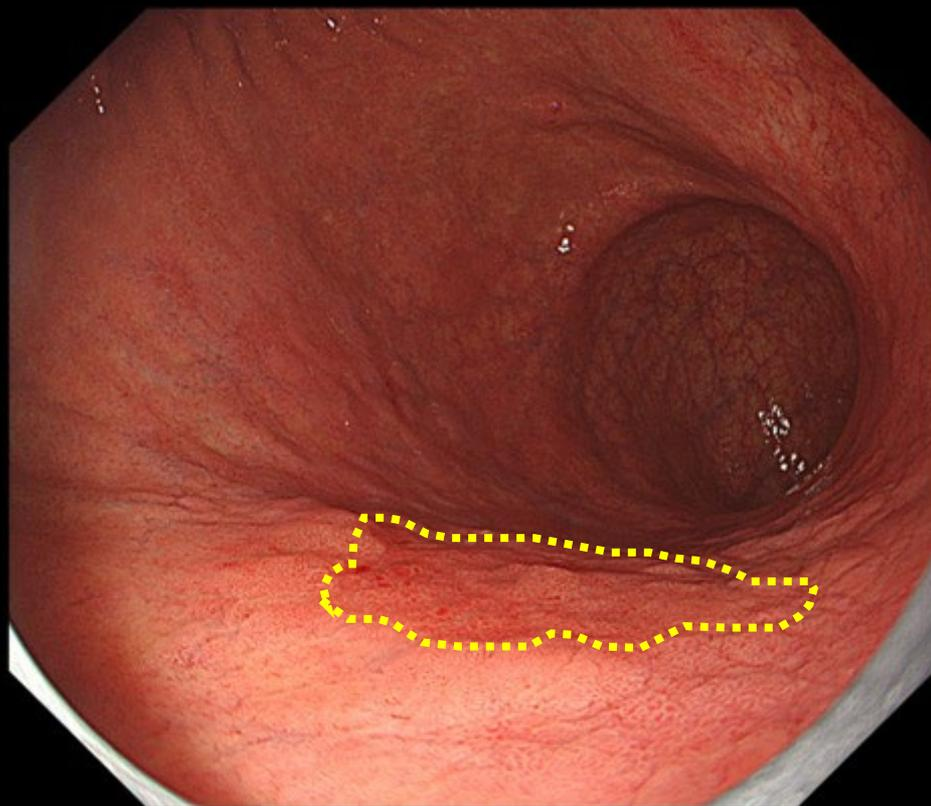

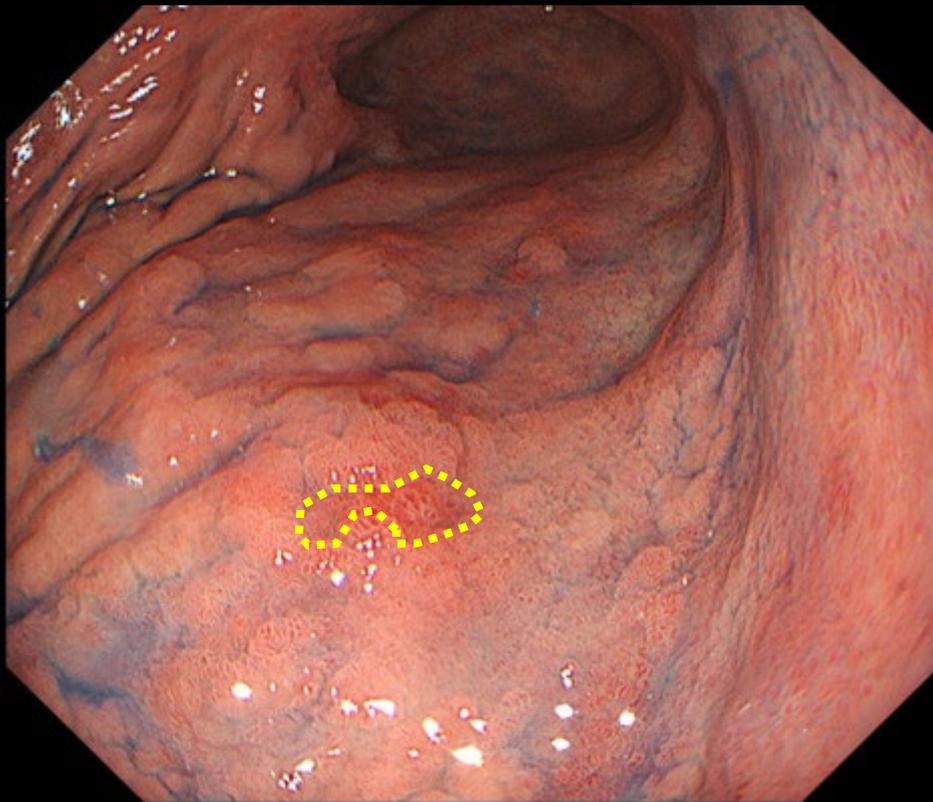

Group1