# Mapping

## 胃

担当 大薄 直也

**白色光  
(10枚)**

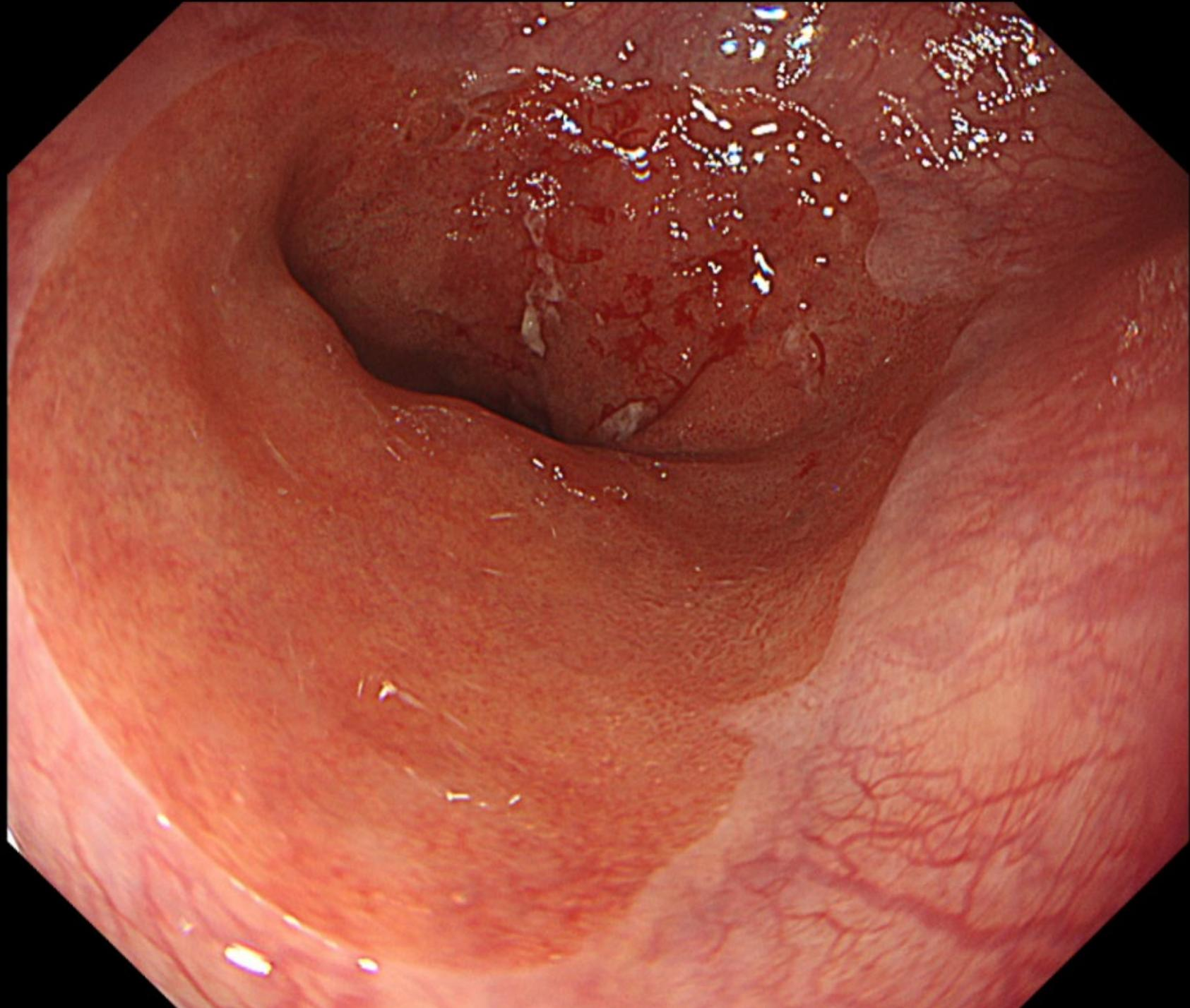

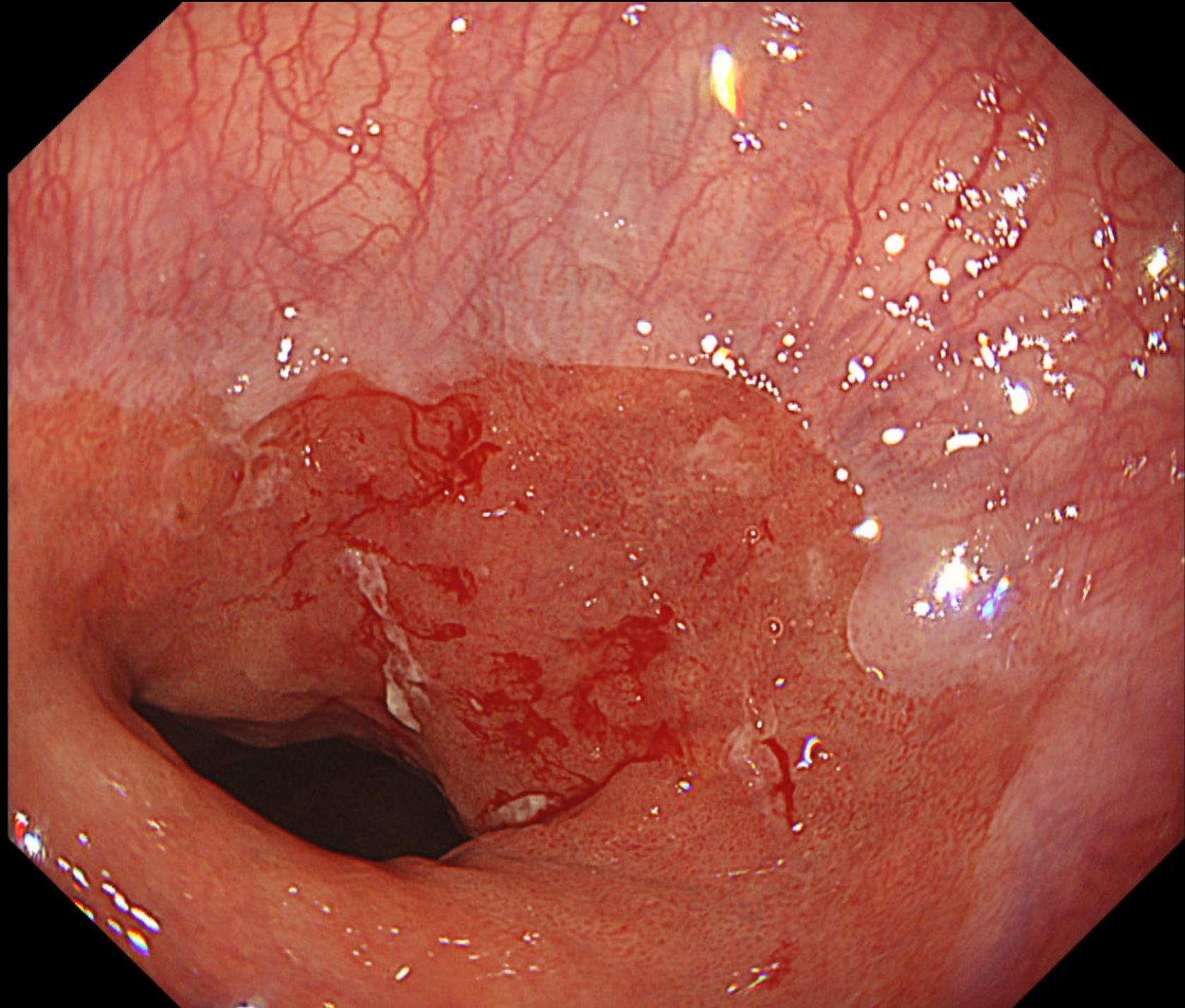

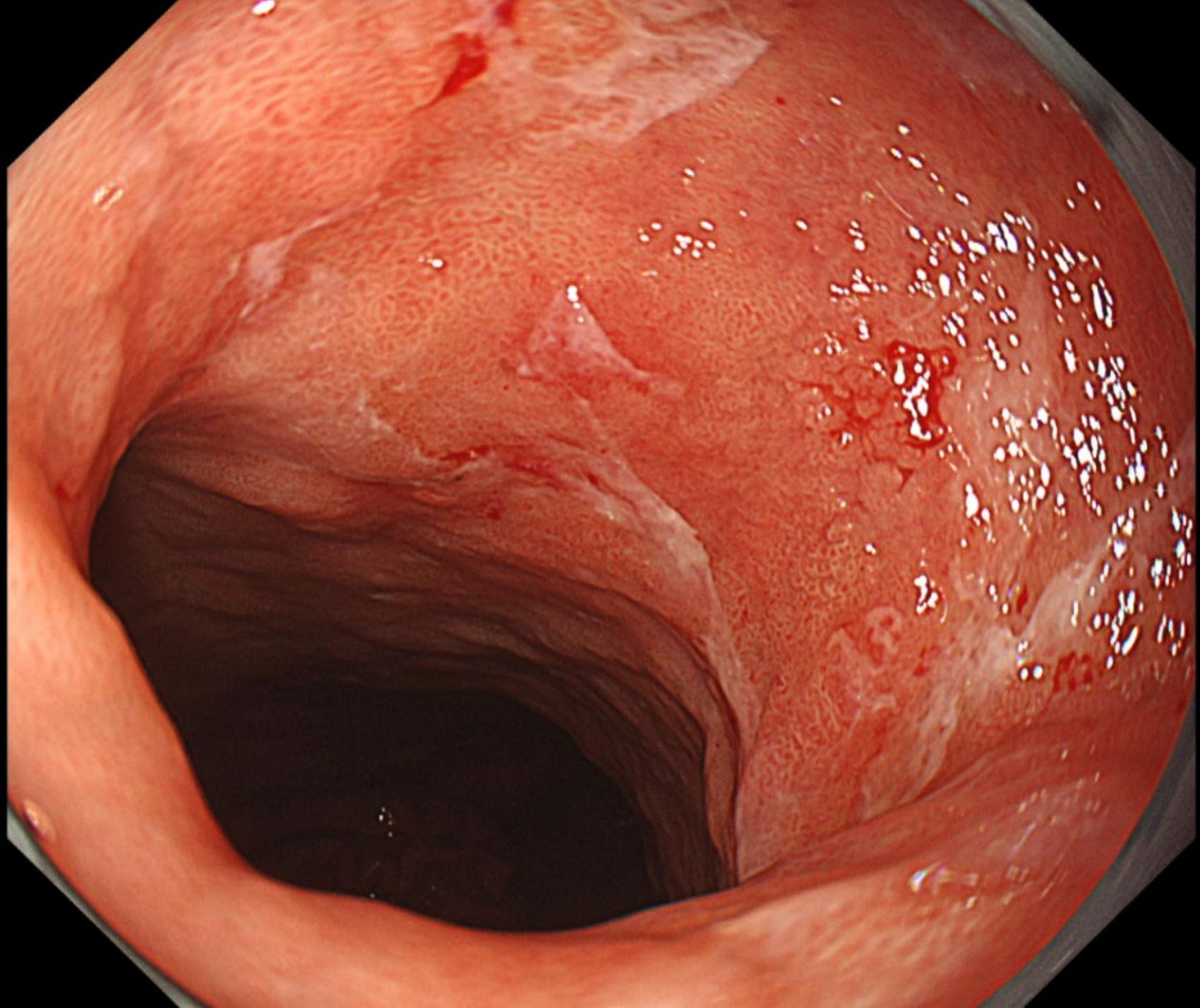

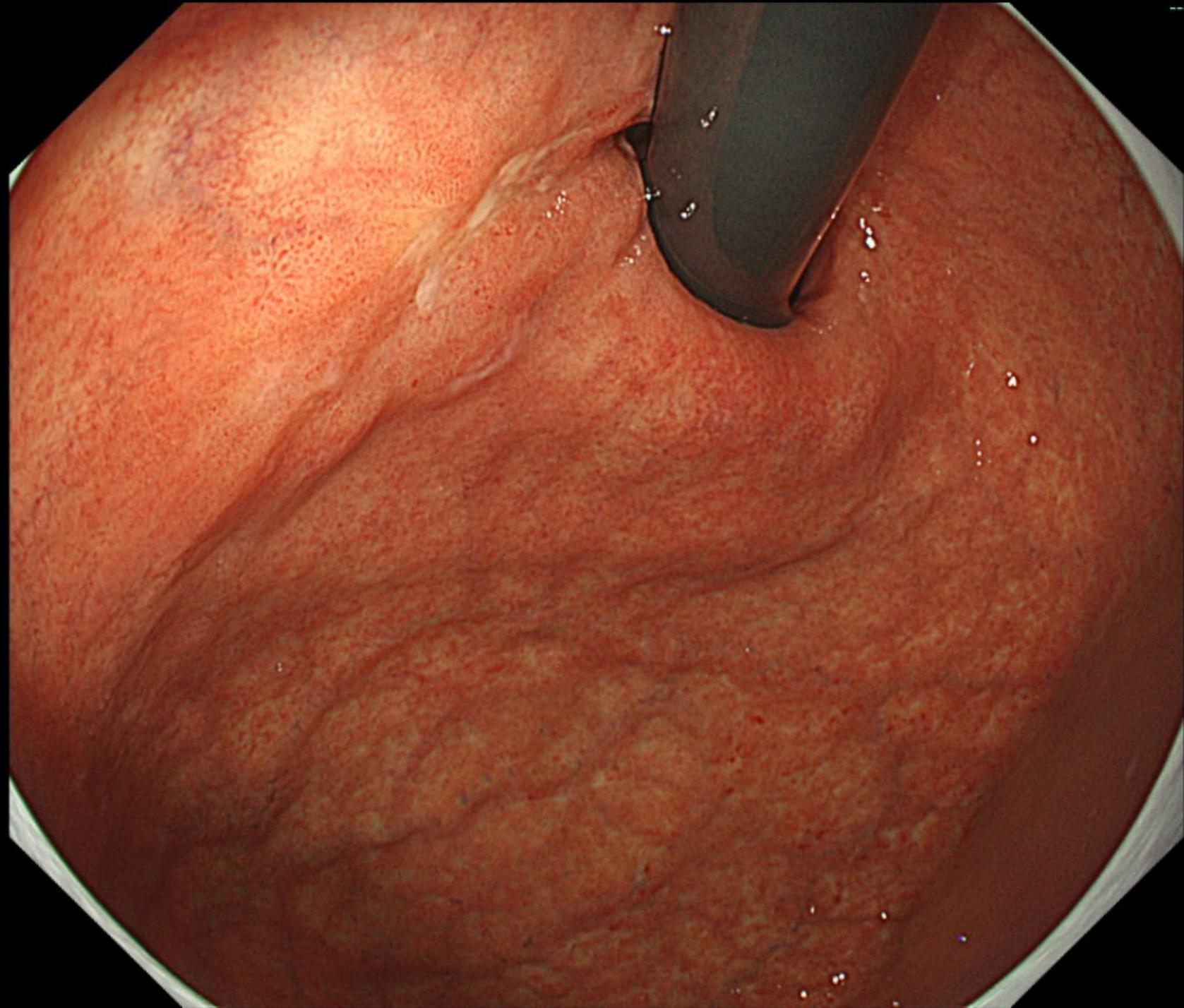

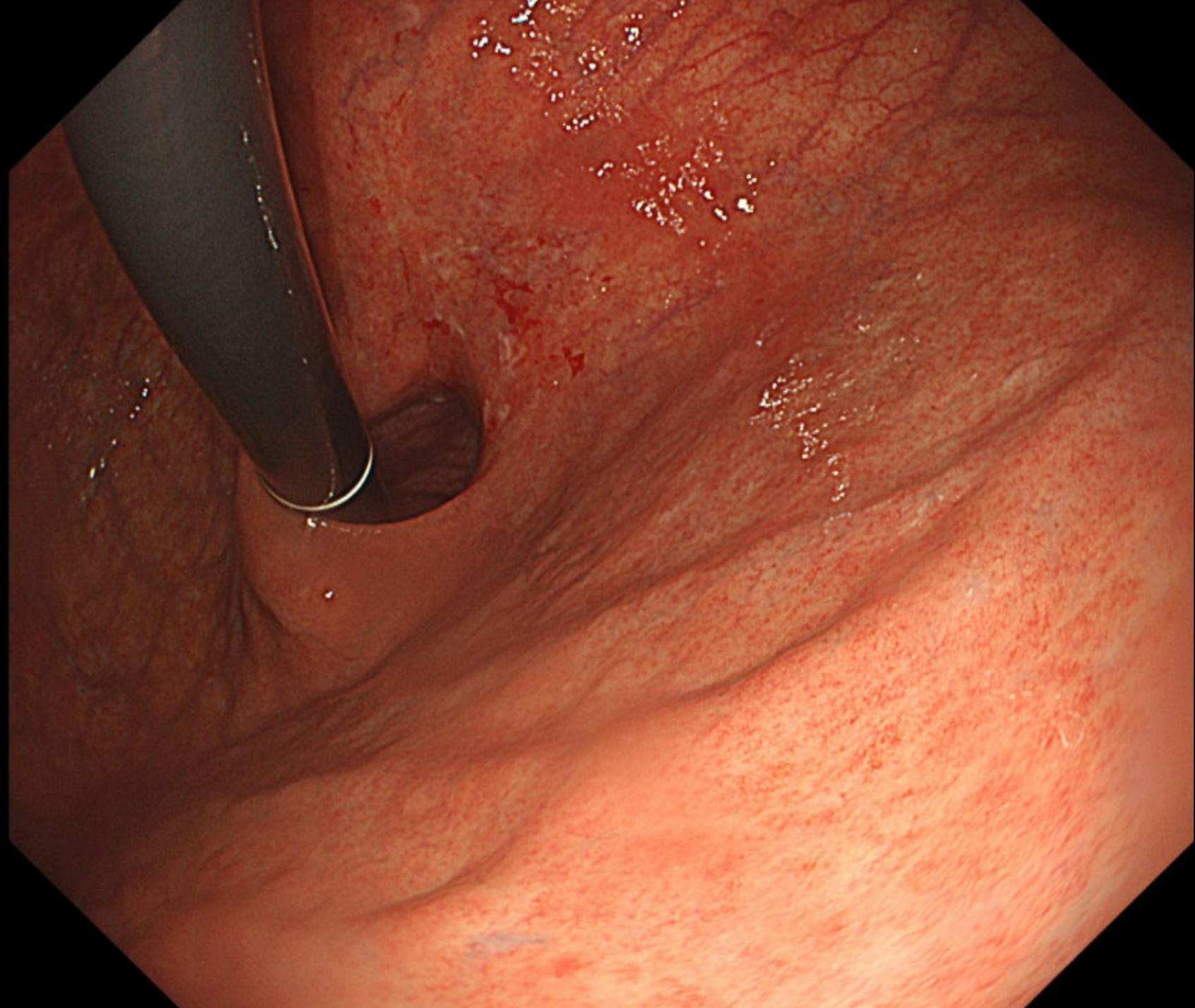

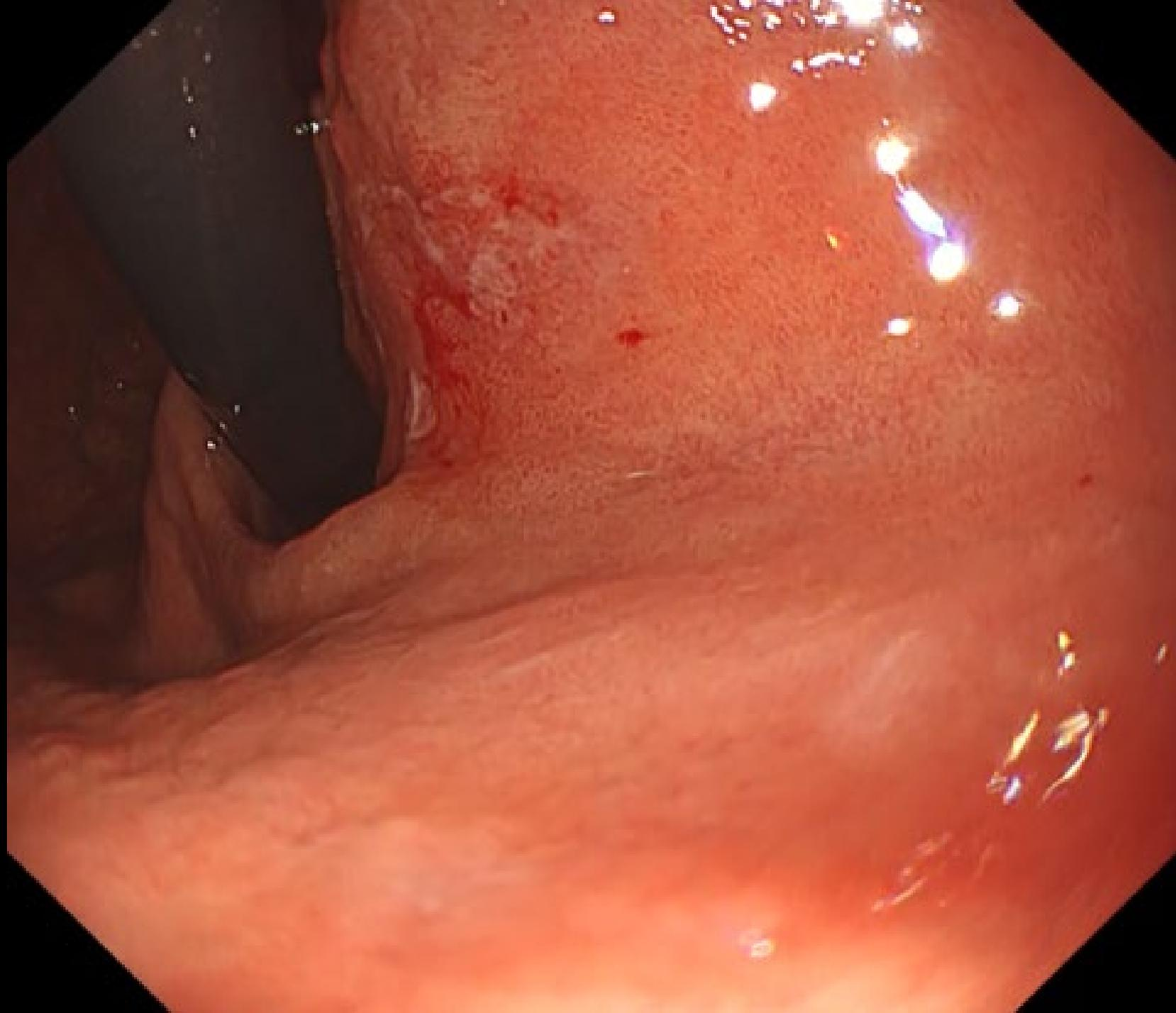

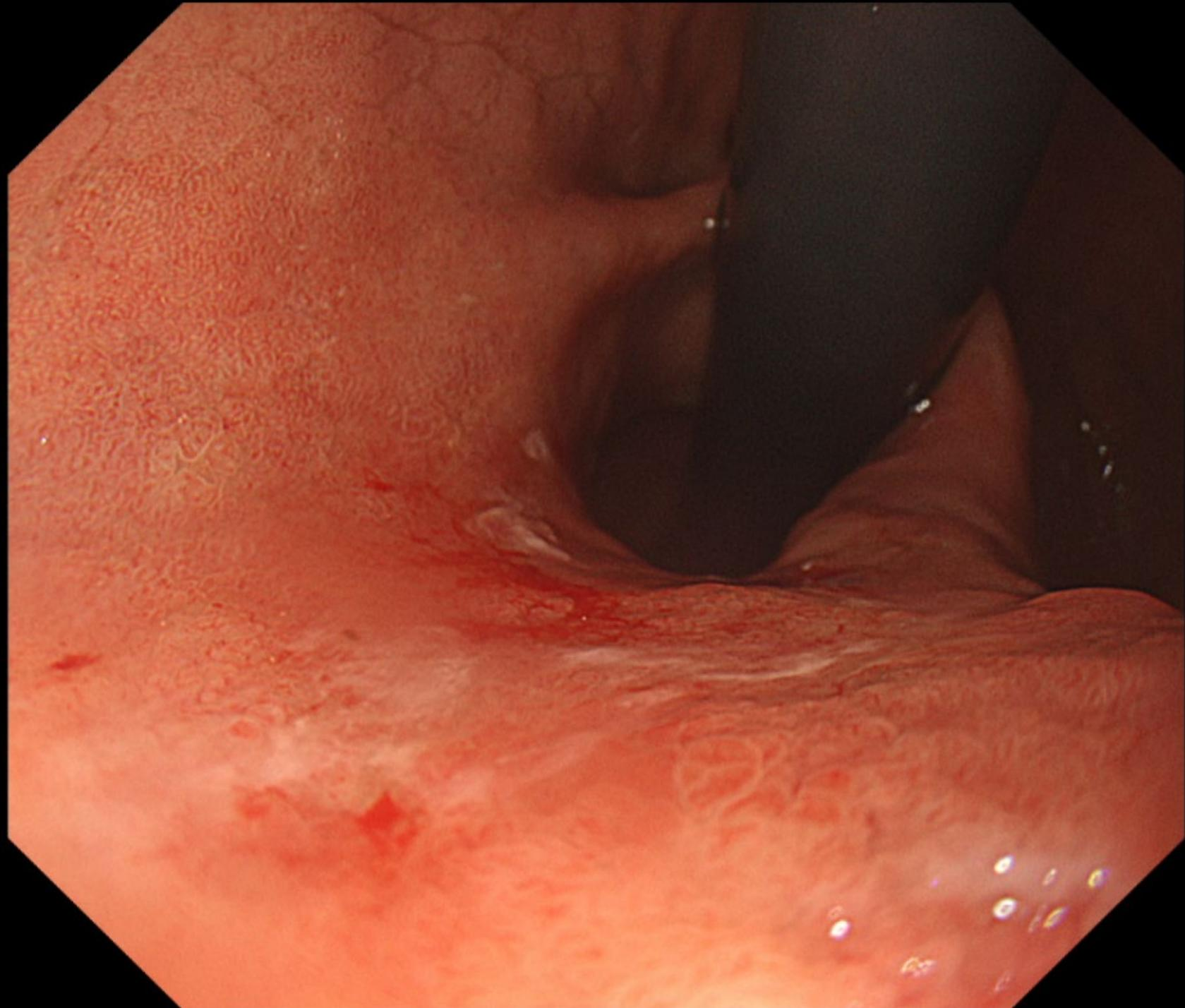

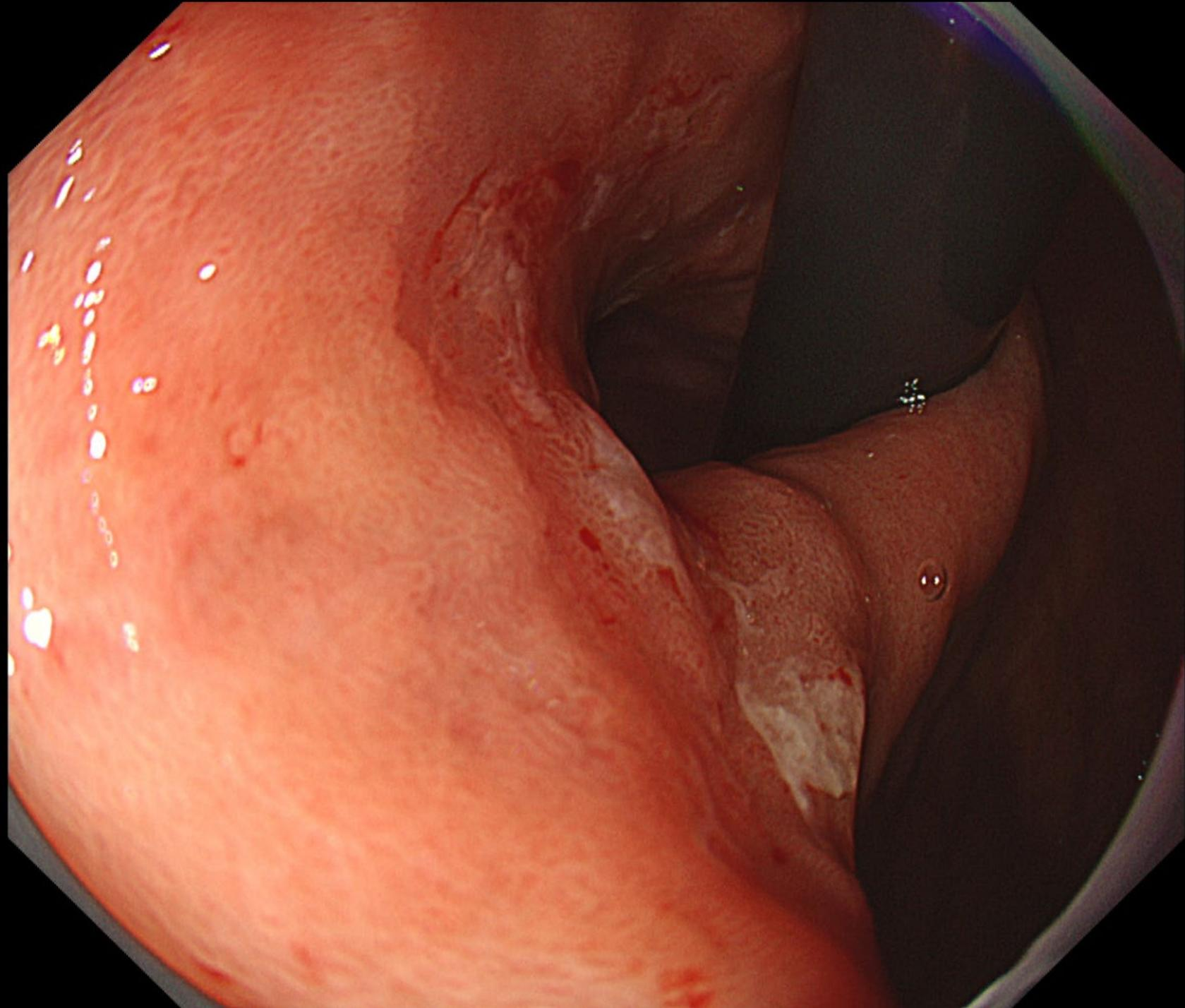

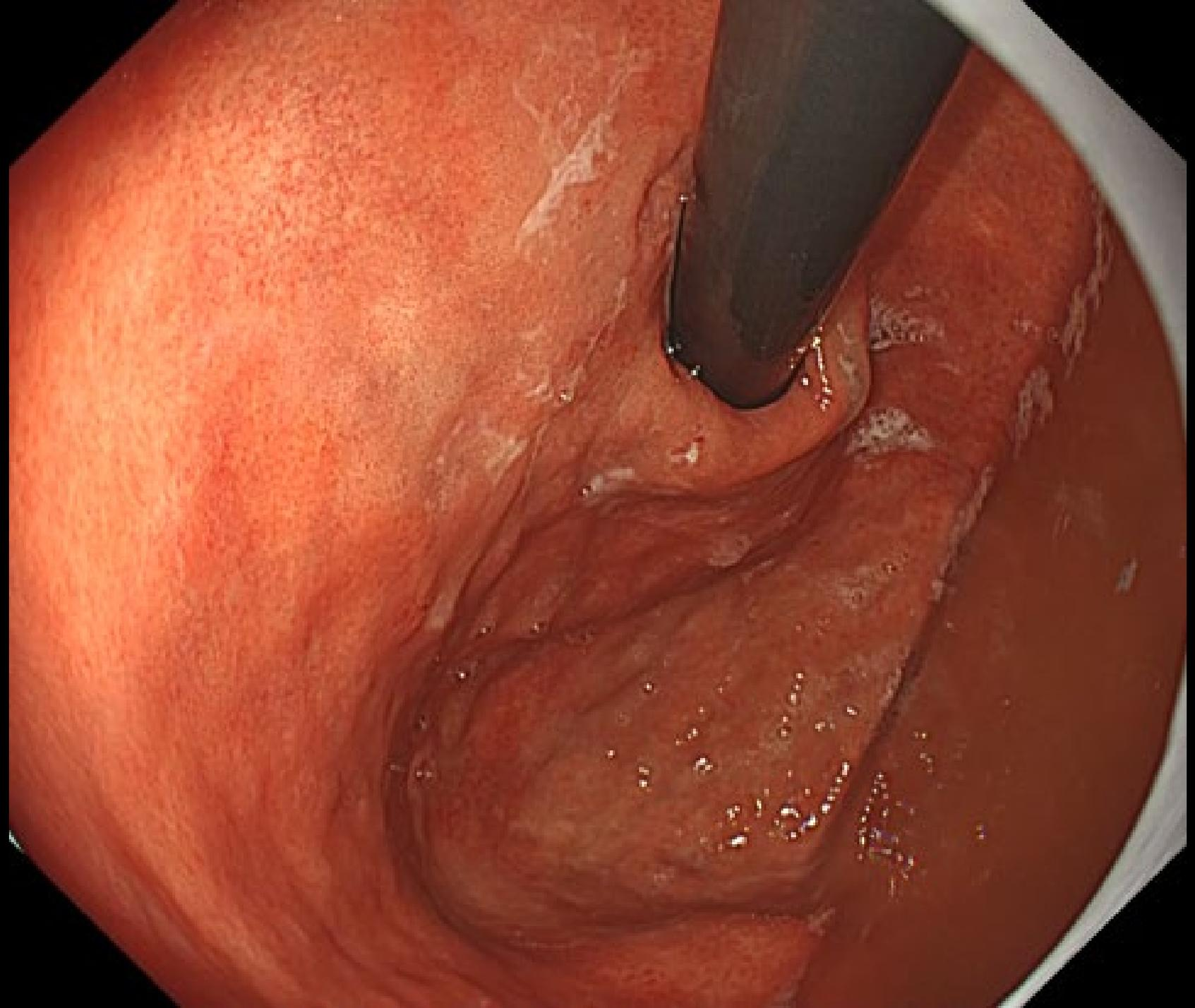

インジゴカルミン  
(3枚)

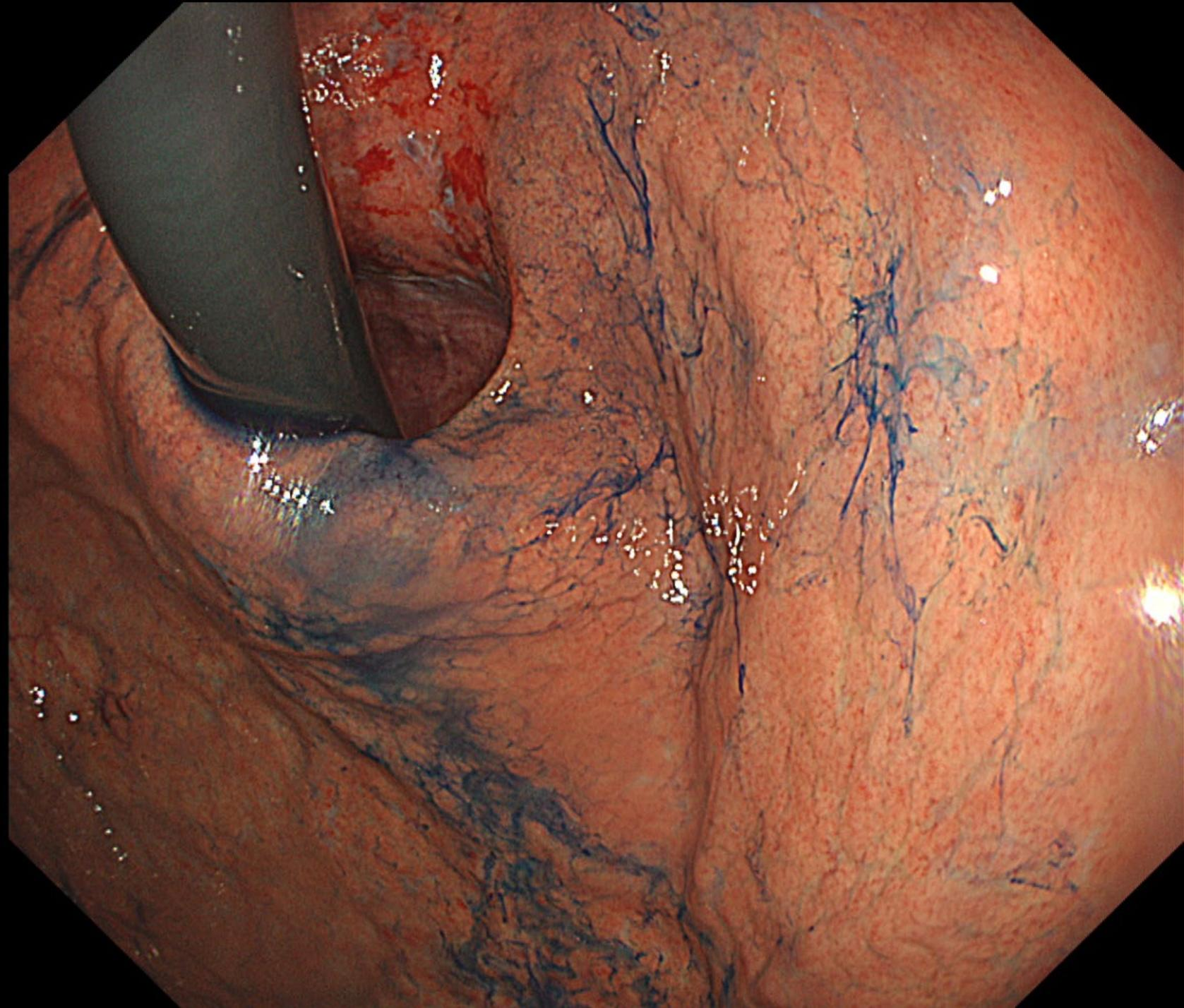

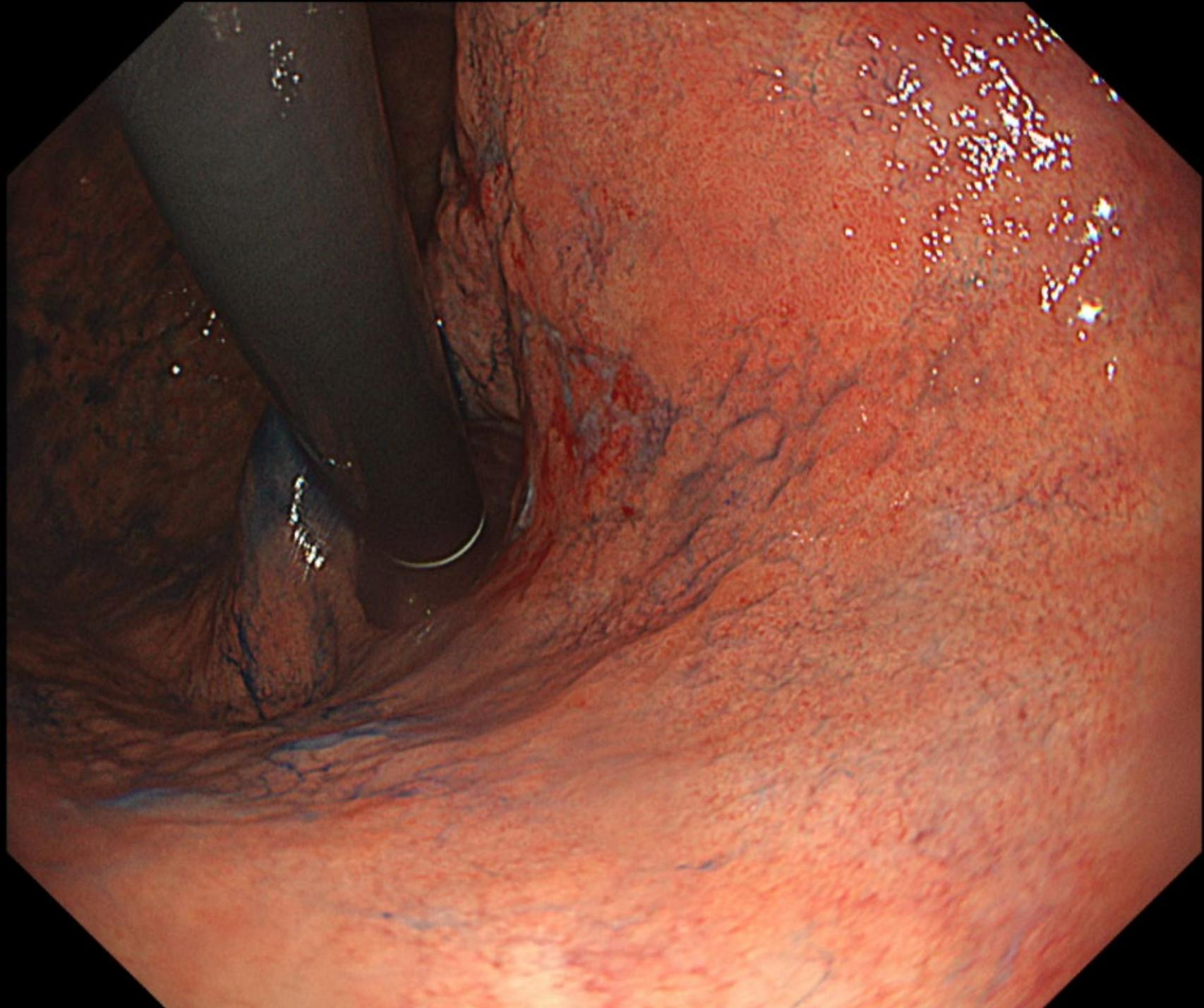

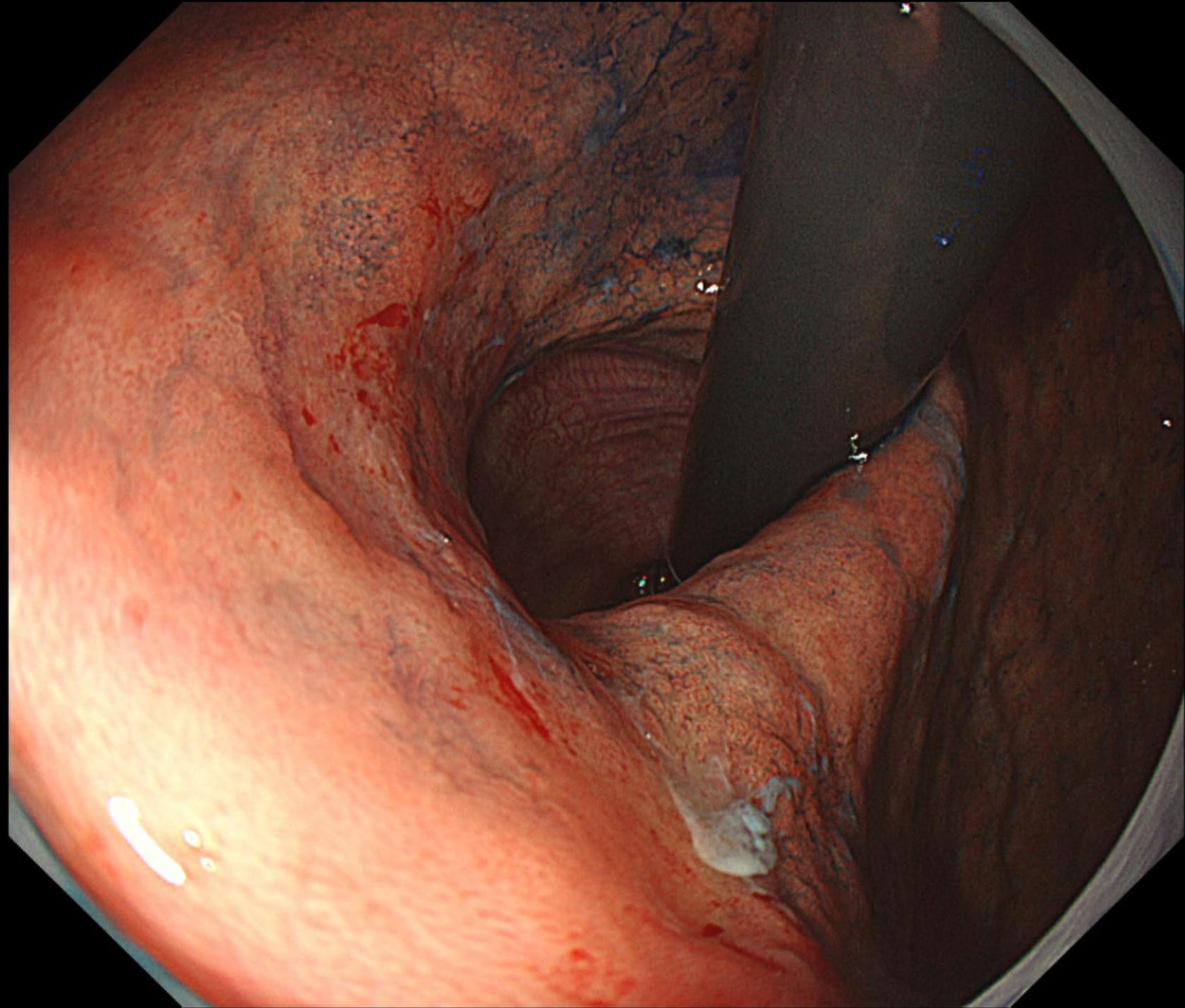

**NBI**  
**(10枚)**

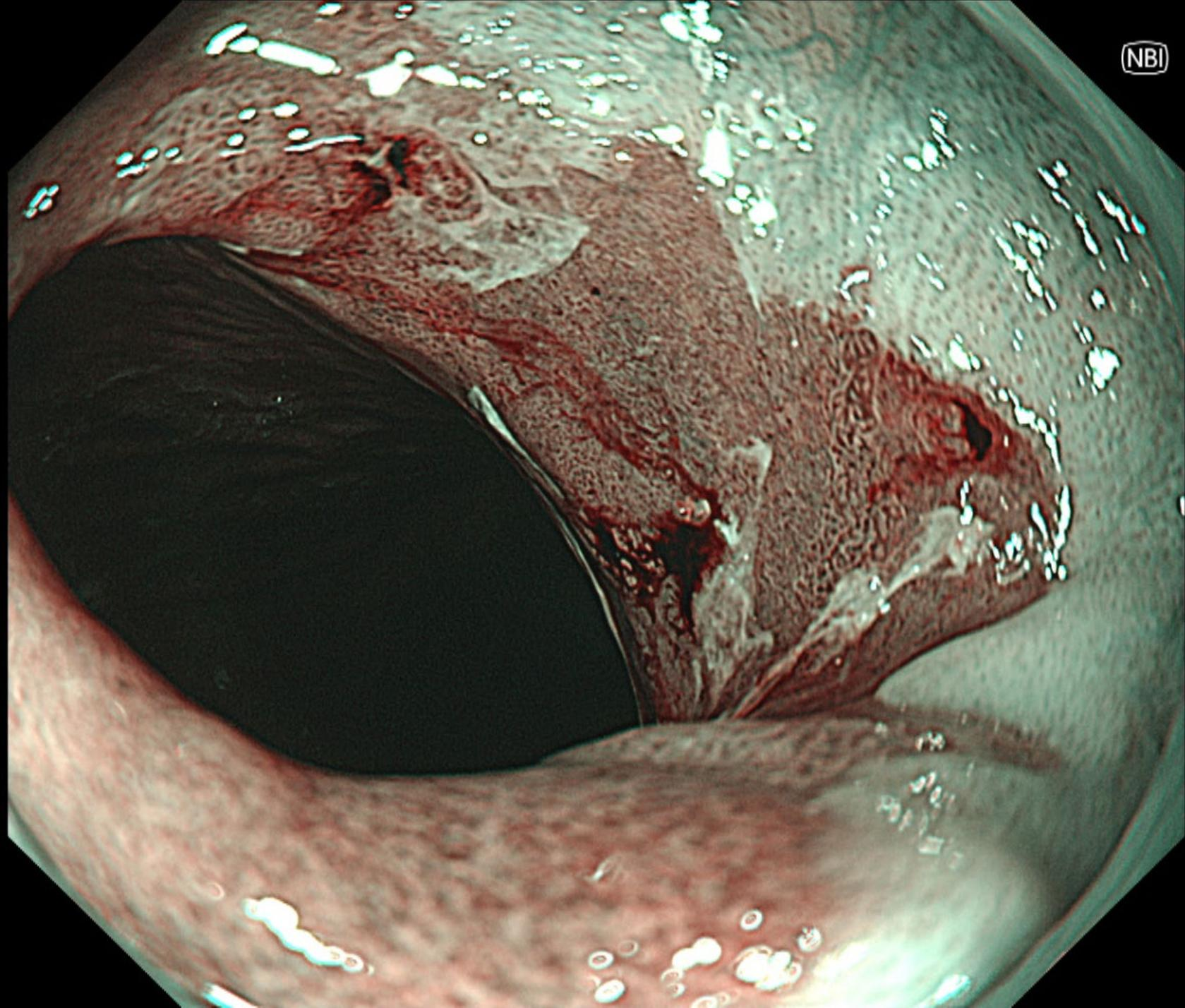

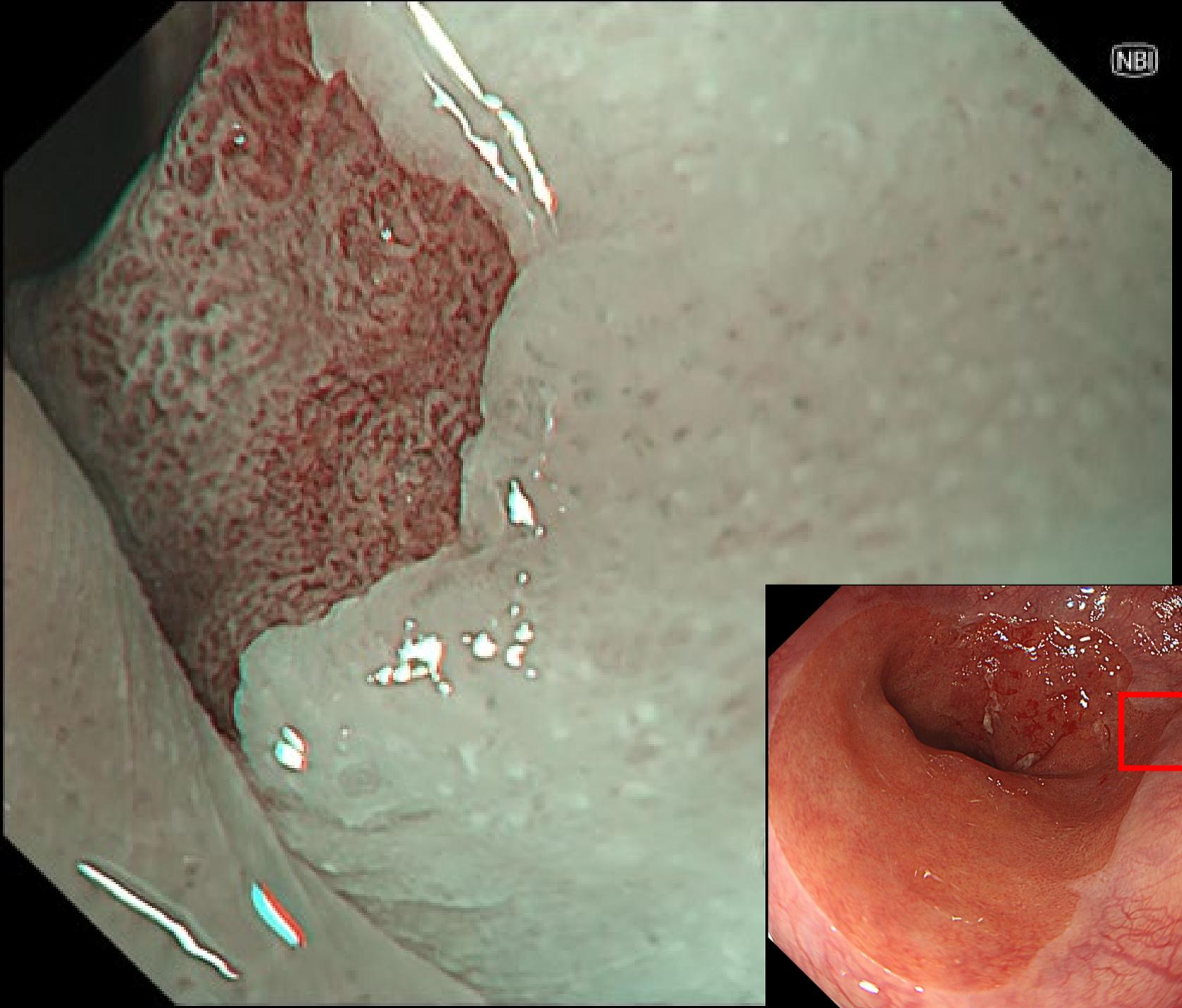

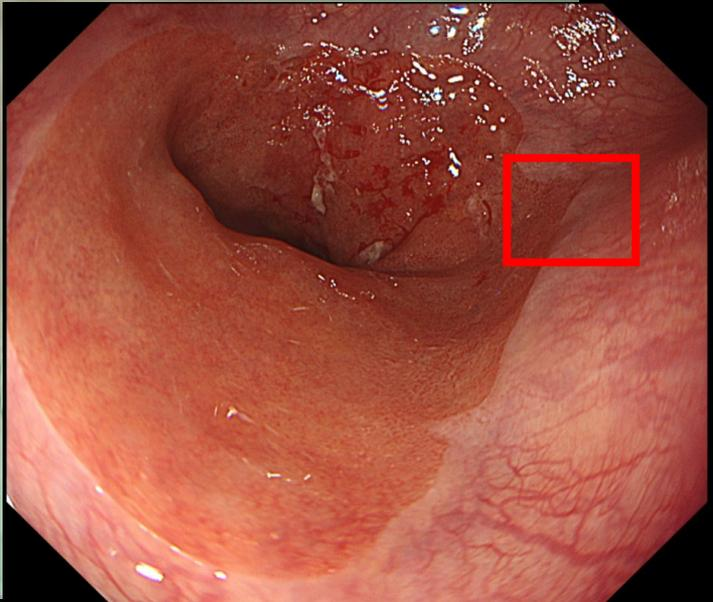

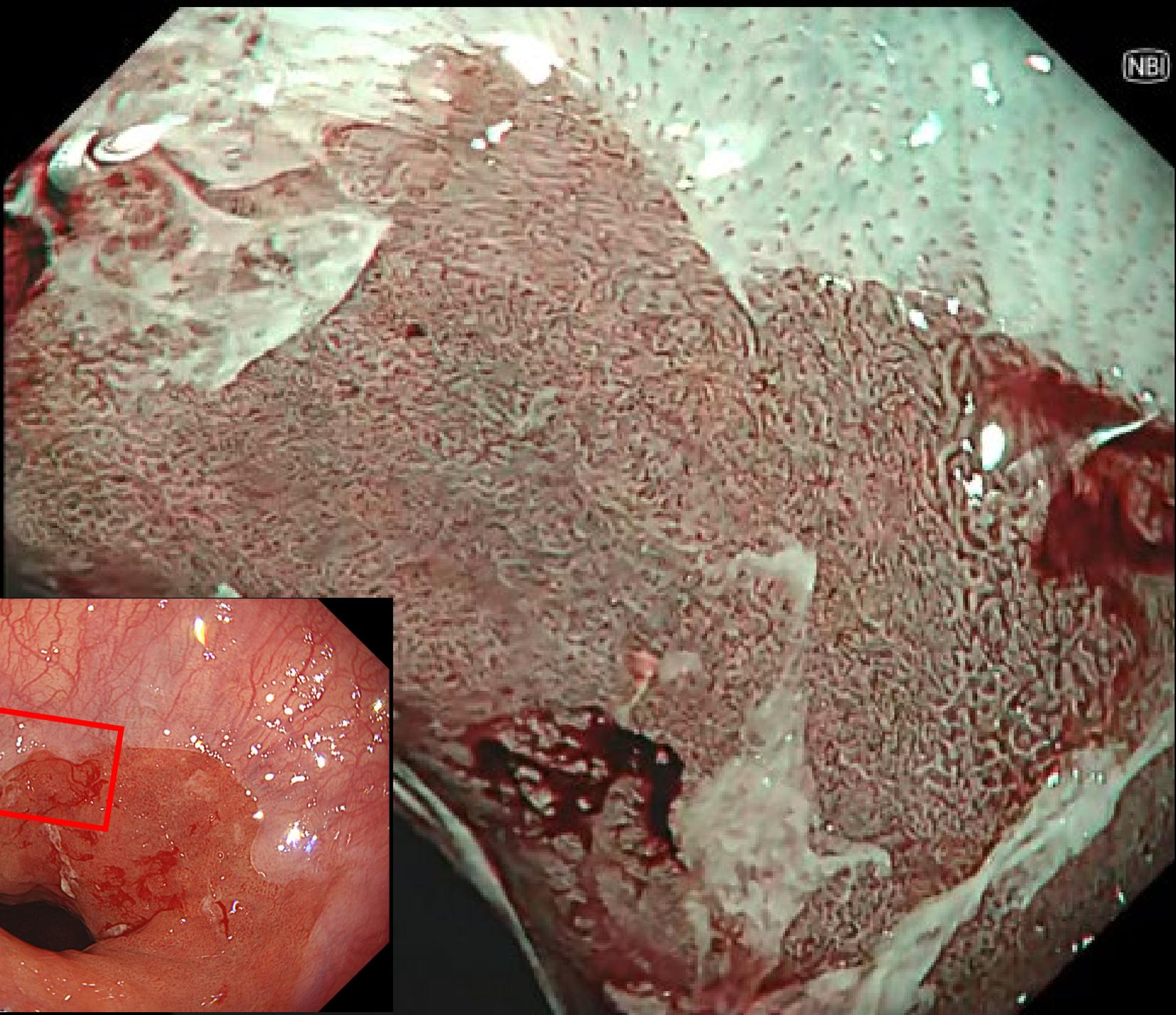

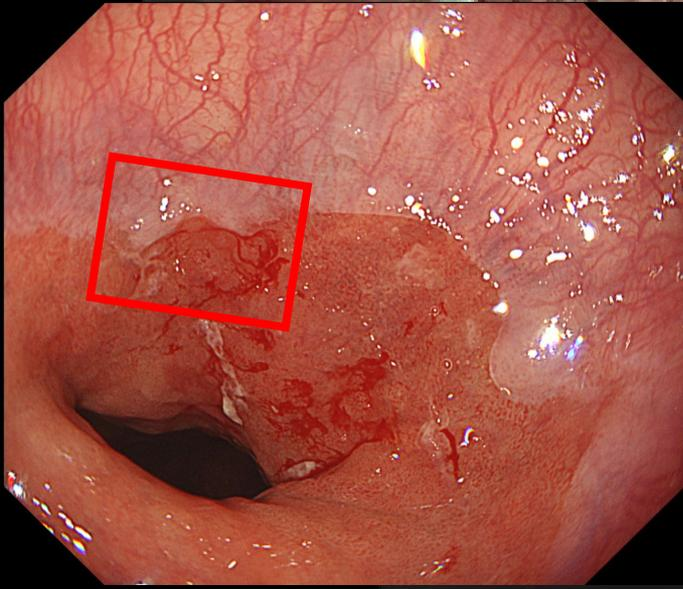

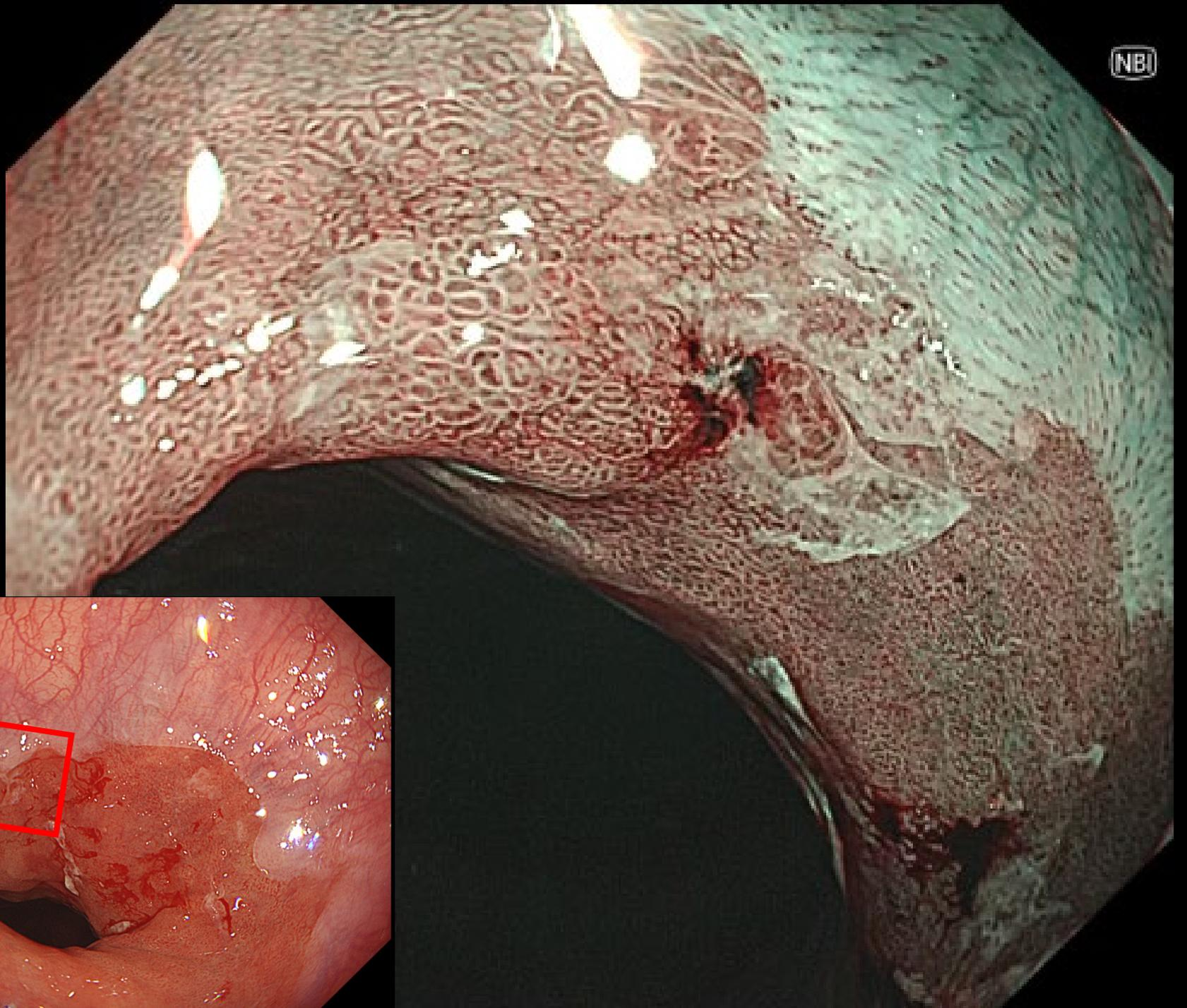

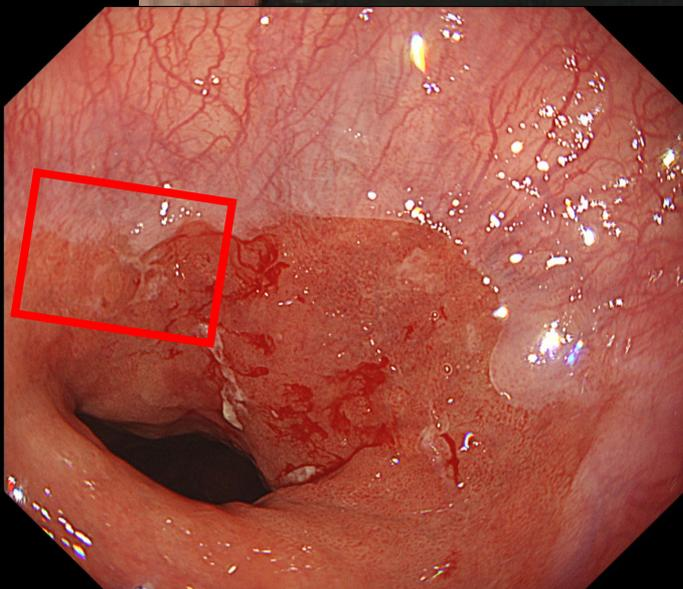

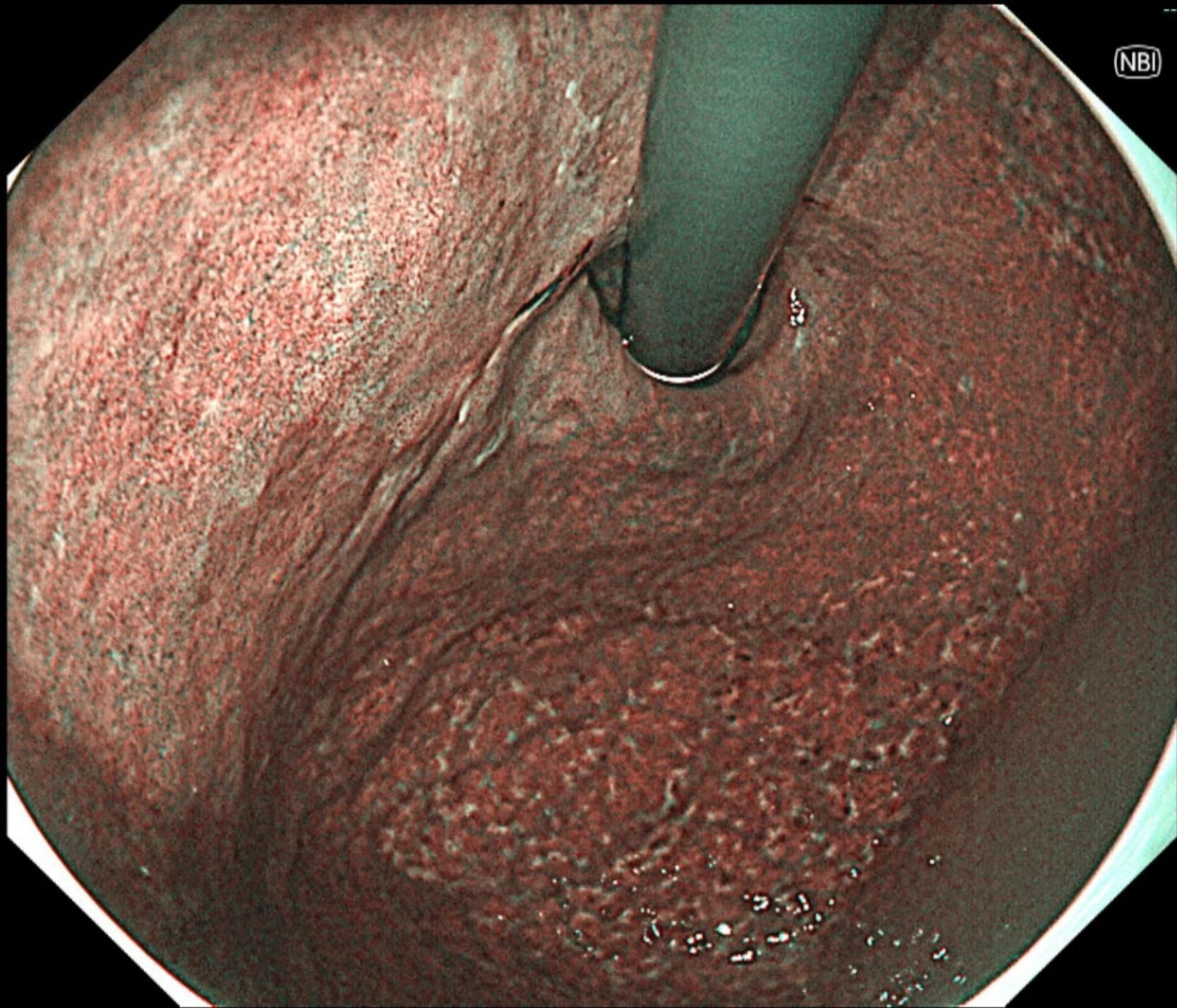

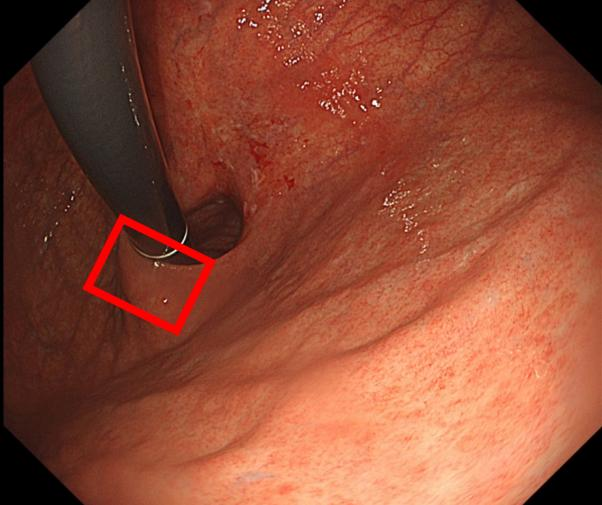

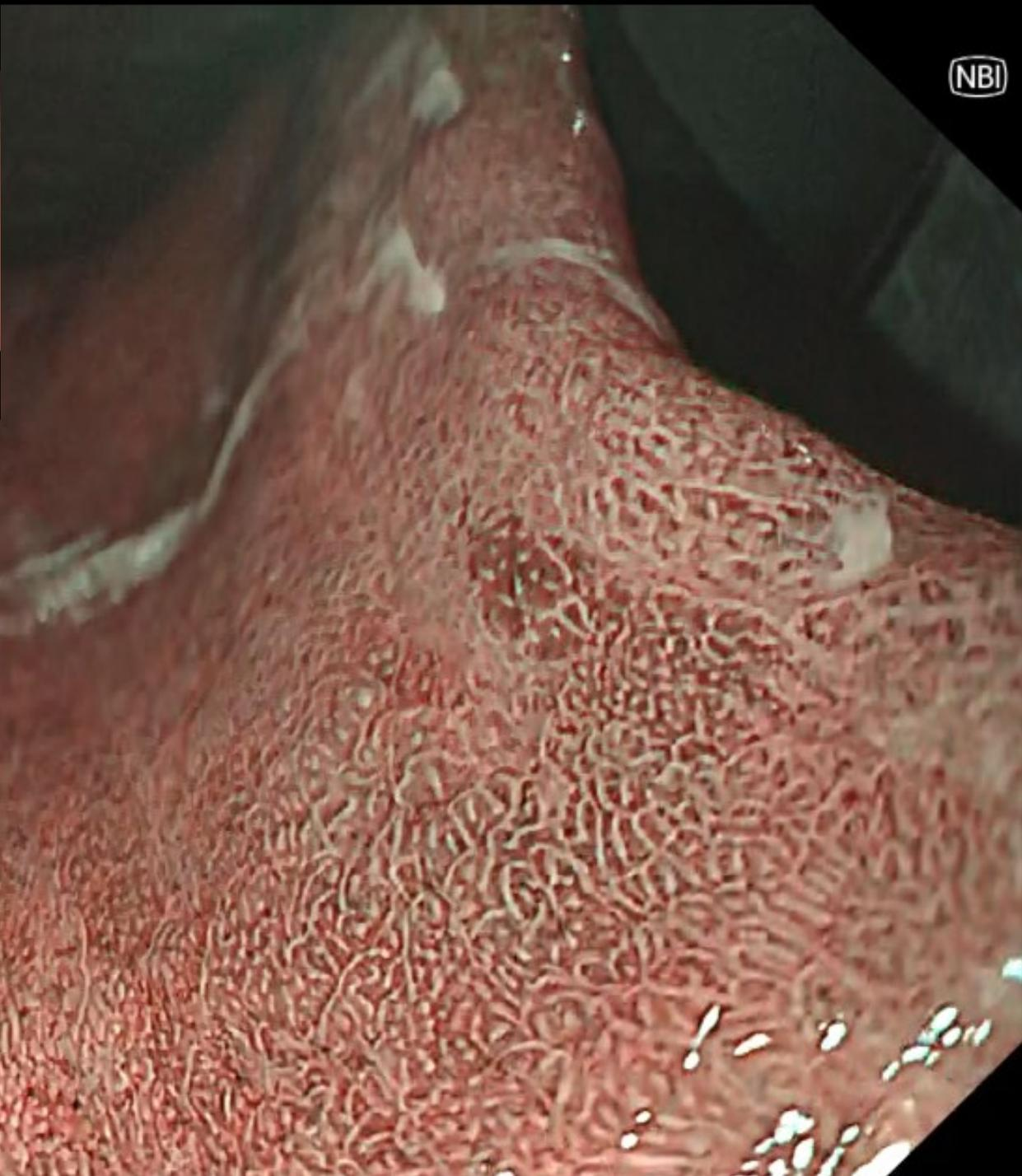

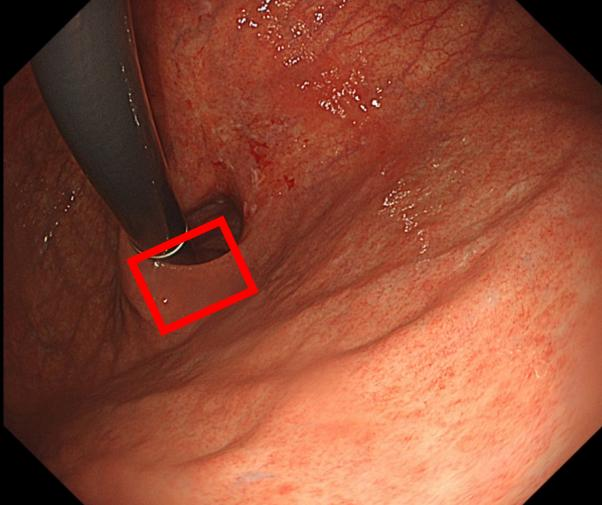

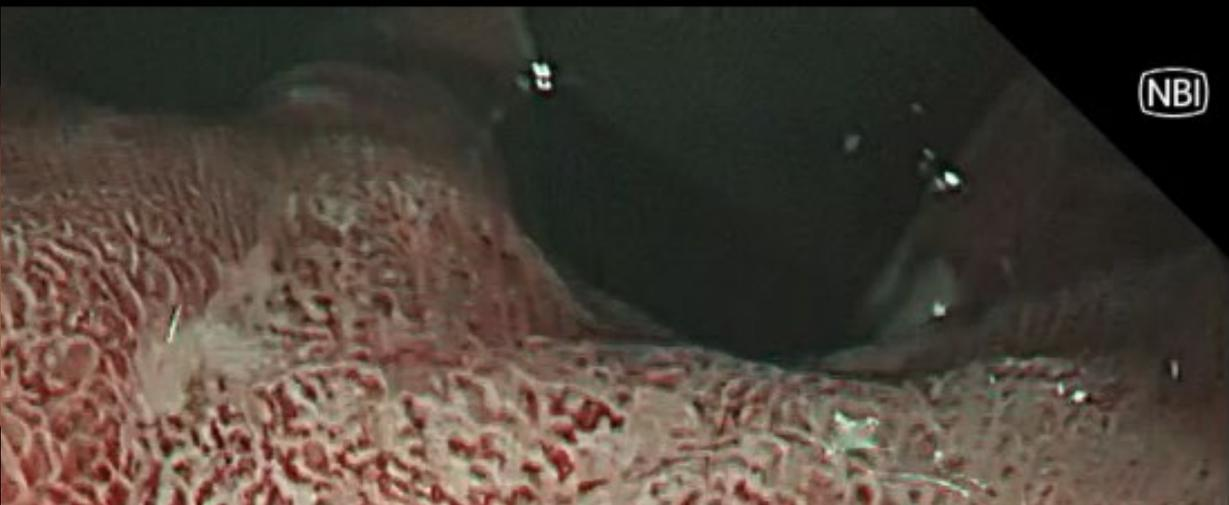

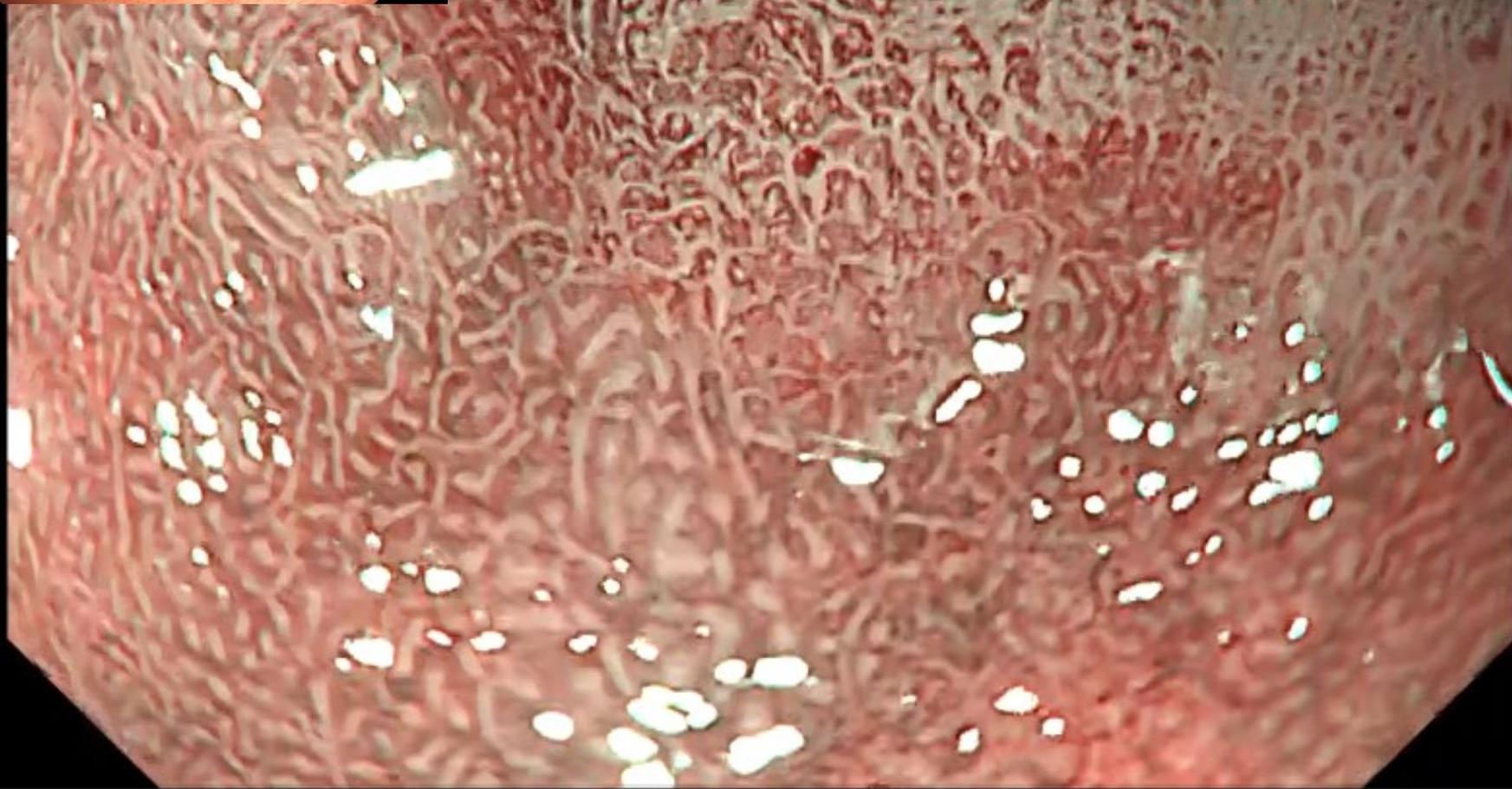

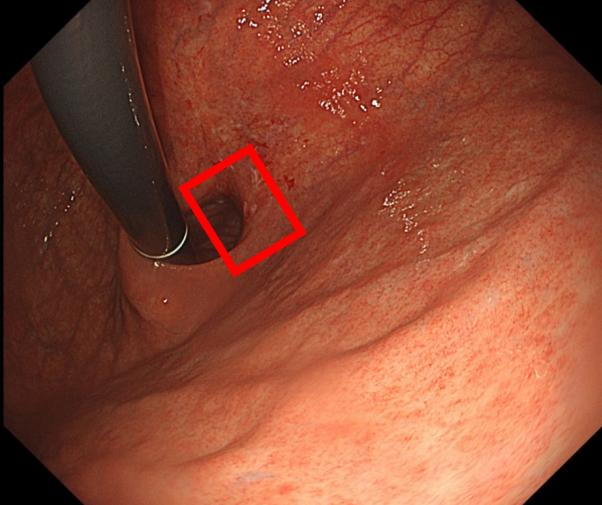

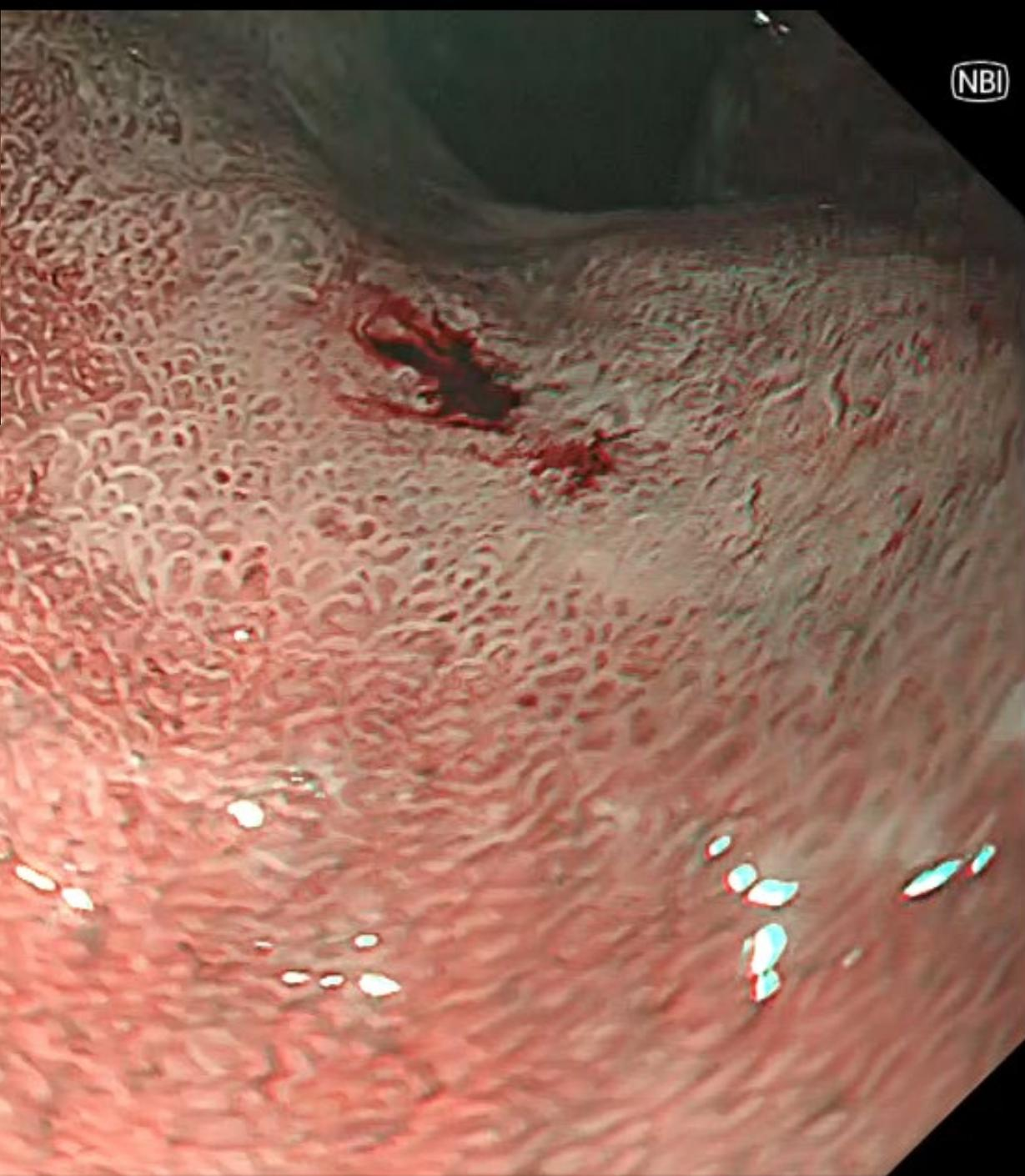

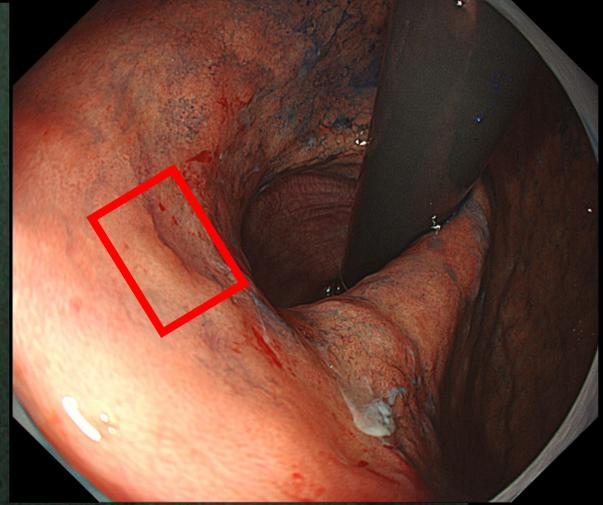

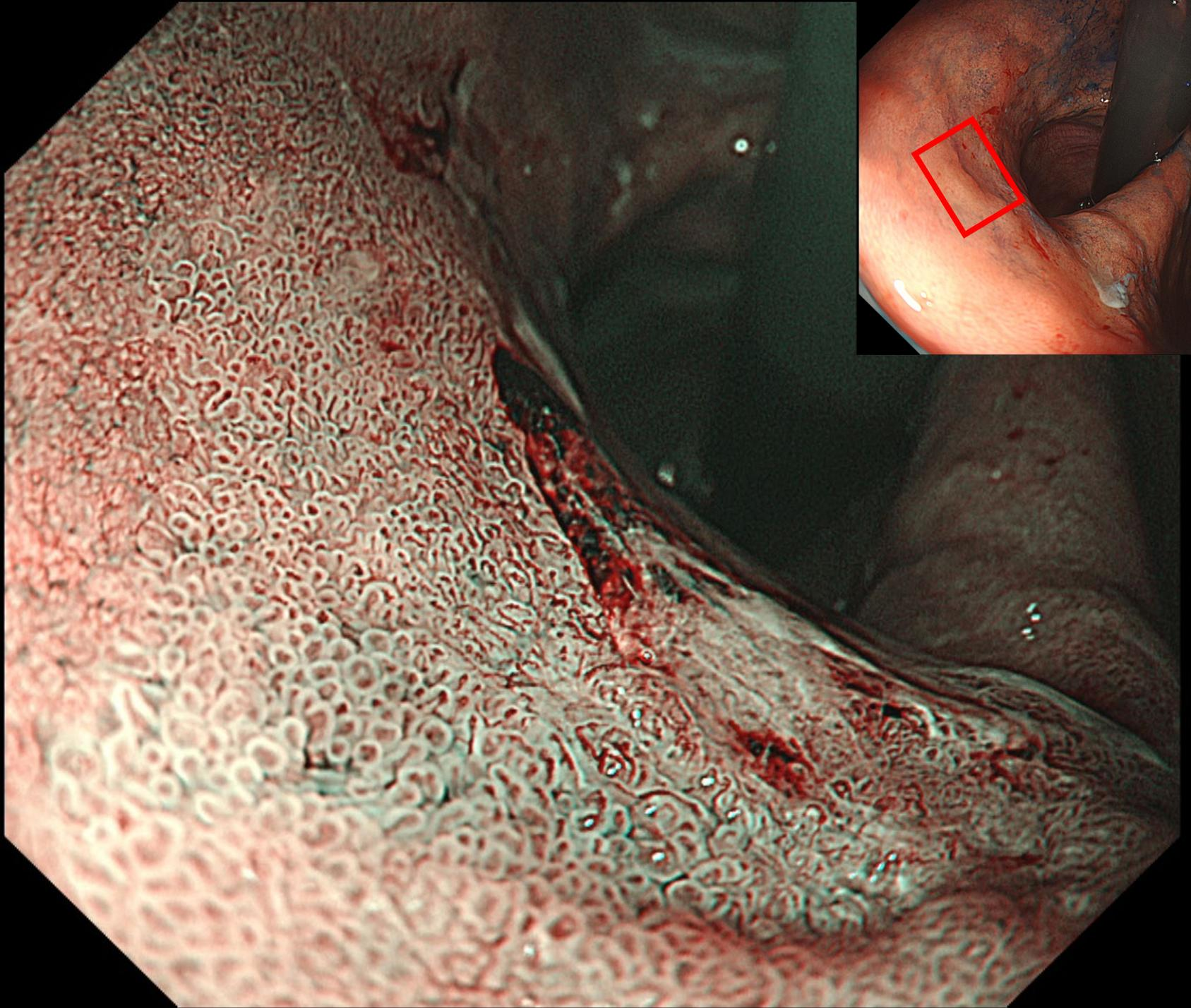

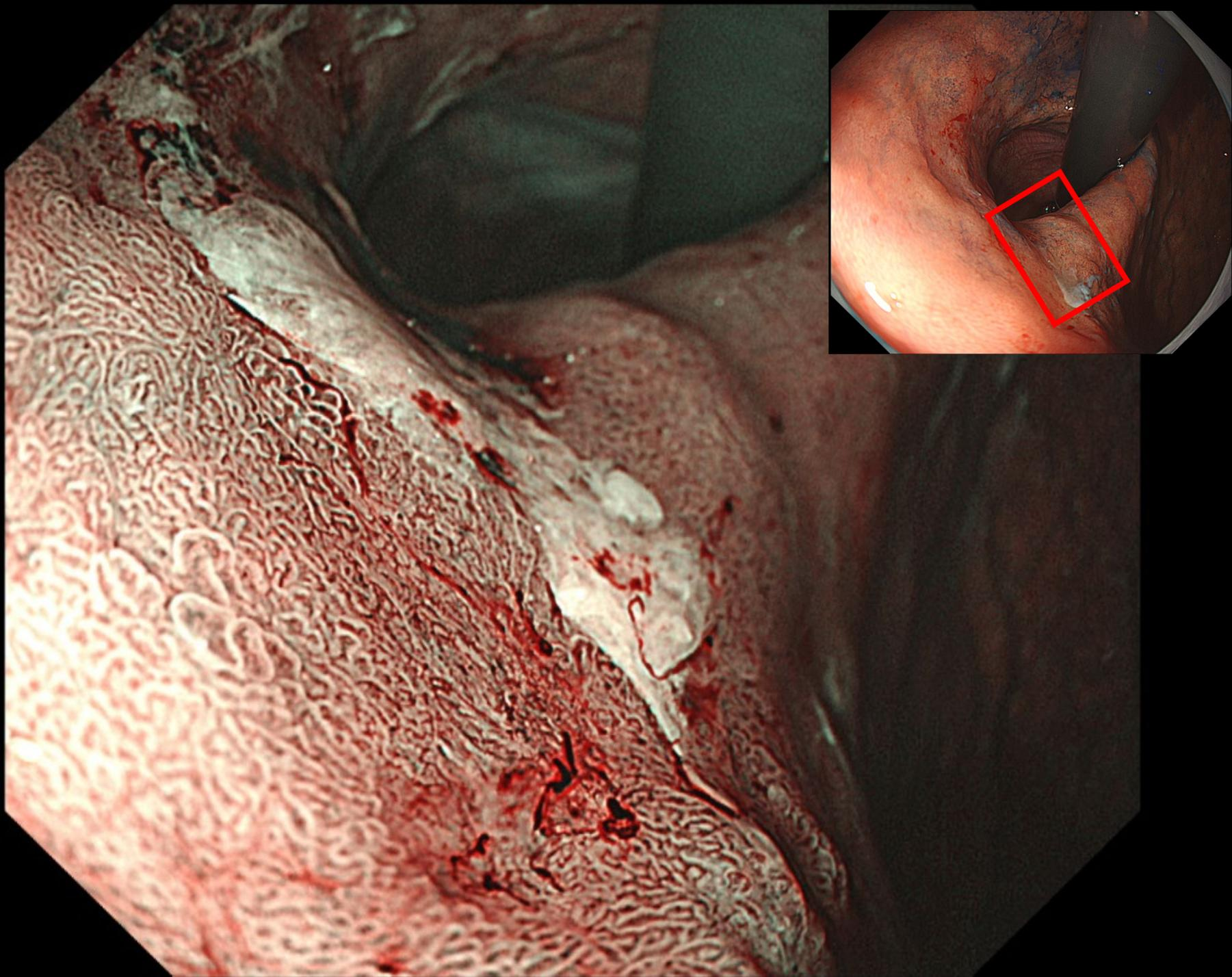

# 内視鏡診断

早期胃癌(噴門部、亜全周性)

大きさ:40mm程度 肉眼型:0-IIc, 分化型

深達度:M、UL0

NBI観察:DL present,

微小血管構造:irregular,

表面微細構造:irregular

**ESD**

	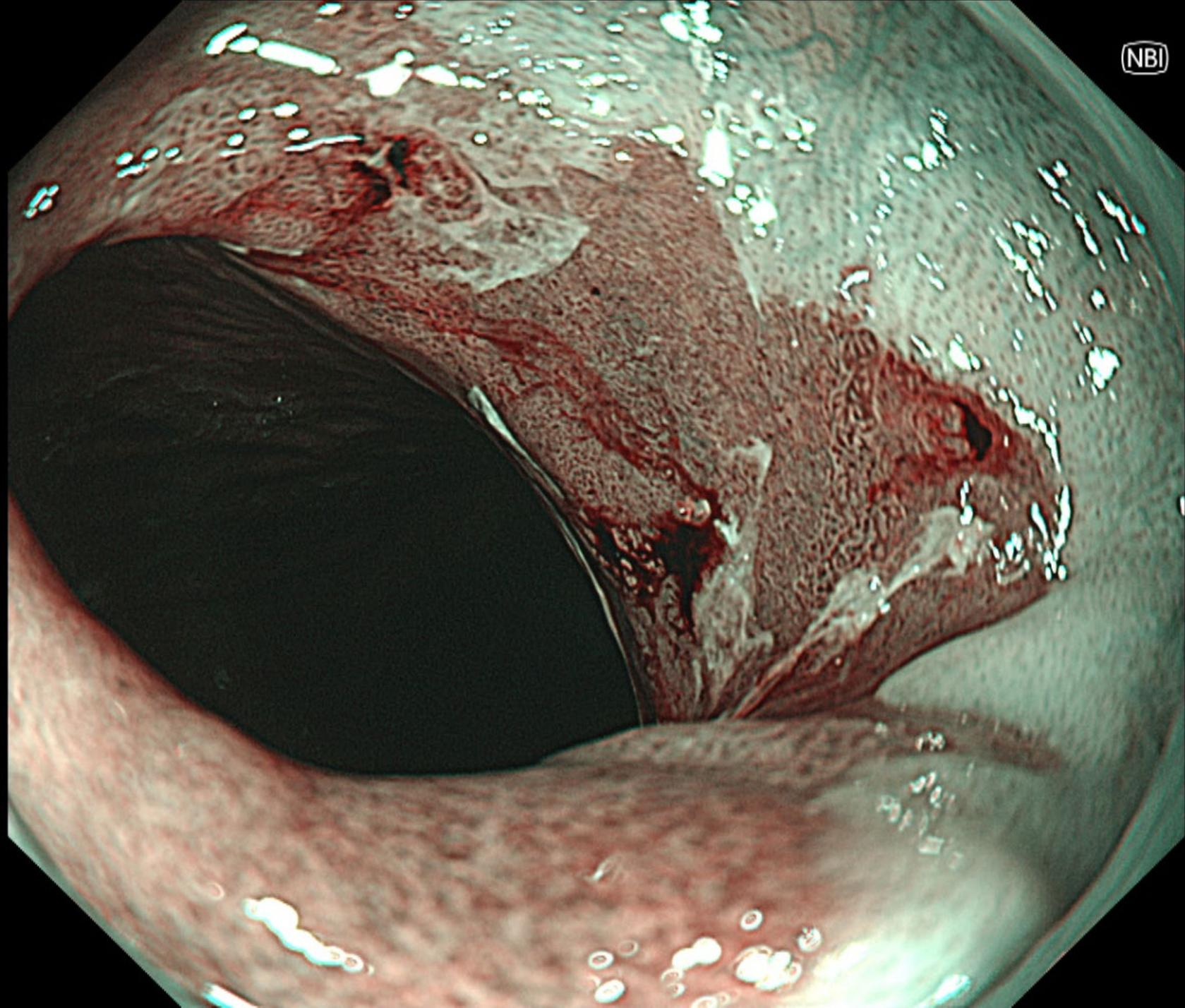 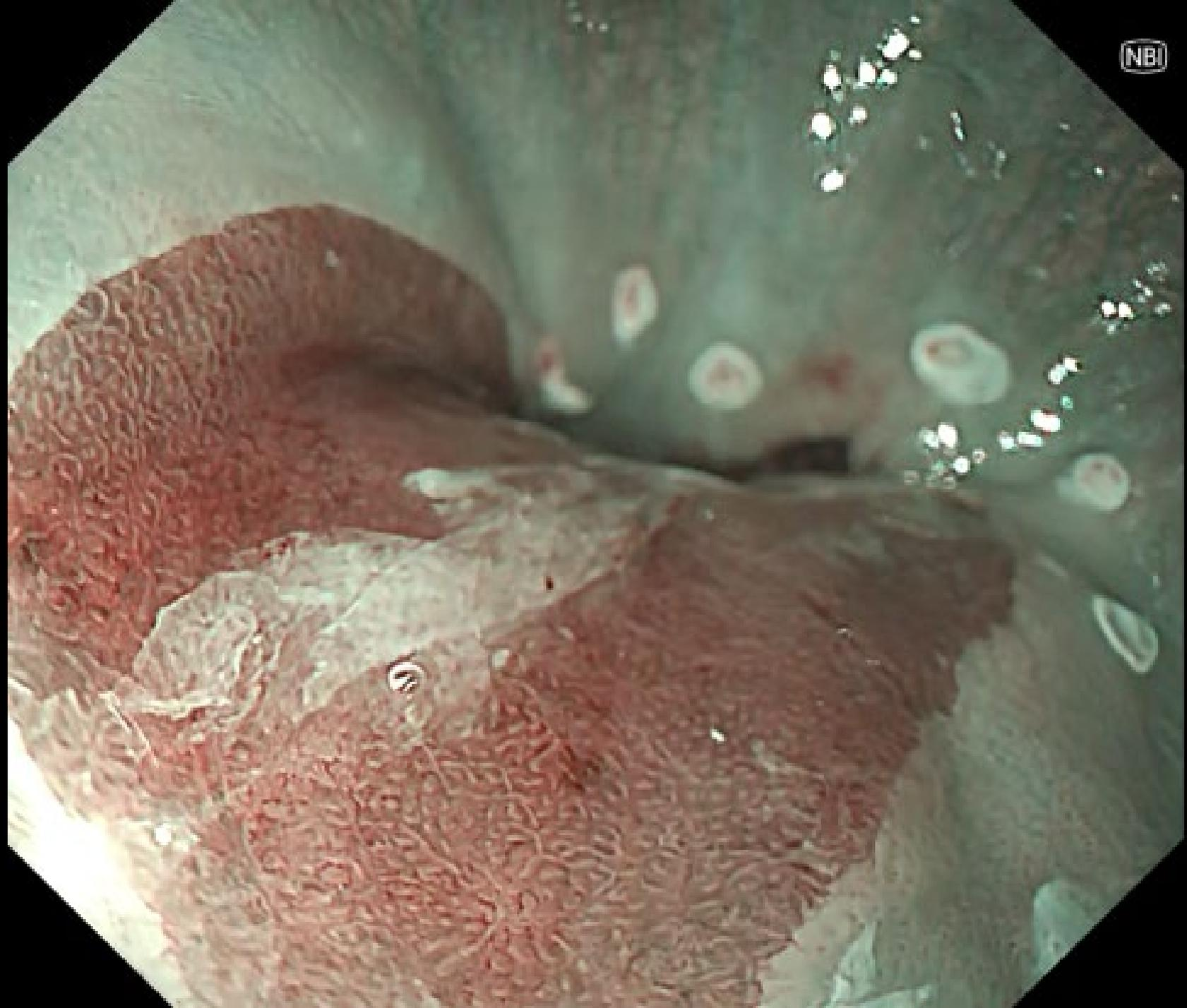 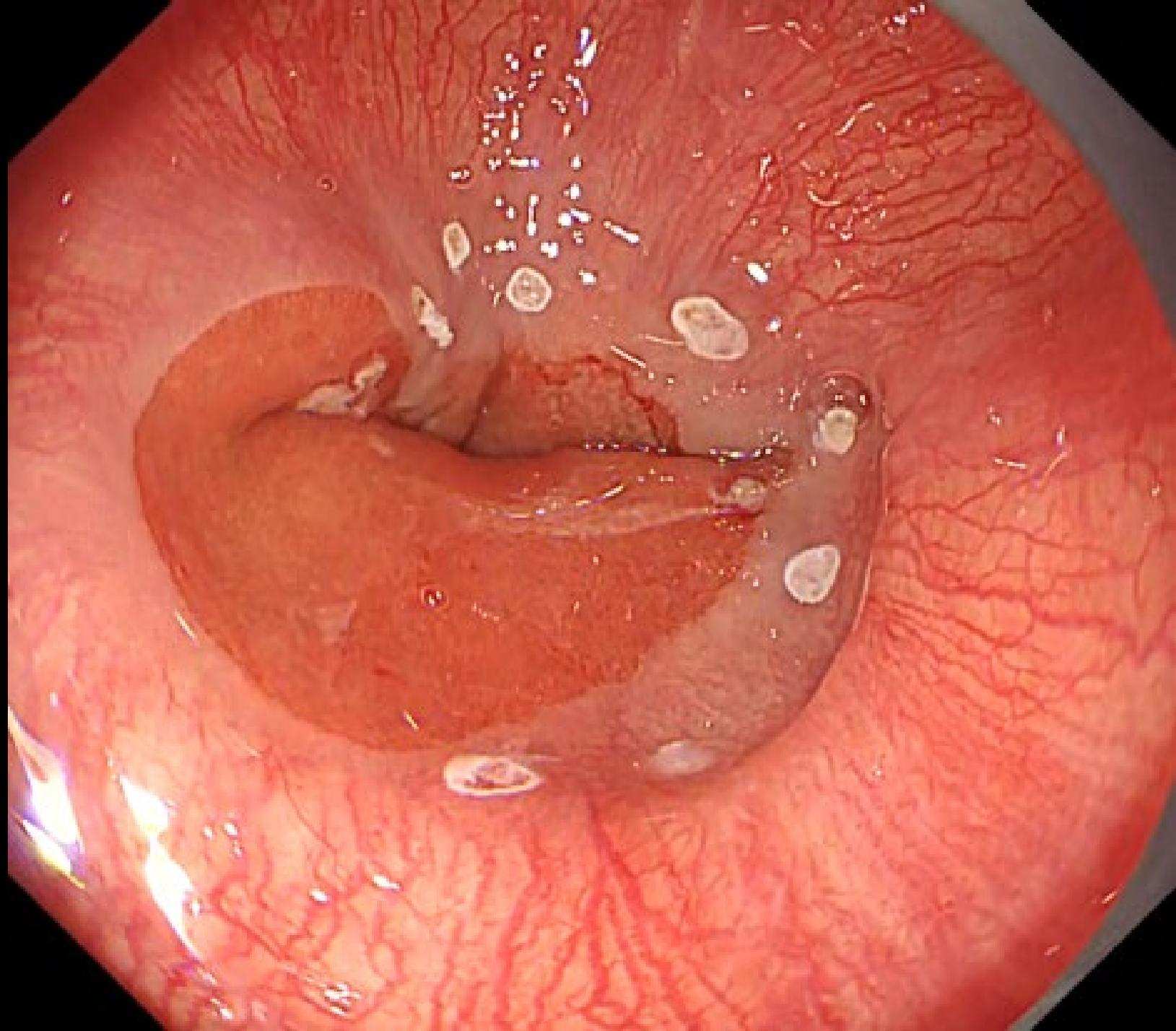 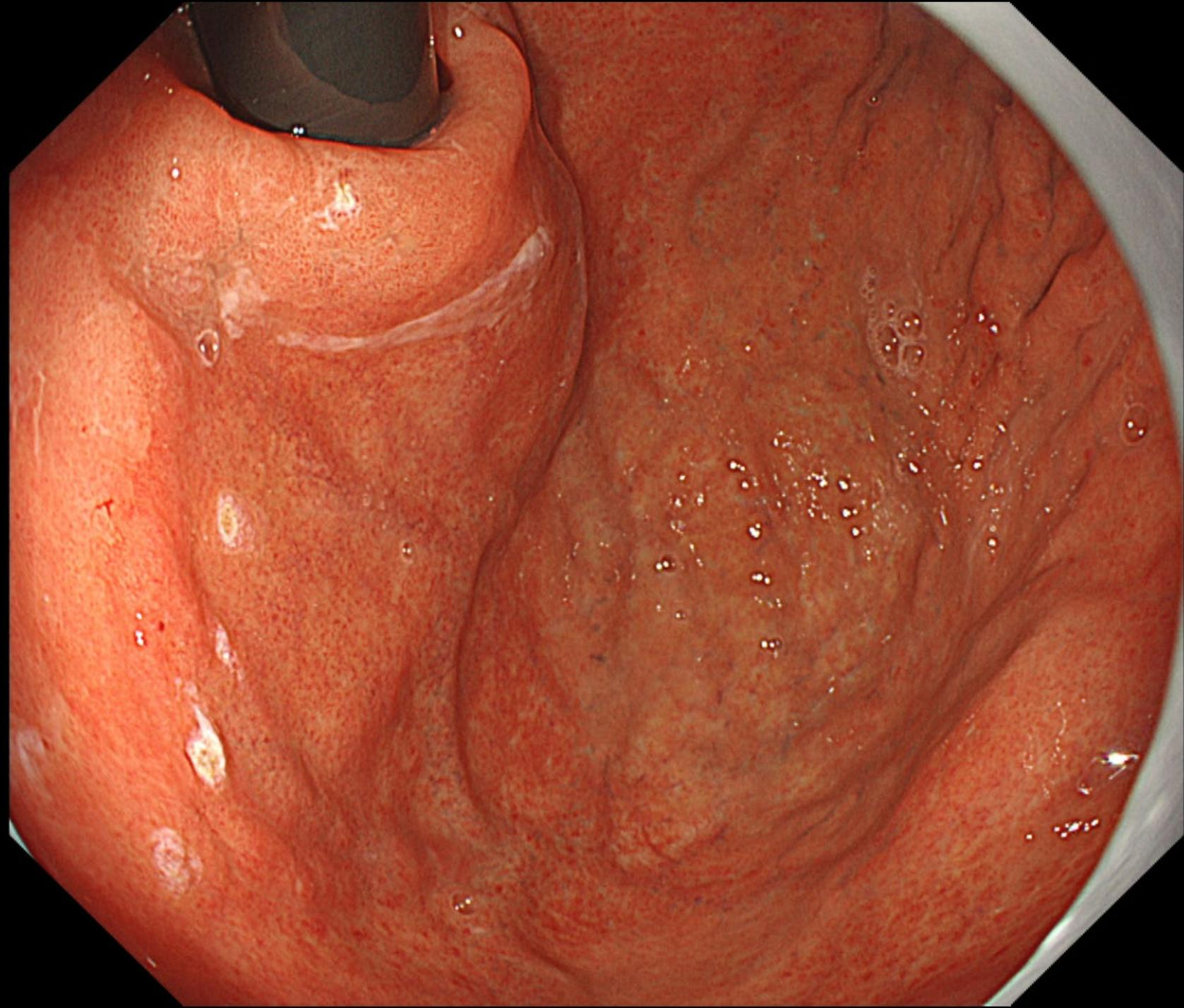 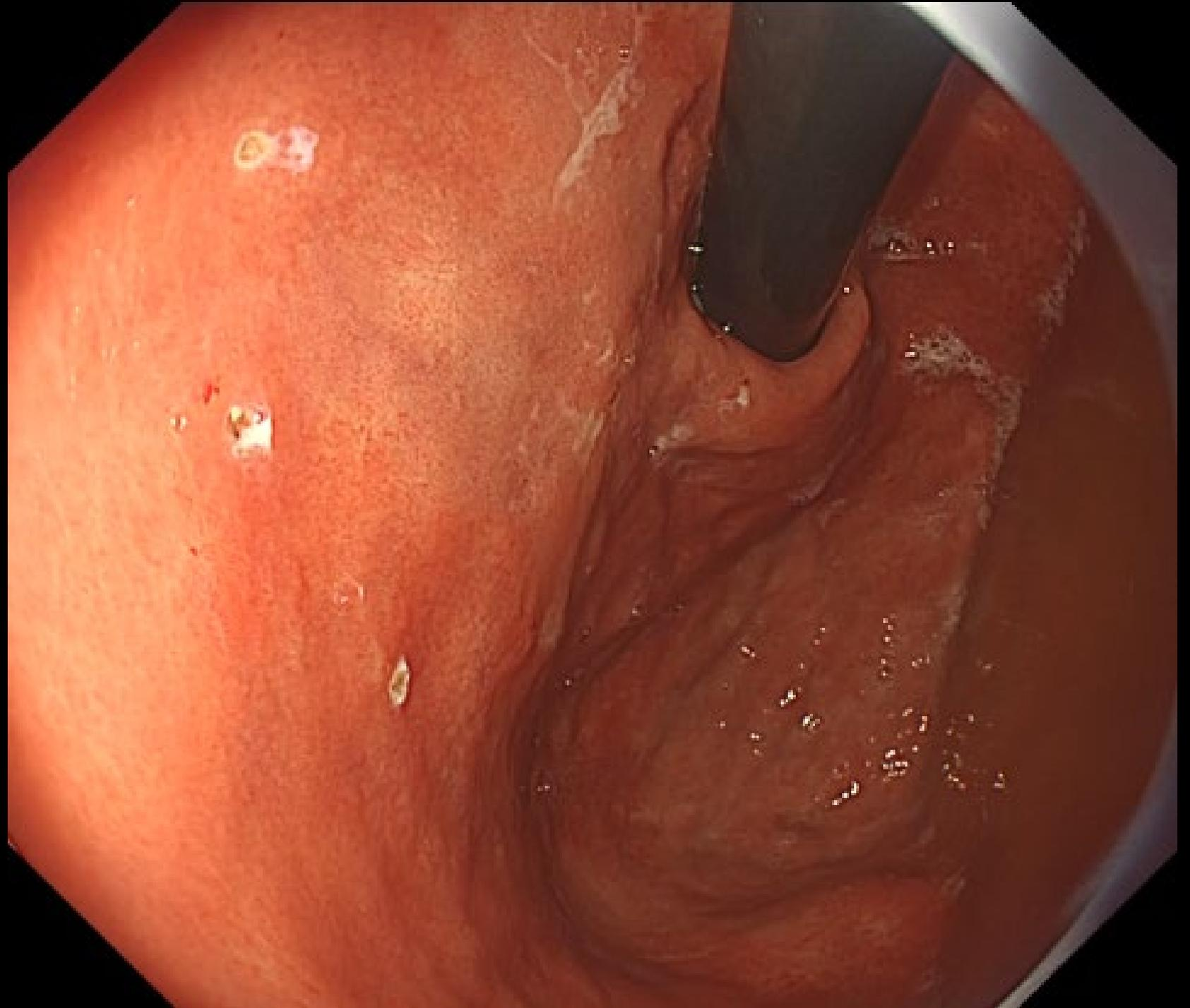 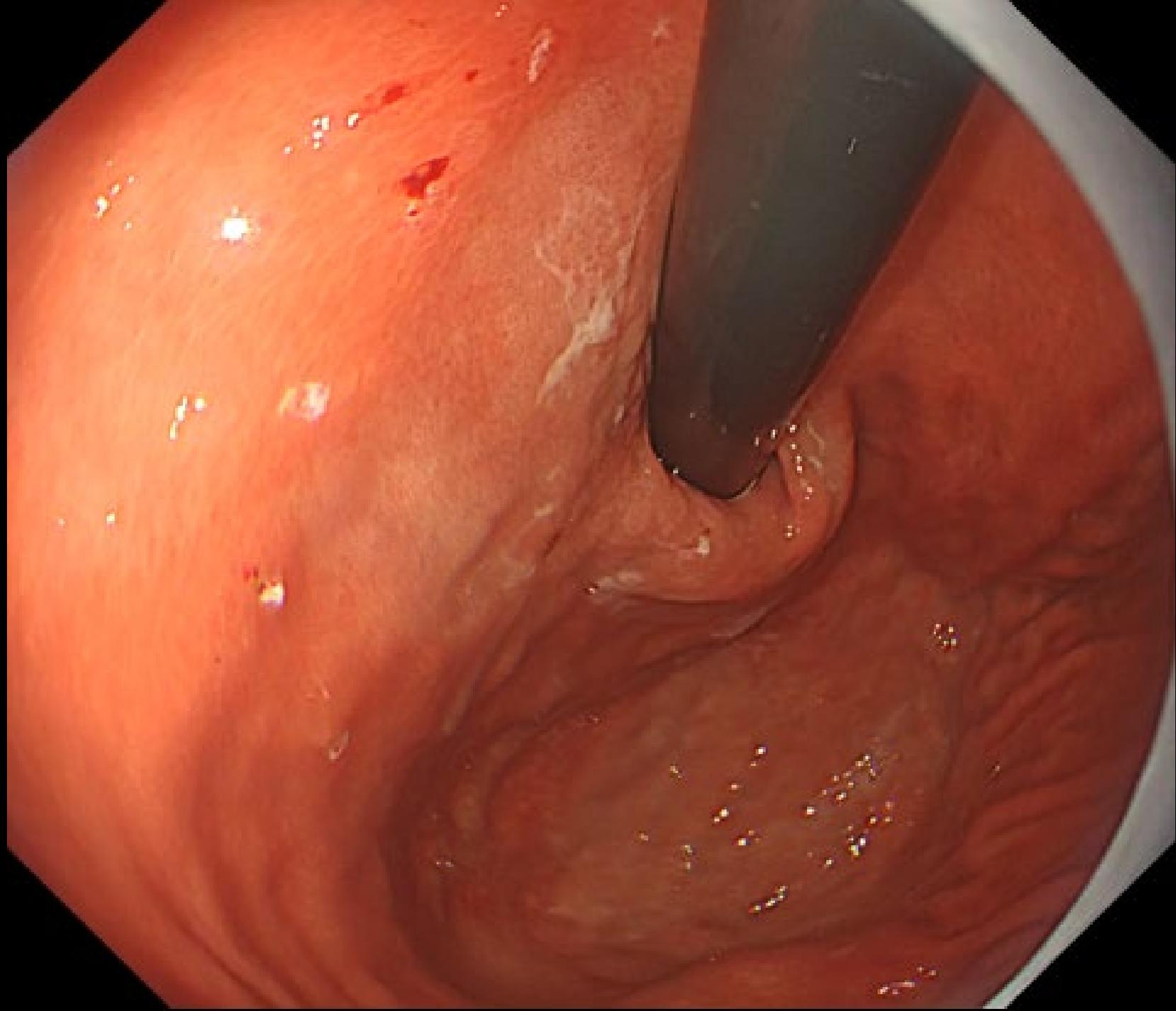 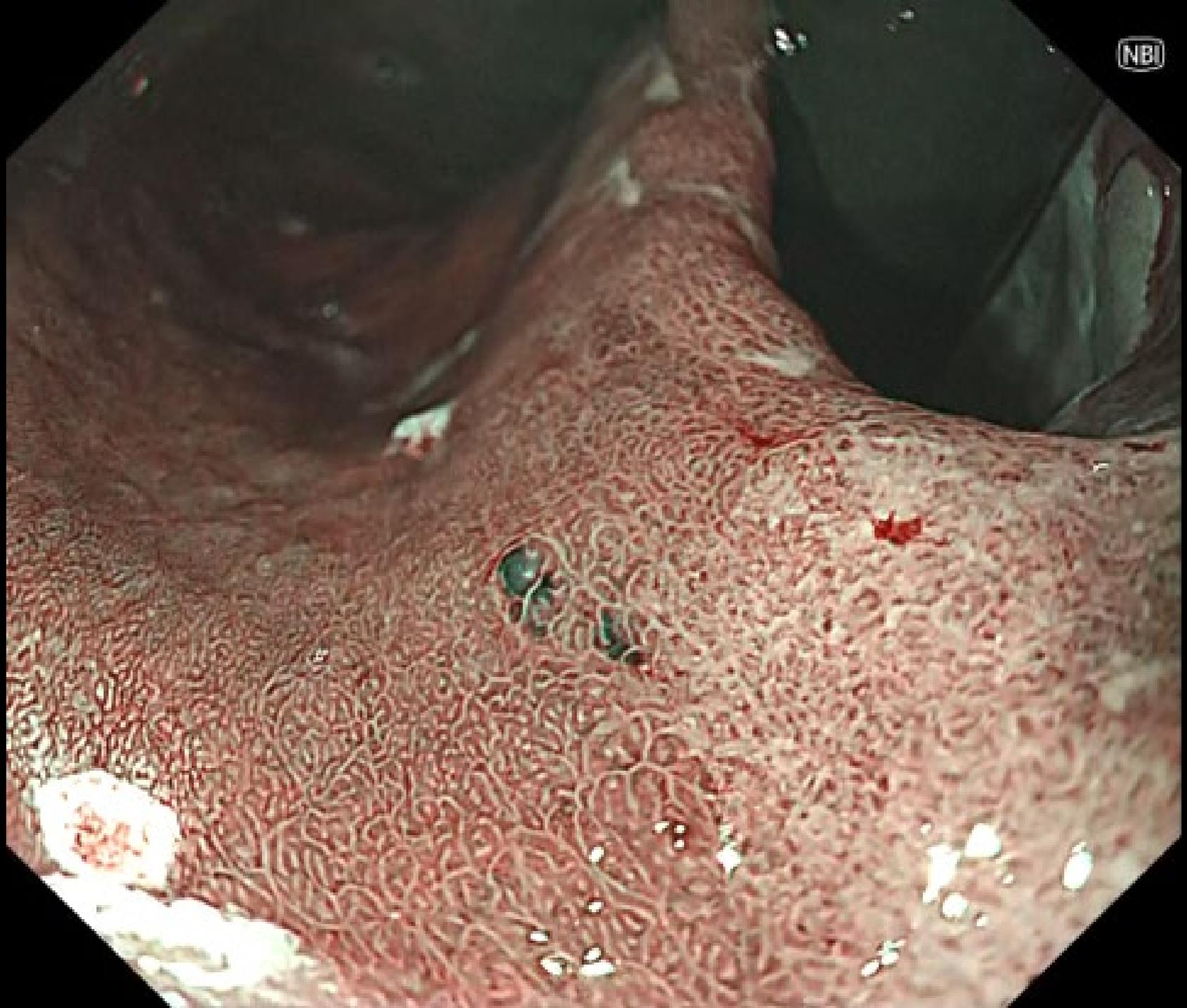 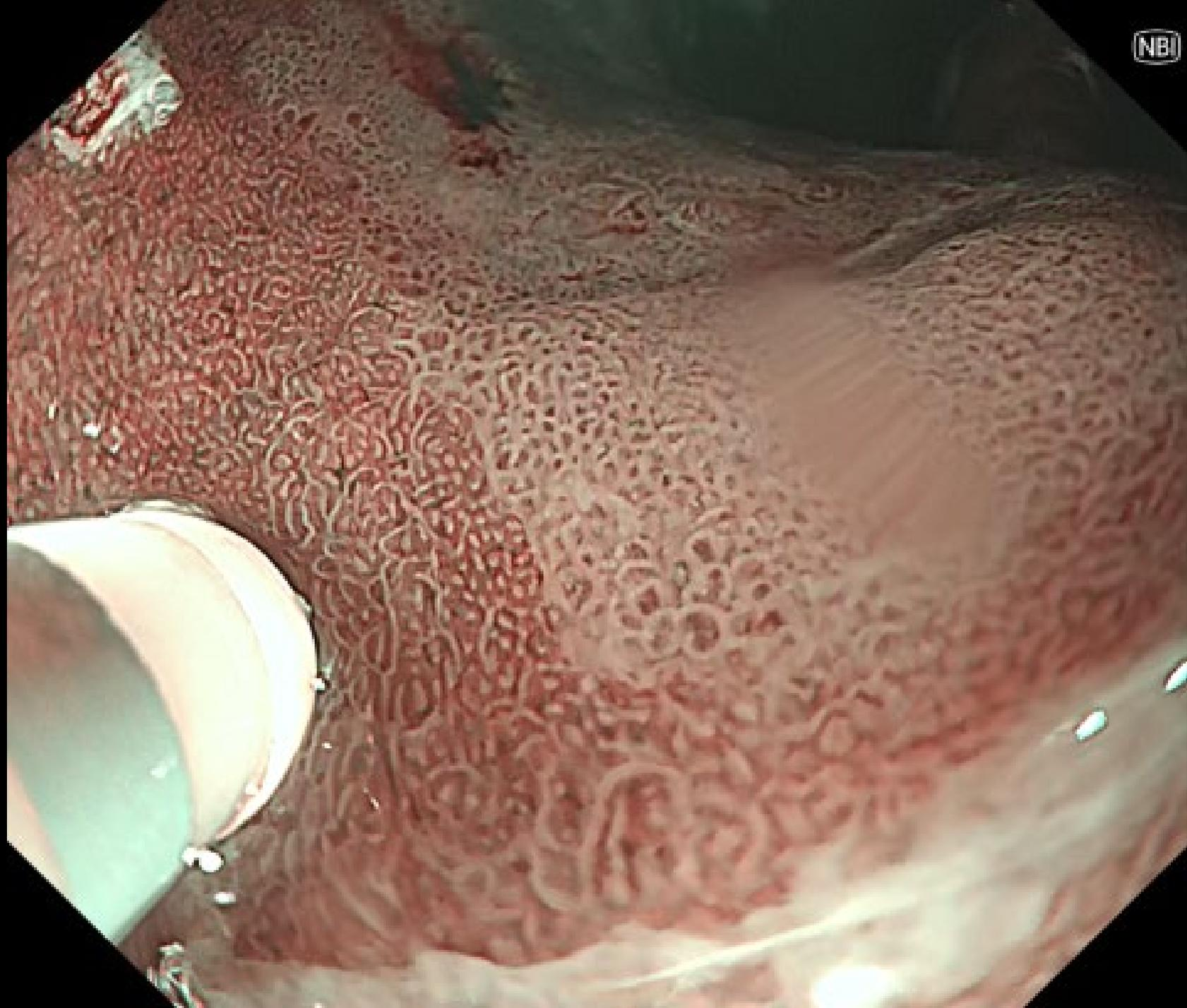 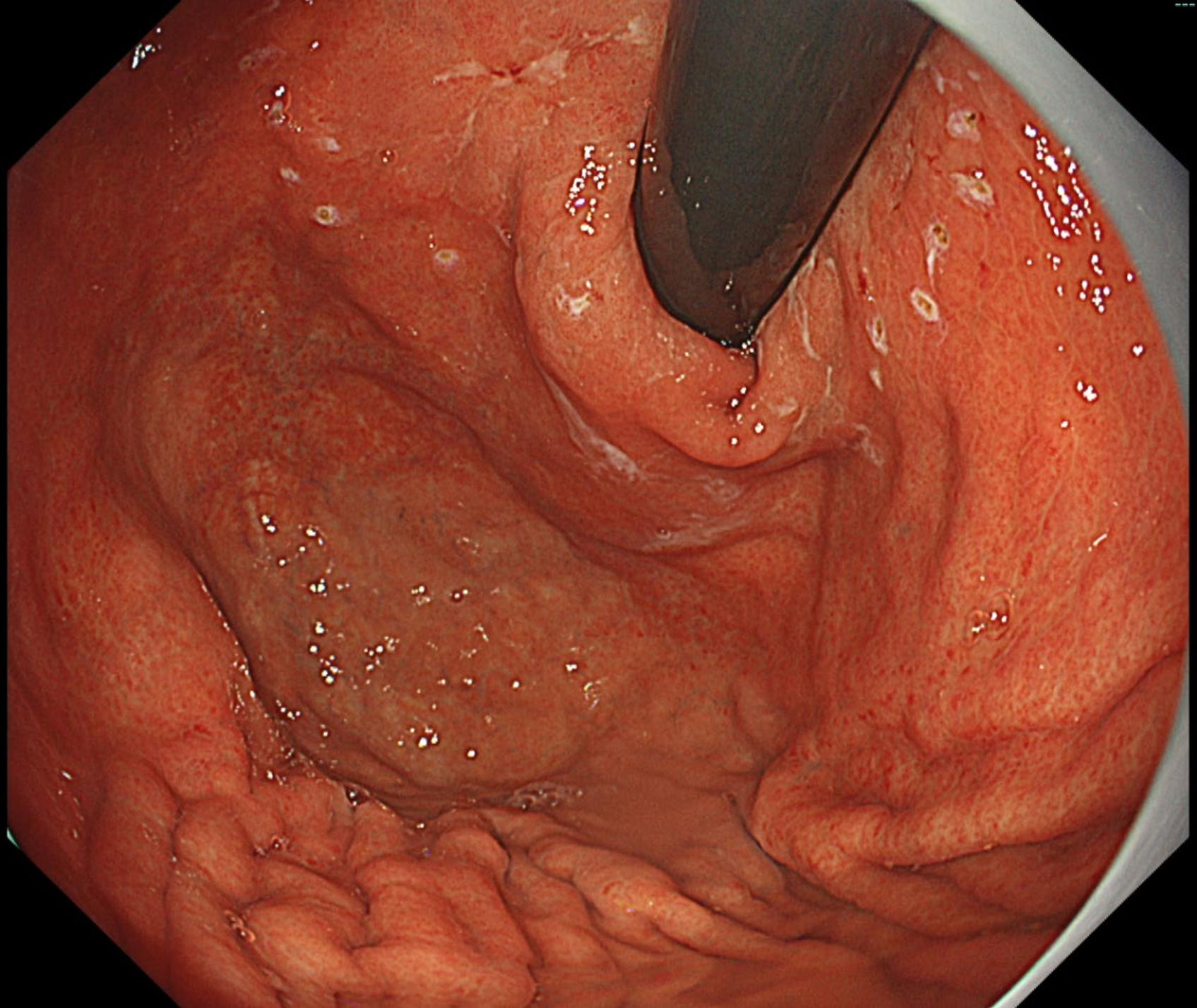 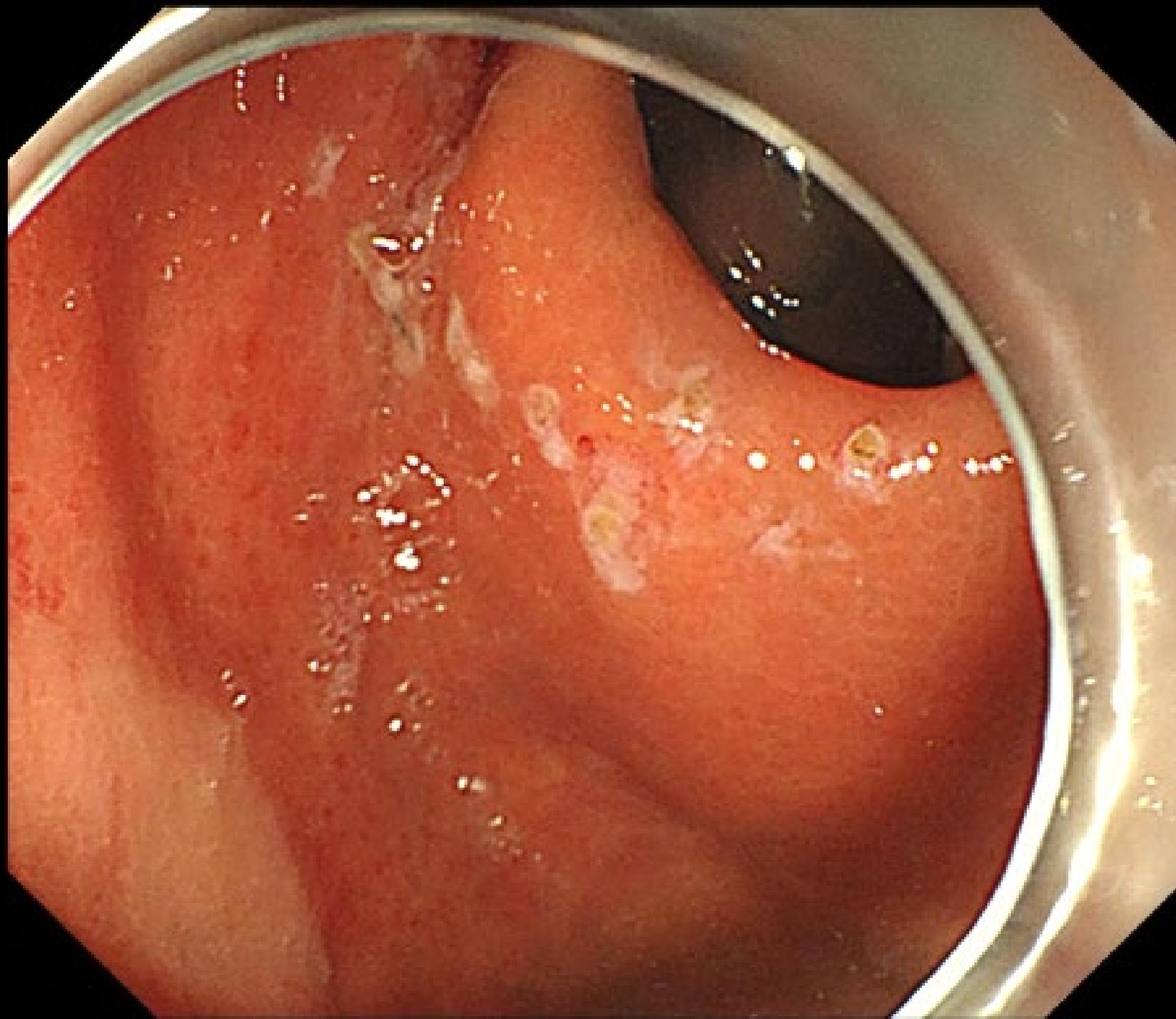 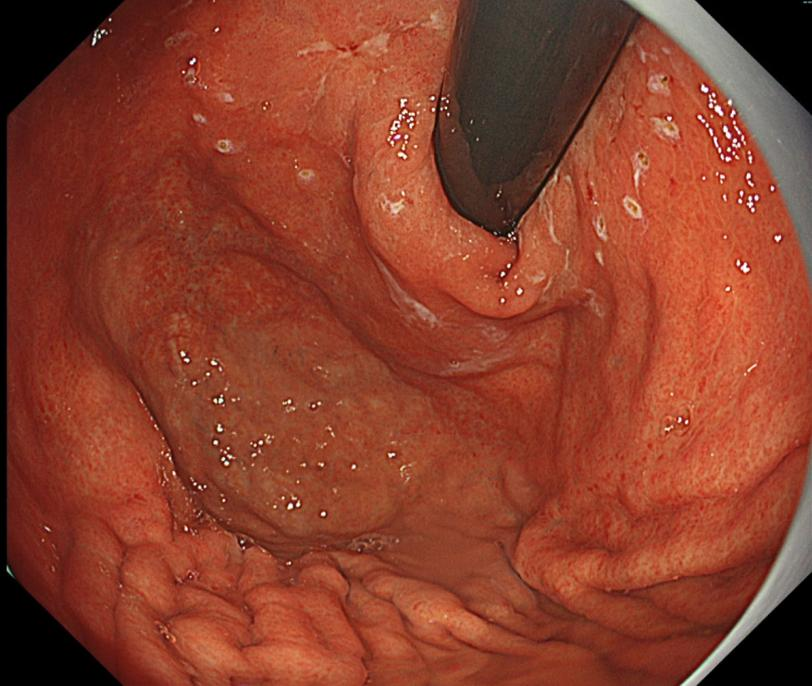 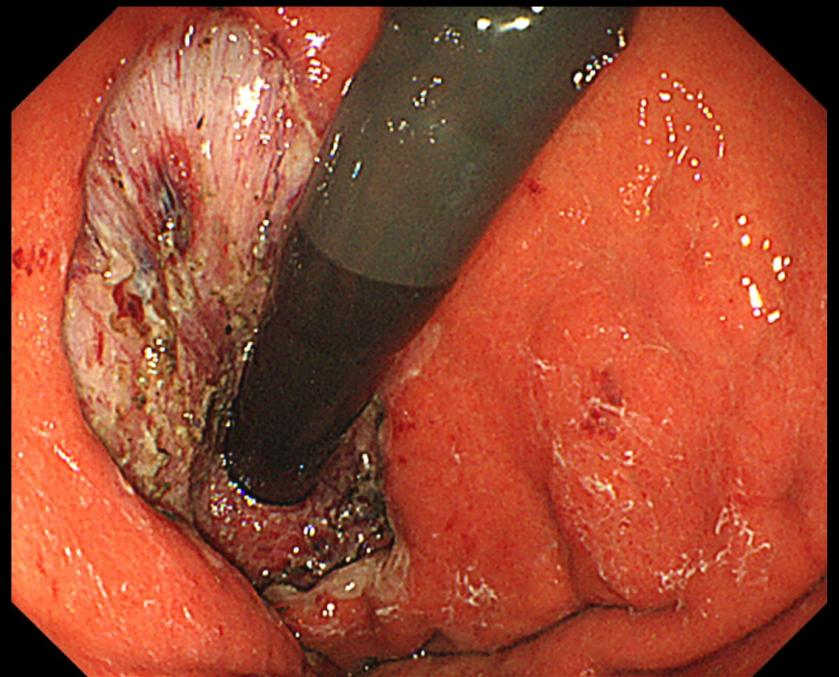 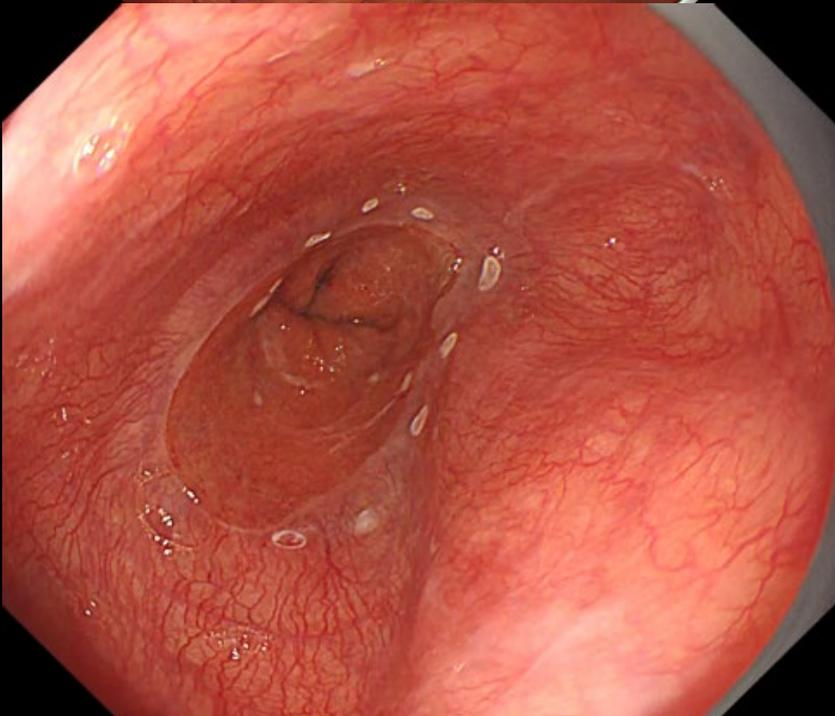 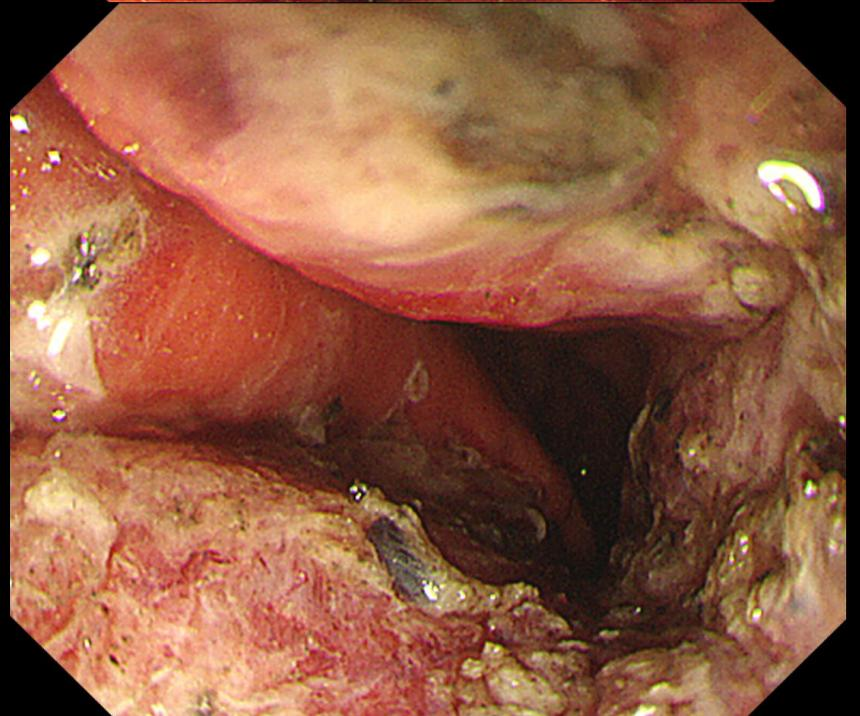 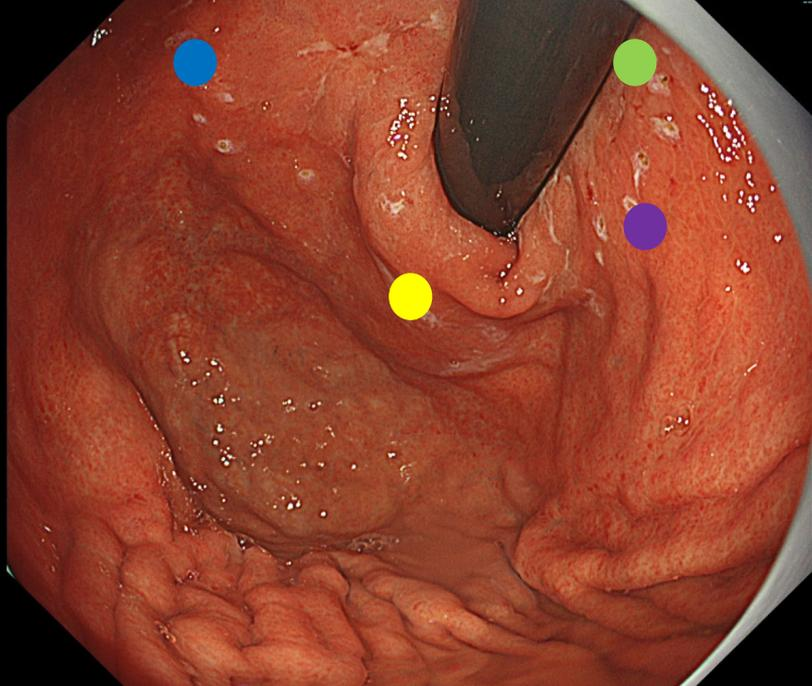 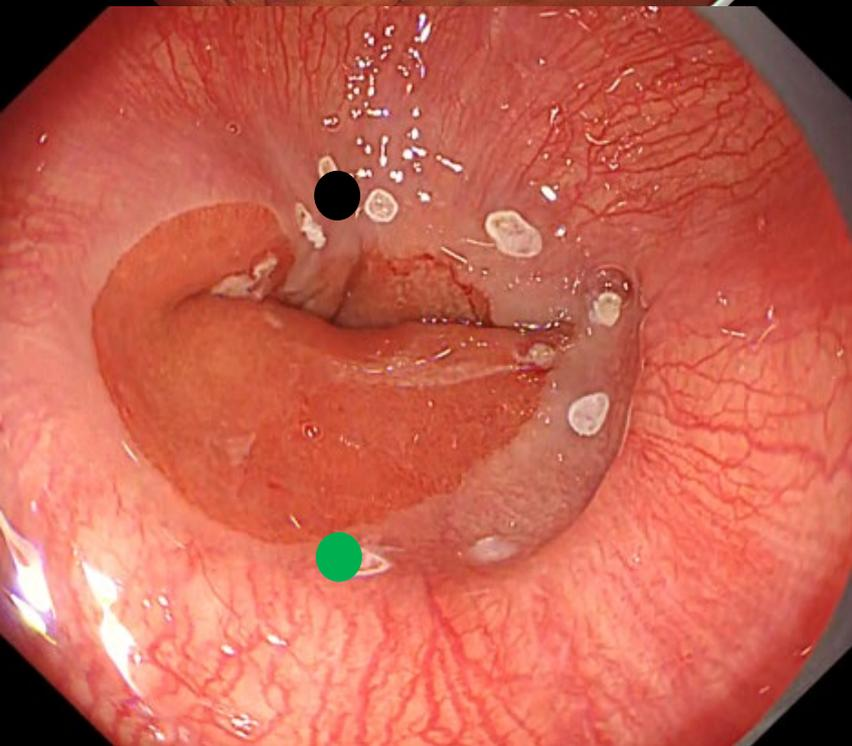 小弯側	
後壁側		前壁側
	穹窿部	

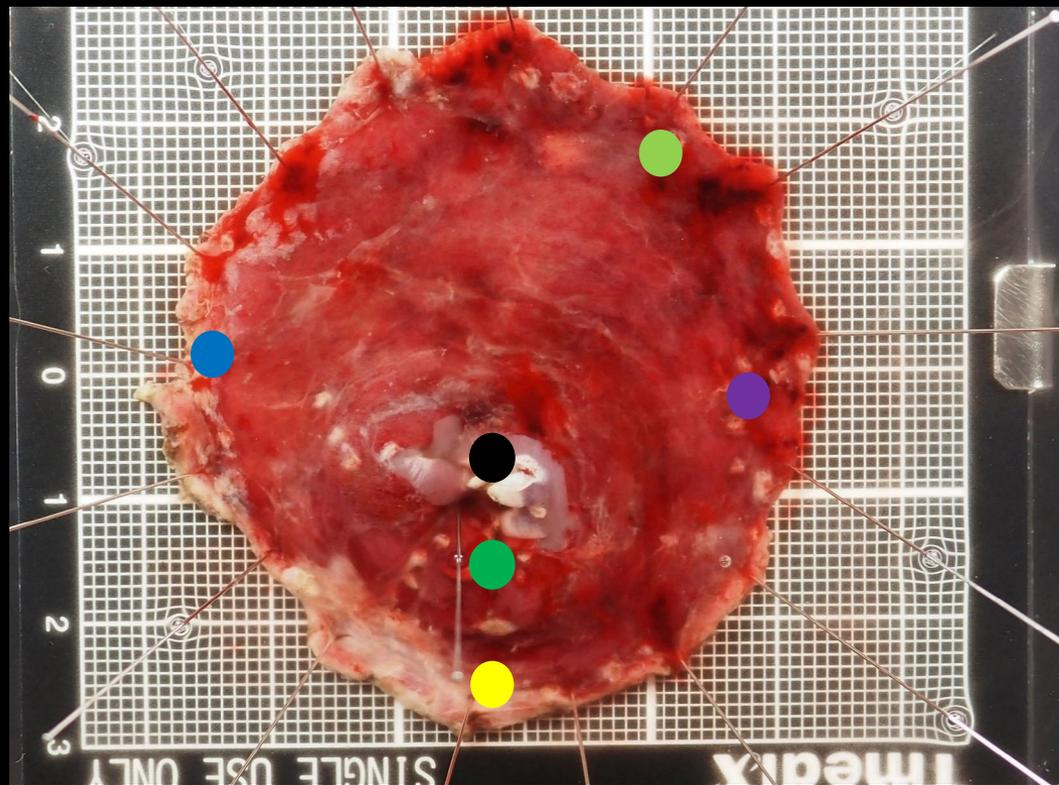

小弯側

後壁側

前壁側

穹窿部



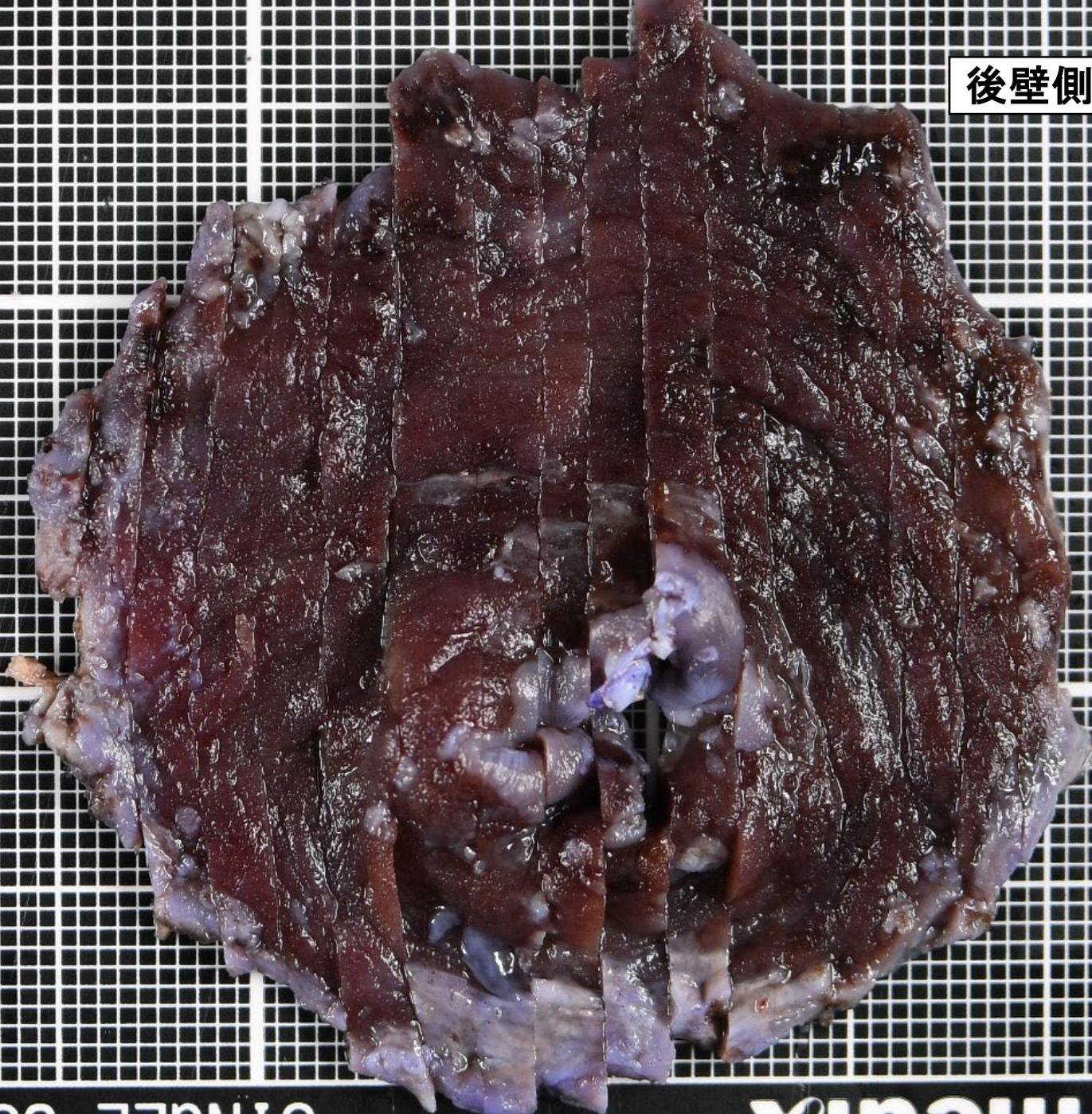

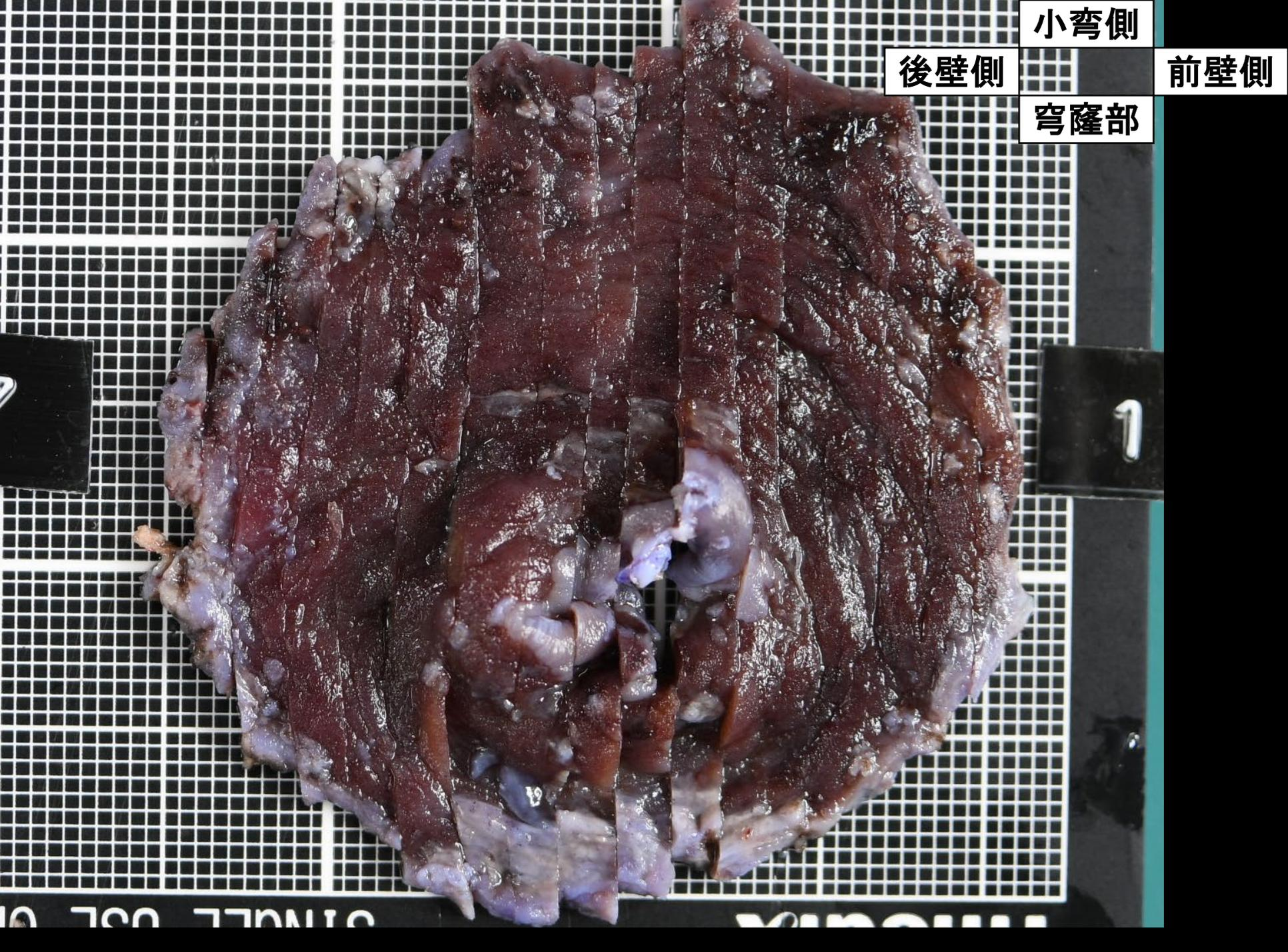

後壁側

小穹側

前壁側

穹窿部



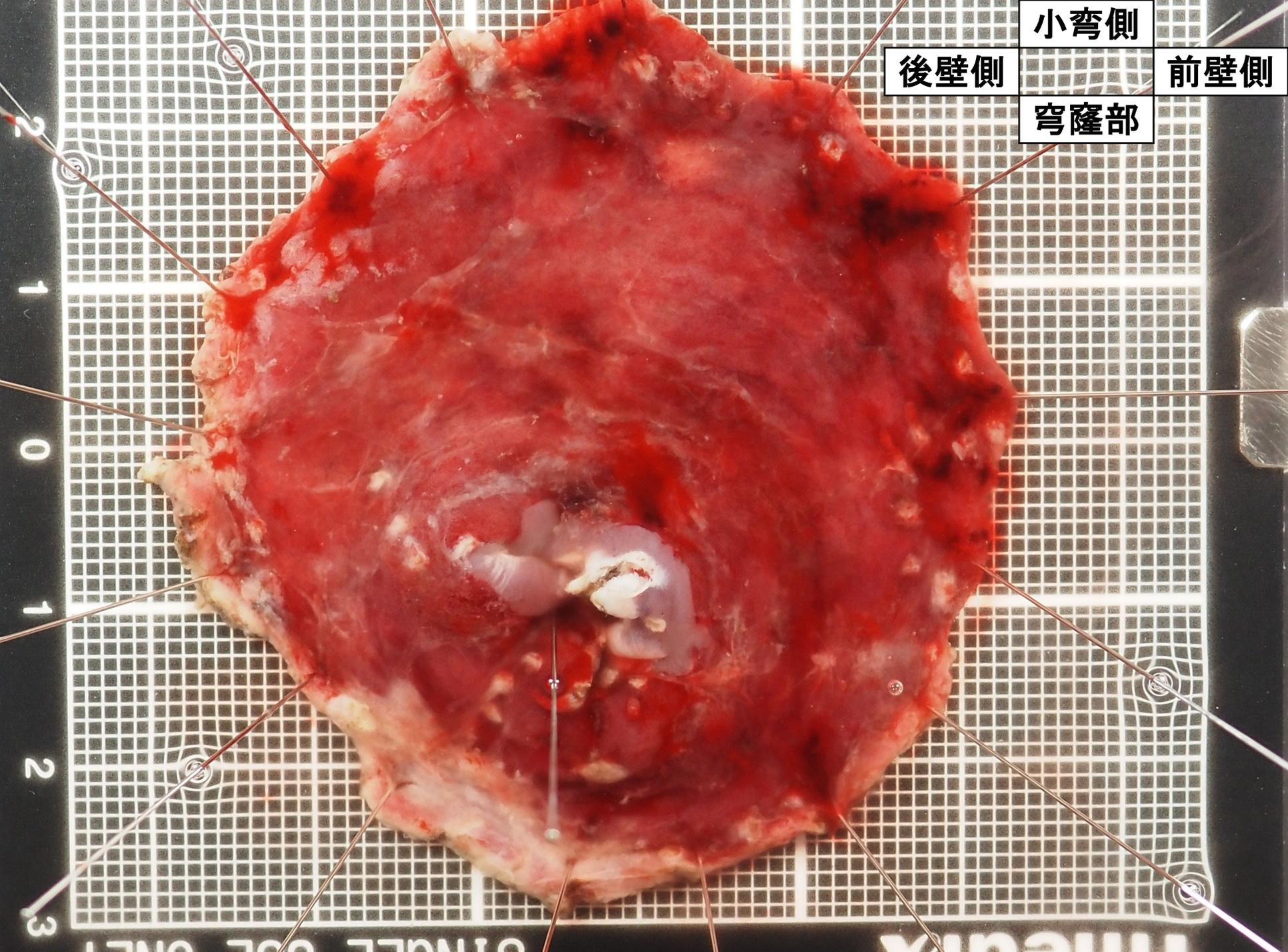

小弯側

後壁側

前壁側

穹隆部

2

1

0

1

2

3

SHIMIZU SINGLE USE ONLY



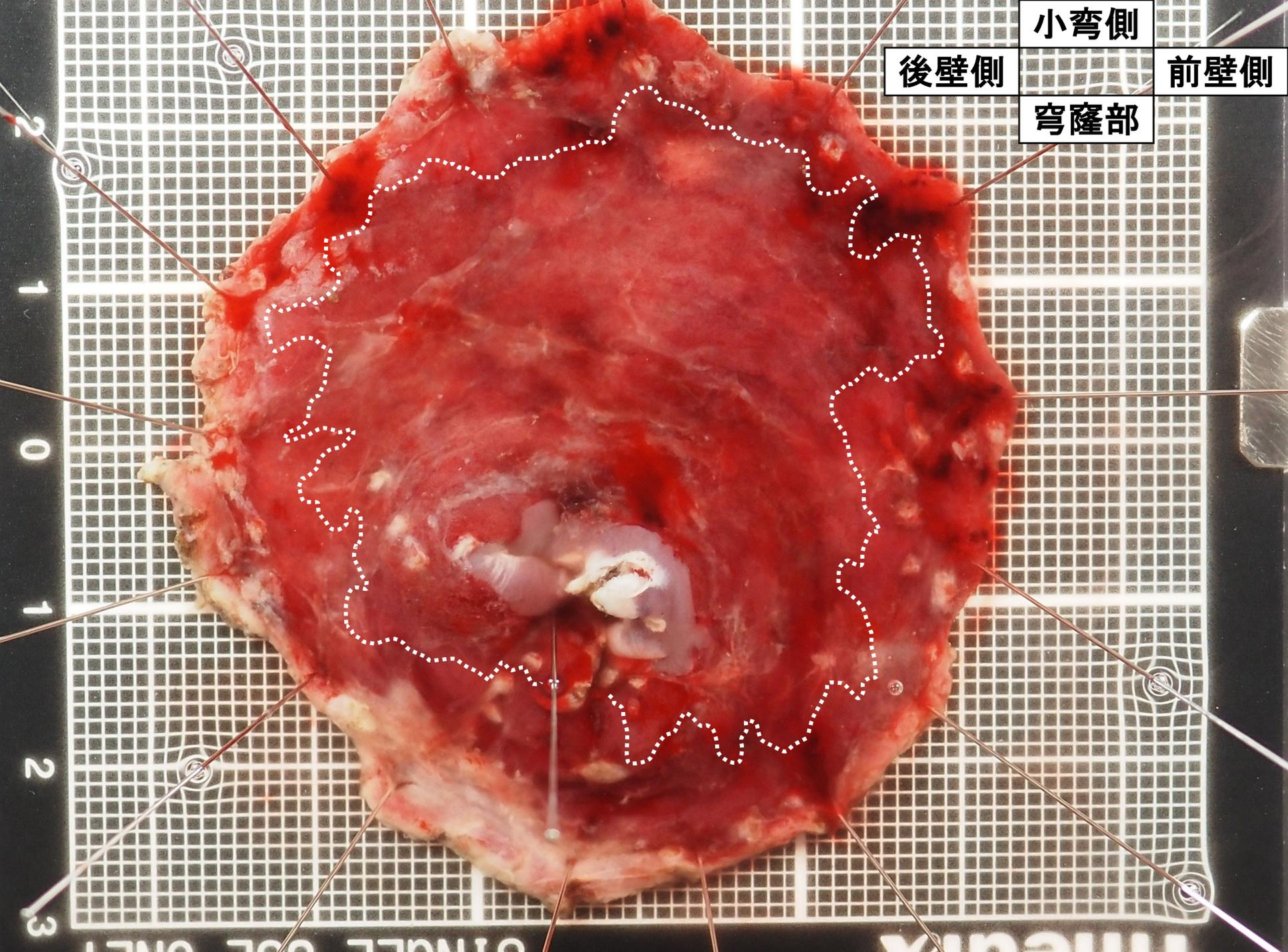

小弯側

後壁側

前壁側

穹隆部

1

0

1

2

3



小弯側

後壁側

前壁側

穹隆部

17  
16  
15  
14  
13  
12  
11  
10  
9  
8  
7  
6  
5  
4  
3  
2  
1

1  
0  
1  
2  
3



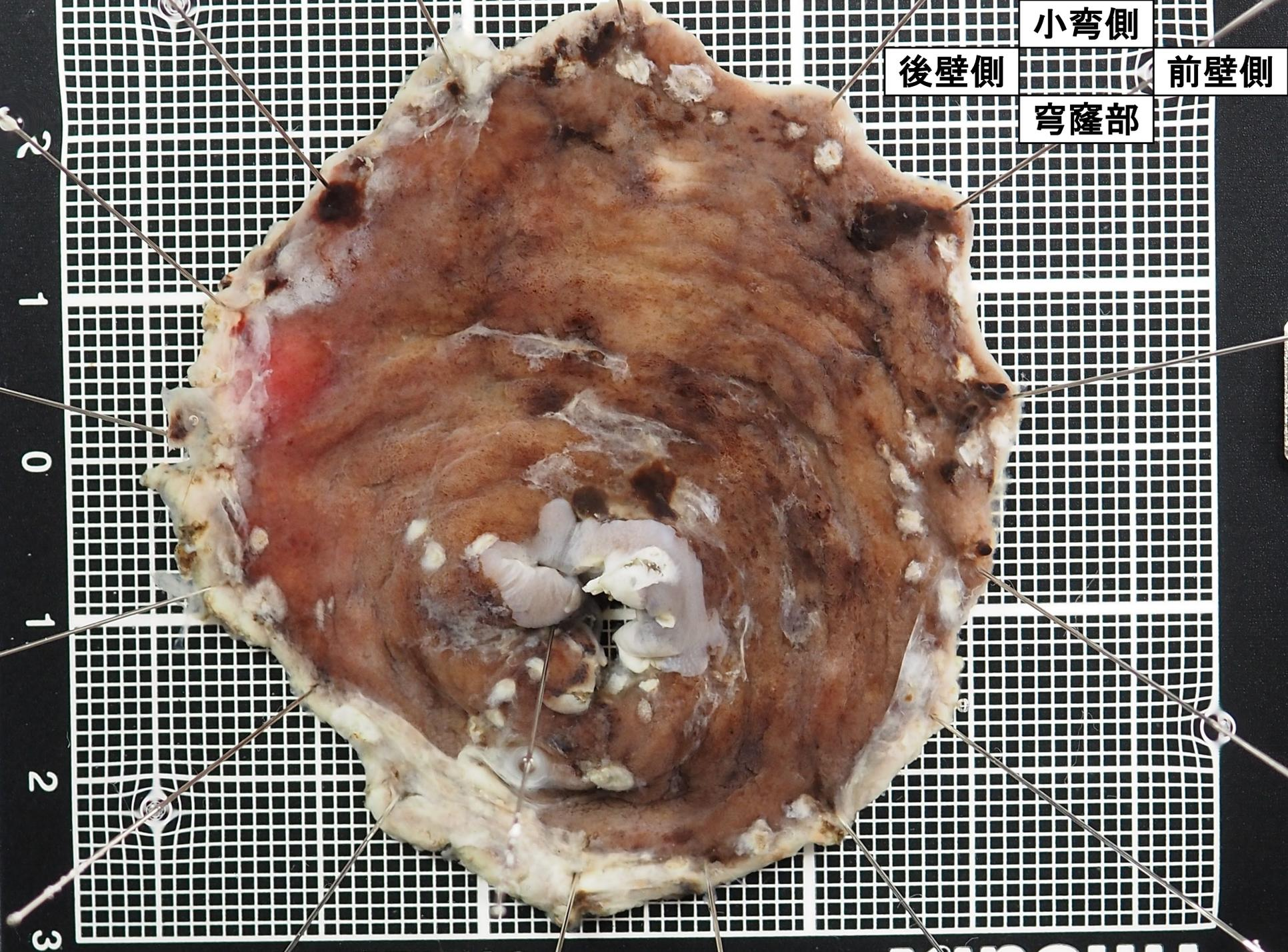

小弯側

後壁側

前壁側

穹隆部

2

1

0

1

2

3



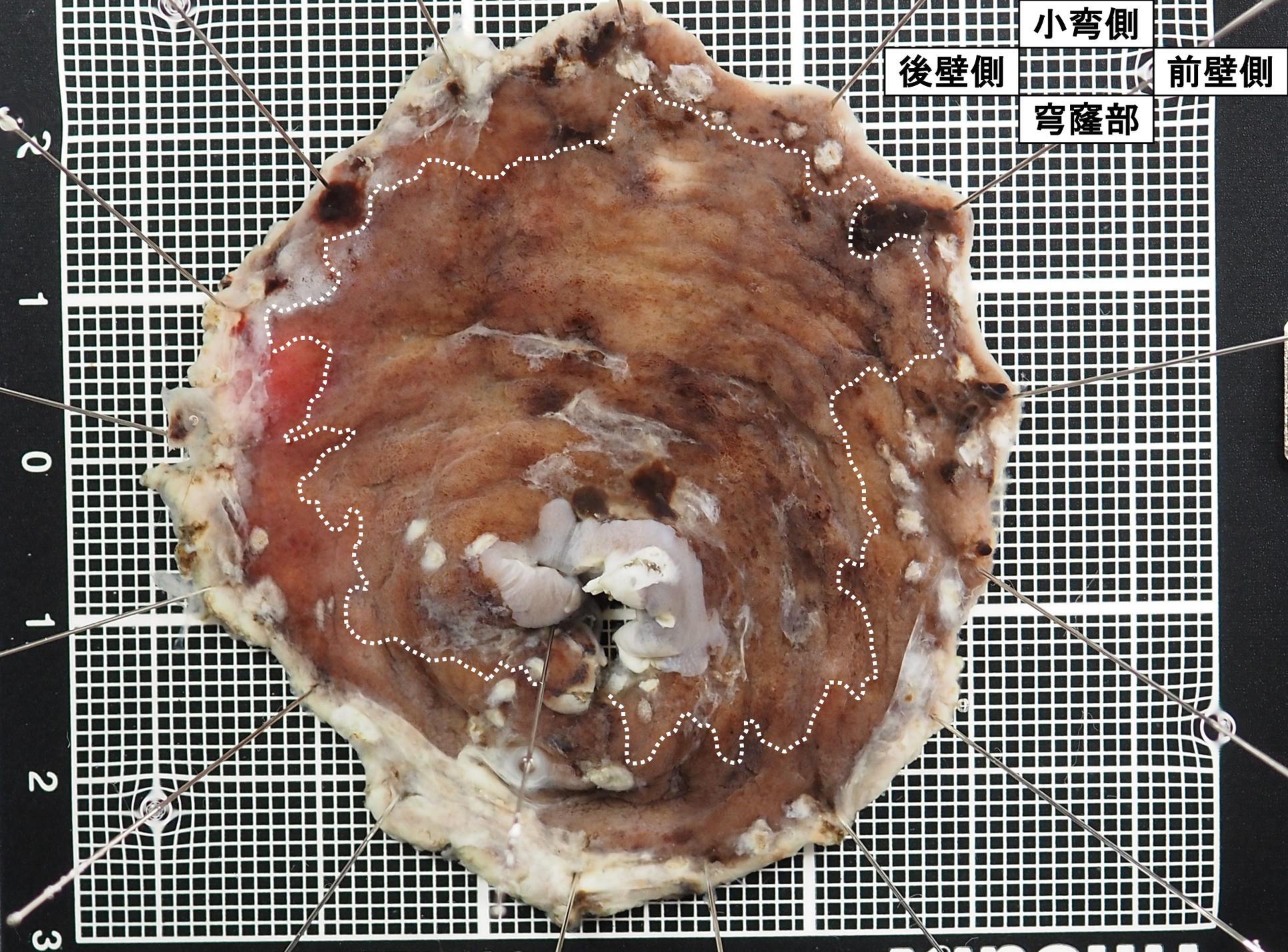

小弯側

後壁側

前壁側

穹隆部

2

1

0

1

2

3





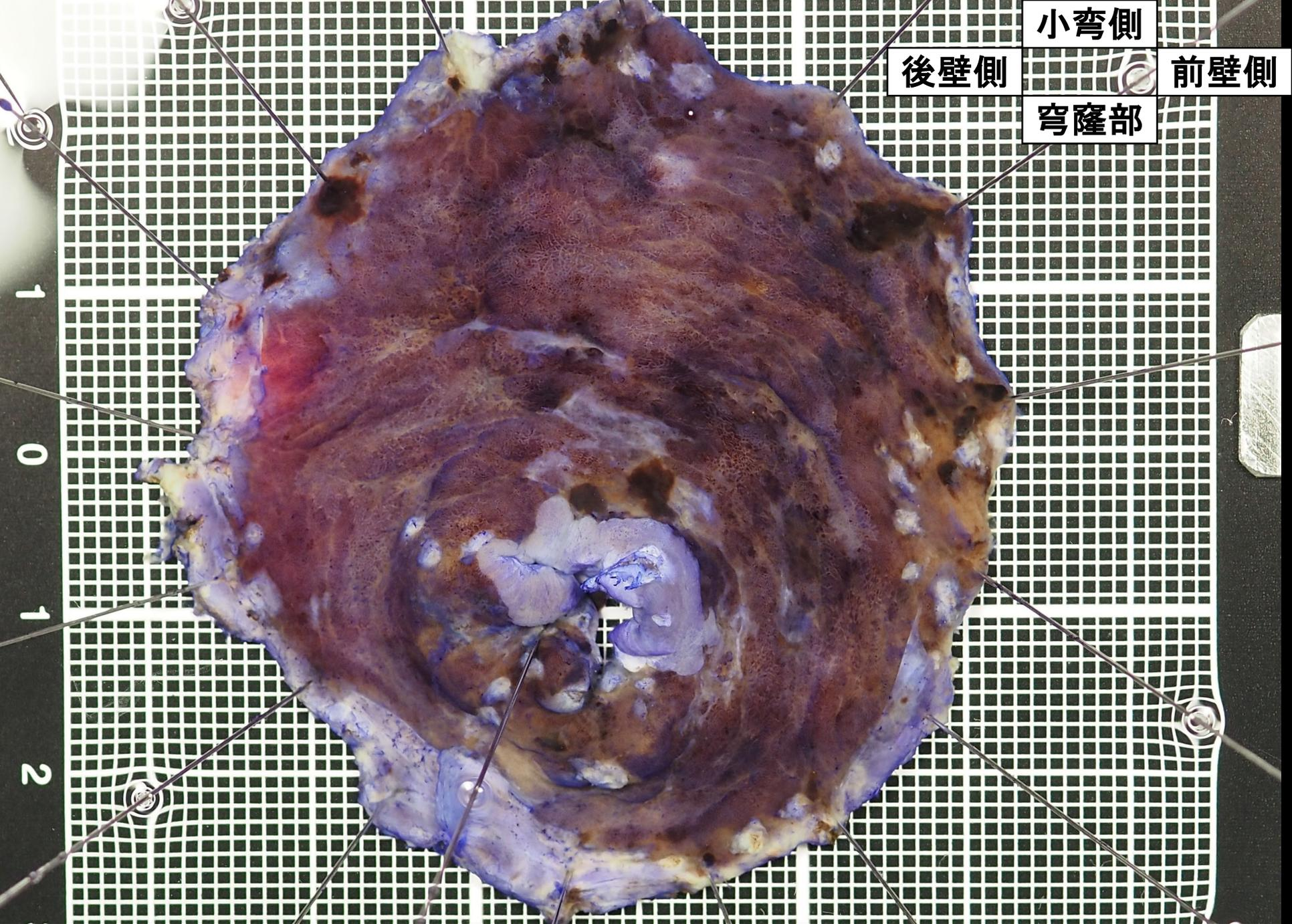

小弯側

後壁側

前壁側

穹隆部

1

0

1

2



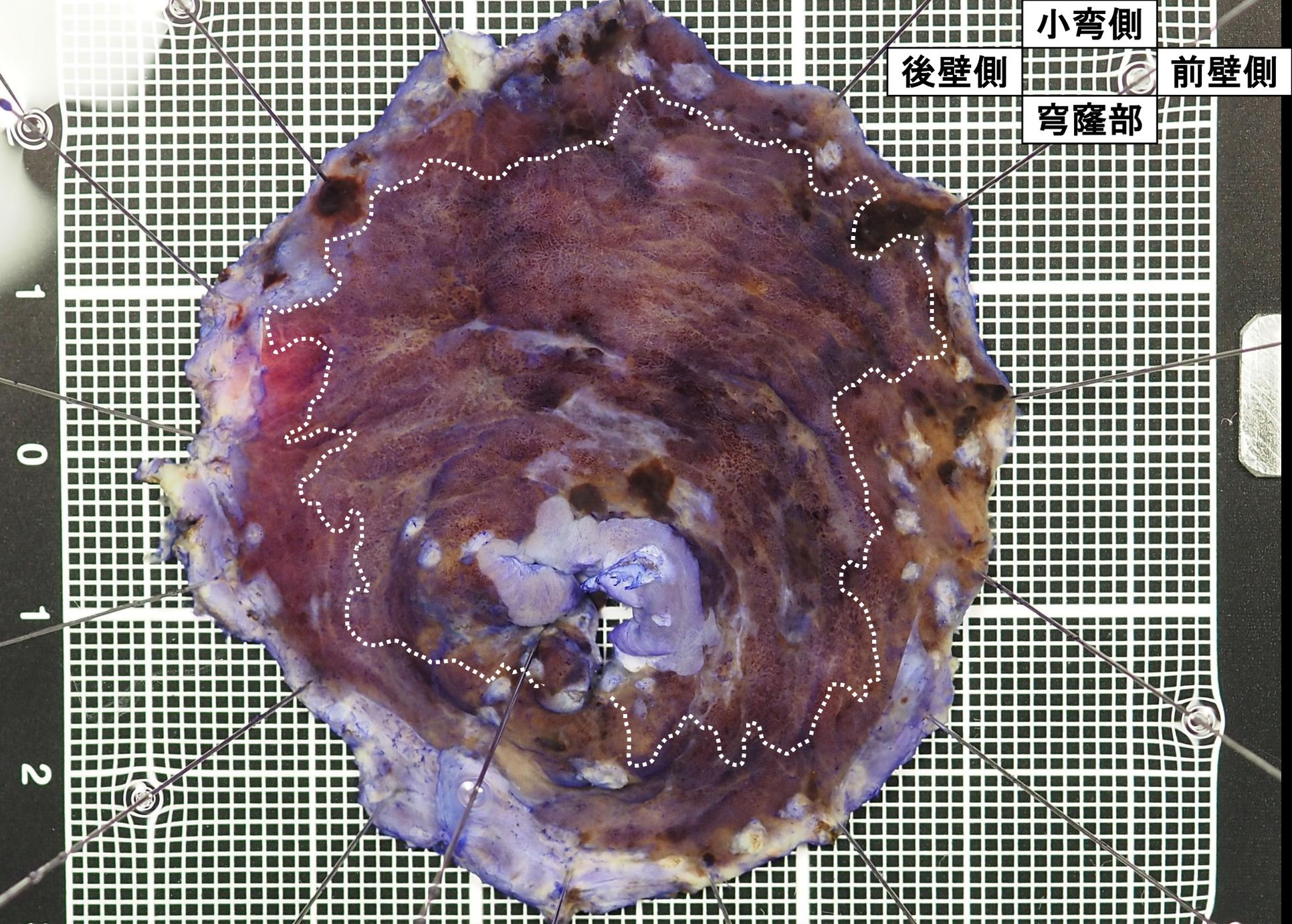

小弯側

後壁側

穹隆部

前壁側

1

0

1

2



小弯側

後壁側

前壁側

穹隆部

17

16

15

14

13

12

11

10

9

8

7

6

5

4

3

2

1

1

0

1

2



# Key Slice



小弯側

後壁側

前壁側

穹隆部

17  
16  
15

14  
13

12  
11

10  
9

8  
7  
6

5  
4  
3

2  
1

1  
0  
1  
2



10

小弯側

後壁側

前壁側

穹隆部

1

0

1

2

17

16

15

14

13

12

9

8

7

6

3

2

1



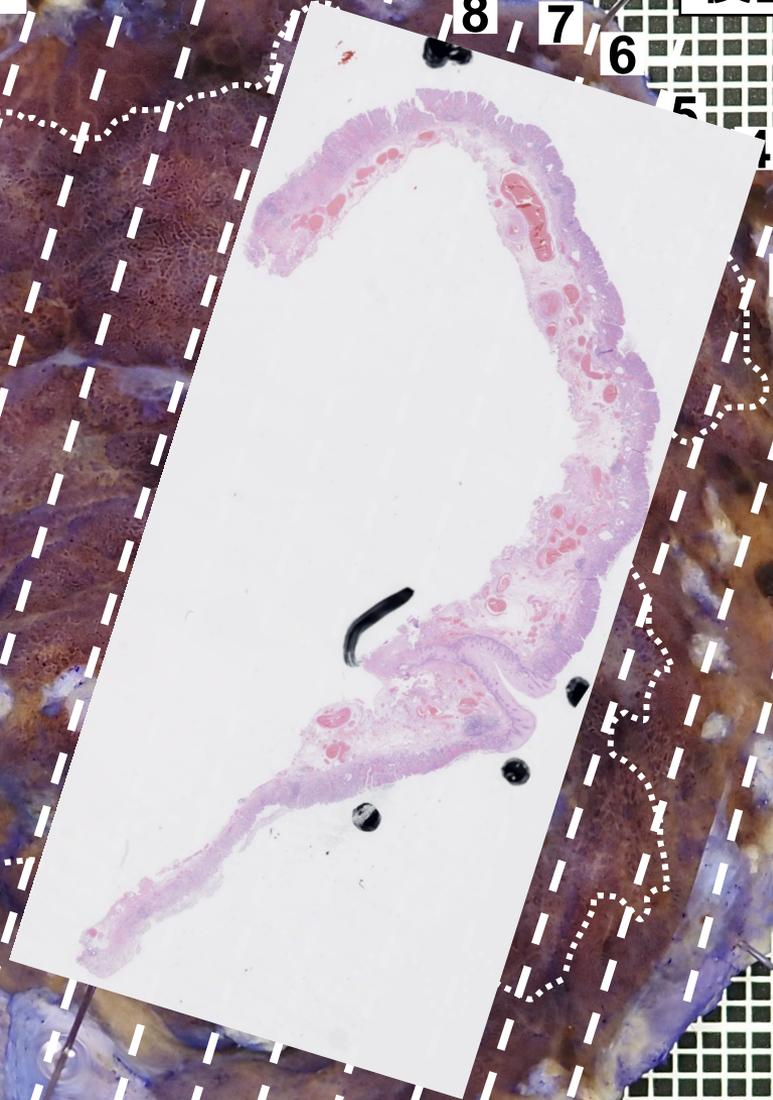

小弯側

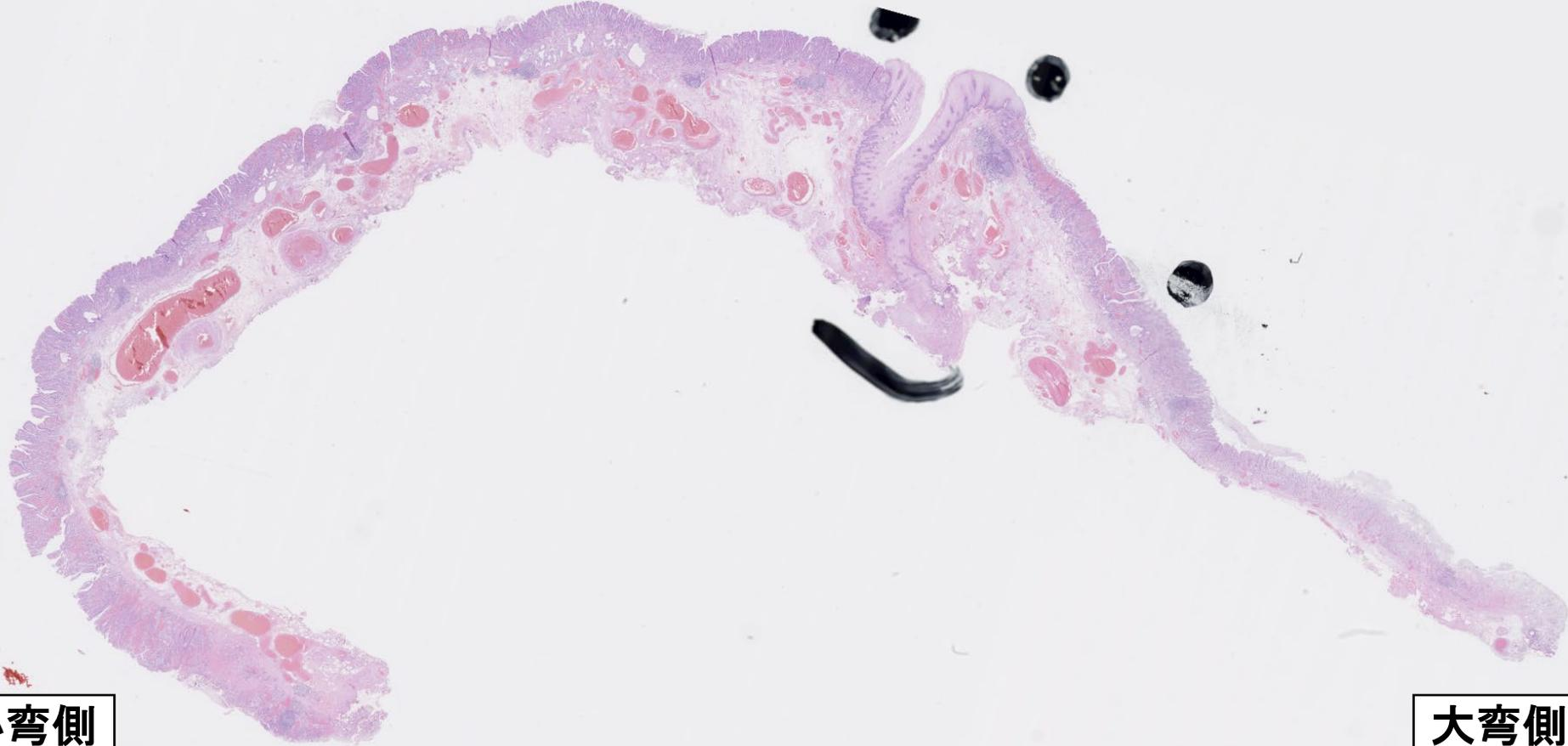

大弯側



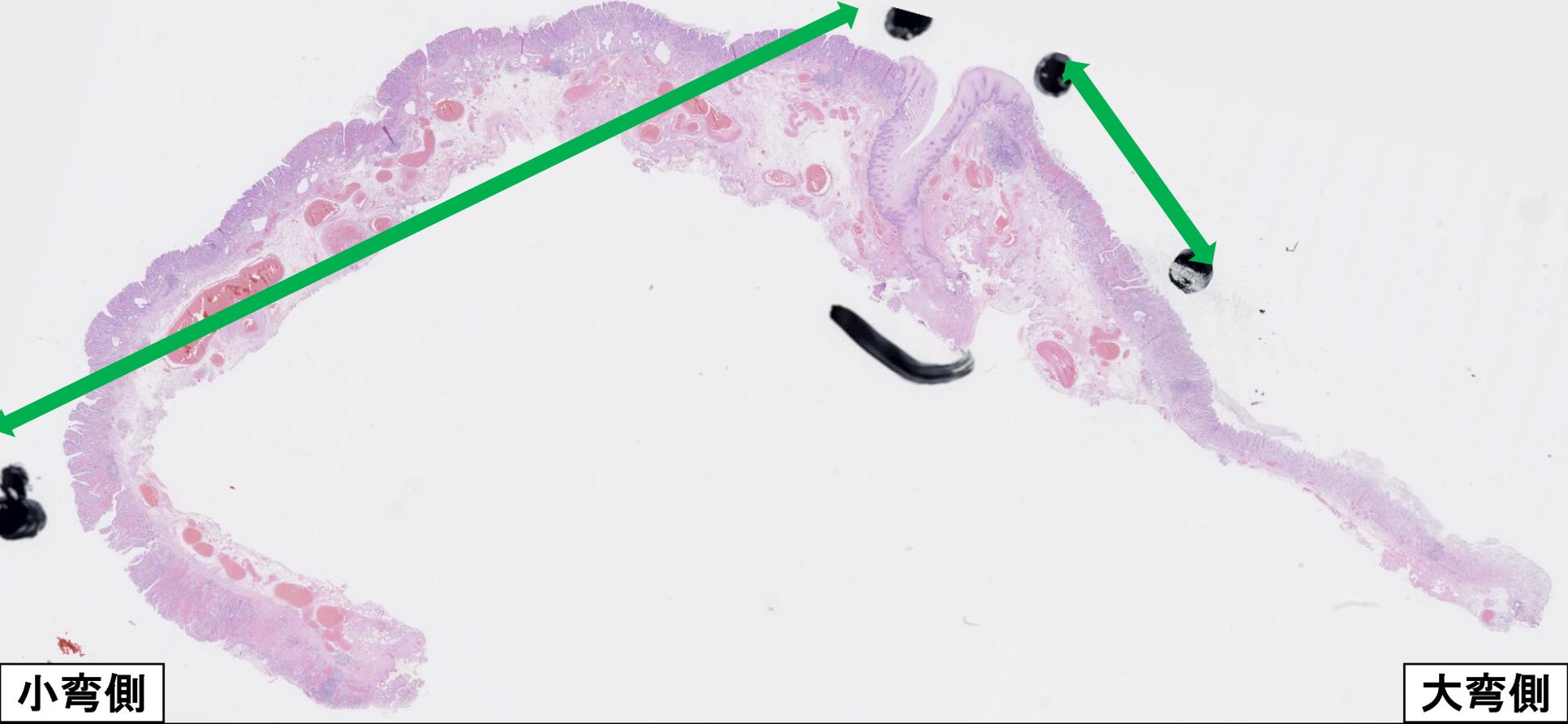

小弯側

大弯側

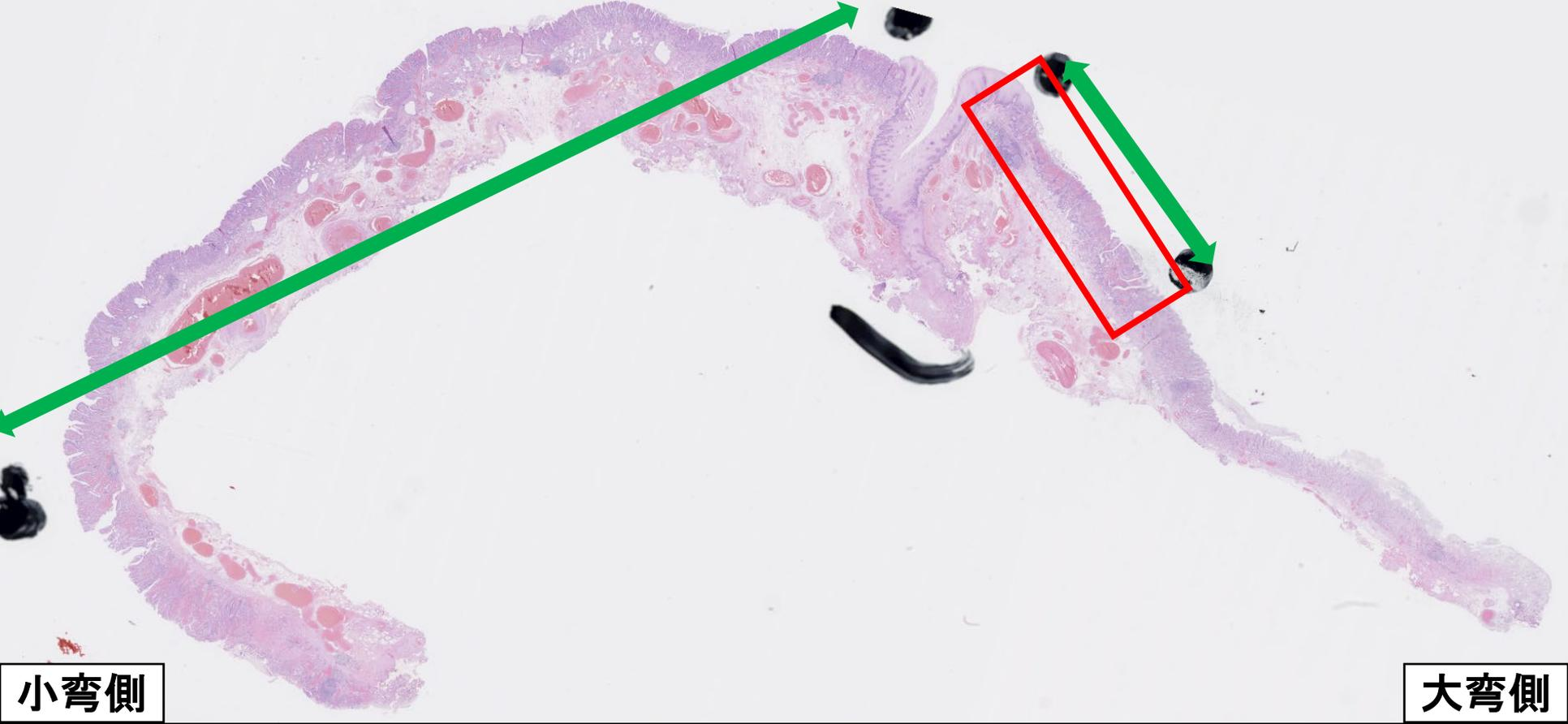

小弯側

大弯側



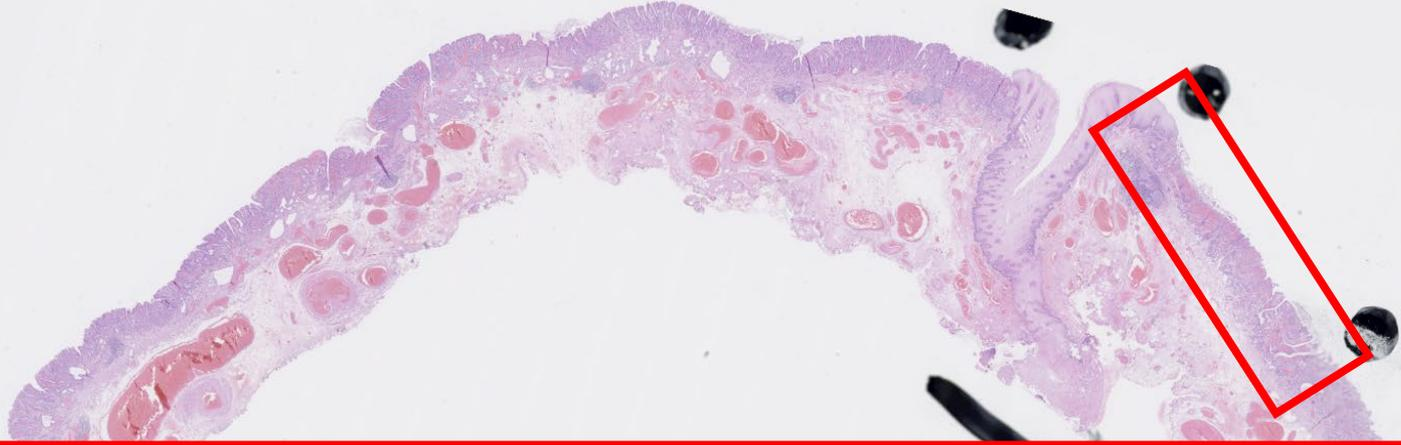

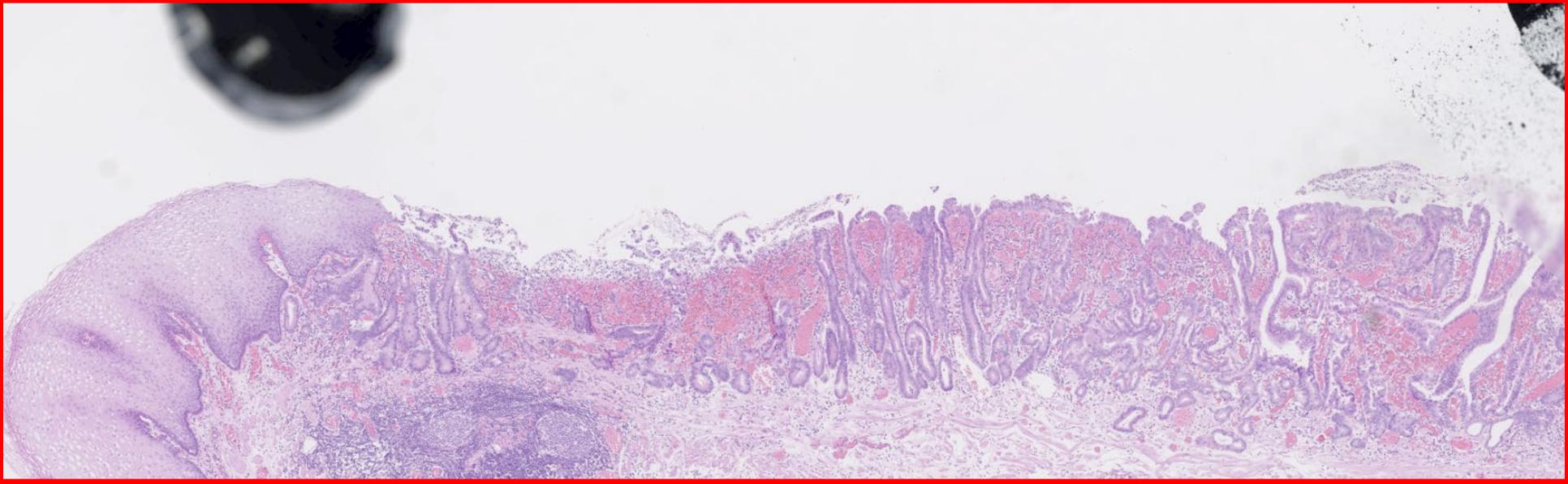

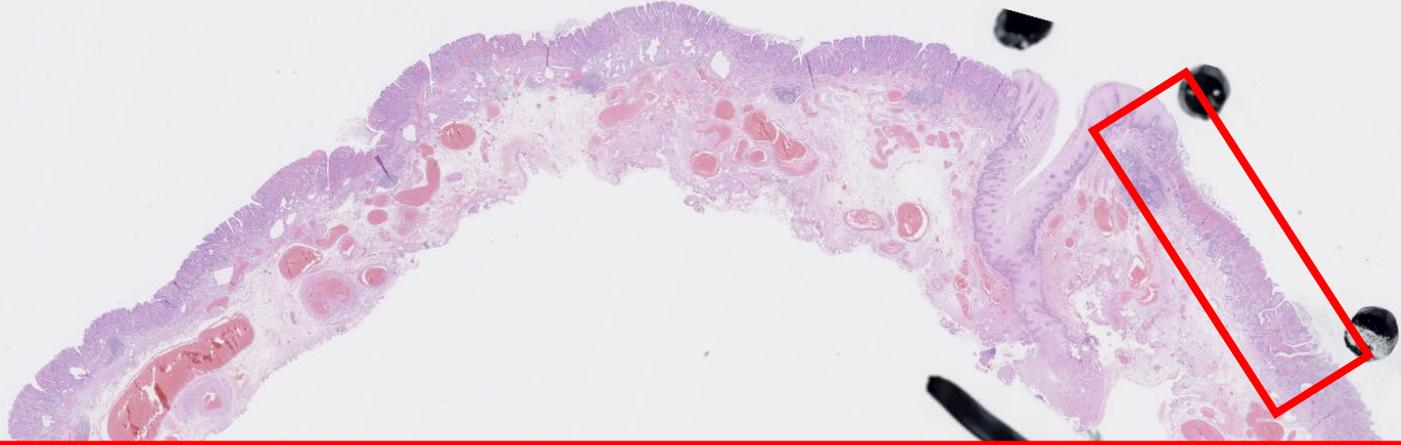

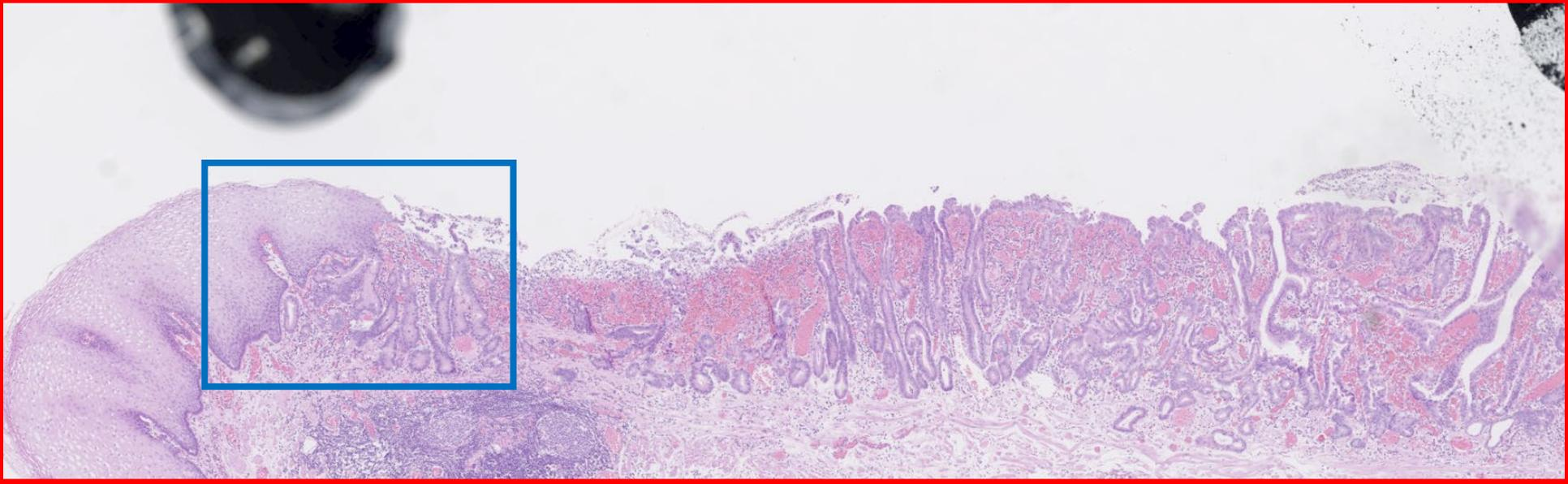

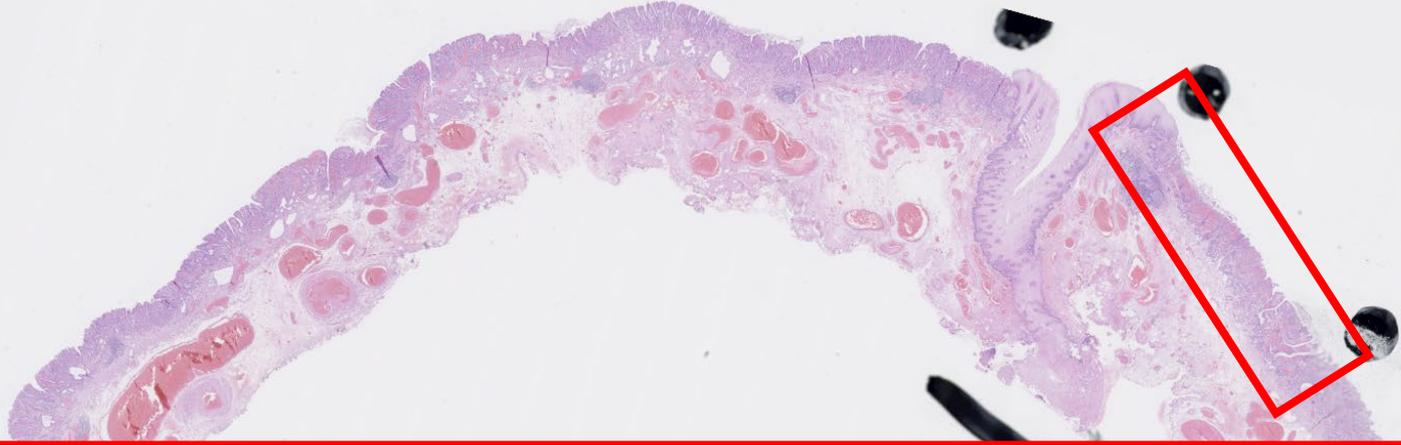

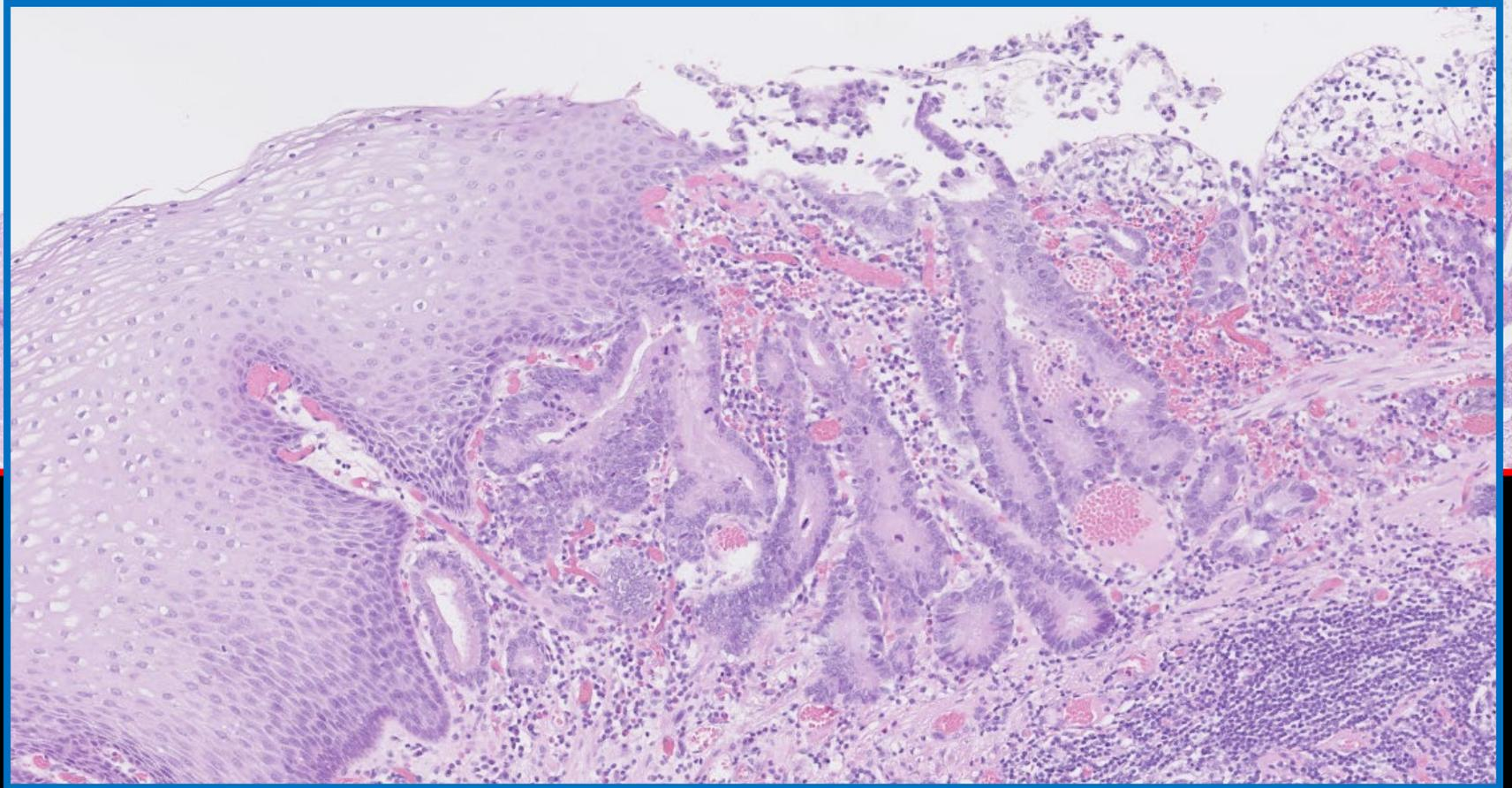

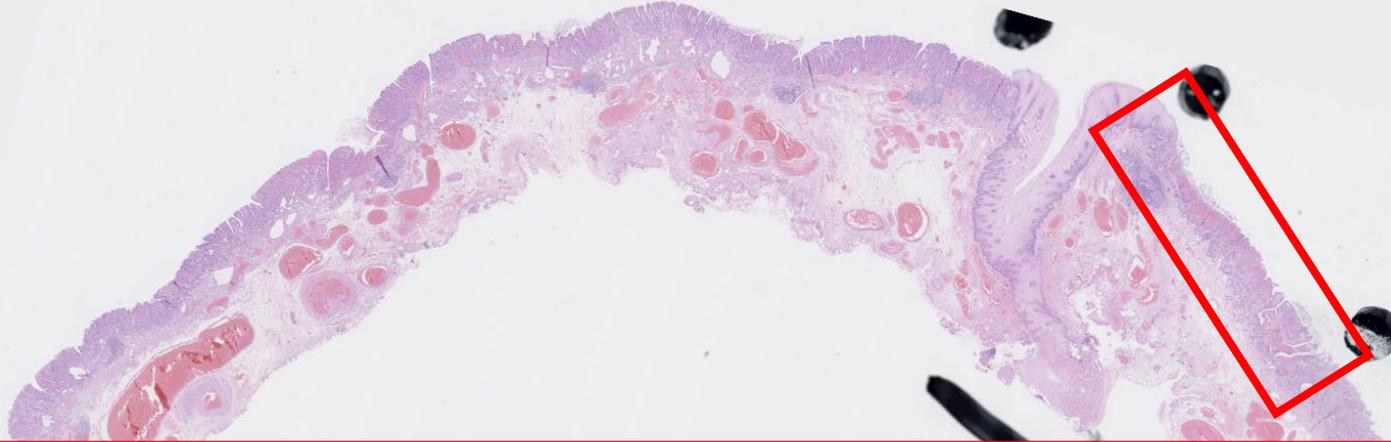

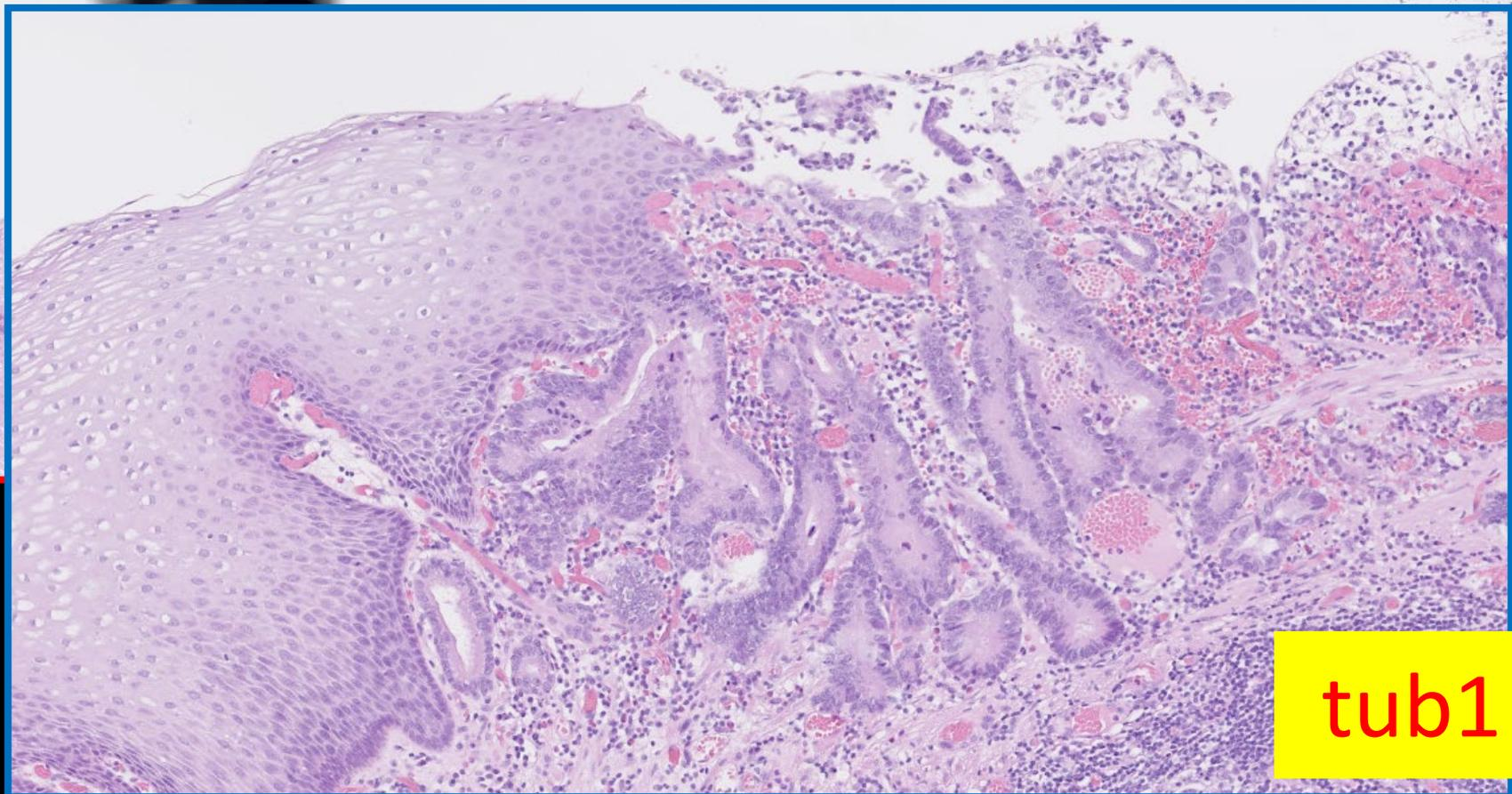

tub1





小弯側

後壁側

前壁側

穹隆部

1

2

3

4

5

6

7

8

9

10

11

12

13

14

15

16

17

1

2

3

4

5

6

7

8

9

10

11

12

13

14

15

16

1

1

0

1

2



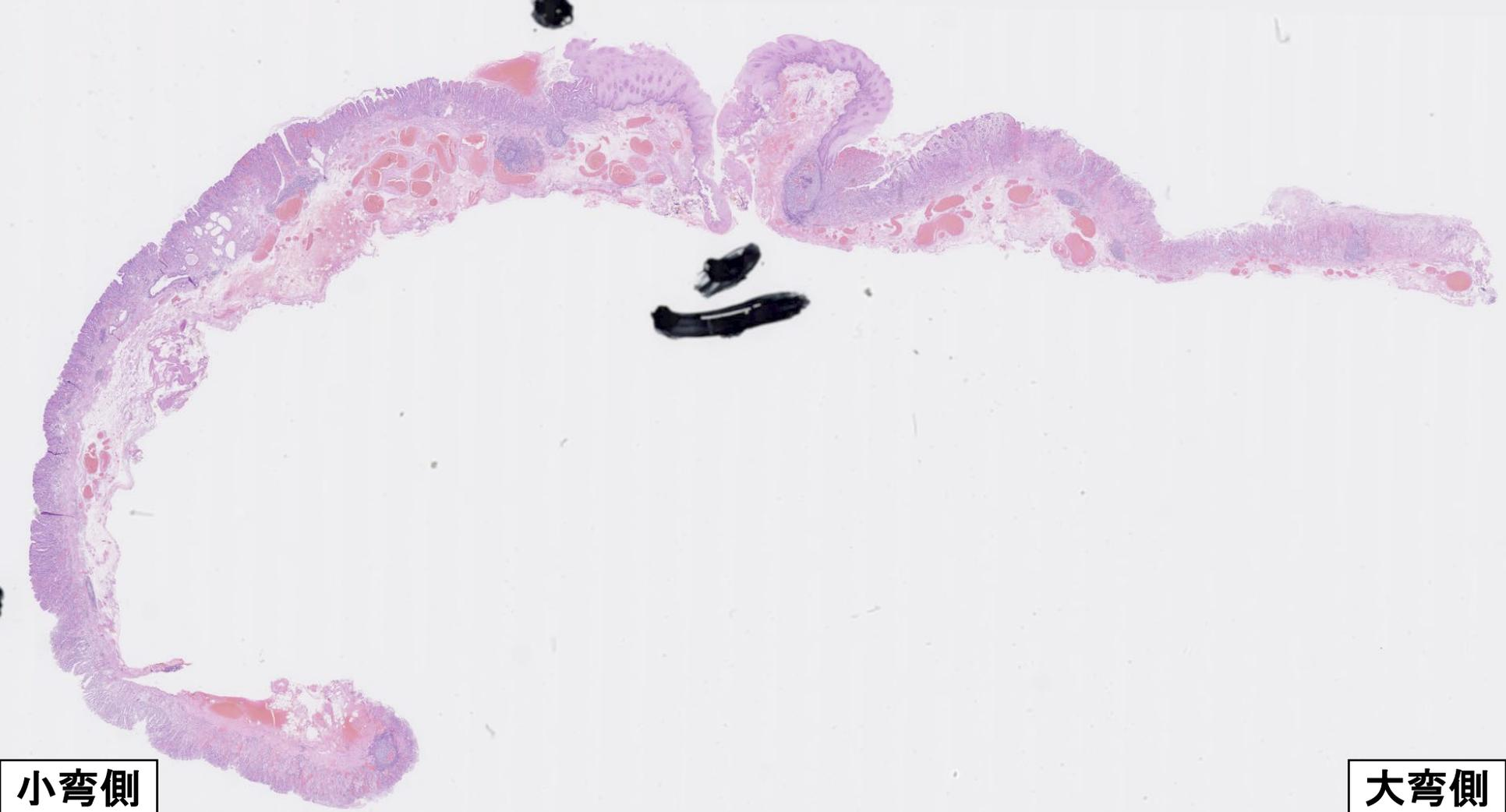

小弯側

大弯側



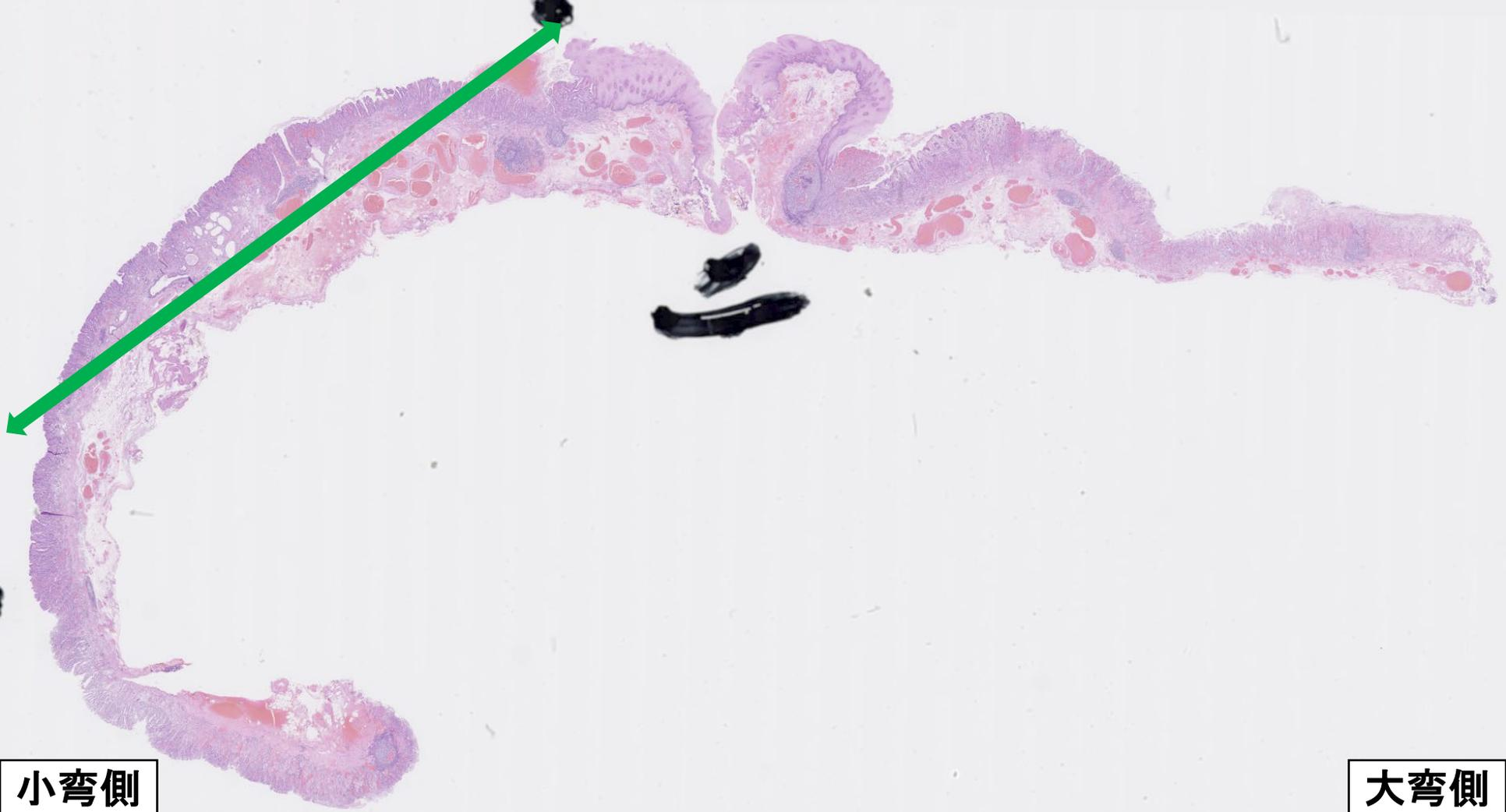

小弯側

大弯側



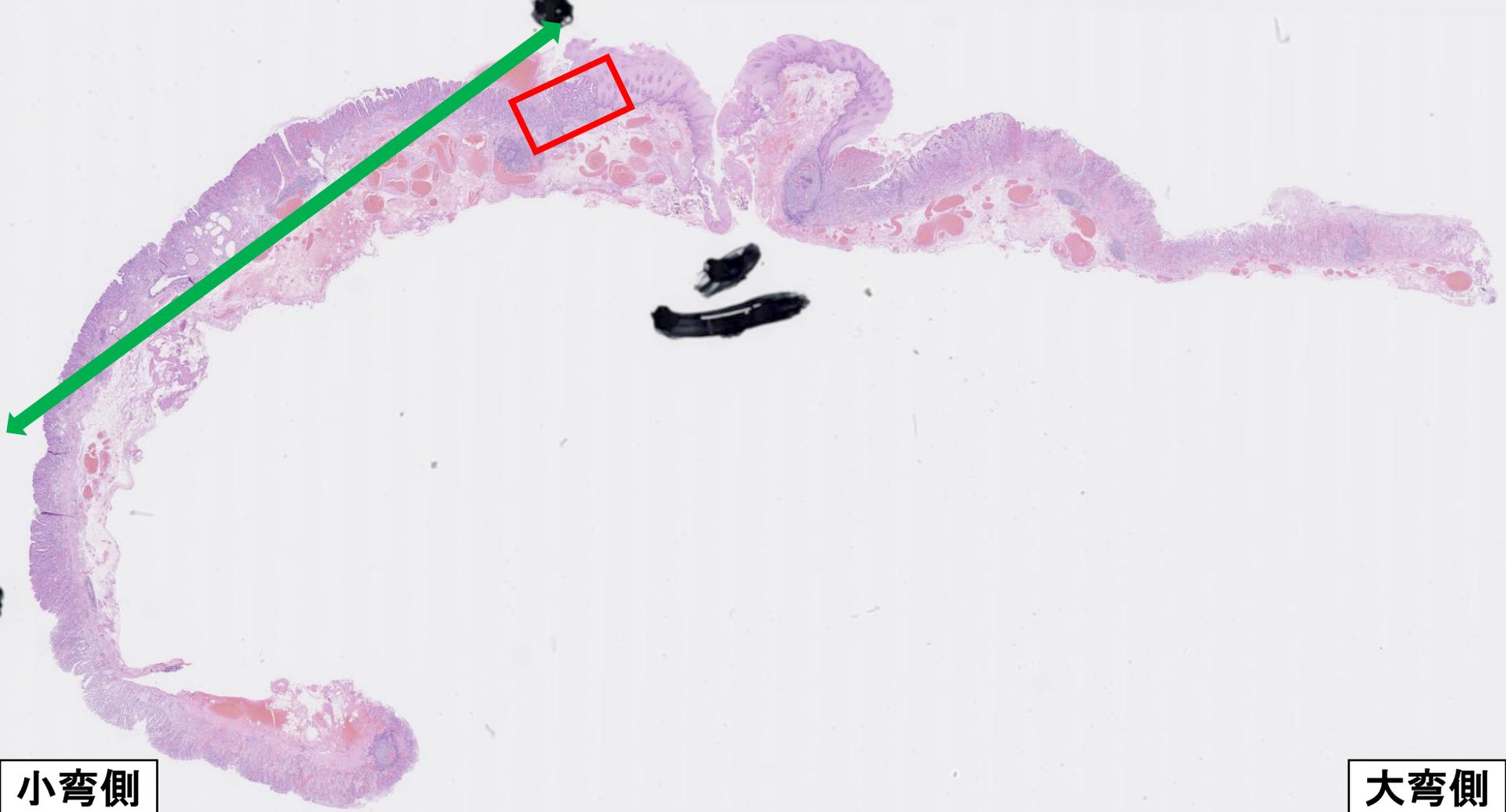

小弯側

大弯側





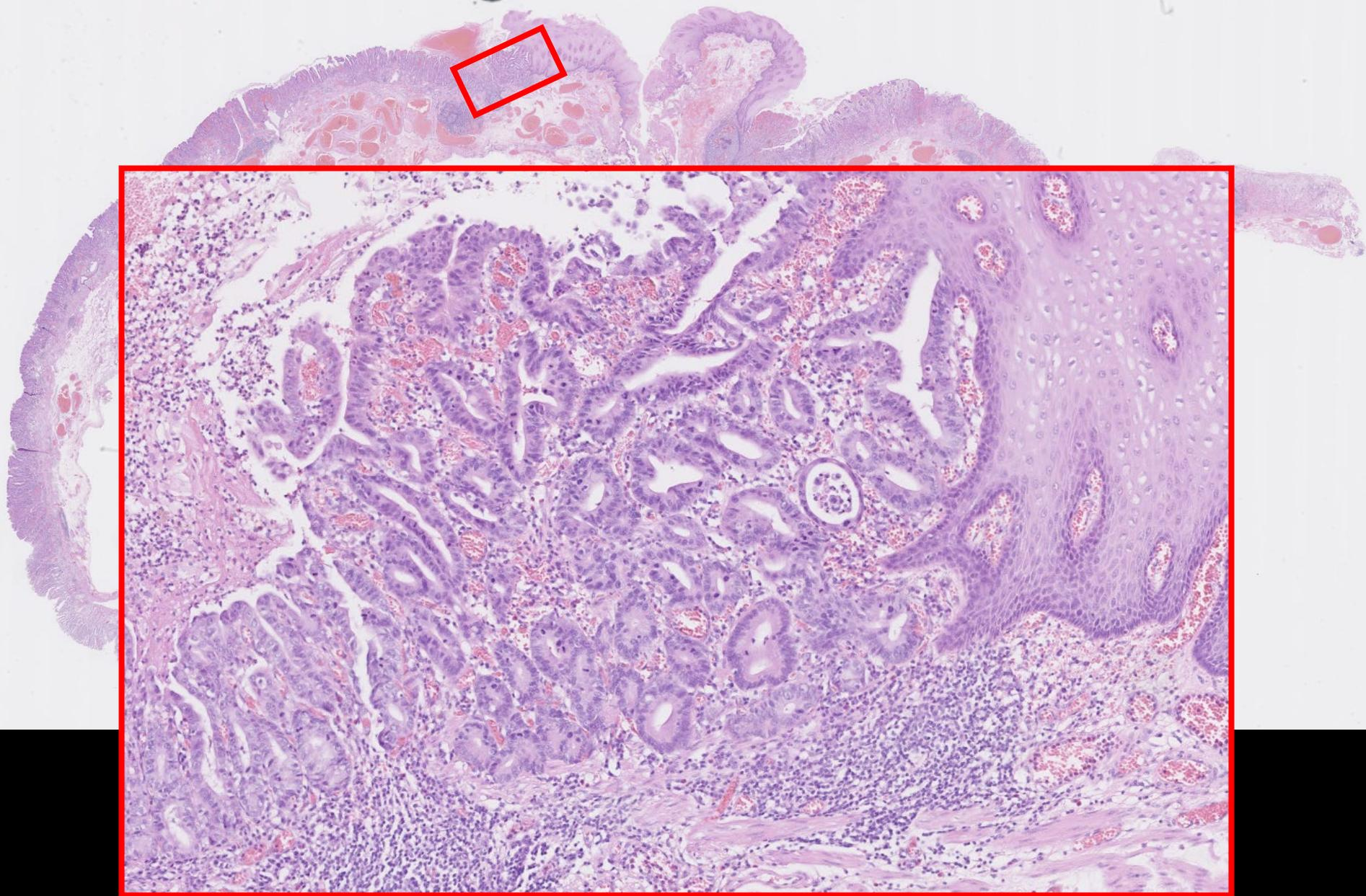

小穹側

後壁側

前壁側

穹隆部

17  
16  
15

14  
13

12

11  
10  
9  
8  
7

6

5  
4  
3  
2  
1



17  
16  
15  
14

14  
13  
12

11  
10  
9

8  
7  
6

後壁側

小弯側

穹隆部

前壁側

1  
0  
1  
2



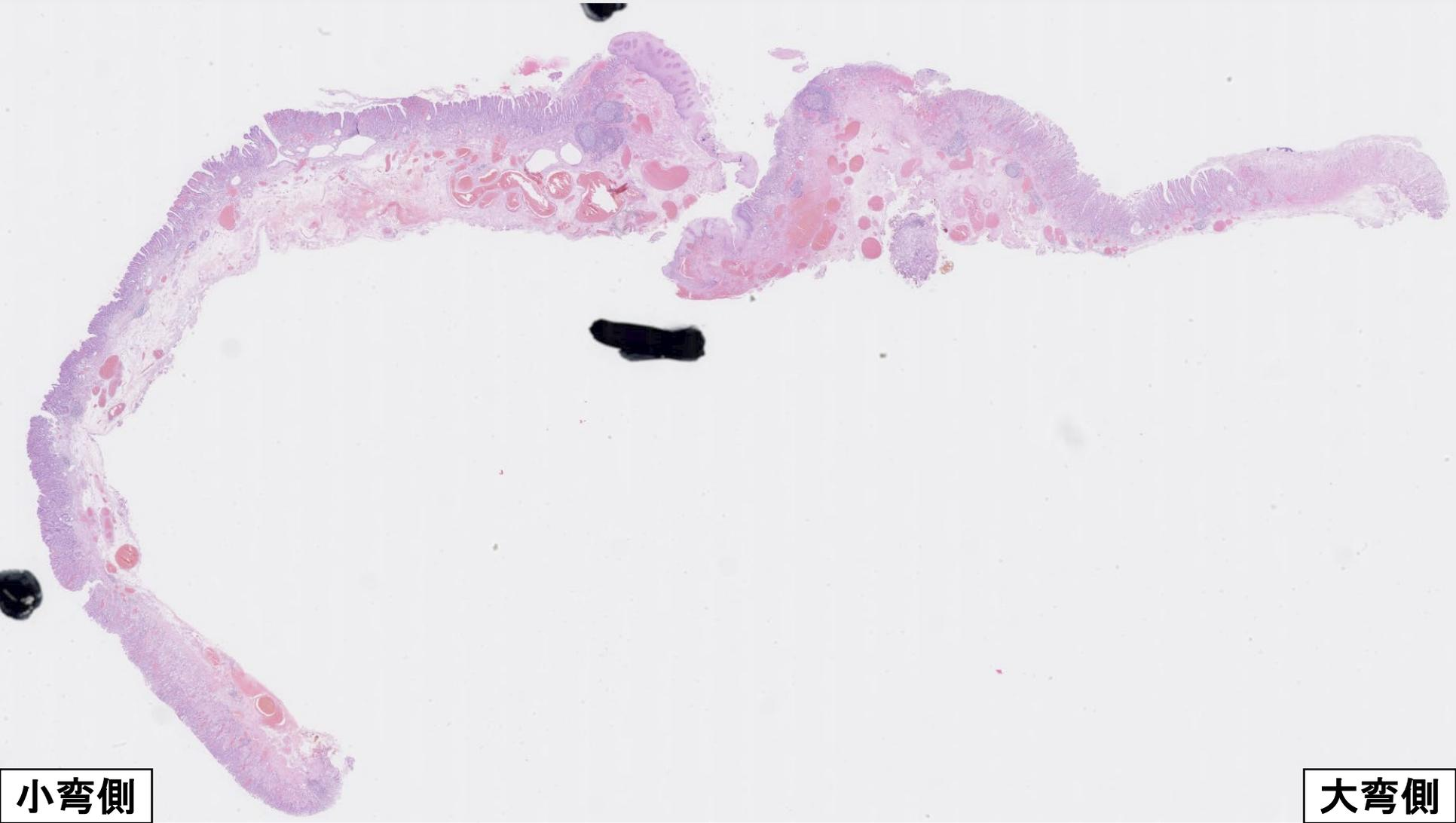

小弯側

大弯側



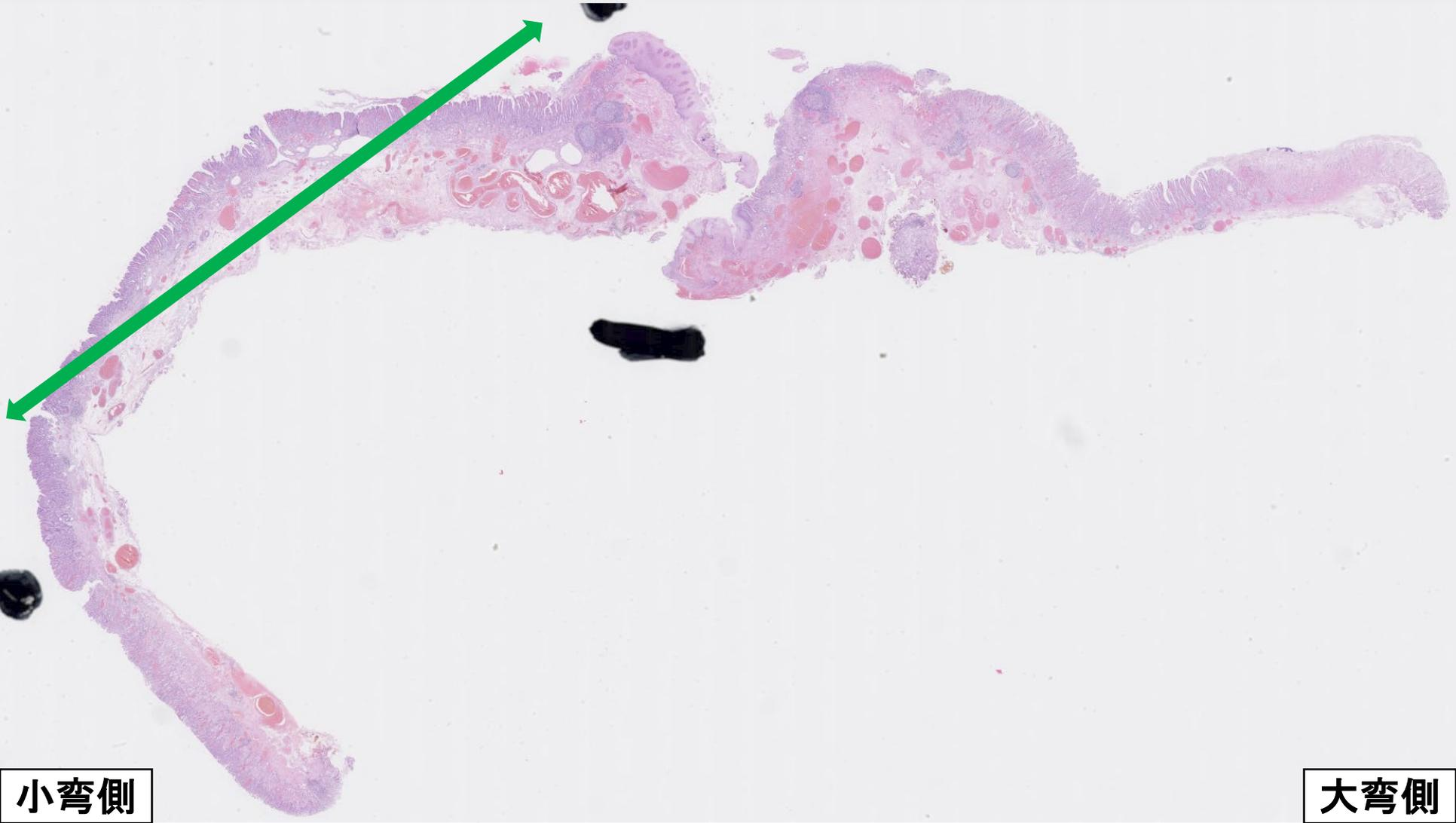

小弯側

大弯側

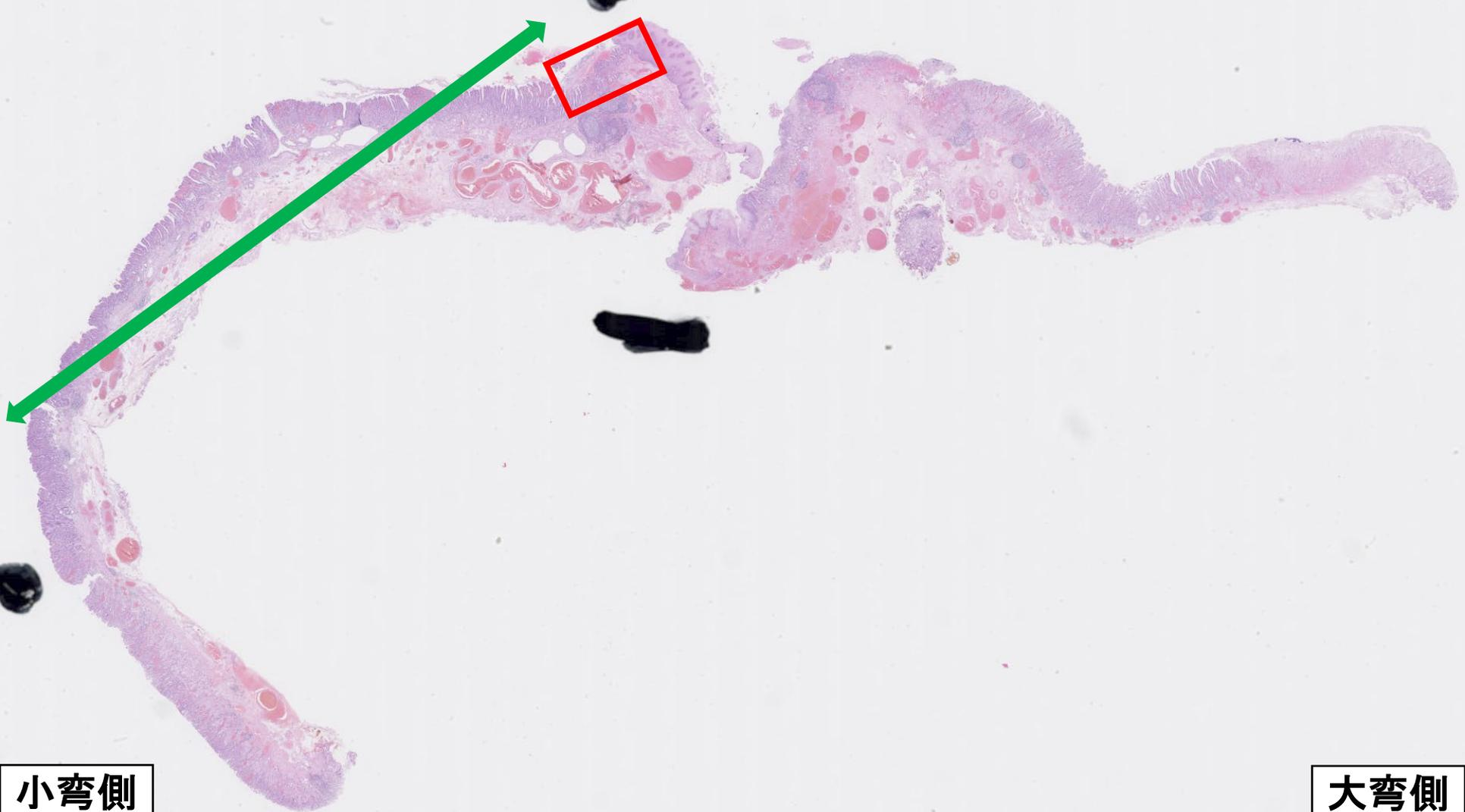

小弯側

大弯側







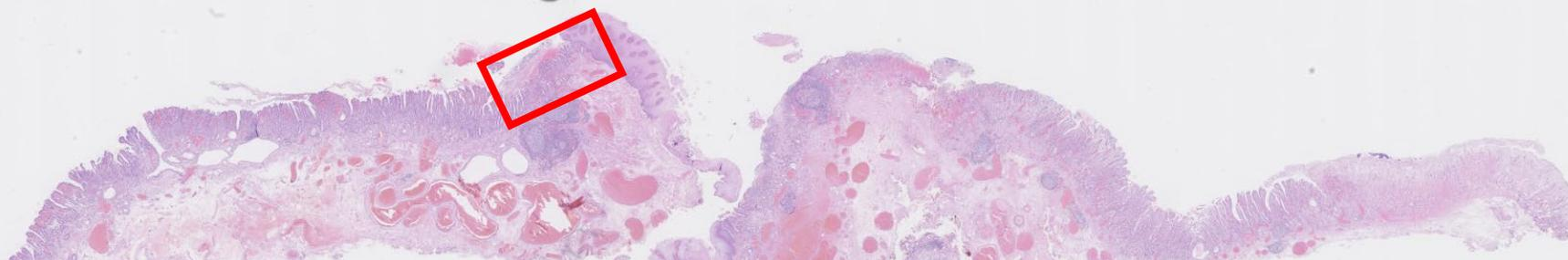

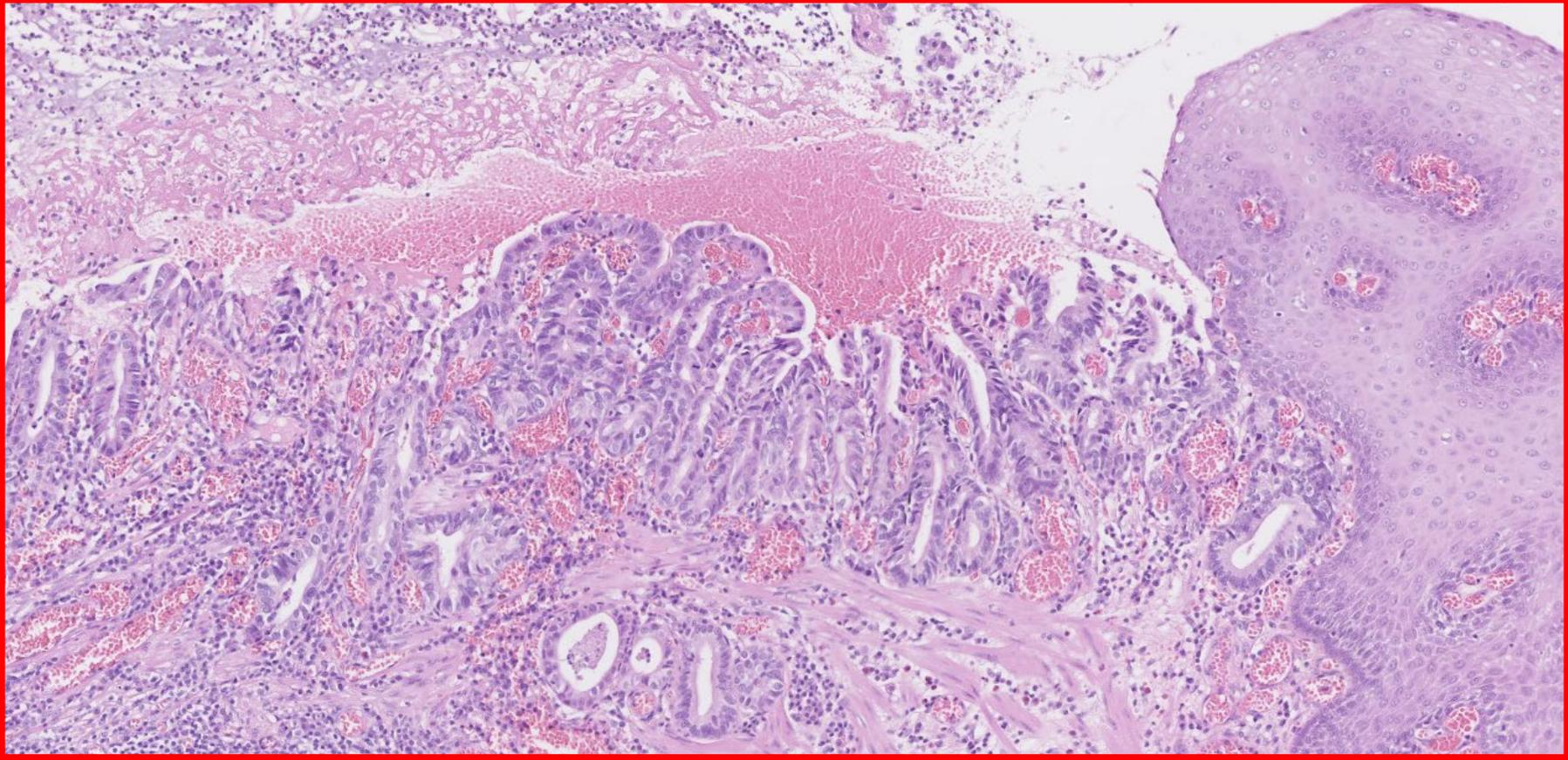

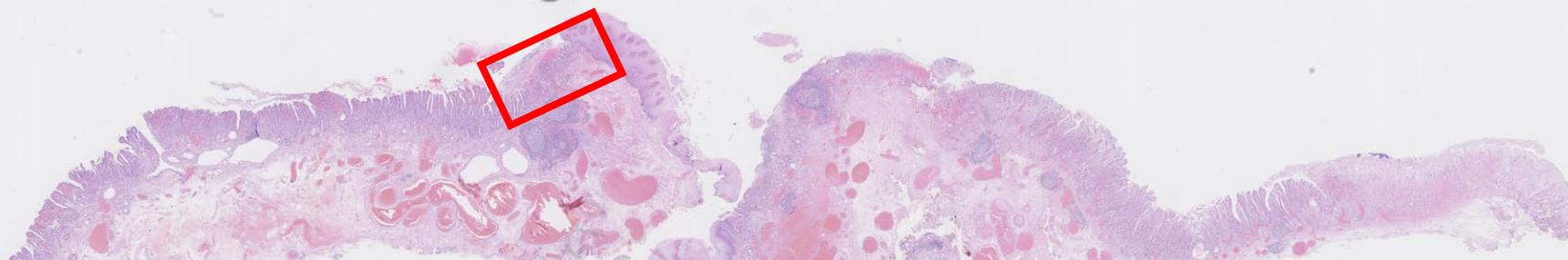

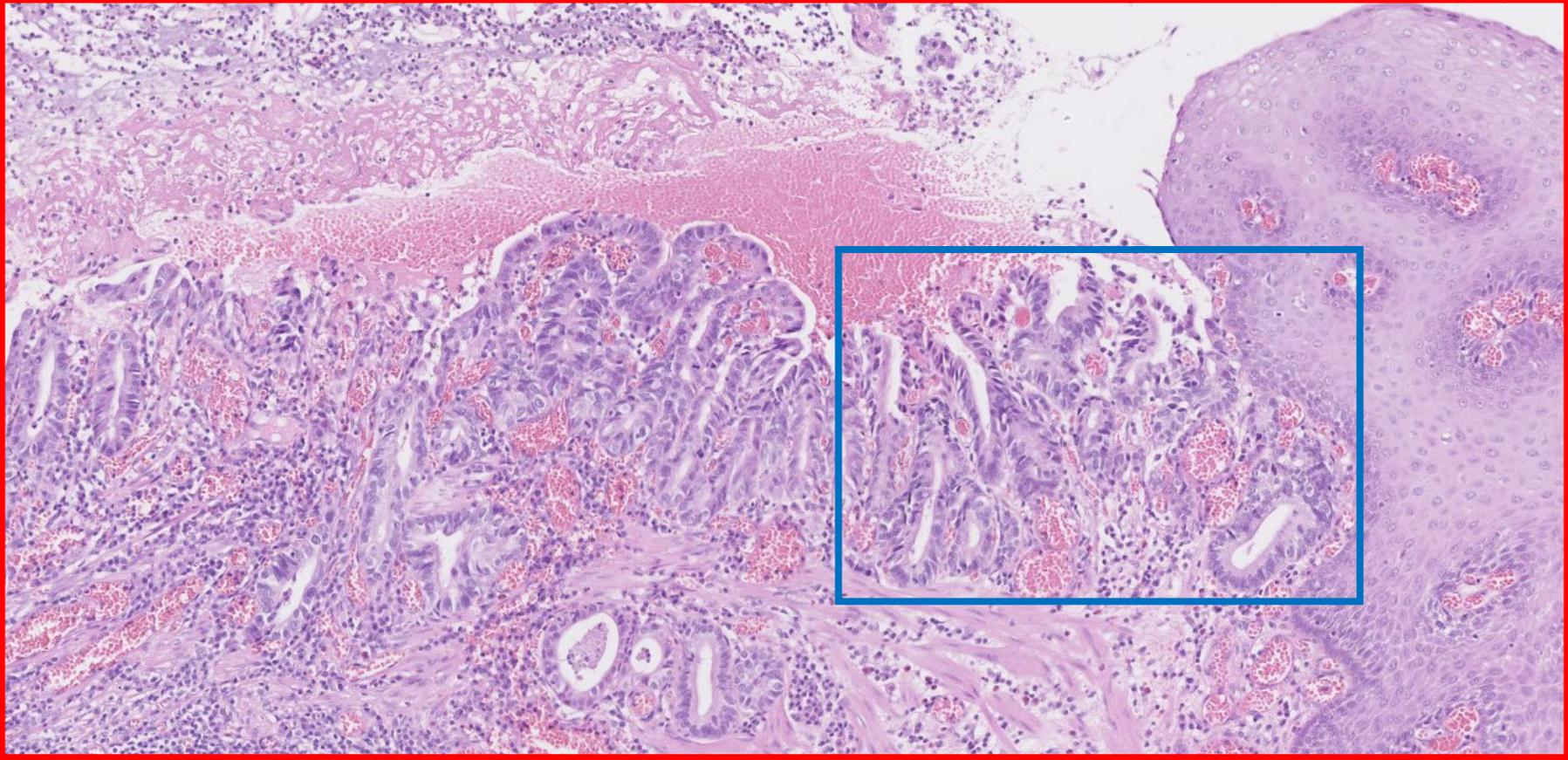

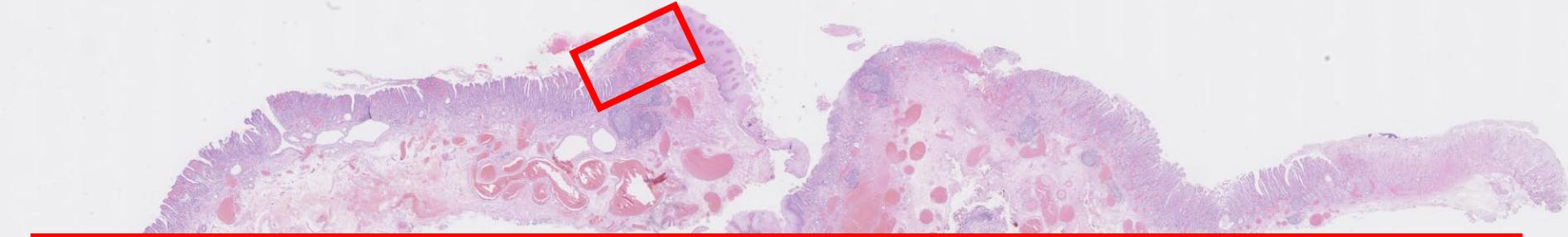

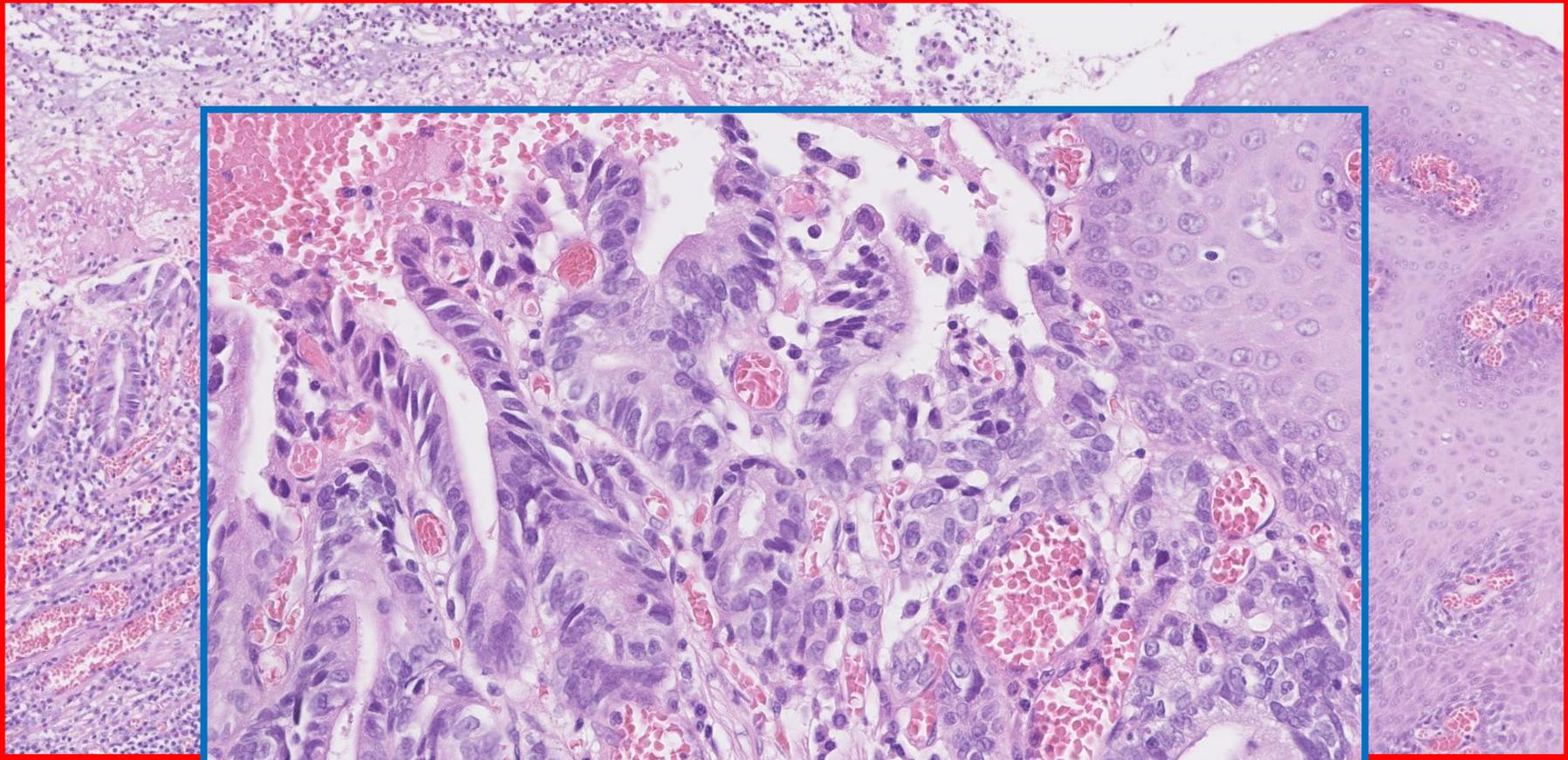

tub1



小弯側

後壁側

前壁側

穹隆部

17

16

15

14

13

12

11

10

9

8

7

6

5

4

3

2

1

1

0

1

2



小弯側

後壁側

前壁側

穹隆部

17

16

15

14

13

12

11

10

9

8

7

6

5

4

3

2

1

17

16

15

14

13

12

11

10

9

8

7

6

5

4

3

2

1

1

0

1

2



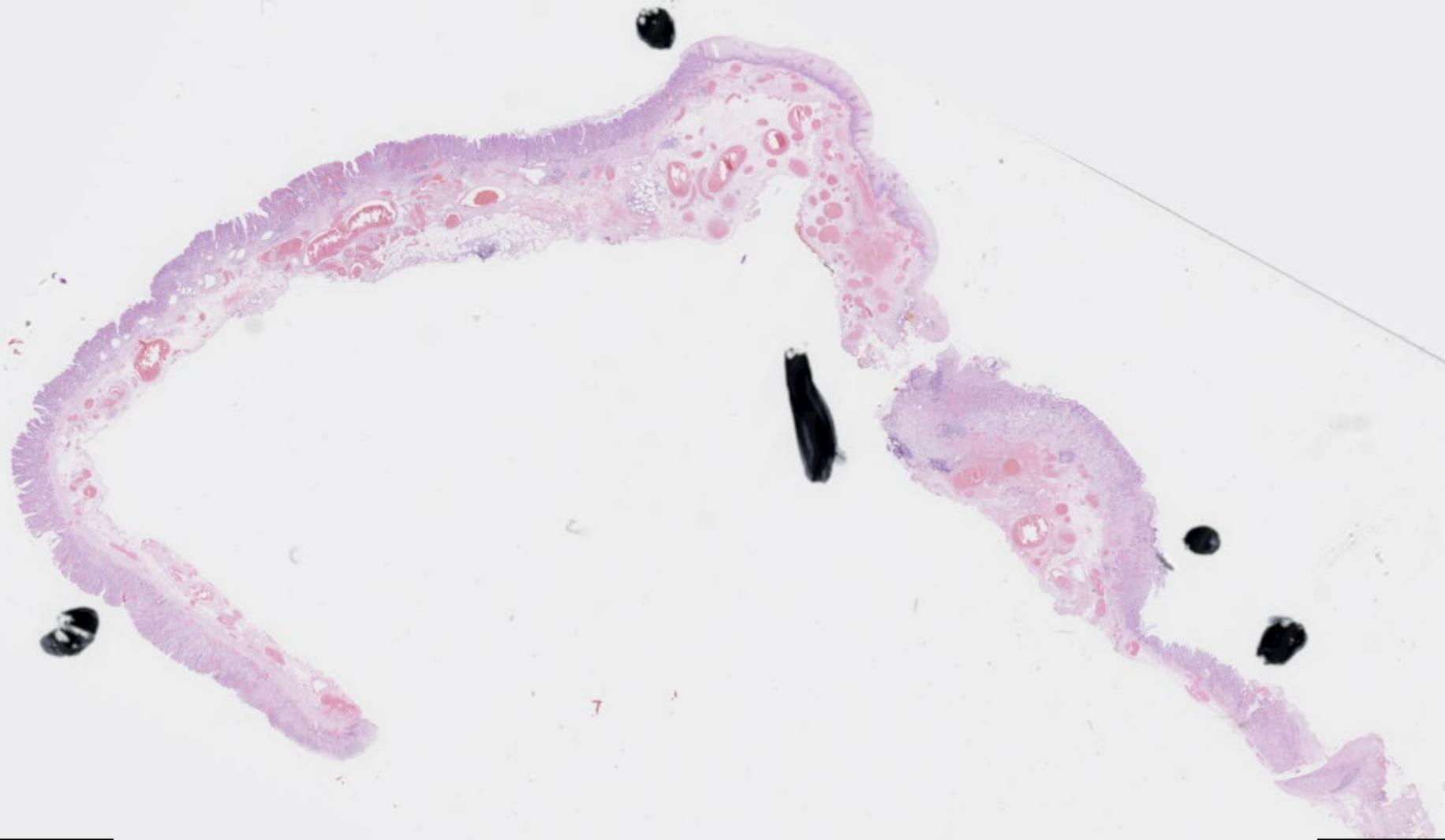

小弯側

大弯側



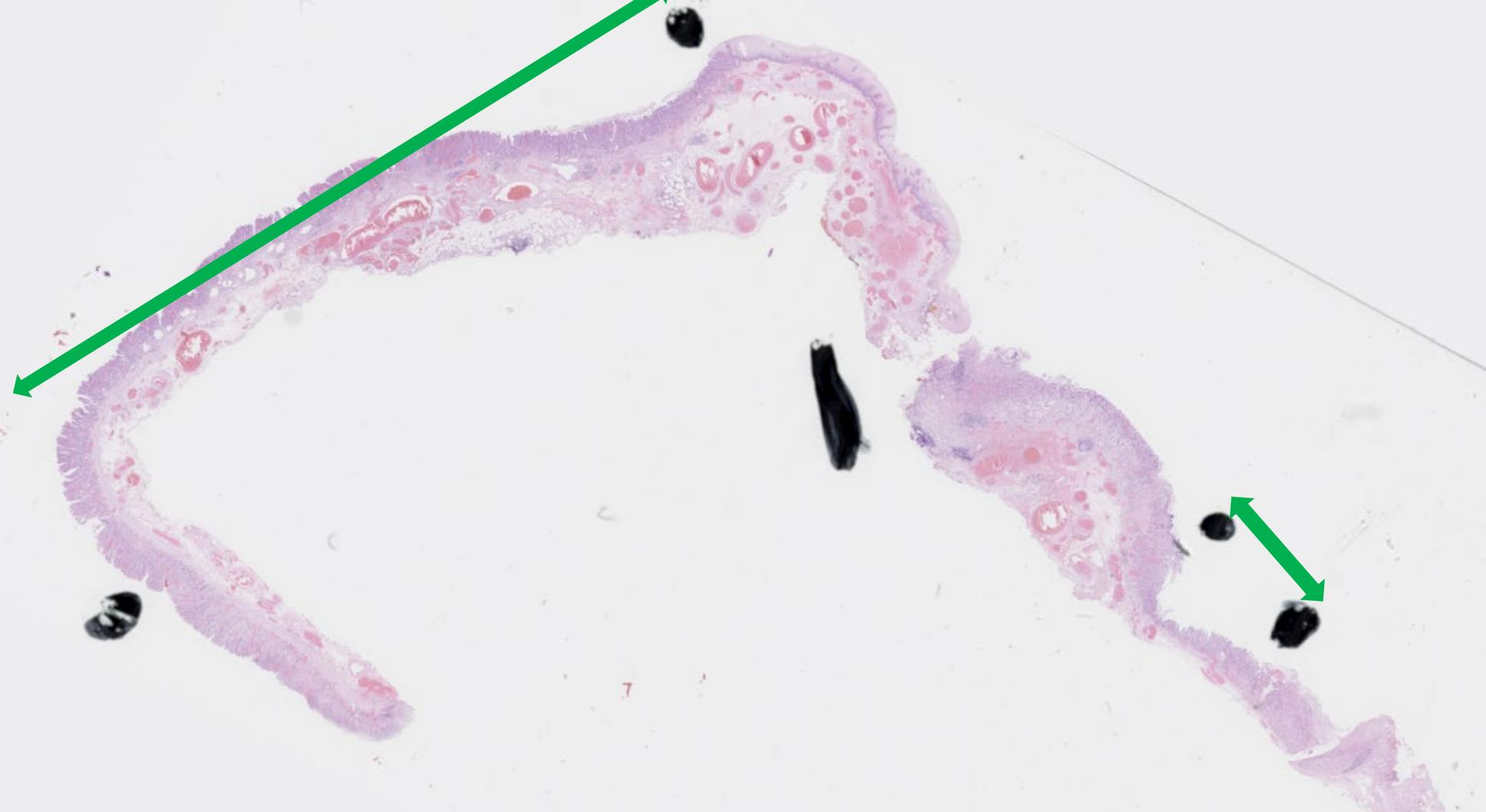

小弯側

大弯側



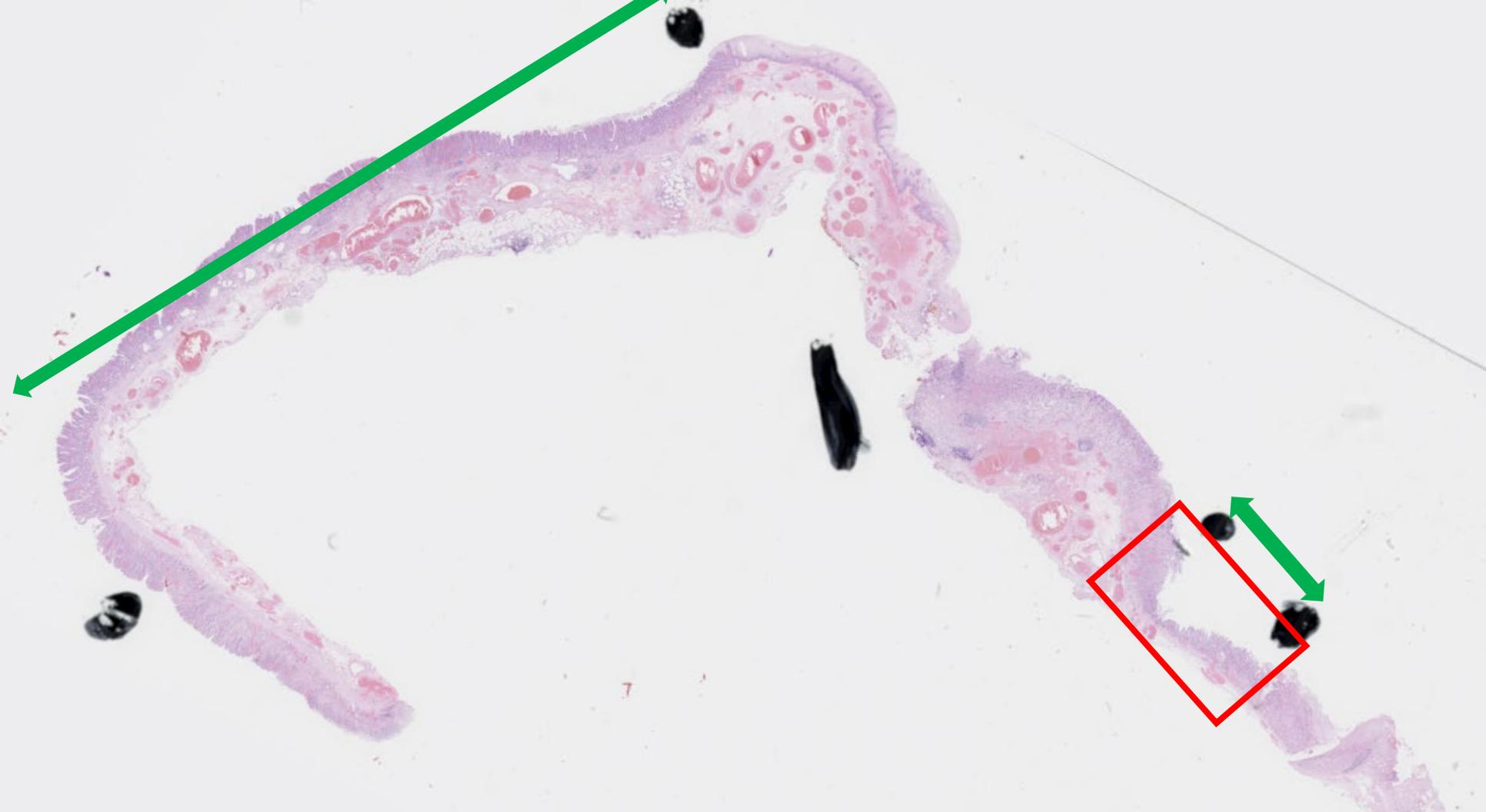

小弯側

大弯側



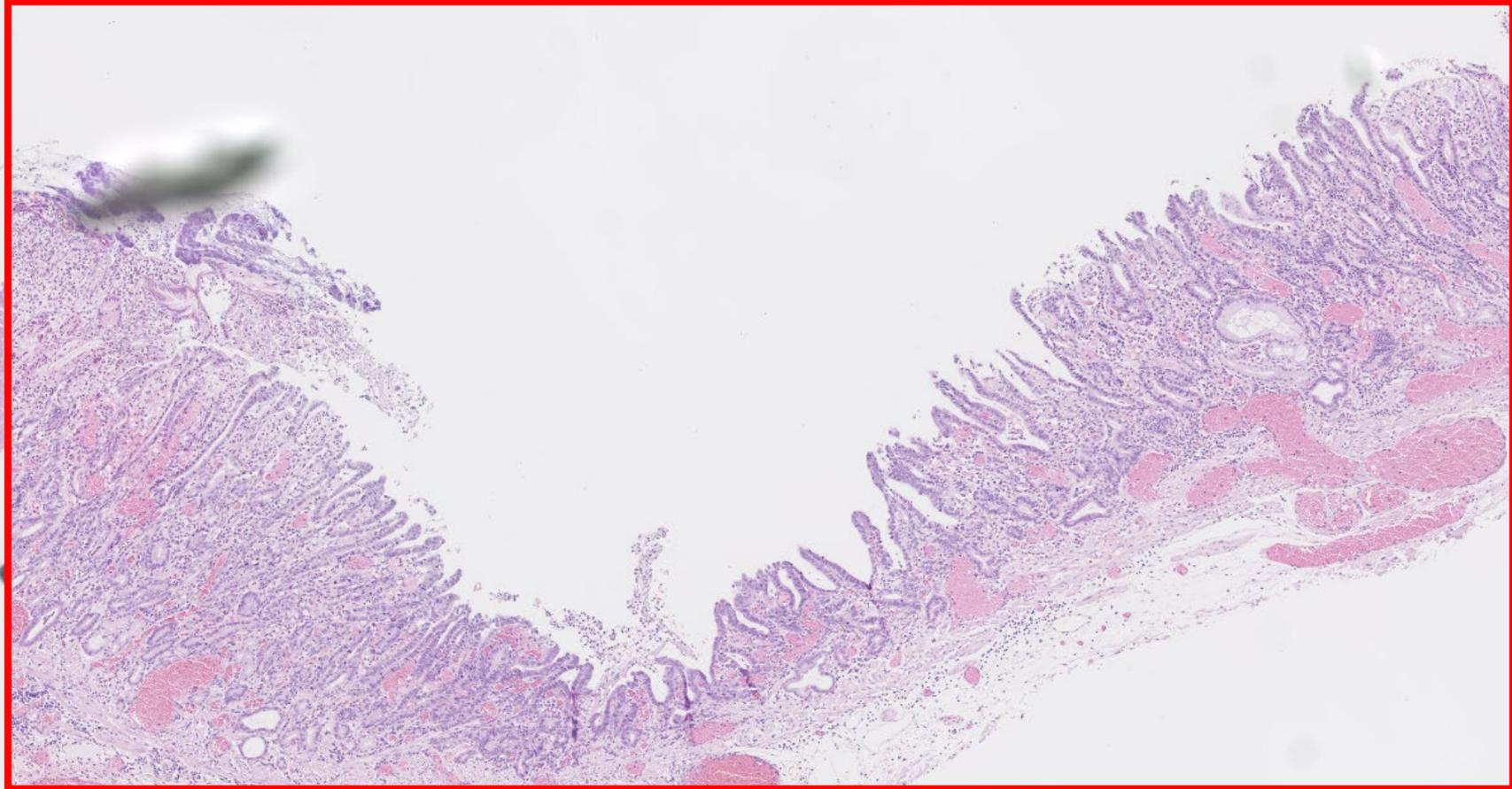

小弯側

大弯側



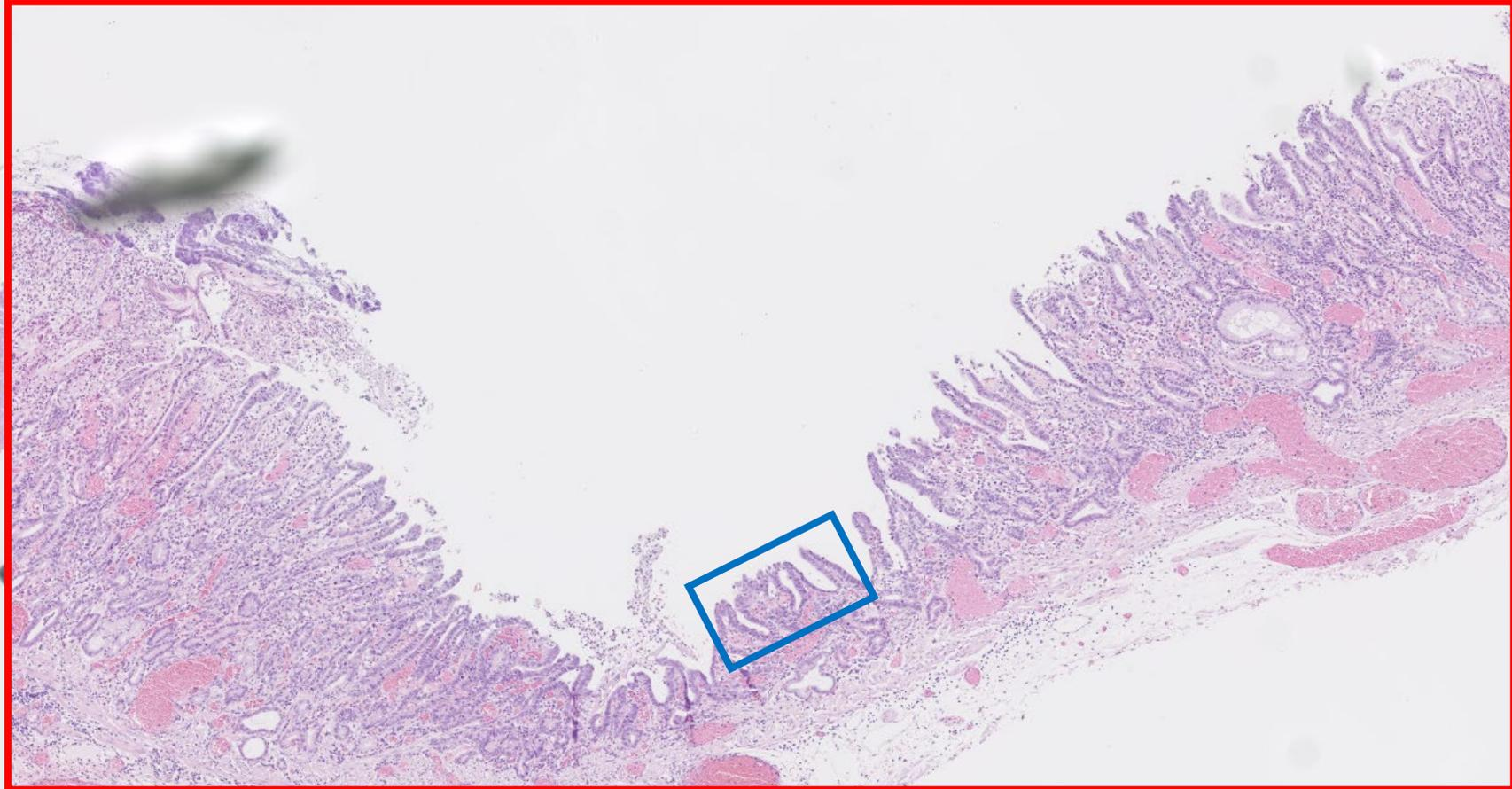

小弯側

大弯側



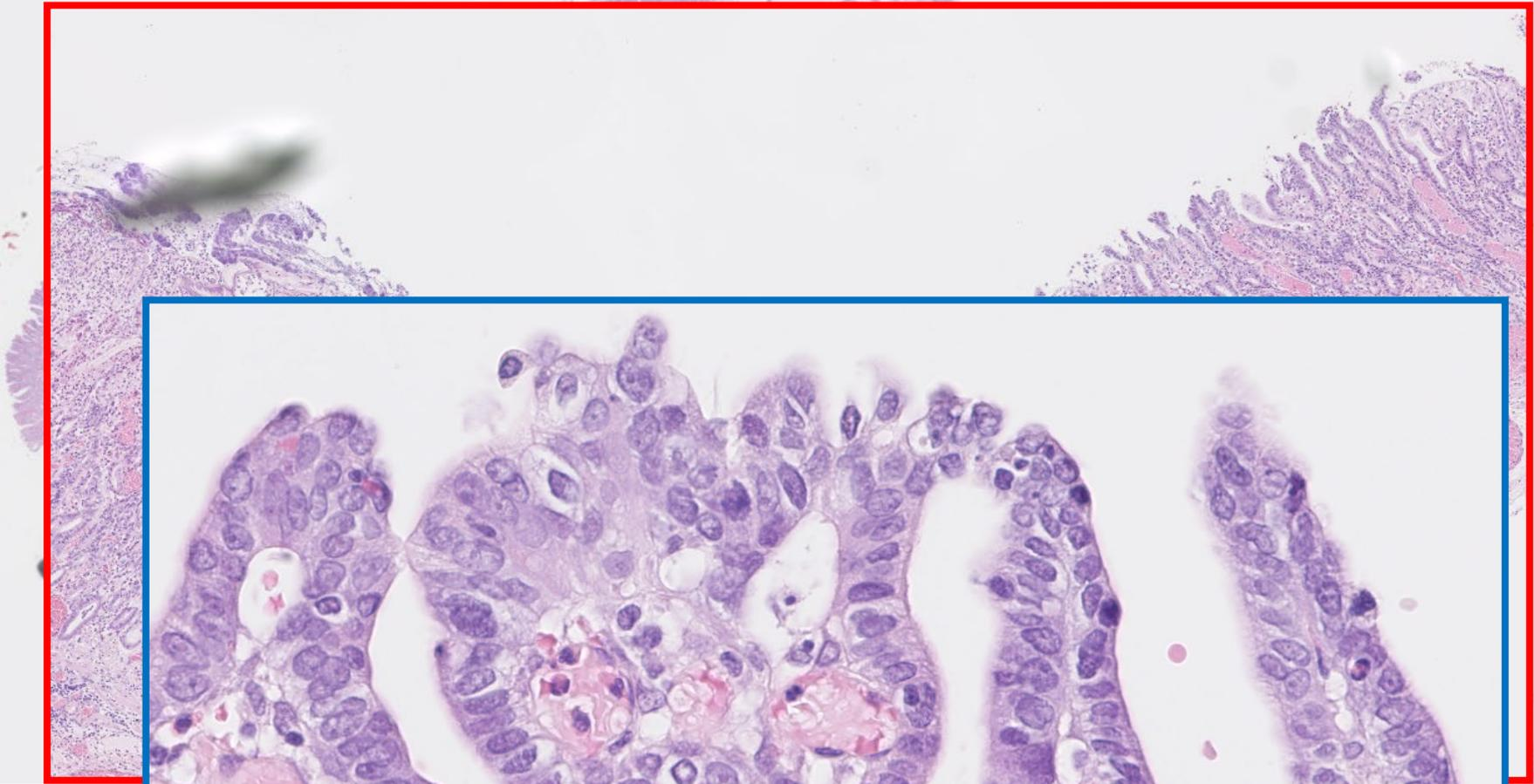

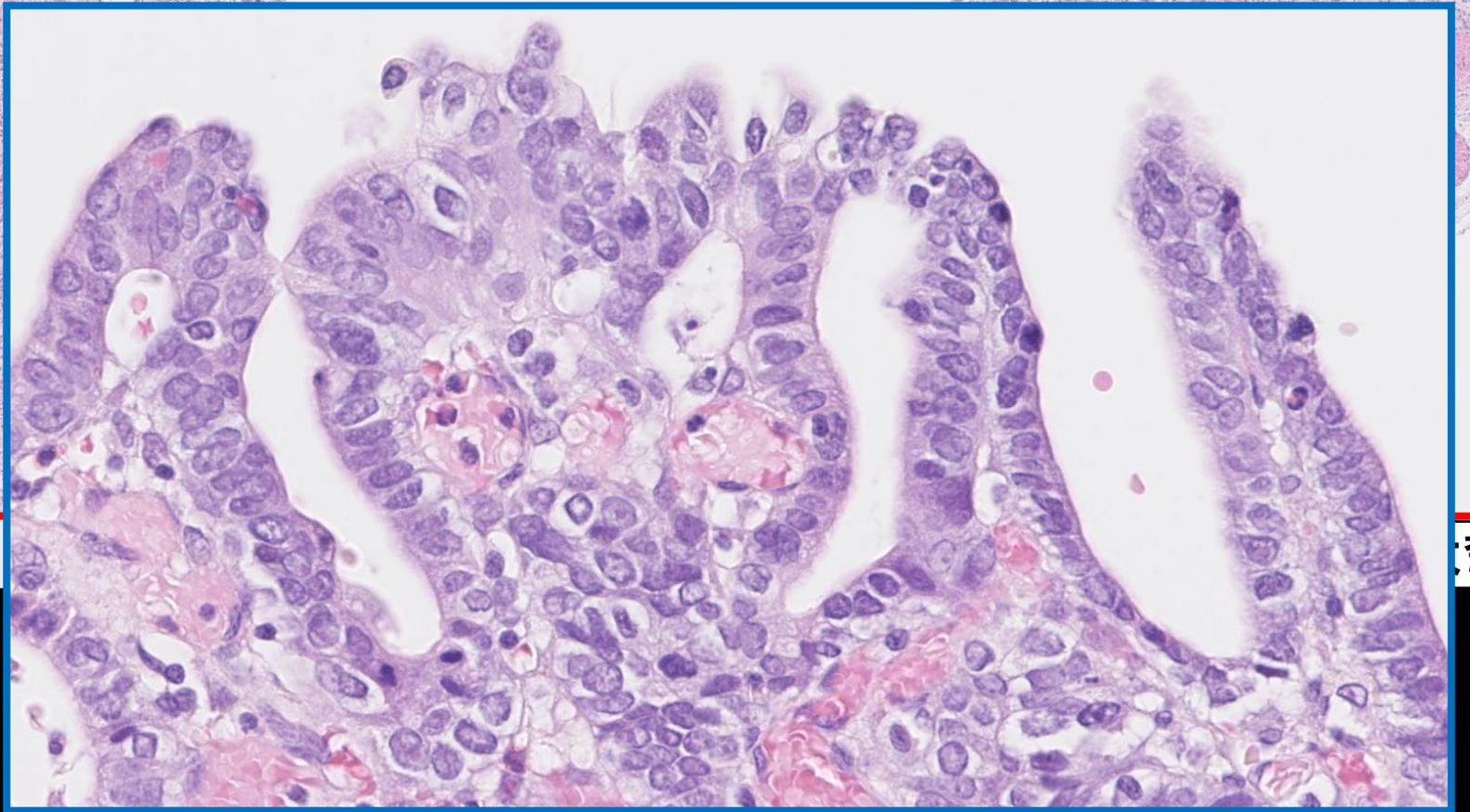

小弯側

弯側



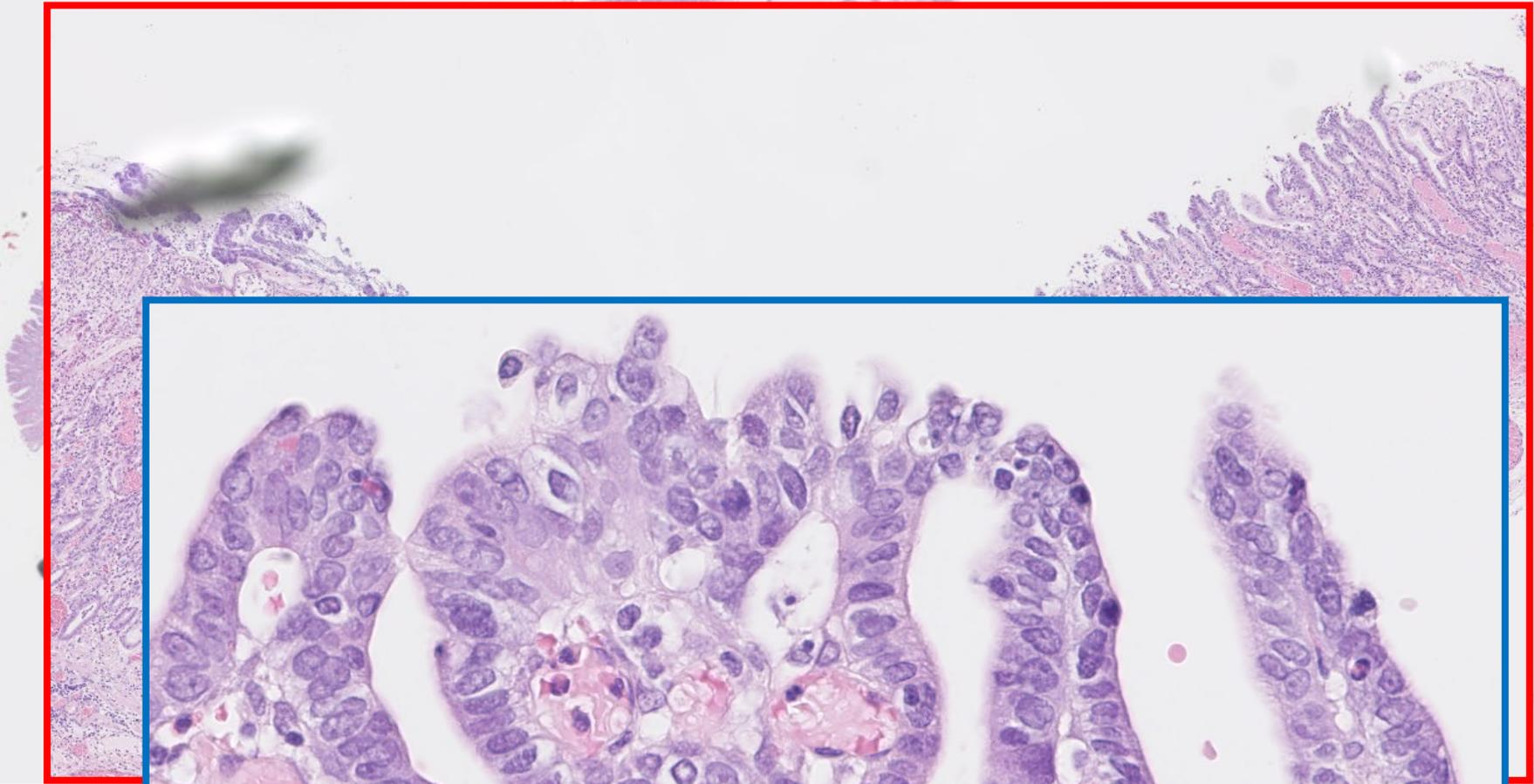

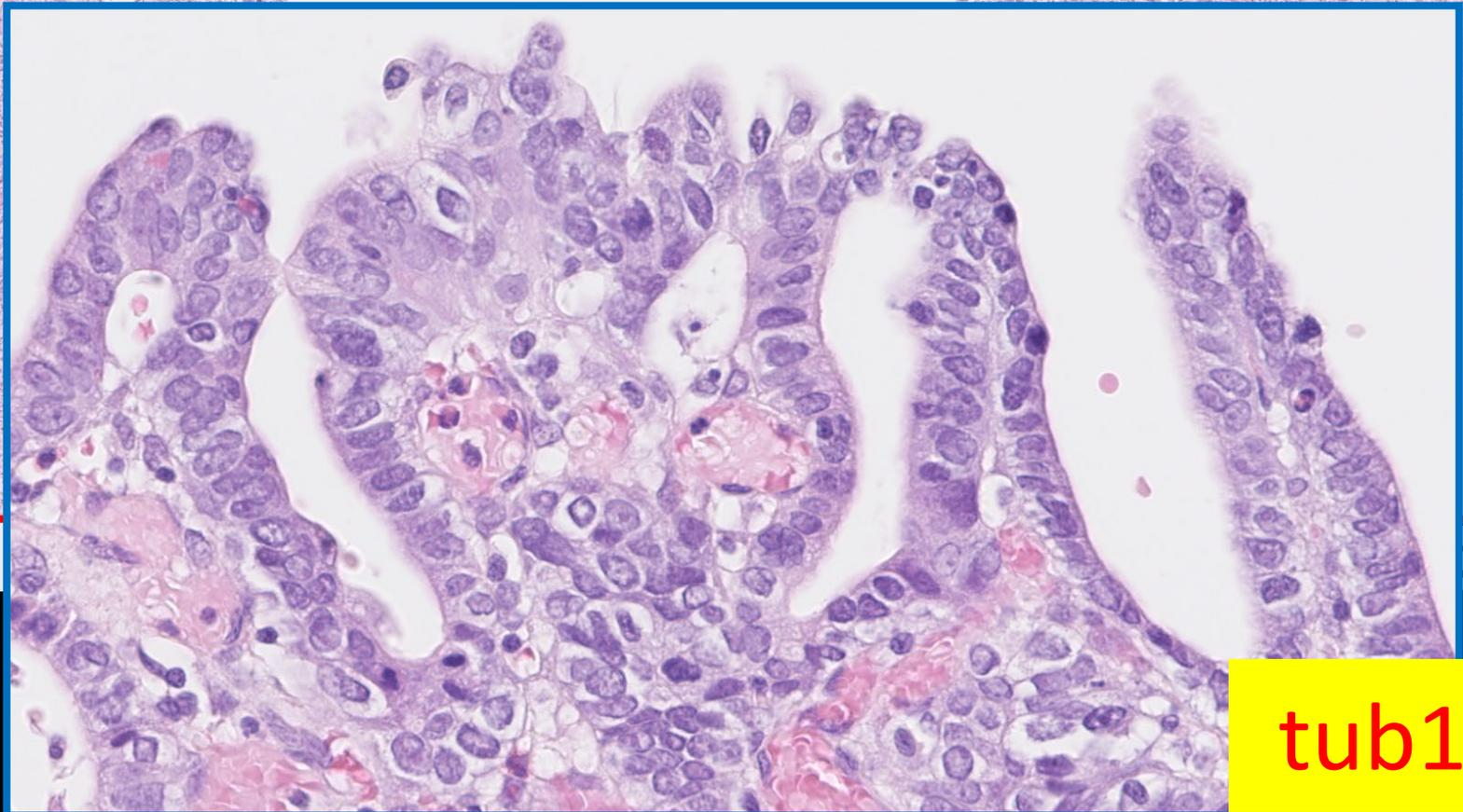

小弯側

弯側

tub1



小弯側

後壁側

前壁側

穹隆部

14

13

12

11

10

9

8

7

6

15

16

17

5

4

3

2

1

1

0

1

2



小弯側

後壁側

前壁側

穹隆部

17  
16  
15  
14  
13  
12  
11  
10  
9  
8  
7  
6  
5  
4

1  
0  
1  
2

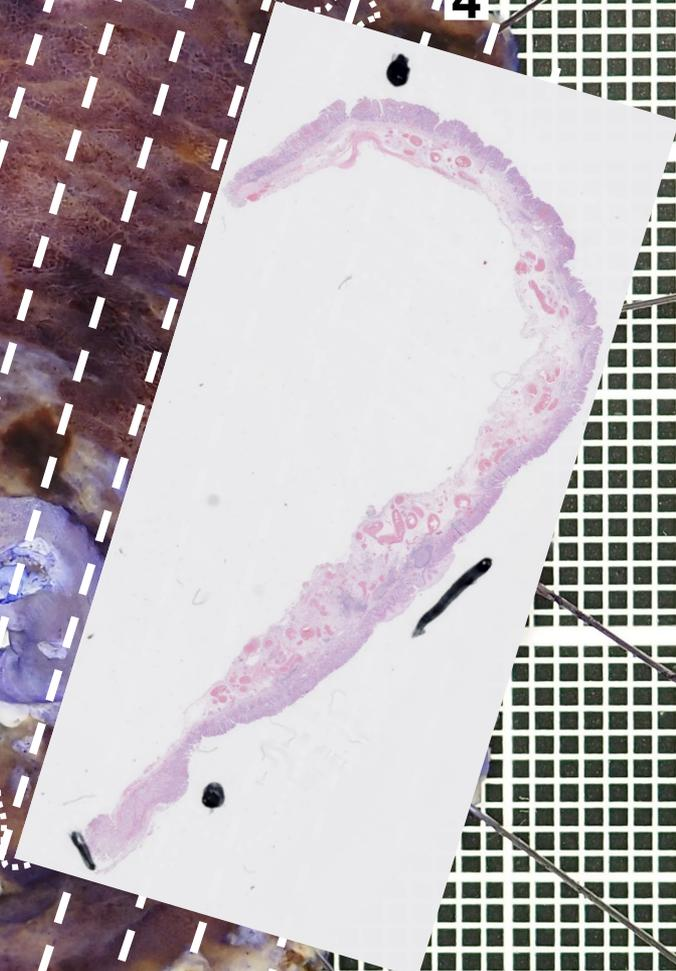

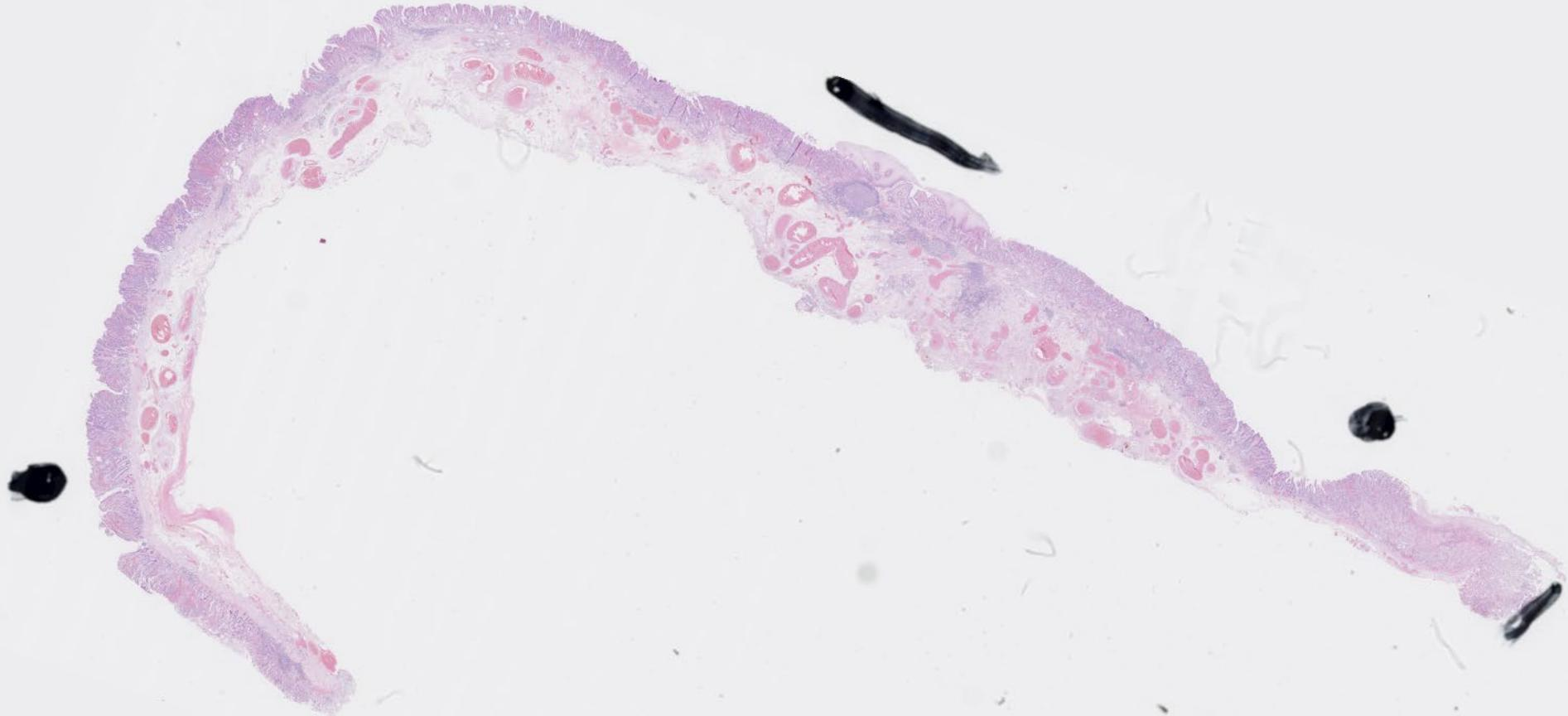

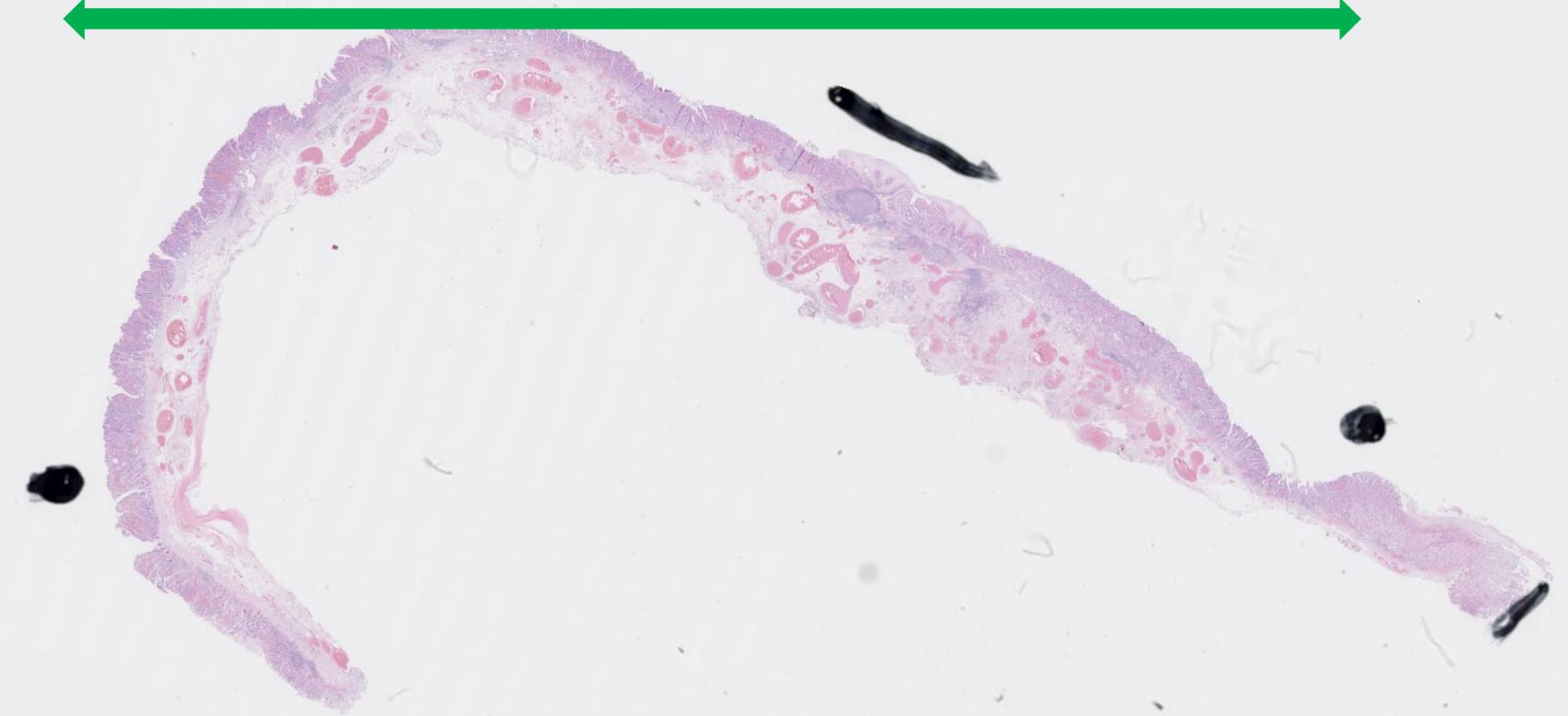

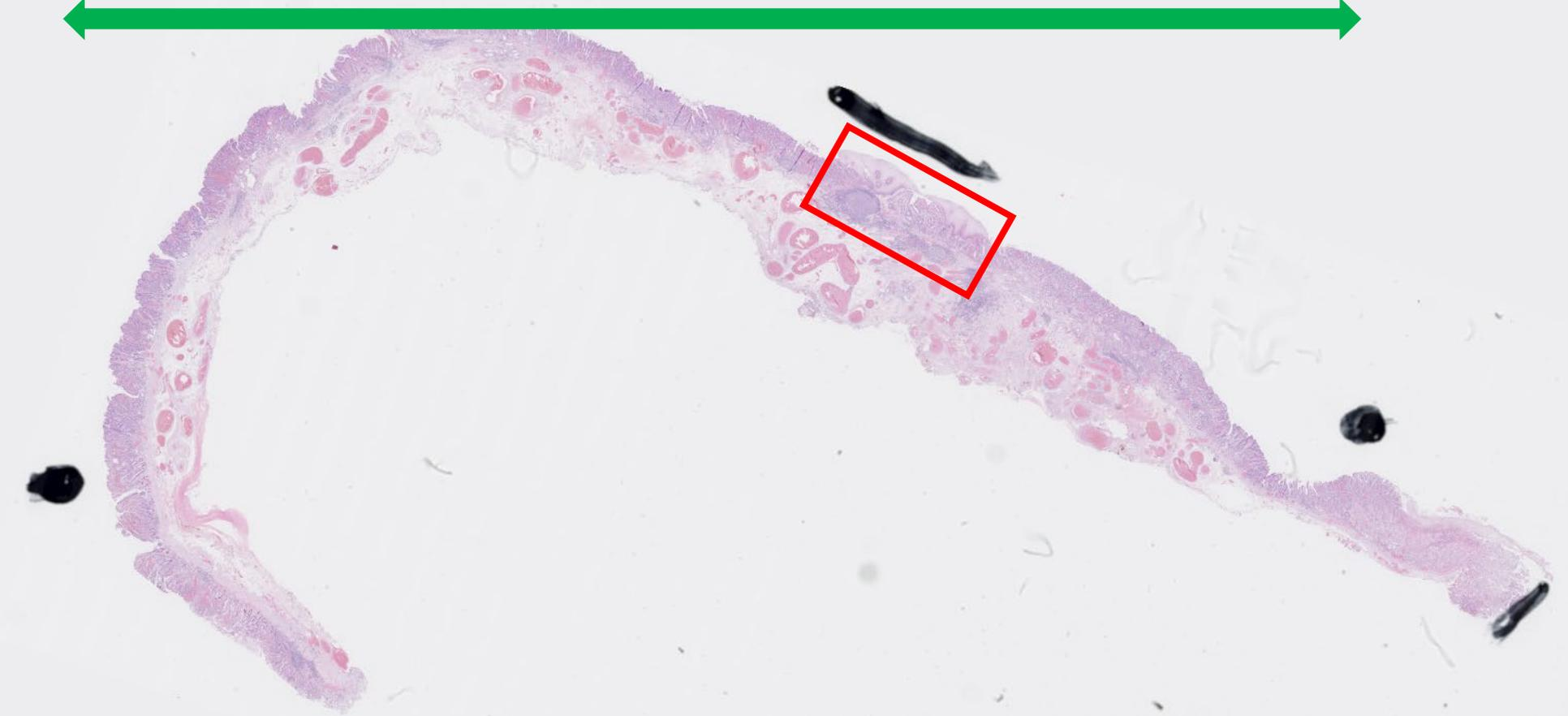

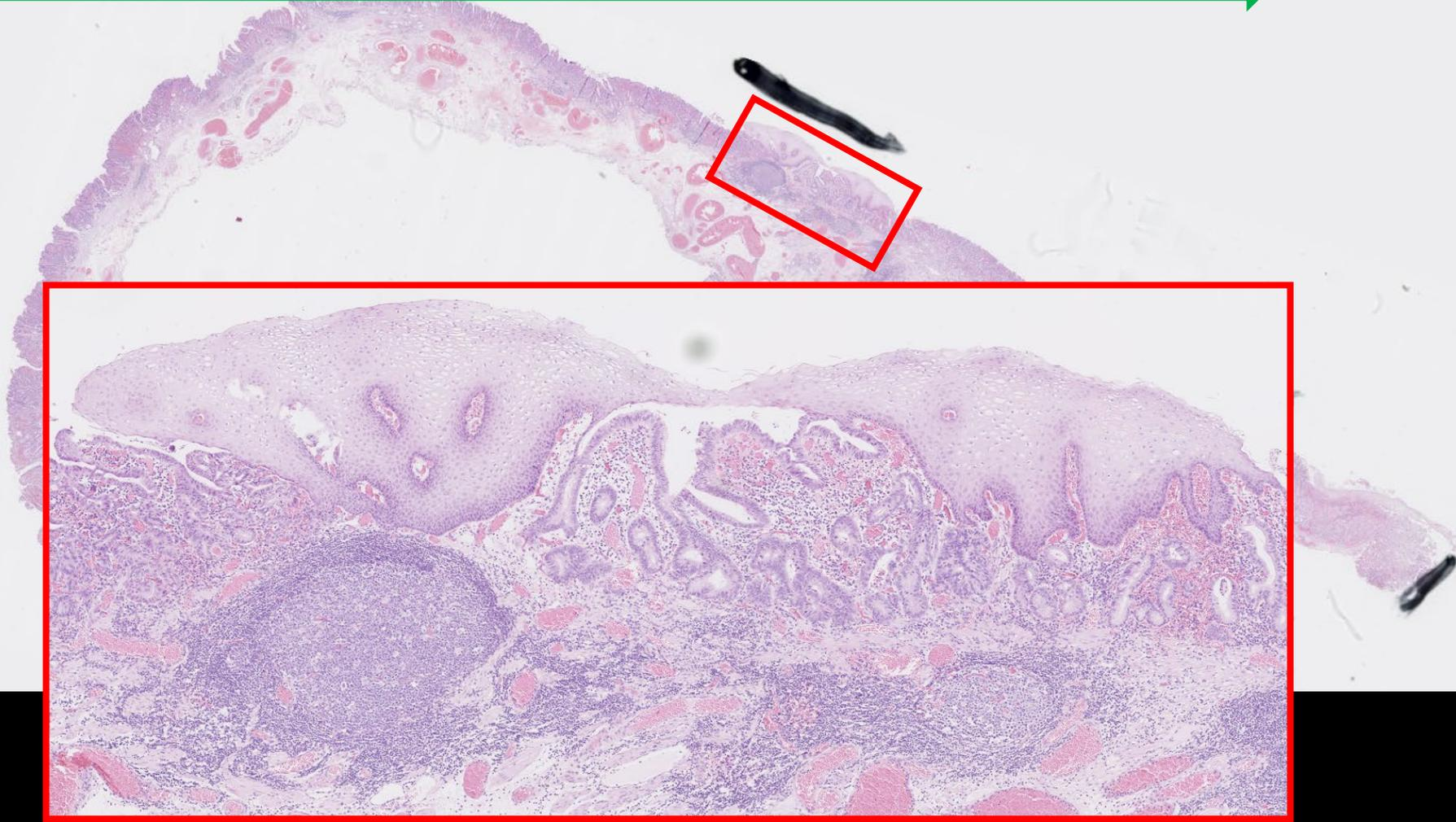

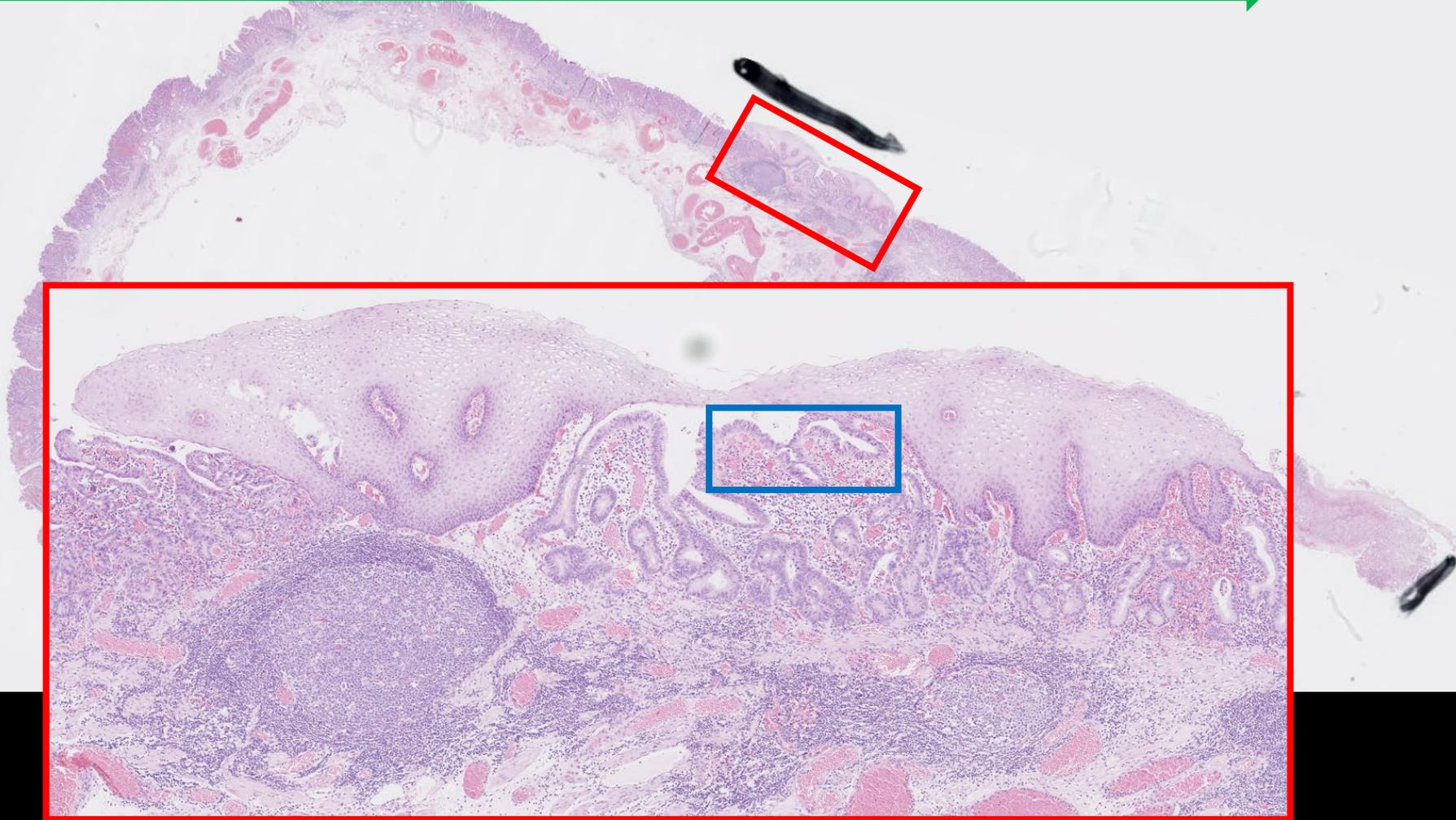

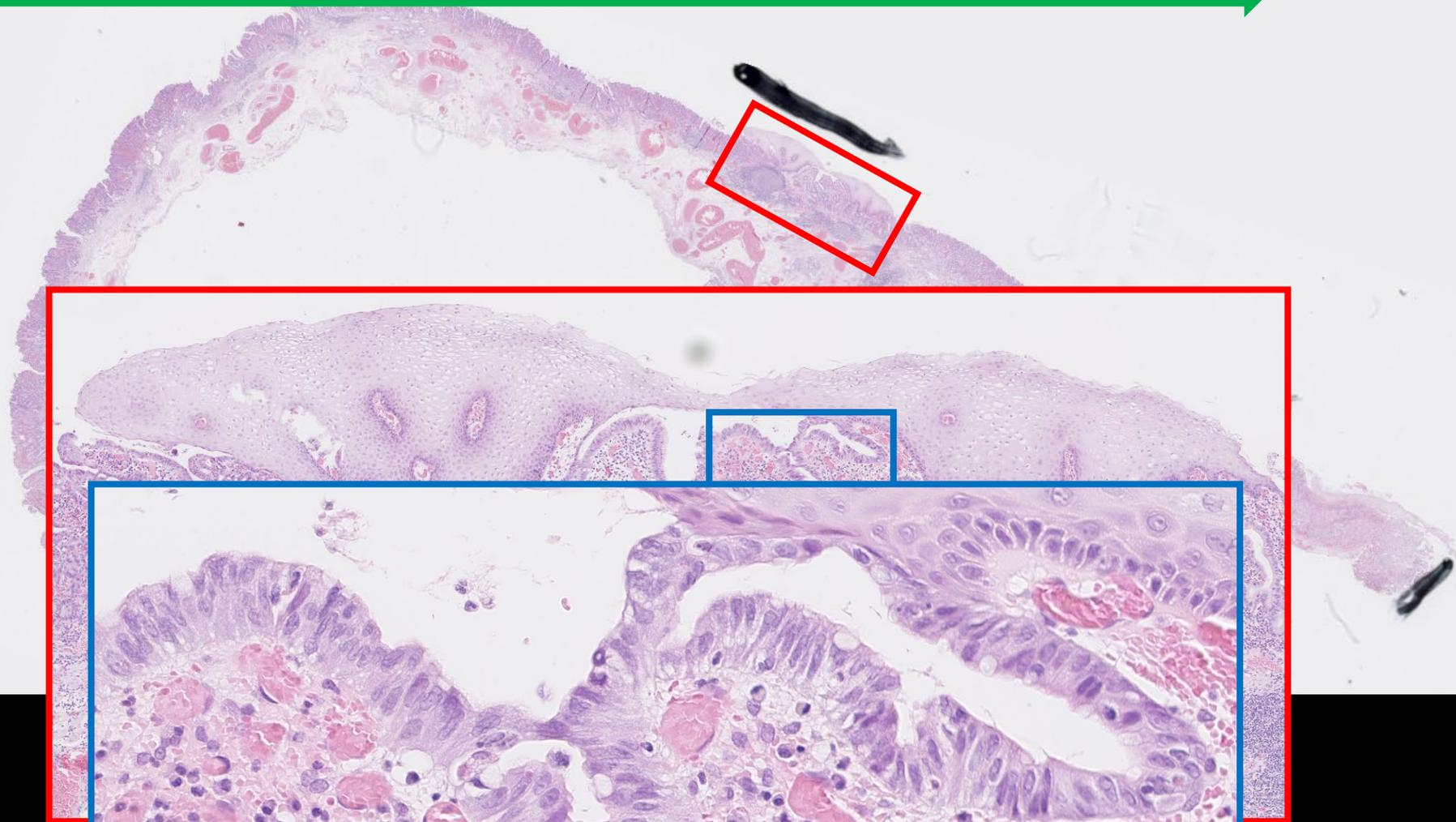

tub1



小弯側

後壁側

前壁側

穹隆部

17  
16  
15

14  
13  
12

11  
10  
9  
8  
7  
6

5  
4  
3  
2  
1



小弯側

後壁側

前壁側

穹隆部

17  
16  
15

14  
13  
12

11  
10  
9  
8  
7  
6

5  
4  
3

1  
0  
1  
2

小弯側

大弯側





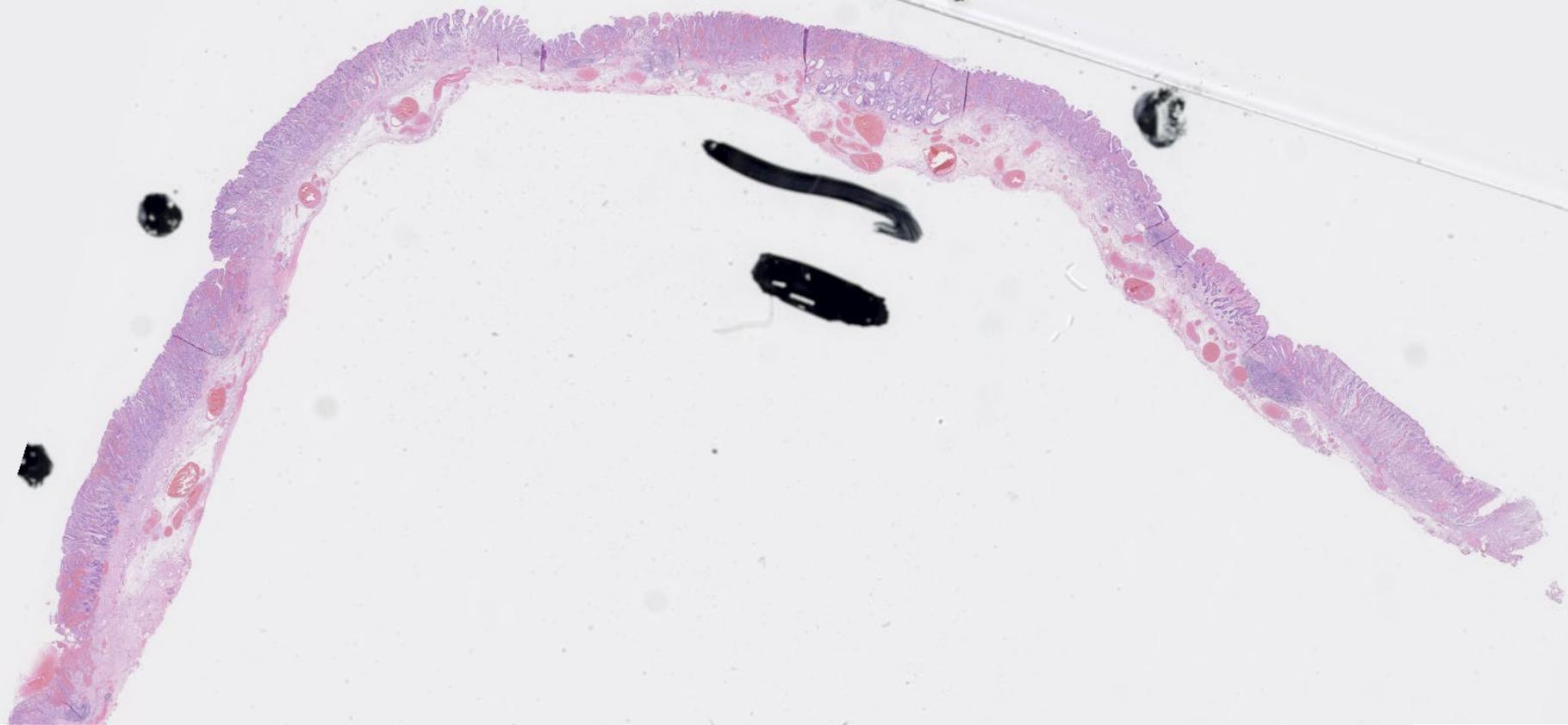

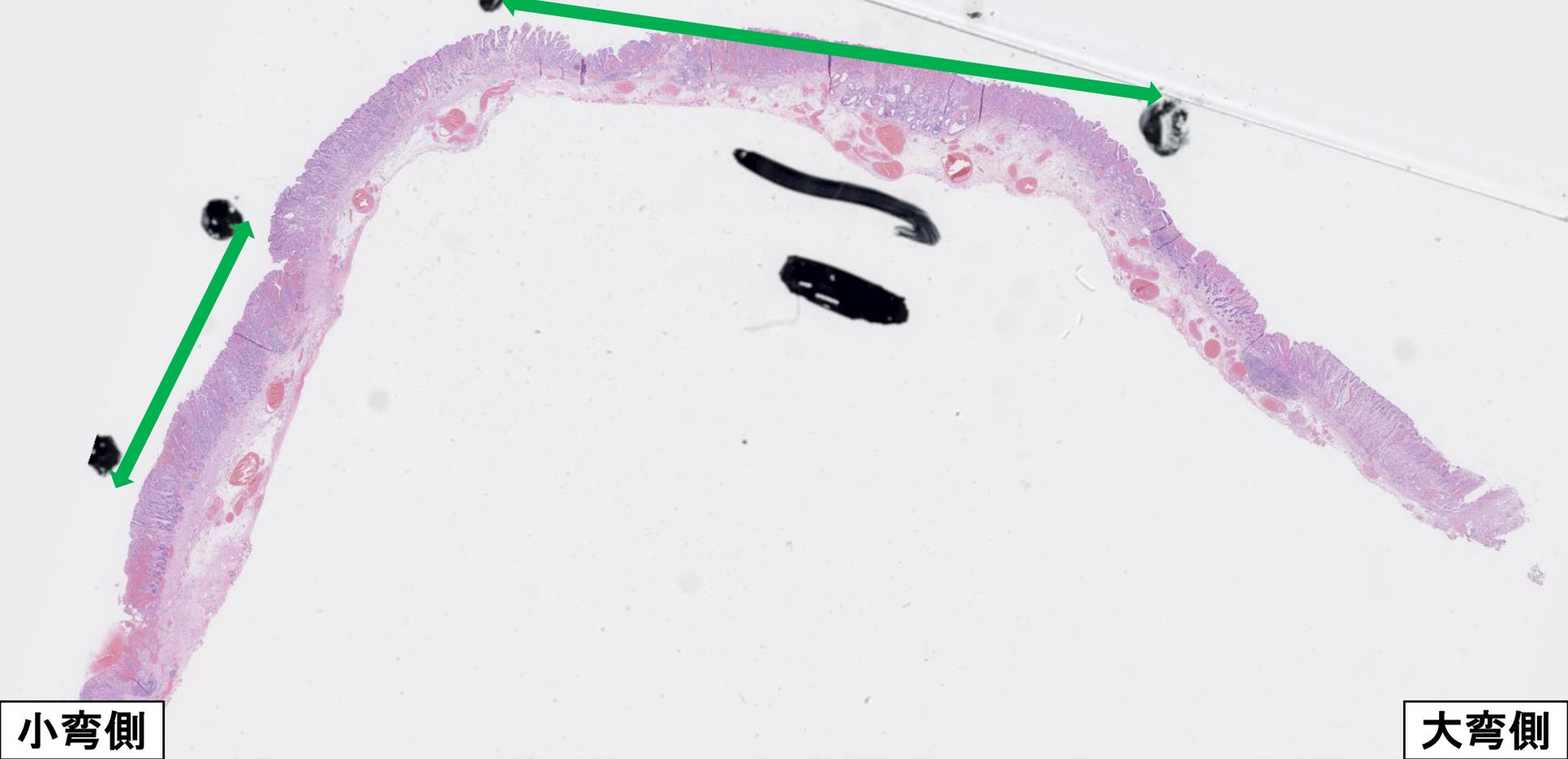

小弯側

大弯側

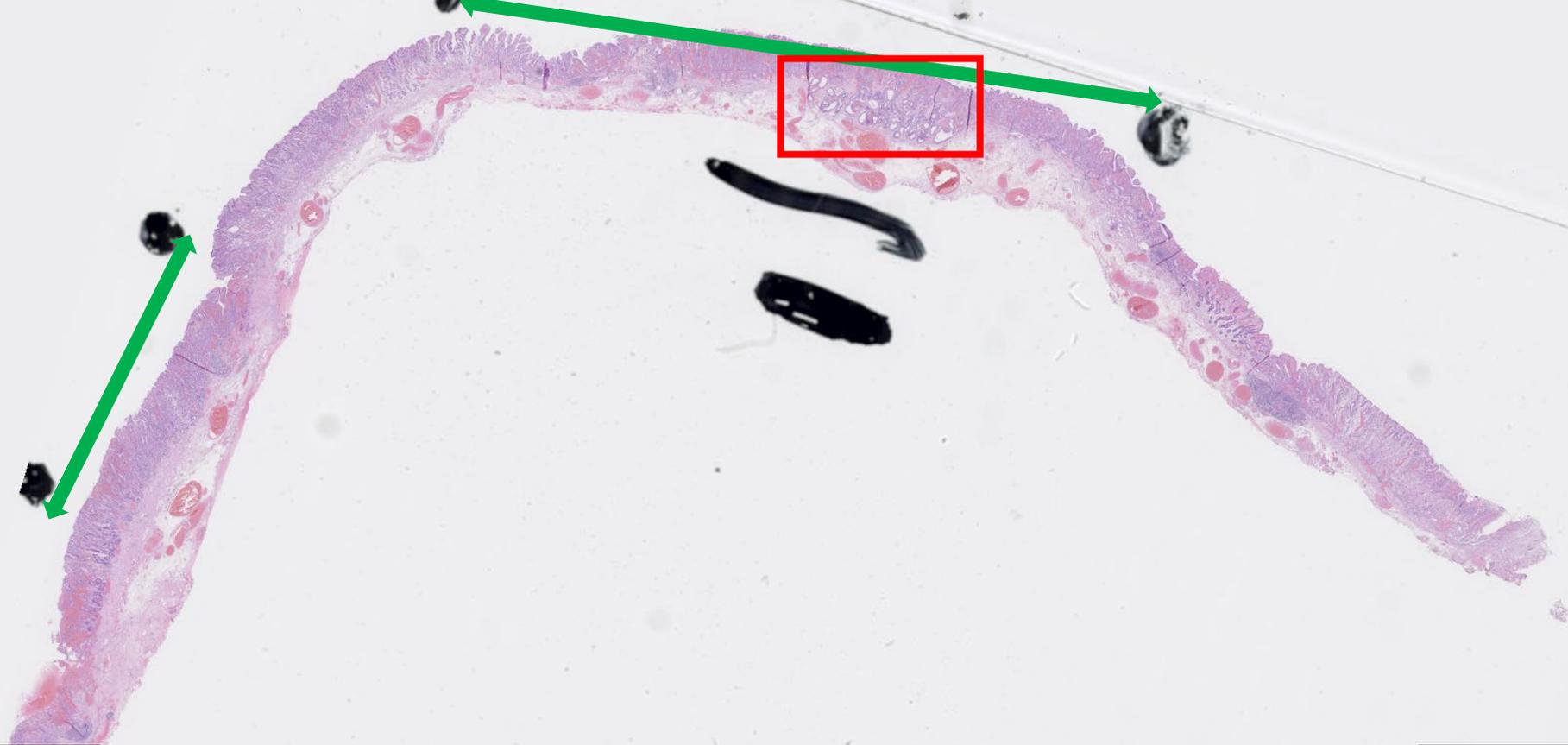

小弯側

大弯側









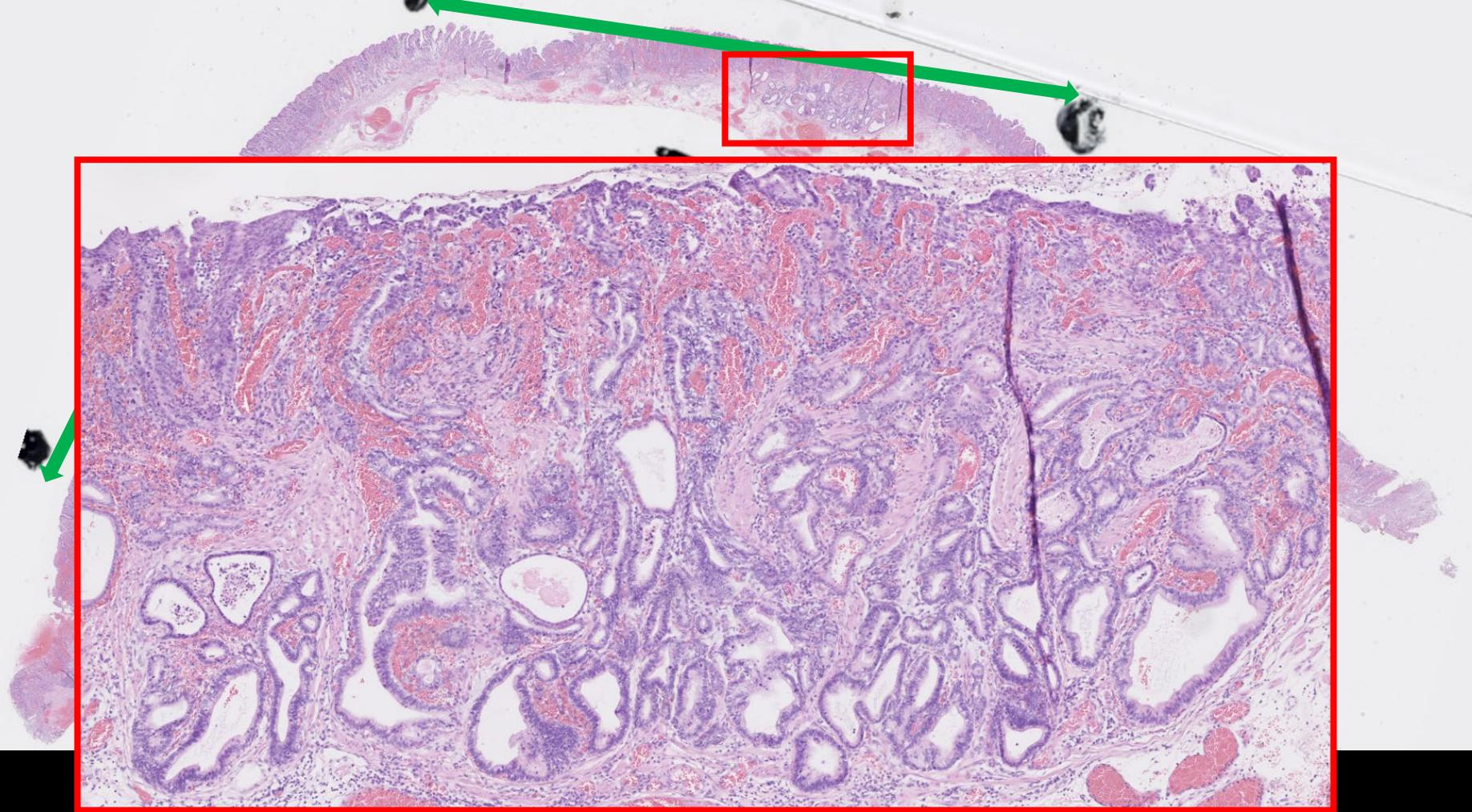

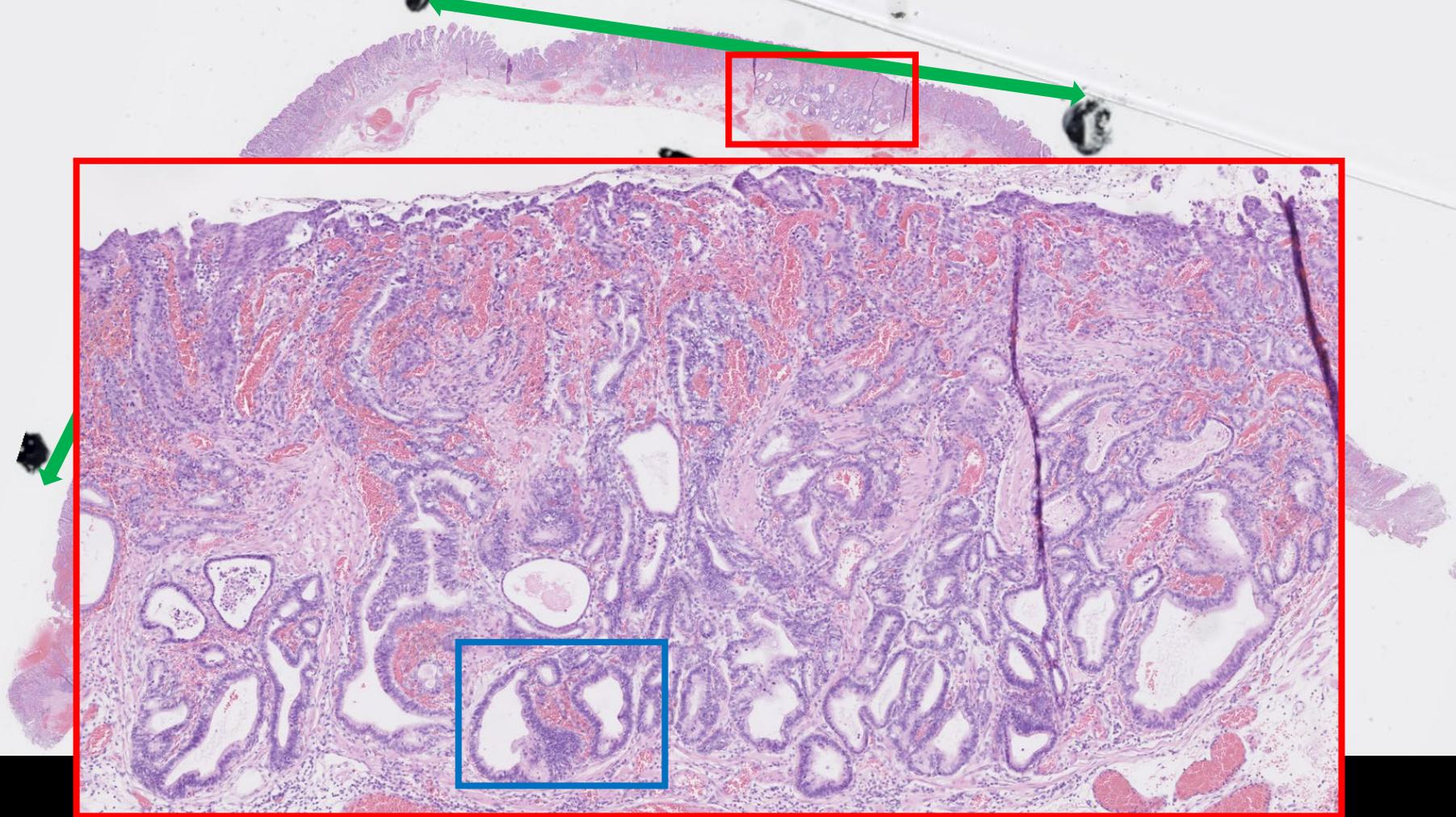

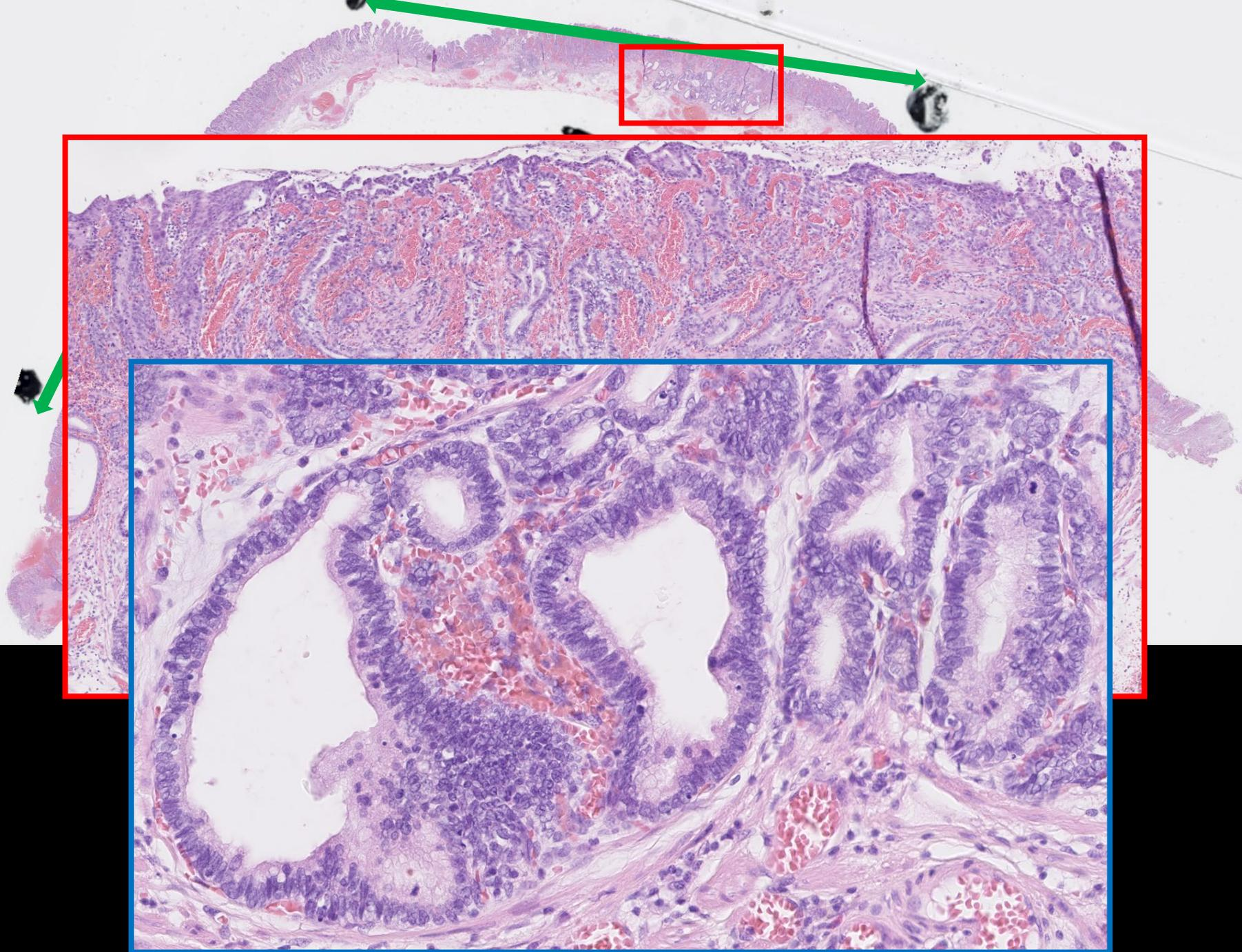

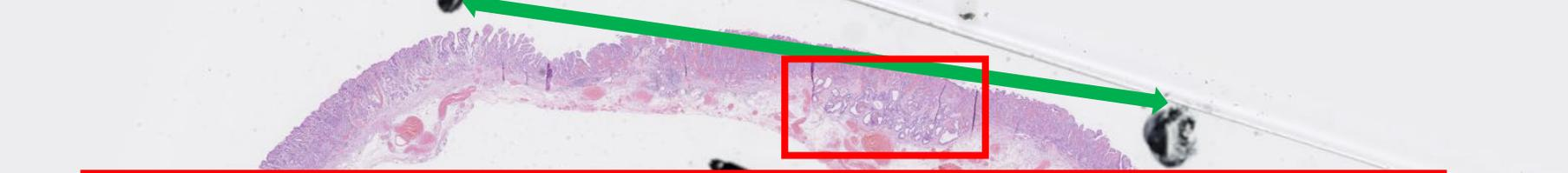

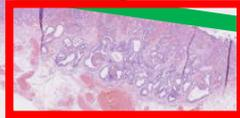

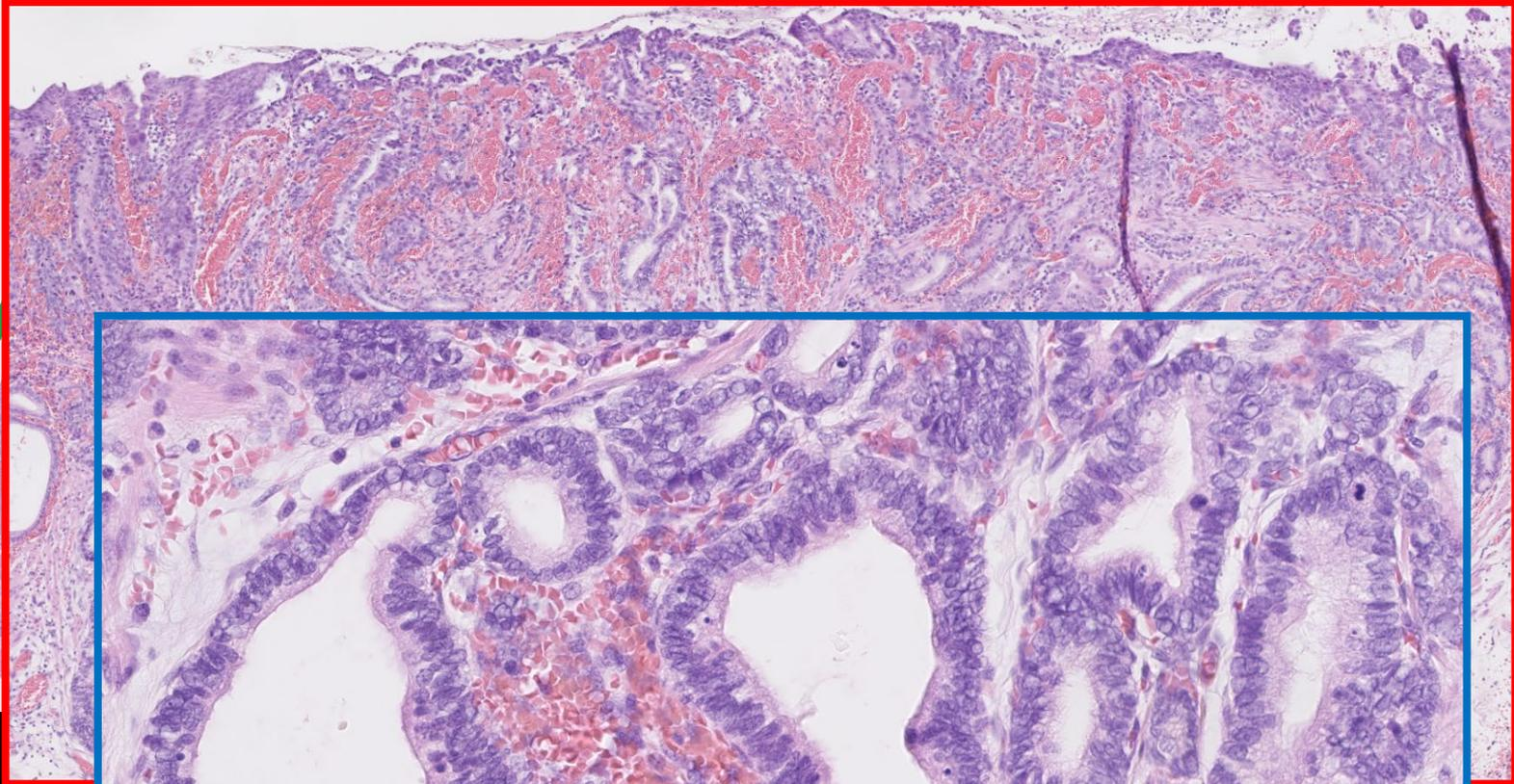

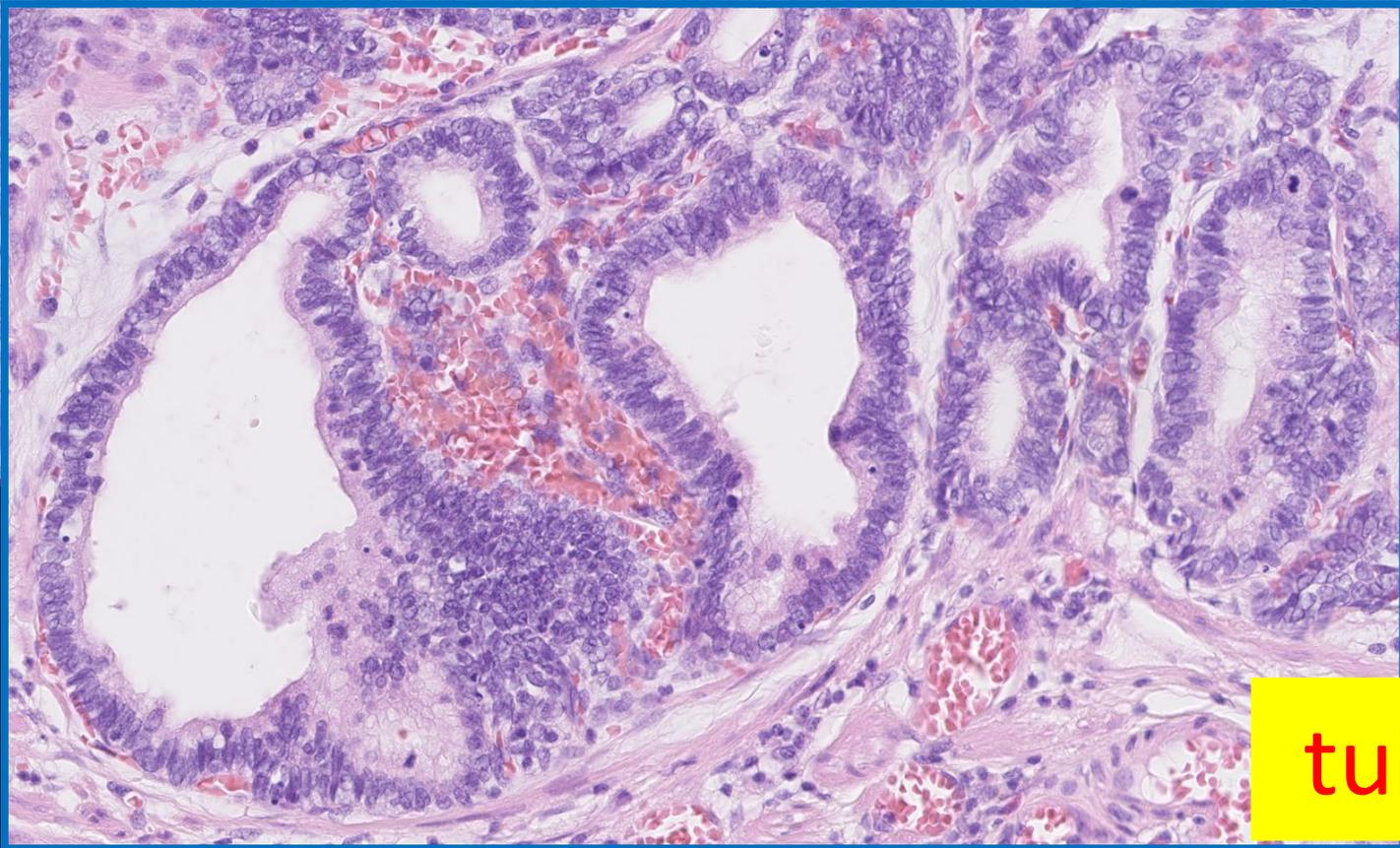

tub2

# 病理診断

tubular adenocarcinoma,  
Well differentiated(tub1>tub2),  
pT1a, M, early, UL0, Ly0, V0, HM0, VM0.

早期胃癌

e-Cure A

# Mapping



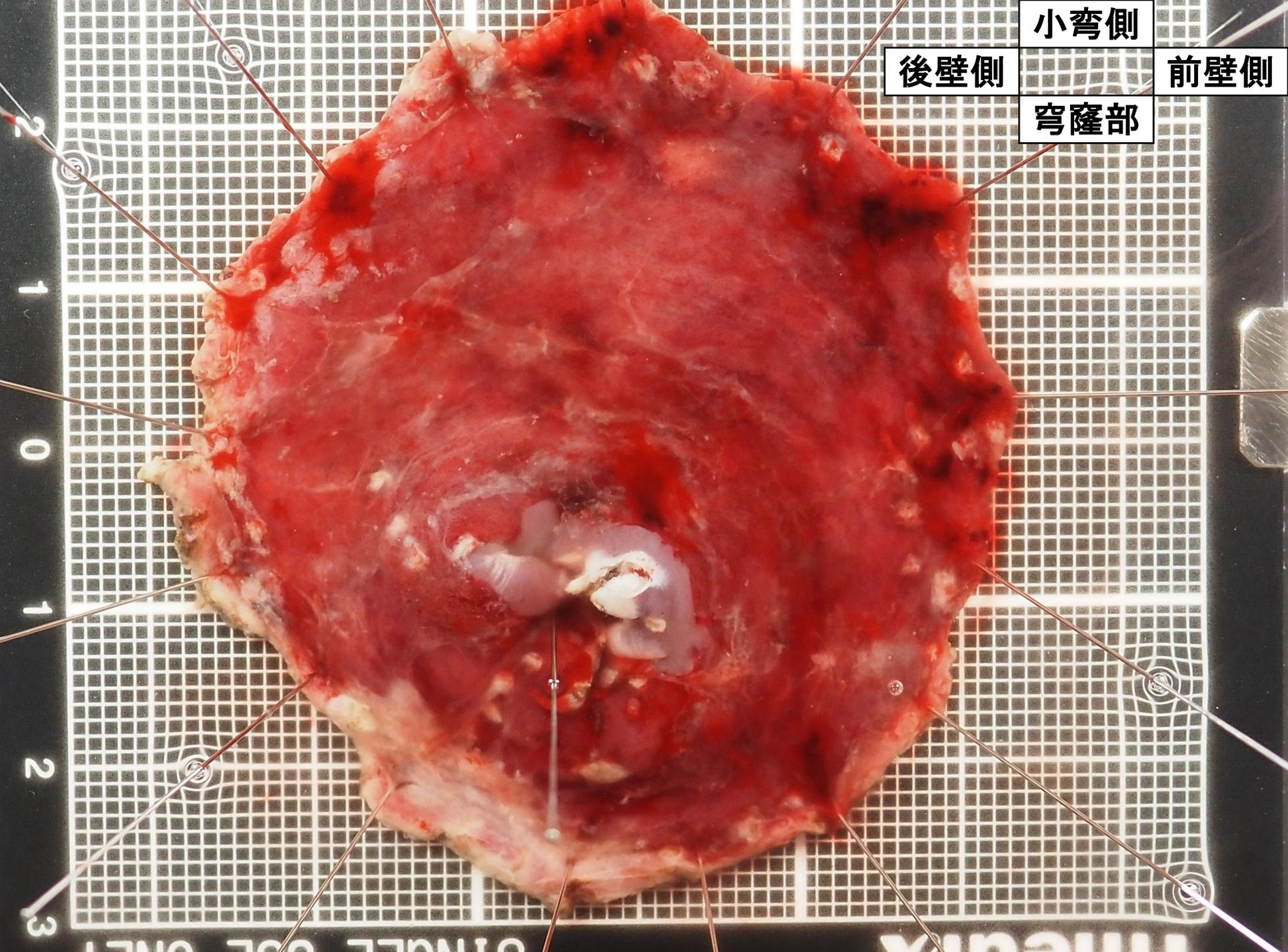

小弯側

後壁側

前壁側

穹隆部

3

1

0

1

2

3

SHIMIZU SINGLE USE ONLY

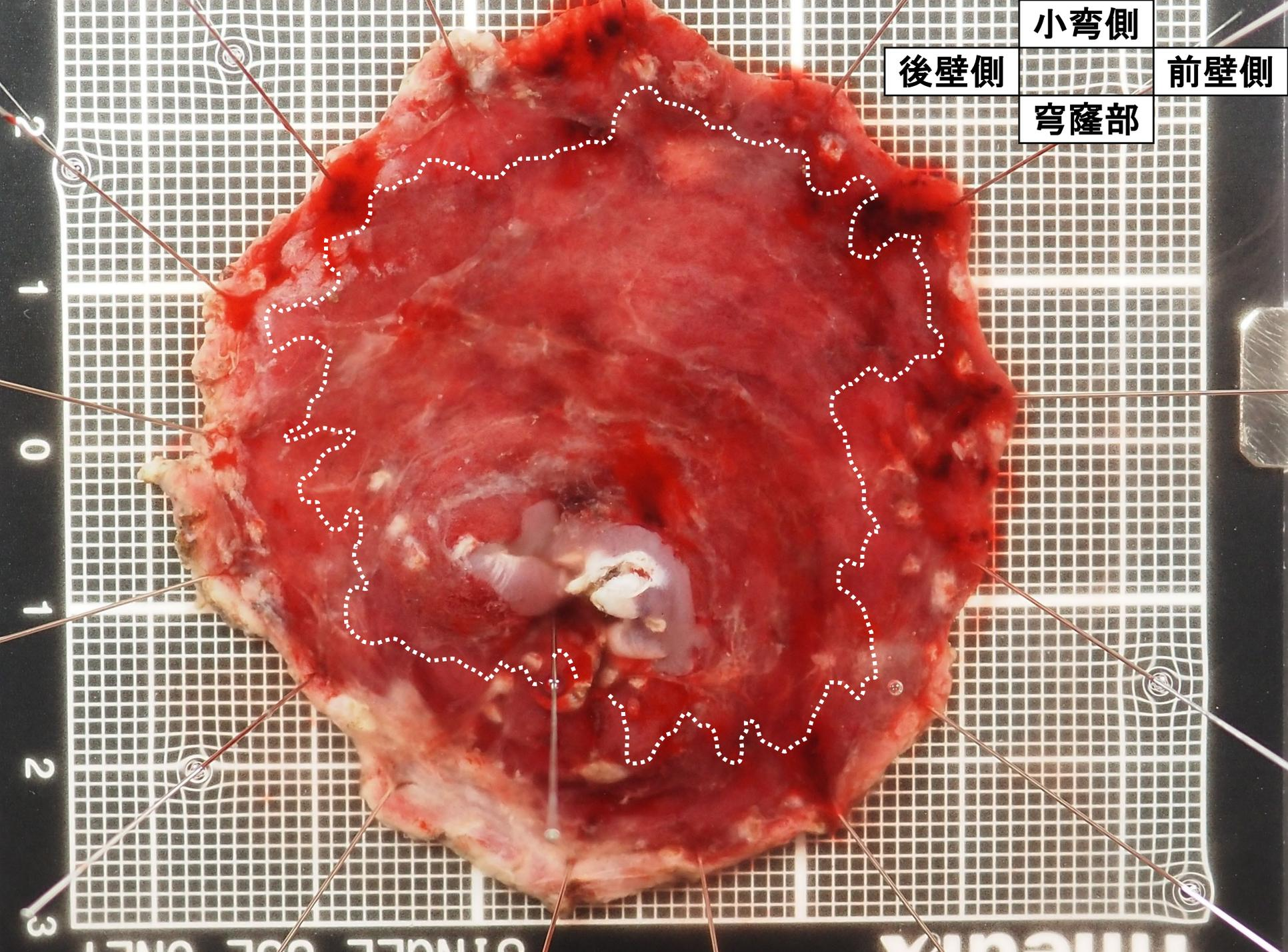

小弯側

後壁側

前壁側

穹隆部



小弯側

後壁側

前壁側

穹隆部

1

0

1

2

3

17

16

15

14

13

12

11

10

9

8

7

6

5

4

3

2

1

M





小弯側

後壁側

前壁側

穹隆部

12

11

10

9

8

7

6

5

4

3

2

1

14

13

15

16

17

1

0

1

2

3



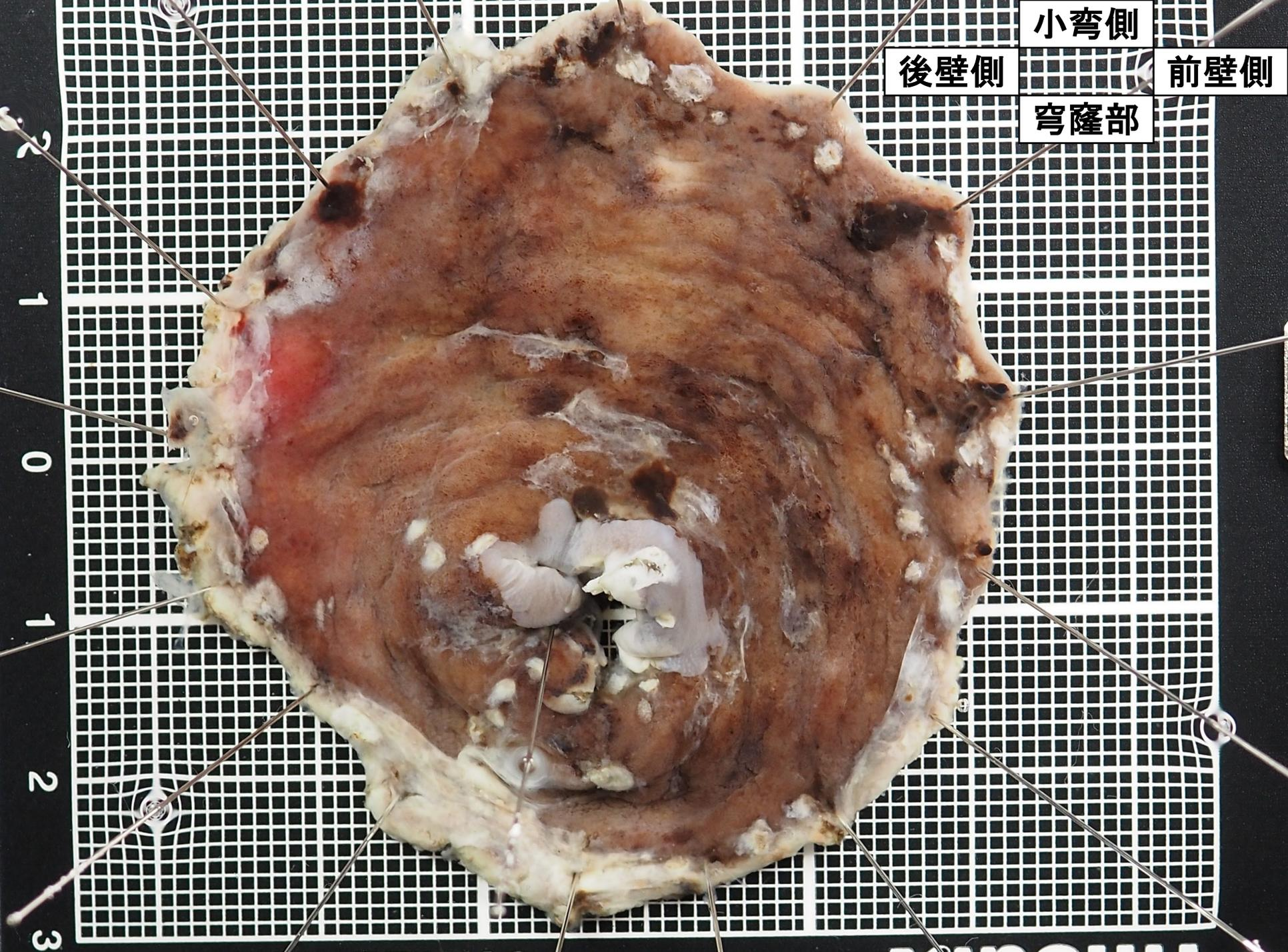

小弯側

後壁側

前壁側

穹隆部

2

1

0

1

2

3



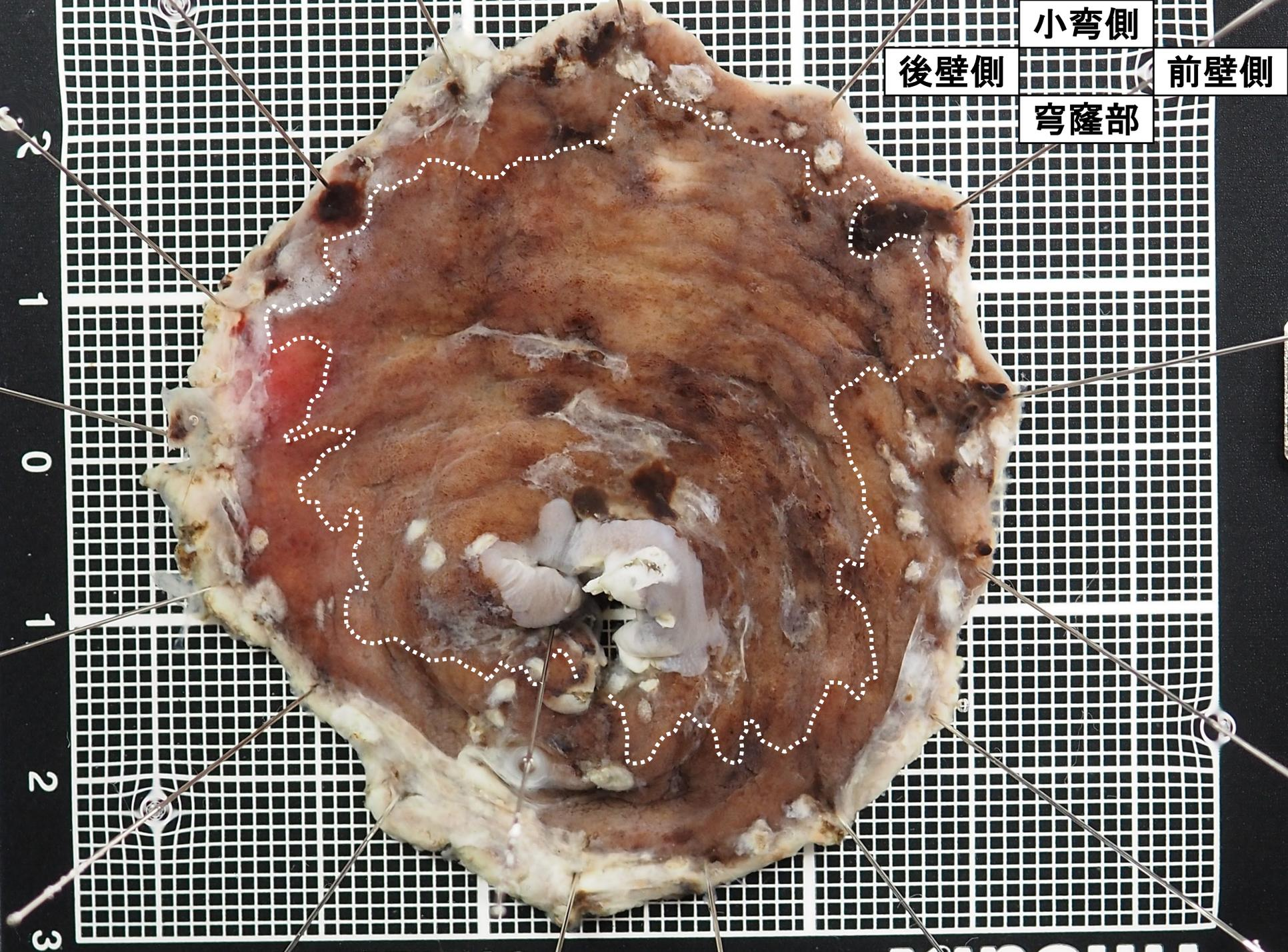

小弯側

後壁側

前壁側

穹隆部

2

1

0

1

2

3

3  
2  
1  
0



小穹側

後壁側

前壁側

穹隆部

12  
13  
14

10  
9  
8  
7  
6

15  
16  
17

5  
4  
3  
2  
1

2

1

0

1

2

3



小弯側

後壁側

前壁側

穹隆部

2

1

0

1

2

3

M

17

16

15

14

13

12

9

8

7

6

5

4

3

2

1



小弯側

後壁側

前壁側

穹隆部

11  
12  
13  
14

10  
9  
8  
7  
6

5  
4  
3  
2  
1

15  
16  
17

Tub 1  
tub 2

2  
1  
0  
1  
2  
3

11  
10  
9  
8  
7  
6  
5  
4  
3  
2  
1



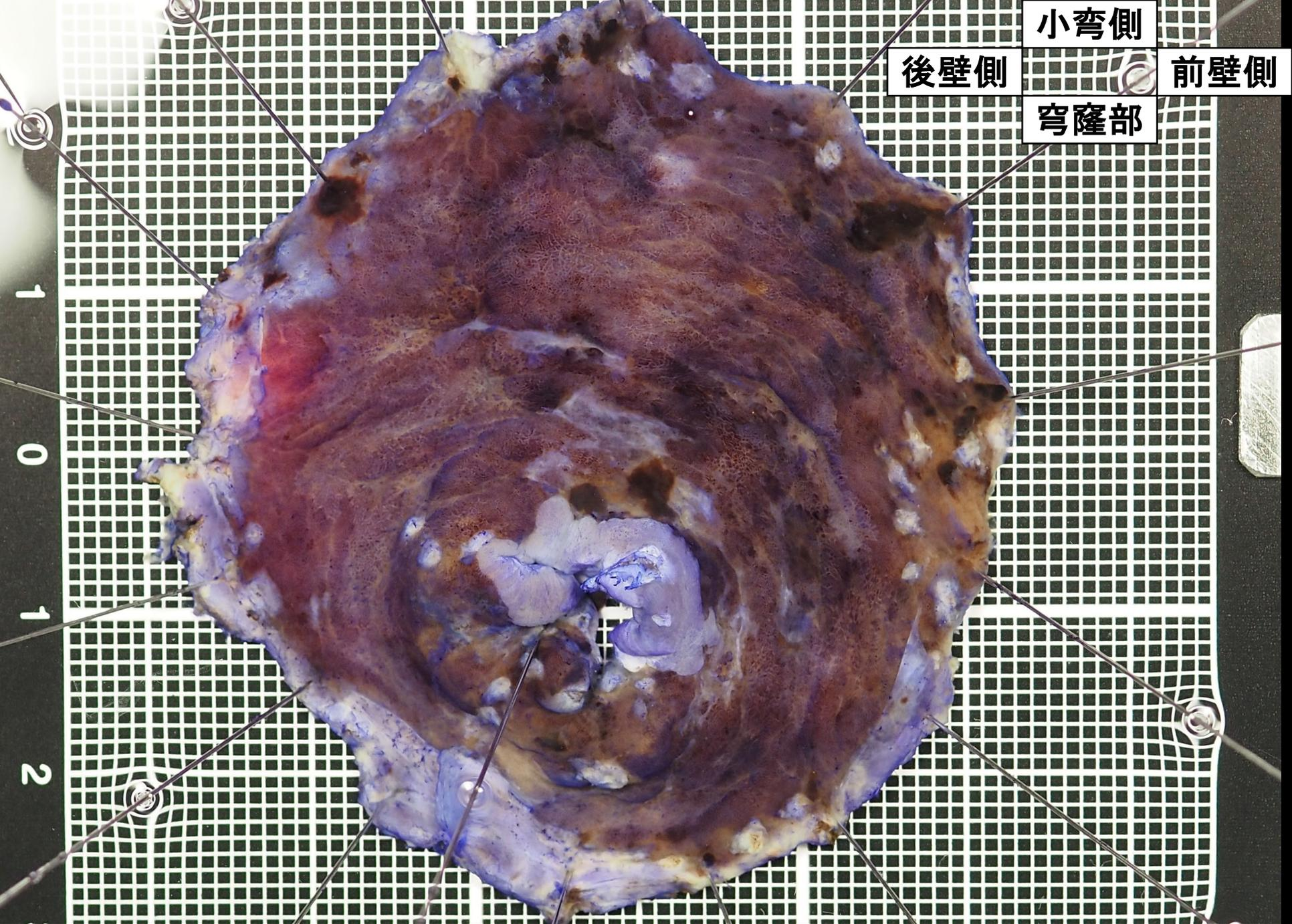

小弯側

後壁側

前壁側

穹隆部

1

0

1

2



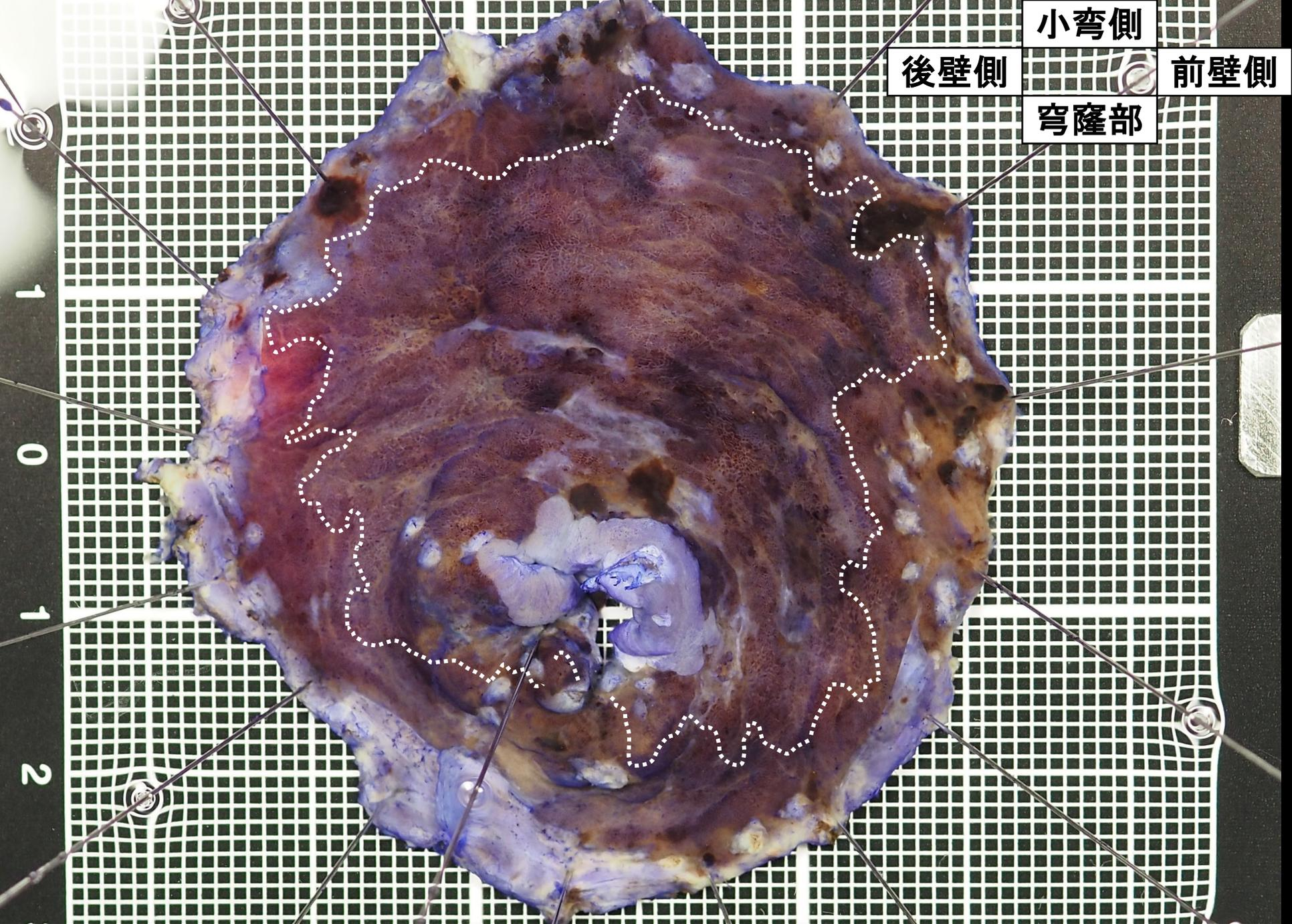

小弯側

後壁側

前壁側

穹隆部

1

0

1

2



小弯側

後壁側

穹隆部

前壁側

12

13

14

15

16

17

9

8

7

6

5

4

3

2

1

1

0

1

2



小弯側

後壁側

前壁側

穹隆部

17

16

15

14

13

12

11

10

9

8

7

6

5

4

3

2

1

1

0

1

2

M



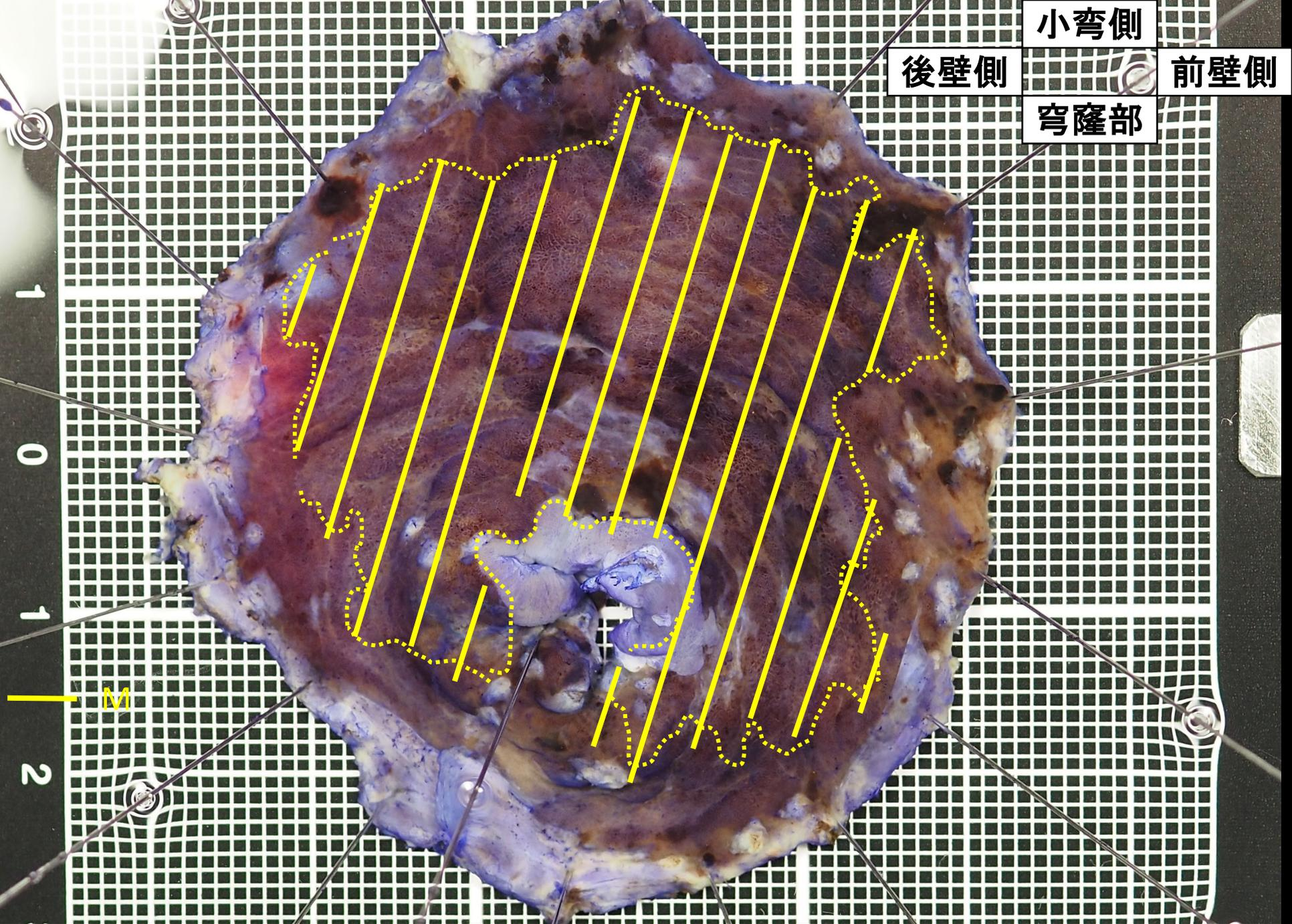

小弯側

後壁側

前壁側

穹隆部

1

0

1

2

M



小弯側

後壁側

前壁側

穹隆部

17

16

15

14

13

12

11

10

9

8

7

6

5

4

17

16

15

14

13

12

11

10

9

8

7

6

5

4

17

16

15

14

13

12

11

10

9

8

7

6

5

4

17

16

15

14

13

12

11

10

9

8

7

6

5

4

17

16

15

14

13

12

11

10

9

8

7

6

5

4

17

16

15

14

13

12

11

10

9

8

7

6

5

4

1

0

1

2

Tub 1

Tub 2



	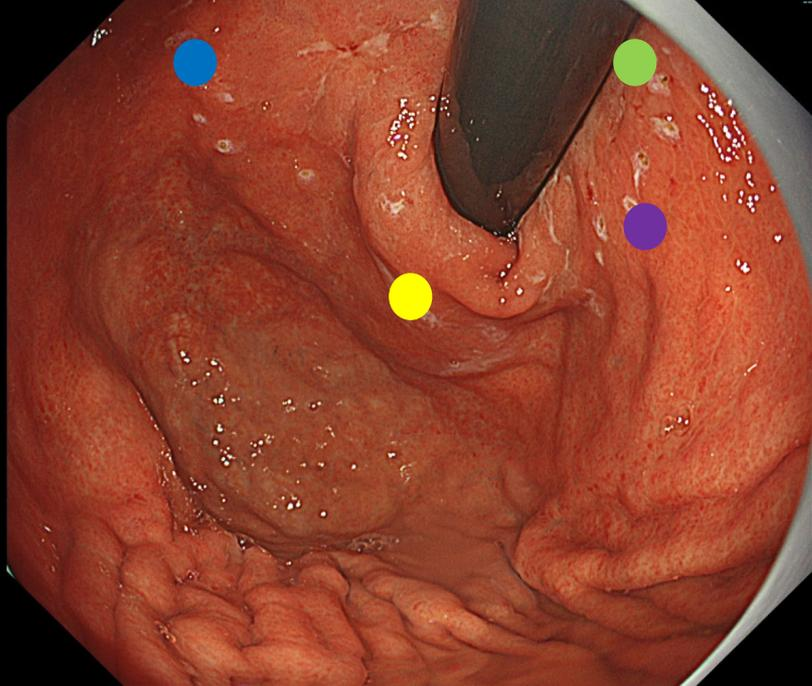 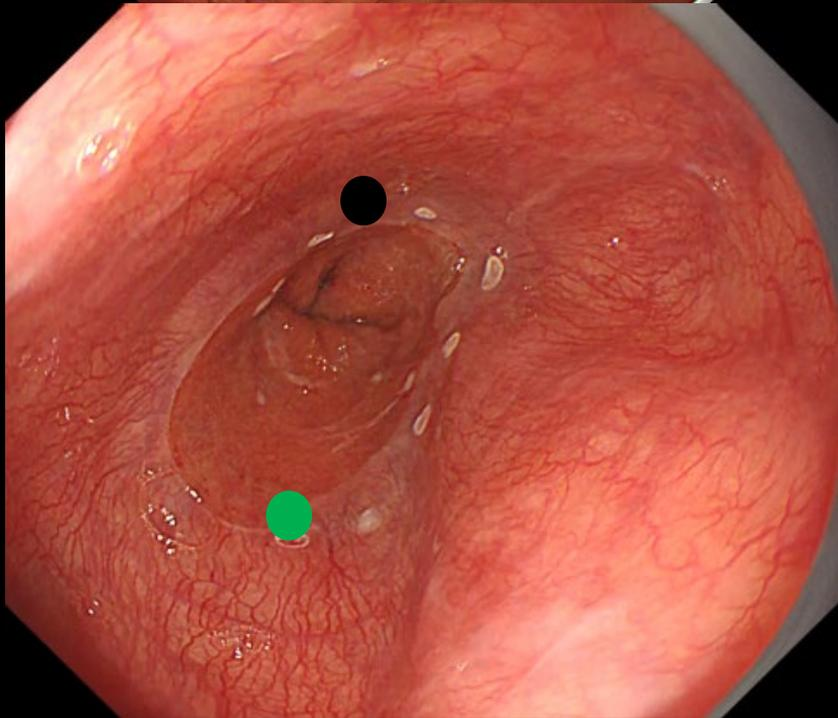 小弯側	
後壁側		前壁側
	穹窿部	

